

Case report

Pediatric bronchogenic cyst complicated by atypical mycobacterium infection: a case report

Stacy A Frye^{1*} and James M DeCou²

Addresses: ¹Grand Rapids Medical Education Center Pediatric Residency Program, Michigan State University, Helen DeVos Children's Hospital, 330 Barclay Avenue NE, Suite 300, Grand Rapids, MI 49503, USA

²Department of Pediatric Surgery, Helen DeVos Children's Hospital, 330 Barclay Avenue NE, Suite 202, Grand Rapids, MI 49503, USA

Email: SAF* - stacyfrye@gmail.com; JMDC - james.decou@spectrum-health.org

* Corresponding author

Received: 30 May 2009 Accepted: 14 August 2009 Published: 10 September 2009

Cases Journal 2009, 2:8070 doi: 10.4076/1757-1626-2-8070

This article is available from: <http://casesjournal.com/casesjournal/article/view/8070>

© 2009 Frye and DeCou; licensee Cases Network Ltd.

This is an Open Access article distributed under the terms of the Creative Commons Attribution License (<http://creativecommons.org/licenses/by/3.0>), which permits unrestricted use, distribution, and reproduction in any medium, provided the original work is properly cited.

Abstract

Introduction: Bronchogenic cysts are lesions of congenital origin derived from the primitive foregut and are the most common primary cysts of the mediastinum. They are most frequently unilocular and contain clear fluid. Respiratory distress is the most common presentation in pediatric patients, manifested by recurring episodes of cough, stridor, wheezing and retractions.

Case presentation: We report the first pediatric case of bronchogenic cyst complicated by atypical *Mycobacterium* infection. This case describes a 13-year-old Caucasian American female with a large cystic lesion and extensive pulmonary involvement. Pathology studies revealed necrotizing granulomatous inflammation, multiple nodules, and acid-fast bacilli. She was successfully treated with surgical excision and a six-week course of clarithromycin, rifampin and ethambutol. Other unusual aspects of this case include multilocular intraparenchymal cyst appearance, its turbid drainage, and late symptom onset.

Conclusion: Bronchogenic cyst should be included in the differential diagnosis of a child with cough, dyspnea, and fever. Although rare, we stress the importance of keeping mycobacterial infection in mind in cases of an infected cyst. Acid-fast culture should be done on sputum and cyst contents. Due to the frequency of negative cultures, stains should also be performed on resected cyst specimens. Antibiotic therapy should be considered and administered based on the extent of infection. All symptomatic or enlarging cysts warrant surgical excision. Prophylactic removal of asymptomatic cysts is recommended due to higher rates of perioperative complications once cysts become symptomatic.

Introduction

Bronchogenic cysts are lesions of congenital origin derived from the primitive foregut. They form due to ectopic budding of the foregut during the first trimester. Epithelial

cells of the developing trachea and lung are pinched off and grow separately from the airways. Bronchogenic cysts are most commonly mediastinal, unilocular and contain clear fluid. Foregut cysts, including bronchogenic cysts,

account for 10-18% of all mediastinal masses in pediatric patients. Clinically, most bronchogenic cysts are symptomatic and occur in infancy or early childhood. Respiratory distress is the most common presentation, manifested by recurring episodes of cough, stridor, and wheezing. Other diagnoses to consider with regard to cystic mediastinal lesions in the pediatric population include neurogenic tumors, foregut cysts, congenital lobar emphysema, cystadenomatous malformation, pulmonary sequestration and simple lymphatic cysts.

Case presentation

A 13-year-old Caucasian American female presented with a two month history of right-sided back pain and five days of intermittent fever. The pain was worse on inspiration and made sleeping difficult. She denied wheezing, chest pain, or cough. She continued daily participation in competitive sports. Previous trials of antibiotics and an inhaled bronchodilator for presumed exercise-induced asthma were unsuccessful.

Chest X-ray (CXR) showed a large cyst ($10 \times 10 \times 8 \text{ cm}^3$) in the posterior right lung (Figures 1 and 2). Computerized tomography (CT) scan showed a large cystic lesion arising entirely within the right lower lobe and extending the width of the hemithorax (Figure 3). There was an air-fluid level occupying ~50% of the cavity. She was diagnosed with a multilocular bronchogenic cyst. She was

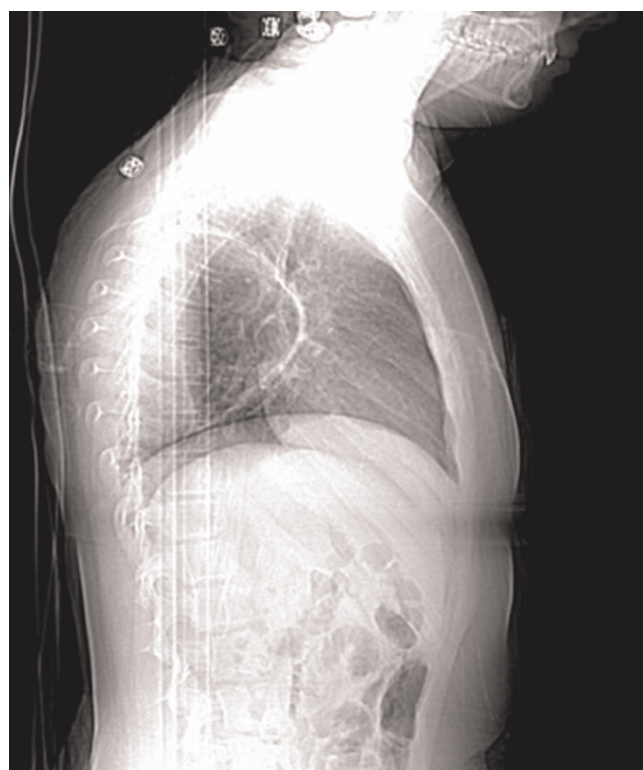

Figure 2. Initial lateral view chest X-ray.



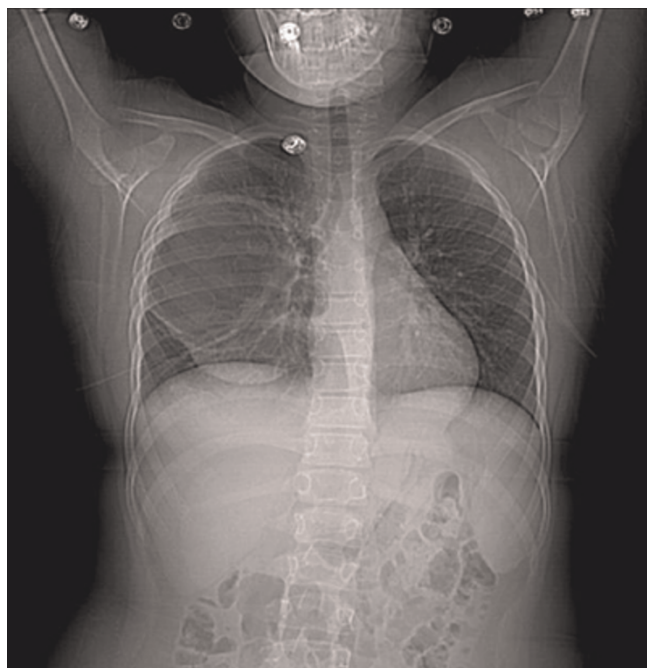

Figure 1. Initial chest X-ray revealing bronchogenic cyst in the posterior right middle lobe ($10 \times 10 \times 8 \text{ cm}^3$).

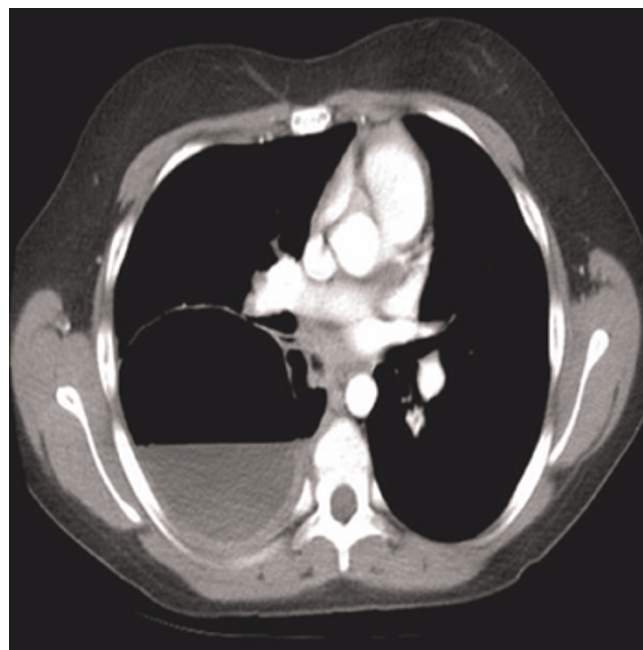

Figure 3. Chest CT shows bronchogenic cyst extending the entire width of the right hemithorax and approximately 50% full of fluid.

briefly hospitalized and discharged on azithromycin with plans to resect the cyst in one month.

Severe cough, fever, and chills prompted readmission after 3 weeks of antibiotic therapy. CXR and CT showed cyst enlargement ($16 \times 9 \times 11 \text{ cm}^3$) with over 95% fluid (Figures 4 and 5). She was started on ampicillin/sulbactam. Percutaneous drain placement yielded a large volume of turbid fluid. Aerobe, anaerobe and fungal studies of the fluid were negative. Resection was postponed due to significant inflammation surrounding the cyst cavity. She was discharged on a seven day course of amoxicillin/clavulanate.

Following six weeks of cyst drainage, a thoracoscopic right lower lobectomy was performed. Extensive inflammation and induration made dissection of the lower lobe and pulmonary vessels challenging. Fibrinoid adhesions extended to the pleural surface. Operative time was 418 minutes.

Surgical pathology showed diffuse necrotizing granulomatous inflammation with acid-fast bacilli and multiple nodules up to 3.3 cm in diameter (Figures 6 and 7). 95%

of the pleural surface had nodular involvement (Figure 8). Areas of non-indurated lung also showed small nodules with a miliary appearance. Inflammation was present at the bronchovascular margins, hilar nodes, and distal lung.

The patient had no history of tuberculosis exposure, foreign travel or immunodeficiency. There was no family history of tuberculosis or respiratory disease. Based on the acid-fast bacilli identified on pathology stain, fluid drained from her chest tube was sent for acid-fast bacilli culture and smear. *Mycobacterium* was not isolated. It was determined that the source of the atypical mycobacterial infection was likely colonizing mycobacteria from her oropharynx that became entrapped in the cyst. A six-week course of clarithromycin, rifampin, and ethambutol was prescribed to treat any remaining organisms.

At two-month follow-up, she had minimal pulmonary symptoms and inflammatory markers were improved. Erythrocyte sedimentation rate (normal: 0-15) and C-reactive protein level (normal: 0-10) decreased from

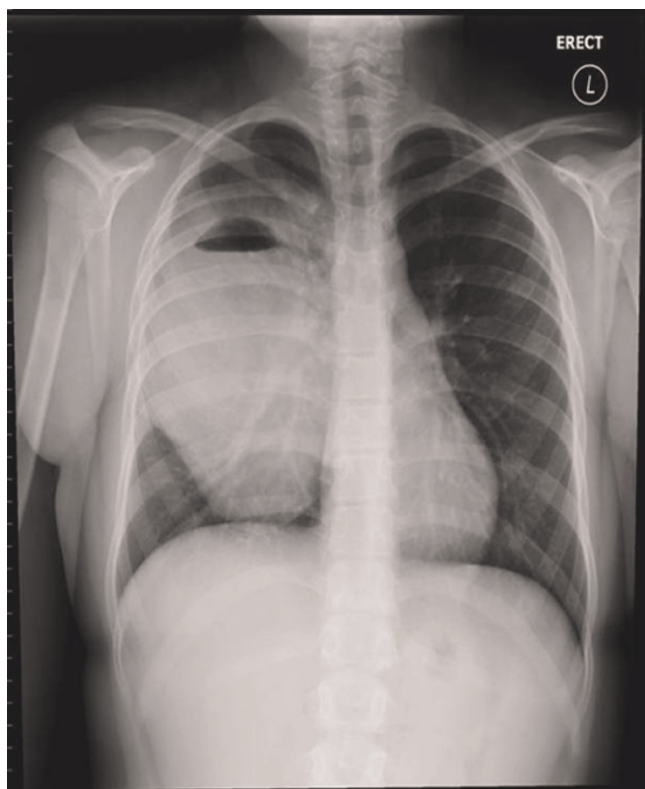

Figure 4. Substantial bronchogenic cyst, $16 \times 9 \times 11 \text{ cm}^3$, over 95% full of fluid.

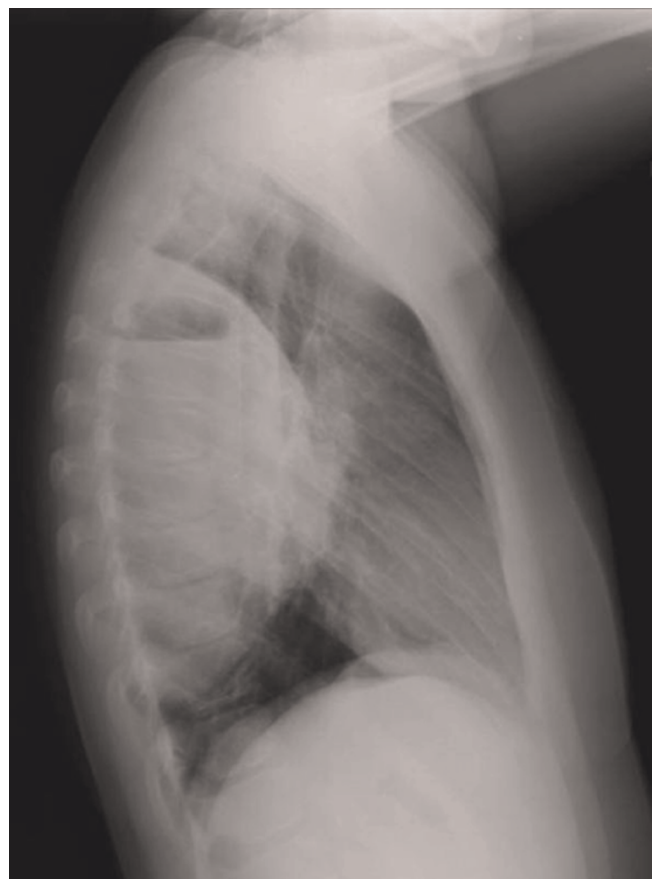

Figure 5. Lateral chest X-ray revealed opacification along superior margin of cyst.

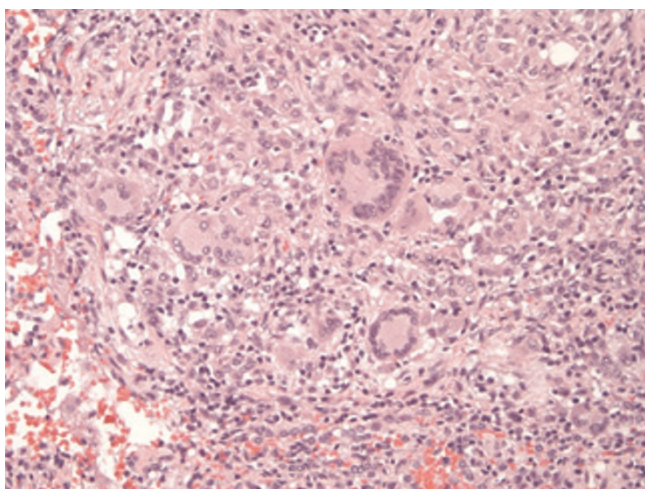

Figure 6. Pathology specimen with multinucleated giant cells.

88 and 173 during her hospitalization, to 10 and 3.6, respectively. At four-month follow-up, she had resumed competitive sports and had no evidence of ongoing infection.

Discussion

This case highlights a unique presentation of infected bronchogenic cyst after substantial cyst growth. Unusual aspects include the late onset of symptoms, multilocular intraparenchymal cyst appearance, turbid drainage, extensive nodularity, necrotizing granulomatous inflammation, and atypical *Mycobacterium* infection. Although comorbid infection is not uncommon, causative organisms are typically *Haemophilus influenzae* [1,2], and *Streptococcus pneumoniae* [3]. Cases of *Streptococcus pyogenes* [4],

Figure 7. Acid fast stain showing occasional acid fast bacilli.

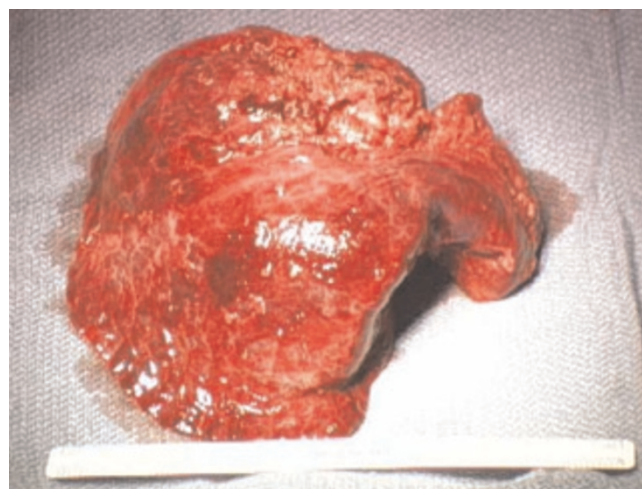

Figure 8. Gross specimen of right lower lobe: Approximately half of the lobe was indurated and 95% of surfaces showed nodular involvement. Sectioning through indurated region revealed diffuse nodules up to 3.3 cm. Nonindurated lung showed small nodules with miliary appearance.

Escherichia coli [5], and *Salmonella enteritidis* [6], have been reported. However, only four cases of bronchogenic cyst with *Mycobacterium* infection have been documented [7-9].

Three of the *Mycobacterium*-infected cases are adult patients. Lin et. al reported a 39-year-old female with bronchogenic cyst complicated by *Mycobacterium avium* infection [7]. The organism was identified by genetic sequencing of biopsied lung tissue. Sputum acid-fast stain and mycobacterial cultures were negative. Liman et al. reported two adult cases: a 20 year-old male with *Mycobacterium* identified in a right lower lobe specimen but with negative sputum culture, and a 32-year-old female with *Mycobacterium* isolated in a sputum culture but a negative microscopic exam and cyst fluid culture [8].

The only documented pediatric case, a 9 year-old female with a 6 cm right lower lobe bronchogenic cyst, was reported by Houser et al [9]. She underwent lobectomy; Kinyoun stain of the cyst specimen showed *Mycobacterium*. Sputum culture and acid-fast bacilli stain were negative. Tuberculin skin test was positive. Comorbid infection with *Mycobacterium tuberculosis* was suggested, but they were unable to isolate an organism. Treatment consisted of four months of rifampin and two years of isoniazid with pyridoxine.

This is the first documented pediatric case of bronchogenic cyst infected with atypical *Mycobacterium*. Her presentation is noteworthy, given the substantially greater size of the

cyst (16 × 9 × 11 cm), extensive pathologic findings, and success with a different antibiotic regimen.

Bronchogenic cyst should be included in the differential diagnosis of a child with cough, dyspnea, and fever. Although rare, we stress the importance of keeping mycobacterial infection in mind in cases of an infected cyst. Acid-fast culture should be done on sputum and cyst contents. Due to the frequency of negative cultures, stains should also be performed on resected cyst specimens. Antibiotic therapy should be considered and administered based on the extent of infection. All symptomatic or enlarging cysts warrant surgical excision. Prophylactic removal of asymptomatic cysts is recommended due to higher rates of perioperative complications once cysts become symptomatic [10]. We raise the question of whether earlier CXR is indicated to rule out bronchogenic cyst, particularly when patients do not improve after trials of watchful waiting, antibiotics, and bronchodilators for other possible respiratory diagnoses.

Consent

Verbal informed consent was obtained from both parents of the patient for publication of this case report and the accompanying images. The patient's identity has been kept anonymous both in the text of the manuscript as well as the images. All information has been removed from the figures. We have no reason to think that the patient or their family would object to publication, particularly given their verbal consent and their expressed interest in having current and future medical professionals learn from their daughter's case.

Competing interests

The authors declare that they have no competing interests.

Authors' contributions

SF provided inpatient care for the patient, completed the literature review, analyzed and interpreted the patient data, and wrote the manuscript. JD performed the patient's surgery, provided inpatient care, analyzed and interpreted patient data, and reviewed the manuscript. Both authors read and approved the final manuscript.

Acknowledgements

We wish to thank Dr. Alan Davis and Ms. Tracy Frieswyk for their critiques of the manuscript as well as Dr. Barbara Fulton for her evaluation of the histologic and gross pathologic specimens.

References

1. Klapper JH, Sherman JM: **Nontypable *Haemophilus influenzae* infection of a congenital bronchogenic cyst.** *J Fla Med Assoc* 1986, **73**:454-455.

2. Rivero HJ, Young LW: **Radiological Case of the Month. Bronchogenic cyst infected with *Haemophilus influenzae*.** *Am J Dis Child* 1988, **142**:547-548.
3. Fukasawa C, Ohkusu K, Sanayama Y, Yasufuku K, Ishiwada N, Ezaki T, Kohno Y: **A mixed bacterial infection of a bronchogenic lung cyst diagnosed by PCR.** *J Med Microbiol* 2006, **55**:791-794.
4. Vaos G, Zavras N, Antypas G: **Bronchogenic cyst of the lung mimicking a pulmonary hydatid cyst in a child.** *Pediatr Surg Int* 2005, **21**:383-385.
5. Ribet ME, Copin MC, Gosselin B: **Bronchogenic cysts of the mediastinum.** *J Thorac Cardiovasc Surg* 1995, **109**:1003-1010.
6. Kostopoulos G, Efsthathiou A, Skordalaki A, Fessatidis I: **Bronchogenic cyst infected by *Salmonella enteritidis* followed gastroenteritis.** *Eur J Cardiothorac Surg* 2002, **21**:935-937.
7. Lin SH, Lee LN, Chang YL, Lee YC, Ding LW, Hsueh PR: **Infected bronchogenic cyst due to *Mycobacterium avium* in an immunocompetent patient.** *J Infect* 2005, **51**:131-133.
8. Liman ST, Dogan Y, Topcu S, Karabulut N, Demirkan N, Keser Z: **Mycobacterial infection of intraparenchymal bronchogenic cysts.** *Respir Med* 2006, **100**:2060-2062.
9. Houser WC, Dorff GJ, Rosenzweig DY, Aussem JW: **Mycobacterial infection of a congenital bronchogenic cyst.** *Thorax* 1980, **35**:312-313.
10. Mampilly T, Kurian R, Shenai A: **Bronchogenic Cyst Cause of Refractory Wheezing in Infancy.** *Indian J Pediatr* 2005, **72**:363-364.

Do you have a case to share?

Submit your case report today

- Rapid peer review
- Fast publication
- PubMed indexing
- Inclusion in Cases Database

Any patient, any case, can teach us something



**CASES
NETWORK**

www.casesnetwork.com