

Case report

**Ileal intussusception secondary to both lipoma and angiolipoma:
a case report**

Ali Aminian^{1*}, Morteza Noaparast¹, Rasoul Mirsharifi¹,
Mohammad Bodaghabadi¹, Omid Mardany², Fouzeyah A H Ali³,
Faramarz Karimian¹ and Karamollah Toolabi¹

Addresses: ¹Department of General Surgery, Imam Khomeini Hospital Complex, Tehran University of Medical Sciences, Tehran, Iran

²Department of Pathology, Imam Khomeini Hospital Complex, Tehran University of Medical Sciences, Tehran, Iran

³Department of Radiology, Mubarak Al-Kabeer Hospital, Kuwait University, Jabriya, Kuwait

Email: AA* - aaminian@tums.ac.ir; MN - mnoaparast@razi.tums.ac.ir; RM - rmirsharifi@sina.tums.ac.ir;

MB - mohammad_bodaghabadi@razi.tums.ac.ir; OM - mardanich@razi.tums.ac.ir; FAHA - fowziah@gmail.com;

FK - faramarz.karimian@gmail.com; KT - tolabika@yahoo.com

* Corresponding author

Received: 7 April 2009 Accepted: 16 July 2009 Published: 30 July 2009

Cases Journal 2009, 2:7099 doi: 10.4076/1757-1626-2-7099

This article is available from: <http://casesjournal.com/casesjournal/article/view/7099>

© 2009 Aminian et al.; licensee Cases Network Ltd.

This is an Open Access article distributed under the terms of the Creative Commons Attribution License (<http://creativecommons.org/licenses/by/3.0>), which permits unrestricted use, distribution, and reproduction in any medium, provided the original work is properly cited.

Abstract

Lipoma and angiolipoma are common benign neoplasms that occur in the subcutaneous tissue and rarely in the gastrointestinal tract. These tumors are usually asymptomatic but may present with abdominal pain, bleeding and obstruction. We present a 53-years-old woman with abdominal discomfort for several weeks accompanied with bloody diarrhea and recurrent vomiting. Ileo-ileal invagination was diagnosed by computed tomography scan. Laparotomy revealed five intraluminal masses that caused intussusception. Histopathological study showed that one was angiolipoma and other lesions were lipoma. We have described some aspects of diagnosis and treatment of this rare cause of intestinal intussusception.

Introduction

Lipoma and angiolipoma may develop as a benign tumor in all organs and rarely in large or small intestine. The majority of lipomas in the small bowel are solitary. Approximately 5% are multiple [1]. Angiolipoma constitutes histologically of adipose tissue by a vascular component that commonly located in the subcutaneous tissue of trunk and extremities. In the gastrointestinal tract, they may protrude as an intraluminal submucosal mass, which may lead to severe symptoms [2]. We describe this rare case and review

some aspects of diagnosis and treatment of intestinal intussusception.

Case presentation

A 53-years-old Iranian woman was admitted to the emergency department in a tertiary referral hospital with 4 months history of intermittent upper abdominal pain accompanied with nausea and bloody diarrhea. She also had history of obstipation and constipation. These symptoms were aggravated in the recent two weeks. In past medical history, there was only a history of

hysterectomy 11 years ago. There was no familial history of any disease, with no significant habitual history. In physical examination, the abdomen was distended and tender. Results of routine laboratory examinations were within normal limit. Abdominal X-ray showed dilated loops of small intestine which was indicated an obstructive pattern (Figure 1). After resuscitation, computed tomography (CT) scan was done which was showed dilatation of small intestine because of ileo-ileal invagination (Figure 2). On exploratory laparotomy, an ileo-ileal intussusception was found. After manual reduction, five intraluminal masses were palpated. Segmental ileal resection and primary anastomosis were performed (Figure 3). Postoperative course was uneventful and she was discharged with good condition after 7 days of surgery. On gross and histopathologic examination of resected small bowel, multiple well delineated lipomatous neoplasms one with features of angiolipoma were detected (Figure 4).

Discussion

Intussusception occurs when a segment of intestine invaginates into itself. Intussusception accounts for about two percent of bowel obstructions in adults. In adults, intussusception is more likely to present insidiously with vague abdominal symptoms and rarely presents with the classic triad of vomiting, abdominal pain and passage of blood per rectum, making diagnosis difficult. Intussusception can be confidently diagnosed on CT scan because of its virtually pathognomonic appearance. On CT scan, intussusception appears as a "sausage-

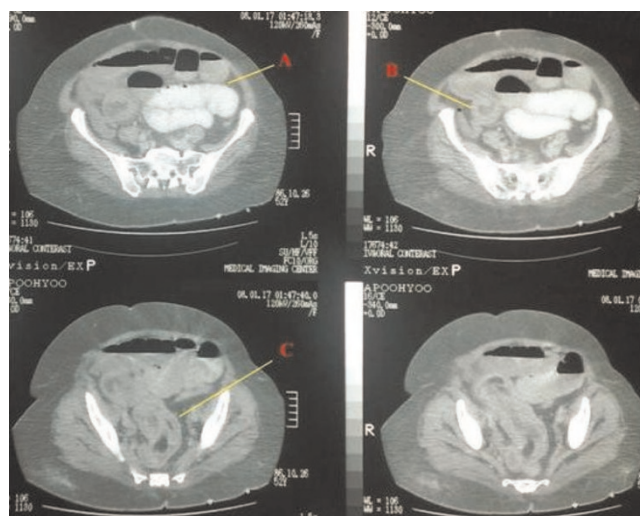

Figure 2. Computed tomography of abdomen showing (A) distention of small intestine and air-fluid level, (B) target lesion that characteristic for intussusceptions, (C) air between intussuscepted two lumens of ileum.

shaped" mass in the longitudinal axis, and as a "target" mass in the transverse axis. In contrast to children, more than 90% of intussusceptions in adults have a demonstrable cause, 60% due to neoplasm (60% malignant, 40% benign). The high rate of pathologic lead points, along with the high rate of malignancy, makes surgery mandatory in these cases [3].

The lipomas are rare benign tumors, representing 2.6% of non malignant tumors of the intestinal tract [4]. Most occur in colon which constitutes 65% to 75% of cases in comparison with small intestine which constitutes 20% to 25% [5]. Lipomas in the small intestine occur mainly in



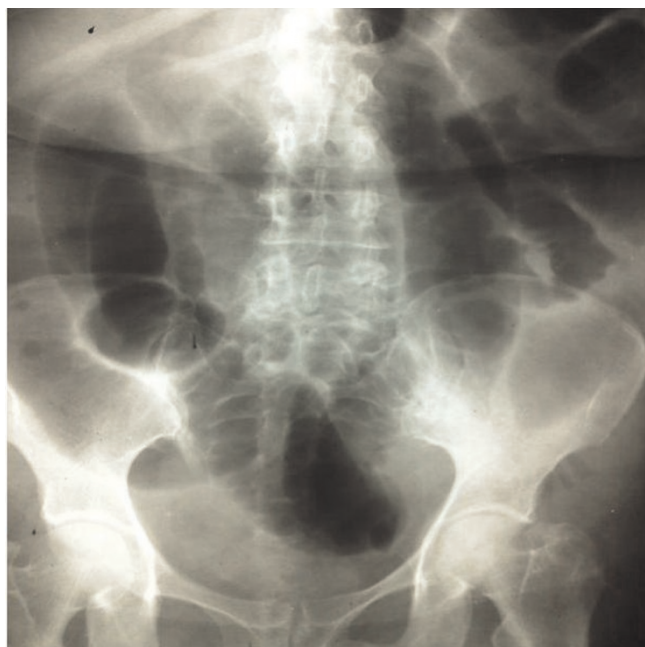

Figure 1. Abdominal X-Ray in favor of bowel obstruction.



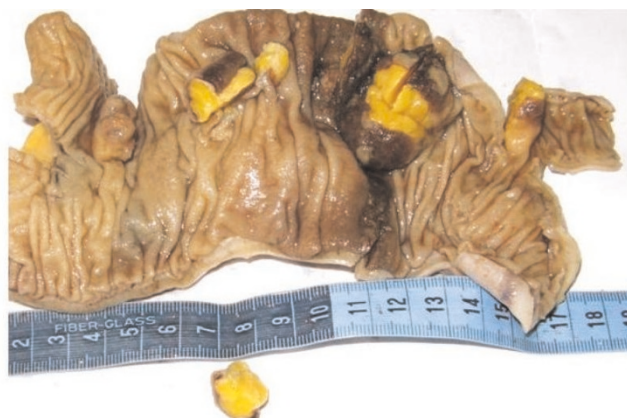

Figure 3. Specimen of resected ileum revealing multiple small lesions as a lead point of intussusception.

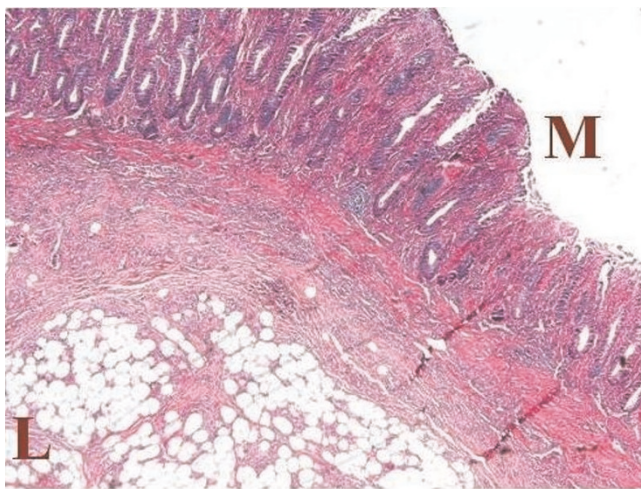

Figure 4. Low power pathologic appearance showing lipomatous (L) neoplasm adjacent to the mucosal layer (M).

elderly patients and they are often single submucosal intraluminal masses. It lends an intense yellow color to the mucosa because of the underlying accumulated fat [6]. The symptoms were found in less than one-half of the patients, usually because of intussusception, obstruction or hemorrhage. Severe bleeding may occur in the form of hematemesis or melena. This is caused by superficial ulceration of the overlying mucosa [1]. A submucosal lipoma can be diagnosed if a smooth well-circumscribed mass of fat density (-50 to -100 Hounsfield Units) is revealed within the lumen of the bowel or intussusciens. Surgery becomes necessary if lipoma is symptomatic (obstruction and bleeding), if it is larger than 25 mm, or if the lesion mimics malignancy [7].

Angiolipoma was demonstrated by Bowen in 1912 for the first time. Howard and Helwig described its clinicopathological characteristics in 1960. Since then, angiolipoma has been regarded as a new entity [8]. Angiolipomas usually develop as encapsulated subcutaneous tumors; commonly occurring in young adults and usually located in multiple places in arms and trunk. It is usually painful and histologically it is comprised of mature adipose tissue with vascular pattern. It can be classified by the ratio of adipose and vascular tissue composition as predominantly lipomatous or angiomatous type [9]. A search of the current medical literature revealed only 15 cases of angiolipoma in the gastrointestinal tract and only 5 in the small intestine. The clinical pictures vary from asymptomatic cases to intestinal obstruction and bleeding. Surgical excision is the treatment of choice. The recurrence rate is high in cases that are inadequately resected. When the tumor can be removed completely, the prognosis is excellent [10,11].

The diagnosis of intussusception in our patient was suggested by clinical features, abdominal X-ray and CT examination. After segmental resection of ileum, we found five intraluminal masses. The histopathological findings of these masses revealed both an angiolipoma and lipomas as rare causes of intussusception.

Conclusion

Angiolipoma and lipoma are rare benign neoplasms of gastrointestinal tract, most of them are asymptomatic and found incidentally; but may produce symptoms such as obstruction and bleeding. Surgical resection remains the treatment of choice and produces an excellent prognosis.

Abbreviation

CT scan, computed tomography scan.

Consent

Written informed consent was obtained from the patient for publication of this case report and any accompanying images. A copy of the written consent is available for review by the Editor-in-Chief of this journal.

Competing interests

The authors declare that they have no competing interests.

Authors' contributions

All of the authors were involved in the preparation of this manuscript. AA performed the operation and revised the manuscript. MN was an assistant surgeon and made substantial contributions to conception and design. RM was the chief surgeon and reviewed the manuscript. OM described histological finding and was involved in drafting the manuscript. MB conceived the study and helped to draft the manuscript. FA described the images and reviewed the manuscript. FK and KT involved in the care of the patient and reviewed the manuscript.

References

1. Atila K, Terzi C, Obuz F, Yılmaz T, Füzün M: **Symptomatic intestinal lipomas requiring surgical interventions secondary to ileal intussusception and colonic obstruction: report of two cases.** *Ulus Travma Acil Cerrahi Derg* 2007, **13**:227-231.
2. Jung IS, Jang JY, Ryu CB, Hong SJ, Kim JO, Cho JY, Lee JS, Lee MS, Jin SY, Shim CS, Kim BS: **Angiolipoma of the duodenum diagnosed after endoscopic resection.** *Endoscopy* 2004, **36**:375.
3. Croome KP, Colquhoun PH: **Intussusception in adults.** *Can J Surg* 2007, **50**:13-14.
4. Mayo CW, Pagtalunan RJ, Brown DJ: **Lipoma of the alimentary tract.** *Surgery* 1963, **53**:598-603.
5. Ashley SW, Wells SA Jr: **Tumors of the small intestine.** *Semin Oncol* 1988, **15**:116-128.
6. Ladurner R, Mussack T, Hohenbleicher F, Folwaczny C, Siebeck M, Hallfeld K: **Laparoscopic-assisted resection of giant sigmoid lipoma under colonoscopic guidance.** *Surg Endosc* 2003, **17**:160.
7. Kakitsubata Y, Kakitsubata S, Nagatomo H, Mitsuo H, Yamada H, Watanabe K: **CT manifestations of lipomas of the small intestine and colon.** *Clin Imaging* 1993, **17**:179-182.
8. Howard WR, Helwig EB: **Angiolipoma.** *Arch Dermatol* 1960, **82**:924-931.

9. Chen YY, Soon MS: **Preoperative diagnosis of colonic angiolipoma: a case report.** *World J Gastroenterol* 2005, **11**:5087-5089.
10. Ishizuka M, Nagata H, Takagi K, Horie T, Abe A, Kubota K: **Rectal angiolipoma diagnosed after surgical resection: a case report.** *World J Gastroenterol* 2007, **13**:467-469.
11. Della Volpe N, Bianco L, Bonuso C, Annecchiarico M, Di Silverio P, Caiazza A: **Rare ileal localisation of angiolipoma presenting as chronic haemorrhage and severe anaemia: a case report.** *J Med Case Reports* 2008, **2**:129.

Do you have a case to share?

Submit your case report today

- Rapid peer review
- Fast publication
- PubMed indexing
- Inclusion in Cases Database

Any patient, any case, can teach us something



**CASES
NETWORK**

www.casesnetwork.com