Ann Surg Oncol (2020) 27:S981–S982
https://doi.org/10.1245/s10434-020-08840-9

Annals of
SURGICAL ONCOLOGY
OFFICIAL JOURNAL OF THE SOCIETY OF SURGICAL ONCOLOGY

CORRECTION

Correction to: Stepwise Disease Progression Model of Subsolid Lung Adenocarcinoma with Cystic Airspaces

Woohyun Jung, MD[1], Sukki Cho, MD, PhD[1,2], Sungwon Yum, BS[1], Jin-Haeng Chung, MD, PhD[3,4], Kyung Won Lee, MD, PhD[5,6], Kwhanmien Kim, MD, PhD[1,2], Choon Taek Lee, MD, PhD[7,8], and Sanghoon Jheon, MD, PhD[1,2]

[1]Department of Thoracic and Cardiovascular Surgery, Seoul National University Bundang Hospital, Seongnam-si, Gyeonggi-do, Republic of Korea; [2]Department of Thoracic and Cardiovascular Surgery, Seoul National University College of Medicine, Seoul, Republic of Korea; [3]Department of Pathology, Seoul National University Bundang Hospital, Gyeonggi-do, Republic of Korea; [4]Department of Pathology, Seoul National University College of Medicine, Seoul, Republic of Korea; [5]Department of Radiology, Seoul National University Bundang Hospital, Gyeonggi-do, Republic of Korea; [6]Department of Radiology, Seoul National University College of Medicine, Seoul, Republic of Korea; [7]Department of Internal Medicine, Seoul National University Bundang Hospital, Gyeonggi-do, Republic of Korea; [8]Department of Internal Medicine, Seoul National University College of Medicine, Seoul, Republic of Korea

CORRECTION TO:
ANN SURG ONCOL
HTTPS://DOI.ORG/10.1245/S10434-020-08508-4

In the original article there are errors in Fig. 3. Following is the corrected figure.

The original article can be found online at https://doi.org/10.1245/s10434-020-08508-4.

Published Online: 8 July 2020

S. Cho, MD, PhD
e-mail: skcho@snubh.org

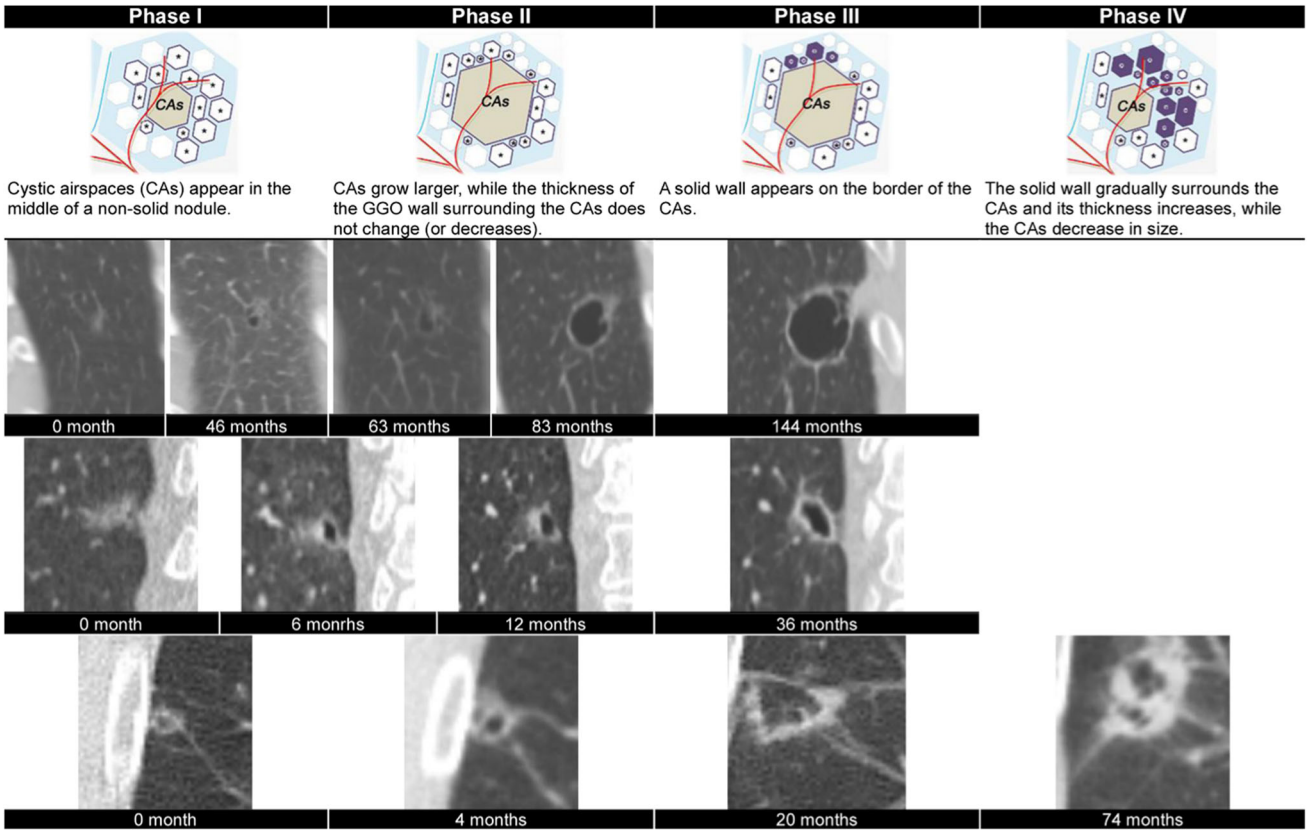

FIG. 3 Radiologic stepwise disease progression model of LACA. *LACA* lung adenocarcinoma with cystic airspaces, *GGO* ground-glass opacity, *CAs* cystic airspaces