CASE REPORT Open Access

# High-output chyloperitoneum following laparoscopic Nissen fundoplication treated with retrograde transvenous thoracic duct embolization



Gernot Rott\* and Frieder Boecker

#### **Abstract**

**Background:** latrogenic injury of the thoracic duct with clinical significant chyloperitoneum is a rare complication of abdominal surgery. Chyloperitoneum following laparoscopic Nissen fundoplication has been described in a few cases only. Most interventionists use the antegrade transperitoneal approach for thoracic duct embolization.

**Case presentation:** A 61-year-old woman had been operated with laparoscopic Nissen fundoplication and hiatoplasty. A few weeks later she presented with high-output chyloperitoneum due to large leakage of the proximal thoracic duct. Conservative treatment and conventional transnodal lymphangiography did not result in a significant improvement. Thoracic duct embolization via retrograde transvenous access was challenging but both technically and clinically successful.

**Conclusion:** To the best of our knowledge, this is the first case-report about thoracic duct embolization with retrograde transvenous access in the rare situation of chylous ascites following laparoscopic fundoplication. Thoracic duct embolization with the seldom used retrograde transvenous access may be the more physiologic and safer route in doing this and might be used as treatment of first choice.

**Keywords:** Chyloperitoneum, Chylous ascites, Nissen fundoplication, Thoracic duct embolization, Retrograde transvenous access

# **Background**

Iatrogenic traumas of the thoracic duct (TD) with clinically significant lymph leakages are uncommon but well-known complications of thoracic surgery. They may present as chylothorax, in particular after esophagectomy and very rarely occur after abdominal surgery presenting as chyloperitoneum (Lv et al. 2017; Chen and Itkin 2011). Chylothorax and chyloperitoneum are categorised as low-output (< 500 mL/day) or high-output (> 500 mL/day) based on the output documented by the pleural or peritoneal drain (Delaney et al. 2017). Lowoutput chyle leaks may be effectively treated with

conservative management, whereas high-output leakages often require additional therapy. Currently, thoracic duct embolization (TDE) is considered to be the gold standard for treatment. Here, by far the most interventionists primarily use the antegrade transperitoneal access.

# **Case presentation**

A 61-year-old woman presented 2 months after laparoscopic Nissen fundoplication and hiatoplasty with persistent chylous ascites. Computed tomography showed ascites in the lower posterior mediastinum and upper abdomen with hiatal insufficiency. Conservative treatment including continuous peritoneal drainage with up to 700 mL/day drained fluid proved unsuccessful. Conventional transnodal lymphangiography (Fig. 1a, b)

<sup>\*</sup> Correspondence: info@myom-therapie.de Department of Radiology, Bethesda-Hospital Duisburg, Heerstr. 219, 47053 Duisburg, Germany



© The Author(s). 2020 **Open Access** This article is licensed under a Creative Commons Attribution 4.0 International License, which permits use, sharing, adaptation, distribution and reproduction in any medium or format, as long as you give appropriate credit to the original author(s) and the source, provide a link to the Creative Commons licence, and indicate if changes were made. The images or other third party material in this article are included in the article's Creative Commons licence, unless indicated otherwise in a credit line to the material. If material is not included in the article's Creative Commons licence and your intended use is not permitted by statutory regulation or exceeds the permitted use, you will need to obtain permission directly from the copyright holder. To view a copy of this licence, visit http://creativecommons.org/licenses/by/4.0/.

Rott and Boecker CVIR Endovascular (2020) 3:20 Page 2 of 5

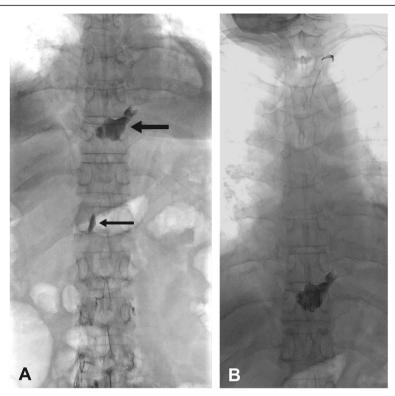

**Fig. 1** Transnodal lymphangiography. **a** Cisterna chyli at the T12 vertebral level (small black arrow) and a lymph leakage of the thoracic duct at the T10 vertebral level in the posterior inferior mediastinum (large black arrow). **b** Leakage of the thoracic duct at the T10 vertebral level and typical course of the cervical part of the thoracic duct, probably with the "simple type"

revealed the expected large lymph leakage of the proximal TD at the T10 vertebral level and very sparsely filling of the TD with the cervical part seeming to be of the so-called simple type (Kariya et al. 2018). As expected, lymphangiography induced only a temporary volume drop of chyle output. A few days later, TDE with retrograde transvenous access was performed:

A 5F-sheath (Radifocus Introducer II, Terumo, Tokyo, Japan) was introduced via a cubital brachial vein, the ostial valve of the TD was intubated with a 5F-Mikaelsson-catheter (Imager II, Boston Scientific, Marlborough, USA)

and a 2.7F-microcatheter (Progreat, Terumo) was inserted into the TD (Fig. 2a, b). The cannulation of the TD then was performed both with the corresponding 0.021-in. microguidewire and a 0.012-in. microguidewire (Radifocus Guidewire GT, Terumo).

Due to an overall small calibre of the TD further advancing of the microcatheter was challenging and time-consuming. In doing so slight damages of the thoracic part of the TD with contrast medium extravasation into the upper mediastinum due to microcatheter-manipulations occurred (Fig. 3). Eventually, the microcatheter could be

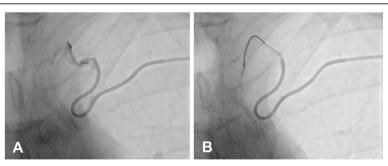

Fig. 2 Retrograde transvenous embolization of the thoracic duct. a Mikaelsson catheter in the left subclavian vein with ductography of the cervical course of the thoracic duct. b Microcatheter inserted in the cervical part of thoracic duct

Rott and Boecker CVIR Endovascular (2020) 3:20 Page 3 of 5

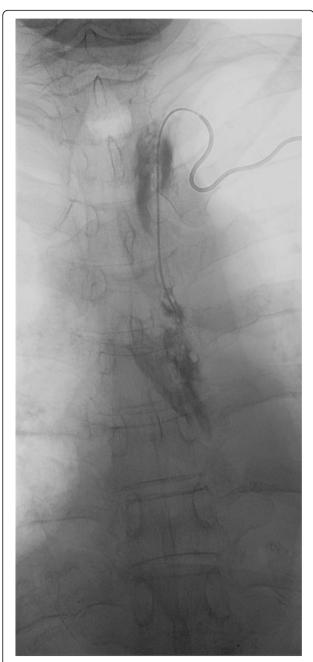

**Fig. 3** Retrograde transvenous embolization of the thoracic duct. Microcatheter in the distal thoracic duct with some contrast medium extravasation in the upper mediastinum due to slight damages of the thoracic duct with the microguidewire

placed beyond the leakage site and into the cisterna chyli. Lymphangiography showed the large leakage at the T10 vertebral level filling parts of the lower posterior mediastinum (Fig. 4a, b). Thereafter, a 1,5 mL mixture of n-butyl2-cyanoacrylate and iodized oil (NBCA:Lipiodol = 1:3) was injected into the TD beginning directly above the cisterna chyli at the T11 vertebral level, over the leakage site at the

T9–10 vertebral level and ending at the T5 vertebral level while slowly withdrawing the microcatheter (Fig. 4c).

Promptly after embolization chyle output stopped. Post-interventional course was uneventful. To be on the safe side the peritoneal drain was left in place for 5 days, and the patient was discharged the sixth day after embolization without further measures. A telephone call 3 weeks after TDE did not reveal any evidence of chylous leak recurrence or complication of the procedure.

### **Discussion**

Thoracic duct embolization used as a generic term includes different types of image-guided accesses to the TD: The frequently used percutaneous antegrade access, usually transperitoneal and quite rarely also retroperitoneal (Pamarthi et al. 2014; Itkin et al. 2010; Nadolski and Itkin 2013), and the less frequently used retrograde access, usually transvenous, rarely directly transcutaneous (Pamarthi et al. 2014; Mittleider et al. 2008; Koike et al. 2013).

The transperitoneal antegrade access carries the risk of peritoneal organ penetration including arteries, the biliary system and the intestine with an estimated morbidity rate of about 10% (Pieper 2018). Venous, lymphatic, biliary and other complications, including pulmonary emboli, pancreatitis and peritonitis have been described (Schild and Pieper 2020) and are related to the transabdominal route of the needle and microcatheter.

The transvenous retrograde access may technically be considered more challenging, as it requires retrograde intubation of the lymphovenous junction with the ostial valve as well as the insertion of a microcatheter possibly the long way down of the whole TD including all retrograde valve-passages (Koike et al. 2013). In cases of complete transection of the TD, a retrograde approach may not be expedient because it might be impossible to cross the lesion and enter the proximal section of the TD (Pieper and Schild 2015). Apart from that it avoids possible injuries of intraperitoneal organs and structures and therefore is the substantially less invasive and more physiologic approach to the TD. In addition, the retrograde transvenous access is associated with much less discomfort for the patient and so, unlike the transabdominal access, does not require analgosedation or general anaesthesia.

Retrograde transvenous TDE was first described by Mittleider et al. in 2008 (Mittleider et al. 2008). In contrast to antegrade trans- or retroperitoneal TDE, there are only very few case reports on retrograde transvenous TDE (Kariya et al. 2018; Mittleider et al. 2008; Koike et al. 2013; Chung et al. 2015). In the meta-analysis of Kim et al. (Kim et al. 2018) of 9 publications with 310 cases of TDE technical success was achieved in 62.9%. However, only 2 of 310 (0,6%) TDEs have been

Rott and Boecker CVIR Endovascular (2020) 3:20 Page 4 of 5

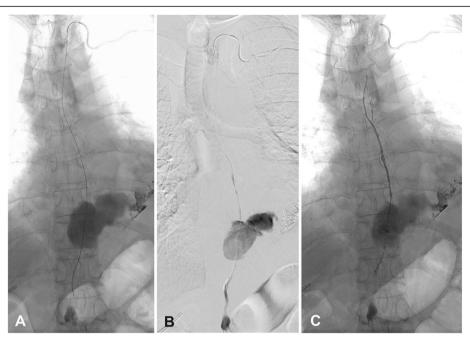

**Fig. 4** Retrograde transvenous embolization of the thoracic duct. **a** Microcatheter in the proximal thoracic duct direct above the cisterna chyli with large chylous leakage at the T10 vertebral level including residual lipiodol-leakage from the transnodal lymphangiography performed few days before. **b** Same situation documented with digital-subtraction-angiography. **c** Situation after thoracic duct embolization with glue cast from direct above the cisterna chyli up to the distal thoracic duct

performed with a retrograde transvenous approach. Kim et al. come to the conclusion, that TDE is associated with high clinical success and low technical success. The recent publication of Kariya et al. about "transvenous retrograde thoracic ductography", which is technically comparable to retrograde transvenous TDE, reports a technical success rate of 61.5% in 13 cases with significantly higher rates in patients with the so-called simple type (80%) than with the so-called plexiform type of the cervical part of the TD. However, the catheter could be inserted to the cisterna chyli in only 46.2% of patients. Kariya states "this technique is safe and does not require any special devices or instruments "(Kariya et al. 2018).

In the case we present, catheterisation of the TD was quite challenging mainly due to a very small calibre of the TD. The probable reason for this was poor filling of the distal TD due to the large proximal leakage, as expected in a high-output situation. This specific problem of the retrograde approach has been addressed theoretically in a publication by Chung et al. (Chung et al. 2015) and is confirmed by our case. During our intervention minimal injuries of the TD with subsequent contrast medium extravasation due to guidewire-manipulations occurred. We continued the procedure being convinced that such incidents will not cause complications, in particular as long as the TD is embolized afterwards.

A literature search in the databases PubMed and LIVIVO using the terms "laparoscopic fundoplication AND chylous ascites" and "laparoscopic fundoplication AND chyloperitoneum" was conducted. We found 8 publications with 9 corresponding cases. Only one of these was treated with TDE, however with the usual antegrade transabdominal approach and direct glue embolization via the needle without cannulation of the TD (Hwang et al. 2012). Thus, to the best of our knowledge our case is the first one reported of chylous ascites following fundoplication effectively treated with retrograde transvenous TDE.

## **Conclusion**

This case report illustrates that retrograde transvenous TDE is feasible even in the setting of TD-injury following surgery with high-output chyloperitoneum, where the TD is exceedingly small because of sparse filling due to a large lymph leakage. As about one third of antegrade TDE-attempts turn out to be technically unfeasible, the less invasive retrograde approach for TDE appears to be a valuable option for TDE and should be taken into account more frequently.

#### Abbreviations

TD: Thoracic duct; TDE: Thoracic duct embolization

Rott and Boecker CVIR Endovascular (2020) 3:20 Page 5 of 5

#### Acknowledgements

Not applicable.

#### Authors' contributions

GR and FB performed the intervention. GR wrote the manuscript. FB added substantial supplements to the manuscript. Both authors read and approved the final manuscript.

#### Authors' information

Not applicable

#### **Funding**

None.

#### Availability of data and materials

Not applicable.

#### Ethics approval and consent to participate

Ethics committee approval is not needed for this type of submission at our institution.

#### Consent for publication

Consent for publication was obtained from the patient and institutional consent form was used.

#### Competing interests

The authors declare that they have no competing interests.

Received: 21 January 2020 Accepted: 21 February 2020 Published online: 06 April 2020

#### References

- Chen E, Itkin M (2011) Thoracic duct embolization for ChylousLeaks. Semin intervent Radiol 28(1):063–074
- Chung A, Gill AE, Rahman FN, Hawkins CM (2015 Nov) Retrograde thoracic duct embolization in a Pe-diatric patient with Total Cavopulmonary connection and plastic bronchitis. J Vasc Interv Radiol 26(11):1743–1746
- Delaney SW, Shi H, Shokrani A, Sinha UK (2017) Management of Chyle Leak after Head and Neck Surgery: Review of Current Treatment Strategies. Int J Otolaryngol 2017:8362874
- Hwang PF, Ospina KA, Lee EH, Rehring SR (2012) Unconventional management of chyloascites after laparoscopic Nissen fundoplication. JSLS. 16(2):301–305
- Itkin M, Kucharczuk JC, Kwak A, Trerotola SO, Kaiser LR (2010) Nonoperative thoracic duct emboliza-tion for traumatic thoracic duct leak: experience in 109 patients. J Thorac Cardiovasc Surg 139(3):584–589
- Kariya S, Nakatani M, Ueno Y, Yoshida A, Ono Y, Maruyama T, Komemushi A, Tanigawa N (2018 Mar) Transvenous retrograde thoracic Ductography: initial experience with 13 consecutive cases. Cardiovasc Intervent Radiol 41(3):406–414
- Kim PH, Tsauo J, Shin JH (2018) Lymphatic interventions for Chylothorax: a systematic review and meta-analysis. J Vasc Interv Radiol 29(2):194–202
- Koike Y, Nishimura J, Hirai C, Moria N, Katsumata Y (2013) Percutaneous Transvenous embolization of the thoracic duct in the treatment of Chylothorax in two patients. J Vasc Interv Radiol 24(1):135–137
- Lv S, Wang Q, Zhao W, Han L, Wang Q, Batch N, Alain Q, Zig J, Sun C, Du J, Song Q, Li Q (2017) A review of the postoperative lymphatic leakage. Oncotarget. 8(40):69062–66907
- Mittleider D, Dykes TA, Cicuto KP, Amberson SM, Leusner CR (2008)
  Retrograde cannulation of the thoracic duct and embolization of the cisterna chyli in the treatment of chylous ascites. J Vasc In-terv Radiol JVIR 19(2 Pt 1):285–290
- Nadolski GJ, Itkin M (2013) Thoracic duct embolization for nontraumatic chylous effusion: experience in 34 patients. Chest. 143(1):158–163
- Pamarthi V, Stecker MS, Schenker MP, Baum RA, Killoran TP, Suzuki Han A, O'Horo SK, Rabkin DJ, Fan CM (2014) Thoracic duct embolization and disruption for treatment of chylous effusions: experience with 105 patients. J Vasc Interv Radiol 25(9):1398–1404
- Pieper CC (2018) Transabdominal thoracic duct embolization which anatomic structures do we ac-tually cross in transabdominal puncture? Lecture

presented at; CIRSE 2018. Lis-bon Congress Centre, Portugal Available from: https://library.cirse.org/cirse2018/crs/transabdominal-thoracic-duct-embolization-which-anatomic-structures-do-we-actually-cross-in-transabdominal-puncture

- Pieper CC, Schild H (2015 Sep) Direct cervical puncture for retrograde thoracic duct embolization in a postoperative cervical lymphatic fistula. J Vasc Interv Radiol 26(9):1405–1408
- Schild HH, Pieper CC (2020) Where have all the punctures gone? An analysis of thoracic duct Embolizations. J Vasc Interv Radiol 31:74–79

#### **Publisher's Note**

Springer Nature remains neutral with regard to jurisdictional claims in published maps and institutional affiliations.

# Submit your manuscript to a SpringerOpen journal and benefit from:

- ► Convenient online submission
- ► Rigorous peer review
- ► Open access: articles freely available online
- ► High visibility within the field
- Retaining the copyright to your article

Submit your next manuscript at ▶ springeropen.com