

RESEARCH



Primary gliosarcoma with widespread extracranial metastases—spatiotemporal morphological variation

中华医学会神经外科学分会 CHINESE NEUROSURGICAL SOCIETY



Ming Luo¹, Jun Yang², Jianjun Sun^{2*}, Fengyun Wang^{3*} and Xiaodong Chai⁴

Abstract

Background: We summarize 5 cases of primary gliosarcoma with widespread extracranial metastases including our case. The glial components are eliminated due to the needs of the living environment in the process of parasitism and survival of brain glioma-sarcoma cells in lung metastasis.

Methods: A PubMed search using the keywords "gliosarcoma" and "extracranial metastases" was performed followed by a review of cited literature. Our case was a 50-year-old female presented with headache and dizziness. MRI examination showed that there was a cystic solid tumor in the right temporal lobe. The tumor was removed totally. Seven months after the operation, the patient suffered recurrent intermittent headache. The resection for the recurrent tumor was performed. Postoperative pathology confirmed the recurrent gliosarcoma. A needle biopsy was performed for the nodular on the right lung. The lung tumor pathology suggested a sarcoma structure.

Results: There was a female patient in five cases. The age range is 47 to 69 years old. The tumor recurred within a year. A combination of treatment modalities may extend survival; however, the prognosis remains poor.

Conclusion: Primary gliosarcoma with extracranial metastases is extremely rare. Some findings uncovered an unexpected spatiotemporal morphological variation in the different foci of the same malignancy.

Keywords: Brain gliosarcomas, Extracranial metastasis, Spatiotemporal morphological variation

Background

Gliosarcoma is a rare central nervous system tumor, a variant of glioblastoma. In spite of the active comprehensive treatment in clinical practice, glioma is still a kind of intracranial malignant tumor that is difficult for clinicians to deal with and has a poor prognosis. At present, surgical resection is regarded as the first choice for the treatment of glioma. However, whether postoperative adjuvant radiotherapy and chemotherapy can improve its prognosis, and which other factors may be related to the

*Correspondence: sunjianjun@bjmu.edu.cn; wfy2826@163.com

² Department of Neurosurgery, Peking University Third Hospital, Beijing, China

³ Department of Oncology, First Affiliated Hospital of Baotou Medical College, Baotou, Inner Mongolia, China

Full list of author information is available at the end of the article



prognosis, have not yet reached a consensus. In previous reports on glioma, the probability of systemic metastasis was low. We summarized 5 cases of primary gliosarcoma with widespread extracranial metastases including our case (Table 1).

Methods

- 1. A PUBMED search using the key words "gliosarcoma" and "extracranial metastases" was performed followed by a review of cited literature. We retrieved four articles (Table 1).
- 2. Our case was a 50-year-old female presented with headache, dizziness. MRI examination showed that there was a cystic solid tumor in the right temporal

© The Author(s) 2022. **Open Access** This article is licensed under a Creative Commons Attribution 4.0 International License, which permits use, sharing, adaptation, distribution and reproduction in any medium or format, as long as you give appropriate credit to the original author(s) and the source, provide a link to the Creative Commons licence, and indicate if changes were made. The images or other third party material in this article are included in the article's Creative Commons licence, unless indicated otherwise in a credit line to the material. If material is not included in the article's Creative Commons licence and your intended use is not permitted by statutory regulation or exceeds the permitted use, you will need to obtain permission directly from the copyright holder. To view a copy of this licence, visit http://creativecommons.org/licenses/by/4.0/. The Creative Commons Public Domain Dedication waiver (http://creativecommons.org/publicdomain/zero/1.0/) applies to the data made available in this article, unless otherwise stated in a credit line to the data.

Table 1	Literature review of	of primary glios	sarcoma with wi	despread	extracranial n	netastases
---------	----------------------	------------------	-----------------	----------	----------------	------------

Author, year, reference	Age Years	Sex	Clinical presentation	Management	Outcome
Min Gyu Choi et al. Brain Tumor Res Treat 2020 [1]	69	М	Headache, mild dizziness, and left-side weakness	Surgery + RT + CT	Died 9 months
Atef Ben Nsir et al. World Neurosurg 2015 [2]	57	М	Chest pain, headaches, and vomiting	Surgery $+ RT + CT$	Doing well at 1 year
Marion Rapp. Br J Neurosurg 2011 [3]	67	М	General seizures	Surgery + RT + CT	Died 12 months
Thomas L. Beaumont et al. J Neurooncol 2007 [4]	47	М	Headaches with weakness	Surgery + 125 + RT + CT	Died 19.5 months

lobe. The tumor was removed totally. She received standard- dose radiation therapy and multiple courses of temozolomide chemotherapy after the operation. Seven months after the operation, the patient suffered recurrent intermittent headache. The resection for the recurrent tumor was performed. Postoperative pathology confirmed the recurrent gliasarcoma. A needle biopsy was performed for the nodular on the right lung. The lung tumor pathology suggested a sarcoma structure. The patient died 24 months after metastasis.

Case 1

A 69-year-old male presented with a week of worsening headache, mild dizziness, and left-side weakness. The right frontal lobe tumor was totally resected. He underwent adjuvant radiotherapy with concurrent temozolomide. Approximately, 7 months after surgery, the patient complained of epigastric pains. Positron emission tomography-CT scans revealed the right lung, left pleura, liver, lymph nodes, bones, and muscles. Liver biopsy revealed typical gliomatous and sarcomatous components. The patient was therefore diagnosed with metastatic gliosarcoma who died 9 months after the diagnosis of primary gliosarcoma. The patient's initial histopathologic diagnosis was WHO grade IV, isocitrate dehydrogenase (IDH)wild type. Histopathological analysis of the brain tumor reveals high cellularity as well as cellular and nuclear anaplasia. Image of glial fibrillary acidic protein (GFAP) staining shows the gliomatous component of the tumor.

Case 2

A 57-year-old man presented with a 3-month history of chest pain, weight loss, headaches, and vomiting. The radiological work-up revealed 6×6 cm right apical pulmonary tumor and a $4 \times 3.5 \times 3.8$ cm peripherally enhancing left cerebellar mass. Cerebellar mass was removed. The microscopic features and the immunohistochemical profile confirmed the diagnosis of gliosarcoma. The thoracic lesion was removed subsequently. Pathology confirmed it was an extracranial metastasis from the cerebellar gliosarcoma. Adjuvant radiation and chemotherapy were then administered. No clinical or radiographic evidence of recurrence was observed during 1 year of follow-up monitoring. The tumor displayed a biphasic pattern with areas of gliomatous and sarcomatous differentiation. The gliomatous component consisted of atypical glial cells with pleomorphic nuclei and frequent mitotic figures. The tumor predominantly consisted of spindle cell proliferation forming sarcomatous areas with intersecting fascicular or storiform patterns similar to fibrosarcoma. The gliomatous component showed immunoreactivity for glial fibrillary acid protein (GFAP), in contrast with the lack of immunoreactivity for glial fibrillary acid protein in the sarcomatous component.

Case 3

A 67-year-old male patient presented with general seizures. MRI demonstrated a left temporo-occipital cystic, contrast-enhancing tumor. A left posterotemporal craniotomy with fluorescence-guided resection was performed. Histological investigation revealed a gliosarcoma. Three weeks following surgery, radiotherapy and concomitant chemotherapy with temozolomide were initiated. Immunohistochemistry revealed expression of glial fibrillary acidic protein (GFAP) and MAP2. Immunoreactivity for vimentin and protein S100 as well as nuclear positivity for the p53 tumor suppressor protein was detected in both the glial and the chondrosarcomatous tumor areas. Biopsy specimens in lung metastasis revealed small fragments of acellular tumor with partial chondrosarcomatous differentiation. Immunohistochemical investigation showed focal expression of MAP2 in tumor cells. Both MAP2-positive glial cells and chondrosarcomatous cells demonstrated immunopositivity for protein S100 as well as nuclear p53 accumulation.

Case 4

A 47-year-old male presented progressively worsening headaches with weakness and numbness of the left extremities culminating in a fall. Postmortem histologic examination revealed widespread infiltrating gliosarcoma. The general postmortem examination demonstrated numerous nodules of metastatic sarcoma involving the scalp adjacent to the craniotomy site, the lip mucosa, chest wall, pleura, lungs, pericardium, myocardium, peritoneum, diaphragm, liver, pancreas, gastric mucosa, spleen, thyroid gland, and kidney. Tumor emboli were abundant, particularly in the spleen, liver, kidney, and lung. The glial component showed strong immunoreactivity to glial fibrillary acidic protein (GFAP) and S-100. The sarcomatous component was unstained with GFAP or S-100 but showed immunoreactivity to vimentin.

Case 5

A 50-year-old female presented with headache, dizziness without incentives in May 2018, these symptoms could be alleviated by rest. The patient felt her symptoms worsened 1 week ago, and her headache was not significantly relieved after rest. He went to a hospital for a head MRI examination and showed that there was a cystic solid tumor in the right temporal lobe, which was considered to be highly malignant. There was no abnormality in the specialist physical examination (Figs. 1 and 2). The right temporal tumor was removed totally under general anesthesia on June 4, 2018. The process of operation was smooth, and no obvious residual symptoms were seen.

In January 2019, the patient suffered recurrent intermittent headache without obvious cause, accompanied by slight dizziness, which could be relieved after rest. There was no abnormality in the sensory and movement of the limbs, without severe disturbance of consciousness. After being infused with mannitol and hormone in the local hospital, her symptoms resolved. A re-examination of the brain MRI showed that recurrent tumor with the abnormal enhancement in the right temporal lobe is progressing more than before (Figs. 3 and 4).

The resection for the recurrent tumor was performed under general anesthesia in January 9, 2019. Postoperative pathology confirmed the recurrent gliosarcoma (Fig. 5). Whole body PET-CT was performed on January 15, 2019. The residual gliosarcoma was shown adjacent to the sublaminar hypermetabolism and intracranial multiple metabolically active lesions shown on the right occipital and frontal. Multiple nodular lesions involved in both lungs, in the left posterior part of the pericardium, and in lymph nodes of right hilar; all of the above lesions were considered as metastatic gliosarcoma (Fig. 6).

Multiple and active proliferating nodulars were confirmed by chest CT scans on January 25, 2019. A needle biopsy was performed for the nodular on the right lung. The lung tumor pathology suggested a sarcoma structure. The two tumor tissues were compared with genetic testing. The histomorphology and gene phenotype were consistent, indicating that the recurrent gliosarcoma and

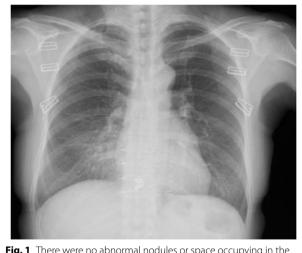

Fig. 1 There were no abnormal nodules or space occupying in the lungs on the chest X-ray before first operation

lung sarcoma were of the same source (Tables 2, 3, 4 and 5). Brain gliosarcoma may be directly spread to the lungs and then blood metastases to the whole body, but not spread by cerebrospinal fluid. However, in the process of parasitism and survival of brain glioma sarcoma cells in lung tissues, the glial components are eliminated due to the accommodation for surrounding living environment. After the second operation, brain MRI scan was checked again. The residual and metastasized frontal and occipital gliosarcomas grew and proliferated rapidly again (Fig. 7).

The pathological result of the original brain tumor showed malignant tumor, but gliosarcoma needed to be confirmed. Immunohistochemical result indicated Tp53 mutation. GFAP staining was positive. Ki-67 staining was 40% positive, which were in accordance with glioma.

The pathological result of the recurrent right temporal tumor showed gliosarcoma, WHO grade V. Morphology showed many spindle-shaped tumor cells, some with epithelioid cells and some with distinctly heteromorphic. The giant gliosarcoma cells were consistent with obvious necrosis.

The biopsy tissues of lung neoplasm were malignant tumor cells, with most of the spindle, part of epithelioid. Morphology was the same with the recurrent gliosarcoma, considering possibility of metastatic tumor from brain gliosarcoma. Immunohistochemical result indicated that Tp53 was mutation, and Ki-67 was 40% positive, but GFAP was negative. The glial components are eliminated due to the accommodation for surrounding living environment.

The two tumor tissues were compared through genetic testing, and the histomorphology and gene phenotype were consistent, indicating that the recurring brain

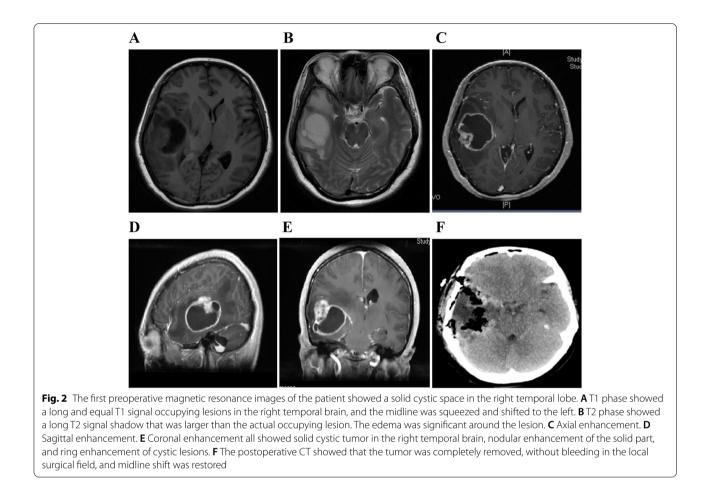

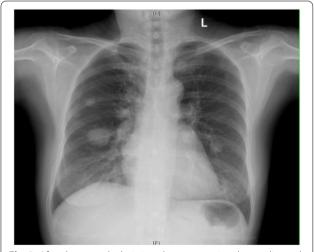

Fig. 3 After the second admission, the preoperative chest radiograph showed nodular space in the right lung

glioma and lung sarcoma were of the same source. This patient had short-term recurrence and distant metastasis after operation, which was consistent with the results of genetic analysis. This patient had a negative BRAF V600E, indicating that he could not benefit from BRAF inhibitors; a negative MGMT methylation indicated that the patient had a poor prognosis and could not benefit from temozolomide chemotherapy: IDH1, IDH2 negative, and 1P/19q heterozygous deletion negative, indicating a bad prognosis and insensitivity to radiotherapy and chemotherapy; and TERT mutation-positive, analyzed in the IDH wild-type subgroup, patients prognosis is worse.

Discussion

Gliosarcoma accounts for 0.48% of all intracranial tumors and 2–8% of glioblastomas [5]. It occurs between 50 and 60 years old, and the ratio of male to female is $1.4 \sim 1.8:1$ [6, 7]. The most common locations are temporal lobe, frontal lobe, parietal lobe, and occipital lobe [8]. The clinical features depend on the location of tumor and are similar to glioblastoma. The most common symptoms

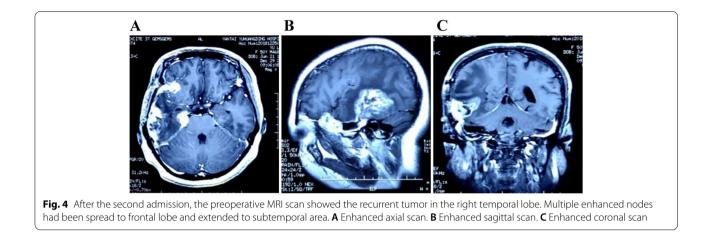

are headache, vomiting, epilepsy, hemiplegia, cognitive decline, and other symptoms related to increased intracranial pressure [6].

Imaging may appear as a central necrotic area like glioblastoma or with uniform enhancement and sharp edges like meningiomas. Histologically, two different cell populations can be identified; one is composed of astrocytes that meet the criteria for glioblastoma, and the other is composed of spindle cells of the sarcoma [9]. Malignant gliomas rarely metastasize to extracranial sites. As we all know, the metastatic ability of gliosarcoma is very strong, and its incidence rate can reach 11%, which is much higher than that of glioblastoma (0.2–1.2%) [10]. Metastasis may be related to the location of the temporal lobe, close to the dura mater and venous sinuses [11]. Dural infiltration and extracranial metastasis are more common in glioblastoma. The main sites of metastasis are lungs, liver, and lymph nodes [10]. Other reported sites are the spleen, adrenal glands, kidneys, oral mucosa, skin, bone marrow, skull, ribs, and spine. In young men who have received adjuvant radiotherapy, extracranial transfer is more common, which is related to a poor prognosis. Distant metastasis is mostly related to the recurrence of glioma. Beaumont et al. [12] reported a case of gliosarcoma with multiple extracranial metastases, and an intravascular tumor embolus was found on autopsy, which is consistent with a greater tendency to spread blood.

Recent theories believe that the monoclonal origin of glioblastoma and sarcoma components is formed by malignant glioma mesenchymal differentiation, which explains why there is no significant difference in clinical outcomes between glioblastoma and gliosarcoma [7]. Although there is no systematic epidemiological data to support this hypothesis, studies have shown that gliosarcoma is more likely to spread outside the skull compared with typical glioblastoma.

Gliosarcoma has been reported to have a higher rate of systemic metastasis than expected [13]. It differs from

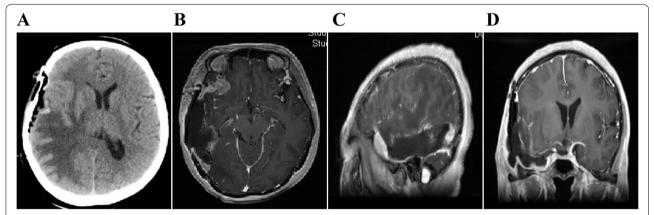

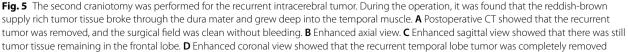

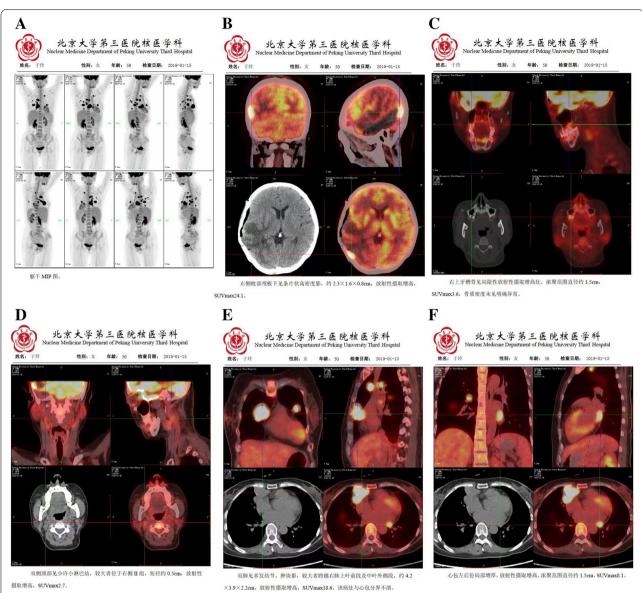

Fig. 6 The recurrent gliosarcoma in the right temporal lobe, a whole body PET-CT was performed. A Multiple lesions dissemination and metastasis throughout the body. B Adjacent to the right temporal sublaminar residual lesions, multiple dissemination lesions were showed under the right occipital and frontal skull. C Suspicious metastatic lesions in the right mandible. D Suspicious metastatic lesions in the axis vertebral body. E Multiple metastatic nodular lesions in both lungs (subsequent pulmonary nodule biopsy was confirmed to be possible spread of gliosarcoma). F Involving the pericardium

Operation time	Pathology	Immunohistochemistry
04 June 2018	(Intracranial space). Malignant tumors, except for gliosarcoma	ATRX (+), P53 (mutant), IDH1R132H (-), Ki-67 (40% +), Oligo-2 (+), GFAP (+)
19 Jan. 2019	(Right temporal lobe mass). Glioblastoma, WHO grade V, most of the tumor cells are spindle-shaped, some are epithelioid, some are obviously atypia, and there are tumor giant cells with obvious necrosis. Combined with the medical history, it is consistent with the recurrence of gliosarcoma	GFAP(+), ATRX(+), SMA(+), EMA(+), P53(mutation), IDHR132H(-), S-10(+)C KI-67(20%-30%)

Table 2 Pathological results and immunohistochemistry analysis of two operation

ysis
nal
Уa
mistry anal
E
÷
sto
iho
nn
ШШ
⊒. q
' and i
SSY
io
<u>e</u>
np
С Ц
¹ lung nodule biopsy and immunohiste
off
ts o
ssul
Re
e S
q
Ë

Lung puncture time Pathology	Pathology	Immunohistochemistry
25 Jan. 2019	(Lung mass and soft tissue). Malignant tumors can be seen in the puncture tis- sues submitted for examination. Most of the tumor cells are fusiform, and some are epithelioid. Considering the history of the disease, the possibility of metastatic tumors is high. Pulmonary sarcomatoid carcinoma is not excluded. Supplementary diagnosis: Note: This p (lung tumor soft tissue 1) (lung tumor soft tissue 2) malignant tumors can be seen in the submitted puncture tissue. Most of the tumor cells are fusiform, and some are p53 germlin carcinosarcoma	 Lung mass and soft tissue). Malignant tumors can be seen in the puncture tis- ues submitted for examination. Most of the tumor cells are fusiform, and some are pithelioid. Considering the history of the disease, the possibility of metastatic tumors is high. Pulmonary sarcomatoid carcinoma is not excluded. Supplementary diagnosis: CK mixed (individually weak+), P40 (–), TTF-1 (minority +), Ki-67 (40% +), Wmentin (+). CK7 (minority +), Napsin A (–), GFAP (–), ATRX(+), P53 (mutant), S-100 (–) WT-1 (–). Shigh. Pulmonary sarcomatoid carcinoma is not excluded. Supplementary diagnosis: Note: This patient has a history of intracranial glioma, but there is no typical component lung tumor soft tissue 1) (lung tumor soft tissue. Sone of the tumor cells are fusiform, and some are pithelioid. Combined with the results of immunohistochemistry, they tend to be arcinosarcoma

Result	Gene								
Wild type	IDH1 R132 point muta- tion	IDH2 R172 point muta- tion	H3F3A K27M point mutation	HIST1H3B K27M point mutation	BRAF V600E point mutation				
Mutant	FERT C228T/C250T point mutation, C228T mutant								
No joint deletion	1p/19q combined deleti	p/19q combined deletion							
Negative	MGMT promoter methyla	ation							

Table 4 Accurate gene detection report of recurrent gliomas (21 Jan. 2019)

 Table 5
 19 gene detection of precise drugs for lung metastases (11 Jan. 2019)

Result	Gene								
Negative	AKT1	ALK	ARAF	BRAF	DDR2	EGFR	ERBB2(HER2)	FGFR1	FGFR3
	KRAS	MAP2K1	MET	NRAS	NTRK1	NTRK3	PIK3CA	ROS1	RET
Positive	PTEN								

primary IDH wild-type glioblastoma by a slightly higher PTEN mutation rate and infrequent EGFR alterations [14]. Maria-Magdalena Georgescu et al. [15] reported a unique, complex case of recurrent glioblastoma with multifocality, multicentricity, and extraneural lung metastasis and noted two opposite genetic evolution patterns in the intraneural and extra-neural compartments. The majority of the viable tumor from the first resection exhibited the biphasic morphological and staining pattern of gliosarcoma, with mutually exclusive GFAP-positive glial and reticulin-positive sarcomatous areas.

The lung biopsy showed a heterogeneous tumor with diffuse GFAP expression, which exhibited areas of pleomorphic cells embedded in a myxoid extracellular matrix showing brisk mitotic activity and areas of fibroblastic-like cells with lower mitotic activity. Importantly, it showed a striking accumulation of mutations in the lung metastasis, leading to significantly increased TMB and strong activation of the PI3K/PTEN/AKT and p53 pathways, with critical pathogenic and therapeutic implications. These findings uncovered an unexpected spatiotemporal morphological variation in the different foci of the same malignancy.

Accumulation of a distinct mutation in TP53 has been previously reported in a metastatic glioblastoma case [16]. Sung-Yup Cho1 [17] found that TP53 mutations make it easier for cells to differentiate through tumor epithelial-mesenchymal cell-like processes. In addition, TP53 mutations played a vital role in the development of gliosarcoma through mesenchymal differentiation; our data suggests that TP53 mutations were also related with the resistance of treatment.

MET overexpression in the primary gliosarcoma and the lung metastasis may be responsible for the fibroblast-like morphology of these tumors and possibly the metastatic potential, as c-MET is a receptor tyrosine

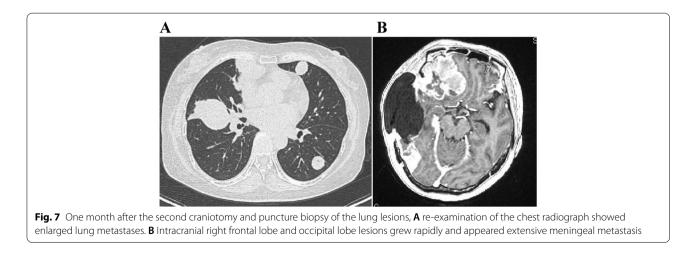

kinase involved in epithelial to mesenchymal transition, invasion, and metastasis [18]. Both MET and VEGFA are hypoxia-regulated genes through the activation of HIF-1 α [19, 20]. These tumors were extensively necrotic, most likely mounting a strong anti-hypoxic response. The supratentorial recurrences adopted an epithelial morphology, and unknown environmental cues may have stimulated a reverse cellular mesenchymal to epithelial transition response.

Epidural malignant glioma metastasis is most common in patients whose iatrogenic surgery may touch extracerebral structures. Surgical removal of insufficient tumor borders, iatrogenic tumor rupture, and its spread through the surgical area, or implantation of tumor cells into remote areas through the use of contaminated surgical tools are considered to be the main causes of local and regional recurrence. The use of contaminated surgical tools to transplant highly malignant tumor cells was reported to be 87%. Animal experiments had shown that the number can rise up to 100% in malignant melanoma.

Therapeutic methods of gliosarcoma include tumor resection, postoperative radiotherapy, and chemotherapy [7]. According to reports, the median survival time of gliosarcoma is 9 months, but there are some changes [21]. The median survival time of patients diagnosed before the age of 50 is 15 months, while that after the age of 50 is 7 months. Radical resection can prolong survival for 7–11 months, while some simple biopsy is only 4 months. Radiation therapy improves survival from 4 to 10 months. The role of chemotherapy is still uncertain, but there are a few encouraging case reported.

Surgery is the first line of treatment for malignant glioma. Once there is metastasis, the ideal treatment is still unclear; regular chemotherapy does not seem benefit. At present, there is no standard treatment for the treatment of intracranial and extracranial metastases, and they are currently palliative. Although the mechanism of intracranial and extracranial metastases is still unclear, iatrogenic spread through surgery may be the main cause [22, 23]. Gliosarcoma forms metastases along the nerve transmission path or implants into the peritoneum through ventricular-peritoneal shunt [24-26]. In addition, radiotherapy can induce the transformation of glioblastoma to sarcomatoid metaplasia, which in turn forms the ability to penetrate the blood vessel wall [27]. Our reported case has a history of two craniotomy. Local radiotherapy and systemic chemotherapy were performed after surgery.

Conclusion

In short, temporal glioma can spread to the lungs and other parts of the body outside the skull. The mechanism is not yet clear. It may be directly spread to the lungs and then blood metastases to the whole body, not necessarily spread by cerebrospinal fluid result. However, in the process of parasitism and survival of brain glioma sarcoma cells in lung tissues, the glial components are eliminated due to the needs of the living environment.

Acknowledgements

Not applicable

Authors' contributions

JS: substantial contributions to the conception or design of the work or the acquisition, analysis, or interpretation of the data for the work. FW: drafting the work or revising it critically for important intellectual content and final approval. ML and JY read and approved the final manuscript. XC provided pathological data. The authors read and approved the final manuscript.

Funding

Not applicable.

Availability of data and materials

Please contact the authors for data requests.

Declarations

Ethics approval and consent to participate Not applicable.

not applicable.

Consent for publication

Not applicable.

Competing interests

The authors declare that they have no competing interests.

Author details

¹Medical Imaging Department, Third Affiliated Hospital of Baotou Medical College, Baotou, Inner Mongolia, China. ²Department of Neurosurgery, Peking University Third Hospital, Beijing, China. ³Department of Oncology, First Affiliated Hospital of Baotou Medical College, Baotou, Inner Mongolia, China. ⁴Department of Pathology, Peking University Third Hospital, Beijing, China.

Received: 12 July 2021 Accepted: 8 June 2022 Published online: 05 August 2022

References

- Choi MG, Lee JH, Lee MS, et al. Primary gliosarcoma with extracranial metastasis. Brain Tumor Res Treat. 2020;8(1):53–6.
- Ben Nsir A, Thai QA, Kassar AZ, et al. Primary cerebellar gliosarcoma with extracranial metastases: an orphan differential diagnosis. World Neurosurg. 2015;84(6):2076.e13–7.
- Rapp M, Felsberg J, Sorg RV, et al. Case report: extracranial metastasis from gliosarcoma–the influence of immune system. Br J Neurosurg. 2011;25(2):286–8.
- Beaumont TL, Kupsky WJ, Barger GR, Sloan AE. Gliosarcoma with multiple extracranial metastases: case report and review of the literature. J Neuro-Oncol. 2007;83:39–46.
- Guney Y, Hiçsönmez A, Yilmaz S, et al. Gliosarcoma: a study of four cases. Rare Tumors. 2010;2:e37.
- Biswas A, Kumar N, Kumar P, et al. Primary gliosarcoma-clinical experience from a Regional Cancer Centre in North India. Br J Neurosurg. 2011;25:723–9.
- Han SJ, Yang I, Tihan T, et al. Primary gliosarcoma: key clinical and pathologic distinctions from glioblastoma with implications as a unique oncologic entity. J Neurooncol. 2010;96:313–20.
- Moiyadi A, Sridhar E, Jalali R. Intraventricular gliosarcoma: unusual location of anuncommon tumor. J Neurooncol. 2010;96:291–4.
- 9. Pakos EE, Goussia AC, Zina VP, et al. Multi-focal gliosarcoma: a case report and review of the literature. J Neurooncol. 2005;74:301–4.

- Dawar R, Fabiano AJ, Qiu J, et al. Secondary gliosarcoma with extracranial metastases: a report and review of the literature. Clin Neurol Neurosurg. 2013;115:375–80.
- 11. Demirci S, Akalin T, Islekel S, et al. Multiple spinal metastases of cranial gliosarcoma: a case report and review of the literature. J Neurooncol. 2008;88:199–204.
- Beaumont TL, Kupsky WJ, Barger GR, et al. Gliosarcoma with multiple extracranial metastases: case report and review of the literature. J Neurooncol. 2007;83(1):39–46.
- Lun M, Lok E, Gautam S, Wu E, Wong ET. The natural history of extracranial metastasis from glioblastoma multiforme. J Neuro-Oncol. 2011;105:261–73.
- 14. Reis RM, Konu-Lebleblicioglu D, Lopes JM, Kleihues P, Ohgaki H. Genetic profile of gliosarcomas. Am J Pathol. 2000;156:425–32.
- Georgescu MM, Olar A. Genetic and histologic spatiotemporal evolution of recurrent, multifocal, multicentric and metastatic glioblastoma. Georgescu and Olar Acta Neuropathol Commun. 2020;8(1):10.
- Park CC, Hartmann C, Folkerth R, Loeffler JS, Wen PY, Fine HA, et al. Systemic metastasis in glioblastoma may represent the emergence of neoplastic subclones. J Neuropathol Exp Neurol. 2000;59:1044–50.
- Cho SY, Park C, Na D, et al. High prevalence of TP53 mutations is associated with poor survival and an EMT signature in gliosarcoma patients. Exp Mole Med. 2017;49(4):e317.
- Owusu BY, Galemmo R, Janetka J, Klampfer L. Hepatocyte growthfactor, a key tumor-promoting factor in the tumor microenvironment. Cancers (Basel). 2017;9:35.
- Eckerich C, Zapf S, Fillbrandt R, Loges S, Westphal M, Lamszus K. Hypoxia can induce c-Met expression in glioma cells and enhance SF/HGFinduced cell migration. Int J Cancer. 2007;121:276–83.
- Pennacchietti S, Michieli P, Galluzzo M, Mazzone M, Giordano S, Comoglio PM. Hypoxia promotes invasive growth by transcriptional activation of the met protooncogene. Cancer Cell. 2003;3:347–61.
- Kozac KR, Mahadevan A, Moody JS. Adult gliosarcoma: epidemiology, natural history and factors associated with outcome. Neuro Oncol. 2009;11:183–91.
- Frank S, Kuhn SA, Brodhun M, Mueller U, Romeike B, Kosmehl H, et al. Metastatic glioblastoma cells use common pathways via blood and lymphatic vessels. Neurol Neurochir Pol. 2009;43:183–90.
- Ueda S, Mineta T, Suzuyama K, Furuta M, Shiraishi T, Tabuchi K. Biologic characterization of a secondary glioblastoma with extracranial progression and systemic metastasis. Neuro Oncol. 2003;5(1):14–8.
- Kim JE, Kim CY, Kim DG, Jung HW. Implantation metastasis along the stereotactic biopsy tract in anaplastic astrocytoma: a case report. J Neuro-Oncol. 2003;61:215–8.
- Narayan A, Jallo G, Huisman TA. Extracranial, peritoneal seeding of primary malignant brain tumors through ventriculo-peritoneal shunts in children: case report and review of the literature. Neuroradiol J. 2015;28:536–9.
- Barajas RF Jr, Phelps A, Foster HC, Courtier J, Buelow BD, Gupta N, et al. Metastatic diffuse intrinsic pontine glioma to the peritoneal cavity viaventriculoperitoneal shunt: case report and literature review. J Neurol Surg Rep. 2015;76:91–6.
- 27. Steinmetz MP, Barnett GH, Kim BS, Chidel MA, Suh JH. Metastatic seeding of the stereotactic biopsy tract in glioblastoma multiforme: case report and review of the literature. J Neuro-Oncol. 2001;55:167–71.

Ready to submit your research? Choose BMC and benefit from:

- fast, convenient online submission
- thorough peer review by experienced researchers in your field
- rapid publication on acceptance
- support for research data, including large and complex data types
- gold Open Access which fosters wider collaboration and increased citations
- maximum visibility for your research: over 100M website views per year

At BMC, research is always in progress.

Learn more biomedcentral.com/submissions

