## **CASE REPORT**

**Open Access** 



# Metachronous skeletal muscle metastasis without any other organ metastases after curative gastrectomy: a case report

Naoki Kamitani<sup>1,2\*</sup>, Akihiko Watanabe<sup>1</sup>, Yuki Kirihataya<sup>1</sup> and Saiho Ko<sup>1</sup>

## Abstract

**Background:** Skeletal muscle metastasis from gastric cancer is extremely rare and often accompanied with synchronous metastasis to any other organs. We herein report a case of rapidly developing multiple skeletal metastases from gastric cancer without any other organ metastases.

**Case presentation:** A 47-year-old man underwent distal gastrectomy for advanced gastric cancer. Pathological diagnosis was poorly differentiated adenocarcinoma, T2N1M0, Stage IIA. The patient presented with a history of left dorsal tenderness 12 months after the operation. A computed tomography (CT) revealed a solid mass in the left latissimus dorsi muscle. Pathological examination of the ultrasound guided needle biopsy specimen revealed poorly differentiated adenocarcinoma similar to the previously resected gastric cancer, and the tumor was diagnosed as metastasis of gastric cancer. Thereafter, the systemic chemotherapy was administrated. However, the metastases were extended to the paraspinal muscle and quadriceps, and the patient died 7 months after the recurrence.

**Conclusions:** The prognosis of patients with skeletal muscle metastasis may be extremely poor, even in patients without any other organ metastases. The development of further chemotherapeutic agents and regimens is therefore needed.

Keywords: Gastric cancer, Skeletal muscle metastasis, Chemotherapy

### Background

Surgery is the mainstay of treatment for gastric cancer. However, an appreciable proportion of patients with advanced gastric cancer develop recurrence, even after curative resection. The common sites of recurrence and metastasis were lymph nodes, peritoneum, and liver [1]. On the other hand, skeletal muscle metastasis from gastric cancer is extremely rare, and prognosis of patients with such metastasis has been reported to be very poor [1]. We herein report a case of rapidly developing multiple skeletal metastases from gastric cancer without any other organ metastases.

### **Case presentation**

A 47-year-old man underwent distal gastrectomy with D2 lymph node resection for gastric cancer. Resected specimen disclosed a circumferential type 3 tumor at the

\* Correspondence: nkamitani@gmail.com

<sup>1</sup>Department of Surgery, Nara Prefectural General Medical Center, 1-30-1 Hiramatsu, Narashi, Nara 631-0846, Japan

<sup>&</sup>lt;sup>2</sup>Department of Surgery, Nara Medical University, 840 Shijocho, Kashiharashi, Nara 634-8522, Japan





© The Author(s). 2018 **Open Access** This article is distributed under the terms of the Creative Commons Attribution 4.0 International License (http://creativecommons.org/licenses/by/4.0/), which permits unrestricted use, distribution, and reproduction in any medium, provided you give appropriate credit to the original author(s) and the source, provide a link to the Creative Commons license, and indicate if changes were made.

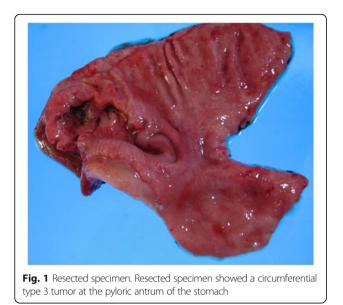

cisplatin, two courses of S-1 and docetaxel, and one course of S-1 and CPT-11. However, all of chemotherapeutic regimens were not effective, and the metastases were extended to the paraspinal muscle and quadriceps 6 months after the recurrence (Fig. 4a and b). The patient died 7 months after the recurrence. Autopsy was not performed. The pain from muscle metastasis was under control with oral non-steroidal anti-inflammatory drugs, oral oxycodone and/or transdermal fentanyl.

The liver, peritoneum, and lymph nodes are common metastatic sites for gastric cancer. The muscle is well vascularized, and hematogenous metastasis is therefore expected to occur in muscular tissue; however, it has been reported that skeletal muscle metastasis rarely occurs in gastric cancer patients, with the incidence rate of 0.03-0.16% [2–4]. Although the reason for the rarity

of skeletal muscle metastasis is unclear, the following reasons have been suggested: (1) the prevention of settlement of tumor cells by the inconstant blood flow and changing tissue pressure due to muscular contractions, (2) the inhibition of tumor cell proliferation by lactic acid, and (3) lower PH values in the muscle [5]. Skeletal muscle metastasis is generally associated with widespread metastatic disease, and often accompanied with synchronous metastasis to any other organs [5]. Skeletal muscle metastasis without any other organ metastases is therefore extremely rare. The present case had normal level of exercise, and the reason why muscle metastasis without any other organ metastases occurred in the present case remains uncertain.

It is sometimes difficult to distinguish muscle metastasis from primary soft tissue sarcoma accurately. Needle or open biopsy is usually performed to confirm a diagnosis. The imaging modalities, such as CT, MRI, ultrasonography, and gallium scintigraphy, have been employed to make a diagnosis. MRI has been reported to be the most useful not only for differential diagnosis but also for delineating the extent of the involved muscle, because of its high contrast to the surrounding muscle and its wider observational capability via multiple sections [1]. Muscle metastasis typically shows low- to iso-signal intensity on T1 weighted images and high-signal intensity on T2 weighted images compared with surrounding muscle. However, primary soft tissue sarcoma can show the similar findings. Contrast-enhanced MRI reveals extensive peritumoral enhancement and lobulation associated with central necrosis in muscle metastasis. These findings seem to be useful to distinguish between muscle metastasis and primary soft tissue sarcoma [1]. However, the histological examination should be performed to make the definitive diagnosis of muscle metastasis. In our case, the ring-enhanced peritumoral area on MRI suggested the

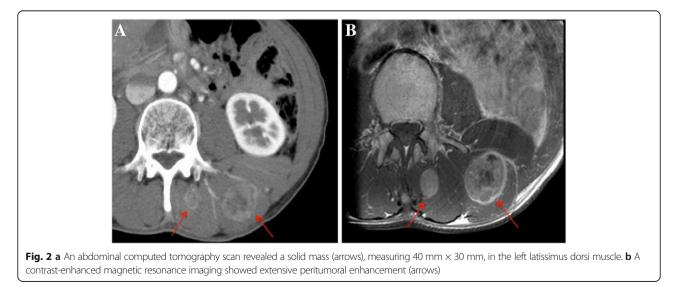

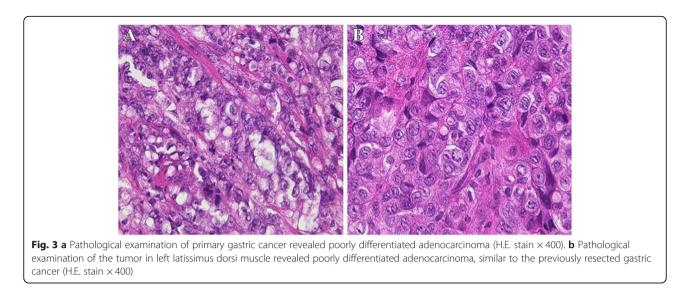

skeletal muscle metastasis, and the definitive diagnosis was able to be achieved by the needle biopsy. Immunohistochemical examination is useful for the definitive diagnosis, although data on immunohistochemical staining is unavailable in our case. In general, gastric cancer cell shows positive staining for cytokeratin 7 [5], and desmin and muscle specific actin are positive in primary soft tissue sarcoma [6].

We reviewed the reported cases of skeletal muscle metastasis from gastric cancer. To search the literature, we used key words of "gastric cancer (or carcinoma)" and "muscle (or musclar) metastasis (or metastases)", and found five cases that had metachronous skeletal muscle metastasis without any other organ metastases after curative gastrectomy (Table 1) [2, 7–10]. In detail, all cases were male, and median age was 60.5 years (range 47–75 years). Median duration between gastrectomy and muscle metastasis was 14 months (range 7–60 months). Four cases had multiple muscle metastases, and the remaining two cases had solitary metastasis. The histologic type was described in four cases, and all of these four cases had undifferentiated adenocarcinoma. The stage of gastric cancer was described in four cases, including three cases of stage IIA and one case of stage IB. These findings suggest that skeletal muscle metastasis without any other organ metastases tend to occur in patients with relatively early stage disease and undifferentiated adenocarcinoma.

Among the six reported cases, surgical excision was performed in only one case with solitary muscle metastasis (Table 2). Surgical excision was reported to relieve the pain due to the muscle metastasis [5]. Radiotherapy may also be effective in relieving pain and reduction in the size of metastatic lesions [5]. Chemotherapy is considered as the standard treatment for the muscle metastasis of gastric cancer. Four cases, including the present case, underwent chemotherapy. These included doxorubicin, a combination chemotherapy of 5-fluorouracil, leucovorin,

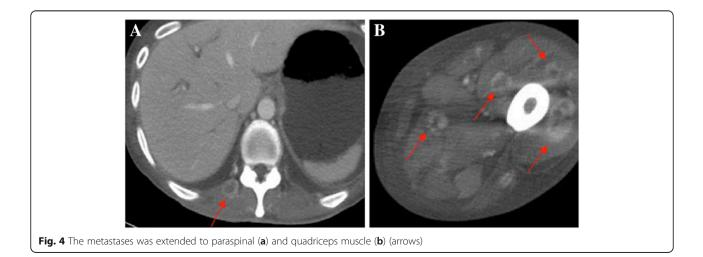

Case	Year	Author	Age (years)	Sex	Time after the operation (months)	Histologic type	Stage	No. of metastasis
1	1993	Sudo	61	М	60	Adenocarcinoma	N/A	Solitary
2	1996	Amano	57	М	7	Adenocarcinoma	N/A	Multiple
3	1997	Ghanekar	75	М	15	por	IIA (T2N1M0)	Solitary
4	2006	Beşe	60	М	13	sig	IIA (T3N0M0)	Multiple
5	2015	Koga	71	М	36	por	IB (T2N0M0)	Multiple
6	2018	Ours	47	М	12	por	IIA (T2N1M0)	Multiple

Table 1 Review of the six reported cases of metachronous skeletal muscle metastasis after curative gastrectomy

M male, por poorly differentiated adenocarcinoma, sig signet ring cell carcinoma, N/A not available

and cisplatin, a combination chemotherapy of S-1 and cisplatin, chemotherapy plus trastuzumab. A phase III trial demonstrated that the overall survival was better in patients with advanced gastric cancer treated with S-1 and cisplatin than with S-1 alone [11]. Based on the results of this trial, the Japanese gastric cancer treatment guidelines recommend a combination of S-1 and cisplatin as the first-line chemotherapy for recurrent gastric cancer [12]. In the present case, the pain had been manageable with an oral analgesic. Therefore, we firstly performed a combination chemotherapy of S-1 and cisplatin, and the present case was the only case that underwent S-1-based chemotherapy among the reported cases.

The prognosis of patients with skeletal muscle metastasis was reported to be extremely poor. Among the reported cases, four cases had died, with a median survival time of 12.5 months (range 6–18 months). Only one case, which underwent chemoradiotherapy for multiple skeletal metastases, remained alive at 24 months after recurrence [2]. The metastasis to skeletal muscle seems to be a sign of systemic hematogenous metastasis and the terminal stage in the progress of gastric carcinoma [1]. Although the present case underwent a S-1-based chemotherapy, including S-1 and cisplatin, S-1 and docetaxcel, and S-1 and CPT-11, all of these regimens were not effective, and the patient died 7 months after the recurrence. More recently, some studies suggest that S-1-containing chemotherapy is

**Table 2** Treatment and outcomes of the six reported cases of metachronous skeletal muscle metastasis after curative gastrectomy

5	,		
Case	Treatment	Chemotherapeutic regimen	Prognosis (months)
1	CRT	Doxorubicin	Dead (6)
2	N/A	-	Dead (N/A)
3	Surgery	-	N/A
4	CRT	5-FU + leucovorin + cisplatin	Alive (24)
5	Chemotherapy	Chemotherapy + trastuzumab	Dead (18)
6	Chemotherapy	S-1 + cisplatin	Dead (7)

CRT chemoradiotherapy, N/A not available, 5-FU 5-fluorouracil

ineffective in patients who showed S-1 adjuvant failure [13]. In addition, no benefit of adding S-1 beyond progression has been shown in a recent study. On the other hand, several molecularly targeted drugs such as trastuzumab, ramucirumab, and nivolumab have been developed, and the efficacy of such drugs has been shown in clinical trials [14–16]. Therefore, a change of the key drug and molecularly targeted drugs are expected to prolong survival time of patients with skeletal muscle metastasis of gastric cancer.

#### Conclusions

Herein, we reported a very rare case with skeletal muscle metastasis of gastric cancer without any other organ metastases. The prognosis of patients with skeletal muscle metastasis may be extremely poor, even in patients without any other organ metastases.

#### Abbreviations

CT: Computed tomography; MRI: Magnetic resonance imaging; PET: Positron emission tomography

#### Acknowledgements

We gratefully acknowledge the work of past and present members of our division.

#### Availability of data and materials

The datasets supporting the conclusions of this article are included within the article.

#### Authors' contributions

NK carried out the literature search and review and drafted the manuscript. AW proofread the manuscript. YK and SK discussed the significance of this manuscript, checked and advised the manuscript. All authors read and approved the final manuscript.

#### Ethics approval and consent to participate

Not applicable.

#### Consent for publication

Written informed consent for publication of their clinical details and/or clinical images was obtained from the relative of the patient.

#### **Competing interests**

The authors declare that they have no competing interests.

#### **Publisher's Note**

Springer Nature remains neutral with regard to jurisdictional claims in published maps and institutional affiliations.

#### Received: 26 June 2018 Accepted: 12 August 2018 Published online: 17 August 2018

#### References

- 1. Kondo S, Onodera H, Kan S, Uchida S, Toguchida J, Imamura M.
- Intramuscular metastasis from gastric cancer. Gastric Cancer. 2002;5:107–11.
   Beşe NS, Ozgüroğlu M, Dervişoğlu S, Kanberoğlu K, Ober A. Skeletal muscle: an unusual site of distant metastasis in gastric carcinoma. Radiat Med. 2006;
- an undsaar site of distant interstasis in gastre calcinoma, hadiat week 2000, 24:150–3.
   Tuoheti Y, Okada K, Osanai T, Nishida J, Ehara S, Hashimoto M, et al. Skeltal
- muscle metastasis of carcinoma: a clinicopathological study of 12 cases. Jpn J Clin Oncol. 2004;34:210–4.
- Herring CL Jr, Harrelson JM, Scully SP. Metastatic carcinoma to skeletal muscle. A report of 15 patients. Clin Orthop Relat Res. 1998;355:272–81.
- Pergolini I, Crippa S, Santinelli A, Marmorale C. Skeletal muscle metastases as initial presentation of gastric carcinoma. Am J Case Rep. 2014;15:580–3.
- Oliveira AM, Dei TOSAP, Fletcher CD, Nascimento AG. Primary giant cell tumor of soft tissues: a study of 22 cases. Am J Surg Pathol. 2000;24:248–56.
- Sudo A, Ogihara Y, Shiokawa Y, Fujinami S, Sekiguchi S. Intramuscular metastasis of carcinoma. Clin Orthop Relat Res. 1993;296:213–7.
- Amano Y, Kumazaki T. Gastric carcinoma metastasis to calf muscles: MR findings. Radiat Med. 1996;14:35–6.
- Ghanekar A, Himal HS. Carcinoma of the stomach: an unusual pattern of metastasis. Can J Surg. 1997;40:392.
- Koga Y, Baba Y, Harada K, Kosumi K, Shigaki H, Kurashige J, et al. Multiple skeletal muscle metastases from poorly differentiated gastric adenocarcinoma. Surg Case Rep. 2015;1:105.
- Koizumi W, Narahara H, Hara T, Takagane A, Akiya T, Takagi M, et al. S-1 plus cisplatin versus S-1 alone for first-line treatment of advanced gastric cancer (SPIRITS trial): a phase III trial. Lancet Oncol. 2008;9:215–21.
- 12. Japanese Gastric Cancer Association. Japanese gastric cancer treatment guidelines 2010 (ver. 3). Gastric Cancer. 2011;14:113–23.
- Shitara K, Muro K, Ura T, Takahari D, Yokota T, Sawaki A, et al. Chemotherapy for gastric cancer that recurs after adjuvant chemotherapy with S-1. Jpn J Clin Oncol. 2008;38:786–9.
- Bang YJ, Van Cutsem E, Feyereislova A, Chung HC, Shen L, Sawaki A, et al. Trastuzumab in combination with chemotherapy versus chemotherapy alone for treatment of HER2-positive advanced gastric or gastrooesophageal junction cancer (ToGA): a phase 3, open-label, randomised controlled trial. Lancet. 2010;376:687–97.
- Wilke H, Muro K, Van Cutsem E, Oh SC, Bodoky G, Shimada Y, et al. Ramucirumab plus paclitaxel versus placebo plus paclitaxel in patients with previously treated advanced gastric cancer or gastro-oesophageal junction adenocarcinoma (RAINBOW): a double-blind, randomised phase 3 trial. Lancet Oncol. 2014;15:1224–35.
- Kang YK, Boku N, Satoh T, Ryu MH, Chao Y, Kato K, et al. Nivolumab in patients with advanced gastric or gastro-oesophageal junction cancer refractory to, or intolerant of, at least two previous chemotherapy regimens (ONO-4538-12, ATTRACTION-2): a randomised, double-blind, placebocontrolled, phase 3 trial. Lancet. 2017;390:2461–71.

## Submit your manuscript to a SpringerOpen<sup>®</sup> journal and benefit from:

- Convenient online submission
- ► Rigorous peer review
- Open access: articles freely available online
- ► High visibility within the field
- Retaining the copyright to your article

Submit your next manuscript at 
springeropen.com