

RESEARCH

Open Access

Spontaneous white matter damage, cognitive decline and neuroinflammation in middle-aged hypertensive rats: an animal model of early-stage cerebral small vessel disease

Daniel Kaiser¹, Gesa Weise^{1,2,6*}, Karoline Müller¹, Johanna Scheibe¹, Claudia Pösel¹, Sebastian Baasch¹, Matthias Gawlitza³, Donald Lobsien⁴, Kai Diederich⁵, Jens Minnerup⁵, Alexander Kranz^{1,6}, Johannes Boltze^{1,6} and Daniel-Christoph Wagner^{1,6}

Abstract

Introduction: Cerebral small vessel disease (cSVD) is one of the most prevalent neurological disorders. The progressive remodeling of brain microvessels due to arterial hypertension or other vascular risk factors causes subtle, but constant cognitive decline through to manifest dementia and substantially increases the risk for stroke. Preliminary evidence suggests the contribution of the immune system to disease initiation and progression, but a more detailed understanding is impaired by the unavailability of appropriate animal models. Here, we introduce the spontaneously hypertensive rat (SHR) as a model for early onset cSVD and unveiled substantial immune changes in conjunction with brain abnormalities that resemble clinical findings.

Results: In contrast to age-matched normotensive Wistar Kyoto (WKY) rats, male SHR exhibited non-spatial memory deficits. Magnetic resonance imaging showed brain atrophy and a reduction of white matter volumes in SHR. Histological analyses confirmed white matter demyelination and unveiled a circumscribed blood brain barrier dysfunction in conjunction with micro- and macrogliosis in deep cortical regions. Flow cytometry and histological analyses further revealed substantial disparities in cerebral CD45^{high} leukocyte counts and distribution patterns between SHR and WKY. SHR showed lower counts of T cells in the choroid plexus and meningeal spaces as well as decreased interleukin-10 levels in the cerebrospinal fluid. On the other hand, both T and NK cells were significantly augmented in the SHR brain microvasculature.

Conclusions: Our results indicate that SHR share behavioral and neuropathological characteristics with human cSVD patients and further undergird the relevance of immune responses for the initiation and progression of cSVD.

Keywords: Cerebral small vessel disease, White matter disease, Spontaneously hypertensive rat, Neuroinflammation, T Cells

* Correspondence: gesa.weise@izi.fraunhofer.de

Equal contributors

¹Fraunhofer Institute for Cell Therapy and Immunology, Perlickstraße 1, 04103 Leipzig, Germany

²Department of Neurology, University of Leipzig, Leipzig, Germany

Full list of author information is available at the end of the article

Introduction

Cerebral small vessel disease (cSVD) has rapidly gained attention as a growing medical and socioeconomic burden. It is supposed to cause about one fifth of strokes worldwide [1] and more than doubles the risk for a recurrent attack [2]. Furthermore, progressive white matter damage relates to substantial cognitive decline, thus being held responsible for almost half of dementias among the elderly population [3].

Considering its enormous impact, surprisingly little is known about the pathogenesis of cSVD. Low mortality certainly contributes to this lack of knowledge as post mortem studies in patients reveal late-stage tissue alterations rather than incipient steps of the disease cascade [4]. Neuroimaging is currently the gold standard to assess cSVD, but only captures tissue changes secondary or even tertiary to the underlying pathology. Consequently, there is a demand for animal models that allow systematic investigation of the cellular and molecular basis of cSVD, including the possibility to carry out preclinical proof-of-concept trials.

Various relevant animal models of cSVD are described in the literature, but it seems that they separately mimic different aspects of human cSVD such as lacunar infarcts, white matter damage or vessel dysfunction without covering the entire pathophysiological cascade. Hereof, stroke prone spontaneously hypertensive rats (SHR-SP) feature most of the cardinal histopathological signs of cSVD [5,6] likely as a consequence of chronically increased arterial blood pressure (BP) that causes vascular dysfunction on a rodent time scale [7]. However, the SHR-SP model is biased towards the bleeding facet of cSVD [8] which might be due to genetically fixed alterations of the endothelial tight junctions, being already evident in the pre-hypertensive age of 5 weeks or less [9].

In human cSVD, bleedings and lacunar infarcts typically occur in the basal ganglia while white matter hyperintensities preferentially develop in the centrum semiovale. Anatomical factors might explain these differing predilection sites: arterioles entering the deep white matter from the superficial cortex are coated by a single leptomeningeal layer rendering them more susceptible to hypertension-related vascular damage [4,10]. A recent cross-sectional imaging study revealed that increased systolic BP progressively disrupts white matter integrity already in young adults [11]. A similar relation, however, has not yet been described in animal models.

Several lines of evidence indicate that the immune system significantly contributes to the development and progression of cSVD. Serum levels of soluble adhesion molecules were increased in patients with white matter lesions [12] and blood monocytoysis correlated with the incidence of lacunar infarcts [13]. In 2005, a large population-based cohort study unveiled that c-reactive protein (CRP) levels

correlate with the existence and progression of white matter damage [14]. The association of inflammation and cSVD is not surprising since chronic inflammation also plays an important role in the pathophysiology of its primary risk factor hypertension [15]. However, whether such inflammatory processes primarily initiate vascular remodeling, secondarily promote its propagation, or simply constitute a response to ongoing reorganization remains unclear.

In this study, we investigated whether hypertension in rodents triggers early changes of central brain regions that resemble findings obtained from cSVD patients. For this purpose, we took advantage of spontaneously hypertensive rats (SHR) that, akin to their stroke-prone relatives, develop arterial hypertension prior to the age of 10 weeks, but have no disposition for spontaneous cerebral hemorrhages. We found strong evidence that SHR develop circumscribed blood brain barrier (BBB) dysfunction, white matter damage and microglial activation in their first third of life. Interestingly, we also found substantial differences in the amount and distribution of blood-born leukocytes in brains of SHR compared to age-matched normotensive controls. Thus, our results not only suggest a relevance of SHR as a model for early-stage hypertensive cSVD, but also indicate neuroinflammatory contributions to the development of cSVD.

Material and methods

Animals

Animal experiments were approved by the local animal welfare authority (Landesdirektion Sachsen, license number TVV 06/13) and conducted according to the Guide for the Care and Use of Laboratory Animals published by the US National Institutes of Health (NIH Publication No. 85 23, revised 1996). A total of 16 male SHR and 16 Wistar Kyoto rats (WKY, both Charles River, Sulzfeld, Germany) was used in this study and randomly assigned to four experimental groups (Additional file 1: Figure S1). After delivery, 11-week old animals were housed under standardized conditions with free access to water and food. Systolic BP was measured biweekly from week 12 to 22 by indirect tail-cuff method (ML125 NIBP, ADInstruments, Oxford, UK). Pressure and pulse rate signals were continuously recorded and digitalized using PowerLab and LabChart software (both ADInstruments). Systolic BP was determined as the mean of three cuff inflation measurements.

Blood brain barrier integrity and blood vessel volume

FITC-lectin (1.6 mg/kg, Sigma, Taufkirchen, Germany) and Evans Blue (EB, 2% in saline, 4 mL/kg, Sigma) were injected into the tail vein of 24-week old rats ($n = 3/3$) under inhalation anesthesia with isoflurane. Subsequently, animals were sacrificed by an over-dose of ketamine and

transcardially perfused with 200 mL of phosphate buffered solution (PBS). Brains were removed and shock-frozen in isopentane at -65°C . Coronal brain sections of 30 μm (anterior/posterior 1.32 to -5.04 mm relative to bregma) were cut, mounted and fixated with 4% formalin solution for 15 min. Confocal stacks of six randomly selected sections per animal were acquired using a LSM 710 confocal laser scanning microscope (Laser: Diode 405, Argon 488, HeNe 543; Objective: Plan-Apochromat 63x/1.40 oil, Zeiss, Jena, Germany). Red channel stacks (EB) were transformed into maximum intensity projection images using the FIJI image processing package (www.fiji.sc). The EB positive area per ROI was determined for the whole hemisphere and for the deep cortical region (DCR) adjacent to the corpus callosum (CC). FITC-lectin stained vessels were acquired in three ROIs (1536153612 μm) randomly placed among the DCR, and the total vessel volume was assessed using the surface algorithm (absolute intensity threshold: 20–255; minimal volume: >100 voxels) of Imaris (Bitplane, Zurich, Switzerland).

Behavioral tests

The novel object recognition test (NORT) was realized in a noise and light-shielded acrylic box (480480 mm), illuminated with 120 lux as described previously [16]. Briefly, 30-week old rats ($n = 10/10$) were allowed to habituate to the arena and to the to-be-familiarized object (cube) for 10 min on two consecutive days. Four hours after the second habituation trial, rats were placed into the arena, equipped with the familiar and the novel object (cup) for 5 min. The discriminatory index was calculated as following: interaction time with novel object divided by total interaction time with both objects. Morris water maze (MWM) was performed as reported earlier [17]. Briefly, a circular pool (diameter 180 cm, height 42 cm) was filled with water (24 $^{\circ}\text{C}$) to a height of 32 cm. The pool was then divided into quadrants which were individually branded by optical cues. A transparent escape platform (diameter 10 cm) was placed 2 cm beneath the water surface in the center of one quadrant. Starting points were alternately set into the other quadrants. After one day of habituation, maze performance of 34-week old rats ($n = 9/9$) was investigated at three consecutive days. Each day, two trials of maximally 90 sec with an inter-trial delay of 30 sec were run. Whether successful or not, animals were allowed to rest on the platform for 30 sec. Video recorded experiments were analyzed using FIJI and MTrack2 (valelab.ucsf.edu) tracking plugin. The time needed (escape latency) and the distance covered to reach the platform was assessed.

Magnetic resonance imaging

35-week old animals ($n = 10/10$) were anesthetized by intraperitoneal injection of ketamine hydrochloride (100 mg/kg,

Merial, Hallbergmoos, Germany) and xylazine (10 mg/kg, Bayer, Leverkusen, Germany). Measurements were performed in a clinical 3.0 Tesla scanner (MAGNETOM Trio, Siemens, Erlangen, Germany) equipped with a small loop radiofrequency coil (3 T Loop 4 cm, Siemens). T2-weighted turbo spin echo sequences (T2-TSE) consisting of 36 coronal slices of the brain (matrix: 224 \times 224; field of view: 77 mm; slice thickness: 1 mm) were registered. DICOM sequences were analyzed using FIJI. Total brain volume, CC volume and volume of the ventricular system were determined on binarized sequences obtained by thresholding.

Sampling

35-week old SHR and WKY ($n = 13/13$) were sacrificed by an over-dose of ketamine. Randomly selected rats ($n = 5/5$) were placed in a stereotaxic frame, and the head was flexed downward at 45 degree. A midline scalp incision was made and the atlanto-occipital membrane was exposed. A 27 G needle was inserted into the cisterna magna for collection of 50–100 μL cerebrospinal fluid (CSF). CSF samples were centrifuged at 3000 rpm for 5 min and stored in aliquots at -80°C . Next, left cardiac ventricles were punctured via the opened thoracic cavity, and 5 mL of blood were collected for further analyses. The body was transcardially perfused with 200 mL of PBS. For flow cytometry of brain tissue ($n = 3/3$) removed brains were dissected and isolated hemispheres were stored in PBS at 4°C for 30 min. For gene expression analysis ($n = 5/5$), removed brains were shock-frozen in isopentane at -65°C and stored at -80°C . For histological analyses ($n = 4/4$) PBS perfusion was followed by perfusion of 200 mL of 4% formalin solution. Isolated brains were kept in 4% formalin solution for 24 h and vitrified in a 30% sucrose solution. Consecutive coronal sections (anterior/posterior 1.32 to -5.04 mm relative to bregma) were cut with a thickness of 10 or 25 μm , respectively, mounted on Superfrost Plus slides (Menzel, Braunschweig, Germany) and finally stored at -20°C . For analysis of neurogenesis, 40 μm thick free-floating sections (anterior/posterior 0.88 to 0.36 mm relative to bregma) were stored in tubes containing 25% glycerine, 25% ethylene glycol in 0.1 M phosphate buffer.

Hematological parameters

Basic hematological parameters (Red blood cell count, RBC; hemoglobin, Hb; hematocrit, HCT; mean corpuscular hemoglobin, MCH; mean corpuscular hemoglobin concentration, MCHC; red blood cell distribution width, RDW; platelet count, PLT; mean platelet volume, MPV) were determined in blood samples anticoagulated with 2 mM EDTA using an animal blood counter (scil Vet abc, Vet scil animal care company, Viernheim, Germany).

Flow cytometry

Multichannel flow cytometry was performed to sub-categorize leukocytes according to their antigen expression. 50 μ L of EDTA-anticoagulated blood was diluted and pre-incubated with normal mouse serum. Multiple fluorescent-labeled monoclonal antibodies (anti-CD45 APC-Cy7-labeled, anti-CD45R FITC-labeled, anti-CD3 APC-labeled, anti-CD8 PerCP-labeled, anti-CD161a Biotin-labeled, secondly conjugated with streptavidin Horizon V500 (BD Biosciences, Heidelberg, Germany), anti-CD11b PacificBlue-labeled (AbD Serotec, Puchheim, Germany) and anti-CD4 PE-Cy7-labeled (Biolegend, Fell, Germany) were added for 20 min at 4C. Erythroid cells were lysed in distilled water. Cerebral leukocytes were quantified as described previously [18]. Briefly, brain hemispheres were manually chopped with a scalpel, and further dissociated by Collagenase I (Sigma) and DNase I (Roche, Basel, Switzerland) in Hanks Balanced Salt Solution (HBSS). Percoll (GE Healthcare, Little Chalfont, UK) gradients were used for leukocyte separation. Cell viability was quantified using trypan blue exclusion. Samples of 1×10^5 cells were suspended in 100 μ L of FACS buffer (3% fetal calf serum in PBS) and incubated for 20 min at 4C with a mixture of monoclonal antibodies (anti-CD3 FITC-labeled (BD Biosciences), anti-RP1 PE-labeled, anti-CD161a Biotin-labeled, secondly conjugated with streptavidin Horizon V500 (BD Biosciences), anti-CD45 PC5-labeled, anti-CD4 PC7-labeled (Biolegend), anti-CD8 APC-labeled, CD11b PacificBlue-labeled (AbD serotec)). Flow cytometry was performed using a 3-laser FACSCanto II (BD Biosciences) and analyzed by FlowJo software (Tree Star, Ashland, USA). CSF levels of IFN γ and IL-10 were analyzed by Cytometric Bead Array (BD Biosciences) as described in the manufacturer's instructions.

Gene expression analysis

For laser microdissection, shock-frozen brains were cut into 30 μ m thick coronal sections, placed on membrane covered slides (MembraneSlide, Zeiss, Jena, Germany) and dried. A PALM MicroBeam laser dissection microscope (nitrogen laser, objective 20x, Zeiss) was used to isolate small vessels (diameter \leq 50 μ m) within the DCR that were visualized in the bright field mode on naive sections. The region of interest was manually encircled, laser-dissected and transferred into a tube (Adhesive Caps, Zeiss) by a second laser impulse. RNA of the acquired tissue sample (9×10^6 μ m³ per animal) was purified using Rneasy Plus Micro kit (Qiagen, Hilden, Germany). For whole brain analyses, brain tissue was mechanically dissociated and total RNA of 100 mg tissue was extracted by homogenization in 1 mL Trizol using an Ultra-Turrax (Ika, Staufen, Germany) and further purified (RNeasy Mini Kit, Qiagen). RNA was transcribed into cDNA

(Superscript III, Invitrogen, Darmstadt, Germany) according to the manufacturer's instructions. mRNA expression was determined using an ABI 7900 real-time PCR system (Applied Biosystems, Darmstadt, Germany) at the following conditions: initial denaturation at 95C for 10 min, followed by 50 cycles at 95C for 15 sec and 55C for 1 min. qRT-PCR reactions were conducted with QuantiTect SYBR Green PCR Kit and gene specific QuantiTect primers (Qiagen): ICAM-1, QT00174447; VCAM-1, QT00178500; nNOS, QT00186340; IL-1, QT00181657; TGF β , QT00187320; MMP-2, QT00996254; P-selectin, QT00180418. Data were analyzed using the relative standard curve method, normalized on the average cycle threshold of the housekeeping genes (YWHAZ, QT023821840; B2M QT00176295; RPL13a, QT00425873; RPL22, QT00385119) and relativized to the respective mean value of the WKY group.

Histology

First, 10 μ m sections were stained with hematoxylin/eosin (HE). A total of 50 vessels (diameter 10–50 μ m) within the DCR were acquired. The luminal and total vessel area were manually encircled using an ECLIPSE Ti microscope (Nikon, Dsseldorf, Germany) and FIJI software. The vessel wall area was calculated by subtraction of the luminal area from the total area. The diameter (d) was assessed by circumference (C) $d = C/\pi$. To analyze the CC white matter density, luxol fast blue (LFB) staining and nuclear fast red counterstaining were performed. Whole CCs were acquired using an ECLIPSE Ti microscope and images were transformed into an 8 bit grey scale format (black/white 0/255). The myelin index (mean grey value) of the CC was automatically determined using FIJI. For immunohistochemistry, 25 μ m sections were blocked with 5% goat serum, 0.3% Triton X-100 and PBS for 60 min, and incubated with either rabbit anti-Iba1 (Ionized calcium binding adaptor molecule 1; 1:200; Wako Chemicals, Neuss, Germany), biotinylated solanum tuberosum lectin (STL; 1:300; Linaris, Dossenheim, Germany), mouse anti-15-16A1 (1:500; Hycult Biotech, Beutelsbach, Germany; for T cells), mouse anti-GFAP (1:500, Sigma), mouse anti-CD161 (1:100, NovusBio, Cambridge, UK) for 24 h at 4C. Sections were then incubated with AlexaFluor488- and 546-labeled species-specific secondary antibody (1:400, Invitrogen) for 2 h. STL was visualized by Cy5 Streptavidin (1:500, Jackson ImmunoResearch, Baltimore Pike, USA). Cell nuclei were stained with 4', 6-diamidin-2-phenylindol (DAPI; Sigma) for 5 min. Confocal stacks of GFAP- and Iba1-stained sections were acquired in technical quadruplicates within the DCR using a LSM 710 (Zeiss). Contents of image stacks were converted into objects using the surface algorithm of Imaris (Bitplane). Total volume (for GFAP), cell-specific volume of dendrites and cells, as well as dendrite length

(for Iba1) were measured using the Surface and Filaments algorithms (Bitplane). 15-16A1-positive T cells and Iba1-positive microglia were counted and T cells were further categorized (rod versus round; meninges, choroid plexus, parenchyma) using a Stereo Investigator system (MBF Bioscience, Williston, USA). Microglia distribution patterns were analyzed using the Mosaic plugin (FIJI) as described previously [19]. The number of doublecortin (DCX)-immunoreactive cells in the subventricular zone (SVZ) was determined on six randomly selected 40 μ m sections of each animal. Free-floating sections were treated with 0.6% H₂O₂ in Tris-buffered saline (TBS; 0.15 m NaCl, 0.1 m Tris HCl, pH 7.5) for 30 min. Following washes in TBS, sections were blocked with a solution containing TBS, 0.1% Triton-X100 and 3% normal donkey serum solution for 30 min. The latter and goat anti-DCX C-18 (1:500, Santa Cruz Biotechnology, Santa Cruz, USA) primary antibody was applied overnight at 4°C. DCX was visualized by a fluorochrome-conjugated species-specific secondary antibody (Alexa-Fluor 488; Abcam, Cambridge, UK). Sections were mounted on Superfrost Plus slides (Menzel). All DCX-positive cells in the SVZ were manually counted using Eclipse 80i microscope (Nikon).

Statistics

All analyses except for the LFB analysis were carried out by investigators blinded to the group allocation. Time series of systolic BP and MWM escape latency were analyzed by repeated measures (RM) two-way ANOVA. Microglia count and distribution was analyzed by one and two way ANOVA, respectively. If required, ANOVAs were followed by Bonferroni post-hoc tests. The remaining two group comparisons were analyzed by t-tests. A p-value of less than 0.05 was considered statistically significant. All data were displayed as mean standard deviation (SD). Data analysis was performed by Graph Pad Prism (version 5.03).

Results

Arterial hypertension in SHR is accompanied by cognitive deficits

Repeated measurements of the systolic BP in non-anesthetized SHR and age-matched WKY using the tail-cuff method revealed a significant impact of the strain ($F(1,18) = 870.71$; $p < 0.001$) and the time point of investigation ($F(1,18) = 16.04$; $p < 0.001$). SHR exhibited a significantly elevated systolic BP from the age of 12 weeks onwards that further increased at week 18. By contrast, WKY did not show any variation of the systolic BP during the observation period (Figure 1A).

Since cognitive impairment is a common feature of human cSVD, we assessed memory function of both strains by two common tests. In the MWM, the time of analysis ($F(1,12) = 6.288$; $p = 0.006$), but not the strain

($F(1,12) = 0.548$; $p = 0.473$) significantly influenced escape latencies indicating that hippocampal integrity was mainly preserved in SHR (Figure 1B). By contrast, SHR showed a reduced capability to discriminate novel from previously encountered objects in the NORT suggestive of an impaired non-spatial working memory (Figure 1C).

SHR exhibit profoundly altered hematological parameters

Basic hematological parameters (Table 1) revealed significantly elevated RBC counts in SHR, but this was not correlated with changes of the Hb or the HCT. The average amount of hemoglobin per RBC (MCH) was decreased and the variation of RBC size (RDW) was increased in SHR. We found almost twice as much platelets in the peripheral blood of SHR, whereas the MPV was significantly smaller when compared to WKY (Table 1). Flow cytometric analyses of blood samples revealed similar leukocyte counts, but considerable differences in some subpopulations. SHR exhibited significantly less T cells, but higher numbers of granulocytes (Table 1). While B and NK cell counts were comparable between SHR and WKY, a trend towards increased monocyte counts in SHR was observed ($p = 0.07$ by t-test; Table 1).

Changes of the brain macro- and microstructure in SHR

In vivo T2 weighted brain MRI revealed a significant enlargement of the ventricular system in SHR compared to WKY (Figure 2A). Furthermore, SHR exhibited smaller corpora callosa and brain volumes (Figure 2B and C). The latter finding was corroborated by the assessment of brain weights post mortem (SHR: 1952 299 mg versus WKY: 2282 141 mg; $p = 0.011$ by t-test). LFB staining disclosed that the decline in CC volume among SHR was accompanied by a significant myelin loss (Figure 2D).

Analysis of BBB integrity by the EB method revealed comparable amounts of dye extravasation per hemisphere, but an increased leakage in the CC and the adjacent parenchyma hereafter referred to as deep cortical region (DCR; Figure 3A). Compared to WKY, EB extravasation was significantly enhanced in the DCR of SHR indicating a circumscribed BBB leakage within that region (Figure 3B). To further explore astrocyte activation within the DCR, we calculated three-dimensional reconstructions of astrocytes visualized by GFAP staining and found that astrogliosis was significantly induced in SHR (Figure 3C). Quantification of Iba1+ brain microglia showed comparable cell counts in the DCR and the total brain of both strains. However, a nearest-neighbor analysis revealed that microglia is less contiguous in SHR compared to WKY (Figure 4A). The latter finding was evident in both, the DCR and the remaining brain tissue (data not shown). Single cell morphological analysis of microglia within the DCR indicated comparable dendrite lengths, but increased cellular volumes (Figure 4B) as indicative of microglial hypertrophy.



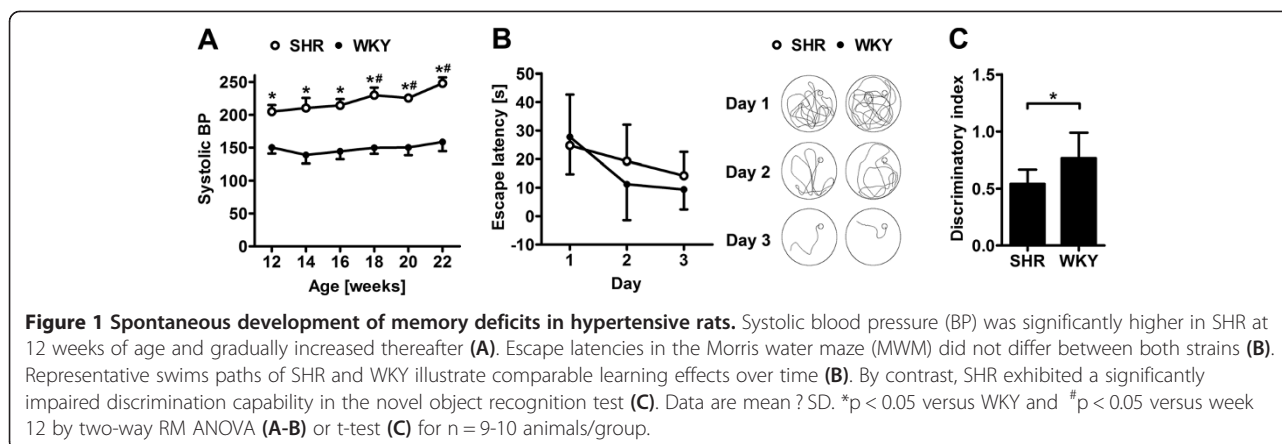

Microglial activation was further confirmed by flow cytometry showing a significantly increased CD11b expression [20] of brain microglia in SHR (Figure 4C).

CNS leukocyte counts and distribution are different in SHR and WKY

Flow cytometric analysis revealed comparable CD45^{high} leukocyte counts in brain lysates of SHR and WKY (Figure 5A). However, the composition of subpopulations was clearly different. While the proportion of T cells and CD11b⁺ mononuclear cells (monocytes and macrophages) was higher in WKY, we found that NK cells constituted the predominant immune cell population in brains of SHR (Figure 5A-C). Immunohistochemical studies indicated that NK cells in brains of SHR were

exclusively located within the microvasculature and exhibited an elongated rod-like form (Figure 5C).

Absolute T cell counts were higher in WKY brains (Figure 6A), but further histological analyses revealed remarkable differences in the distribution of T cells among both strains. In normotensive WKY, the majority of T cells was found in the choroid plexus (CP) and the meninges, whereas in SHR, most of the T cells resided in the parenchymal microvasculature (Figure 6B). The diverse compartmentalization of T cells was accompanied by lower levels of the anti-inflammatory Th2 cytokine IL-10, but similar concentrations of the Th1 cytokine IFN γ in the CSF of SHR (Figure 6C). Next, we investigated the distribution and morphology of T cells in the brain microvasculature and found equal cell counts in the DCR and the total brain (Figure 6D). In SHR, two-thirds of all T cells were rod-shaped, indicating an advanced stage of the leukocyte transmigration sequence [21]. By contrast, the rod-to-round ratio was almost 1:1 in WKY. This ratio was similar in the DCR and the remaining brain (Figure 6D). T cell transmigration across the brain endothelium was only sporadically observed (Additional file 2: Figure S2). Because T cell adhesion and trafficking is primarily controlled by endothelial adhesion molecules, we analyzed the mRNA expression of ICAM, VCAM and P-selectin in brain endothelial cells after laser microdissection. Interestingly, we found distinct expression patterns with equal expression of ICAM-1, but upregulation of VCAM-1 (Figure 6E) and reduced expression of P-Selectin in hypertensive animals (SHR 8.4 18.8% versus WKY 100 77.9%, $p = 0.036$ by t-test).

Table 1 Complete blood count of SHR and WKY

		SHR M SD	WKY M SD	P
RBC	10E6/ μ l	4,71 \pm 0,37	4,07 \pm 0,12	0,046
Hb	g/dl	8,25 \pm 0,41	7,75 \pm 0,15	0,118
HCT	%	20,35 \pm 1,47	18,27 \pm 0,55	0,082
MCH	pg	17,53 \pm 0,54	19,13 \pm 0,28	0,010
MCHC	g/dl	40,55 \pm 1,04	42,55 \pm 0,71	0,052
RDW	%	12,78 \pm 0,15	12,52 \pm 0,06	0,047
PLT	10E5/ μ l	4,37 \pm 0,55	2,86 \pm 0,23	0,012
MPV	μ m ³	6,38 \pm 0,08	7,03 \pm 0,10	0,001
Leukocytes	10E6/mL	8,07 \pm 0,85	8,43 \pm 0,97	0,649
T cells	10E6/mL	1,48 \pm 0,40	3,03 \pm 0,29	0,006
B cells	10E6/mL	2,07 \pm 0,43	2,41 \pm 0,25	0,308
Monocytes	10E6/mL	1,86 \pm 0,30	1,13 \pm 0,42	0,071
Granulocytes	10E6/mL	1,03 \pm 0,14	0,49 \pm 0,15	0,011
NK cells	10E6/mL	0,51 \pm 0,17	0,63 \pm 0,13	0,398

RBC, red blood cell count; Hb, hemoglobin; HCT, hematocrit; MCH, mean corpuscular hemoglobin; MCHC, mean corpuscular hemoglobin concentration; RDW, red blood cell distribution width; PLT, platelet count; MPV, mean platelet volume, p, p-value. Data are mean standard deviation, analyzed by t-test.

Evidence for concomitant tissue repair and endothelial dysfunction in brains of SHR

We finally analyzed processes counter-regulating inflammation and allowing brain repair. The amount of DCX-positive neural progenitors within the SVZ was significantly increased in SHR (Figure 7A). Moreover,

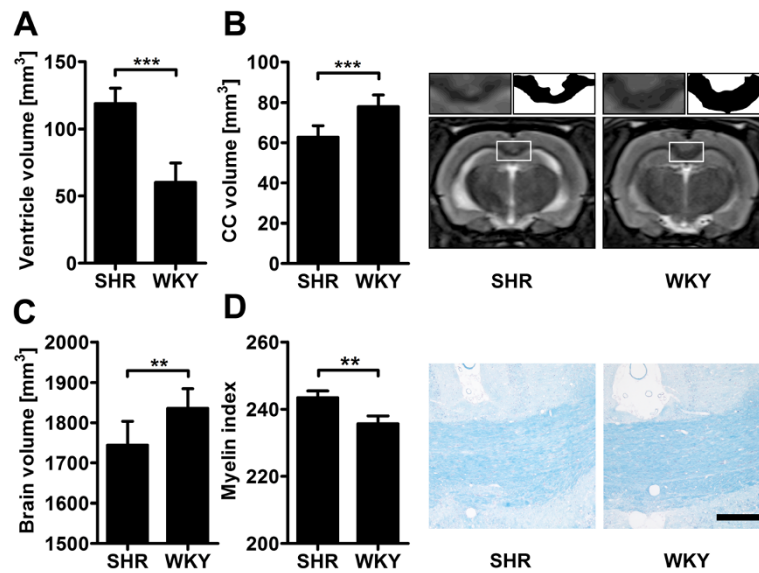

Figure 2 Structural brain differences between SH (spontaneously hypertensive) and WKY (Wistar Kyoto) rats. On T2-weighted magnetic resonance imaging (MRI) ventricles were significantly enlarged in SHR (A), whereas corpus callosum (CC) (B) and total brain volumes (C) were significantly reduced. Representative T2-weighted coronal slices display large hyperintense lateral ventricles in SHR, which are barely visible in WKY. The magnification highlights narrowing of the hypointense CC in SHR. Post-mortal quantification of myelin by Luxol Fast Blue stain revealed a significantly decreased optical density (i.e. an increased myelin index) in the CC of SHR (D). Data are mean \pm SD. ** $p < 0.01$ and *** $p < 0.001$ by t-test for $n = 10$ (A-C) or $n = 4$ animals/group (D). Scale bar: 250 μm .

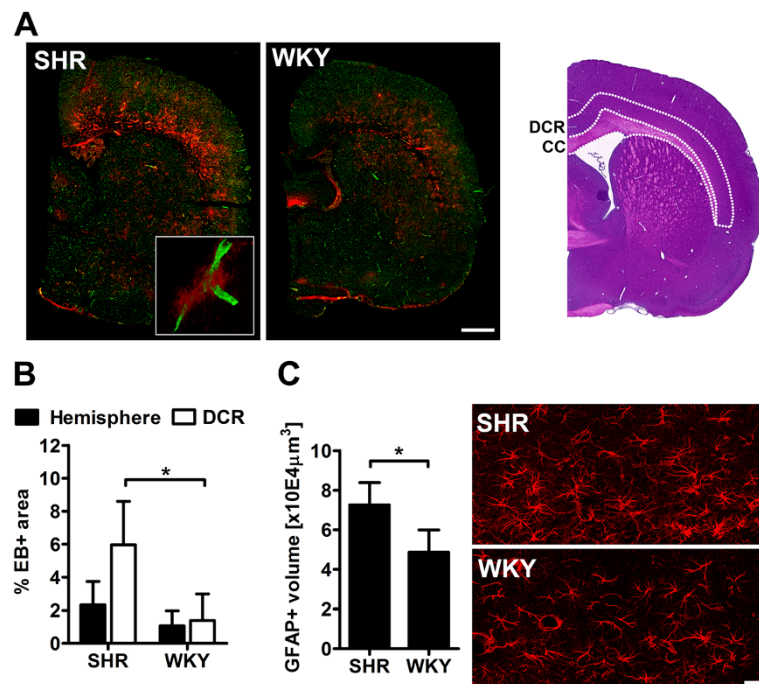

Figure 3 Circumscribed blood brain barrier (BBB) leakage and astroglial activation in the deep cortical region (DCR) of SHR. (A) shows representative micrographs of whole hemispheres stained with Evans blue (EB, red) and FITC-lectin (green). Note the increased EB extravasation in the DCR adjacent to the corpus callosum (CC) in SHR. Quantification of BBB permeability by the EB method revealed no strain-dependent differences when comparing entire hemispheres (B). However, the percent EB positive area was significantly increased in the DCR of SHR (B). Astroglial activation was determined by immunofluorescence staining of GFAP (red) (C). Compared to WKY, the GFAP-positive volume in the DCR of SHR was significantly enhanced. Data are mean \pm SD. * $p < 0.05$ by t-test for $n = 3$ (B) or $n = 4$ animals/group (C), scale bar: 1 mm (A), 20 μm (C).

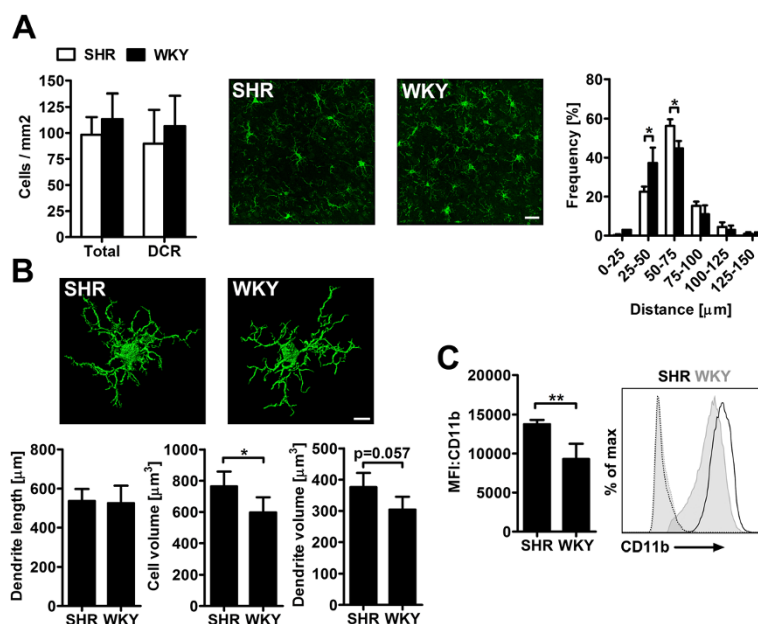

Figure 4 Microglial rarefaction and activation in the brain of SHR. Total amounts of Iba1-positive microglia (green) in the total brain and deep cortical region (DCR) did not differ strain-dependently (A). However, distances between adjacent cells were significantly greater in SHR compared to WKY (A). Single cell morphological analysis of microglia within the DCR showed similar dendrite lengths, but increased cell volumes in SHR (B). (C) Mean fluorescence intensities (MFI) of microglial CD11b expression were significantly higher in SHR. The representative histogram illustrates the shift towards increased CD11b expression in SHR. Data are mean ± SD. * $p < 0.05$, ** $p < 0.01$ by one or two-way ANOVA (A) or t-test (B and C) for $n = 4$ animals/group, scale bar: 30 μm (A), 8 μm (B).

the microvasculature of hypertensive animals in the DCR differed markedly from that of WKY. Besides an increase in the wall-to-lumen ratio (SHR: 8.56 1.30 versus WKY: 5.50 1.04; $p = 0.03$ by t-test), we observed an augmentation of vessel volumes in SHR (Figure 7B). Neuronal nitric oxide synthase (nNOS), an important source of endothelial nitric oxide [22] was significantly down regulated in brain endothelium of SHR. Gene expression of IL-1 β was significantly increased in whole brain lysates of SHR ($p < 0.05$; Figure 7D), but not in endothelial cells ($p = 0.1$). Immunohistochemistry identified astrocytes as major source of IL-1 β (Additional file 3: Figure S3). While mRNA expression of TGF β was comparable in the entire brain, it was significantly decreased in endothelial cells of SHR. Endothelial matrix metalloproteinase (MMP)-2 expression did not differ between SHR and WKY (Figure 7D).

Discussion

We found first experimental evidence that SHR spontaneously develop circumscribed BBB leakage, white matter loss and cerebrovascular inflammation, accompanied by memory deficits already in their first third of life. SHR thus share many similarities with cSVD patients in which a strong correlation between elevated blood pressure, brain atrophy and cognitive decline was shown [23,24].

Microvascular brain damage is commonly considered a consequence of large artery stiffness and increased pulse pressure. The latter accounts for pulsatile stress in the microcirculation of high flow organs such as the brain and induces remodeling of small vessel walls [25,26]. Untreated hypertension accelerates this process and thus perpetuates a vicious cycle of progressive arterial aging and rising blood pressure [27]. Besides invasive hemodynamic monitoring, altered erythrocyte parameters can be measured as surrogate markers for target organ damage in hypertension. In line with clinical observations [28,29], we found higher red blood cell counts and an increased RDW in SHR, corroborating the assumption that similar biophysical conditions determine microvascular damage in SHR and hypertensive patients.

Wall hypertrophy and luminal diameter reduction of small penetrating arteries are findings considered pathognomonic for hypertensive cSVD [30]. A common hypothesis is that these microvascular changes result in a state of chronic hypoperfusion leading to oligodendrocyte death and consecutive degeneration of myelinated fibers [31]. Indeed, we observed demyelination and volume loss of the CC in SHR, conforming to white matter damage as another important hallmark of human cSVD [30]. Additionally, SHR exhibited global brain atrophy and ventricular enlargement on T2-weighted MRI. However, our MRI investigations neither revealed lacunar infarcts nor white



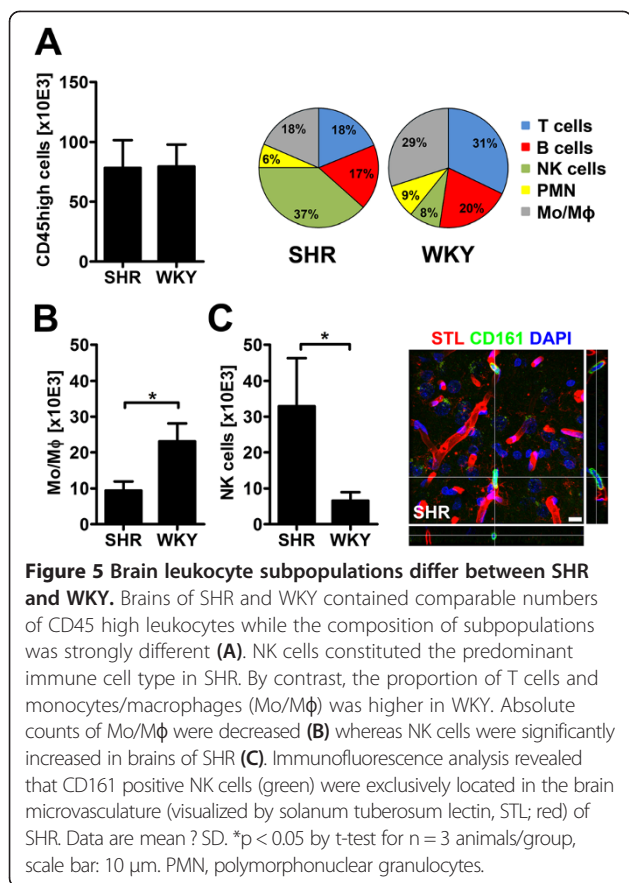

matter hyperintensities as key imaging features of cSVD up to 35 weeks of age. One possible explanation is that subtle white matter damage, as unambiguously present on post mortem brain tissue of SHR, escaped detection in our study because T2-weighted MRI is relatively insensitive towards changes of the brain microstructure. A recent clinical study supports this idea by providing convincing evidence that changes of the white matter microstructure quantifiable by diffusion tensor imaging temporally precede the development of T2-visible white matter lesions [32].

A large cross-sectional imaging study revealed that increased systolic BP affects white matter microstructure and grey matter volume already in young adults. Brain injury preferentially occurred in the anterior CC and other frontal white matter tracts being associated with cognitive decline later in life [11]. In our study, middle-aged SHR showed a reduced discrimination capability in the NORT. This test evaluates non-spatial working memory primarily related to frontal subcortical circuits [33] which are commonly affected in patients with hereditary cSVD [34], but are also particularly susceptible to hypertensive brain damage [11].

By contrast, performance in the MWM was similar to age-matched normotensive controls, suggesting that the

integrity of the hippocampus is largely preserved in SHR up to 35 weeks of age. This was surprising since several clinical trials found evidence for an association between elevated blood pressure, white matter lesions and reduced hippocampal volume [11,35]. Moreover, a prior histological study observed time-dependent loss of cornu ammonis 1 pyramidal neurons in SHR [36]. We did not assess hippocampal volumes in this study, however, even if cell loss was present it did not translate into abnormalities in the MWM. One could speculate that destruction of hippocampal neurons in middle-aged SHR with few months of hypertension might not have passed a threshold beyond which clinical decompensation occurs. However, our study is hampered by assessment of cognitive performance at only one time point, thus future studies investigating hippocampal integrity and cognitive function in a longitudinal manner are needed to clarify this issue. They might also help to reliably establish the relationship between cognitive decline and blood pressure levels.

Cognitive testing in SHR is additionally complicated by the fact that they exhibit certain behavioral features of attention deficit hyperactivity disorders (ADHD) [37]. These behavioral abnormalities are present early in life and are commonly ascribed to dopaminergic hypofunction in SHR [38]. Executive dysfunction and attention deficits are symptoms partly shared by ADHD [39] and cSVD [40,41], however, motor hyperactivity and impulsiveness do not belong to the neuropsychological profile of patients with cSVD. Thus, concomitant neurotransmitter dysregulations in SHR might limit its usefulness as an experimental model for cSVD.

The idea of an anatomically predisposed region in early stages of hypertensive cSVD [11,42] was further supported by our finding of a circumscribed BBB leakage in SHR. We found a significant increase of albumin extravasation in the DCR adjacent to the CC while the total BBB function was comparable between SHR and age-matched normotensive controls. The structure of arterioles entering deep brain regions from the superficial cortex particularly exposes them to the effects of vascular disease and might relate to this predilection site [4,10]. The DCR was also characterized by a significant astrogliosis and activation of microglia. This finding suits well with recent work that stressed the close association of local BBB disruption and inflammation with oligodendrocyte death following unilateral carotid artery occlusion in SHR-SP [31]. In our study, activated astrocytes were the primary source of the central pro-inflammatory cytokine IL-1 β which was significantly increased in brain parenchyma of SHR. Similar findings were previously obtained in rats with angiotensin II induced hypertension [43]. In the brain, IL-1 β directly influences BBB permeability [44], antagonizes endothelial anti-inflammatory TGF β signaling [45] and increases arterial BP [43]. Circumscribed neuroinflammation and

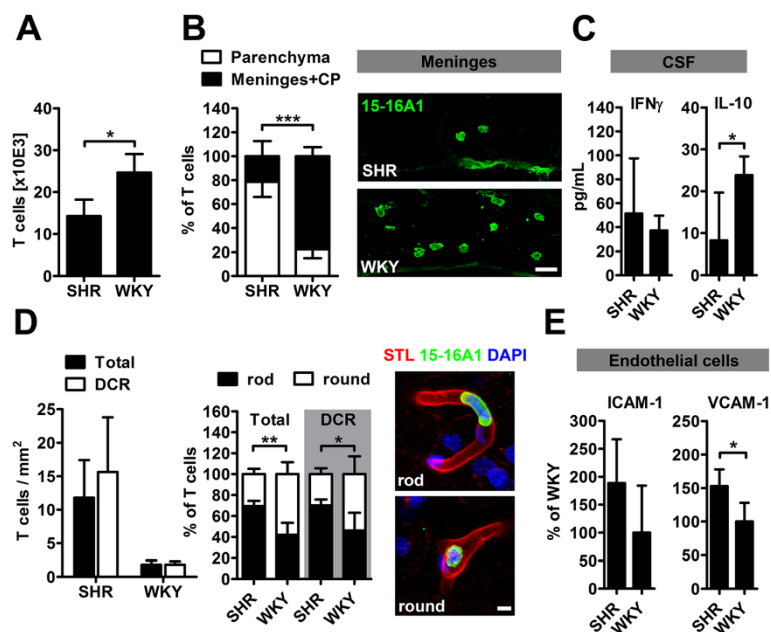

Figure 6 T cell compartmentalization and morphology is different in SHR. Absolute T cell counts were significantly lower in brains of SHR (A). Histological analysis of T cell distribution in both strains revealed that only 20% of total T cells in SHR resided in the meninges and the choroid plexus (CP), while the remaining cells were located in parenchymal microvessels (B). This distribution was reversed in WKY. (B) shows representative sections of the meninges in SHR and WKY. T cells were identified by the pan T cell marker 15-16A1 (green). Distinct T cell compartmentalization was accompanied by a decrease of IL-10, but similar levels of IFN γ in the cerebrospinal fluid (CSF) of SHR (C). Numbers of intravascular T cells neither differed in the total brain nor in the deep cortical region (DCR) (D). In SHR, two-thirds of all T cells were rod-shaped while the rod-to-round ratio was almost 1:1 in WKY (D). Representative images of rod and round shaped T cells (green) in brain microvessels (visualized by solanum tuberosum lectin, STL; red). mRNA expression of vascular adhesion molecule 1 (VCAM-1) was significantly increased in brain endothelial cells of SHR (E). Data are mean \pm SD. *p < 0.05, **p < 0.01, ***p < 0.001 by t-test for n = 3 (A), n = 4 (B, C and D) or n = 5 (E) animals/group, scale bar: (B) 20 μ m; (D) 5 μ m.

IL-1 β signaling hence seem to play an important role in the pathophysiological cascade of hypertensive brain damage and the further maintenance of hypertension.

Beyond the activation of brain-resident cells, we found substantial differences in the amount and composition of blood-borne leukocytes between SHR and normotensive controls. In WKY, almost twice as much T cells were detectable in brain lysates, but immunohistochemistry revealed that they were mostly localized within the meninges and CP. By contrast, in SHR the vast majority of T cells populated the microvessels within the brain parenchyma, and could be further distinguished into round and rod shaped cells. The latter morphological discrimination may represent two stages of the leukocyte margination sequence [21], and firm adhesion to the vessel wall may have hampered their removal during the perfusion. The antithetic distribution of T cells in brains of SHR and WKY could be well explained by different expression patterns of endothelial adhesion molecules. We found an upregulation of VCAM-1 in brain endothelial cells of SHR, likely as consequence of an activated renin angiotensin system during arterial hypertension [46]. This finding is supported by clinical evidence for increased levels of soluble VCAM-1 in cSVD patients [47].

Increased expression of adhesion molecules, and possibly also a slowed vascular transit time of leukocytes due to pseudopod formation [48] are conclusive explanations for the ample occurrence of intravascular T cells in SHR brains. On the other hand, T cells adhering to the luminal side of cerebral microvessels might be part of the systemic adaptive immune response against vascular neoantigens during hypertension. T cells directly promote endothelial dysfunction, but may also compromise brain perfusion by microvascular plugging and thrombosis [49,50]. Importantly, only the minority of T cells crossed the brain endothelium in our study. Moreover, there was no specific accumulation of T cells within the inflamed DCR. Collectively, these findings argue against a CNS-directed autoreactive T cell response in the early stages of hypertensive neuroinflammation.

Another interesting finding was the considerable decrease of T cells in the meningeal space and the CP of SHR. This observation was accompanied by lower concentrations of the anti-inflammatory cytokine IL-10 in the CSF. Meningeal T cells have significant impact on learning behavior, memory function and mood stabilization [51,52]. It is therefore tempting to speculate that cognitive deficits in hypertensive individuals could be, at least partly,

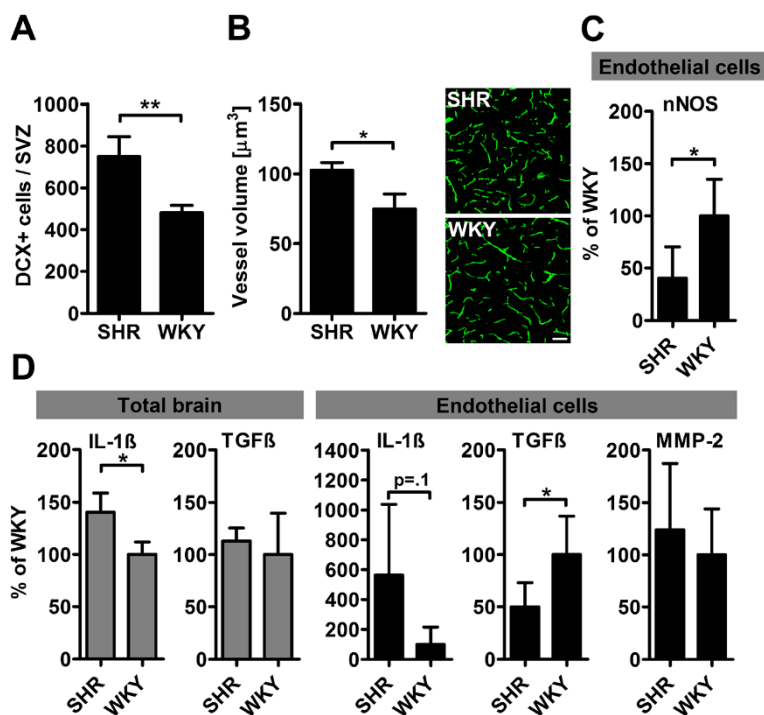

Figure 7 Repair and inflammation in brains of SHR. Neurogenesis as measured by the number of doublecortin (DCX)-expressing cells in the subventricular zone (SVZ) was increased in SHR (A). Similarly, brains of SHR exhibited larger vessel volumes, assessed by three-dimensional reconstruction of FITC-lectin stained endothelium (B). Neuronal nitric oxide synthase (nNOS) was significantly down-regulated in endothelial cells of SHR (C). IL-1 β expression was significantly increased in SHR whole brain lysates, whereas the expression of TGFB was comparable. In SHR endothelial cells, there was a non-significant increase of IL-1 β expression and a significantly decreased expression of TGFB. Endothelial matrix metalloproteinase (MMP)-2 expression did not differ between SHR and WKY (D). Data are mean \pm SD. * $p < 0.05$ and ** $p < 0.01$ by t-test for $n = 3-5$ animals/group. Scale bar: 50 μm .

a consequence of a disturbed CNS immune homeostasis. T cell trafficking via the endo- and epithelium of the CP to the CSF is highly dependent on P-selectin [53] and P-selectin polymorphisms have been associated with cognitive dysfunction [54,55]. In contrast to VCAM-1 and ICAM-1, P-selectin was significantly down regulated in the cerebral microvasculature of SHR in our study. This finding is supported by previous studies and might be related to increased levels of corticosteroids in SHR [56]. Further research is required to shed light on the relation between cerebrovascular P-selectin expression and cognitive decline in the context of hypertensive brain damage.

Another interesting result is the high amount of NK cells in brains of SHR. The majority of these cells appeared elongated and was located in the vessel lumina. A recent study described an important cross-talk between monocytes and NK cells during angiotensin II induced vascular inflammation in the aortic wall. IL-12 secreting monocytes attract and activate NK cells which sustain vascular dysfunction by IFN γ production [57]. However, little is known about the role of NK cells in cSVD. While previous studies described that brains of hypertensive rats exhibit significantly more perivascular monocytes/macrophages compared to age-matched controls [58], we found lower

numbers of monocytes in SHR whole brain lysates. Moreover, we did not observe myeloid cells that adhered to the vessel walls in SHR, indicating that NK cells and myeloid cells sojourn in different compartments of the neurovascular unit. However, hypertension-related IFN γ production by either NK cells or T cells [59] could possibly explain the low expression of endothelial nNOS in brains of hypertensive animals seen in our study. Downregulation of nNOS in turn increases endothelial susceptibility for inflammatory cytokines and enhances expression of VCAM-1 [22].

Besides their direct participation in endothelial dysfunction, T cells and NK cells might play an important role in cerebral arteriogenesis [60] owing to perfusion deficits and shear stress. In contrast to a recent study [61], we actually observed evidence for arteriogenesis in the DCR. However, cellular and molecular alterations as a result of hypertension-related vascular dysfunction can hardly be discriminated from changes induced by arteriogenesis, since the latter process is also driven by inflammation [62]. Neurogenesis is another counter-regulatory mechanism which might be initiated by white matter injury in cSVD [63]. In fact, a previous study demonstrated enhanced hippocampal neurogenesis in hypertensive rats

cSVD surrogate marker	match	human	SHR (this study)		
			p	n	
risk factor					
blood pressure		↑ [23,24]	↑	< 0.001	10
cognitive function					
recognition memory		↓ [34]	↓	< 0.05	10
spatial memory		↓ [66]	=	0.473	9
behavior					
activity		↓ [67]	↑ [37]		
neuroimaging					
brain volume		↓ [68]	↓	< 0.01	10
ventricle volume		↑ [69]	↑	< 0.001	10
lacunar infarcts		yes [4]	no		10
cerebral microbleeds		yes [70]	no *		10
WML		yes [71]	no		10
vascular change					
arterial wall thickness		↑[30]	↑	< 0.05	3
endothelial activation		sVCAM [47]	VCAM	< 0.05	5
structural brain damage					
BBB permeability		↑[72]	↑	< 0.05	3
white matter integrity		↓[73]	↓	< 0.01	4
astrogliosis		yes [74]	yes	< 0.05	4
microglial activation		yes [74]	yes	< 0.05	4
repair mechanism					
neurogenesis		↑ [75]	↑	< 0.01	4

Figure 8 SHR share key features with patients with hypertensive cerebral small vessel disease (cSVD). Results of this study include the number of biological replicates (n) and the p-value (p). (s)VCAM, (soluble) vascular adhesion molecule; WML, white matter lesions, BBB, blood brain barrier. * on histological sections.

[64]. We found an increase of DCX-positive neural progenitors in the SVZ of SHR further supporting the idea that hypertensive brain damage is accompanied by repair processes. One might assume that reduced endothelial TGFβ expression due to hypertension-related inflammation as seen in our study alters the neurovascular niche and finally promotes neurogenesis [65]. However, if this is the case and whether these repair mechanisms delay the disease process and possible clinical thresholds of cSVD needs to be elucidated in future studies.

Conclusion

In conclusion, our study shows that hypertensive rats spontaneously develop brain atrophy and white matter loss as well as BBB leakage, astrogliosis and microglial activation in the deep grey matter. They thus share many neuropathological features with hypertensive brain damage and cSVD in humans. Importantly, these changes of the brain macro- and microstructure were already apparent early in life indicating that SHR might serve as a valid experimental model for early-stage cSVD. Neuroimaging and cognitive testing partially revealed conflicting results, but when considering overall findings of our study, similarities with the human disease clearly outweigh

inconsistencies (Figure 8) [66-75]. Transfer of findings from rats to humans remains difficult due to obvious species differences, however, we believe that certain aspects of human cSVD pathophysiology are well reflected in SHR.

We additionally found evidence for endogenous repair mechanisms in SHR which might delay disease manifestation and progression. Furthermore, our results suggest a role of NK and T cells for cerebrovascular inflammation and hypertension-related cognitive decline. Due to the descriptive character of our study, it remains to be proven whether these changes causally contribute to disease development or rather represent an epiphenomenon of the disease process. However, if future research confirms the contribution of the immune system to the initiation and propagation of cSVD, new therapeutic approaches may arise.

Additional files

Additional file 1: Figure S1. Outline of the experimental design. In vivo investigations (green) included measurement of systolic blood pressure (BP), novel object recognition test (NORT), Morris water maze (MWM) and magnetic resonance imaging (MRI). The cross sign indicates

animal sacrifice. Post mortem analyses are indicated in red. WKY, Wistar Kyoto rats; SHR, spontaneously hypertensive rats; CSF, cerebrospinal fluid; FACS, flow cytometry; LMD/PCR, laser microdissection and gene expression analysis.

Additional file 2: Figure S2. Representative example for T cell (IL-15-16A, green) transmigration across the brain endothelium (STL, solanum tuberosum lectin, red). Left: orthographic projection; right: superposition of a confocal z-stack. Nuclei are counterstained with DAPI. Scale bar: 5 μ m.

Additional file 3: Figure S3. Representative example for IL-1 β expression in brains of SHR and WKY. IL-1 β (green) colocalizes well with astrocytes (GFAP, red), but not with microglia and endothelium (STL, solanum tuberosum lectin, magenta). Nuclei are counterstained with DAPI. Merged image: superposition of a confocal z-stack; IL-1 β , STL and GFAP: rendered objects of the same stack. Scale bar: 10 μ m.

Competing interests

The authors declare that they have no competing interests.

Authors contributions

DCW, JB and GW conceived the study, DCW, DK and GW coordinated the experiments. DK, GW, JS, KM, CP, DL, MG, KD, JM, AK and SB performed the experiments. DCW, DK and GW wrote the manuscript. All authors read and approved the final manuscript.

Acknowledgments

The authors thank Elfi Quente for excellent technical support.

Author details

¹Fraunhofer Institute for Cell Therapy and Immunology, Perlickstraße 1, 04103 Leipzig, Germany. ²Department of Neurology, University of Leipzig, Leipzig, Germany. ³Department of Radiology, University of Leipzig, Leipzig, Germany. ⁴Department of Neuroradiology, University of Leipzig, Leipzig, Germany. ⁵Department of Neurology, University of Münster, Münster, Germany. ⁶Translational Centre for Regenerative Medicine, Leipzig, Germany.

Received: 17 October 2014 Accepted: 25 November 2014

Published online: 18 December 2014

References

1. Sudlow CL, Warlow CP (1997) Comparable studies of the incidence of stroke and its pathological types: results from an international collaboration. *International Stroke Incidence Collaboration*. *Stroke* 28(3):491–499
2. Vermeer SE, Longstreth WT Jr, Koudstaal PJ (2007) Silent brain infarcts: a systematic review. *Lancet Neurol* 6(7):611–619
3. Gorelick PB, Scuteri A, Black SE, Decarli C, Greenberg SM, Iadecola C, Launer LJ, Laurent S, Lopez OL, Nyenhuis D, Petersen RC, Schneider JA, Tzourio C, Arnett DK, Bennett DA, Chui HC, Higashida RT, Lindquist R, Nilsson PM, Roman GC, Selkoe FW, Seshadri S (2011) Vascular contributions to cognitive impairment and dementia: a statement for healthcare professionals from the American Heart Association/American Stroke Association. *Stroke* 42(9):2672–2713
4. Wardlaw JM, Smith C, Dichgans M (2013) Mechanisms of sporadic cerebral small vessel disease: insights from neuroimaging. *Lancet Neurol* 12(5):483–497
5. Hainsworth AH, Markus HS (2008) Do in vivo experimental models reflect human cerebral small vessel disease? A systematic review. *J Cereb Blood Flow Metab* 28(12):1877–1891
6. Jiwa NS, Garrard P, Hainsworth AH (2010) Experimental models of vascular dementia and vascular cognitive impairment: a systematic review. *J Neurochem* 115(4):814–828
7. Schreiber S, Bueche CZ, Garz C, Kropf S, Kuester D, Amann K, Heinze HJ, Goertler M, Reymann KG, Braun H (2011) Kidney pathology precedes and predicts the pathological cascade of cerebrovascular lesions in stroke prone rats. *PLoS One* 6(10):e26287
8. Schreiber S, Bueche CZ, Garz C, Kropf S, Angenstein F, Goldschmidt J, Neumann J, Heinze HJ, Goertler M, Reymann KG, Braun H (2012) The pathologic cascade of cerebrovascular lesions in SHRSP: is erythrocyte accumulation an early phase? *J Cereb Blood Flow Metab* 32(2):278–290
9. Bailey EL, Wardlaw JM, Graham D, Dominiczak AF, Sudlow CL, Smith C (2011) Cerebral small vessel endothelial structural changes predate hypertension in stroke-prone spontaneously hypertensive rats: a blinded, controlled immunohistochemical study of 5- to 21-week-old rats. *Neuropathol Appl Neurobiol* 37(7):711–726
10. Yoshino H, Sakurai T, Oizumi XS, Akisaki T, Wang X, Yokono K, Kondoh T, Kohmura E, Umentani K (2009) Dilation of perforating arteries in rat brain in response to systemic hypotension is more sensitive and pronounced than that of pial arterioles: simultaneous visualization of perforating and cortical vessels by in-vivo microangiography. *Microvasc Res* 77(2):230–233
11. Maillard P, Seshadri S, Beiser A, Himali JJ, Au R, Fletcher E, Carmichael O, Wolf PA, Decarli C (2012) Effects of systolic blood pressure on white-matter integrity in young adults in the Framingham Heart Study: a cross-sectional study. *Lancet Neurol* 11(12):1039–1047
12. de Leeuw FE, de Kleine M, Frijns CJ, Fijnheer R, van Gijn J, Kappelle LJ (2002) Endothelial cell activation is associated with cerebral white matter lesions in patients with cerebrovascular disease. *Ann N Y Acad Sci* 977:306–314
13. Cortina MG, Campello AR, Conde JJ, Ois A, Voustantinou A, Tellez MJ, Cuadrado E, Roquer J (2008) Monocyte count is an underlying marker of lacunar subtype of hypertensive small vessel disease. *Eur J Neurol* 15(7):671–676
14. van Dijk EJ, Prins ND, Vermeer SE, Vrooman HA, Hofman A, Koudstaal PJ, Breteler MM (2005) C-reactive protein and cerebral small-vessel disease: the Rotterdam Scan Study. *Circulation* 112(6):900–905
15. Schiffrin EL (2014) Immune mechanisms in hypertension and vascular injury. *Clin Sci (Lond)* 126(4):267–274
16. Bevins RA, Besheer J (2006) Object recognition in rats and mice: a one-trial non-matching-to-sample learning task to study recognition memory. *Nat Protoc* 1(3):1306–1311
17. Gattu M, Pauly JR, Boss KL, Summers JB, Buccafusco JJ (1997) Cognitive impairment in spontaneously hypertensive rats: role of central nicotinic receptors. *J Brain Res* 771(1):89–103
18. Moller K, Stahl T, Boltze J, Wagner DC (2012) Isolation of inflammatory cells from rat brain tissue after stroke. *Exp Transl Stroke Med* 4(1):20
19. Shivanandan A, Radenovic A, Sbalzarini IF (2013) MosaicIA: an ImageJ/Fiji plugin for spatial pattern and interaction analysis. *BMC Bioinformatics* 14:349
20. Block ML, Zecca L, Hong JS (2007) Microglia-mediated neurotoxicity: uncovering the molecular mechanisms. *Nat Rev Neurosci* 8(1):57–69
21. Ley K, Laudanna C, Cybulsky MI, Nourshargh S (2007) Getting to the site of inflammation: the leukocyte adhesion cascade updated. *Nat Rev Immunol* 7(9):678–689
22. Chakrabarti S, Chan CK, Jiang Y, Davidge ST (2012) Neuronal nitric oxide synthase regulates endothelial inflammation. *J Leukoc Biol* 91(6):947–956
23. Gianaros PJ, Greer PJ, Ryan CM, Jennings JR (2006) Higher blood pressure predicts lower regional grey matter volume: Consequences on short-term information processing. *Neuroimage* 31(2):754–765
24. Swan GE, Decarli C, Miller BL, Reed T, Wolf PA, Jack LM, Carmelli D (1998) Association of midlife blood pressure to late-life cognitive decline and brain morphology. *Neurology* 51(4):986–993
25. Scuteri A, Nilsson PM, Tzourio C, Redon J, Laurent S (2011) Microvascular brain damage with aging and hypertension: pathophysiological consideration and clinical implications. *J Hypertens* 29(8):1469–1477
26. Mitchell GF (2008) Effects of central arterial aging on the structure and function of the peripheral vasculature: implications for end-organ damage. *J Appl Physiol* (1985) 105(5):652–660
27. Franklin SS (2005) Arterial stiffness and hypertension: a two-way street? *Hypertension* 45(3):349–351
28. Fornal M, Wizner B, Cwynar M, Krolczyk J, Kwater A, Korbut RA, Grodzicki T (2014) Association of red blood cell distribution width, inflammation markers and morphological as well as rheological erythrocyte parameters with target organ damage in hypertension. *Clin Hemorheol Microcirc* 56(4):325–335
29. Sharp DS, Curb JD, Schatz IJ, Meiselman HJ, Fisher TC, Burchfiel CM, Rodriguez BL, Yano K (1996) Mean red cell volume as a correlate of blood pressure. *Circulation* 93(9):1677–1684
30. Pantoni L (2010) Cerebral small vessel disease: from pathogenesis and clinical characteristics to therapeutic challenges. *Lancet Neurol* 9(7):689–701
31. Jalal FY, Yang Y, Thompson J, Lopez AC, Rosenberg GA (2012) Myelin loss associated with neuroinflammation in hypertensive rats. *Stroke* 43(4):1115–1122

32. de Groot M, Verhaaren BF, de Boer R, Klein S, Hofman A, van der Lugt A, Ikram MA, Niessen WJ, Vernooij MW (2013) Changes in normal-appearing white matter precede development of white matter lesions. *Stroke* 44(4):1037–1042
33. Ennaceur A, Delacour J (1988) A new one-trial test for neurobiological studies of memory in rats. 1: Behavioral data. *Behav Brain Res* 31(1):47–59
34. Duering M, Zieren N, Herve D, Jouvent E, Reyes S, Peters N, Pachai C, Opherk C, Chabriet H, Dichgans M (2011) Strategic role of frontal white matter tracts in vascular cognitive impairment: a voxel-based lesion-symptom mapping study in CADASIL. *Brain* 134(Pt 8):2366–2375
35. den Heijer T, Launer LJ, Prins ND, van Dijk EJ, Vermeer SE, Hofman A, Koudstaal PJ, Breteler MM (2005) Association between blood pressure, white matter lesions, and atrophy of the medial temporal lobe. *Neurology* 64(2):263–267
36. Sabbatini M, Catalani A, Consoli C, Marletta N, Tomassoni D, Avola R (2002) The hippocampus in spontaneously hypertensive rats: an animal model of vascular dementia? *Mech Ageing Dev* 123(5):547–559
37. Russell VA, Sagvolden T, Johansen EB (2005) Animal models of attention-deficit hyperactivity disorder. *Behav Brain Funct* 1:9
38. Linthorst AC, Van den BM, De JW, Versteeg DH (1990) Electrically stimulated [3H]dopamine and [14C]acetylcholine release from nucleus caudatus slices: differences between spontaneously hypertensive rats and Wistar-Kyoto rats. *Brain Res* 509(2):266–272
39. Stavro GM, Ettenhofer ML, Nigg JT (2007) Executive functions and adaptive functioning in young adult attention-deficit/hyperactivity disorder. *J Int Neuropsychol Soc* 13(2):324–334
40. Baker JG, Williams AJ, Ionita CC, Lee-Kwen P, Ching M, Miletič RS (2012) Cerebral small vessel disease: cognition, mood, daily functioning, and imaging findings from a small pilot sample. *Dement Geriatr Cogn Dis Extra* 2:169–179
41. O'Sullivan M, Morris RG, Huckstep B, Jones DK, Williams SC, Markus HS (2004) Diffusion tensor MRI correlates with executive dysfunction in patients with ischaemic leukoaraiosis. *J Neurol Neurosurg Psychiatry* 75(3):441–447
42. Rostrup E, Gouw AA, Vrenken H, van Straaten EC, Ropele S, Pantoni L, Inzitari D, Barkhof F, Waldemar G (2012) The spatial distribution of age-related white matter changes as a function of vascular risk factors: results from the LADIS study. *Neuroimage* 60(3):1597–1607
43. Shi P, ez Freire C, Jun JY, Qi Y, Katovich MJ, Li Q, Sriramula S, Francis J, Sumners C, Raizada MK (2010) Brain microglial cytokines in neurogenic hypertension. *Hypertension* 56(2):297–303
44. Beard RS, Haines RJ, Wu KY, Reynolds JJ, Davis SM, Elliott JE, Malinin NL, Chatterjee V, Cha BJ, Wu MH, Yuan SY (2014) Non-muscle Myc is required for beta-catenin- and FoxO1-dependent downregulation of Cldn5 in IL-1beta-mediated barrier dysfunction in brain endothelial cells. *J Cell Sci* 127(Pt 8):1840–1853
45. Lim S, Bae E, Kim HS, Kim TA, Byun K, Kim B, Hong S, Im JP, Yun C, Lee B, Lee B, Park SH, Letterio J, Kim SJ (2012) TRAF6 mediates IL-1beta/LPS-induced suppression of TGF-beta signaling through its interaction with the type III TGF-beta receptor. *PLoS One* 7(3):e32705
46. Tummala PE, Chen XL, Sundell CL, Laursen JB, Hammes CP, Alexander RW, Harrison DG, Medford RM (1999) Angiotensin II induces vascular cell adhesion molecule-1 expression in rat vasculature: a potential link between the renin-angiotensin system and atherosclerosis. *Circulation* 100(11):1223–1229
47. Rouh RP, Damoiseaux JG, Lodder J, Theunissen RO, Knottnerus IL, Staals J, Henskens LH, Kroon AA, de Leeuw PW, Tervaert JW, van Oostenbrugge RJ (2012) Vascular inflammation in cerebral small vessel disease. *Neurobiol Aging* 33(8):1800–1806
48. Fukuda S, Yasu T, Kobayashi N, Ikeda N, Schmid-Schonbein GW (2004) Contribution of fluid shear response in leukocytes to hemodynamic resistance in the spontaneously hypertensive rat. *Circ Res* 95(1):100–108
49. Harrison DG, Marvar PJ, Titzel JM (2012) Vascular inflammatory cells in hypertension. *Front Physiol* 3:128
50. Senchenkova EY, Russell J, Kurmaeva E, Ostanin D, Granger DN (2011) Role of T lymphocytes in angiotensin II-mediated microvascular thrombosis. *Hypertension* 58(5):959–965
51. Kipnis J, Gadani S, Derecki NC (2012) Pro-cognitive properties of T cells. *Nat Rev Immunol* 12(9):663–669
52. Derecki NC, Cardani AN, Yang CH, Quinnes KM, Crihfield A, Lynch KR, Kipnis J (2010) Regulation of learning and memory by meningeal immunity: a key role for IL-4. *J Exp Med* 207(5):1067–1080
53. Kivisakk P, Mahad DJ, Callahan MK, Trebst C, Tucky B, Wei T, Wu L, Baekkevold ES, Lassmann H, Staugaitis SM, Campbell JJ, Ransohoff RM (2003) Human cerebrospinal fluid central memory CD4+ T cells: evidence for trafficking through choroid plexus and meninges via P-selectin. *Proc Natl Acad Sci U S A* 100(14):8389–8394
54. Gunstad J, Benitez A, Hoth KF, Spitznagel MB, McCaffery J, McGeary J, Kakos LS, Poppas A, Paul RH, Jefferson AL, Sweet LH, Cohen RA (2009) P-selectin 1087G/A polymorphism is associated with neuropsychological test performance in older adults with cardiovascular disease. *Stroke* 40(9):2969–2972
55. Mathew JP, Podgoreanu MV, Grocott HP, White WD, Morris RW, Stafford-Smith M, Mackensen GB, Rinder CS, Blumenthal JA, Schwinn DA, Newman MF (2007) Genetic variants in P-selectin and C-reactive protein influence susceptibility to cognitive decline after cardiac surgery. *J Am Coll Cardiol* 49(19):1934–1942
56. Suzuki H, Zweifach BW, Forrest MJ, Schmid-Schonbein GW (1995) Modification of leukocyte adhesion in spontaneously hypertensive rats by adrenal corticosteroids. *J Leukoc Biol* 57(1):20–26
57. Kossmann S, Schwenk M, Hausding M, Karbach SH, Schmidgen MI, Brandt M, Knorr M, Hu H, Kroller-Schon S, Schonfelder T, Grabbe S, Oelze M, Daiber A, Munzel T, Becker C, Wenzel P (2013) Angiotensin II-induced vascular dysfunction depends on interferon-gamma-driven immune cell recruitment and mutual activation of monocytes and NK-cells. *Arterioscler Thromb Vasc Biol* 33(6):1313–1319
58. Liu Y, Jacobowitz DM, Barone F, McCarron R, Spatz M, Feuerstein G, Hallenbeck JM, Siren AL (1994) Quantitation of perivascular monocytes and macrophages around cerebral blood vessels of hypertensive and aged rats. *J Cereb Blood Flow Metab* 14(2):348–352
59. Shao J, Nangaku M, Miyata T, Inagi R, Yamada K, Kurokawa K, Fujita T (2003) Imbalance of T-cell subsets in angiotensin II-infused hypertensive rats with kidney injury. *Hypertension* 42(1):31–38
60. van Weel V, Toes RE, Seghers L, Deckers MM, de Vries MR, Eilers PH, Sipkens J, Schepers A, Eefting D, van Hinsbergh WW, van Bockel JH, Quax PH (2007) Natural killer cells and CD4+ T-cells modulate collateral artery development. *Arterioscler Thromb Vasc Biol* 27(11):2310–2318
61. Calcinaghi N, Wyss MT, Jolivet R, Singh A, Keller AL, Winnik S, Fritschy JM, Buck A, Matter CM, Weber B (2013) Multimodal imaging in rats reveals impaired neurovascular coupling in sustained hypertension. *Stroke* 44(7):1957–1964
62. la Sala A, Pontecorvo L, Agresta A, Rosano G, Stabile E (2012) Regulation of collateral blood vessel development by the innate and adaptive immune system. *Trends Mol Med* 18(8):494–501
63. Rosenberg GA (2009) Matrix metalloproteinases and their multiple roles in neurodegenerative diseases. *Lancet Neurol* 8(2):205–216
64. Kronenberg G, Lippoldt A, Kempermann G (2007) Two genetic rat models of arterial hypertension show different mechanisms by which adult hippocampal neurogenesis is increased. *Dev Neurosci* 29(1–2):124–133
65. Pineda JR, Daynac M, Chicheportiche A, Cebrian-Silla A, Sii FK, Garcia-Verdugo JM, Boussin FD, Mouthon MA (2013) Vascular-derived TGF-beta increases in the stem cell niche and perturbs neurogenesis during aging and following irradiation in the adult mouse brain. *EMBO Mol Med* 5(4):548–562
66. Nordahl CW, Ranganath C, Yonelinas AP, Decarli C, Reed BR, Jagust WJ (2005) Different mechanisms of episodic memory failure in mild cognitive impairment. *Neuropsychologia* 43(11):1688–1697
67. Jonsson M, Edman A, Lind K, Rolstad S, Sjogren M, Wallin A (2010) Apathy is a prominent neuropsychiatric feature of radiological white-matter changes in patients with dementia. *Int J Geriatr Psychiatry* 25(6):588–595
68. Lawrence AJ, Patel B, Morris RG, MacKinnon AD, Rich PM, Barrick TR, Markus HS (2013) Mechanisms of cognitive impairment in cerebral small vessel disease: multimodal MRI results from the St George's cognition and neuroimaging in stroke (SCANS) study. *PLoS One* 8(4):e61014
69. Kloppenborg RP, Nederkoorn PJ, Grool AM, Vincken KL, Mali WP, Vermeulen M, van der Graaf Y, Geerlings MI (2012) Cerebral small-vessel disease and progression of brain atrophy: the SMART-MR study. *Neurology* 79(20):2029–2036
70. Cordonnier C, Al-Shahi SR, Wardlaw J (2007) Spontaneous brain microbleeds: systematic review, subgroup analyses and standards for study design and reporting. *Brain* 130(Pt 8):1988–2003
71. Rost NS, Rahman RM, Biffi A, Smith EE, Kanakis A, Fitzpatrick K, Lima F, Worrall BB, Meschia JF, Brown RD Jr, Brodt TG, Sorensen AG, Greenberg SM, Furie KL, Rosand J (2010) White matter hyperintensity volume is increased in small vessel stroke subtypes. *Neurology* 75(19):1670–1677

72. Topakian R, Barrick TR, Howe FA, Markus HS (2010) Blood brain barrier permeability is increased in normal-appearing white matter in patients with lacunar stroke and leucoaraiosis. *J Neurol Neurosurg Psychiatry* 81(2):192-197
73. Papma JM, de Groot M, de Koning I, Mattace-Raso FU, van der Lugt A, Vernooij MW, Niessen WJ, van Swieten JC, Koudstaal PJ, Prins ND, Smits M (2014) Cerebral small vessel disease affects white matter microstructure in mild cognitive impairment. *Hum Brain Mapp* 35(6):2836-2851
74. Simpson JE, Fernando MS, Clark L, Ince PG, Matthews F, Forster G, O'Brien JT, Barber R, Kalaria RN, Brayne C, Shaw PJ, Lewis CE, Wharton SB (2007) White matter lesions in an unselected cohort of the elderly: astrocytic, microglial and oligodendrocyte precursor cell responses. *Neuropathol Appl Neurobiol* 33(4):410-419
75. Ekonomou A, Johnson M, Perry RH, Perry EK, Kalaria RN, Minger SL, Ballard CG (2012) Increased neural progenitors in individuals with cerebral small vessel disease. *Neuropathol Appl Neurobiol* 38(4):344-353

doi:10.1186/s40478-014-0169-8

Cite this article as: Kaiser *et al.*: Spontaneous white matter damage, cognitive decline and neuroinflammation in middle-aged hypertensive rats: an animal model of early-stage cerebral small vessel disease. *Acta Neuropathologica Communications* 2014 **2**:169.

**Submit your next manuscript to BioMed Central
and take full advantage of:**

- Convenient online submission
- Thorough peer review
- No space constraints or color figure charges
- Immediate publication on acceptance
- Inclusion in PubMed, CAS, Scopus and Google Scholar
- Research which is freely available for redistribution

Submit your manuscript at
www.biomedcentral.com/submit

