# **STUDY PROTOCOL**

# Cervical collar use following anterior cervical hybrid surgery: protocol for a prospective randomized, time-controlled trial

Junbo He<sup>1+</sup>, Qingyu Liu<sup>2+</sup>, Zijiao Yang<sup>2</sup>, Hao Liu<sup>1</sup>, Tingkui Wu<sup>1</sup>, Chen Ding<sup>1</sup>, Kangkang Huang<sup>1</sup> and Beiyu Wang<sup>1\*</sup>

# Abstract

**Introduction** Cervical hybrid surgery (HS) combines anterior cervical discectomy and fusion (ACDF) and cervical disc arthroplasty (CDA) to establish an individualized surgical plan for patients with multiple cervical disc degenerative diseases. In order to maintain the stability of the spine after HS, an external cervical collar is often used. However, there is still controversy regarding the importance of a cervical collar following surgery. This study aims to determine whether the cervical collar is effective and how long it should be worn after surgery.

**Methods** This is a randomized, single-center, prospective, parallel-controlled trial. Eligible participants will be selected according to the inclusion and exclusion criteria. The primary outcome is the neck disability index, which will be evaluated before surgery and at one week, 3 weeks, 6 weeks, 3 months, 6 months, and 12 months following surgery. The secondary outcomes consist of the Japanese Orthopedic Association Scores, MOS 36-item short-form health survey (SF-36), visual analog scale, Pittsburgh Sleep Quality Index (PSQI), Bazaz dysphagia scoring system, Falls Efficacy Scale, cervical collar satisfaction score, neck soft tissue assessment, and Braden Scale, as well as radiologic assessments for cervical lordosis, disc height of the operative levels, fusion rate, range of motion (ROM), and complications including anterior bone loss, prosthesis migration, and heterotopic ossification. The clinical and radiologic examinations were performed by investigators with no therapeutic relationship with the individual patient. All radiographs were examined by one independent radiologist.

**Ethics and dissemination** The results of this study will be published in peer-reviewed journals and presented at conferences. Upon completion of this trial, our findings could provide an appropriate cervical collar-wearing guideline for patients receiving HS.

Trial registration ChiCTR.org.cn ChiCTR2000033002. Registered on 2020–05-17.

<sup>†</sup>Junbo He and Qingyu Liu have contributed equally to this work and share first authorship.

\*Correspondence:

Beiyu Wang

dove-baker@163.com

<sup>1</sup> Department of Orthopedic Surgery, Orthopedic Research Institute, West China Hospital, Sichuan University, No. 37 Guo Xue Rd, Chengdu 610041, China

<sup>2</sup> West China School of Medicine, Sichuan University, Chengdu, China

# Introduction

Cervical disc degeneration disease (CDDD), including cervical radiculopathy and myelopathy, is a common diagnosis among adult patients and causes significant disability and loss of productivity [1]. Anterior cervical discectomy and fusion (ACDF) was first introduced by Smith, Robinson [2] and Cloward in the 1950s [3] and has been considered the standard treatment for CDDD. ACDF can be utilized to decompress the anterior spinal cord and preserve the stability of the spinal column;



© The Author(s) 2023. **Open Access** This article is licensed under a Creative Commons Attribution 4.0 International License, which permits use, sharing, adaptation, distribution and reproduction in any medium or format, as long as you give appropriate credit to the original author(s) and the source, provide a link to the Creative Commons licence, and indicate if changes were made. The images or other third party material in this article are included in the article's Creative Commons licence, unless indicated otherwise in a credit line to the material. If material is not included in the article's Creative Commons licence and your intended use is not permitted by statutory regulation or exceeds the permitted use, you will need to obtain permission directly from the copyright holder. To view a copy of this licence, visit http://creativecommons.org/licenses/by/A.0/. The Creative Commons Public Domain Dedication waiver (http://creativecommons.org/publicdomain/zero/1.0/) applies to the data made available in this article, unless otherwise stated in a credit line to the data.



# **Open Access**

however, multilevel ACDF may have a high risk of adjacent segment degeneration (ASD) [4–7]. Cervical disc arthroplasty (CDA) has been shown to be a safe and effective alternative to ACDF. In addition to maintaining physiologic motion, CDA can also restore disc height and some viscoelastic properties, ensure cervical segment mobility, as well as allow earlier return to normal activity [8]. Moreover, the incidence of ASD is significantly lower in patients that underwent ACDF. Nevertheless, the CDA approach is more expensive, and surgical indications are more restrictive [9]. Therefore, cervical hybrid surgery (HS) was proposed by combining ACDF and CDA in treating different levels to provide a better chance for cervical range of motion (ROM) protection and spinal reconstruction [10, 11].

Postoperative collar use provides several advantages, including the restriction of neck flexion, extension, lateral tilt, and rotation [12], and immobilization also reduces pain and provides spinal stability [13, 14], which makes it possible to reduce the risk of complications such as graft subsidence, displacement, and resorption [15-17]. Patients who undergo ACDF are always recommended to wear cervical collars to achieve the results mentioned above, while patients who undergo CDA are theoretically not required to wear collars since the implant prosthesis needs to maintain a physiological range of motion [18]. Collar usage after ACDF has been the subject of various studies in the literature, but there is no consensus on whether collars should be used. Some studies have suggested that collars restrict excess motion and are associated with improved postoperative outcomes [19–21]. In a prospective randomized controlled trial with patients receiving ACDF, the postoperative use of a cervical collar for the first six weeks was associated with a significantly lower neck disability index (NDI) [19]. However, several studies have reported different findings [22-26]. A Randomized clinical trial showed no statistically significant differences between braced and non-braced groups in NDI after 6 weeks post-operation [22, 25]. There was no statistically significant difference in 1-year postoperative Neck Disability Index scores between the brace and nobrace groups according to a prospective randomized control trial for patients who underwent ACDF [23]. Indeed, collar usage was correlated with a higher risk of pressure ulcers [12, 14], swallowing difficulty [27], coughing [28], and even marginal mandibular nerve palsy with longterm sensory degradation [29]. According to the questionnaires assessing the collar patterns of spine surgeons from 2009 to 2021 [30–32], surgeons may continue to use rigid collars primarily due to a lack of quality evidence directly comparing outcomes with or without bracing.

As a result, postoperative cervical collar use remains controversial, demonstrating the necessity of further research into the effects of collar use on clinical and radiographic outcomes after HS. The aim of this prospective, randomized control study was to investigate prospective physical, functional, and quality of life-related outcomes of patients undergoing HS, accompanied by the use of cervical collars for different periods of time.

# Methods

# Study design

This single-center, exploratory, prospective randomized controlled trial will be carried out at the West China Hospital of Sichuan University. Patients who fulfill study entry criteria will be randomly assigned to wear no collar, wear it for 3 weeks, wear it for 6 weeks, and wear it for 12 weeks at a ratio of 1:1:1:1. The study design and protocol were approved by the Ethics Committee on Biomedical Research, West China Hospital of Sichuan University. SPIRIT reporting guidelines were adhered to in this protocool [33].

#### **Study participants**

Eligible participants must be between 18 and 60 years old and will receive continuous double or multilevel cervical hybrid surgery. Patients will be identified and recruited by JH on the day of admission. The study will provide both oral and written information, followed by the acquisition of signed informed consent by a designated spinal surgeon. Patients with systemic metabolic diseases, severe osteoporosis, unstable or abnormal anatomy of the cervical spine or severe stenosis of the cervical spinal canal on imaging, trauma, infection and tumor, and mental illness; participants diagnosed with mental illness or in vulnerable groups, those who underwent surgery for cervical vertebrae, or those who participated in other research projects will be excluded. CDA will be performed at the segment without cervical instability, defined as sagittal plane translation  $\leq$  3.5 mm and sagittal plane angulation  $\leq 20^{\circ}$ . The contraindications for CDA include an absence of motion  $\geq 2^{\circ}$  and facet joint degeneration. ACDF will be chosen if radiographic signs of instability, bridging osteophytes, and facet degeneration are observed.

# **Randomization and intervention**

Upon the establishment and documentation of baseline data, patients shall be allocated into four groups through a random number table generated by QL in the subsequent manner: Group 1 (no cervical collar), Group 2 (cervical collar for 3 weeks), Group 3 (cervical collar

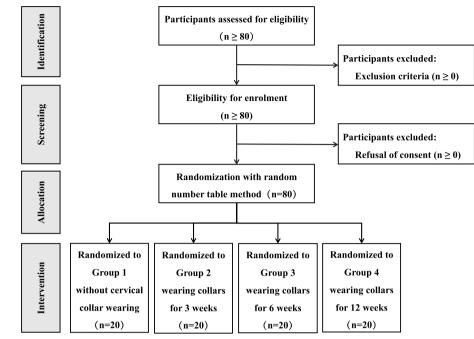

Fig. 1 Flow diagram

for 6 weeks), and Group 4 (cervical collar for 12 weeks). Each group will consist of 20 patients, as shown in Fig. 1. When wearing a cervical collar (Aspen, Vista), it is mandatory for all patients to conform to the suitable height and circumference while maintaining eye level, restricted mobility, and absence of discomfort. It may be necessary to terminate the study if the principal investigator determines there is an unacceptable risk of serious adverse effects.

# **Concealment mechanism and implementation**

An allocation sequence is enclosed in an envelope with a unique identification number to conceal it. Prior to the point of allocation, both participants and the recruiter (JH) would be unaware of the treatment assignment. The intervention will be assigned by HL, who will be blinded to the randomization file.

# Sample size calculation

The sample size was calculated based on the data results of previous research. The target sample size was 80 (20 in each group). The sample size was calculated assuming NDI means of 10.0 for patients with collars and 5.00 for patients without collars after HS and a standard deviation of 5.00 [23–25], with 5% significance (a=0.005) and 90% power (b=0.90) and considering a dropout rate of 20%. The sample size was calculated using PASS 15 software.

## Blinding

After randomization, patients will not be blinded to whether they will wear a cervical collar. Except for the follow-up personnel, other researchers—including the statisticians, outcome assessors, and data analysts will all be blinded to the group assignments. The follow-up personnel will not be involved in the outcome assessment or data analysis. The design is open label with outcome assessors, data analysts being blinded, so unblinding will not occur.

#### Surgical operation

The same senior spine surgeon will carry out all surgeries. Patients will receive general anesthesia before surgery using the common right-sided anterior cervical approach with their necks in a neutral position. An anterior technique will be used to perform discectomy and decompression at the index level by removing osteophytes, the posterior longitudinal ligament, and disc tissues. A decompression procedure will be initially performed if the degenerative segment is more severe. For CDA, after preparing end plates and disc space with burrs, tests, implant tests, and rail cutter guide. Next, the channels in the end plates and a Prestige LP disc of the proper size will be installed (Medtronic Sofamor Danek, Memphis, TN, USA). For the ACDF approach, the intervertebral space will be filled using Zero-P (Synthes, Oberdorf, Switzerland) implants

packed with tricalcium phosphate or locally removed bone. All prostheses will be implanted with the aid of fluoroscopy.

## Outcomes

# Primary outcome

We chose the Neck Disability Index (NDI) functional score as the primary study endpoint. The NDI was proven to have better reliability, validity, and responsiveness for self-rated disability for postoperative patients [34]. The NDI will be evaluated postoperatively and at the 1<sup>st</sup> week, 3<sup>rd</sup> week, 6<sup>th</sup> week, 3<sup>rd</sup> month, 6<sup>th</sup> month, and 12<sup>th</sup> month after surgery. The NDI consists of ten items, including pain intensity, personal care, lifting, sleep, driving, recreation, headaches, concentration, reading, and work. Each item is scored out of 5 for a maximum total score of 50. Neck functions will be assessed by this score for all patients [35].

#### Secondary outcomes

The secondary outcomes will include clinical, radiologic, and complication assessments. The assessment will be conducted prior to the operation and subsequently after the operation, continuing up to a period of 12 months post-operation or until the conclusion of the study (Table 1 and Fig. 2). The clinical and radiologic examinations will be performed by investigators who have no therapeutic relationship with the individual patient. All radiographs will be examined independently by one radiologist.

Table 1 Data collection

Variables	Baseline	Follow-ups							
	Preoperation	1 <sup>st</sup> week	3 <sup>rd</sup> week	6 <sup>th</sup> week	3 <sup>rd</sup> month	6 <sup>th</sup> month	12 <sup>th</sup> month		
Screening for inclusion and exclusion criteria	$\checkmark$								
Informed consent	$\checkmark$								
Randomization	$\checkmark$								
Baseline demographics	$\checkmark$								
Information collected through telephone follo	w-up/subjective sc	ales							
NDI	$\checkmark$	$\checkmark$	$\checkmark$	$\checkmark$	$\checkmark$	$\checkmark$	$\checkmark$		
JOA	$\checkmark$	$\checkmark$	$\checkmark$	$\checkmark$	$\checkmark$	$\checkmark$	$\checkmark$		
VAS	$\checkmark$	$\checkmark$	$\checkmark$	$\checkmark$	$\checkmark$	$\checkmark$	$\checkmark$		
PSQI	$\checkmark$	$\checkmark$	$\checkmark$	$\checkmark$	$\checkmark$	$\checkmark$	$\checkmark$		
BDS	$\checkmark$	$\checkmark$	$\checkmark$	$\checkmark$	$\checkmark$	$\checkmark$	$\checkmark$		
FES	$\checkmark$	$\checkmark$	$\checkmark$	$\checkmark$	$\checkmark$	$\checkmark$	$\checkmark$		
Information collected through questionnaire for	ollow-up/subjectiv	e scales							
SF-36	$\checkmark$	$\checkmark$	$\checkmark$	$\checkmark$	$\checkmark$	$\checkmark$	$\checkmark$		
Cervical collar satisfaction score		$\checkmark$	$\checkmark$	$\checkmark$	$\checkmark$	$\checkmark$	$\checkmark$		
Information collected through physical examin	nation/objective sc	ales							
Neck soft tissue assessment	$\checkmark$	$\checkmark$	$\checkmark$	$\checkmark$	$\checkmark$	$\checkmark$	$\checkmark$		
Braden Scale		$\checkmark$	$\checkmark$	$\checkmark$	$\checkmark$	$\checkmark$	$\checkmark$		
Information collected through radiologic exam	ninations								
Cervical lordosis	$\checkmark$	$\checkmark$		$\checkmark$	$\checkmark$	$\checkmark$	$\checkmark$		
ROM of C2-C7	$\checkmark$	$\checkmark$		$\checkmark$	$\checkmark$	$\checkmark$	$\checkmark$		
Disc angle of the operative levels	$\checkmark$	$\checkmark$		$\checkmark$	$\checkmark$	$\checkmark$	$\checkmark$		
ROM of the operative levels	$\checkmark$	$\checkmark$		$\checkmark$	$\checkmark$	$\checkmark$	$\checkmark$		
ROM of the adjacent levels	$\checkmark$	$\checkmark$		$\checkmark$	$\checkmark$	$\checkmark$	$\checkmark$		
Disc height of the operative levels	$\checkmark$	$\checkmark$		$\checkmark$	$\checkmark$	$\checkmark$	$\checkmark$		
Fusion rate		$\checkmark$		$\checkmark$	$\checkmark$	$\checkmark$	$\checkmark$		
Complications									
Anterior bone loss		$\checkmark$	$\checkmark$	$\checkmark$	$\checkmark$	$\checkmark$	$\checkmark$		
Prosthesis migration		$\checkmark$	$\checkmark$	$\checkmark$	$\checkmark$	$\checkmark$	$\checkmark$		
Heterotopic ossification		$\checkmark$	$\checkmark$	$\checkmark$	$\checkmark$	$\checkmark$	$\checkmark$		

JOA Japanese Orthopedic Association, NDI Neck Disability Index, VAS visual analog scale, PSQI Pittsburgh Sleep Quality Index, BDS Bazaz dysphagia scoring system, FES Falls Efficacy Scale, SF-36 MOS 36-item short-form health survey, ROM range of motion

	STUDY PERIOD							
	Enrolment	Allocation			Follow-up	-		Close-out
TIMEPOINT	Day -7 to -1	Day 0 (operation)	1 <sup>st</sup> week	3 <sup>rd</sup> week	6 <sup>th</sup> week	3 <sup>rd</sup> month	6 <sup>th</sup> month	12 <sup>th</sup> month
Screeningfor inclusion and exclusion criteria	Х							
Informed consent	Х							
Randomization		Х						
INTERVENTIONS:								
Group 1 without cervical collar wearing								
Group 2 wearing collars for 3 weeks			+	+				
Group 3 wearing collars for 6 weeks			+					
Group 4 wearing collars for 12 weeks			+			+		
ASSESSMENTS:								
Baseline demographics	Х							
Physical examination	+							
Patient self-reported outcome	+							
Imaging examination	+							+
Intraoperativeadverse events		Х						
Postoperative complications			+					+

Fig. 2 SPIRIT figure of this trial

# Clinical examinations Subjective scales

- 1. JOA: The JOA score is used to evaluate the neurological status of patients with myelopathy. The JOA of the cervix has 4 main parts: upper and lower limb motor function and sensory and bladder function [35, 36].
- 2. SF-36: In addition to the JOA, SF-36 is intended to serve as a general health status indicator. The validity and reliability of the SF-36 have also been established in patients with cervical myelopathy [37].
- 3. VAS: VAS scores will be used to assess neck and upper limb pain in all patients [38].
- 4. Pittsburgh Sleep Quality Index, PSQI: The PSQI is considered an accepted reference or gold standard for self-perceived sleep quality [39].
- 5. The Bazaz dysphagia scoring system.
- Falls Efficacy Scale: It is designed to measure selfperceived fear of falling during l4 common activities [40].
- 7. Cervical collar satisfaction score: It is designed to evaluate whether participants are content with cervical collars use.

# **Objective scales**

8. Neck soft tissue assessment and the Braden Scale will be used to evaluate Neck soft tissue injury extent within 10 cm around the collar position of patients in the collar groups [41] (Table 1 and Fig. 2).

## Radiologic examinations

- 9. Cervical lordosis: It was defined as the angle between the inferior end plate of C2 and the inferior end plate of C7. Patients need to take radiographs of the cervical spine function position.
- Disc height of the operative levels: Intervertebral space height equals one-third of the sum of anterior intervertebral space height, middle intervertebral space height and posterior intervertebral space height (Fig. 3)
- 11. Cobb angle and ROM (Table 2 and Fig. 3) [42, 43].
- 12. Bony fusion: Bony fusion is defined as continuous trabecular bone formation on cervical vertebrae reconstruction CT, cervical intervertebral range of

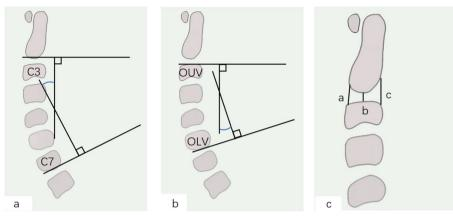

**Fig. 3** Measurement of cervical lordosis, disc angle of the operative levels, ROM, and disc height of the operative levels. **1a** Angle of C2-C7 Cobb includes drawing a line either parallel to the inferior endplate of C2 or another line parallel to the inferior endplate of C7. Perpendicular lines are then drawn from each of the 2 lines noted above, and the angle subtended between the crossing of the perpendicular lines is the cervical curvature angle. **1b** A line was drawn either parallel to the superior endplate of the operative upper vertebra (OUV) or another line was drawn parallel to the inferior endplate of the operative lower vertebra body (OLV). Perpendicular lines are then drawn from each of the 2 lines noted above, and the angle subtended between the crossing of the perpendicular lines are then drawn from each of the 2 lines noted above, and the angle subtended between the crossing of the perpendicular lines is the cervical curvature angle. The ROM is defined as the difference in Cobb angle between flexion and extension in lateral radiographs. **1c** The intervertebral space height equals one-third of the sum of the anterior intervertebral space height (a), middle intervertebral space height (b), and posterior intervertebral space height (c). Intervertebral space height = (a + b + c)/3

Table 2	The measurement method of Cobb angle and ROM	

Items	Definitions
Cobb angle	The angle between the lower endplate of the upper vertebral body and the upper endplate of the lower vertebral body
ROM	The difference in Cobb angle between full flexion and extension in lateral radiographs
ROM of the operative levels	The difference in Cobb angle of the operative levels between full flexion and exten- sion in lateral radiographs
ROM of the adjacent levels	ROM of the adjacent (upper and lower) levels of operative levels

ROM range of motion

motion of full extension and flexion of less than 2° and radiolucency covering the implant's outer surfaces of less than 50%. All criteria must be met for a joint to be considered effectively fused [44, 45].

## Complications

- 13. Anterior bone loss: It was as a combined standard of the percentage of the endplate length and implant subsidence [44] (Table 1).
- 14. Prosthesis migration: It was defined as the sum of the change in the height of the cranial and caudal vertebral body between the immediate postoperative and follow-up situations on lateral radiographs. A level was classified as subsided if the measured subsidence was>2 mm. Anteroposterior migration is defined as the sum of the cranial and caudal translation of the prosthesis with

respect to the corresponding endplates between the immediate postoperative and follow-up situations on lateral radiographs. A prosthesis was classified as migrated if the anteroposterior migration was > 3 mm [45].

15. Heterotopic ossification (HO): HO at the index level will be evaluated using the scoring system established by Mehren et al. [46] (Table 1).

## Data collection

To ensure a satisfactory follow-up rate, we chose telephone follow-up to evaluate the NDI, JOA, VAS, Pittsburgh sleep quality index, the Bazaz dysphagia scoring system, Falls Efficacy Scale, and cervical collar satisfaction score. Since responding to many items is timeconsuming for patients, the SF-36 health survey will be collected through questionnaires. When collecting data, the repeated parts will be asked only once to lower the confusion and improve the follow-up rate. Complications and cervical imaging parameters need to be evaluated through radiographs and CT. For a higher follow-up rate, healthcare professionals are to be reminded regularly (Table 1 and Fig. 2).

### Follow-up time

Clinical data were collected preoperatively and at routine postoperative intervals of 1, 3, 6 weeks, 3, 6, and 12 months, as well as at the last follow-up visit. Radiographs and CT scans were routinely taken preoperatively and at postoperative intervals of 1, 3, and 6 weeks and 3, 6, and 12 months as well as at the last follow-up period.

#### **Oversight and supervision**

The study is under the supervision of the research team, comprising orthopedic surgeons, radiologists, data analysts, and other pertinent staff. In terms of research quality control and quality assurance, the primary research team members will convene on a monthly basis to ensure the smooth operation of the trial.

#### Data monitoring

An independent committee will monitor data annually. Any event that has a reasonable, causal relationship to the study intervention, including pressure ulcers, mild swallowing difficulty, coughing, muscle stiffness, nerve palsy, pseudarthrosis, and vertebral body collapse, will be deemed an adverse event and promptly reported to investigators for evaluation. In accordance with the stipulations pertaining to anticipated, severe, and causal occurrences, adverse events are thoroughly recorded, fully processed, tracked, and reported to the Ethics Committee promptly until properly resolved or stable. The principal investigator will conduct a cumulative review of all adverse events once a guarter and convenes an investigator meeting to assess the risks and benefits of the study when necessary. No formal audit is scheduled for this trial.

#### Statistical analysis

We used SPSS version 20.0 (IBM Corp, Armonk, NY, USA) for standard statistical analyses. Quantitative variables are presented as the mean±standard deviation when normality is met. We used one-way analysis of variance (ANOVA) to compare quantitative data. If p < 0.5 for ANOVA, LSD or Dunnett's test was used to compare means. Chi-square analysis or Fisher's exact test was used to compare qualitative data, and paired sample *t*-tests were used for the same group. Comparisons of unidirectional orderly data were analyzed using the Wilcoxon signed-rank test. Two-sided *P* values were reported

when comparing differences between the 2 groups. P value < 0.05 was considered of statistical significance.

#### **Dissemination plan**

The trials results will be communicated through the presentation at academic conferences and publication in peer-reviewed medical literature.

## Discussion

External cervical brace fixation is often performed after anterior cervical surgery to provide biomechanical support to maintain spinal physiological curvature and stability, avoiding complications such as laryngeal edema and hematoma [47, 48]. There is still some debate regarding whether cervical collars should be used following surgery [24]. Previous studies have shown that the use of a cervical collar can reduce the risk of graft nonunion, graft displacement and sinking. At the same time, it can also restrict neck movement, providing spinal stability, reducing pain, and even increasing the sense of security in patients [20, 49]. Despite these benefits, some researchers have contested their validity. In their study, they found that patients with cervical pain that did not wear a cervical collar did not have a lower VAS score than those who wore a collar for 2 weeks. Moreover, the JOA score, SF-36, ROM, anterior convex angle, and complications were comparable between these two groups [50, 51]. In addition, wearing cervical collars can also bring many complications to patients, such as skin injuries skin ulcers, impaired daily activities and sleep, and decreased lung capacity and function [52-54].

Because there are no scientific clinical trials verifying the efficacy of cervical collars after hybrid surgery [20, 24, 26, 55–57], to explore the effect of wearing neck braces after undergoing hybrid surgery and discuss the best wearing time for recovery, we designed this randomized controlled trial, hoping to gain scientific and accurate results about the physical, functional, and quality of liferelated outcomes of patients.

The process of osseointegration involves the direct structural and functional connection between living bone and the implant. This is normally initiated 6 weeks postoperatively, while the bone-graft bone bridge forms in around 3-month time. Therefore, most complications, including graft subsidence and loss of cervical lordosis appear during the first 6 weeks following surgery [58–60]. Thus, 3 months post-surgery is a critical time for recovery. In that case, the collar immobilization times were all set within 3 months post-surgery. Then, we adjusted the wearing time of the cervical collar to 3 weeks, 6 weeks, and 12 weeks.

Previous studies have merely selected NDI, SF-36, bone fusion rate, and imaging methods to observe the

results of cervical collar wearing [20, 23–25]. In addition to selecting NDI as the primary outcome, we also designed detailed secondary indicators to monitor the possible complications caused by collar use. For instance, the JOA and the Bazaz dysphagia scoring system scoring system will be used to assess the impact of cervical collars on patients' daily life, while patients' sleep quality will be monitored using the PSQI. Moreover, the cervical collar satisfaction score is designed to evaluate the feelings of patients with cervical collars from a subjective perspective.

Compared with previous studies [20, 23-25], we have added more details since our follow-up time may be extended to up to one year. Moreover, we used a variety of methods to evaluate the effectiveness of neck braces. Since patients often cannot return for reassessments, we opted to use phone calls for follow-ups. Radiographs and CT scans are necessary to evaluate complications and cervical imaging parameters; thus, we would allow such patients to have it done at their local hospitals. To guarantee a rigorous scientific study, patients will be screened strictly in accordance with the inclusion and exclusion criteria. Next, physicians will teach each patient how to correctly wear their neck braces to avoid unnecessary impacts on the ultimate findings. Finally, for patients who are not wearing neck braces, it is imperative that we explain the reasons in detail to reduce the placebo effect.

Nevertheless, there are several limitations to our study design. First, our trial is a single-center study; therefore, generalizing our findings to other centers should be done cautiously. Second, patients cannot be blinded in our study since the intervention is evident.

In summary, our study aims to utilize a rigorous design to comprehensively explore the effectiveness of cervical collar use by assessing various outcome measures following hybrid surgery. As a result of this trial, the feasibility of the protocol will be assessed, and a postoperative recovery strategy that is more considerate of patients and minimizes complications will be developed.

# **Trial status**

Recruitment began in June of 2020. Recruitment is expected to be complete by June 2023. The current Protocol version is 2.0, dated 4/1/20.

#### Authors' contributions

HL, CD, and BW conceptualized the project and obtained funding. JH and QL provided equal contributions to this study, both designed the study and prepared the manuscript. ZY, TW, and KH helped to improve the study design and critically refine the manuscript. All authors read and approved the final version of the article.

#### Funding

The study was funded by research grants from the Department of Science and Technology of Sichuan Province, China (grant NO. 2019YFQ0002). The study

design, data collection, analysis, interpretation, report writing, and decision to submit the article for publication were conducted independently of the funding agency.

#### Availability of data and materials

The datasets analyzed during the current study and statistical code are available from the corresponding author on reasonable request, as is the full protocol.

#### Declarations

#### Ethics approval and consent to participate

The study protocol was approved by the institutional ethics committee of West China Hospital of Sichuan University (Project License number: WCH2020049), and all patients signed informed consent. Modifications to the protocol will have to be presented to the local ethics committee and must be approved before the study can be registered. The trial register will be updated and any deviations from the Protocol will be fully documented using a breach report form.

#### **Competing interests**

The authors declare that they have no competing interests.

Received: 9 March 2023 Accepted: 24 May 2023 Published online: 16 June 2023

#### References

- Mansfield M, Smith T, Spahr N, Thacker M. Cervical spine radiculopathy epidemiology: a systematic review. Musculoskeletal Care. 2020;18(4):555–67.
- 2. Dibsie LG. Clearing cervical spine injuries: a discussion of the process and the problems. Crit Care Nurs Q. 1998;21(2):36–41.
- Smith GW, Robinson RA. The treatment of certain cervical-spine disorders by anterior removal of the intervertebral disc and interbody fusion. J Bone Joint Surg Am. 1958;40-A(3):607–24.
- Cloward RB. The anterior approach for removal of ruptured cervical disks. J Neurosurg. 1958;15(6):602–17.
- Goffin J, Geusens E, Vantomme N, Quintens E, Waerzeggers Y, Depreitere B, et al. Long-term follow-up after interbody fusion of the cervical spine. J Spinal Disord Tech. 2004;17(2):79–85.
- Matsumoto M, Okada E, Ichihara D, Watanabe K, Chiba K, Toyama Y, et al. Anterior cervical decompression and fusion accelerates adjacent segment degeneration: comparison with asymptomatic volunteers in a ten-year magnetic resonance imaging follow-up study. Spine (Phila Pa 1976). 2010;35(1):36–43.
- Elsawaf A, Mastronardi L, Roperto R, Bozzao A, Caroli M, Ferrante L. Effect of cervical dynamics on adjacent segment degeneration after anterior cervical fusion with cages. Neurosurg Rev. 2009;32(2):215–24.
- Cho SK, Riew KD. Adjacent segment disease following cervical spine surgery. J Am Acad Orthop Surg. 2013;21(1):3–11.
- Hou Y, Nie L, Pan X, Si M, Han Y, Li J, et al. Effectiveness and safety of Mobi-C for treatment of single-level cervical disc spondylosis: a randomised control trial with a minimum of five years of follow-up. Bone Joint J. 2016;98-B(6):829–33.
- Findlay C, Ayis S, Demetriades AK. Total disc replacement versus anterior cervical discectomy and fusion: a systematic review with meta-analysis of data from a total of 3160 patients across 14 randomized controlled trials with both short- and medium- to long-term outcomes. Bone Joint J. 2018;100-B(8):991–1001.
- Michalopoulos GD, Bhandarkar AR, Jarrah R, Yolcu YU, Alvi MA, Ghaith AK, et al. Hybrid surgery: a comparison of early postoperative outcomes between anterior cervical discectomy and fusion and cervical disc arthroplasty. J Neurosurg Spine. 2022;36(4):575–84.
- Zang L, Ma M, Hu J, Qiu H, Huang B, Chu T. Comparison of hybrid surgery incorporating anterior cervical discectomy and fusion and artificial arthroplasty versus multilevel fusion for multilevel cervical spondylosis: a meta-analysis. Med Sci Monit. 2015;21:4057–67.

- Webber-Jones JE, Thomas CA, Jr Bordeaux RE. The management and prevention of rigid cervical collar complications. Orthop Nurs. 2002;21(4):19– 27. https://doi.org/10.1097/00006416-200207000-00004.
- 14 Lunsford TR, Davidson M, Lunsford BR. The effectiveness of four contemporary cervical orthoses in restricting cervical motion. J Prosthet Orthot. 1994;6(4):93–6.
- Miller CP, Bible JE, Jegede KA, Whang PG, Grauer JN. The effect of rigid cervical collar height on full, active, and functional range of motion during fifteen activities of daily living. Spine (Phila Pa 1976). 2010;35(26):E1546–52.
- Marbacher S, Hidalgo-Staub T, Kienzler J, Wüergler-Hauri C, Landolt H, Fandino J. Long-term outcome after adjacent two-level anterior cervical discectomy and fusion using stand-alone plasmaphore-covered titanium cages. J Neurol Surg A Cent Eur Neurosurg. 2015;76(3):199–204.
- Nanda A, Sharma M, Sonig A, Ambekar S, Bollam P. Surgical complications of anterior cervical diskectomy and fusion for cervical degenerative disk disease: a single surgeon's experience of 1,576 patients. World Neurosurg. 2014;82(6):1380–7.
- Ha S-K, Park J-Y, Kim S-H, Lim D-J, Kim S-D, Lee S-K. Radiologic Assessment of Subsidence in Stand-Alone Cervical Polyetheretherketone (PEEK) Cage. J Korean Neurosurg Soc. 2008;44(6):370–4.
- 19 Shafi K, Kim AG, Qureshi S. Cervical Disk arthroplasty: surgical technique. Clin Spine Surg. 2022;35:436–9.
- Abbott A, Halvorsen M, Dedering A. Is there a need for cervical collar usage post anterior cervical decompression and fusion using interbody cages? A randomized controlled pilot trial. Physiother Theory Pract. 2013;29(4):290–300.
- Zhang S, Wortley M, Clowers K, Krusenklaus JH. Evaluation of efficacy and 3D kinematic characteristics of cervical orthoses. Clin Biomech (Bristol, Avon). 2005;20(3):264–9.
- 22. Schneider AM, Hipp JA, Nguyen L, Reitman CA. Reduction in head and intervertebral motion provided by 7 contemporary cervical orthoses in 45 individuals. Spine (Phila Pa 1976). 2007;32(1):E1–6.
- 23 Campbell MJ, Carreon LY, Traynelis V, Anderson PA. Use of cervical collar after single-level anterior cervical fusion with plate: is it necessary? Spine (Phila Pa 1976). 2009;34(1):43–8.
- Overley SC, Merrill RK, Baird EO, Meaike JJ, Cho SK, Hecht AC, et al. Is cervical bracing necessary after one- and two-level instrumented anterior cervical discectomy and fusion? A prospective randomized study. Global Spine J. 2018;8(1):40–6.
- Ricciardi L, Scerrati A, Olivi A, Sturiale CL, De Bonis P, Montano N. The role of cervical collar in functional restoration and fusion after anterior cervical discectomy and fusion without plating on single or double levels: a systematic review and meta-analysis. Eur Spine J. 2020;29(5):955–60.
- Scerrati A, Visani J, Norri N, Cavallo M, Giganti M, De Bonis P. Effect of external cervical orthoses on clinical and radiological outcome of patients undergoing anterior cervical discectomy and fusion. Acta Neurochir (Wien). 2019;161(10):2195–200.
- Elliott RE, Tanweer O, Boah A, Morsi A, Ma T, Frempong-Boadu A, et al. Is external cervical orthotic bracing necessary after posterior atlantoaxial fusion with modern instrumentation: meta-analysis and review of literature. World Neurosurg. 2013;79(2):369-74.e12. https://doi.org/10.1016/j. wneu.2012.03.022.
- Krock N. Immobilizing the cervical spine using a collar Complications and nursing management. Axone. 1997;18(3):52–5.
- 29. Rodgers JA, Rodgers WB. Marginal mandibular nerve palsy due to compression by a cervical hard collar. J Orthop Trauma. 1995;9(2):177–9.
- Bible JE, Biswas D, Whang PG, Simpson AK, Rechtine GR, Grauer JN. Postoperative bracing after spine surgery for degenerative conditions: a questionnaire study. Spine J. 2009;9(4):309–16.
- Pathak N, Scott MC, Galivanche AR, Burroughs PJ, Moore HG, Hilibrand AS, et al. Postoperative bracing practices after elective lumbar spine surgery: a questionnaire study of U.S. spine surgeons. N Am Spine Soc J. 2021;5:100055.
- Lunardini DJ, Mauser NS, Krag MH, Lee JY, Donaldson WH, Kang JD. Cervical bracing practices after degenerative cervical surgery: a survey of Cervical Spine Research Society members. Spine J. 2018;18(10):1950–5.
- Chan A-W, Tetzlaff JM, Gøtzsche PC, Altman DG, Mann H, Berlin J, Dickersin K, Hróbjartsson A, Schulz KF, Parulekar WR, Krleža-Jerić K, Laupacis A, Moher D. SPIRIT 2013 Explanation and Elaboration: Guidance for protocols of clinical trials. BMJ. 2013;346:e7586.

- Vernon H. The Neck Disability Index: state-of-the-art, 1991–2008. J Manipulative Physiol Ther. 2008;31(7):491–502.
- 35 Zeng J, Liu H, Wang B, Deng Y, Ding C, Chen H, et al. Clinical and radiographic comparison of cervical disc arthroplasty with Prestige-LP Disc and anterior cervical fusion: A minimum 6-year follow-up study. Clin Neurol Neurosurg. 2018;164:97–102.
- 36. Li S, Kodama J, Wei L, Wu T, Fujiwara H, Nagamoto Y, et al. Japanese Orthopaedic Association Cervical Myelopathy Evaluation Questionnaire as an outcome measure for ossification of posterior longitudinal ligament patients in East Asia: an investigation of reliability, validity, and responsiveness. Ann Transl Med. 2021;9(13):1060.
- King JT, Roberts MS. Validity and reliability of the Short Form-36 in cervical spondylotic myelopathy. J Neurosurg. 2002;97(2):180–5.
- Wei X, Xu X, Zhao Y, Chen K, Wang F, Fan J, et al. Validation of the simplified Chinese version of the functional rating index for patients with nonspecific neck pain in mainland China. Spine (Phila Pa 1976). 2015;40(9):E538–44.
- Chien T-W, Hsu S-Y, Tai C, Guo H-R, Su S-B. Using Rasch analysis to validate the revised PSQI to assess sleep disorders in Taiwan's hi-tech workers. Community Ment Health J. 2008;44(6):417–25.
- 40. Hill KD, Schwarz JA, Kalogeropoulos AJ, Gibson SJ. Fear of falling revisited. Arch Phys Med Rehabil. 1996;77(10):1025–9.
- Ham WHW, Schoonhoven L, Schuurmans MJ, Leenen LPH. Pressure ulcers, indentation marks and pain from cervical spine immobilization with extrication collars and headblocks: An observational study. Injury. 2016;47(9):1924–31.
- Silber JS, Lipetz JS, Hayes VM, Lonner BS. Measurement variability in the assessment of sagittal alignment of the cervical spine: a comparison of the gore and cobb methods. J Spinal Disord Tech. 2004;17(4):301–5.
- Takeshita K, Murakami M, Kobayashi A, Nakamura C. Relationship between cervical curvature index (Ishihara) and cervical spine angle (C2–7). J Orthop Sci. 2001;6(3):223–6.
- 44 Hacker RJ, Cauthen JC, Gilbert TJ, Griffith SL. A prospective randomized multicenter clinical evaluation of an anterior cervical fusion cage. Spine (Phila Pa 1976). 2000;25(20):2646–54.
- Kaufman HH, Jones E. The principles of bony spinal fusion. Neurosurgery. 1989;24(2):264–70.
- 46. Walraevens J, Demaerel P, Suetens P, Van Calenbergh F, van Loon J, Vander Sloten J, et al. Longitudinal prospective long-term radiographic follow-up after treatment of single-level cervical disk disease with the Bryan Cervical Disc. Neurosurgery. 2010;67(3):679–87.
- Camara R, Ajayi OO, Asgarzadie F. Are External cervical orthoses necessary after anterior cervical discectomy and fusion: a review of the literature. Cureus. 2016;8(7):e688.
- Upadhyayula PS, Yue JK, Curtis El, Hoshide R, Ciacci JD. A matched cohort comparison of cervical disc arthroplasty versus anterior cervical discectomy and fusion: evaluating perioperative outcomes. J Clin Neurosci. 2017;43:235–9.
- Mao Y, Jindong Z, Zhaohui F. Is brace necessary after cervical surgery: a meta-analysis of randomized controlled trials. Medicine (Baltimore). 2022;101(27):e29791.
- 50 Hida T, Sakai Y, Ito K, Ito S, Imagama S, Ishiguro N, et al. Collar fixation is not mandatory after cervical laminoplasty: a randomized controlled trial. (Phila Pa 1976). 2017;42(5):E253-e9.
- 51 Karikari I, Ghogawala Z, Ropper AE, Yavin D, Gabr M, Goodwin CR, et al. Utility of cervical collars following cervical fusion surgery. does it improve fusion rates or outcomes? A Systematic Review. World Neurosurg. 2019;124:423–9.
- 52. Ala A, Shams-Vahdati S, Taghizadieh A, Miri SH, Kazemi N, Hodjati SR, et al. Cervical collar effect on pulmonary volumes in patients with trauma. Eur J Trauma Emerg Surg. 2016;42(5):657–60.
- Lacey L, Palokas M, Walker J. Preventative interventions, protocols or guidelines for trauma patients at risk of cervical collar-related pressure ulcers: a scoping review. JBI Database System Rev Implement Rep. 2019;17(12):2452–75.
- Brannigan JFM, Mowforth OD, Francis JJ, Budu A, Laing RJ, Davies BM. Hard collar immobilisation following elective surgery on the cervical spine: a cross-sectional survey of UK spinal surgeons. Br J Neurosurg. 2022;36(5):627-632. https://doi.org/10.1080/02688697.2022.2087861.

- El-Tantawy A. Is it possible to eliminate the plate-related problems and still achieve satisfactory outcome after multilevel anterior cervical discectomy? Eur J Orthop Surg Traumatol. 2015;25(Suppl 1):S135–45.
- Elliott RE, Tanweer O, Boah A, Morsi A, Ma T, Frempong-Boadu A, et al. Is external cervical orthotic bracing necessary after posterior atlantoaxial fusion with modern instrumentation: meta-analysis and review of literature. World Neurosurg. 2013;79(2):369–74.
- Quintana LM. Complications in anterior cervical discectomy and fusion for cervical degenerative disc disease. World Neurosurg. 2014;82(6):1058–9.
- 58 Rosenfeld JF, Nicholson JJ. History and design considerations for arthroplasty around the wrist. Hand Clin. 2013;29(1):1–13.
- 59 Song J, Taghavi CE, Hsu DW, Song K-J, Song J-H, Lee K-B. Radiological changes in anterior cervical discectomy and fusion with cage and plate construct: the significance of the anterior spur formation sign. Spine (Phila Pa 1976). 2012;37(4):272–9.
- Park Y, Maeda T, Cho W, Riew KD. Comparison of anterior cervical fusion after two-level discectomy or single-level corpectomy: sagittal alignment, cervical lordosis, graft collapse, and adjacent-level ossification. Spine J. 2010;10(3):193–9.

# **Publisher's Note**

Springer Nature remains neutral with regard to jurisdictional claims in published maps and institutional affiliations.

#### Ready to submit your research? Choose BMC and benefit from:

- fast, convenient online submission
- thorough peer review by experienced researchers in your field
- rapid publication on acceptance
- support for research data, including large and complex data types
- gold Open Access which fosters wider collaboration and increased citations
- maximum visibility for your research: over 100M website views per year

#### At BMC, research is always in progress.

Learn more biomedcentral.com/submissions

