REVIEW

Open Access



Facial soft tissue changes after nonsurgical rapid maxillary expansion: a systematic review and meta-analysis

Jing Huang¹, Cui-Ying Li^{2*} and Jiu-Hui Jiang^{1*}

Abstract

Background: The present systematic review and meta-analysis aimed to test the hypothesis that no facial soft tissue changes occur after nonsurgical rapid maxillary expansion (RME), in order to provide a reference for orthodontists.

Methods: PubMed, EMBASE, Cochrane Library, OVID, MEDLINE, CINAHL, Scopus, and ScienceDirect databases were electronically and manually searched up to December 2017, and randomized controlled, clinical controlled trials, cohort studies and retrospective studies where soft tissue changes were measured before and after nonsurgical RME were identified. Study appraisal and synthesis were performed by two reviewers who completed the study selection and quality assessment procedures independently and in duplicate. Data from the involved studies were pooled using Revman 5.3.

Results: A total of 1762 articles were identified after the removal of duplicates. After selection and quality assessment, 15 studies met the inclusion criteria for the systematic review, and 13 articles were ultimately included in the meta-analysis. The quality of the involved studies was relatively moderate. Pre-expansion, postexpansion, and postretention data were pooled. The nasal width, alar base width, and distances from the lower lips to the E line showed significant changes after expansion. Moreover, after retention, the nasal width, mouth width, upper philtrum width, and distance from the lower lip to the E line showed significant increases relative to the baseline values. Limitations of the present study included the moderate quality of the included studies and the fact that the results were based on short-term observations of patients in the growth phase.

Conclusion: Our findings suggest that RME results in a significantly increased nasal width, mouth width, upper philtrum width, and distance from the lower lip to the E line after the retention phase. However, the clinical importance of these findings is questionable.

Keywords: Maxillary expansion, Nasal changes, Soft tissue changes

Background

Rapid maxillary expansion (RME) is routinely adopted by orthodontists to eliminate skeletal maxillary transverse deficiency; it is especially preferred for patients with posterior crossbite, moderate crowding, and sleepdisordered breathing [1-4]. This treatment approach involves the mechanical separation of the midpalatal suture via disruption of the sutural connective tissue by

* Correspondence: licuiying_67@163.com; drjiangw@163.com

orthopedic forces in a short period of time. This increases the width of the maxillary segments and achieves harmony between the maxillary and mandibular arches [3, 4].

However, Proffit et al. claimed that RME should be cautiously used in preschool-aged children, who are at high risk for developing undesirable nasal morphological changes [5]. Bailey et al. also reported a case involving a 5-year-old girl who underwent RME and developed an unpleasant nasal shape and dorsal hump after 10 days of treatment [6]. Moreover, Haas et al. and Berger et al. suggested that an increase in the soft nasal width is a potential side effect of orthopedic maxillary expansion [2, 7].



© The Author(s). 2018 **Open Access** This article is distributed under the terms of the Creative Commons Attribution 4.0 International License (http://creativecommons.org/licenses/by/4.0/), which permits unrestricted use, distribution, and reproduction in any medium, provided you give appropriate credit to the original author(s) and the source, provide a link to the Creative Commons license, and indicate if changes were made. The Creative Commons Public Domain Dedication waiver (http://creativecommons.org/publicdomain/zero/1.0/) applies to the data made available in this article, unless otherwise stated.

²Central Laboratory, Peking University School and Hospital of Stomatology, 22 South Zhongguancun Avenue, Haidian District, Beijing 100081, China ¹Department of Orthodontics, Peking University School and Hospital of Stomatology, 22 South Zhongguancun Avenue, Haidian District, Beijing 100081, China

One of the primary aims of orthodontists is to improve facial harmony and esthetics while achieving ideal occlusion. Well-balanced facial soft tissue proportions, rather than hard tissue proportions, should be the ultimate aim of orthodontic treatment [8]. Berger et al. initially associated soft tissue alterations with skeletal changes after RME through an analysis of soft tissue changes in patients who underwent orthopedically or surgically assisted RME. They analyzed posteroanterior cephalograms and confirmed that the soft tissue changes/skeletal changes ratio was 1:1 [7]. These findings were supported by those in a recent study by Pangrazio-Kulbersh et al., who used cone beam computed tomography (CBCT) [9].

Although several studies have reported the skeletal and dental effects of RME, only a few studies and scarce data have addressed alterations in the overlying soft tissue. To our knowledge, there is no meta-analysis concerning the effects of RME on facial soft tissues.

The objective of this meta-analysis was to investigate the hypothesis that no facial soft tissue changes occur after nonsurgical RME, in order to provide a reference for orthodontists.

Methods

This systematic review and meta-analysis followed the Preferred Reporting Items for Systematic Reviews and Meta-Analyses (PRISMA) guidelines. The study was conducted under the ethical guidelines of the 1975 Declaration of Helsinki and was approved by the review committee of the Peking University School and Hospital of Stomatology.

The meta-analysis was designed and conducted according to instructions from the Cochrane Handbook; its study design, participant, intervention, comparison, and outcome definitions were followed.

Study search

PubMed, EMBASE, Cochrane Library, OVID, MEDLINE, CINAHL, Scopus and ScienceDirect databases were electronically and manually searched up to December 2017. A search strategy was formulated for each database; details are shown in Table 1. Only articles published in English were selected, and those in other languages with no English version available were not considered.

Inclusion criteria

The inclusion criteria for the selected articles were as follows: randomized controlled trials (RCTs), clinical controlled trials (CCTs), cohort studies and retrospective studies including human subjects who underwent nonsurgical RME, and the availability of facial tissue

Table 1 Search strategies for different databases

Database	Search strategy	Results
Pubmed	((orthodontics[MeSH Terms]) AND ((maxillary expansion) OR palatal expansion technique[MeSH Terms])) AND (face[Title/Abstract] OR mouth[Title/Abstract] OR lip[Title/Abstract] OR nose[Title/Abstract] OR naso*[Title/Abstract] OR alar[Title/Abstract] OR soft tissue*[Title/Abstract])	668
Embase	 #1 'orthodontics'/exp. #2 'palatal expansion technique'/exp. #3 'maxillary expansion' #4 'soft tissue':ab,ti #5 face:ab,ti OR mouth:ab,ti OR lip:ab,ti OR nose:ab,ti OR nasal:ab,ti OR naso*:ab,ti OR alar:ab,ti #6 #2 OR #3 #7 #4 OR #5 #8 #1 AND #6 AND #7 	282
Crochrane	 #1 MeSH descriptor: [Orthodontics] explode all trees #2 MeSH descriptor: [Palatal Expansion Technique] explode all trees #3 face or mouth or lip or nose or nasal or naso* or alar or 'soft tissue*':ti,ab,kw (Word variations have been searched) #4 'maxillary expansion' (Word variations have been searched) #5 #2 OR #4 #6 #1 AND #3 AND #5 	66
Ovid	 exp. orthodontics/ exp. palatal expansion technique/ maxillary expansion.af. 2 or 3 (face or mouth or lip or nose or nasal or naso* or alar or soft tissue*).af. 1 and 4 and 5 	603
MEDLINE Complete (EBSCOhost)	AB (face or mouth or lip or nose or nasal or naso* or alar or 'soft tissue*') AND AB orthodontic AND AB ((maxillary expansion) OR (palatal expansion))	154
CINAHL (EBSCOhost)	same as MEDLINE Complete	19
SCOPUS	(TITLE-ABS-KEY(face OR mouth OR lip OR nose OR nasal OR naso* OR alar OR "soft tissue*") AND TITLE-ABS-KEY("maxillary expansion" OR "palatal expansion") AND TITLE-ABS-KEY(orthodontic))	702
Sciencedirect	TITLE-ABSTR-KEY(face OR mouth OR lip OR nose OR nasal OR naso* OR alar OR "soft tissue*") and TITLE-ABSTR-KEY((orthodontic AND ("maxillary expansion" OR "palatal expansion")))	73
In total		2567

measurements obtained before and after RME by direct measurement, two-dimensional (2D) methods, or three-dimensional (3D) methods.

Studies where orthopedic surgery or a surgically assisted technique was used, those where other interventions such as protraction and fixed-bracket therapy were performed during the observational period after RME; those including patients with cleft lip or palate and orthodontic or orthopedic treatment histories; and those categorized as reviews, abstracts, conference papers, case reports, and letters were excluded.

Selection of studies

Two reviewers (JH and JHJ) completed the study search and selection procedures by screening the titles and abstracts of articles identified via the electronic and manual searches. When the titles and abstracts were insufficient for decision making, we obtained the full text to make a judgment. The full texts of all potential studies were collected for further consideration; the two reviewers independently decided whether to include each article according to the selection criteria. Studies that presented only changes between time periods, with no available data for each time point, were excluded from the meta-analysis. Disagreements were resolved through a discussion among all reviewers.

Primary and secondary outcomes

The following transversal measurements were collected as the primary outcomes: nasal width (distance between the most lateral points of the left and right soft alar), alar base width (distance between the most lateral points of insertion of the nose into the face), mouth width, and upper philtrum width.

The secondary outcomes included seven sagittal measurements, including the nasal tip prominence, nasolabial angle, upper lip thickness, basic upper lip thickness (superior sulcus to the skeletal A point), soft pogonion thickness, distance from the upper lip to the E line, and distance from the lower lip to the E line. Moreover, four vertical measurements were recorded, including the upper lip height, lower lip height, lower facial height, and height of nose.

Risk of bias assessment

We compiled and modified a bias assessment scale for this study on the basis of the CONSORT statement. It involved the study design, measurement methods, statistics, and reports to evaluate the value and quality of each included article. As Johnson et al. reported, a sample with 17 per group would have a statistical power of over 80% [10]. For this study, if there was more than one study group, we pooled patients who underwent RME in each article into a total sample. In total, the maximum sum was 17 points; scores of \geq 15, scores of < 15 and \geq 12 and scores of < 12 were considered to represent high, moderate, and low quality, respectively. Two reviewers (JH and JHJ) independently evaluated the quality of each article; any disagreement was resolved by discussion with the third reviewer (CYL).

Data extraction and synthesis

Two reviewers (JH and JHJ) separately extracted the relevant data and information. When there were insufficient data in the articles, we contacted the authors by e-mail for additional information.

We pooled the linear and angular changes in certain landmarks, while volumetric analyses and changes in regions were not pooled. Data for more than one RME group were previously synthesized as the sum of the data representing each study.

Statistical analyses were performed using Review Manager 5.3 (The Nordic Cochrane Centre, The Cochrane Collaboration, 2014; Copenhagen, Denmark). Heterogeneity was assessed using the I² statistic with a significance level of α = 0.05. We adopted the mean difference (MD) with the 95% confidence interval (CI). Continuous data were recorded as MDs, while dichotomous data were expressed as relative risks (RRs). Subgroup analyses were conducted on the basis of measurement intervals. Quantitative synthesis would not be conducted if there was high heterogeneity (>75%). We applied a random-effects model (REM) when there was moderate heterogeneity (50% to 75%); otherwise, when heterogeneity was lower than 50%, a fixed-effects model (FEM) was used.

Results

Study selection

The study selection flowchart is depicted in Fig. 1. In total, 2571 articles were identified via electronic and manual searches. After the removal of duplicates, we screened the titles and abstracts of 1762 studies. We obtained the full texts of 27 studies for further consideration. Finally, 15 studies met the inclusion criteria for this systematic review, and 13 were included in the meta-analysis. Articles excluded after reading the full texts had been listed in Additional file 1: Table S1 with reasons explained. We compared the results between reviewers; the interexaminer κ -value was 0.95.

Bias assessment

We assessed the eligibility and quality of 15 studies and found that five were of high quality and 9 were of moderate quality; one low-quality study was not included in the meta-analysis. The findings of bias assessment are shown in Table 2.

Characteristics of the involved studies

The detailed characteristics of the included studies are summarized in Table 3. The methodological features

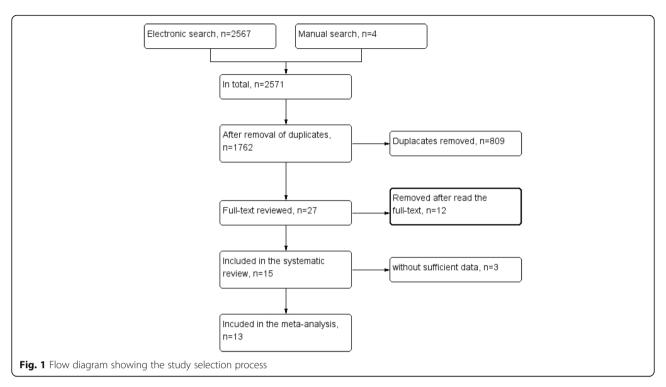

included size, sex, age, appliance, duration of activation, and retention.

Data extraction and synthesis

Two reviewers (JH and JHJ) separately extracted and pooled data based on the primary and secondary outcomes.

We compared measurements obtained before and after expansion, before expansion and after retention, and after expansion and after retention.

Except distance from upper lip to E line, the I^2 values for all the other comparisons were < 50%, indicating high homogeneity among groups for most pooled measurements.

Table 2 Quality assessment of the 15 articles included in the systematic review on changes in soft tissues after rapid maxillary expansion

Quality Assessment Criteria(Point)	1	2	3	4	5	6	7	8	9	10	11	12	13	14 ^a	15 ^a
Age and gender distribution described(1)	1	1	1	1	1	1	1	1	1	1	1	1	1	1	1
Clinical features fully defined(1)	1	1	1	1	1	1	1	1	1	1	0	1	1	1	1
Sample size: adequate(1)	1	1	1	1	1	1	1	1	1	1	1	1	1	0	1
Presence of a blank control(1)	1	0	1	0	0	1	0	1	0	0	1	0	0	0	0
Prospective(1)	0	1	1	0	1	1	1	1	1	1	1	1	1	1	1
Randomization(1)	0	1	1	0	1	0	0	0	1	0	0	0	0	0	0
Appliances described(1)	1	1	1	1	1	1	1	1	1	1	1	1	1	1	1
Interventions fully described(1)	1	1	1	1	1	1	1	0	0	1	1	1	1	1	1
Follow-up defined(1)	0	1	1	1	1	1	0	1	1	1	1	1	0	0	0
Measurement method: appropriate(1)	1	1	1	1	1	1	1	1	1	1	1	1	1	1	1
Assessor blinding(1)	1	0	1	0	0	0	1	0	1	0	1	0	0	0	0
Reliability testing(1)	1	1	1	1	1	1	1	1	1	1	1	1	1	1	1
No dropouts or explained(1)	1	1	1	1	1	1	1	1	1	1	1	1	1	1	1
Statistical analysis: appropriate(1)	1	1	1	1	1	1	1	1	1	1	1	1	1	1	1
Confounders analysed(1)	1	0	1	0	1	1	1	1	1	1	1	1	1	1	1
Results reported: adequate(1)	1	1	1	1	1	1	1	1	1	1	1	1	1	0	0
Reasonable conclusion(1)	1	1	1	1	1	1	1	1	1	1	1	1	1	1	1
Total	14	14	17	12	15	15	14	14	15	14	15	14	13	11	12

^aarticles included in the systematic review but not in the meta-analysis. The number of articles is the same as that in Table 3

No.	Author& Year	Design	Groups	Size	Males/Females	Average Age(year)	Appliance	Expansion duration	Retention duration	Measurement methods	Measurement time
-	Badreddine 2017 [30]	retro- spective	study	20	10/10	8.9 ± 2.16	hyrax expander	3 months	1	CT images	T0,T1
			control	10	5/5	9.2 ± 2.17	I	I	I		
2	Altındis	RCT	banded RME	14	6/8	12.7 ± 0.6	Hyrax screw	I	3 months	3-D image	Т0,Т2
	2016 [<mark>23</mark>]		bonded RME	14	7/7	12.4 ± 0.8					
			Modified bonded RME	14	5/9	12.5±0.8					
m	Baysal 2016 [14]	RCT	treated	17	9/8	13.4 ± 1.2	bonded acrylic splint expander	I	6 months	poteroanterior cephalogram	Т0,Т2
			untreated	17	9/8	12.8 ± 1.3	1	I	I	and 3-D image	
4	Torun	retro-	prepubertal	14	10/18	13.91 ± 1.8	Hyrax screw	3-4 weeks	6 months	CBCT and 3-D	Т0,Т2
	2016 [35]	spective	postpubertal	14						image	
2	Halıcıoğlu 2016 [<mark>3</mark> 1]	RCT	memory- screw	17	9/8	13±1.29	memory- screw	7.76 ± 1.04 days	6.42 ± 0.59 months	lateral cephalograms	Т0,Т1,Т2
			Hyrax-screw	15	8/7	12.58 ± 1.5	Hyrax- screw	35.46 ± 9.39 days	6.17 ± 0.32 months		
9	Uysal 2015 [36]	CCT	study	20	8/12	13.4 ± 0.99	acrylic bonded RME appliance	average 1.1 months	6 months	lateral and anteroposterior	Т0,Т1,Т2
			control	16	6/10	13.25 ± 1.19	1	I	I	radiographs	
~	Longo 2014 [34]	cohort	study	28	14/14	12 years 2 months ±3.1 years	banded Hyrax (24 subjects), banded Haas(3), bonded Hyrax(1)	I	I	direct measurement with caliper	ТО,Т1
00	Santariello 2014 [37]	CCT	study	61	35/26	10.5 ± 1.8	Hyrax type expander	3-4 weeks	nearly 6 months	direct measurement	Т0,Т1,Т2
			control	41	15/26	10.7 ± 2.2	I	I	I	with caliper	
6	Pangrazio- Kulbersh 2012 [9]	RCT	banded maxillary expanders	13	7/6	12.6 ± 1.8	banded maxillary expanders	4-6 weeks	6 months	CBCT and 3-D image	Т0,Т2
			bonded maxillary expanders	10	5/5	13.5 ± 2.1	bonded maxillary expanders				
10	Santos 2012 [<mark>22</mark>]	cohort	study	20	10/10	9.3 years ± 10 months	modified acrylic Hyrax device	3-4 weeks	6 months	lateral cephalograms	Т0,Т1,Т2
11	Johnson 2010 [10]	CCT	prepubertal postpubertal	31 48	12/19 17/31	13.1	Hyrax- type expander	average 35 days	average 5.7 months	direct measurement with caliper	Т0,Т1,Т2

No.AuthoráDesignGroupsSizeMales/FemalesAverage Age(year)ApplianceExpansionRetentionMeasurement<	apl	e 3 Details of	'Included ä	ladie 3 Details of Included articles (continued)	uea)							
Kill 2008 [15]cohortstudy18 $3/15$ 13.5 ± 1.07 rigid acrylic bonded- $5.95 \pm$ lateral2008 [15]cohortstudy18 $3/15$ 13.5 ± 1.07 rigid acrylic appliance- $5.95 \pm$ lateral cephalogramsKaraman 2002 [38]cohortstudy20 $10/10$ 12.8 modified acrylic bonded appliance 5.2 weeks -lateral cephalogramsAltorkat 2016 [20]study14 $7/7$ 12.6 ± 1.8 Hyrax screw 3.0 Kim 2016 [20]study13 12.3 ± 2.6 fixed rapid maxillary expanderaverage 22.8 days-CBCT-	No.	Author& Year	Design	Groups	Size	<	Average Age(year)	Appliance	Expansion duration	Retention duration	Measurement methods	Measurement time
Karaman 2002 [38]cohortstudy2010/10128modified acylic5.2 weeks-lateral2002 [38]2002 [38]bonded appliance5.2 weeks-30cephalogramsAltorkatcohortstudy147/712.6 ± 1.8Hyrax screw302016 [20]study147/712.6 ± 1.8Hyrax screw302016 [20]study2310/1312.3 ± 2.6fixed rapidaverage 22.8 days-CBCT2012 [24]maxillary expanderaverage 22.8 days-CBCT	12	Kilic 2008 [15]	cohort	study	18	3/15	13.5 ± 1.07	rigid acrylic bonded appliance	1	5.95 ± 0.35 months	lateral cephalograms	Т0,Т1,Т2
Altorkat cohort study 14 7/7 12.6 ± 1.8 Hyrax screw - - 3D 2016 [20] 2016 [20] stereophoto- grammetry stereophoto- grammetry stereophoto- grammetry stereophoto- grammetry stereophoto- grammetry 2012 [24] cohort study 23 10/13 12.3 ± 2.6 fixed rapid average 22.8 days - CBCT	13	Karaman 2002 [38]	cohort	study	20	10/10	12.8	modified acrylic bonded appliance	5.2 weeks	I	lateral cephalograms	Т0,Т1
Kim cohort study 23 10/13 12.3±2.6 fixed rapid average 22.8 days – CBCT 2012 [24] maxillary expander	14 ^a	Altorkat 2016 [20]	cohort	study	1 4	7/7	12.6 ± 1.8	Hyrax screw	I	I	3D stereophoto- grammetry	Т0,Т1
	15 ^a	Kim 2012 [24]	cohort	study	23	10/13	12.3 ± 2.6	fixed rapid maxillary expander	average 22.8 days	I	CBCT	Т0,Т1

^aArticles included in the systematic review but not in the meta-analysis. T0 = pre-expansion, T1 = postexpansion, T2 = postretention

FEM was used for those comparisons. For upper lip to E line between pre-expansion and postexpansion and between postexpansion and postretention, RME was used.

Comparisons

Ten baseline and postexpansion measurements (compared in at least two of the included studies), 11 baseline and postretention measurements, and five postexpansion and postretention measurements (to determine the extent of relapse) were compared in forest plots as Additional file 2: Figure S1 and the results are summarized in Table 4A, B, and C, respectively.

Table 4 Results of the meta-analysis on changes in soft tissues after rapid maxillary expansion

Outcome	Studies	Subjects	Effect EstimateMD (Fixed, CI 95%)
A.Pre-expansion VS. postexp	ansion		
Nasal width	5	208	0.84 [0.33, 1.34] ^a
Alar base width	4	188	0.71 [0.19, 1.23] ^a
Nasal tip prominence	3	56	0.59 [-0.26, 1.44]
Nasolabial angle	2	52	-0.06 [-4.36, 4.24]
Upper lip thickness	2	38	-0.01 [-0.82, 0.79]
Basic upper lip thickness	2	38	0.28 [- 0.65, 1.22]
Soft pogonion thickness	2	38	0.01 [-0.79, 0.81]
upper lip to E line	3	72	0.11 [-0.65, 0.88]
Lower lip to E line	3	72	0.75 [0.51, 0.99] ^a
Height of nose	3	68	1.30 [-0.08, 2.67]
B.Pre-expansion VS. postrete	ntion		
Nasal width	6	232	0.87 [0.34, 1.41] ^a
Alar base width	3	158	0.51 [-0.04, 1.06]
Mouth width	2	59	1.84 [0.66, 3.02] ^a
Upper philtrum width	2	45	0.74 [0.12, 1.36] ^a
Nasal tip prominence	4	78	0.26 [-0.99, 1.51]
Nasolabial angle	5	142	-0.88 [-2.96, 1.20]
upper lip to E line	2	52	-0.11 [- 0.33, 0.11]
Lower lip to E line	2	52	0.42 [0.17, 0.66] ^a
Upper lip height	3	87	-0.38 [-1.17, 0.41]
Lower lip height	2	59	0.48 [-0.47, 1.43]
Lower face height	2	59	0.42 [-1.17, 2.01]
C.Postexpansion VS. postrete	ention		
Nasal width	3	160	-0.13 [-0.70, 0.44]
Alar base width	2	140	-0.20 [- 0.80, 0.39]
Nasal tip prominence	2	38	0.19 [-1.25, 1.63]
upper lip to E line	2	52	-0.25 [-1.27, 0.77]
Lower lip to E line	2	52	-0.34 [-0.57, -0.11] ^a

A. Pre-expansion versus post-expansion; B. Pre-expansion versus postretention; C. Postexpansion versus postretention. ^asignificant

Discussion

In the present study, we included studies that assessed 3D and 2D images and direct measurements. Scholars have believed that images of the craniofacial complex are more accurate with 3D radiography techniques, which avoid the superimposition and image distortion observed with 2D radiography techniques [11, 12]. However, Weinberg et al. suggested that there was high intraobserver precision among 2D, 3D, and direct measurements, which was supported by the findings in a study by Baysal et al. [13, 14].

A flattened nasal shape and development of a dorsal hump are two of the potential negative effects of RME [15]. According to the present study, the nasal width(MD:0.84 mm, 95% CI:0.33, 1.34) and alar base width(MD: 0.71 mm, 95% CI:0.19, 1.23) significantly increased after active expansion, and nasal width(MD: 0.87 mm, 95% CI:0.34, 1.41) continued to show significant increase during retention. According to previous studies evaluating hard tissues, the skeletal nasal cavity width increased by approximately 2.1-4.5 mm via separation of the lateral walls of nasal cavity after RME [4, 10, 16, 17]. Cameron et al. reported that this change effectively enlarged the nasal volume to facilitate respiration, and it was maintained after 8 years of follow-up [18]. Guyuron suggested that the nasal form was mainly controlled by the nasal frame, and that the shape of the nose was probably changed by alterations in the skeleton [19]. Despite the widening effect, Altorkat et al. found a significant increase in the horizontal nasal tip angle (the left alar-pronasalright alar angle) [20].

RME is performed to relieve transverse constriction of the maxilla via buccal tipping of the posterior teeth and lateral rotation of the two maxillary halves, which increases the transverse dental and skeletal dimensions [3, 21]. Scholars found that the soft tissue changes after RME were consistent with changes in the underlying hard tissues [7] [9]. In our study, the mouth width(MD: 1.84 mm, 95% CI:0.66, 3.02) significantly increased to a mean of 1.84 mm, with an upper 95% confidence limit of 3.02 mm, which indicated possible clinical importance, particularly in larger populations. Soft tissue stretching is probably the reason for the significant increases in the mouth width and upper philtrum width(MD: 0.74 mm, 95% CI:0.12, 1.36) observed after retention in the present study.

With regard to sagittal measurements, the hard tissue responses after RME are still controversial [4, 16, 22]. Lagravère proved that the maxilla moved downward and forward after RME in a meta-analysis, although the findings were not clinically important [21]. The present study showed no significant sagittal changes in the nasomaxillary region. This was supported by the

findings in a report by Altorkat et al. [20]. Moreover, Altındiş et al. claimed that there were no significant changes in the soft facial convexity after RME [23]. This was probably because nose flattening was compensated for by forward movement and growth of the maxilla [15]. In the present study, the distance from the lower lips to the E line(MD: 0.75 mm, 95% CI:0.51, 0.99) showed statistically significant changes after expansion, although the changes did not exceed 1 mm, and significantly relapsed after retention(MD: - 0.34 mm, 95% CI:-0.57, -0.11), which may be related to movement and rotation of the maxilla and mandible. Transversal stretching of the lips was considered the reason for the significant decrease in the lip thickness reported by Kim et al. [24]; however, our findings revealed no significant changes.

Previous studies have supported the conclusion that RME leads to downward and backward rotation of the mandible [3, 4, 22, 25, 26]. Kiliç et al. found that the H angle was significantly increased, with long-term stability, after RME [15]. This probably represents a favorable effect in patients with Class III malocclusion and an undesirable effect in patients with Class III malocclusion. Scholars have indicated that a bonded expander prevents clockwise rotation of the mandible, thus inhibiting an undesirable increase in the facial height [3, 4, 27–29]. In the present study, we found no significant changes in the height of the lower face, nose, or lips.

However, Badreddine found a significant change in the length of the soft tissue of the nose when they compared the treatment group with the control group [30]. This discrepancy may have occurred because of individual differences between groups, and not as an effect of RME. Thus, we evaluated data obtained before expansion and before retention, rather than spontaneous data for the control group, as control data for quantitative analysis; this was done even when a blank control existed, as observed in a study by Halicioğlu et al. [31]. On the basis of our findings, the increase in the height of the nose (MD: 1.30 mm, 95% CI: - 0.08, 2.67) after expansion and elongation of the lower face (MD: 0.42 mm, 95% CI: -1.17, 2.01) could indicate possible esthetic relevance, particularly in larger populations where an increase of > 2 mm is observed.

The effects of various types or designs of expanders and the sex and age of patients were not evaluated because of the small sample size. Torun et al. claimed that there was no significant difference between prepubertal and postpubertal subjects [32]. This was consistent with the findings of Johnson et al., who stated that the maturation status and sex had no significant effects on the soft tissue changes after RME [10].

All studies included in this systematic review enrolled subjects with an average age of 8 to 14 years who were in the active growth phase. As reported by Quintão et al. and Longo et al., the effects of growth on soft tissues could be eliminated as a variable over a 6-month duration [33, 34]. We presumed that growth would not cause substantial interference with the parameters evaluated during the observational period of up to 6-7 months in all studies included in this metaanalysis. None of the involved studies had a follow-up duration beyond the retention period, because RME was usually followed by fixed-bracket therapy or functional orthodontics. Thus, the results of this study were based on short-term studies and observation, leaving long-term stability open to question. Moreover, these factors are obstacles to future research on changes induced by RME [15].

Because RME is more broadly utilized for adult patients in the current clinical setting, it is crucial to clarify that our findings were based on subjects in the facial skull growth phase, and that the conclusions cannot be extrapolated to the general population. Further studies evaluating soft tissue changes after RME in adults are necessary.

The quality of the articles included in this systematic review was relatively moderate. Only five studies included a blank control group for elimination of the effects of normal growth and development as variables. Randomization was relatively difficult because of ethical problems, and blinding of the assessors was not ensured in over half of the involved studies, which decreased the overall quality. Three of the studies included in the meta-analysis and the two studies included only in the systematic review did not document follow-up data after active expansion; thus, the stability during the retention period remains unknown. Further RCTs with larger samples are necessary to obtain more trustworthy results.

Our findings revealed that most of the evaluated measurements showed a mean change of < 1 mm, which indicated limited clinical or esthetic relevance. In order to provide pertinent and convincing evidence regarding this research question, further investigations with larger samples and appropriate controls are necessary for more accurate evaluation of soft tissue responses after RME and the long-term stability of these changes.

Limitations

This study is limited by the fact that the results and conclusions were based on patients in the growth phase, and that the observational period was only up to 6 months. Therefore, the findings should be cautiously interpreted with regard to patients outside the growth phase and long-term outcomes.

Conclusions

Our findings suggest that RME results in a significantly increased nasal width, mouth width, upper philtrum width, and distance from the lower lip to the E line after the retention phase. However, the clinical importance of these findings is questionable.

Additional files

Additional file 1: Table S1. Articles excluded after full text reading and the reasons for exclusion. (DOC 36 kb)

Additional file 2: Figure S1. Forest plots of comparisons on changes in soft tissues after rapid maxillary expansion. A. Pre-expansion versus post-expansion; B. Pre-expansion versus postretention; C. Postexpansion versus postretention. (TIFF 1007 kb)

Abbreviations

2D: two-dimensional; 3D: three-dimensional; CBCT: cone beam computed tomography; CCT: clinical controlled trial; CI: confidence interval; CINAHL: Cumulative Index to Nursing and Allied Health Literature; FEM: fixed-effects model; MD: mean difference; PRISMA: Preferred Reporting Items for Systematic Reviews Meta-Analyses; RCT: randomized controlled trial; REM: random-effects model; RME: rapid maxillary expansion; RR: relative risk

Acknowledgments

The authors would like to thank the Center Laboratory of the Peking University, School of Stomatology.

Funding

This study was supported by the National Natural Science Foundation of China (Nos. 81171006 and 81571002), the Beijing Natural Science Foundation (No. 7162203), and the Beijing Science and Technology Committee (No. Z121107001012024). The funders played no role in the study design, data collection and analysis, decision to publish, or manuscript preparation.

Availability of data and materials

The datasets analyzed during the current study are available from the corresponding authors on reasonable request.

Authors' contributions

J H, J-H J, and C-Y L conducted the searches, collected data, and performed statistical analyses. JH designed the studies and drafted the manuscript. All authors read and approved the final manuscript.

Ethics approval and consent to participate

This study was conducted under the ethical guidelines of the 1975 Declaration of Helsinki and was approved by the review committee of the Peking University School and Hospital of Stomatology.

Consent for publication

Not applicable.

Competing interests

The authors declare that they have no competing interests.

Publisher's Note

Springer Nature remains neutral with regard to jurisdictional claims in published maps and institutional affiliations.

Received: 4 August 2017 Accepted: 8 February 2018 Published online: 21 March 2018

References

- Zeng J, Gao X. A prospective CBCT study of upper airway changes after rapid maxillary expansion. Int J Pediatr Otorhinolaryngol. 2013;77:1805–10.
- 2. Haas AJ. Rapid expansion of the maxillary dental arch and nasal cavity by opening the midpalatal suture. Angle Orthod. 1961;31:73–90.
- Haas AJ. The treatment of maxillary deficiency by opening the midpalatal suture. Angle Orthod. 1965;35:200–17.
- Wertz RA. Skeletal and dental changes accompanying rapid midpalatal suture opening. Am J Orthod. 1970;58:41–66.
- Proffit WR, White RP, Sarver DM. Contemporary treatment of dentofacial deformity. 1st ed. St. Louis: Mosby; 2003.
- Bailey L, Sarver D, Turvey T, Proffit W III. Class III problems. In: Proffit WR, White RP, Sarver DM, editors. Contemporary treatment of dentofacial deformity. 1st ed. St. Louis: Mosby; 2003. p. 507.
- Berger JL, Pangrazio-Kulbersh V, Thomas BW, Kaczynski R. Photographic analysis of facial changes associated with maxillary expansion. Am J Orthod Dentofac Orthop. 1999;116:563–71.
- Sarver DM. Interactions of hard tissues, soft tissues, and growth over time, and their impact on orthodontic diagnosis and treatment planning. Am J Orthod Dentofac Orthop. 2015;148:380–6.
- Pangrazio-Kulbersh V, Wine P, Haughey M, Pajtas B, Kaczynski R. Cone beam computed tomography evaluation of changes in the naso-maxillary complex associated with two types of maxillary expanders. Angle Orthod. 2012;82:448–57.
- Johnson BM, McNamara JA, Bandeen RL, Baccetti T. Changes in soft tissue nasal widths associated with rapid maxillary expansion in prepubertal and postpubertal subjects. Angle Orthod. 2010;80:995–1001.
- Lübbers HT, Medinger L, Kruse A, Grätz KW, Matthews F. Precision and accuracy of the 3dMD photogrammetric system in craniomaxillofacial application. J Craniofac Surg. 2010;21:763–7.
- 12. Lane C, Harrell W Jr. Completing the 3-dimensional picture. Am J Orthod Dentofac Orthop. 2008;133:612–20.
- Weinberg SM, Naidoo S, Govier DP, Martin RA, Kane AA, Marazita ML. Anthropometric precision and accuracy of digital three-dimensional photogrammetry: comparing the Genex and 3dMD imaging systems with one another and with direct anthropometry. J Craniofac Surg. 2006;17:477–83.
- Baysal A, Ozturk MA, Sahan AO, Uysal T. Facial soft-tissue changes after rapid maxillary expansion analyzed with 3-dimensional stereophotogrammetry: a randomized, controlled clinical trial. Angle Orthod. 2016;86:934–42.
- 15. Kiliç N, Kiki A, Oktay H, Erdem A. Effects of rapid maxillary expansion on Holdaway soft tissue measurements. Eur J Orthod. 2008;30:239–43.
- da Silva Filho OG, Montes LA, Torelly LF. Rapid maxillary expansion in the deciduous and mixed dentition evaluated through posteroanterior cephalometric analysis. Am J Orthod Dentofac Orthop. 1995;107:268–75.
- 17. Doruk C, Bicakci AA, Basciftci FA, Agar U, Babacan H. A comparison of the effects of rapid maxillary expansion and fan-type rapid maxillary expansion on dentofacial structures. Angle Orthod. 2004;74:184–94.
- Cameron CG, Franchi L, Baccetti T, McNamara JA Jr. Long-term effects of rapid maxillary expansion: a posteroanterior cephalometric evaluation. Am J Orthod Dentofac Orthop. 2002;121:129–35. quiz 193
- Guyuron B. Precision rhinoplasty. Part II: Prediction Plast Reconstr Surg. 1988;81:500–5.
- Altorkat Y, Khambay BS, McDonald JP, Cross DL, Brocklebank LM, Ju X. Immediate effects of rapid maxillary expansion on the naso-maxillary facial soft tissue using 3D stereophotogrammetry. Surgeon. 2016;14:63–8.
- Lagravere MO, Major PW, Flores-Mir C. Long-term skeletal changes with rapid maxillary expansion: a systematic review. Angle Orthod. 2005;75:1046–52.
- dos Santos BM, Stuani AS, Stuani AS, Faria G, Quintão CC, Stuani MB. Soft tissue profile changes after rapid maxillary expansion with a bonded expander. Eur J Orthod. 2012;34:367–73.
- Altındiş S, Toy E, Başçiftçi FA. Effects of different rapid maxillary expansion appliances on facial soft tissues using three-dimensional imaging. Angle Orthod. 2016;86:590–8.
- 24. Kim KB, et al. Evaluation of immediate soft tissue changes after rapid maxillary expansion. Dent Press J of Orthod. 2012;17:157–64.

- da Silva Filho OG, Boas MC, Capelozza FL. Rapid maxillary expansion in the primary and mixed dentitions: a cephalometric evaluation. Am J Orthod Dentofac Orthop. 1991;100:171–9.
- Sandikçioğlu M, Hazar S. Skeletal and dental changes after maxillary expansion in the mixed dentition. Am J Orthod Dentofac Orthop. 1997;111:321–7.
- Sarver DM, Johnston MW. Skeletal changes in vertical and anterior displacement of the maxilla with bonded rapid palatal expansion appliances. Am J Orthod Dentofac Orthop. 1989;95:462–6.
- Cozza P, Giancotti A, Petrosino A. Rapid palatal expansion in mixed dentition using a modified expander: a cephalometric investigation. J Orthod. 2001;28:129–34.
- Handelman CS, Wang L, BeGole EA, Haas AJ. Nonsurgical rapid maxillary expansion in adults: report on 47 cases using the Haas expander. Angle Orthod. 2000;70:129–44.
- Badreddine FR, Fujita RR, Cappellette M Jr. Short-term evaluation of tegumentary changes of the nose in oral breathers undergoing rapid maxillary expansion. Braz J Otorhinolaryngol. 2017. https://doi.org/10.1016/j. bjorl.2017.05.010. [Epub ahead of print].
- Halicioglu K, Yavuz I. A comparison of the sagittal and vertical dentofacial effects of maxillary expansion produced by a memory screw and a hyrax screw. Aust Orthod. 2016;32:31–40.
- Torun GS. Soft tissue changes in the orofacial region after rapid maxillary expansion: a cone beam computed tomography study. J Orofac Orthop. 2017;78:193–200.
- Quintão C, Helena I, Brunharo VP, Menezes RC, Almeida MA. Soft tissue facial profile changes following functional appliance therapy. Eur J Orthod. 2006;28:35–41.
- 34. Longo PC. Dimensional changes of facial soft tissue associated with rapid palatal expansion. Ann Arbor: Marquette University; 2014. p. 82.
- Torun GS. Soft tissue changes in the orofacial region after rapid maxillary expansion : A cone beam computed tomography study. J Orofac Orthop 2017;78(3):193–200.
- Uysal İÖ, Zorkun B, Yüce S, Birlik M, Polat K, Babacan H. Morphological Nasal Changes Associated with Rapid Maxillary Expansion. Hızlı Üste Çene Genişletilmesinde Morfolojik Burun Değişiklikleri. 2015:136–43.
- Santariello C, Nota A, Baldini A, Ballanti F, Cozza P. Analysis of Rapid Maxillary Expansion Effects on Nasal Soft Tissues Widths. Minerva Stomatol 2014;63:307–14.
- Karaman Al, Basciftci FA, Gelgo"r I, Demir A. Examination of soft tissue changes after rapid maxillary expansion. World J Orthod 2002:3(3):217–22

Submit your next manuscript to BioMed Central and we will help you at every step:

- We accept pre-submission inquiries
- Our selector tool helps you to find the most relevant journal
- We provide round the clock customer support
- Convenient online submission
- Thorough peer review
- Inclusion in PubMed and all major indexing services
- Maximum visibility for your research

Submit your manuscript at www.biomedcentral.com/submit

