# **CASE REPORT**

# **Open Access**



# SLC20A2-related primary familial brain calcification with purely acute psychiatric symptoms: a case report

Weiting Bu<sup>1+</sup>, Lijing Hou<sup>2+</sup>, Meijia Zhu<sup>3</sup>, Renyun Zhang<sup>4</sup>, Xiaoyu Zhang<sup>3</sup>, Xiao Zhang<sup>3</sup>, Jiyou Tang<sup>3</sup> and Xiaomin Liu<sup>3\*</sup>

# Abstract

**Background:** Primary familial brain calcification (PFBC) is a rare inherited neurological disorder characterized by bilateral basal ganglia calcification with a series of motor and nonmotor symptoms. Mutations in the *SLC20A2* gene, encoding the PiT2 protein, are the major cause of the disease. Here, we report a Chinese PFBC family carrying a *SLC20A2* gene mutation, and the proband presented with purely acute psychiatric symptoms, which has been rarely reported in this disease.

**Case presentation:** A 38-year-old woman was hospitalized due to disorganized speech; disordered thought contents; disorganized behaviour; emotional instability and lability; and grandiose words, actions and facial expressions. Brain computerized tomography (CT) revealed calcification in the basal ganglia; cerebellar dentate nuclei; and subcortical, periventricular, and deep white matter regions in she and her family members. Through mutation analysis, a heterozygous truncating mutation, c.1723G > T, p.(Glu575\*), was identified in the *SLC20A2* gene in this family. Thus, this patient was diagnosed with genetically confirmed PFBC, and she responded well to a low dose of antipsychotic drugs. The penetrance of the disease in this family was only 33%, which was significantly lower than that in most families carrying *SLC20A2* gene mutations.

**Conclusions:** Patients with *SLC20A2*-related PFBC might present with psychiatric symptoms alone, and the penetrance of the disease may be quite low, which adds to the clinical heterogeneity of the disease.

Keywords: Primary familial brain calcification, Psychiatric symptoms, SLC20A2 gene, Mutation, Case report

## Background

Primary familial brain calcification (PFBC) is a clinically and genetically heterogeneous neurodegenerative disorder with characteristic bilateral calcification of the basal ganglia. To date, at least six causative genes have been

<sup>†</sup>Weiting Bu and Lijing Hou contributed equally to this work.

\*Correspondence: bosucn@163.com

<sup>3</sup> Department of Neurology, the First Affiliated Hospital of Shandong First Medical University & Shandong Provincial Qianfoshan Hospital, 16766 Jingshi Road, 250014 Jinan, Shandong, People's Republic of China Full list of author information is available at the end of the article identified, including the *SLC20A2* gene, *PDGFRB* gene, *PDGFB* gene, *XPR1* gene, *MYORG* gene, and *JAM2* gene, among which mutations in the *SLC20A2* gene account for approximately 61% of PFBC cases [1]. Here, we describe a Chinese family with *SLC20A2*-related autosomal-dominant PFBC (Fig. 1 A). The proband presented with acute psychiatric symptoms as the sole manifestation, and these symptoms were treated effectively with a low dose of quetiapine.



© The Author(s) 2022. **Open Access** This article is licensed under a Creative Commons Attribution 4.0 International License, which permits use, sharing, adaptation, distribution and reproduction in any medium or format, as long as you give appropriate credit to the original author(s) and the source, provide a link to the Creative Commons licence, and indicate if changes were made. The images or other third party material in this article are included in the article's Creative Commons licence, unless indicated otherwise in a credit line to the material. If material is not included in the article's Creative Commons licence and your intended use is not permitted by statutory regulation or exceeds the permitted use, you will need to obtain permission directly from the copyright holder. To view a copy of this licence, visit http://creativecommons.org/licenses/by/4.0/. The Creative Commons Public Domain Dedication waiver (http://creativecommons.org/publicdomain/zero/1.0/) applies to the data made available in this article, unless otherwise stated in a credit line to the data.

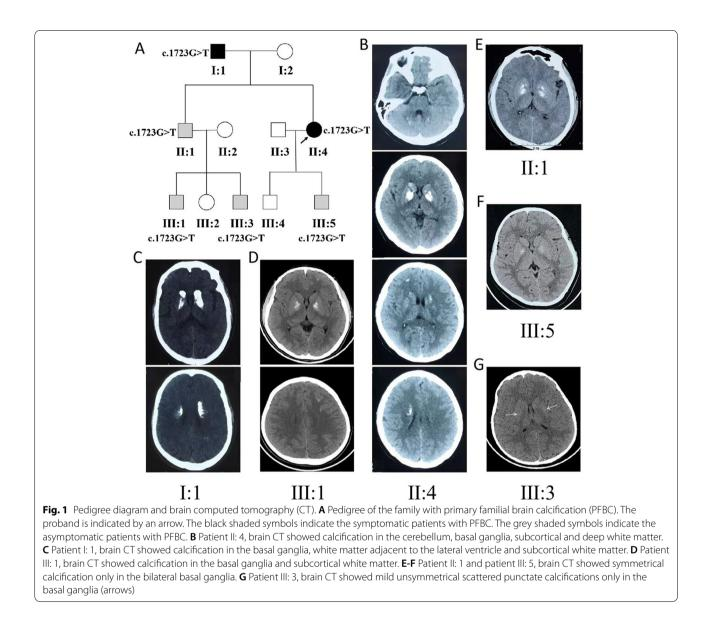

### **Case presentation**

A 38-year-old Chinese woman (patient II: 4)was hospitalized due to acute psychiatric manifestations that started four days prior after she had a quarrel with her colleague at work. She presented with disorganized speech, disorganized behaviour, and emotional instability and lability. Initially, she roamed around the whole day and became overtalkative but without a clear theme. She spoke in a heightened voice and displayed a euphoric mood and disordered dance. When others interrupted her speaking, she became irritable. Gradually, she developed abnormal thoughts and said, "There is a devil threatening to hurt me". She also developed insomnia and got up late at night to read the Bible and kneel down to pray for God's favour and protection. She thought that none of her family members cared about her, and she subsequently often cried loudly. There was no consciousness disorder, anxiety, depression, hallucination, impulsive or aggressive behaviour, suicide or self-injurious behaviour. There were also no headaches, dizziness, epilepsy, cognitive impairments, extrapyramidal symptoms, or cerebellar ataxic symptoms. No psychiatric illness, intellectual disability, or organic medical disorders were reported in her personal and family history except for her older son, who suffered from hypoxic-ischaemic encephalopathy at birth and presented with psychomotor retardation. The findings of a neurological examination were normal. Psychiatric examination revealed increased psychomotor activity; increased speech production with accelerated tempo; disordered thought contents; disorganized communication; and grandiose words, actions and facial expressions. An instability and lability of the mood, feelings and emotions; a difficulty in sustaining attention; decreased wilful actions; a lack of cognitive and critical-thinking ability about her condition; and a disturbance of self-consciousness were observed. Her emotional response was inharmonious with her inner experience and the external surroundings.

Her serum calcium, phosphate, vitamin D, and parathyroid hormone levels were normal. Her 24-hour video-electroencephalography results were also normal. Brain computerized tomography (CT) revealed bilateral symmetrical calcification in the basal ganglia and cerebellar dentate nuclei. The subcortical and periventricular white matter were also affected (Fig. 1B). Mild to severe similar calcification was also detected in the brain of her father, aged 67 years (patient I: 1) (Fig. 1 C); her older brother's older son, aged 13 years (patient III: 1) (Fig. 1D); her older brother, aged 41 years (patient II: 1) (Fig. 1E); her younger son, aged 12 years (patient III: 5) (Fig. 1 F); and her older brother's younger son, aged five years (patient III: 3) (Fig. 1G). All of these family members were asymptomatic, and the findings of neurological examinations were normal, except for her father, who complained of intermittent headaches over the last 10 years. Her mother, aged 65 years, and her older brother's daughter, aged seven years, had no calcification in the brain. A brain CT of her older son, aged 16 years, showed abnormal changes related to hypoxic-ischaemic encephalopathy at birth. An additional file shows these findings in more detail [see Additional file 1].

Informed consent was obtained, and the total DNA of peripheral blood samples extracted from nine

Page 3 of 5

participants was analysed. Whole-exome sequencing was performed on the proband to assess the whole exome, and Sanger sequencing was used to confirm the specific SLC20A2 gene mutation in all participants. A heterozygous mutation, c.1723G > T, p.(Glu575\*), was discovered in exon 10 of the SLC20A2 gene in this family (Fig. 2 A, B). This mutation was found in two symptomatic patients (patients I: 1 and II: 4) and four asymptomatic patients (patients II: 1, III: 1, III: 3 and III: 5) and was absent in family members I: 2, III: 2 and III: 4. An additional file shows these findings in more detail [see Additional file 2]. The mutation segregated perfectly with the imaging findings. This mutation had already been submitted to Clin-Var and classified as pathogenic (information available on ClinVar [https://www.ncbi.nlm.nih.gov/clinvar/RCV00 062025/]). Therefore, these individuals were diagnosed as having genetically confirmed PFBC.

The proband was treated with a low dose of quetiapine (200 mg/day). Her psychiatric symptoms completely resolved in ten days, and she was discharged from the hospital. After one month of maintenance treatment on the same dose, the patient terminated the medication at her own discretion. She responded well to a low-dose quetiapine without any side effects. At the one-year follow-up, no recurrence of the psychiatric symptoms was reported.

#### **Discussion and conclusions**

Parkinsonism, speech disturbance, cognitive deficits, headache, and depression are the major manifestations of PFBC [1]. However, the proband in our study displayed purely psychiatric symptoms, which have been rarely reported in PFBC, especially in genetically confirmed cases. In 2013, Nicolas et al. [2] described

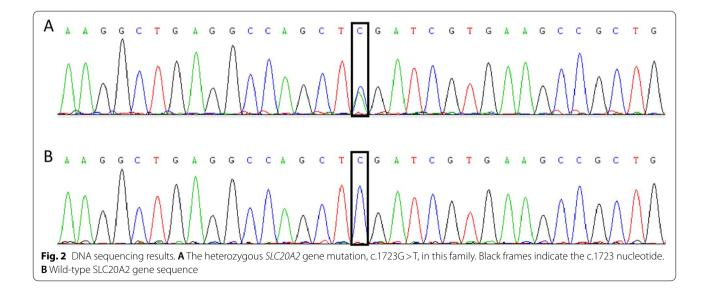

the case of a 39-year-old PFBC patient who demonstrated purely auditory hallucinations and delusions, which were responsive to antipsychotics. In 2018, another patient with PFBC was reported to have manic symptoms alone [3]. However, the PFBC of these two patients were not genetically confirmed. Recently, Uno et al. [4] reported the case of a PFBC patient with a SLC20A2 gene mutation who presented with purely recurrent psychiatric symptoms in a 10-year follow-up. These cases, including ours, raise the question that a putative purely psychiatric presentation of the disease would be a novel clinical finding. However, in 2021, Balck et al. [1] reviewed the clinical features of 349 patients with genetically confirmed symptomatic PFBC, including 191 patients with SLC20A2- linked PFBC. Psychosis was observed in only 9% and 9.4% of these patients, respectively. Furthermore, the psychiatric symptoms presented by these patients are commonly associated with neurological presentations in most cases [1, 4]. In addition, in 2016, the case of a white female carrying the same mutation identified in our study was reported. The patient presented with ataxia, anxiety, jaw pain, obsessive-compulsive disorder, brisk reflexes, coordination abnormalities, and basal ganglia calcifications, rather than psychiatric manifestation alone (information available on ClinVar [https://www. ncbi.nlm.nih.gov/clinvar/variation/522850/?new\_evide nce=true]). Psychotic disorders are frequent in the general population, and the median point, 12-month and lifetime prevalence rates for persons are 3.89, 4.03 and 7.49 per 1000, respectively [5]. Psychotic symptoms or psychotic-like experiences are more frequent, and the median prevalence rate and the median 1-year incidence rate for persons in the general population are approximately 5% and 3%, respectively [6]. Moreover, carriers of SLC20A2 mutations related to PFBC could be asymptomatic owing to the low penetrance of the disease of approximately only 60% [1]. For example, the other family members carrying the mutation in the current family showed no psychosis, and at the one-year follow-up after terminating the antipsychotic drug, the proband did not report a recurrence of the aforementioned psychiatric symptoms. Thus, the association of purely psychiatric symptoms and PFBC in our study may be merely coincidental. Longitudinal follow-up of the current family is required to determine whether the psychiatric symptoms relapse in the proband since stopping the medication and whether other neuropsychiatric and motor symptoms develop in the course of the disease in the family members, especially in the asymptomatic carriers. In clinical practice, causative gene mutation analysis should be performed in patients with pure psychosis and bilateral symmetrical basal ganglia calcification to genetically confirm diagnoses of PFBC.

PFBC may be inherited in an autosomal-dominant or autosomal-recessive pattern. However, due to the reduced penetrance, the inheritance pattern is often difficult to confirm only by taking the family history. Many asymptomatic individuals are diagnosed with PFBC by brain CT scan or gene mutation analysis. The current family showed an autosomal-dominant inheritance pattern. Including the proband, six individuals showed characteristic brain calcifications. However, four of these individuals were asymptomatic. The penetrance (33%) was significantly lower than that in most SLC20A2 gene mutation carriers (approximately 60%) [1]. This low penetrance may be due to three of the individuals being younger than the age of onset of clinical manifestations at the time of neuroimaging (aged 5, 12, and 13 years, respectively), the median of which was reported to be 47 years in clinically affected SLC20A2 gene mutation carriers [1]. These three individuals also showed relatively mild calcifications in the brain, especially patient III: 3, who was only aged 5 years.

By sequencing, a reported SLC20A2 gene truncating mutation, c.1723G > T, p.(Glu575\*), was identified in the current family. This mutation is predicted to cause the substitution of Glu575 with a new stop codon in the exon 10 of SLC20A2 gene and is predicted to encode a truncated and dysfunctional protein reduced by 78 amino acids compared with the wild-type protein. Recently, Balck et al. [1] reviewed the cases of 167 index patients carrying SLC20A2 gene mutations reported in previous studies and found that missense mutations were the most common mutation type (47%), followed by frameshift (18%), nonsense (16%), and splice site variations (10%). The c.1723G>A, p.( Glu575Lys) mutation was the most frequent mutation and was found five times. This mutation was at the same gene locus as the mutation found in the current family, suggesting that this site is a mutation hotspot in the SLC20A2 gene. The SLC20A2 gene encodes the 652 amino acid long type-III sodiumdependent phosphate transporter 2 (PiT2), which is a membrane protein with 12 transmembrane domains that plays a major role in the maintenance of cellular Pi homeostasis in the brain. Mutations in the SLC20A2 gene caused Pi transport activity dysfunction of the PiT2 protein, subsequently leading to disrupted Pi homeostasis and ultimately inducing pathological calcium deposition in the brain and PFBC [7]. Previous studies have shown that both haploinsufficiency and dominant negative effects may be the likely mechanism responsible for SLC20A2-linked PFBC [7-9]. Thus, further studies should be performed to elucidate the mechanism of SLC20A2 gene mutations causing PFBC.

The proband in our study was treated with a low dose of quetiapine and responded well without any side effects, which is consistent with other reported cases [2, 4, 10]. However, the prescription of antipsychotic drugs for PFBC patients should be done with caution and personalized, as these drugs may exacerbate extrapyramidal symptoms. The search for an agent to increase PiT2 protein activity is important for the future treatment of PFBC patients [7].

In conclusion, we describe a *SLC20A2*-related Chinese family with PFBC in which the proband presented with purely psychiatric symptoms. The penetrance of the disease in this family appeared to be quite low. This report provides novel insights into the clinical heterogeneity of PFBC. Further investigations are required to determine the genetic pathogenesis of PFBC and search for potential therapeutic targets of the disease.

#### Abbreviations

PFBC: Primary familial brain calcification; CT: Computed tomography; PiT2: Type-III sodium-dependent phosphate transporter2.

#### **Supplementary Information**

The online version contains supplementary material available at https://doi. org/10.1186/s12883-022-02798-9.

Additional file 1. Brain CT scan images. A-I Brain CT scan images of individuals I: 1, I: 2, II: 1, II: 4, III: 1, III: 2, III: 3, III: 4, and III: 5.

Additional file 2. DNA sequencing results. A-I DNA sequencing results of individuals I: 1, I: 2, II: 1, II: 4, III: 1, III: 2, III: 3, III: 4, and III: 5.

#### Acknowledgements

We are deeply grateful to the family members for their participation in this study. Weiting Bu and Lijing Hou contributed equally to this manuscript.

#### Authors' contributions

WTB and LJH wrote the manuscript. MJZ and XML performed neurological examinations. RYZ performed psychiatric examinations. XYZ and XZ assessed the mutation. JYT analysed neuroimages. XML designed the report and drafted the manuscript. All authors read and approved the final manuscript.

#### Funding

This study was supported by the Shandong Provincial Natural Science Foundation [ZR2013HQ016 and ZR2021MH059] and the Key Research and Development Project of Shandong Province [2015GGH318011]. The funders played no role in the design of the study; the collection, analysis or interpretation of the data; the writing this report; or the decision to submit the report for publication.

#### Availability of data and materials

All data have been presented within the manuscript and its supplementary information files.

#### Declarations

#### Ethics approval and consent to participate

This study was approved by the Ethics Committee of Shandong First Medical University.

#### Consent for publication

Written informed consent for the publication of their clinical details and clinical images was obtained from the patients or the parents of the patients. A copy of the written consent is available for review by the editor of this journal.

#### **Competing interests**

The authors declare that they have no competing interests.

#### Author details

<sup>1</sup>Department of Neurology, Shandong Provincial Qianfoshan Hospital, Weifang Medical University, 250014 Jinan, People's Republic of China. <sup>2</sup>Institute of Traditional Chinese Medicine Pharmacology, Shandong Academy of Chinese Medicine, 250014 Jinan, People's Republic of China. <sup>3</sup>Department of Neurology, the First Affiliated Hospital of Shandong First Medical University & Shandong Provincial Qianfoshan Hospital, 16766 Jingshi Road, 250014 Jinan, Shandong, People's Republic of China. <sup>4</sup>Department of Psychiatry, Shandong Mental Health Center Affiliated to Shandong University, 250014 Jinan, People's Republic of China.

# Received: 12 April 2022 Accepted: 13 July 2022 Published online: 18 July 2022

#### References

- Balck A, Schaake S, Kuhnke NS, Domingo A, Madoev H, Margolesky J, et al. Genotype–phenotype relations in primary familial brain calcification: Systematic MDSGene review. Mov Disord. 2021;36:2468–80.
- Nicolas G, Guillin O, Borden A, Bioux S, Lefaucheur R, Hannequin D. Psychosis revealing familial idiopathic basal ganglia calcification. Gen Hosp Psychiatry. 2013;3:e3–5.
- Subedi S, Mukhi S, Pandey P. Fahr's disease presenting with manic symptoms. J Nepal Med Assoc. 2018;56:553–5.
- Uno A, Tamune H, Kurita H, Hozumi I, Yamamoto N. SLC20A2-associated idiopathic basal ganglia calcification-related recurrent psychosis response to low-dose antipsychotics: A case report and literature review. Cureus. 2020;12:e12407.
- Moreno-Küstner B, Martín C, Pastor L. Prevalence of psychotic disorders and its association with methodological issues. A systematic review and meta-analyses. PLoS ONE. 2018;13:e0195687.
- van Os J, Linscott RJ, Myin-Germeys I, Delespaul P, Krabbendam L. A systematic review and meta-analysis of the psychosis continuum: evidence for a psychosis proneness-persistence-impairment model of psychotic disorder. Psychol Med. 2009;39:179–95.
- Inden M, Kurita H, Hozumi I. Characteristics and therapeutic potential of sodium-dependent phosphate cotransporters in relation to idiopathic basal ganglia calcification. J Pharmacol Sci. 2022;148:152–5.
- Wang C, Li Y, Shi L, Ren J, Patti M, Wang T, et al. Mutations in SLC20A2 link familial idiopathic basal ganglia calcification with phosphate homeostasis. Nat Genet. 2012;44:254–6.
- Larsen FT, Jensen N, Autzen JK, Kongsfelt IB, Pedersen L. Primary brain calcification causal PiT2 transport-knockout variants can exert dominant negative effects on wild-type PiT2 transport function in mammalian cells. J Mol Neurosci. 2017;61:215–20.
- Tololeski BP, Debeljak M, Benedik MP, Rigler T, Kyriakopoulos M, Kotnik P, et al. The use of quetiapine in treatment of acute psychotic symptoms in an adolescent patient with primary brain calcification: a case report. BMC Psychiatry. 2019;19:e67.

#### **Publisher's Note**

Springer Nature remains neutral with regard to jurisdictional claims in published maps and institutional affiliations.