

**CASE REPORT**

**Open Access**



# A case of membranoproliferative glomerulonephritis associated with curved fibril deposition

Ikuo Narita<sup>1\*</sup>, Michiko Shimada<sup>1</sup>, Takeshi Fujita<sup>1</sup>, Reiichi Murakami<sup>1</sup>, Masayuki Nakamura<sup>1</sup>, Norio Nakamura<sup>1,2</sup>, Hideaki Yamabe<sup>1</sup> and Ken Okumura<sup>1</sup>

## Abstract

**Background:** It is sometimes challenging to diagnose unusual cases of fibrillary glomerulonephritis (FGN) and immunotactoid glomerulopathy (ITG), the rare causes of nephrotic syndrome.

**Case presentation:** A 75-year-old Japanese woman presented with nephrotic syndrome, microhematuria and renal insufficiency. Renal biopsy revealed membranoproliferative glomerulonephritis (MPGN) with IgM and weak C3 deposition. Congo red stain was negative. Electron microscopy demonstrated massive fibrils in the subendothelium, mesangium and subepithelium. The fibrils were partially parallel, partially curved and 17 nm in diameter. Cryoglobulin, hepatitis B virus (HBV) antigen, hepatitis C virus (HCV) antibody or antinuclear antibody were negative.

**Conclusion:** We report a case of MPGN associated with peculiar non-amyloid fibril deposition corresponding to neither FGN nor ITG.

**Keywords:** Membranoproliferative glomerulonephritis, Fibrillary glomerulonephritis, Immunotactoid glomerulopathy

## Background

FGN and ITG are glomerular deposition diseases with immunoglobulin-derived non-amyloid fibrils. The distinction between ITG and FGN is generally based on the appearance, thickness and the arrangement of the deposited fibrils. Typically, in FGN, fibrils are solid, 12–24 nm in diameter and the arrangement is random. Whereas, in ITG, fibrils are microtubule, diameter is >30 nm and parallel arrangement is observed [1].

In this report, we describe a case of MPGN associated with peculiar fibril deposits corresponding to neither FGN nor ITG.

## Case presentation

A 75-year-old Japanese woman presented with nephrotic syndrome, microhematuria and renal insufficiency. She had been treated as hypertension for 15 years. She was deaf since she was 6 years old for unknown reason.

6 months prior to admission, she developed erythema nodosum but Crohn's disease, Sarcoidosis, Mycobacterium tuberculosis and malignancy were denied, and had been treated with prednisolone 10 mg per day. Then she noted pretibial edema and was referred to our hospital as nephrotic syndrome.

At the time of admission, blood pressure was 177/99 mmHg, the height was 148 cm, and the weight was 58.4 kg. She exhibited edema in her face and both lower extremities. Pigmentation was seen on her legs but erythema was not present. The results of laboratory test on admission were as follows: hemoglobin 9.4 g/dl; red blood count  $336 \times 10^4/\mu\text{l}$ ; white cell count  $11500/\mu\text{l}$ ; platelet count  $569 \times 10^3/\mu\text{l}$ ; blood urea nitrogen 18 mg/dl; serum creatinine (sCr) 1.55 mg/dl; serum total cholesterol 286 mg/dl; triglycerides, 249 mg/dl; total protein 4.9 g/dl; albumin 2.3 g/dl; serum IgG 301 mg/dl; IgA 42 mg/dl; IgM 28 mg/dl. The levels of serum complement, free  $\kappa$  and  $\lambda$  light chains were within normal limits. Electrophoresis of serum and urine revealed no monoclonal spikes. Cryoglobulin, HBV antigen, HCV antibody and antinuclear antibody were not detected. Urinalysis

\* Correspondence: iku621@yahoo.co.jp

<sup>1</sup>Department of Cardiology and Nephrology, Hirosaki University Graduate School of Medicine, 5 Zaifu-cho, Hirosaki 036-8562, Japan  
Full list of author information is available at the end of the article

showed massive proteinuria (8.0 g/gCr) and microscopic hematuria (>100/HPF). A renal biopsy was performed. On light microscopy, 13 glomeruli were observed and 11 glomeruli exhibited global sclerosis and two glomeruli exhibited lobular accentuation and mesangial hypercellularity, therefore, diagnosed as membranoproliferative glomerulonephritis (MPGN) (Fig. 1). Immunofluorescent study showed weakly positive C3 and fringe pattern for IgM (Fig. 2). Whereas, staining for IgA, IgG and C1q were negative. Congo red staining was negative. Additional immunofluorescent staining for IgG1-4, kappa light chain, delta light chain were also negative. Electron microscopy showed effacement of the glomerular epithelial foot process and massive fibril deposits in the subendothelium, mesangial area and subepithelium (Fig. 3a, b). Under high magnification, the fibrils were non-branching, partially parallel, partially curved and 17 nm in diameter, and some of the fibrils formed spherical structure (Fig. 3c). Additionally, bone marrow biopsy was performed and no specific abnormalities were found. She was treated with increased dose of oral prednisolone (20 mg/day). In 3 month, the amount of urinary protein was reduced from 8.0 to 2.0 g/gCr, however, the level of sCr increased from 1.5 to 2.5 mg/dl. The amount of urinary protein was re-increased concomitant with the reduction of prednisolone. Whereas, serum creatinine levels were progressively elevated, and she required hemodialysis in 15 months since the renal biopsy.

## Discussion

In the glomerulopathies with congo-red negative fibrillar deposits, firstly, non-immunoglobulin derived deposits in diabetes mellitus needs to be excluded. Next, lupus nephritis and cryoglobulinemia should be excluded [1]. Some experts contend that monoclonal gammopathy as well needs to be excluded before the diagnosis of FGN and ITG [1, 2], although some of the previous case



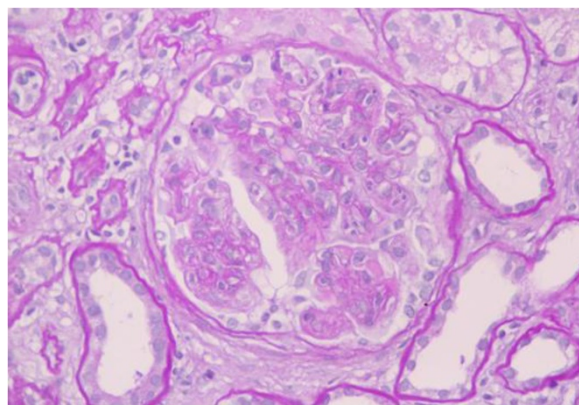

**Fig. 1** Light microscopy showed lobular accentuation and mesangial hypercellularity

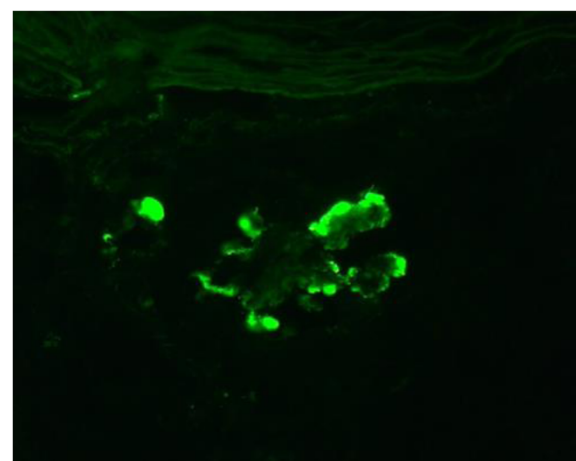

**Fig. 2** Immunofluorescent staining for IgM was positive along the capillary loop

reports included the cases with monoclonal spikes in the serum or in the urine [3, 4]. The diagnosis of FGN and ITG has been relatively established in the typical cases, however, there always has been some overlap [5], and fibrils sometimes have atypical appearances, for example, they may be curved or have lamellar structure [4, 6]. In our case, the fibrils were partially parallel, partially curved and appearing as 17 nm in diameter. The fibrils did not have the microtubular appearances, and some of the fibrils formed spherical structures which are the rare findings [7]. Thus, the fibrils were not compatible with typical FGN nor ITG.

In our case, IgM and C3 staining was positive, but IgG was negative. The Brady et al. analyzed the results of immunofluorescence data in the FGN or ITG. IgG was positive in 97 % cases, and IgM was positive in ~50 % [8]. The absence of IgG is unusual, however, it was probably because most glomeruli already reached total sclerosis which hampered proper staining. The diagnosis of MPGN in the light microscopy was most frequent in FGN or ITG in the past report [9], thus our case was compatible.

Pronovost et al. analyzed 186 patients with FGN/ITG, and suggested that lymphoproliferative malignancy was more frequent in ITG compared with FGN, although the significance disappeared when the patients with monoclonal spike in the urine or in the serum were excluded [5]. In the comparison of 61 patients with FGN and 6 patients with ITG, Rosenstock et al. reported that lymphoproliferative disease, monoclonal spike in the serum or urine and hypocomplementemia was significantly frequent in ITG [9]. Of note, they reported a case initially diagnosed as ITG, and cryogloblinemia was detected in the third attempt. In the cases with HCV positive or hypocomplementemia, repeated tests for the cryogloblinemia may be necessary.

**A**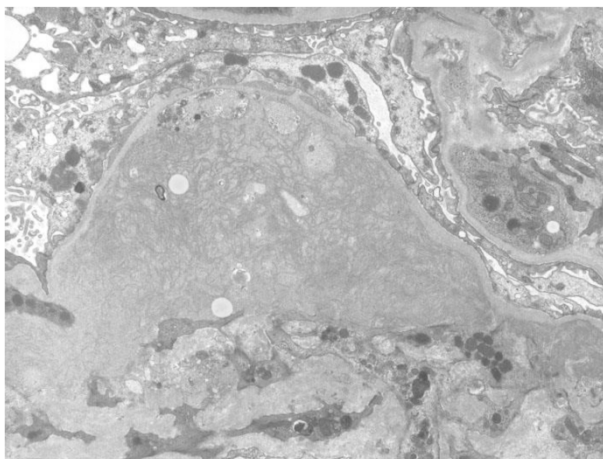 **B**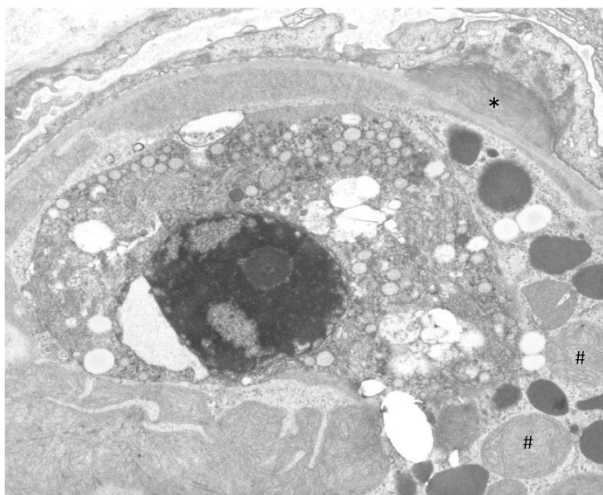 **C**

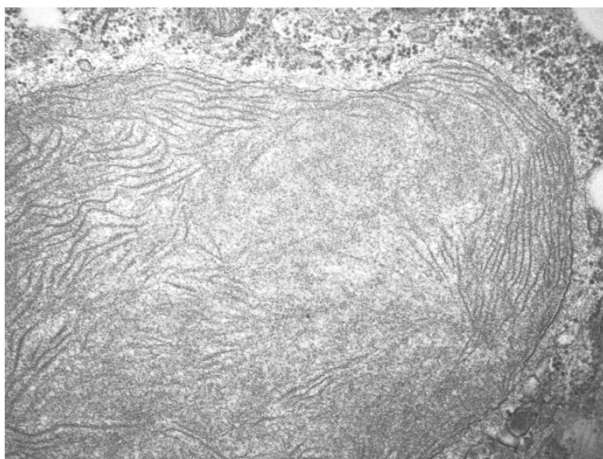

**Fig. 3 a** Electron microscopy showed effacement of the glomerular epithelial foot process and fibrillar deposits in the subendothelial and mesangial area (original magnification  $\times 5750$ ). **b** Massive deposits are present in the mesangial and subendothelial area, and some of them formed spherical structure (#). Subepithelial deposit is also observed (\*) (original magnification  $\times 11500$ ). **c** The deposits consist of non-branching elongated fibrils. The fibrils are partially parallel and 17 nm in diameter (original magnification  $\times 46000$ )

Generally, renal prognosis is poor and progression to end stage renal disease (ESRD) occurs in approximately half of the patients within several years [4]. In our case, proteinuria was partially responsive to corticosteroid, however, renal dysfunction was rapidly progressive and reached ESRD in 15 months. The previous reports also showed the effectiveness of the corticosteroid for the treatment of FGN or ITG in some cases [10, 11].

The precise pathogenesis of FGN and ITG is still unknown, and the differences in the clinical courses are obscure. Therefore, there still is a debate whether FGN and ITG are two separate conditions or not.

In contrast to Amyloidosis, systemic involvement is unusual in the FGN/ITG. In our case, erythematous nodosum appeared 6 months prior to the diagnosis of nephrotic syndrome, however, the causal relationship was unclear.

Thus, in the present case, the clinical course, pathological findings in PAS staining and immunofluorescent staining were compatible with FGN or ITG, although morphological findings in the electron microscopy were applicable to neither FGN nor ITG.

## Conclusions

In conclusion, electron microscopy is essential for the diagnosis of glomerulopathy with fibril depositions. We report a peculiar case of MPGN associated with nonspecific fibril deposition which applies to neither FGN nor ITG.

## Consent

Written informed consent was obtained from the patient for publication of the study in the BMC Nephrology.

## Abbreviations

FGN: Fibrillary glomerulonephritis; ITG: Immunotactoid glomerulopathy; MPGN: Membranoproliferative glomerulonephritis; HBV: Hepatitis B virus; HCV: Hepatitis C virus; ESRD: End stage renal disease.

## Competing interests

The authors declare that they no competing interests.

## Authors' contributions

IN and MS prepared the manuscript and performed the literature search. HY, NN and KO revised the manuscript. IN, TF, MS, RM and MN treated the patient. All authors read and approved the final manuscript.

**Acknowledgement**

We thank Prof. Charles E. Alpers for his critical advice in the assessment of renal histological findings.

**Author details**

<sup>1</sup>Department of Cardiology and Nephrology, Hirosaki University Graduate School of Medicine, 5 Zaifu-cho, Hirosaki 036-8562, Japan. <sup>2</sup>Community Medicine, Hirosaki University Graduate School of Medicine, 5 Zaifu-cho, Hirosaki 036-8562, Japan.

Received: 28 April 2015 Accepted: 30 June 2015

Published online: 15 September 2015

**References**

- Schwartz MM. Immunotactoid glomerulopathy. *J Am Soc Nephrol.* 2002;13(5):1390–7.
- Korbet SM, Schwartz MM, Lewis EJ. Immunotactoid glomerulopathy (fibrillary glomerulonephritis). *Clin J Am Soc Nephrol.* 2006;1(6):1351–6.
- Ivanyi B, Degrell P. Fibrillary glomerulonephritis and immunotactoid glomerulopathy. *Nephrol Dial Transplant.* 2004;19(9):2166–70.
- Alpers CE, Kowalewska J. Fibrillary glomerulonephritis and immunotactoid glomerulopathy. *J Am Soc Nephrol.* 2008;19(1):34–7.
- Pronovost PH, Brady HR, ME G, Espinoza O, Rennke HG. Clinical features, predictors of disease progression and results of renal. *Nephrol Dial Transplant.* 1996;11:837–42.
- Joh K, Aizawa S, Takahashi T, Hatakeyama M, Muto S, Asano Y, et al. Microlamellar structures in lobular glomerulonephritis associated with monoclonal IgG lambda paraproteinemia. A case report and review of the literature. *Acta Pathol Jpn.* 1990;40(12):913–21.
- Jain S, Chhabra D. A case of immunotactoid glomerulopathy with rapid progression to end-stage renal disease. *TheScientificWorldJOURNAL.* 2009;9:1348–54.
- Hugh RB. Fibrillary glomerulopathy. *Kidney Int.* 1998;53(1998):1421–9.
- Rosenstock JL, Markowitz GS, Valeri AM, Sacchi G, Appel GB, D'Agati VD. Fibrillary and immunotactoid glomerulonephritis Distinct. *Kidney Int.* 2003;63(4):1450–61.
- Dickenmann M, Schaub S, Nicleleit V, Mihatsch M, Steiger J, Brunner F. Fibrillary glomerulonephritis: early diagnosis associated with steroid responsiveness. *Am J Kidney Dis.* 2002;40(3):E9.
- Kinomura M, Maeshima Y, Kadera R, Morinaga H, Saito D, Nakao K, et al. A case of immunotactoid glomerulopathy exhibiting nephrotic syndrome successfully treated with corticosteroids and antihypertensive therapy. *Clin Exp Nephrol.* 2009;13(4):378–84.

**Submit your next manuscript to BioMed Central and take full advantage of:**

- Convenient online submission
- Thorough peer review
- No space constraints or color figure charges
- Immediate publication on acceptance
- Inclusion in PubMed, CAS, Scopus and Google Scholar
- Research which is freely available for redistribution

Submit your manuscript at  
www.biomedcentral.com/submit

