



CASE REPORT

Open Access

Epididymis rhabdomyoma: A case report and literature review

Yang Han¹, Xue-shan Qiu¹, Qing-chang Li¹, Yu-chen Han¹, Xu-yong Lin¹, Qing-fu Zhang¹, Jian Wang¹, En-hua Wang^{1*} and Ze-liang Li²

Abstract

Genital rhabdomyoma is very rare tumor that usually occurs in the vulvar of young women. Epididymis rhabdomyoma in a young man is extremely uncommon and has rarely been reported. Here, we report a case of epididymis rhabdomyoma of a 17-year-old man and review the literatures.

Virtual slide: The virtual slide(s) for this article can be found here: <http://www.diagnosticpathology.diagnomx.eu/vs/1177628224692794>

Keywords: Rhabdomyoma, Epididymis, Epididymis rhabdomyoma immunohistochemistry

Background

Rhabdomyoma is an exceedingly rare benign tumor of striated muscle. It can be divided into the following categories: cardiac rhabdomyomas and extracardiac rhabdomyomas, which are relatively rare [1]. Genital rhabdomyoma is even more uncommon, usually occurs in the vulva of young women [2,3]. Epididymal rhabdomyoma is extremely rare in the world and has rarely been reported [4,5]. Here, we report a case of epididymis rhabdomyoma of a 17-year-old man and review of the literatures.

Clinical history

A 17-year-old Chinese man presented with a painless, indurated, right testicular mass and no other associated symptoms. The patient felt the mass increased slowly during the past 2 years. He denied any history of trauma to testes, systemic TB (tuberculosis), genital infections, or STD (sexually transmitted diseases). The patient denied his family history ever had male genital tumor, such as von Hippel-Lindau disease (a risk factor of epididymal papillary cystadenomas) or other genitourinary diseases [6]. During the past 2 years, he tried a variety of non-surgical treatments, including traditional Chinese medicine, but the mass had no significant change. At first, his mother, a farmer, believed sexual intercourse might reduce the mass, but one

year after married, the mass didn't shrink. Physical examination showed a firm, nontender mass in the right scrotal sac, measured about 1.5 cm × 1.0 cm × 1.0 cm and was considered originated from epididymis. The left scrotal sac was unremarkable. The penis was uncircumcised. The rectal examination was within normal limits. Urinalysis revealed no significant abnormalities. Serum human chorionic gonadotropin (hCG) and α -fetoprotein (AFP) levels were not elevated. Ultrasound revealed a slightly inhomogeneous nodule in the head region of the right epididymis, about 1.51 cm × 1.13 cm. Inguinal exploration with possible right radical orchiectomy versus right epididymis tumor resection was scheduled. Surgical findings: A 1.5 cm × 1.0 cm × 1.0 cm firm mass involved the head of the right epididymis. There was no obvious abnormal in the right testis and the tunica vaginalis was intact. Intraoperative frozen section diagnosis of the epididymal mass considered a benign tumor, possibly leiomyoma (Figure 1, C). Conservative excision of the mass with preservation of the right epididymis and testis was performed. No adjuvant treatment was performed and the patient is well, without recurrence 6 months after surgery.

Pathology

GROSS

A firm mass with tan white fibrous capsule measured 1.5 cm × 1.0 cm × 1.0 cm in the head of epidymis (Figure 1, A). The cut surface of the tumor was solid, tan-white, had a faint fascicular pattern (Figure 1, B). No hemorrhage or necrosis was noted.

* Correspondence: wangeh@yahoo.cn

¹Department of Pathology, College of Basic Medical Sciences and First Affiliated Hospital of China Medical University, Shenyang, China
Full list of author information is available at the end of the article

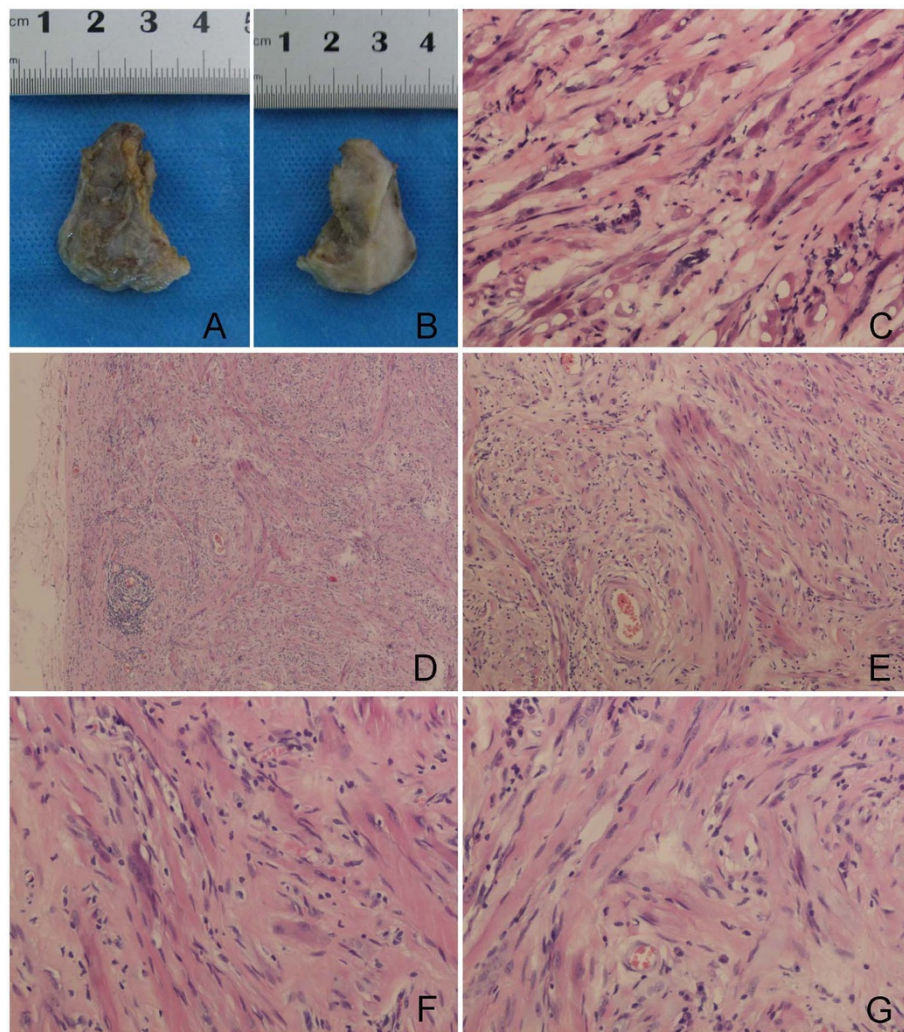

Figure 1 A and B, gross appearance of tumor. The mass with part of thin fibrous capsule (A) and the cut surface was solid, tan-white and had a faint fascicular pattern (B). C, The frozen section, a little ice crystals in the tissue, HE $\times 400$. D-G, Bland-appearing, round, spindled, elongated, ribbon cells with abundant eosinophilic cytoplasm and eccentrically placed, oval nuclei rhabdomyocytes with cross-striations. No mitosis or atypia is noted. Mononuclear cells infiltrate. D, HE $\times 100$; E, HE $\times 200$; and F&G, HE $\times 400$.

Histology and immunohistochemistry

The tumor was fixed in 10% formalin and embedded in paraffin. Several 4- μ m sections were cut from each paraffin block. Hematoxylin-eosin (HE) and immunohistochemical (IHC) stains were performed. IHC staining was performed using the streptavidin-peroxidase system (Ultrasensitive; MaiXin Inc., Fuzhou, China) according to the manufacturer's instruction. Commercially available prediluted monoclonal antibodies against the following antigens were employed: Actin (sm, smooth muscle) (1:200; Mouse mAb (DE-B-5), Merck), CK (1:200; Mouse mAb (B311.1), Merck), S-100 (1:200; Mouse mAb (1B2), Merck), CD34 (1:200; Mouse mAb (QBEnd/10), Merck), Vimentin (1:200;

Mouse mAb (V-9), Merck), Desmin (1:200; Mouse mAb (DE-B-5), Merck) and Ki-67 (1:200; MIB1, Dako). The immune reactions were visualized with the use of DAB as the chromogen (Sigma-Aldrich Co, St Louis, Mo, USA). All internal and external controls worked appropriately.

Results

Microscopically, the mass showed a proliferation of rhabdomyocytes in a background of dense connective tissue. Microscopic examination found multiple defined nests of mature, round to fusiform, elongated, ribbon cells with abundant eosinophilic cytoplasm and eccentrically placed, oval nuclei. The nuclei were uniform and round. No

pleomorphism, atypia, mitotic figures or pathological mitotic were identified. Focal adipocyte collections were noted among the dense fibrous connective and little mucilage tissue. A scant, patchy mononuclear cell

infiltrate, perhaps due to slight chronic inflammation caused by tumor growth, was present throughout the tumor (Figure 1, D-G). Immunohistochemical stains showed these lesional cells to be negative for CK, CD34,

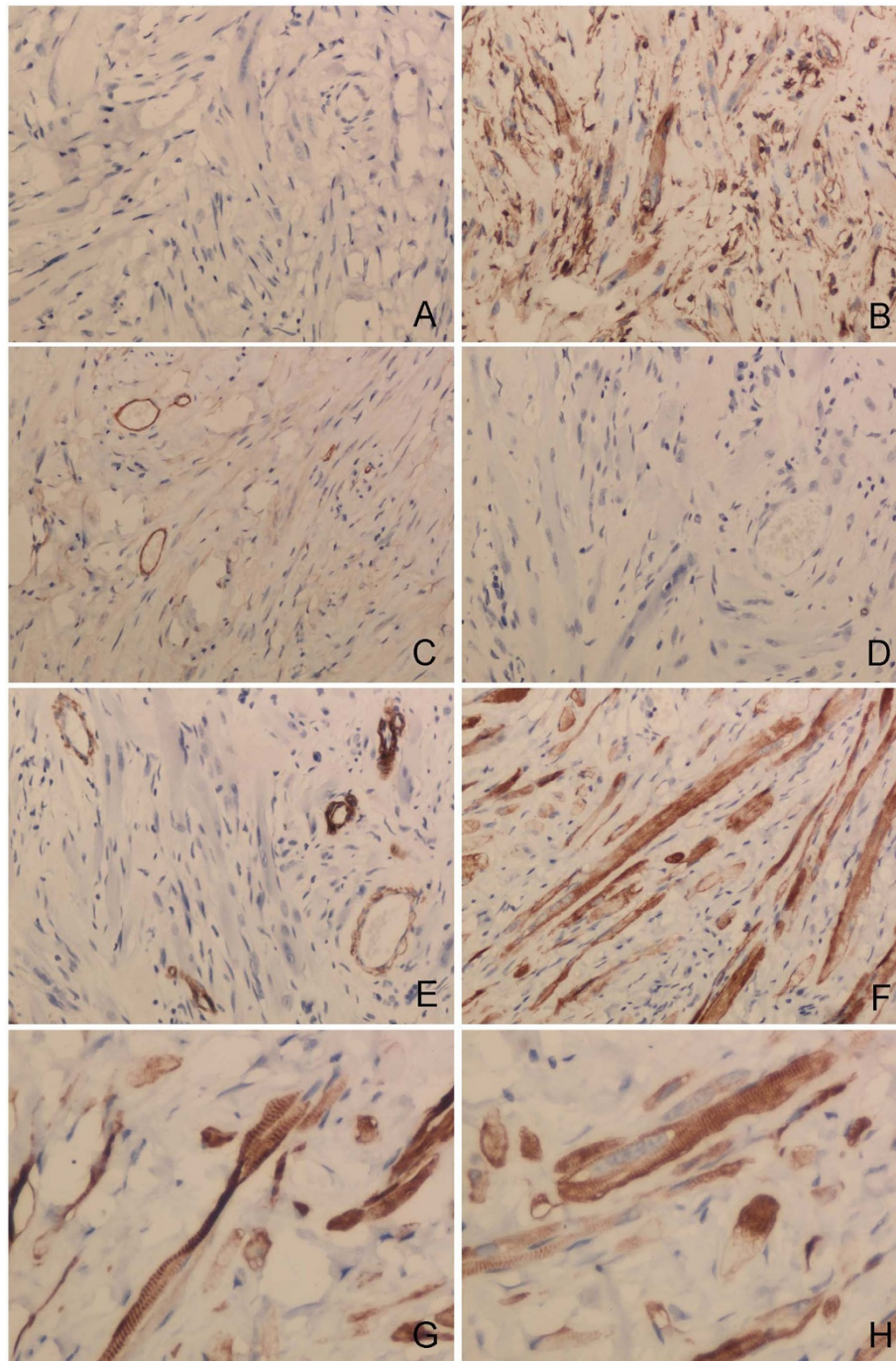

Figure 2 IHC staining of the tumor with strong staining of tumor cells for Vimentin (B, $\times 200$) and Desmin (F, $\times 200$; G&H, $\times 400$). Negative for CK (A, $\times 200$), CD34 (C, $\times 200$), S-100 (D, $\times 200$) and Actin (sm) (E, $\times 200$). Note the striate in the tumor cells (G&H), CD34, staining of vascular endothelial cells (C) and actin (sm), staining of vascular myoepithelial cells (E).

S-100, Actin (sm), and positive for Vimentin and Desmin. Ki-67, a proliferation marker, was positive in less than 1% of lesional cells (Figure 2). The final diagnosis was right epididymis fetal rhabdomyoma.

Discussion

Rhabdomyomas are benign tumors of striated muscle cells and generally divided into the following categories: cardiac rhabdomyomas, which are relatively common, and extracardiac rhabdomyomas (occurring outside of the heart), which are rare (comprising only 2% of all tumors with striated muscle differentiation) [2,3]. Based on clinical manifestations and morphological characteristics, the extracardiac forms of rhabdomyoma are subclassified into 4 distinct types: (1) the fetal type, a rare form that affects the head and neck region but occurs in both children and adults. Within the fetal subtype, there is a wide spectrum of histology reflecting the degree of differentiation [7,8]; (2) the adult type, usually found in the head and neck region of the older person and slowly growing, more than 40% recur. This type tumors can be multinodular, cells are rounder, and there are crystalline cytoplasmic inclusions of hypertrophic Z-band material [9-11]; (3) the genital type, a tumor-like polypoid or cystic mass that has been described commonly in the genital tract of middle-aged women with a mean age of 42 years. This type resembled fetal rhabdomyomas in architecture but showed greater maturity of the myocytes [4,12,13]; and (4) rhabdomyomatous mesenchymal hamartomas, a peculiar striated muscle proliferation that occurs chiefly in the periorbital and perianal region of infants and young children. The pathologic subtype does not necessarily reflect the age of the patient.

The differential diagnosis of an epididymal tumor includes TB, spermatic granuloma, adenomatoid tumor (a common tumor in this location), mesothelioma, papillary cystadenoma (especially if the patient has a family history of von Hippel-Lindau disease), and embryonal rhabdomyosarcoma. The right epididymal tumor removed from the young patient showed clinicopathologic features typical of the genital variant of extracardiac rhabdomyoma. Additional histologic considerations consist of other benign processes, such as leiomyoma and fibromatosis; the presence of cross-striations and IHC steins rule out leiomyoma or fibromatosis. Histologically, the fetal variant of rhabdomyoma shares many features of the genital variant, and usually has a more myxoid and less collagenous stroma with proliferation of immature mesenchymal cells and is more cellular. Embryonal rhabdomyosarcoma should be considered in the differential diagnosis, in which one would expect to find necrosis, increased mitotic activity, abnormal mitoses, nuclear atypia, pleomorphism, anaplasia and a high proliferation index, e.g. Ki67 > 5% [14].

Here, we report this quite rare tumor and provide comprehensive figures, including gross appearance, HE and IHC staining. This is the third epididymal rhabdomyoma described in the English literature [4,5]. The first two cases are both 20 years old. They did not present specific symptoms, and a tumor mass in left epididymis (5.5 cm × 4.0 cm × 2.5 cm and 5.0 cm × 4.0 cm × 2.0 cm respectively) was the only finding. The probable origin is the cremaster muscle. Additionally, there are other six rhabdomyomas in the male genitourinary tract described in English, two in the spermatic cord (67-year-old man, 3.0 cm × 2.0 cm × 2.0 cm, 17-year-old man, 3.5 cm × 2.4 cm × 2.1 cm, respectively) [10,15], one in the tunica vaginalis (19-year-old man) [12], one in prostate (nineteen-year-old white man) [16] and two paratesticular (10 months of infant, 1.5 cm and 55-year-old man, 6.0 cm × 5.5 cm × 4.5 cm, respectively) [17,18]. When faced with a pleomorphic mesenchymal tumor in the male genitourinary tract, pathologists should remember the diagnosis of rhabdomyoma. To our knowledge, rhabdomyomas exhibited benign behavior and low recurrence rate in other sites. Further documentation and follow-up of such cases will help better define the biological behavior and prognosis of the rhabdomyomas.

Competing interests

The authors declare that they have no competing interests.

Author details

¹Department of Pathology, College of Basic Medical Sciences and First Affiliated Hospital of China Medical University, Shenyang, China. ²Department of Urology, First Affiliated Hospital of China Medical University, Shenyang, China.

Authors' contributions

YH analyzed the data, diagnosed and wrote the manuscript as a major contributor. XQ, QL, YH, XL, QZ, JW contributed to diagnose and management of the patient. EW carried out the histopathological evaluation and helped to write manuscript. ZL performed the operation. All authors have read and approved the final manuscript.

Received: 10 March 2012 Accepted: 20 April 2012

Published: 20 April 2012

References

1. Willis J, Abdul-Karim FW, Di Sant'Agnese PA: **Extracardiac rhabdomyomas.** *Semin Diagn Pathol* 1994, **11**(1):15-25.
2. Enzinger FM: *WS, eds: Soft Tissue Tumors.* 2nd edition. St Louis, Mo: Mosby; 1988.
3. Agamanolis DP, Dasu S, Krill CE Jr: **Tumors of skeletal muscle.** *Hum Pathol* 1986, **17**(8):778-795.
4. Wehner MS, Humphreys JL, Sharkey FE: **Epididymal rhabdomyoma: report of a case, including histologic and immunohistochemical findings.** *Arch Pathol Lab Med* 2000, **124**(10):1518-1519.
5. Matsunaga GS, Shepherd DL, Troyer DA, Thompson IM: **Epididymal rhabdomyoma.** *J Urol* 2000, **163**(6):1876.
6. Choyke PL, Glenn GM, Wagner JP, Lubensky IA, Thakore K, Zbar B, Linehan WM, Walther MM: **Epididymal cystadenomas in von Hippel-Lindau disease.** *Urology* 1997, **49**(6):926-931.
7. Sencan A, Mir E, Sencan AB, Ortac R: **Intrascrotal paratesticular rhabdomyoma: a case report.** *Acta Paediatr* 2000, **89**(8):1020-1022.
8. OS PA: In *Myogenic tumors of soft tissue.* Edited by Coffin CM, Dehner LP, O'Shea PA. Baltimore: Pediatric soft tissue tumours. A clinical, pathological, and therapeutic approach. Philadelphia, PA, Williams & Wilkins 1997, pp214-253.

9. Moran JJ, Enterline HT: **Benign Rhabdomyoma of the Pharynx. a Case Report, Review of the Literature, and Comparison with Cardiac Rhabdomyoma.** *Am J Clin Pathol* 1964, **42**:174–181.
10. Maheshkumar P, Berney DM: **Spermatic cord rhabdomyoma.** *Urology* 2000, **56**(2):331.
11. Kapadia SB, Meis JM, Frisman DM, Ellis GL, Heffner DK, Hyams VJ: **Adult rhabdomyoma of the head and neck: a clinicopathologic and immunophenotypic study.** *Hum Pathol* 1993, **24**(6):608–617.
12. Tanda F, Rocca PC, Bosincu L, Massarelli G, Cossu A, Manca A: **Rhabdomyoma of the tunica vaginalis of the testis: a histologic, immunohistochemical, and ultrastructural study.** *Mod Pathol* 1997, **10**(6):608–611.
13. Kapadia SBF: *Rhabdomyoma*. Lyon, France: IARC Press; 2002.
14. Andrade CR, Takahama Junior A, Nishimoto IN, Kowalski LP, Lopes MA: **Rhabdomyosarcoma of the head and neck: a clinicopathological and immunohistochemical analysis of 29 cases.** *Braz Dent J* 2010, **21**(1):68–73.
15. Davies B, Noh P, Smaldone MC, Ranganathan S, Docimo SG: **Paratesticular rhabdomyoma in a young adult: case study and review of the literature.** *J Pediatr Surg* 2007, **42**(4):E5–E7.
16. Morra MN, Manson AL, Gavrell GJ, Quinn AD: **Rhabdomyoma of prostate.** *Urology* 1992, **39**(3):271–273.
17. Kurzrock EA, Busby JE, Gandour-Edwards R: **Paratesticular rhabdomyoma.** *J Pediatr Surg* 2003, **38**(10):1546–1547.
18. Leite KR, Dantas KO, de Azevedo LS, Camara-Lopes LH: **Paratesticular rhabdomyoma.** *Ann Diagn Pathol* 2006, **10**(4):239–240.

doi:10.1186/1746-1596-7-4710.1186/1746-1596-7-47

Cite this article as: Han *et al.*: Epididymis rhabdomyoma: A case report and literature review. *Diagnostic Pathology* 2012 **7**:47.

**Submit your next manuscript to BioMed Central
and take full advantage of:**

- Convenient online submission
- Thorough peer review
- No space constraints or color figure charges
- Immediate publication on acceptance
- Inclusion in PubMed, CAS, Scopus and Google Scholar
- Research which is freely available for redistribution

Submit your manuscript at
www.biomedcentral.com/submit

