CASE REPORT



Open Access

Steroid responsive encephalopathy in cerebral amyloid angiopathy: a case report and review of evidence for immunosuppressive treatment

Raoul P Kloppenborg¹, Edo Richard¹, Marieke ES Sprengers², Dirk Troost³, Piet Eikelenboom¹, Paul J Nederkoorn^{1*}

Abstract

Cerebral amyloid angiopathy (CAA) is a common but often asymptomatic disease, characterized by deposition of amyloid in cerebral blood vessels. We describe the successful treatment of CAA encephalopathy with dexamethasone in a patient with CAA-related inflammation causing subacute progressive encephalopathy and seizures, which is an increasingly recognized subtype of CAA. The two pathological subtypes of CAA-related inflammation are described and a review of the literature is performed concerning immunosuppressive treatment of CAA-related inflammation to its pathological subtypes. Immunosuppressive therapy appears to be an appropriate treatment for CAA encephalopathy.

Background

Sporadic cerebral amyloid angiopathy (CAA) is a common but often asymptomatic neuropathological finding, characterized by the deposition of amyloid- β (A β) in small and medium-sized cerebral arteries, arterioles and sometimes capillaries of the meninges and brain parenchyma. Its prevalence is strongly associated with increasing age and has been reported to be as high as 57% percent in case series of asymptomatic patients over 60 years of age [1]. CAA is a common finding in patients with Alzheimer's disease (AD); but many patients with CAA do not develop AD. CAA can lead to lobar haemorrhage in non-hypertensive patients [2]. Other, less often reported clinical manifestations are seizures, transient neurological deficits and dementia other than AD [3]. In addition, more rare presentations have been reported, including space occupying lesions and leukoencephalopathy on magnetic resonance imaging (MRI) [4-6]. The latter is an increasingly recognized syndrome encompassing subacute encephalopathy, headache, seizures or focal neurological symptoms. Upon brain biopsy, an inflammatory process is found in relation to the vascular deposits of Aβ. In contrast to other Aβ-depositing disorders such as AD, immunosuppressive treatment has been reported to ameliorate both clinical and radiological symptoms of CAA encephalopathy, although with variable success [7]. This variability could be explained by the existence of different underlying pathological subtypes. We describe a patient with CAA-leukoencephalopathy, who was treated successfully with dexamethasone. We also performed a literature review concerning the use of immunosuppressive treatment for CAA-related inflammation with special attention to its pathological subtypes.

Case presentation

A 74-year-old man with an unremarkable medical history noted a progressive gait disorder in the months prior to admission. His wife recalled increased sleepiness and loss of initiative. After having seizures the patient was admitted to our hospital. The patient was disorientated in time and did not perform complicated tasks, although this could partly be attributed to apathy. He could not remember the reason for his stay in the hospital. The remaining neurological examination revealed no abnormalities. MRI showed confluent bifrontal white matter lesions and minimal enhancement of the white matter in the right frontal lobe after administration of gadolinium (Figure 1A-D). Routine laboratory measurements were normal. Cerebral spinal fluid examination revealed an elevated protein level (1.78 g/l). No malignant cells were found in the spinal fluid. After diagnostic work-up had excluded a primary tumour elsewhere



© 2010 Kloppenborg et al; licensee BioMed Central Ltd. This is an Open Access article distributed under the terms of the Creative Commons Attribution License (http://creativecommons.org/licenses/by/2.0), which permits unrestricted use, distribution, and reproduction in any medium, provided the original work is properly cited.

^{*} Correspondence: p.j.nederkoorn@amc.uva.nl

¹Department of Neurology, Academic Medical Center, Amsterdam, The Netherlands

in the body, low grade astrocytoma or gliomatosis cerebri was considered and a stereotactic brain biopsy was performed. Histopathological analysis showed extensive A β immunopositivity around smaller and larger blood vessels (Figure 2A, B). No neurofibrillary tangles or amyloid plaques were found in the parenchyma. Reactive gliosis, strong upregulation of microglia and multiple macrophages around the blood vessels in both white and grey matter were present (Figure 2C, D). The findings were compatible with sporadic CAA. After the patient developed progressive apathy, loss of initiative, magnetic gait and hypertonia of the extremities,

treatment with dexamethasone $(2 \times 4 \text{ mg/day})$ was started. There was a remarkable clinical improvement in the following days. The patient became alert, the hypertonia disappeared and he was able to walk with a wheeled walker. After 5 weeks, he was discharged from the hospital with a mild gait disorder. A 3 Tesla MRI three months after admission showed remarkable amelioration of the white matter abnormalities. Gradient echo sequences showed subcortical hypointensities, compatible with multiple microbleeds (figure 1). Dexamethasone treatment was tapered in the months after admission.

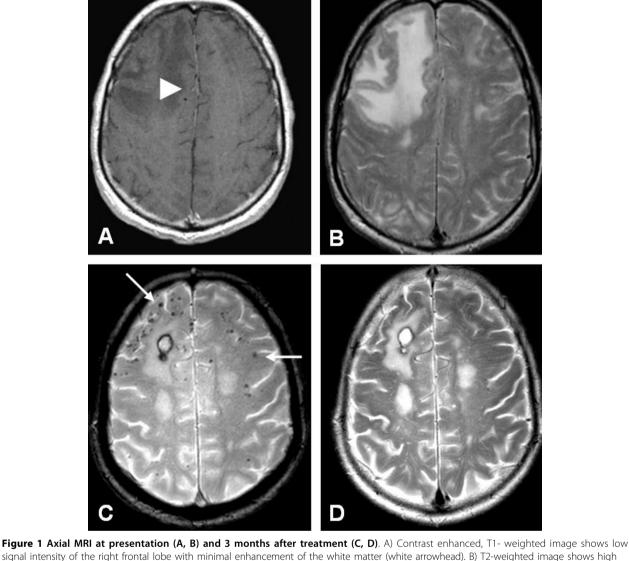

Figure 1 Axial MRI at presentation (A, B) and 3 months after treatment (C, D). A) Contrast enhanced, T1- weighted image shows low signal intensity of the right frontal lobe with minimal enhancement of the white matter (white arrowhead). B) T2-weighted image shows high signal intensity in the right frontal lobe. C) Gradient echo sequence shows subcortical 'black dots', consistent with microbleeds (white arrows), and a small postoperative hematoma after biopsy. D) T2-weighted image after treatment shows a decrease of high signal intensity in the right frontal lobe.

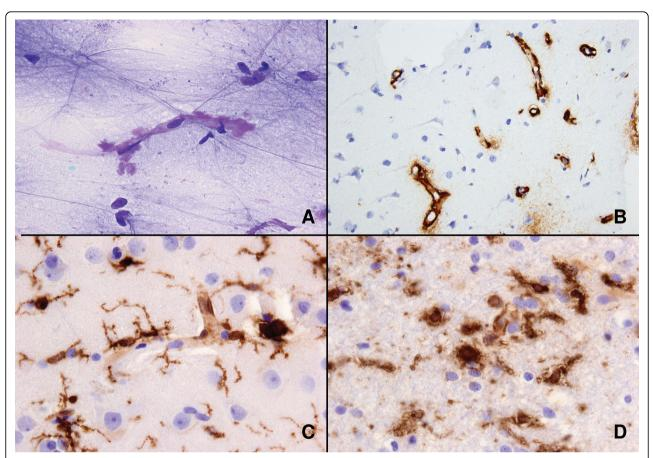

Figure 2 Cytological and histological examination of biopsy. A) Smear slide showing amyloid (metachromatic, purple) around a capillary (toluidin blue stain), B) paraffin-embedded material: extensive amyloid deposition around capillaries in cortex (Aβ immunoreaction), C) reactive gliosis and upregulation of microglia and macrophages in grey matter, D) reactive gliosis, upregulation of microglia and presence of macrophages in white matter (C and D, HLA-DR (CR3/43) immunoreaction).

Discussion

The clinical picture of CAA-related inflammation includes encephalopathy, seizures and headaches. Extensive vasogenic edema and/or leukoencephalopathy is visible on MRI, sometimes mimicking space-occupying lesions. Histological examination shows amyloid-laden vessels and the appearance of A β in close association with inflammatory cells, implicating A β as the potential trigger for the inflammatory response. It remains unclear why only a few CAA patients develop this response. A high percentage of such patients are homozygous for the ɛ4-allele of the apolipoprotein E gene (APOE ɛ4/ɛ4; 76.9% vs 5.1% in noninflammatory CAA) [6], which is associated with activation of complement and microglia. Additionally, trials of anti-A β vaccination in patients with Alzheimer's disease (AD) induced similar clinical, radiological and pathological inflammation as seen in CAA-related inflammation, suggesting an immune response to $A\beta$.

Unlike other $A\beta$ -depositing disorders, CAA-associated inflammation appears to derive a beneficial effect from

corticosteroid treatment. This effect could be dependant on the pathological subtype of CAA-related inflammation.

Two subtypes of CAA-associated inflammation have been described so far: (i) a non-vasculitic form called perivascular infiltration (PVI), which is characterized by perivascular infiltration of the parenchyma by multinucleated giant cells and (ii) a vasculitic form called transmural (non)-granulomatous angiitis (TGA), which is characterized by inflammation of the vessel wall with the occasional presence of granulomas. Both pathologic forms can co-occur, suggesting at least a partial overlap [8]. The clinical and radiological findings of both variants are remarkably similar. Our case showed reactive gliosis and multiple macrophages around blood vessels in grey and white matter, although no multinucleated cells were seen. This is consistent with reactive edema in encephalopathy and suggests PVI. Although often called CAA-angiitis, the terms CAA-vasculopathy or CAA-encephalopathy are preferred, since these terms do

Author	n	Age 73	Pathology TGA	Radiology Confluent	Therapy Dx, Pn		Radiological improvement Yes	Follow- up >1 year	Clinical features Gait disturbance	Comments
Ginsberg 1988 [10]	1									
Mandybur 1992 [11]	1	62	TGA	Mass	CP, Pn	Yes	Yes	Death 8 months	Encephalopathy Focal neurology Hallucinations	Remarkable pathological improvement lesions post-mortem compared to initial biopsy
Osumi 1995 [4]	1	59	?	Mass	CS	No	?	Death 5 months	Focal neurology Headaches Seizures	
Silbert 1995 [12]	1	74	?	Confluent	Dx	No	No	Death 6 weeks	Headache Seizures	
Fountain 1996 [13]	1	66	TGA	Confluent	CP, Dx, Pn,	No	Partial	20 months	Encephalopathy Headaches Seizures	
Fountain 1996 [13]	1	69	TGA	Confluent	CP, Dx, Pn,	Partial	Partial	Death 6 months	Encephalopathy Headaches Seizures	Relapse
Ortiz 1996 [14]	1	68	PVI	Mass	Dx, Pn	Yes	Yes	?	Encephalopathy Gait disturbance Headaches	
Masson 1998 [15]	1	64	PVI	Confluent	CP, Pn	Yes	No	15 months	Encephalopathy Headaches	
Fountain 1999 [16]	1	71	PVI, TGA	Confluent	СР	Yes	Yes	22 months	Encephalopathy Gait disturbance Headaches	Relapse after stop CP
Streichenberger 1999 [17]	1	67	TGA	Mass/ Confluent	CS	Yes	Yes	Death 1 month	Headaches Encephalopathy	
Hoshi 2000 [18]	1	65	- (after treatment)	Recurrent ICH	Pn	Yes	NA	6 months	Focal neurology	
Schwab 2003 [19]	1	74	PVI/TGA	Mass	Dx 1m, Pn	Yes	?	12 months	Encephalopathy Headaches Seizures	
Schwab 2003 [19]	1	70	PVI//TGA	Mass	Pn, CP	Partial	Yes	18 months	Encephalopathy Headaches Seizures	
Oh 2004 [20]	1	80	PVI	Confluent	Dx, Pn	Yes	Yes	8 months	Encephalopathy Focal Neurology Seizures	1 patient with no therapy excluded
Oh 2004 [20]	1	77	TGA	Confluent	Dx, Pn	Yes	Yes	6 weeks		1 patient with no therapy excluded
Safriel 2004 [5]	1	49	TGA	Mass	Dx, tap 6 weeks	Yes	Partial	9 months	Seizures	
Scolding 2005 [21]	7	69*	TGA	Confluent	Pn, Dx, CP	43%	?	58 months*	Encephalopathy Focal Neurology Headaches Seizures	2 patients excluded because of mass resection as therapy
Kinnecom 2007 [6]	12	63.2 ± 10	PVI	Confluent	CS, CP	83%	83%	47 months*	Encephalopathy Headache Seizures	25% relapse, 33% died
McHugh 2007 [9]	1	80	PVI, TGA	Confluent	Pn	Yes	Yes	24 months	Encephalopathy Focal Neurology Seizures	
Machida 2008 [22]	1	69	PVI	Confluent	Dx, Pn	Yes	Yes	12 months	Encephalopathy Focal neurology	Relapsing/remitting

Table 1 Studies concerning immunosuppresive treatment of CAA encephalopathy

Salvarini 2008 [23]	8	63	TGA	Confluent	Pn, CP	75%	100%	24 months*		25% relapse, both after discontinuation of treatment
------------------------	---	----	-----	-----------	--------	-----	------	---------------	--	--

Table 1: Studies concerning immunosuppresive treatment of CAA encephalopathy (Continued)

CS = corticosteroid (not otherwise specified), CP = Cyclophospamid, Dx = dexamethasone, Pn = prednisone, PVI = perivascular inflammation, TGA = transmural (non)-granulomatous angiitis

Encephalopathy is characterised as diffuse cognitive disturbances, somnolence and apathy, focal neurology is characterised as hemiparesis, hemihyesthesia, aphasia or hemianopsy.

* calculated mean

not exclude the considerable numbers of cases with only perivascular inflammation [8].

Conclusions

Because of various reports regarding success of corticosteroid treatment, we performed a literature review on the use of immunosuppressive agents in CAA-encephalopathy with special attention to its pathological subtypes. A total of 45 patients in 18 articles could be identified (Table 1) [4-6,8-22]. In four patients TGI and PVI co-occurred [8,15,18]. Corticosteroids were the most commonly used drugs, varying from short, highdosage intravenous treatments to continuous treatment with low-dose prednisone. One case report reported effective treatment with low dose cyclophosmamid alone [16]. Similar to our case, there were generally favourable outcomes in most patients after immunosuppressive treatment. Clinical and radiological symptoms were (partly) reversed in 76% of all patients, although some experienced relapses during follow-up.

Although publication bias, small study numbers and the possible self-limiting nature of the disease has to be taken into account, the quick response to immunosuppressive therapy and the tendency to relapse in drugfree periods suggest a beneficial effect of immunosuppressants. In general, patients with TGA did not benefit as much as patients with PVI [68% vs 88%]: possibly the vasculitic form gives rise to more ischemic lesions (reflected in the higher proportion of focal deficits in this group) than in PVI, in which there could be more vasogenic edema.

It is interesting that only CAA encephalopathy responds to corticosteroid treatment, in contrast to other A β -depositing disorders. A possible explanation could be that corticosteroids merely reduce cerebral vasogenic edema. However, in vitro research has shown that dexamethasone diminishes the pro-inflammatory and cytotoxic effects of A β in cerebrovascular smooth muscle cells in later stages of the inflammation process, although it does not affect initial A β deposition [23]. This suggests a direct effect upon the pathogenesis of acute inflammation in A β -disorders, as it is found in CAA encephalopathy. In any case, our review shows there is a possible role for the use of corticosteroids in patients with CAA encephalopathy. CAA encephalopathy is an increasingly recognized syndrome that is based upon a vasculitic or non-vasculitic inflammatory reaction to A β . Although the clinical and radiological symptoms are similar in both pathologic variants, immunosuppressive therapy appears to have a slightly less beneficial effect in the vasculitic subtype. Nevertheless, corticosteroid therapy seems to be an appropriate therapy for both. In an elderly patient with a subacute progressive encephalopathy with seizures, CAA-related encephalopathy has to be considered because of the major therapeutical implications.

Consent

Written informed consent was obtained from the next of kin of the patient for publication of this case report and accompanying images. A copy of the written consent is available for review by the Editor-in-Chief of this journal.

Author details

¹Department of Neurology, Academic Medical Center, Amsterdam, The Netherlands. ²Department of Radiology, Academic Medical Center, Amsterdam, The Netherlands. ³Department of Neuropathology, Academic Medical Center, Amsterdam, The Netherlands.

Authors' contributions

RPK participated in the design of the article, collected and analyzed the data and drafted the manuscript. ER, PE and PJN contributed to the analysis and interpretation of the data. MES and DT provided radiological and pathological data respectively. PJN conceived of the case report and coordinated the drafting of the manuscript. All authors read and approved the final manuscript.

Competing interests

The authors declare that they have no competing interests.

Received: 8 January 2010 Accepted: 9 March 2010 Published: 9 March 2010

References

- Yamada M, Tsukagoshi H, Otomo E, Hayakawa M: Cerebral amyloid angiopathy in the aged. J Neurol 1987, 234:371-6.
- Gilbert JJ, Vinters HV: Cerebral amyloid angiopathy: incidence and complications in the aging brain. I. Cerebral hemorrhage. *Stroke* 1983, 14:915-23.
- Greenberg SM, Vonsattel JPG, Stakes JW, Gruber M, Finklestein SP: The clinical spectrum of cerebral amyloid angiopathy: Presentations without lobar hemorrhage. *Neurology* 1993, 43:2073-2079.

- Osumi KA, Tien RD, Felsberg GJ, Rosenbloom M: Cerebral amyloid angiopathy presenting as a brain mass. Am J Neuroradiol 1995, 16:911-915.
- Safriel Y, Sze G, Westmark K, Baehring J: MR spectroscopy in the diagnosis of cerebral amyloid angiopathy presenting as a brain tumor. Am J Neuroradiol 2004, 25:1705-8.
- Kinnecom C, Lev MH, Wendell L, Smith EE, Rosand J, Frosch MP, Greenberg SM: Course of cerebral amyloid angiopathy-related inflammation. *Neurology* 2007, 68:1411-6.
- 7. Aisen PS: The potential of anti-inflammatory drugs for the treatment of Alzheimer's disease. *Lancet Neurol* 2002, 1:279-84.
- McHugh JC, Ryan AM, Lynch T, Dempsey E, Stack J, Farrell MA, Kelly PJ: Steroid-responsive recurrent encephalopathy in a patient with cerebral amyloid angiopathy. *Cerebrovasc Dis* 2007, 23:66-9.
- Ginsberg L, Geddes J, Valentine A: Amyloid angiopathy and granulomatous angiitis of the central nervous system: a case responding to corticosteroid treatment. J Neurol 1988, 235:438-40.
- Mandybur TI, Balko G: Cerebral amyloid angiopathy with granulomatous angiitis ameliorated by steroid-cytoxan treatment. *Clin Neuropharmacol* 1992, 15:241-7.
- Silbert PL, Bartleson JD, Miller GM, Parisi JE, Goldman MS, Meyer FB: Cortical petechial hemorrhage, leukoencephalopathy, and subacute dementia associated with seizures due to cerebral amyloid angiopathy. *Mayo Clin Proc* 1995, **70**:477-80.
- 12. Fountain NB, Eberhard DA: Primary angiitis of the central nervous system associated with cerebral amyloid angiopathy: Report of two cases and review of the literature. *Neurology* 1996, **46**:190-197.
- Ortiz O, Reed L: Cerebral amyloid angiopathy presenting as a nonhemorrhagic, infiltrating mass. *Neuroradiology* 1996, 38:449-52.
- Masson C, Hénin D, Colombani JM, Dehen H: A case of cerebral giant-cell angiitis associated with cerebral amyloid angiopathy. Favorable evolution with corticosteroid therapy. *Rev Neurol (Paris)* 1998, 154:695-8.
- Fountain NB, Lopes MB: Control of primary angiitis of the CNS associated with cerebral amyloid angiopathy by cyclophosphamide alone. *Neurology* 1999, 52:660-2.
- Streichenberger N, Girard-Madoux P, Verejan I, Pialat J, Vital C, Kopp N: Giant cell angiitis of the central nervous system with amyloid angiopathy. A case report and review of the literature. *Clin Exp Pathol* 1999, **47**:311-7.
- Hoshi K, Yoshida K, Nakamura A, Tada T, Tamaoka A, Ikeda S: Cessation of cerebral hemorrhage recurrence associated with corticosteroid treatment in a patient with cerebral amyloid angiopathy. *Amyloid* 2000, 7:284-8.
- Schwab P, Lidov HGW, Schwartz RB, Anderson RJ: Cerebral amyloid angiopathy associated with primary angiitis of the central nervous system: report of 2 cases and review of the literature. *Arthr Reum* 2003, 49:421-427.
- Oh U, Gupta R, Krakauer JW, Khandji AG, Chin SS, Elkind MS: Reversible leukoencephalopathy associated with cerebral amyloid angiopathy. *Neurology* 2004, 62:494-7.
- Scolding NJ, Joseph F, Kirby PA, Mazanti I, Gray F, Mikol J, Ellison D, Hilton DA, Williams TL, MacKenzie JM, Xuereb JH, Love S: Aβ-relAted angiitis: primary angiitis of the central nervous system associated with cerebral amyloid angiopathy. *Brain* 2005, 128:500-15.
- Machida K, Tojo K, Naito KS, Gono T, Nakata Y, Ikeda S: Cortical petechial hemorrhage, subarachnoid hemorrhage and corticosteroid-responsive leukoencephalopathy in a patient with cerebral amyloid angiopathy. *Amyloid* 2008, 15:60-4.
- Salvarani C, Brown RD Jr, Calamia KT, Christianson TJ, Huston J, Meschia JF, Giannini C, Miller DV, Hunder GG: Primary central nervous system vasculitis: comparison of patients with and without cerebral amyloid angiopathy. *Rheumatology* 2008, 47:1671-7.
- Previti ML, Zhang W, van Nostrand WE: Dexamethason diminishes the pro-inflammatory and cytotoxic effects of β-protein in cerebrovascular smooth muscle cells. J Neuroinflammation 2006, 3:18.

doi:10.1186/1742-2094-7-18

Cite this article as: Kloppenborg *et al.*: **Steroid responsive encephalopathy in cerebral amyloid angiopathy: a case report and review of evidence for immunosuppressive treatment.** *Journal of Neuroinflammation* 2010 **7**:18.

Submit your next manuscript to BioMed Central and take full advantage of:

- Convenient online submission
- Thorough peer review
- No space constraints or color figure charges
- Immediate publication on acceptance
- Inclusion in PubMed, CAS, Scopus and Google Scholar
- Research which is freely available for redistribution

) BioMed Central

Submit your manuscript at www.biomedcentral.com/submit