

Meeting abstract

Open Access

## 2008 Usefulness of cardiac troponin T for prediction of microvascular obstruction as determined by contrast-enhanced cardiac magnetic resonance imaging

Mirja Neizel\*, Simon Futterer, Lars Reinhardt, Evangelos Giannitsis, Hugo A Katus and Henning Steen

Address: University Hospital Heidelberg, Heidelberg, Germany

\* Corresponding author

from 11<sup>th</sup> Annual SCMR Scientific Sessions  
Los Angeles, CA, USA. 1–3 February 2008

Published: 22 October 2008

*Journal of Cardiovascular Magnetic Resonance* 2008, **10**(Suppl 1):A277 doi:10.1186/1532-429X-10-S1-A277

This abstract is available from: <http://jcmr-online.com/content/10/S1/A277>

© 2008 Neizel et al; licensee BioMed Central Ltd.

### Introduction

The presence of microvascular obstruction (MVO) in acute myocardial infarction (AMI) is associated with more severely impaired left ventricular function and poor prognosis.

### Purpose

The aim of the study was to evaluate whether a single cardiac troponin T-value (cTnT) is able to predict presence of MVO and whether cTnT is an independent predictor of MVO as compared to usual risk factors of MVO.

### Methods

Eighty-nine consecutive patients with reperfused AMI after PCI were enrolled in the study. cTnT was measured serially at admission and after 24, 48, 72 and 96 hours. Contrast-enhanced cardiac magnetic resonance imaging (CE-MRI) was performed on a 1.5 T scanner 4 ± 1 days after AMI. To evaluate myocardial distribution of hyperenhancement, data were acquired 15 min after bolus injection of 0.2 mmol Gd-DTPA (Magnevist®) using an inversion-recovery three-dimensional turbo-gradient echo technique. Data were evaluated on a regular workstation (Philips Viewforum). MVO was visually defined as hypoenhanced area within hyperenhancement and was manually contoured. All single measurements, peak cTnT and concentration-time integral of cTnT over 96 hours were related to size of myocardial infarction and MVO as determined by CE-MRI.

### Results

CE-MRI was feasible in all patients with excellent image quality. 39% of the patients presented with MVO. cTnT-time concentration kinetics in the presence of MVO differs from cTnT release in the absence of MVO showing a higher peak and a slower release. At single point measurement 24 h-cTnT correlates at least as well with the presence of MVO ( $p = 0.0015$ ) as peak cTnT ( $p = 0.0204$ ) and sampling over 96 h ( $p = 0.0106$ ). Using ROC analysis, at single measurement a cTnT concentration > 2.52 µg/L at 24 hours was the best predictor of MVO (AUC 0.7) with a sensitivity of 67% and a specificity of 85%. Multivariate regression analysis demonstrated that infarct size and cTnT at 24 hours after admission remained independent predictors of MVO after adjustment for duration of ischemia, and spontaneous preinterventional TIMI grade 3 flow. Figures 1 and 2.

### Conclusion

In AMI a single 24 h cTnT value is an independent predictor for MVO and is at least as predictive as serial cTnT-measurement.



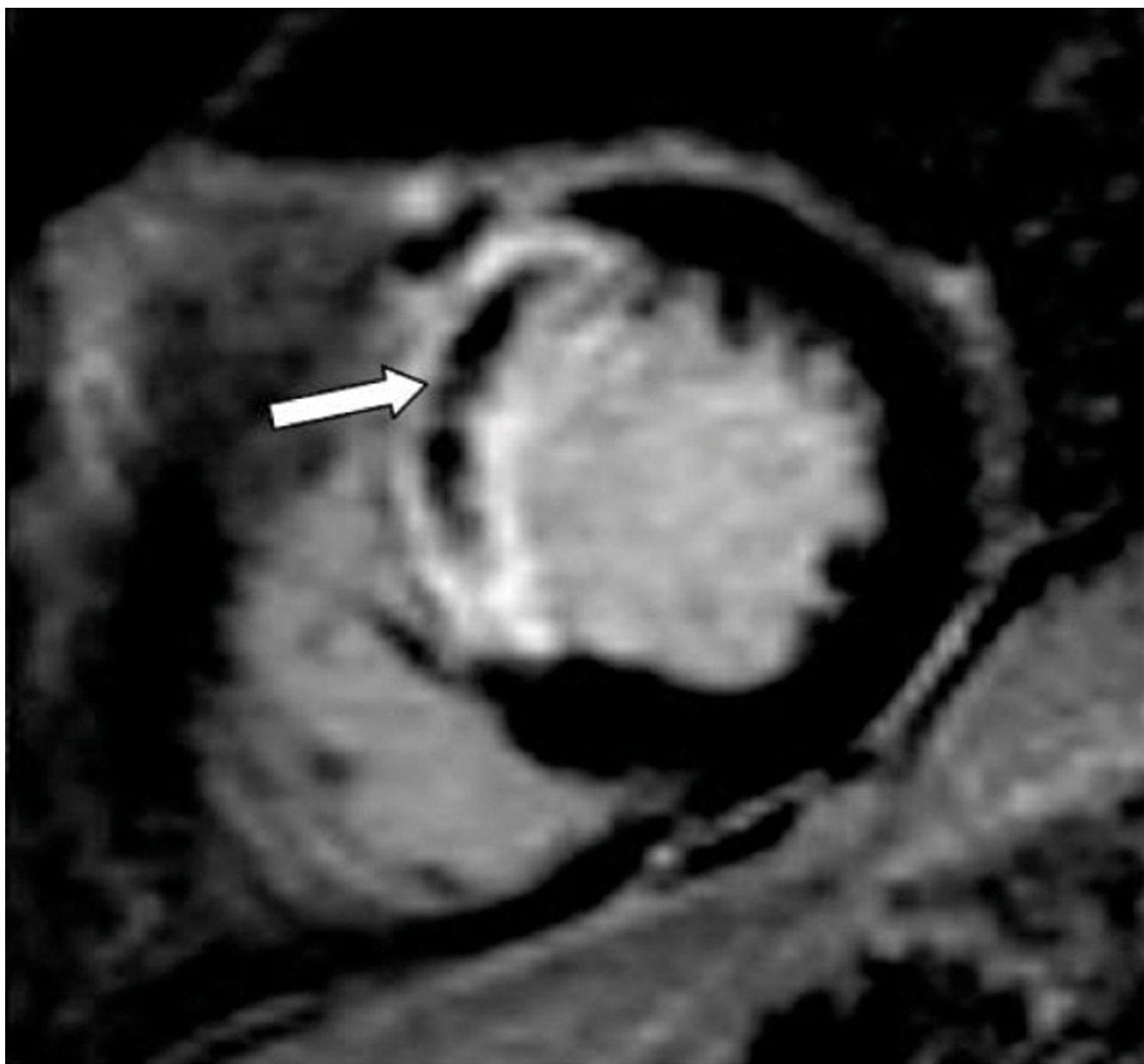

**Figure 1**  
Transmural infarct of the left anterior wall with presence of severe MVO (arrow).

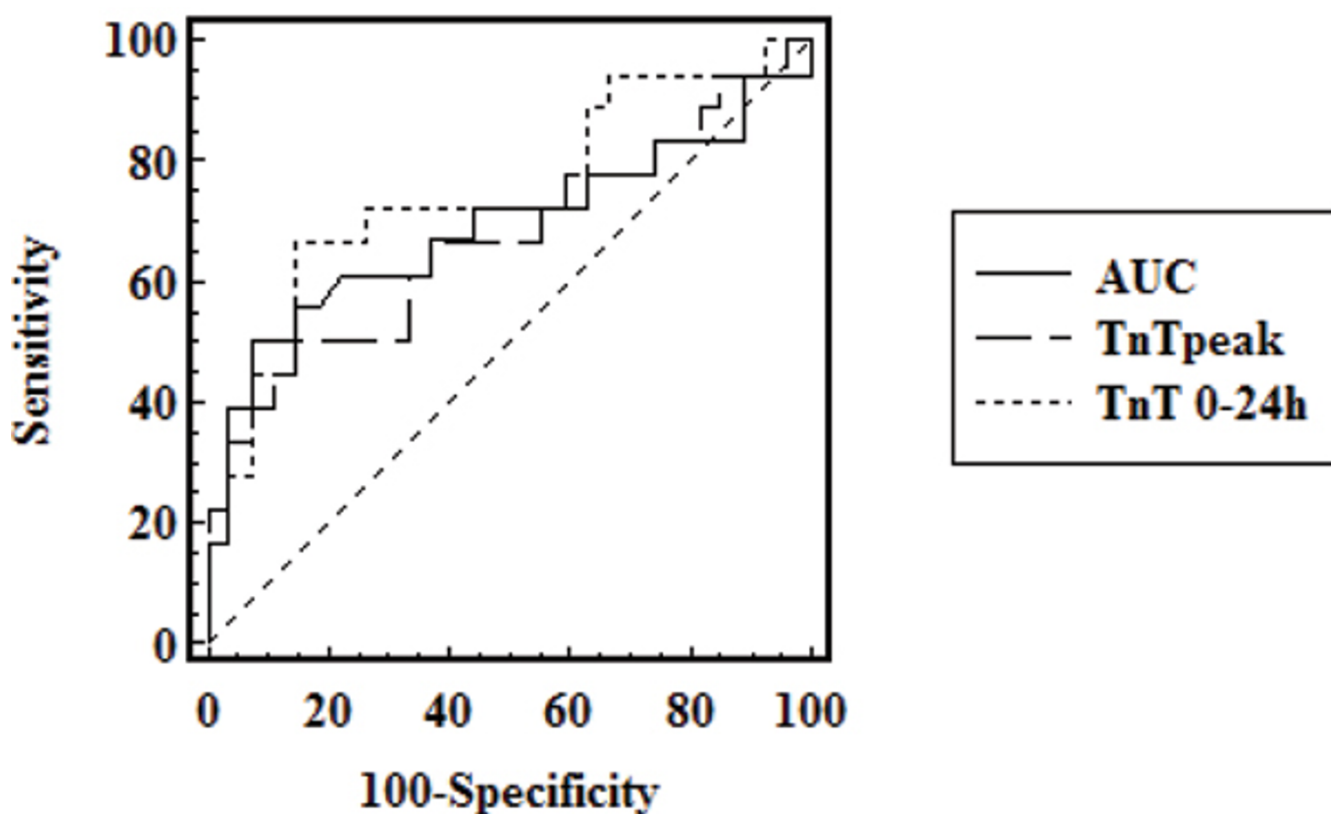

**Figure 2**

Prediction of MVO by single and serial measurements of cTnT. ROC curves of cTnT24h (AUC = 0.747 (0.595–0.864)), peak cTnT (AUC = 0.669 (0.513–0.802)) and conc.-time integral of cTnT over 96 h (AUC = 0.669 (0.513–0.802)) demonstrate a comparable performance of single and serial cTnT measurements.

Publish with **BioMed Central** and every scientist can read your work free of charge

*"BioMed Central will be the most significant development for disseminating the results of biomedical research in our lifetime."*

Sir Paul Nurse, Cancer Research UK

Your research papers will be:

- available free of charge to the entire biomedical community
- peer reviewed and published immediately upon acceptance
- cited in PubMed and archived on PubMed Central
- yours — you keep the copyright

Submit your manuscript here:  
[http://www.biomedcentral.com/info/publishing\\_adv.asp](http://www.biomedcentral.com/info/publishing_adv.asp)

