

CASE REPORT Open Access

Primary Ewing sarcoma/primitive neuroectodermal tumor of the renal pelvis: a case report

Zhihong Liu¹, Xianding Wang¹, You Lu², Libo Chen¹ and Yiping Lu^{1*}

Abstract

Ewing sarcoma/primitive neuroectodermal tumor (ES/PNET) is a childhood malignancy, typically occurring in the bone and rarely in any other part of the body. We herein present a case of ES/PNET of the renal pelvis. A 37-year-old male patient presented with a chief complaint of pain in the left flank and gross hematuria. The tumor had caused moderate hydronephrosis, and ureteroscopic biopsy findings were highly suspicious of sarcoma. Subsequently, radical nephroureterectomy was performed. On the basis of the pathological and cytogenetic findings, a final diagnosis of primary ES/PNET of left renal pelvis was made. Adjuvant chemotherapy with adriamycin and ifosfamide was initiated as ES/PNET often exhibits aggressive biological behavior. The patient was disease-free at his last regular follow-up visit 18 months after the surgery. To our knowledge, this is the first reported case of primary ES/PNET of the renal pelvis.

Keywords: Ewing sarcoma, Diagnosis, Primitive neuroectodermal tumor, Renal pelvis, Therapeutics, Ureteroscopic biopsy, Nephroureterectomy

Background

Ewing sarcoma/primitive neuroectodermal tumor (ES/PNET) is the second most common form of bone malignancy (after osteosarcoma) occurring in childhood [1]. However, ES/PNET of extra-skeletal origin is an extremely rare entity. With the exception of ES/PNET arising from the renal parenchyma, ES/PNET of the renal pelvis has never been reported in the literature. To help establish the biological nature of primary ES/PNET of the renal pelvis, we present the clinical, diagnostic, and therapeutic aspects of this rare neoplasm along with a review of the literature.

Case presentation

A 37-year-old male patient was admitted with a chief complaint of intermittent pain in the left plank and gross hematuria. His past medical history and findings of a physical examination were unremarkable. Results of his blood chemistry and routine blood tests were within the normal range. Urine cytology showed no signs of malignancy. Ultrasonography demonstrated a 4-cm hypoechoic mass occupying the dilated left renal pelvis, the

presence of which was subsequently confirmed by enhanced computed tomography (CT) (Figure 1) and left retrograde pyelography. Cytology of the washout fluid obtained from the retrograde catheterization was also negative for malignancy. Further clinical investigations showed no evidence of metastasis. A preoperative ure-teroscopic biopsy performed, with findings highly suspicious of sarcoma. The patient subsequently underwent open, left radical nephroureterectomy with excision of the bladder cuff. No intraoperative or postoperative complications developed.

Macroscopic examination showed that a $4.0 \times 2.3 \times 1.5$ cm soft tissue mass was situated in the renal pelvis, with lobulated contours, a gray-white cut surface, and an intact renal parenchyma. Microscopic examination revealed a small round cell tumor with focal necrosis, infiltrating the smooth muscle layer of the renal pelvis and without renal parenchyma involvement. On immunohistochemistry, the tumor cells stained positive for CD99 (Figure 2), CD56, S-100, and vimentin; focally positive for epithelial membrane antigen and Ki-67; and negative for Bcl-2, cytokeratin 7, cytokeratin 20, desmin, WT-1, muscle specific actin, and Syn. On the basis of these findings, a pathological diagnosis of primary ES/PNET of the left renal pelvis was made. The diagnosis was further confirmed by fluorescence in situ hybridization (FISH) to

¹Department of Urology, West China Hospital, Sichuan University, Number 37, Guoxue Alley, Chengdu, Sichuan 610041, The People's Republic of China Full list of author information is available at the end of the article



^{*} Correspondence: yipinglu@163.com

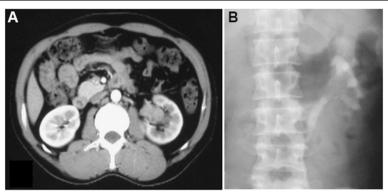

Figure 1 Contrast-enhanced CT demonstrating a 4-cm soft-tissue mass occupying the dilated left renal pelvis. (A) Enhanced CT. (B) Left retrograde pyelography.

detect the presence of EWS/FLI-1 fusion products. Adjuvant chemotherapy with adriamycin and ifosfamide was administered as ES/PNET often exhibit highly aggressive biological behavior. The patient was in excellent physical and mental condition without recurrence or metastasis as confirmed by careful follow-up at 18 months postoperatively.

Conclusion

During the past two decades, nine cases of primary sarcoma of the renal pelvis have been described in the English literature: six of leiomyosarcoma, two of rhabdomyosarcoma, and one of cystic embryonal sarcoma (Table 1) [2-10]. To our knowledge, this is the first case of primary ES/PNET of the renal pelvis to be reported in the literature. Although being a rare entity, sarcoma should be included in the preoperative differential diagnosis of renal pelvis tumors. However, preoperative diagnosis of sarcoma is often difficult because of its rare incidence, non-specific clinical presentation, and radiological features (similar to those of urothelial carcinoma). Tsai et al. [8] and Chow

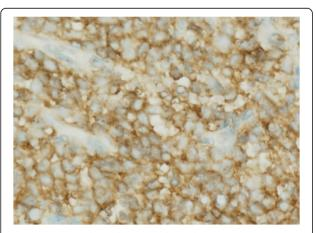

Figure 2 Immunohistochemistry showed intense positive membranous CD99 staining.

et al. [9] reported the use of fine-needle aspiration biopsy with good results for primary renal pelvis sarcoma. Furthermore, for tumors of the upper urinary tract, ureteroscopic biopsy may be useful in establishing a more accurate preoperative diagnosis and deciding on the surgical modality, as was performed in the case reported here.

Histologically, lymphoblastic lymphoma, neuroblastoma, rhabdomyosarcoma, poorly differentiated synovial sarcoma, and Wilms tumor are included in the differential diagnosis of ES/PNET because they are all small round cell tumors. High levels of universal membranous CD99 expression are seen in ES/PNET cells, but this is not specific for ES/PNET. Thus, a broad immunohistochemistry panel may aid in differentiating these unique entities, even though this is sometimes difficult. Recently, molecular techniques have been increasingly used to confirm the diagnosis of ES/PNET, as it is one of the few solid tumors for which underlying chromosomal translocations have been described [11]. The most common translocation is the t(11, 22) (q24; q12), detected in more than 85% of ES/PNET by FISH or reverse transcription-polymerase chain reaction. Accurate diagnosis is essential, as these tumors require different treatment strategies.

As ES/PNET rarely spreads to lymph nodes, the single most important factor considered when planning initial treatment is the extent of disease at presentation, with the lungs being the most common site of metastasis. Initial presentation is the main factor that influences prognosis. The 5-year survival rate associated with extraskeletal ES/PNET in adults is 60% and 33% for non-metastatic and metastatic disease [1,12], respectively. Surgical resection may be the treatment of choice for local control in ES/PNET. However, ES/PNET often results in rapid recurrence or metastasis, even after complete resection. Therefore, patients with ES/PNET may require multidisciplinary management, combining systemic neoadjuvant and/or adjuvant chemotherapy with local control measures (surgery and/or radiation). Ifosfamide-based protocols appear to

Table 1 Sarcoma of the renal pelvis reported in the English literature during the past two decades [2-10]

First author/Year	Age (yr)/Sex	Symptoms & signs	Side	Size (cm)	Therapy	Histological subtype	Follow-up
Chow 1994	56/F	Abdominal distension	R	15	RN, thromb-ectomy	Leiomyosarcoma	2 yr/DOM
Ito 2000	12/M	Abdominal pain, massive bleeding	R	NA	SN	Cystic embryonal sarcoma	26 yr/NED
Moudouni 2001	41/M	Flank pain, gross hematuria	L	2	RNU	Leiomyosarcoma	8 yr/NED
Kren 2003	49/F	Flank pain	R	1.8	RNU	Rhabdomyo-sarcoma	2 yr/NED
Minami 2004	54/M	Bowel discomfort	L	8	RN	Leiomyosarcoma	6 mo/NED
Kartsanis 2006	44/M	Gross hematuria	L	5	RNU, PL	Leiomyosarcoma	3 yr/NED
Tsai 2006	77/F	Gross hematuria, voiding difficulty, flank tenderness	R	2	RN	Rhabdomyo-sarcoma	5 mo/Alive
Chung 2007	42/F	Asymptomatic	L	5	RN	Leiomyosarcoma	NA
Dhamne 2009	60/M	Urinary frequency, weakness, weight loss	R	10	RN	Leiomyosarcoma	6 mo/NED
Our case 2012	37/M	Flank pain, gross hematuria	L	4	RNU, chemo-therapy	Ewing's sarcoma	4 yr/NED

confer a survival advantage in ES/PNET patients [12,13]. Novel molecular-targeted therapies for the treatment of ES/PNET have now transitioned from the laboratory to the clinical setting. In a recent phase I trial of a fully human IgG2 monoclonal antibody targeting the insulin-like growth-factor-1 receptor, figitumumab, a number of patients with refractory, advanced ES/PNET responded unexpectedly well [14]. Such patients should be informed about relevant clinical trials and encouraged to enter these trials. Due to the rarity of this condition, the impact of different treatment modalities (simple nephrectomy *vs.* radical nephrectomy *vs.* radical nephrectomy vs. radical nephroureterectomy with or without chemotherapy and/or radiotherapy) on outcomes cannot be evaluated until more cases have been reported.

Competing interests

The authors declare that they have no competing interests.

Authors' contributions

YL designed the research project. ZL, XW, YL, and LC prepared the manuscript and collected the documents. All authors read and approved the final manuscript.

Acknowledgments

Due to a limit on the number of references, many primary papers could not be cited. We apologize for this.

Author details

¹Department of Urology, West China Hospital, Sichuan University, Number 37, Guoxue Alley, Chengdu, Sichuan 610041, The People's Republic of China. ²Department of paediatrics, West China Second University Hospital, Chengdu, Sichuan Province 610041, China.

Received: 2 September 2013 Accepted: 7 April 2014 Published: 22 September 2014

References

- 1. Balamuth NJ, Womer RB: Ewing's sarcoma. Lancet Oncol 2010, 11:184–192.
- Dhamne SA, Gadgil NM, Padmanabhan A: Leiomyosarcoma of the renal pelvis. Indian J Pathol Microbiol 2009, 52:549–551.
- Chung YG, Kang SC, Yoon SM, Han JY, Seong DH: Leiomyosarcoma arising from the blind end of a bifid renal pelvis. Yonsei Med J 2007, 48:557–560.

- Kartsanis G, Douros K, Zolota V, Perimenis P: Case report: leiomyosarcoma of the renal pelvis. Int Urol Nephrol 2006, 38:211–213.
- Minami H, Ueki O, Tanaka T, Nishida H, Hashimoto T, Kawaguchi K: Case of leiomyosarcoma of the renal pelvis. Int J Urol 2004, 11:122–124.
- Moudouni SM, En-Nia I, Rioux-Leclerq N, Guille F, Lobel B: Leiomyosarcoma of the renal pelvis. Scand J Urol Nephrol 2001, 35:425–427.
- Ito J, Monobe Y, Sakamoto K, Tanaka H: Embryonal sarcoma of adult and pediatric kidneys: report of a case with localized submucosal invasion of the renal pelvis and long-term survival. *Pathol Int* 2000, 50:832–838.
- Tsai WC, Lee SS, Cheng MF, Lee HS: Botryoid-type pleomorphic rhabdomyosarcoma of the renal pelvis in an adult. A rare case report and review of the literature. *Urol Int* 2006, 77:89–91.
- Chow LT, Chan SK, Chow WH: Fine needle aspiration cytodiagnosis of leiomyosarcoma of the renal pelvis. A case report with immunohistochemical study. Acta Cytol 1994, 38:759–763.
- Kren L, Goncharuk VN, Votava M, Hermanova M, Ross JS, Nazeer T, Dvorak K: Botryoid-type of embryonal rhabdomyosarcoma of renal pelvis in an adult. A case report and review of the literature. Cesk Patol 2003, 39:31–35.
- Delattre O, Zucman J, Plougastel B, Desmaze C, Melot T, Peter M, Kovar H, Joubert I, de Jong P, Rouleau G, Aurias A, Thomas G: Gene fusion with an ETS DNA-binding domain caused by chromosome translocation in human tumours. *Nature* 1992, 359:162–165.
- Iwamoto Y: Diagnosis and treatment of Ewing's sarcoma. Jpn J Clin Oncol 2007. 37:79–89.
- Grier HE, Krailo MD, Tarbell NJ, Link MP, Fryer CJ, Pritchard DJ, Gebhardt MC, Dickman PS, Perlman EJ, Meyers PA, Donaldson SS, Moore S, Rausen AR, Vietti TJ, Miser JS: Addition of ifosfamide and etoposide to standard chemotherapy for Ewing's sarcoma and primitive neuroectodermal tumor of bone. N Engl J Med 2003, 348:694–701.
- 14. Olmos D, Postel-Vinay S, Molife LR, Okuno SH, Schuetze SM, Paccagnella ML, Batzel GN, Yin D, Pritchard-Jones K, Judson I, Worden FP, Gualberto A, Scurr M, de Bono JS, Haluska P: Safety, pharmacokinetics, and preliminary activity of the anti-IGF-1R antibody figitumumab (CP-751,871) in patients with sarcoma and Ewing's sarcoma: a phase 1 expansion cohort study. Lancet Oncol 2010, 11:129–135.

doi:10.1186/1477-7819-12-293

Cite this article as: Liu *et al.*: Primary Ewing sarcoma/primitive neuroectodermal tumor of the renal pelvis: a case report. *World Journal of Surgical Oncology* 2014 **12**:293.