

OPEN

World Trade Center-Cardiorespiratory and Vascular Dysfunction: Assessing the Phenotype and Metabolome of a Murine Particulate Matter Exposure Model

Arul Veerappan¹, Assad Oskuei¹, George Crowley^{1,2}, Mena Mikhail¹, Dean Ostrofsky¹, Zakia Gironde³, Sandhya Vaidyanathan¹, Youssef Zaim Wadghiri³, Mengling Liu^{4,5}, Sophia Kwon¹ & Anna Nolan^{1,2,4,*}

Vascular changes occur early in the development of obstructive airways disease. However, the vascular remodeling and dysfunction due to World Trade Center-Particulate Matter (WTC-PM) exposure are not well described and are therefore the focus of this investigation. C57Bl/6 female mice oropharyngeally aspirated 200 µg of WTC-PM_{5.3} or phosphate-buffered saline (PBS) (controls). 24-hours (24-hrs) and 1-Month (1-M) after exposure, echocardiography, micro-positron emission tomography (µ-PET), collagen quantification, lung metabolomics, assessment of antioxidant potential and soluble-receptor for advanced glycation end products (sRAGE) in bronchoalveolar lavage (BAL) and plasma were performed. 24-hrs post-exposure, there was a significant reduction in (1) Pulmonary artery (PA) flow-velocity and pulmonary ejection time (PET) (2) Pulmonary acceleration time (PAT) and PAT/PET, while (3) Aortic ejection time (AET) and velocity time integral (VTI) were increased, and (4) Aortic acceleration time (AAT)/AET, cardiac output and stroke volume were decreased compared to controls. 1-M post-exposure, there was also significant reduction of right ventricular diameter as right ventricle free wall thickness was increased and an increase in tricuspid E, A peaks and an elevated E/A. The pulmonary and cardiac standard uptake value and volume 1-M post-exposure was significantly elevated after PM-exposure. Similarly, α-smooth muscle actin (α-SMA) expression, aortic collagen deposition was elevated 1-M after PM exposure. In assessment of the metabolome, prominent subpathways included advanced glycation end products (AGEs), phosphatidylcholines, sphingolipids, saturated/unsaturated fatty acids, eicosanoids, and phospholipids. BAL superoxide dismutase (SOD), plasma total-antioxidant capacity activity, and sRAGE (BAL and plasma) were elevated after 24-hrs. PM exposure and associated vascular disease are a global health burden. Our study shows persistent WTC-Cardiorespiratory and Vascular Dysfunction (WTC-CaRVD), inflammatory changes and attenuation of antioxidant potential after PM exposure. Early detection of vascular disease is crucial to preventing cardiovascular deaths and future work will focus on further identification of bioactive therapeutic targets.

The negative health effects of particulate matter (PM) exposure are a significant global burden. Epidemiologic studies demonstrate associations between PM exposure and development of lung and cardiovascular disease (CVD)^{1,2}. Pulmonary vascular remodeling occurs in mild non-hypoxemic chronic obstructive pulmonary

¹Department of Medicine, Division of Pulmonary, Critical Care and Sleep Medicine, NYU, School of Medicine, NY, New York, NY, USA. ²Bureau of Health Services, Fire Department of New York, Brooklyn, NY, USA. ³Center for Advanced Imaging Innovation and Research (CAI2R) & Bernard and Irene Schwartz Center for Biomedical Imaging, Department of Radiology, NYU School of Medicine, NY, New York, NY, USA. ⁴Department of Environmental Medicine, New York University, School of Medicine, NY, New York, NY, USA. ⁵Department of Population Health, Division of Biostatistics, NYU School of Medicine, NY, New York, NY, USA. *email: anna.nolan@med.nyu.edu

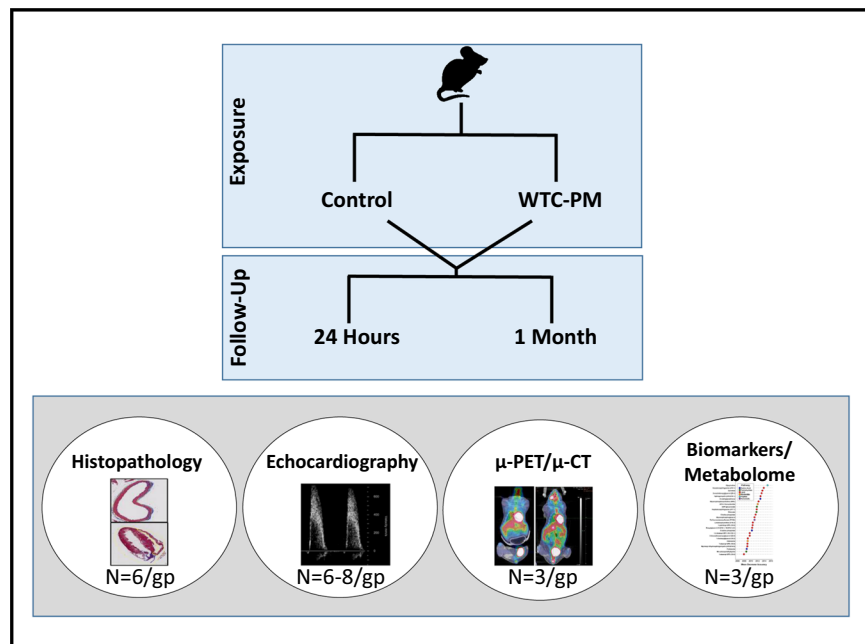

Figure 1. Study Overview. Mice were exposed to WTC-PM or PBS control, and had histologic, echocardiographic, radiologic and a metabolomic assessment at 24-hrs and after 1-M to assess PM exposure effects.

disease (COPD) patients³. People living near roadways and exposed to high $PM_{2.5}$ have greater right ventricular (RV) mass and changes in RV function⁴. In a murine model of airway hyperreactivity, ambient PM exposure exacerbates pulmonary hypertension (PH)⁵. Furthermore, concentrated ambient air particles induce pulmonary vasoconstriction within 24-hours (24-hrs) post exposure⁶.

Our group has focused on the adverse health effects of World Trade Center (WTC)-PM exposure. WTC destruction caused an intense aerodigestive exposure of WTC-PM, leading to airway hyperreactivity and WTC-Lung Injury (WTC-LI; defined as forced expiratory volume in 1 second (FEV_1) less than the lower limit of normal (LLN))⁷⁻⁹. However, association with CVD was noted in a few observational studies^{10,11}. In addition, there were also increases in CVD-related hospitalizations after 9/11^{12,13}. Pulmonary arteriopathy was noted in 58% of lung biopsies from WTC-exposed individuals¹⁴.

Evidence of WTC-Cardiorespiratory and Vascular Dysfunction (WTC-CaRVD) includes CVD risk factors, such as metabolic syndrome and pulmonary artery (PA)/aorta (A) ratio association with WTC-lung disease^{8,9}. Cardiovascular biomarkers such as Apolipoprotein (Apo)-AII, soluble receptor for advanced glycation end-products (sRAGE) and soluble Vascular Cell Adhesion Molecule expressed shortly after WTC-PM exposure predict WTC-LI^{11,15-17}.

Early diagnosis and therapeutic options are few, partly due to our limited understanding of PM-induced pathogenesis. While pulmonary vascular changes have been classically thought to occur due to the hypoxemia of late obstructive airway disease, the vascular hypothesis postulates that pulmonary vasculature remodeling leads to loss of lung function. These early vascular changes are critical to understand as they may be a therapeutic target to prevent development of airway and vascular diseases. Therefore, we hypothesized that a single exposure to WTC-PM would yield remodeling of the cardiovascular.

Endogenous repair and remodeling after WTC-PM exposure are critical endpoints that can be evaluated in murine models. We have demonstrated a murine model of WTC-LI, characterized by airway hyperreactivity and FEV_1 loss, 24-hrs after WTC-PM exposure^{16,18}. We will utilize this murine model to identify a cardiopulmonary disease-phenotype, WTC-Cardiorespiratory and Vascular Dysfunction (WTC-CaRVD), using histology, echocardiographic (Echo) and μ -PET/micro-computed tomography (μ -CT). We will also integrate imaging with histology, metabolomics, and quantification of antioxidant potential, Fig. 1.

Results

WTC-CaRVD has a distinct echo and μ -PET/ μ -CT signature: complementary noninvasive multimodal imaging.

Echo was utilized to measure pulmonary velocity through pulmonary Doppler flow as an indirect measurement of pulmonary vascular resistance and assessing for PH in PM and PBS controls, Fig. 2. Echo parameters were derived from Doppler flow images and shown in Fig. 2A-F. Representative images shown in Fig. 2G,H denotes color mode whereas Fig. 2G,H' denotes corresponding greyscale images. Pulmonary artery waveforms at 24-hrs and 1-M showed a change in flow, Fig. 2I,J,I',J'. We noted a significant reduction in PA flow (velocity) and presence of a midsystolic notch during the PET after PM-exposure (Fig. 2I, yellow arrow) when compared to PBS controls, Fig. 2J, and persisted at 1-M, Fig. 2-I',J'. In addition to the midsystolic notch,

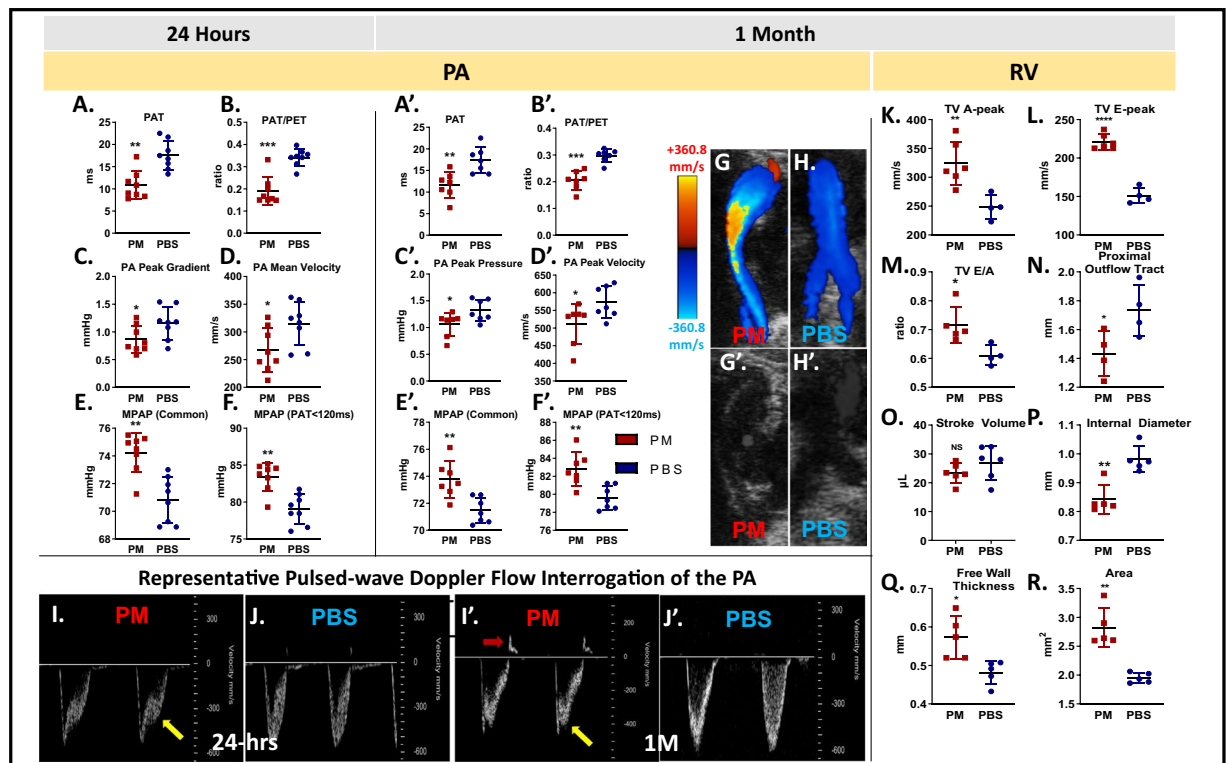

Figure 2. PA Echo Parameters. (A) PAT ($p = 0.002$, $n = 8/\text{group}$) (B). PAT/PET ($p = 0.001$, $n = 8$) (C). PA Peak Gradient ($p = 0.050$, $n = 8$) (D). PA Mean Velocity ($p = 0.038$, $n = 8$) (E). MPAP (Common) ($p = 0.004$, $n = 7$) (F). MPAP (PAT < 120 ms) ($p = 0.002$, $n = 8$) were all assessed after 24-hrs. (A') PAT ($p = 0.004$, $n = 7$) (B'). PAT/PET ($p = 0.001$, $n = 7$) (C'). PA Peak Pressure ($p = 0.034$, $n = 7$) (D'). PA Peak Velocity ($p = 0.038$, $n = 7$) (E'). MPAP (Common) ($p = 0.004$, $n = 7$) (F'). MPAP (PAT < 120 ms) ($p = 0.004$, $n = 7$); were assessed after 1-M. (G,H) Bifurcated PA color flow Doppler (representative images) PM and PBS exposed respectively. Color Doppler mode shows flow direction of red (toward the transducer) or blue (away from transducer), with intensity as a function of velocity. (G',H') Structure of PA demonstrated by corresponding greyscale images. (I,J and I',J') Pulsed-wave Doppler waveforms (representative images) derived from these velocities are shown PM and PBS exposed both at 24-hrs and 1-M, respectively. A notch (yellow arrow) appears during pulmonary ejection time at both 24-hrs and 1-M after PM-exposure that is not seen in PBS. Further, a bidirectional flow pattern appeared at 1-M, indicating a pulmonary valve insufficiency (red arrow). RV Echo Parameters. (K) A-peak of tricuspid valve ($p = 0.010$, $n = 6$). (L) E-peak of tricuspid valve ($p = 0.010$, $n = 6$). (M) E/A ratio of tricuspid valve ($p = 0.016$, $n = 6$). (N) Proximal outflow tract ($p = 0.045$, $n = 4$), (O). Stroke Volume ($p = 0.237$, $n = 6$) (P). Internal diameter ($p = 0.002$, $n = 5$) (Q). Free wall thickness ($p = 0.017$, $n = 5$), (R). RV Area ($p = 0.003$, $n = 5$). * $p < 0.05$, ** $p < 0.01$, *** $p < 0.001$, **** $p < 0.0001$.

a bidirectional flow pattern appeared that may indicate pulmonary valve insufficiency occurred 1-M after PM exposure, Fig. 2J', red arrow) when compared to the PBS control, Fig. 2J].

In models of PH, PAT is negatively correlated with pulmonary vascular resistance. Doppler showed that the PAT, PAT/PET, peak gradient, and mean velocity were significantly reduced in WTC-PM compared to controls at both 24-hrs and 1-M, Fig. 2A–D, A'–D'. MPAP was similarly increased in PM-exposed mice compared to PBS again at both time points, Fig. 2E, E', E', F'. This could reflect PA dysfunction in the setting of acute injury at 24-hrs and wall stiffness and/or remodeling after 1-M. However, the PA internal diameter was not significantly different between PM and PBS exposed mice at 1-M (Mean (mm) \pm SD, 1.13 ± 0.05 PM, 1.10 ± 0.04 PBS).

In line with these findings, the tricuspid valve (TV) E and A wave peaks as well as E/A peak ratio, both indicators of RV diastolic filling, were significantly elevated in PM-exposed mice after 1-M, Fig. 2K–M. These results indicate an alteration in TV function at 1-M after WTC-PM exposure. The proximal RV outflow tract was decreased, Fig. 2N, whereas the distal (Mean (mm) \pm SD, 1.16 ± 0.12 , 1.31 ± 0.21) and total RV outflow tract (1.96 ± 0.11 , 1.84 ± 0.15) were not significantly different between PM and PBS exposed respectively. RV stroke volume is maintained, Fig. 2O. Additionally, the RV internal diameter was significantly reduced, whereas free wall thickness and area were increased, indicating possible RV hypertrophy after PM exposure, Fig. 2P–R.

In evaluation of the left ventricle (LV), measures of cardiac function, stroke volume and cardiac output were significantly decreased in PM mice after 24-hrs compared to controls, Fig. 3A,B. These measures did not vary with heart rate at either time point, Fig. 3A–D. Aortic Doppler measurements of AET, VTI, and AAT/AET changed after 24-hrs, and persisted at 1-M, indicating possible aortic stiffness and blood flow reduction, Fig. 3E–G, I–M. Aortic internal diameter in systole and diastole were no different between the two groups, Fig. 3N.

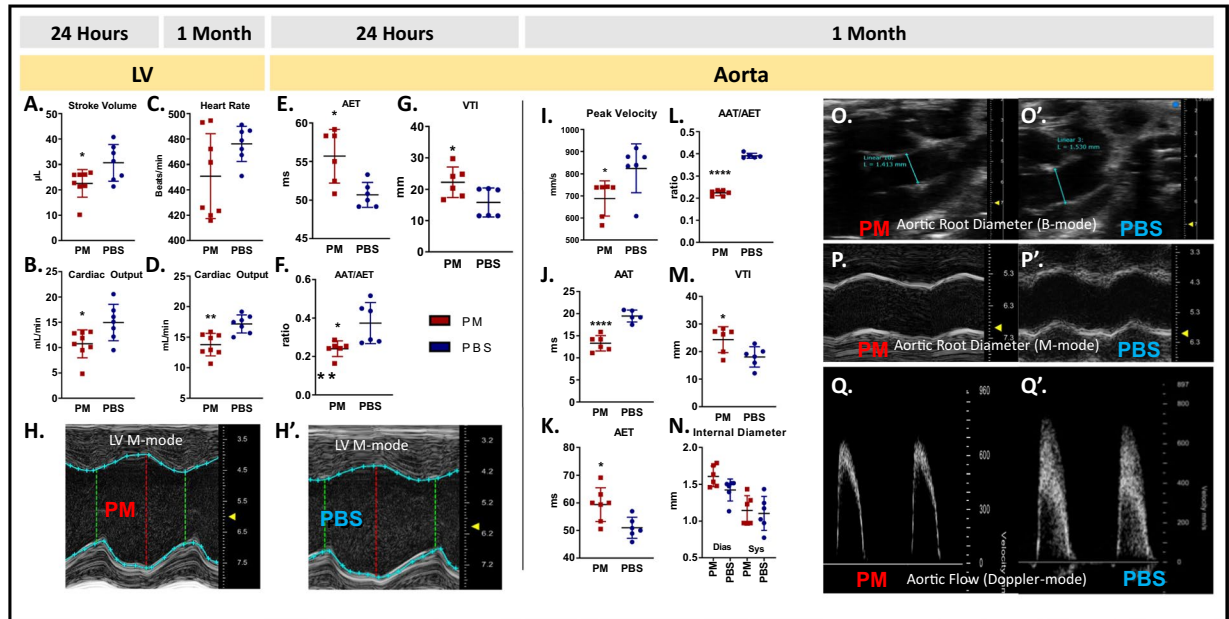

Figure 3. LV Echo measures after 24-hrs: (A) Stroke volume ($p = 0.034$, $n = 8$) (B). Cardiac output ($p = 0.030$, $n = 8$), and at 1-M: (C). Heart rate ($p = 0.244$, $n = 8$) (D). Cardiac output ($p = 0.004$, $n = 8$). Aortic Echo Measures after 24-hrs: (E). AET ($P = 0.017$, $n = 6$), (F). AAT/AET ratio ($p = 0.007$, $n = 6$), (G). Aortic VTI ($P = 0.041$, $n = 6$). (H,H') LV in M-mode (representative images) for PM and PBS exposed after 1-M, respectively. Aortic Echo measures after 1-M: (I) Aortic peak velocity ($p = 0.022$, $n = 6$), (J). AAT ($p = 0.004$, $n = 6$), (K). AET ($p = 0.0163$, $n = 6$), (L) AAT/AET ($p = 0.004$, $n = 6$), (M) VTI ($p = 0.030$, $n = 6$) and (N) Internal diameter ($P = 0.565$, $n = 5$). Aortic Imaging (representative) (O). Root diameter (B-mode) (P). Root Diameter (M-mode) (Q). Aortic flow (Doppler mode) 1-M after PM exposure in comparison to PBS; (O',P',Q'), respectively. * $p < 0.05$, ** $p < 0.01$, **** $p < 0.0001$.

Representative images of the mouse LV in M-mode are shown 1-M after PM and PBS-exposures, Fig. 3H,H', the aortic root in B-mode and M-mode, Fig. 3O,P,O',P', and aortic flow (Doppler mode), Fig. 3Q,Q' respectively. A complete listing of echocardiographic measures may be found in Supplemental Table 1.

μ -PET/ μ -CT. Representative coronal and sagittal μ -PET/ μ -CT images of baseline and 1-M after exposure to WTC-PM or PBS are shown, Fig. 4A–F,A'–F'. After 1-M, the pulmonary and cardiac standard uptake value (SUV) in PM-exposed mice were significantly elevated compared to controls, Fig. 4G,H. Volume of pulmonary and cardiac tissue in PM-exposed mice was significantly elevated compared to controls, Fig. 4I,J. SUV and volume were not different between pre- and post-exposure of PBS.

WTC-CaRVD has a distinct collagen deposition pattern and α -SMA expression. Collagen deposition is one of the body's responses to injury and inflammation. Global collagen deposition noted on histopathology was assessed in our murine model of PM-exposure, Fig. 5. The aorta had significantly greater collagen in PM-exposed mice relative to PBS after 1-M, Fig. 5A–E. We quantified collagen deposition on left and right ventricles of the heart, Fig. 5F–M. There was no significant difference in collagen deposition between the LV and RV walls of PM- and PBS-exposed mice. We also quantified coronary vessels within cardiac walls, but saw no significant difference in collagen deposition between PM-exposed mice and PBS controls, Fig. 5N–R. *Classifier Performance* Our cardiac and aortic models demonstrated median accuracies of 92.5% (85.0–95.0) and 90% (85.0–90.0), respectively, as assessed by blinded investigators.

α -SMA is widely used as a marker of activated fibroblasts. Our assessment of the heart in WTC-PM exposed mice at 1-M revealed elevated α -SMA expression compared to controls, Fig. 5S,T,S',T'. Our results suggest a positive correlation between α -SMA and collagen expression in PM exposed tissue, indicating that α -SMA may have a possible role in cardiopulmonary tissue fibrosis.

WTC-CaRVD is associated with an augmentation of metabolites and oxidative stress mediators. *Metabolomics.* We assessed the metabolome of mice after PM-exposure. Of 733 metabolites detected, 542 qualified and were included in further analysis. We identified refined profiles of metabolites with the highest mean decrease accuracy after 24-hrs and 1-M, Fig. 6A,D. Random Forest (RF) of the refined metabolite profiles achieved 0% out-of-bag estimated error rates (100% estimated accuracy). PM-exposure exhibited a persistent metabolome in mice 24-hrs and 1-M. Prominent pathways included AGEs and known mediators of lung disease such as phosphatidylcholines, sphingolipids, saturated and unsaturated fatty acids, eicosanoids, and phospholipids at both 24-hrs and 1-M. These metabolites were previously identified in firefighters that developed WTC-LI¹⁷. Principal component analysis (PCA) of the refined metabolite profiles of 24-hrs and 1-M captured 93.2% and

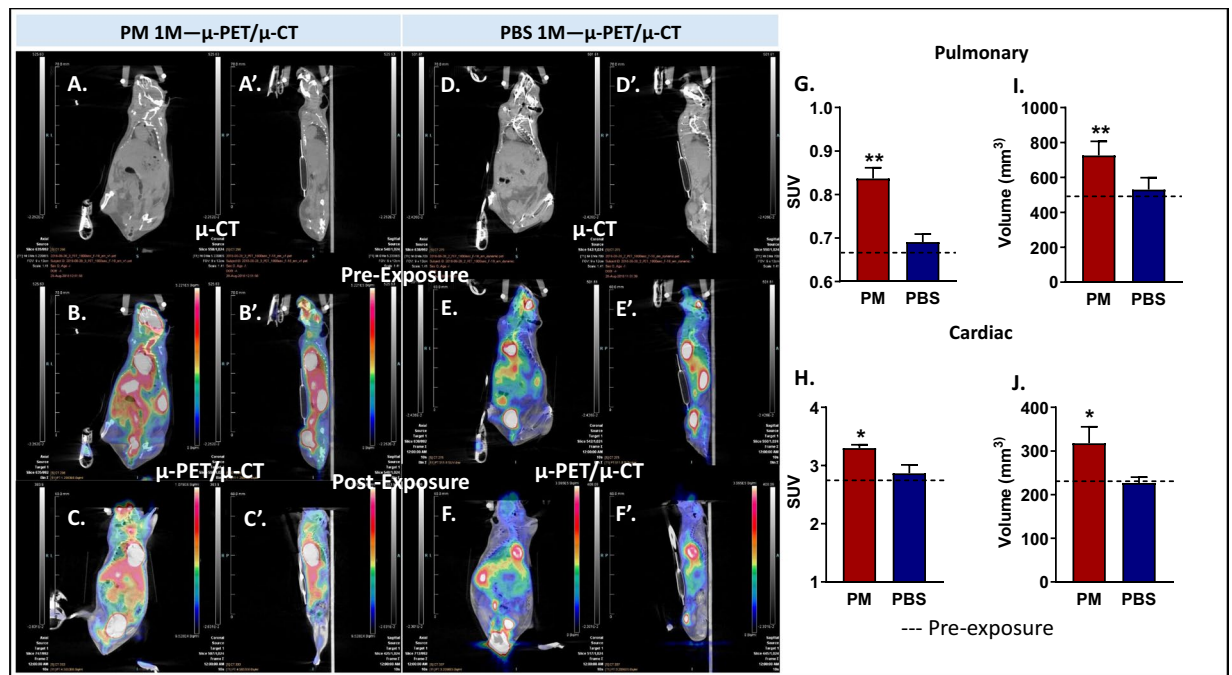

Figure 4. Cardiopulmonary μ -PET/ μ -CT Assessment. Coronal Pre and Post PM and PBS exposure (A,D). μ -CT sections; (B,E). μ -PET/ μ -CT Pre Exposure and (C,F). Post Exposure μ -PET/ μ -CT. (A'–F') Sagittal μ -PET/ μ -CT sections of each of the above exposures and imaging modalities respectively. SUV of Assessment 1-M post exposure G. Lung (** $p < 0.01$) (H). Cardiac (* $p < 0.05$) (I). Lung volume (** $p < 0.01$) (J). Cardiac Volume (* $p < 0.05$), $n = 3$ /group. Mean baseline SUV of the lung and heart indicated with a dashed line. Error bars represent mean \pm SD.

97.1% of variance, respectively, in the 3 components retained based on examination of the scree plots. In the PCA loading weights plots, we see clusters of highly correlated lipid and amino acid subtypes, Fig. 6B,E. We also demonstrate class separation in components 1 and 2, Fig. 6C,F.

SOD and Total antioxidant capacity assay (TAC) were significantly increased in BAL fluid and plasma 24-hrs after PM exposure compared to PBS but not after 1-M, Fig. 7A,B. Similarly, sRAGE was significantly increased in both compartments, Fig. 7C,D. However, there were no differences in these biomarkers 1-M post-exposure. These results suggest that oxidative stress mediators may participate in the pathogenesis of WTC-PM induced cardiopulmonary dysfunction and injury.

Discussion

The “Vascular Theory” hypothesizes that changes in the vascular bed may contribute to the development of airways disease. Pulmonary perfusion abnormalities, reduced pulmonary microvascular blood flow, and reduced blood return to the heart occur prior to development of abnormal lung mechanics^{19–21}. Our study shows that a single exposure of WTC-PM is associated with acute and chronic cardiopulmonary changes. WTC-PM exposure has traditionally been known to cause pulmonary disease^{7–9}. We demonstrate that there are early vascular and hemodynamic changes, evidence of hypermetabolic activity, collagen deposition, and oxidative stress following WTC-PM exposure. Furthermore, a single exposure of WTC-PM leads to persistent elevation of intracardiac pressures. Strikingly, a rise in MPAP and PAT/PET ratio, as well as a drop in mean PA velocity, occur as early as 24-hrs after WTC-PM exposure. There is evidence that PM exposure results in vascular endothelial damage and impaired vasodilation just hours after exposure²².

Increased RV free wall thickness could be one of the reasons for reduced internal diameter. These changes in the PM-exposed mice are suggestive of RV hypertrophy and diastolic dysfunction. This was also supported by findings of elevated TV E and A wave peaks. These changes suggest increased pressures in the PA and possible incipient pulmonary hypertension within 24-hrs post-exposure and persists at 1-M. Another well-established indicator of elevated pulmonary vascular resistance is the presence of notching or systolic deceleration in the Doppler PA flow wave. Mid-systolic notching correlates with the highest pulmonary vascular resistance compared to late-systolic or absent notching²³. PM-exposed mice had mid-systolic notching at 24-hrs and late-systolic notching at 1-M, suggesting pulmonary vascular resistance peaks early after PM exposure and subsequently decreases but remains abnormal. In addition to the late-systolic notching, a bidirectional flow pattern appeared at 1-M. This could indicate pulmonary valve insufficiency, suggesting pulmonary vascular disease progression. Normally, the Doppler Echo pattern of PA systolic flow is symmetric, while in pulmonary hypertension, the Doppler flow becomes asymmetric, with the peak velocity occurring earlier and PAT is decreased by premature pulmonary valve closure due to high PA pressure. In addition, the reduced PAT also leads to a decreased PAT/ET. The normalization of PAT by PET offsets several confounders such as heart rate²⁴ and cardiac output²⁵ that might

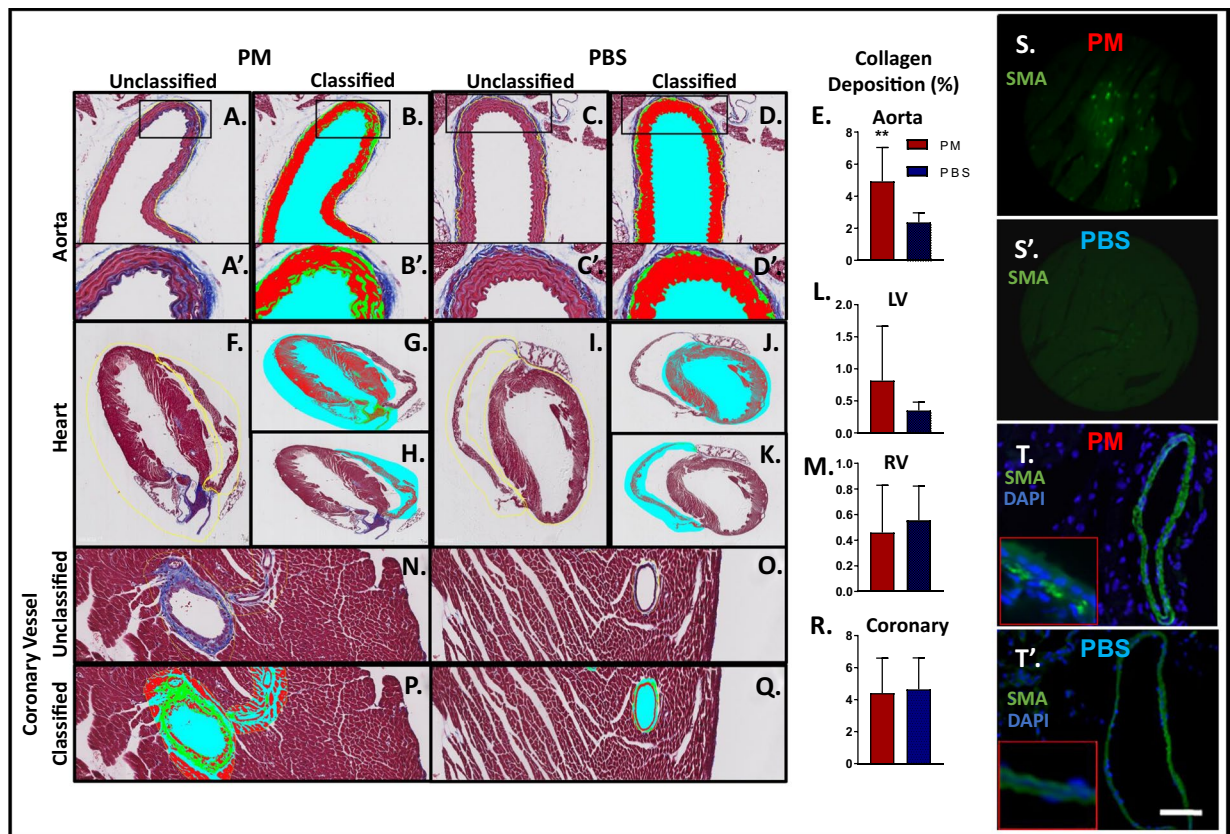

Figure 5. Cardiovascular Histology. Collagen Assessment of (A–D) (10 \times). Thoracic Aorta after PM and PBS exposure respectively (representative images of unclassified and classified sections shown) (A'–D'). Representative images at 40 \times . (E) Percent Collagen Deposition of the aortic sections, * $p < 0.05$ (F,I). Representative Unclassified cardiac sections after PM and PBS exposure respectively (G,J). Classified images of LV after PM and PBS exposure respectively (H,K). Classified images of RV after PM and PBS exposure respectively. (L,M) Percent collagen deposition of LV and RV (N–Q). Unclassified and classified sections of coronary vessels of PM-exposed and PBS at 40 \times . (R) Percent collagen deposition of coronary vessel (S,S'). Representative images of Murine cardiac tissue (20 \times) α -SMA (green) expression with PM and PBS exposure, (T,T'). Lung vasculature (PA) α -SMA expression at 20 \times and inset at 40 \times of PM and PBS exposure. Scale bar equals 100 μ m and co-stained with DAPI (blue) in lung for nuclei visualization.

independently affect PAT. Although WTC-PM exposure did not affect heart rate, cardiac output and stroke volume were decreased. Doppler Echo of PA showed that exposure to WTC-PM decreased PAT by 33% and the ratio of PAT/ET by 38%, resulting in asymmetric flow compared to PBS, and suggesting that WTC-PM exposure may contribute to premature pulmonary valve closure. A number of studies have demonstrated pulmonary vascular remodeling, such as smooth muscle hyperplasia and thickened intima of pulmonary arterioles, in COPD patients, as well as smokers without obstruction³, suggesting that patients with significant PM exposure who have yet to develop airflow obstruction may be undergoing similar vascular remodeling.

Given the prevalence of hypertension and increased rate of heart failure exacerbation in WTC first responders, we sought to assess the LV and systemic vasculature in our murine model. Interestingly, in PM-exposed mice, the LV stroke volume and cardiac output were significantly reduced 24-hrs post-exposure. In addition, our results showed decreased AAT and AAT/AET, and increased AET and AVTI, suggesting impaired aortic function in mice 24-hrs and 1-M post-PM exposure. Prior murine studies have shown that PM exposure leads to reduced myocardial contractility, with potential mechanisms involving: (1) Ca^{2+} handling in cardiac myocytes and proteins involved in Ca^{2+} sequestration; (2) collagen deposition, ventricular wall thickening, and loss of elasticity; (3) altered cellular pathways resulting in nitric oxide synthase uncoupling and subsequent reactive oxygen species production²⁶.

Parallel to these physiologic changes, we sought to identify concurrent inflammation within the lungs and heart. Acute and chronic inflammation can be caused by PM by release of pro-inflammatory chemicals into adjacent vessels and lymphatic tissue⁵. Increased neutrophilic rolling and adhesion to the microvascular wall follows²². μ -PET imaging has traditionally been used to detect hypermetabolic areas within the organs, primarily to assess malignancy. However, as prior observational studies show, μ -PET/ μ -CT imaging can detect inflammatory conditions such as sarcoidosis or coal workers' pneumoconiosis²⁷. We were able to measure whole lung and heart SUV 1-M after WTC-PM exposure, and results suggest persistent inflammation and/or hypermetabolic cellular

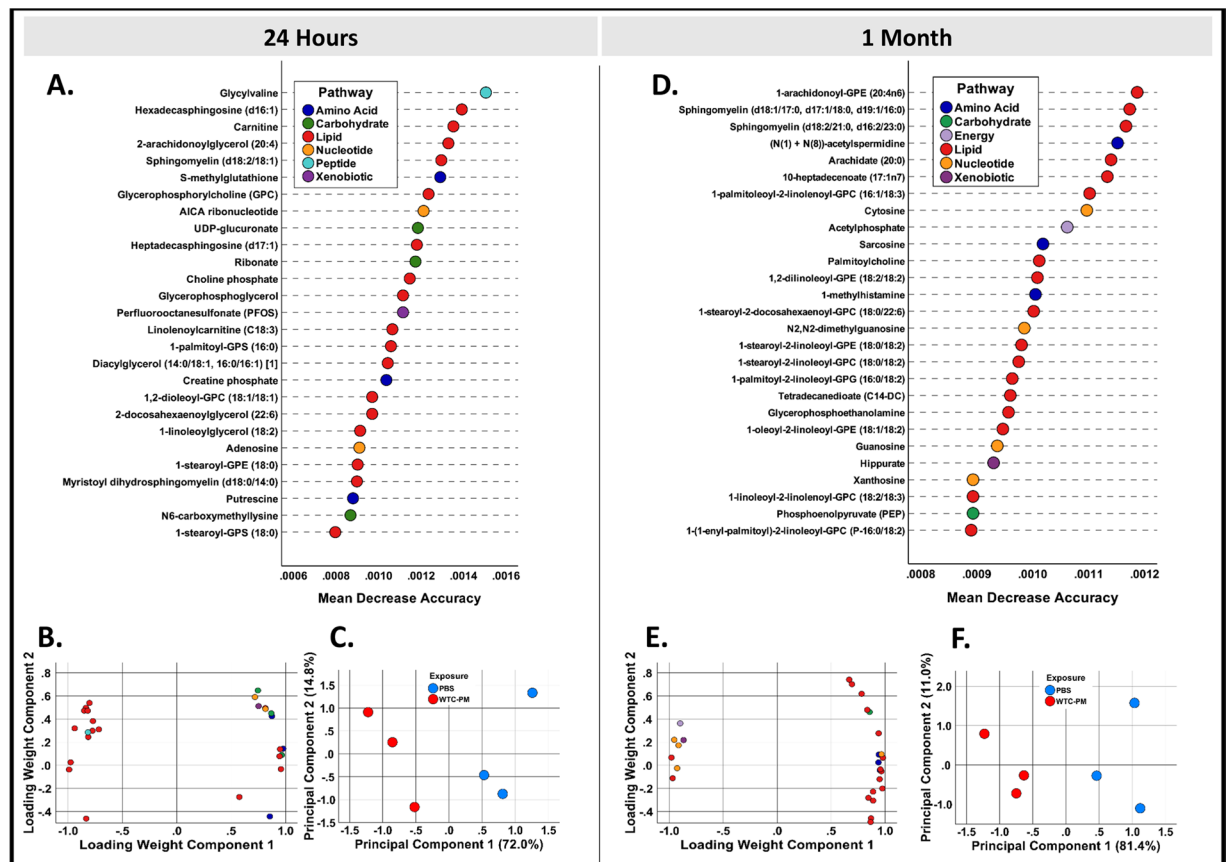

Figure 6. Metabolomic Profiling at 24-hrs and 1-M (A,D). RF Analysis of Refined Metabolic Profile performed after 24-hrs and 1-M respectively. Variable importance in projection is measured by mean decrease accuracy; the top 5% of metabolites important to class separation are shown (B,E). PCA loading weights plot of refined metabolic profile (C,F). PCA scores plot of refined metabolic profile reveals class separation between PM- and PBS-exposed mice.

activity. Prior studies have shown that pre-pulmonary hypertension rats exhibit higher ^{18}F -fluorodeoxyglucose (FDG) avidity, which decreases with treatment. As pulmonary hypertension progresses, there appears to be a metabolic shift toward inflammation-associated glycolysis, oxidative stress, and fibrosis²⁸. Our echo and $\mu\text{-PET}/\mu\text{-CT}$ data suggests that an increased volume of heart 1-M after PM exposure could be from possible RV enlargement and hypertrophy. Similarly, the lung volume was increased in PM-exposed mice. This could be due to hyperinflation from obstructive pulmonary diseases such as COPD and asthma^{29,30}.

The underlying pathways associate with WTC-CaRVD have not been previously studied. The generation of reactive oxygen species and cellular responses to oxidative stress after WTC-PM exposure may contribute to tissue injury and WTC-CaRVD pathogenesis. The BAL SOD level was higher in our WTC-PM mice compared to controls 24-hrs post exposure. Animal PH models demonstrate lower levels of SOD and higher superoxide anions within the smooth muscle and adventitia of PA³¹. Intratracheal administration of recombinant human SOD selectively decreases PA pressures and increases vascular response to NO³².

Oxidative stress initiates pro-apoptotic signal transduction cascades and inflammatory mediator release, leading to cell death, especially in endothelial cells. Endothelial cell damage and death is a key event in the development and worsening of vascular pathologies. In our experiments, PM-exposed mice demonstrate this injury by upregulation of $\alpha\text{-SMA}$ expression and focal collagen formation in vascular and cardiac tissue, especially within the coronary arteries. Findings of increased BAL SOD and plasma TAC in PM-exposed mice indicate an area of future research into oxidative stress mechanism.

Our recent study of the WTC-exposed firefighter metabolome suggested that amino acid and lipid metabolites are the most active in WTC-LI pathogenesis^{17,33}. To investigate whether these metabolites are adversely altered in an animal model that mimics human WTC-PM exposure, we assessed the global metabolome of PM-exposed mice and PBS controls. Our refined profile of most discriminative metabolites included a majority of lipid metabolites, followed by several amino acid, carbohydrate, and nucleotide metabolites at 24-hrs post exposure. Further, we identified important lipid, nucleotide, and amino acid metabolites in mice 1-M post exposure. We noted an upregulation of several lipid metabolites in PM-exposed mice.

The effect of the lipidome on systemic vasculature is crucial, and the change in the PM-exposed mouse lipid profile may be contributing to their cardiopulmonary vascular dysfunction. Literature suggests a causative role

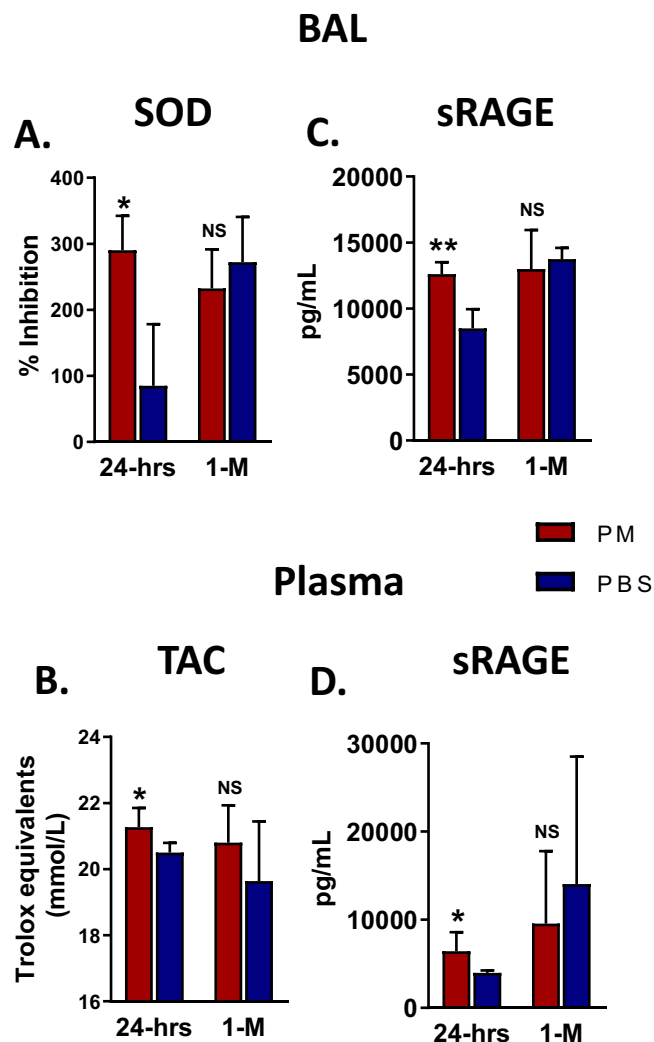

Figure 7. Antioxidant potential of murine BAL/plasma, 24-hrs and 1-M after PM exposure. **(A)** SOD Activity in BAL significant increased as compared to PBS controls 24-hrs after PM exposure (* $p = 0.016$) but not after 1-M. **(B)** TAC in plasma after PM exposure was significant increased 24-hrs exposure (* $p = 0.030$) but not after 1-M. **(C)** sRAGE in BAL was significantly increased 24-hrs after exposure but not after 1-M; ** $p = 0.008$. **(D)** sRAGE in plasma was significantly increased only 24-hrs after PM exposure. * $p = 0.030$. $n = 5/\text{group}$. * $p < 0.05$, ** $p < 0.01$ and NS = not significant.

of oxidized lipid metabolites in the initiation and progression of vascular remodeling via oxidative stress³⁴. Nevertheless, significant questions remain, including which mechanisms are most important for driving oxidative stress, what treatment strategies can effectively reduce oxidative stress, and what are the key components of oxidized lipid metabolites that drive WTC-PM vascular remodeling and injury.

Our present study also demonstrates that PM-exposed mice had significantly elevated sRAGE in BAL and plasma which is in line with our prior findings that RAGE is pivotal to WTC-PM lung injury¹⁶. RAGE has been implicated in cardiopulmonary diseases, such as pulmonary arterial hypertension³⁵. Further, RAGE is overexpressed in smooth muscle cells of patients with both idiopathic and heritable pulmonary arterial hypertension. An independent study showed that EN-RAGE augments chronic kidney disease-triggered osteogenesis in murine vasculature, similar to features of enhanced vascular calcification in patients with chronic and end-stage kidney disease³⁶. The RAGE/AGE signaling has been implicated in the development of fibrosis and collagen formation³⁷.

Limitations. This investigation has several limitations. We have focused on early vascular changes that may be related to lung disease. Future work will focus on vascular changes that may be related to clinical end-organ pathology such as cardiac and cerebral ischemia. Also, serial dose response was not investigated, and only a single dose of PM aspiration was used. The dosage was based on earlier work aiming to replicate the acute oropharyngeal aspiration of WTC-PM by rescue workers during the events of 9/11. A murine oropharyngeal aspiration of 200 μg of WTC-PM is estimated to be equivalent to a human exposure to 850 $\mu\text{g}/\text{m}^3$ over an 8-hour work period¹⁸. This dose represents exposure on the lower end of intensity likely experienced at the site, as the PM concentration is estimated to have reached the thousands of $\mu\text{g}/\text{m}^3$ range immediately post-WTC collapse^{38,39}.

Finally, although we have identified elevated sRAGE and anti-oxidant potentials followed by cardiovascular dysfunction and injury, additional pathways responsible for adverse cardiopulmonary effects of WTC-PM insult remain unidentified. Finally, we have used noninvasive imaging to measure cardiopulmonary vascular functional variabilities for this study. However, invasive methods using right heart catheterization may be needed to accurately measure RV pressure.

Conclusions. In summary, our results demonstrate that the acute cardiovascular effect of WTC-PM exposure is persistent and may lead to cardiopulmonary dysfunction, inflammation, and remodeling. Our study suggests that in a murine model, WTC-PM exposure induces oxidative stress and RAGE expression and results in functional vascular dysfunction and tissue remodeling. Specifically, exposure was associated with changes of the PA, aortic, and ventricular hemodynamics. Furthermore, this work implicates WTC-PM as a culprit of WTC-CaRVD, and that targeting oxidative stress mediators including RAGE may be a biologically plausible therapeutic targets. This work can be extended to the global health concerns of those with PM exposure and concomitant cardiovascular disease.

Methods

Research animal subject ethical statement. All experiments were performed in accordance with NIH guidelines, and as approved by the New York University (NYU) School of Medicine's Institutional Animal Care and Use Committee (IACUC), protocol # 16-00447 and the Animal Welfare Assurance # D16-00274. Experiments were conducted in accordance with ethical guidelines outlined by NYU and the NIH.

Murine oropharyngeal PM aspiration model. C57Bl/6 mice (Jackson Laboratory) aged 8–10 weeks, aspirated 200 μg of WTC-PM₅₃ (from 5 locations within 0.5 miles of Ground Zero 9/13/01) suspended in sterile PBS or PBS control, Fig. 1^{16,18}. Oropharyngeal aspiration is considered to be superior to inhalational methods of exposure to particulate matter, and has been successfully used in prior work in murine models of PM-exposure^{16,18}. Mice had free access to food/water and 12-hour light/dark cycles.

Imaging was performed by an investigator blinded to group assignment, 24-hrs and 1-M after exposure. Heart rate monitored, using EKG electrodes (Parker Labs), was maintained at ~500 beats/minute by titrating isoflurane while on a heated plate (37 °C) and monitored via rectal thermometer. Anesthesia delivered in a sealed chamber with 2%-isoflurane and sustained with 1.5%-isoflurane/100% supplemental oxygen via nose cone⁴⁰.

- i. **Echocardiography** was performed on a VisualSonics Vevo 3100 ultrasound scanner (Fujifilm) equipped with a 40-MHz probe (MX 550D; n = 8/group)⁴¹. Chest hair was removed (Nair) and ultrasound gel was applied (Aquasonic), B (brightness)- and M (motion)- mode and pulse wave Doppler images in parasternal long/short axis views were obtained. MPAP, PET, PAT, pulmonary VTI, PA diameter, RV free wall thickness, RV stroke volume, RV outflow tract, proximal RV outflow tract diameter, distal RV outflow tract diameter, AAT, AET, aortic VTI, LV dimensions were measured (end diastolic and systolic diameters, (LVEDd, LVESd)). All Doppler data for PA and aorta were averaged from at least 3 consecutive beat cycles. Three loops of M-mode data for LV and RV were captured for each animal, and averaged from at least 5-beat cycles/loop. Parameters were detected using the American Society for Echo leading-edge technique allowing for the determination of LV percent fractional shortening (%fractional shortening = [(LVEDd – LVESd)/LVEDd*100]).
- ii. **μ -PET/ μ -CT.** Mice (n = 3/group) were fasted for at least 8 hours. Each subject was injected with 200 μL of ¹⁸F-FDG in PBS via the tail vein using a PHD 2000 computerized syringe pump (Harvard Apparatus). The injected doses ranged from 3.7 to 7.4 MBq (100 μCi to 202 μCi) using a 150 $\mu\text{L}/\text{min}$ infusion rate; mice were imaged on a Siemens Inveon MM scanner, equipped with a μ -PET detector ring comprising of 16 detector blocks each containing a row of four lutetium oxyorthosilicate detectors for a total of 64 detectors capable of 1.4-mm isotropic spatial resolution. The scan consisted of a 60 minute whole body μ -PET acquisition after the injection of ¹⁸F-FDG, followed by a 100- μm μ -CT scan after each μ -PET acquisition to assess the attenuation correction for the ¹⁸F-FDG datasets. M2M BIOVET module and software was used to confirm vitals throughout the scan. The 60 minute dynamic acquisition of the μ -PET data was reconstructed into 3D sinograms (Open Inveon Research Work) with the following frames: 12 frames of 10 seconds, 16 frames of 30 seconds, 10 frames of 60 seconds and 8 frames of 300 seconds. SUV and mean FDG uptake were normalized to body weight, injected dose, and radioactive decay assessed. The average SUVs of each subject over 60 minute time period was chosen for comparison. This period was chosen as FDG uptake is stable and consistent with the SUV profiles of the datasets. Organ volume was estimated by a blinded investigator drawing a region of interest around the heart and lung captured on μCT ⁴².

Histology. Dedicated mice (n = 6/group) had their hearts and aortas fixed in 4%-paraformaldehyde and embedded in 10%-paraffin. 5- μm sections were stained with hematoxylin/eosin for morphometry and Gomori Trichrome (Thermoscientific) for collagen. Collagen deposition was assessed with Orbit Image Analysis (<http://www.orbit.bio/>)⁴³. Classification models were trained on whole aorta and heart images (Nanozoomer-2.0HT; 2 sections/slide) using manual annotations. 3,700 and 2,300 manual annotations of the heart and aorta were made respectively (2 sections/mice; n = 6 mice per group). Individual coronary vessels within the cardiac wall were assessed (2 sections/mice; n = 3 mice per group). Manual annotations were made to include collagen deposition within the aortic wall, excluding the tunica adventitia⁴⁴. Proportion of collagen deposition to entire classified area within the region of interest was quantified (%). Model performance was assessed independently by three

blinded and trained investigators. The same three randomly selected sub-images of each slide were rated on a scale of 1–10 (10—most accurate) for classification accuracy based on the Gomori Trichrome staining.

Immunohistochemistry. Tissue were fixed *in situ* with 4% paraformaldehyde (Sigma), stored in 70% ethanol (4 °C) and were then processed through a series of graded ethanol, from 70% to 100%, Xylene, and paraffin (Leica Peloris). Heart and vessels (n = 6/group) were sectioned at 5 µm onto charged slides using a rotary microtome as previously described^{18,45}. Sections were stained with hematoxylin/eosin for primary assessment of structural architecture and Gomori Trichrome for assessment of collagen deposition. The stained slides were then digitally scanned (Slidepath, Leica). Investigators were blinded to experimental condition during selection and measurement of all fields^{16,18,45}. Immunohistochemistry (Nikon Eclipse fluorescence upright microscope and processed with NIS Elements Basic Research Microscope Imaging Software) of 5-µm sections of mouse heart and lung was performed using 1°-antibodies, anti-α-SMA (1:200), corresponding 2°-antibodies (1:250) and DAPI (1:10,000) (SantaCruz) performed (Olympus-BX51/NikonD5100).

Assessment of oxidative stress. **i. SOD activity** was assessed in the plasma (Abcam) as per the manufacturer's protocol (n = 5/group). **ii. TAC** was determined in plasma (Cayman chemical). **iii. sRAGE** was quantified in both plasma and BAL (R&D). **iv. Metabolomics.** 100 mg of lung was snap frozen at -80 °C (n = 3/group) and global metabolome assessed (Metabolon)¹⁷. Controls were analyzed with the samples: a technical replicate, blanks, and quality check standards were assayed. Compounds underwent quality control, curation, and were matched to library entries of retention index, mass, and spectral data.

Statistical analysis. SPSS 25 (IBM) was utilized for data storage/handling. Continuous and ordinal variables were expressed as median and inter-quartile range. Kruskal-Wallis test used to compare continuous and ordinal data. Categorical data, summarized by count/proportions and Pearson- χ^2 used for comparison. Collagen deposition data was compared (Welch t-test (differing variances) and confirmed normality (Shapiro-Wilk test)). Preprocessing eliminated metabolites with insufficient variation (relative standard deviation < 15%) or detection frequency (< 20% of mice/group) and imputed missing data with the minimum observed value per-compound⁴⁶. Curated metabolite data was subjected to RF (randomForest Package R3.4.3, R-Project) to identify a refined profile of the top 5% of metabolites important to class separation as measured by mean decrease accuracy. Random Forests was re-run using this refined profile to assess its classification ability as previously described^{17,47}. PCA used for feature projection and data visualization to identify relationships between correlated metabolites.

Data availability

Additional data available upon reasonable request to the corresponding author.

Received: 29 July 2019; Accepted: 14 January 2020;

Published: 21 February 2020

References

- Simkhovich, B. Z., Kleinman, M. T. & Kloner, R. A. Particulate air pollution and coronary heart disease. *Curr. Opin. Cardiol.* **24**, 604–609, <https://doi.org/10.1097/HCO.0b013e32833161e5> (2009).
- Dominici, F. *et al.* Fine particulate air pollution and hospital admission for cardiovascular and respiratory diseases. *JAMA* **295**, 1127–1134, <https://doi.org/10.1001/jama.295.10.1127> (2006).
- Santos, T. M., Machado, C. R., Franco, G. R. & Pena, S. D. Characterization and comparative functional analysis in yeast of a *Schistosoma mansoni* Rho1 GTPase gene. *Mol. Biochem. Parasitol.* **125**, 103–112 (2002).
- Wellenius, G. A., Schwartz, J. & Mittleman, M. A. Particulate air pollution and hospital admissions for congestive heart failure in seven United States cities. *Am. J. Cardiol.* **97**, 404–408, <https://doi.org/10.1016/j.amjcard.2005.08.061> (2006).
- Grunig, G. *et al.* Perspective: ambient air pollution: inflammatory response and effects on the lung's vasculature. *Pulm. Circ.* **4**, 25–35, <https://doi.org/10.1086/674902> (2014).
- Batalha, J. R. *et al.* Concentrated ambient air particles induce vasoconstriction of small pulmonary arteries in rats. *Env. Health Perspect.* **110**, 1191–1197, <https://doi.org/10.1289/ehp.021101191> (2002).
- Webber, M. P. *et al.* Post-9/11 sarcoidosis in WTC-exposed firefighters and emergency medical service workers. *Respir. Med.* **132**, 232–237, <https://doi.org/10.1016/j.rmed.2017.06.004> (2017).
- Kwon, S. *et al.* Validation of Predictive Metabolic Syndrome Biomarkers of World Trade Center Lung Injury: A 16-Year Longitudinal Study. *Chest* **156**, 486–496, <https://doi.org/10.1016/j.chest.2019.02.019> (2019).
- Kwon, S. *et al.* Metabolic Syndrome Biomarkers of World Trade Center Airway Hyperreactivity: A 16-Year Prospective Cohort Study. *Int J Env Res Pub He* **16**, 1486, ARTN 1486, <https://doi.org/10.3390/ijerph16091486> (2019).
- Prezant, D. J., Levin, S., Kelly, K. J. & Aldrich, T. K. Upper and lower respiratory diseases after occupational and environmental disasters. *Mt. Sinai J. medicine, N. Y.* **75**, 89–100, <https://doi.org/10.1002/msj.20028> (2008).
- Naveed, B. *et al.* Metabolic syndrome biomarkers predict lung function impairment: a nested case-control study. *Am. J. Respir. Crit. Care Med.* **185**, 392–399, <https://doi.org/10.1164/rccm.201109-1672OC> (2012).
- Jordan, H. T. *et al.* Cardiovascular disease hospitalizations in relation to exposure to the September 11, 2001 World Trade Center disaster and posttraumatic stress disorder. *J. Am. Heart Assoc.* **2**, e000431, <https://doi.org/10.1161/JAHA.113.000431> (2013).
- Lin, S., Gomez, M. I., Gensburg, L., Liu, W. & Hwang, S. A. Respiratory and cardiovascular hospitalizations after the World Trade Center disaster. *Arch. Env. Occup. Health* **65**, 12–20, <https://doi.org/10.1080/1938240903390230> (2010).
- Caplan-Shaw, C. E. *et al.* Lung pathologic findings in a local residential and working community exposed to World Trade Center dust, gas, and fumes. *J. Occup. Env. Med.* **53**, 981–991, <https://doi.org/10.1097/JOM.0b013e31822fff60> (2011).
- Schenck, E. J. *et al.* Enlarged pulmonary artery is predicted by vascular injury biomarkers and is associated with WTC-Lung Injury in exposed fire fighters: a case-control study. *BMJ Open.* **4**, e005575, <https://doi.org/10.1136/bmjopen-2014-005575> (2014).
- Caraher, E. J. *et al.* Receptor for advanced glycation end-products and World Trade Center particulate induced lung function loss: A case-cohort study and murine model of acute particulate exposure. *PLoS One* **12**, e0184331, <https://doi.org/10.1371/journal.pone.0184331> (2017).
- Crowley, G. *et al.* Metabolomics of World Trade Center-Lung Injury: a machine learning approach. *Bmj Open. Respir. Res.* **5**, e000274, <https://doi.org/10.1136/bmjresp-2017-000274> (2018).

18. Gavett, S. H. *et al.* World Trade Center fine particulate matter causes respiratory tract hyperresponsiveness in mice. *Env. Health Perspect.* **111**, 981–991, <https://doi.org/10.1289/ehp.5931> (2003).
19. Rodriguez-Roisin, R. *et al.* Ventilation-perfusion imbalance and chronic obstructive pulmonary disease staging severity. *J. Appl. Physiol.* **106**, 1902–1908, <https://doi.org/10.1152/jappphysiol.00085.2009> (2009).
20. Liebow, A. A. Pulmonary emphysema with special reference to vascular changes. *Am. Rev. respiratory Dis.* **80**, 67–93 (1959).
21. Hueper, K. *et al.* Pulmonary Microvascular Blood Flow in Mild Chronic Obstructive Pulmonary Disease and Emphysema. The MESA COPD Study. *Am. J. Respir. Crit. Care Med.* **192**, 570–580, <https://doi.org/10.1164/rccm.201411-2120OC> (2015).
22. Nurkiewicz, T. R. *et al.* Systemic microvascular dysfunction and inflammation after pulmonary particulate matter exposure. *Env. Health Perspect.* **114**, 412–419, <https://doi.org/10.1289/ehp.8413> (2006).
23. Arkles, J. S. *et al.* Shape of the right ventricular Doppler envelope predicts hemodynamics and right heart function in pulmonary hypertension. *Am. J. Respir. Crit. Care Med.* **183**, 268–276, <https://doi.org/10.1164/rccm.201004-0601OC> (2011).
24. Leighton, R. F., Weissler, A. M., Weinstein, P. B. & Wooley, C. F. Right and left ventricular systolic time intervals. Effects of heart rate, respiration and atrial pacing. *Am. J. Cardiol.* **27**, 66–72 (1971).
25. Chan, K. L. *et al.* Comparison of three Doppler ultrasound methods in the prediction of pulmonary artery pressure. *J. Am. Coll. Cardiol.* **9**, 549–554 (1987).
26. Tankersley, C. G. *et al.* Exposure to inhaled particulate matter impairs cardiac function in senescent mice. *Am. J. Physiol. Regul. Integr. Comp. Physiol.* **295**, R252–263, <https://doi.org/10.1152/ajpregu.00697.2007> (2008).
27. Capitano, S., Nordin, A. J., Noraini, A. R. & Rossetti, C. PET/CT in nononcological lung diseases: current applications and future perspectives. *Eur. Respir. Rev.* **25**, 247–258, <https://doi.org/10.1183/16000617.0051-2016> (2016).
28. Zhao, L. *et al.* Heterogeneity in lung (18)FDG uptake in pulmonary arterial hypertension: potential of dynamic (18)FDG positron emission tomography with kinetic analysis as a bridging biomarker for pulmonary vascular remodeling targeted treatments. *Circulation* **128**, 1214–1224, <https://doi.org/10.1161/CIRCULATIONAHA.113.004136> (2013).
29. Ferguson, G. T. Why does the lung hyperinflate? *Proc. Am. Thorac. Soc.* **3**, 176–179, <https://doi.org/10.1513/pats.200508-094DO> (2006).
30. Cormier, Y., Lecours, R. & Legris, C. Mechanisms of hyperinflation in asthma. *Eur. Respir. J.* **3**, 619–624 (1990).
31. Brennan, L. A. *et al.* Increased superoxide generation is associated with pulmonary hypertension in fetal lambs: a role for NADPH oxidase. *Circ. Res.* **92**, 683–691, <https://doi.org/10.1161/01.RES.0000063424.28903.BB> (2003).
32. Steinhorn, R. H. *et al.* Recombinant human superoxide dismutase enhances the effect of inhaled nitric oxide in persistent pulmonary hypertension. *Am. J. Respir. Crit. Care Med.* **164**, 834–839, <https://doi.org/10.1164/ajrccm.164.5.2010104> (2001).
33. Crowley, G. *et al.* Assessing the Protective Metabolome Using Machine Learning in World Trade Center Particulate Exposed Firefighters at Risk for Lung Injury. *Sci. Rep.* **9**, 11939, <https://doi.org/10.1038/s41598-019-48458-w> (2019).
34. Bowers, R. *et al.* Oxidative stress in severe pulmonary hypertension. *Am. J. Respir. Crit. Care Med.* **169**, 764–769, <https://doi.org/10.1164/rccm.200301-147OC> (2004).
35. Nakamura, K. *et al.* Crucial role of RAGE in inappropriate increase of smooth muscle cells from patients with pulmonary arterial hypertension. *PLoS One* **13**, e0203046, <https://doi.org/10.1371/journal.pone.0203046> (2018).
36. Gawdzik, J., Mathew, L., Kim, G., Puri, T. S. & Hofmann Bowman, M. A. Vascular remodeling and arterial calcification are directly mediated by S100A12 (EN-RAGE) in chronic kidney disease. *Am. J. Nephrol.* **33**, 250–259, <https://doi.org/10.1159/000324693> (2011).
37. Huang, J. S. *et al.* Role of receptor for advanced glycation end-product (RAGE) and the JAK/STAT-signaling pathway in AGE-induced collagen production in NRK-49F cells. *J. Cell Biochem.* **81**, 102–113 (2001).
38. Lippmann, M., Cohen, M. D. & Chen, L. C. Health effects of World Trade Center (WTC) Dust: An unprecedented disaster's inadequate risk management. *Crit. Rev. Toxicol.* **45**, 492–530, <https://doi.org/10.3109/10408444.2015.1044601> (2015).
39. Geyh, A. S. *et al.* Assessing truck driver exposure at the World Trade Center disaster site: personal and area monitoring for particulate matter and volatile organic compounds during October 2001 and April 2002. *J. Occup. Environ. Hyg.* **2**, 179–193, <https://doi.org/10.1080/15459620590923154> (2005).
40. Jan, M. L. *et al.* A combined micro-PET/CT scanner for small animal imaging. *Nucl. Instrum. Meth A* **569**, 314–318, <https://doi.org/10.1016/j.nima.2006.08.106> (2006).
41. Gao, S., Ho, D., Vatner, D. E. & Vatner, S. F. Echocardiography in Mice. *Curr. Protoc. Mouse Biol.* **1**, 71–83, <https://doi.org/10.1002/9780470942390.mo100130> (2011).
42. Locke, L. W. *et al.* FDG-PET Quantification of Lung Inflammation with Image-Derived Blood Input Function in Mice. *Int. J. Mol. Imaging* **2011**, 356730, <https://doi.org/10.1155/2011/356730> (2011).
43. Seger, S. *et al.* A fully automated image analysis method to quantify lung fibrosis in the bleomycin-induced rat model. *PLoS One* **13**, e0193057, <https://doi.org/10.1371/journal.pone.0193057> (2018).
44. Coats, W. D. Jr. *et al.* Collagen content is significantly lower in restenotic versus nonrestenotic vessels after balloon angioplasty in the atherosclerotic rabbit model. *Circulation* **95**, 1293–1300 (1997).
45. Shvedova, A. A. *et al.* Long-term effects of carbon containing engineered nanomaterials and asbestos in the lung: one year postexposure comparisons. *Am. J. Physiol. Lung Cell Mol. Physiol.* **306**, L170–182, <https://doi.org/10.1152/ajplung.00167.2013> (2014).
46. Hackstadt, A. J. & Hess, A. M. Filtering for increased power for microarray data analysis. *BMC Bioinforma.* **10**, 11, <https://doi.org/10.1186/1471-2105-10-11> (2009).
47. Breiman, L. Random Forests. *Mach. Learn.* **45**, 5–32, <https://doi.org/10.1023/a:1010933404324> (2001).

Acknowledgements

We would like to thank the FDNY rescue workers for their bravery, sacrifice and continued commitment to our work. We also thank Sebastian Mendoza and Orlando Aristizabal for their technical assistance in imaging studies. This work was supported, in part, by NHLBI R01HL119326, CDC/NIOSH U01-OH011300, the Stony Wold-Herbert Fund and was also performed at the Preclinical Imaging Laboratory, a shared resource partially supported by the Laura and Isaac Perlmutter Cancer Center Support Grant NIH/NCI 5P30CA016087 and NIBIB Biomedical Technology Resource Center Grant NIH P41 EB017183. The funding agencies did not participate in the study design; collection, analysis and interpretation of data; in the writing of the report; and in the decision to submit the article for publication. The views expressed in this article do not communicate an official position of the institution, or funding source.

Competing interests

The authors declare no competing interests.

Additional information

Supplementary information is available for this paper at <https://doi.org/10.1038/s41598-020-58717-w>.

Correspondence and requests for materials should be addressed to A.N.

Reprints and permissions information is available at www.nature.com/reprints.

Publisher's note Springer Nature remains neutral with regard to jurisdictional claims in published maps and institutional affiliations.



Open Access This article is licensed under a Creative Commons Attribution 4.0 International License, which permits use, sharing, adaptation, distribution and reproduction in any medium or format, as long as you give appropriate credit to the original author(s) and the source, provide a link to the Creative Commons license, and indicate if changes were made. The images or other third party material in this article are included in the article's Creative Commons license, unless indicated otherwise in a credit line to the material. If material is not included in the article's Creative Commons license and your intended use is not permitted by statutory regulation or exceeds the permitted use, you will need to obtain permission directly from the copyright holder. To view a copy of this license, visit <http://creativecommons.org/licenses/by/4.0/>.

© The Author(s) 2020, corrected publication 2021