#### COVID-19



# Pulmonary Embolism and Acute Psychosis, a Case Report of an Outpatient with a Mild Course of COVID-19

Nina Makivic<sup>1</sup> • Claudia Stöllberger<sup>1</sup> • Dominic Schauer<sup>2</sup> • Laura Bernhofer<sup>1</sup> • Erich Pawelka<sup>3</sup> • Andreas Erfurth<sup>4</sup> • Franz Weidinger<sup>1</sup>

Accepted: 19 April 2021 / Published online: 27 April 2021 © The Author(s), under exclusive licence to Springer Nature Switzerland AG 2021

#### Abstract

The increased risk for thromboembolism in hospitalized COVID-19 patients has been communicated extensively. The fact that home quarantined patients can develop pulmonary embolism, however, has so far not been reported. Furthermore, attention should be brought to psychotic developments in COVID-19 patients. We report a 46-year-old previously healthy patient with a mild course of COVID-19, who developed a massive pulmonary embolism with right heart strain while being home quarantined. He was hospitalized and anticoagulant therapy was started. Nine days after admission, the patient appeared increasingly psychotic and suffered from hallucinations as well as paranoid thoughts. After treatment with risperidone and valproate, the patient's condition improved. At a follow-up 1 month after discharge, he was completely recovered regarding the respiratory, cardiac, and psychic situation. SARS-CoV-2 infection can not only increase the prevalence of thromboembolism in hospitalized patients but also in outpatients. COVID-19 also increases the risk of developing psychiatric reactions.

2

3

4

Keywords Case report · COVID-19 · Right heart failure · Pulmonary embolism · Psychosis

# Introduction

A high rate of venous thromboembolism has been reported in patients with COVID-19. Therefore, prophylaxis for venous thromboembolism is recommended during and after hospital admission for these patients [1]. Acute psychosis in COVID-19 patients may develop as reaction to the psychic trauma of intensive care treatment, as manifestation of cerebral involvement of the infection, as secondary effect of immunological or metabolic imbalance, as known from other virus infections, or as side effect of medication [2–6]. Pulmonary embolism in an

This article is part of the Topical Collection on COVID-19

Nina Makivic nina.makivic@gesundheitsverbund.at

Claudia Stöllberger claudia.stoellberger@chello.at

Dominic Schauer dominic.schauer@gesundheitsverbund.at

Laura Bernhofer laura.bernhofer@gesundheitsverbund.at

Erich Pawelka erich.pawelka@gesundheitsverbund.at outpatient with a mild course of COVID-19, complicated by an acute psychosis, has so far not been described.

# **Case Presentation**

On April 7, 2020, a 46-year-old, previously healthy, Caucasian male was admitted because of acute dyspnea and left-sided thoracic pain since several hours. Eighteen days before admission, he had started to suffer from a dry cough, hemoptysis, dizziness, headache, dysgeusia with a metallic taste, diarrhea, and vomiting. Although the symptoms relieved

Andreas Erfurth andreas.erfurth@gesundheitsverbund.at Franz Weidinger franz.weidinger@gesundheitsverbund.at Department of Cardiology, Klinik Landstrasse, Vienna, Austria Department of Radiology, Klinik Landstrasse, Vienna, Austria Department of Infectious Diseases, Klinik Favoriten, Vienna, Austria Department of Psychiatry, Klinik Hietzing, Vienna, Austria after 10 days, he still felt extreme fatigue and spent most of the time in bed. Due to reduced appetite, he had lost 8 kg. He never smoked, reported no intake of drugs, and had no family history of thromboembolism. On day 17 after symptom onset, he reported pain and swelling of the right calf.

Physical examination showed an obese (BMI 30.5 kg/m<sup>2</sup>) patient with a respiratory rate of 25/min and a blood pressure of 140/90 mmHg. The ECG showed sinus-tachycardia (120/min) and descending ST-segment depressions with negative T waves in leads II, III, and aVF and an incomplete right bundle branch block. Arterial oxygen pressure was 65.6 mmHg (normal range 75–100 mmHg) at room air; therefore, he received 4 l/min oxygen via nasal cannula.

Blood tests showed a N-terminal prohormone of brain natriuretic peptide level of 3.890 ng/l (normal range <84 ng/l), troponin T-hs 63 ng/l (normal range <14), D-dimer 17.0 mg/l (normal range <0.5 mg/l), and lactate dehydrogenase of 267 U/l (normal range 135–225 U/l). The calculated Well's Score was 10 points, indicating a high probability of pulmonary embolism (40.6%). A therapy with weight-adjusted low molecular weight heparin (10,000 IE enoxaparin sodium twice daily) was started. The suspected diagnosis of pulmonary embolism was confirmed by CT (shown in Fig. 1). In CT, the right ventricle/left ventricle ratio was 1.6, indicating a 2.5-fold increased risk for all-cause mortality and 5fold increased risk for pulmonary embolism mortality [7]. Due to organizational reasons, echocardiography was not carried out in the acute phase.

The patient did not show any clinical signs of right heart failure. According to the ESC Guidelines for acute pulmonary embolism, the patient was categorized an intermediate–high-risk patient [8]. The pulmonary severity index (PESI original version) was 96 points, indicating class III and therefore a moderate 30-day mortality risk of 3.2–7.1%. As the patient showed elevated troponin levels, he was later categorized intermediate–high risk [8]. Since the patient was hemodynamically stable, we decided not to perform thrombolysis and monitored his heart rate and blood pressure closely.

Because of the symptoms preceding admission, a nasopharyngeal swab was taken, and reverse transcription PCR test was positive for SARS-CoV-2. The patient was transferred to a COVID-19 unit to another hospital. Anticoagulant therapy was switched to edoxaban 60 mg once daily after 5 days (Fig. 2).

Since the CRP was elevated, he received ceftriaxone 2 g per day for 5 days. After the third day of receiving ceftriaxone, the patient experienced hallucinations. After psychiatric consultation, the patient received risperidone 2 mg/day. The patient was discharged 12 days after the initial hospital admission to complete his quarantine at home. His medication at discharge comprised edoxaban 60 mg/day, which should be continued for at least 3 months. He was advised to see a psychiatrist after the end of home quarantine.

A few hours after discharge, the patient was re-admitted to the same department because of a convulsing seizure, followed by focal seizures. The seizures imposed as intended movements and there was no loss of consciousness, tongue bite, or incontinency. There was no prior history of seizures. The patient was given 1 mg lorazepam and 400 mg valproate, as he was very agitated and could not be contained otherwise.

Clinical neurologic investigation did not disclose any abnormalities. Cranial CT and MRI did not show any pathologic findings. Thus, the seizures were classified as psychogenic non-epileptic seizures. The patient imposed increasingly psychotic. He was found gurgling with disinfectant, smearing marmalade around his eyes, and suffering from ever increasing generalized fear and therefore he received repeated doses of lorazepam 2.5 mg (7.5 mg in total), as well as risperidone 3 mg in total and 25 mg quetiapine. An adaption disorder with anxiety was diagnosed and on the second day, he was transferred to a psychiatric department, where he was found having optical and auditive hallucinations and was talking to nonexisting people. He suffered from paranoiac thoughts and was convinced that metallic parts were implanted in his body. Accordingly, a dissociative disorder was diagnosed in addition to his adaption disorder.

A therapy with risperidone (1 mg twice daily) and valproate (500 mg twice daily) was started in order to treat a potential epilepsy, as well as the patient's psychogenic disorder. An improvement of the psychotic symptoms was observed. After two negative SARS-CoV-2 naso-oropharyngeal swabs, the patient was discharged 3 days later with valproate 500 mg twice daily and risperidone 1 mg twice daily, as well as edoxaban 60 mg once daily.

At follow-up 32 days after discharge, the patient described himself as fully mentally recovered. There were no more hallucinations or panic attacks. The treatment with valproate was terminated by a psychiatrist 1 month after discharge because the seizures were described as voluntary movements. Physically, the patient feels fit and does not suffer from dyspnea anymore. Follow-up investigations including ECG and echocardiography showed no residual right heart strain. Thrombophilia screening did not show any abnormalities.

# Discussion

Most of the published cases of COVID-19 associated venous thromboembolism occurred in hospitalized patients [9, 10]. Venous thromboembolism can also occur in nonhospitalized patients with mild cases of COVID-19, may even lead to sudden cardiac death, and may only be detected during autopsy [11, 12]. In a prospective autopsy study among 12 COVID-19 patients, one third has died from pulmonary embolism and deep venous thrombosis was found in 58% [12]. Obesity may increase the risk for developing venous а

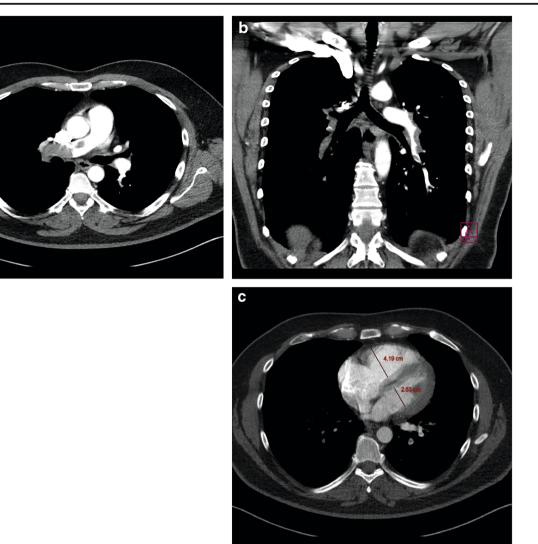

**Fig. 1** CT and pulmonary angiography. (**a**) (axial) and (**b**) (coronal) image of CT scan revealing acute pulmonary emboli within the right main and left interlobar pulmonary artery causing contrast filling defects. Thromboembolism is further extending to multiple segmental and subsegmental branches of both pulmonary artery branches. **c** Axial CT

bar pulmonary artery causing contrast filling defects. ism is further extending to multiple segmental and anches of both pulmonary artery branches. **c** Axial CT

thromboembolism in COVID-19–associated cases [10]. Reasons for the risk of venous thromboembolism in COVID-19 comprise endothelial dysfunction, excess thrombin generation, and downregulation of fibrinolysis, resulting in a hypercoagulable situation [1].

An increased incidence of neuropsychiatric diseases in patients and healthcare workers following pandemics and various viral infections has been reported [13]. Multiple case reports described development of psychiatric disorders during or post SARS-CoV-2 infection [14, 15]. A recently published retrospective cohort study of 236,379 post-COVID patients showed that neurological or psychiatric diagnosis overall occurred in 34%, while 13% had no such prior history [16].

Potential reasons for psychiatric or neurological disorders post-COVID are reduced social contact, change in diet, decrease in physical activity, and reduced exposure to sunlight [17]. Another possible explanation for psychotic episodes and putative manifestation of a mental illness after an infection such as COVID-19 is affection of the central nervous system. Peripheral and central nervous system involvements were found in connection with COVID-19, manifesting as head-ache, dysgeusia, hyposmia, and necrotizing encephalitis [18, 19]. Recent studies show a plethora of neurological manifestations in COVID-19 patients [20]. Psychosis was in some cases part of a para-infectious encephalopathy, in whom brain MRI as well as EEG and lumbar puncture were normal [20]. Further findings comprise autoimmune encephalopathy and Guillain–Barre syndrome and were associated with neurological signs [20], even though in most cases viral CNS access could not be verified [20, 21].

image showing morphologic signs of right ventricular strain including

right ventricular dilatation and deviation of the interventricular septum

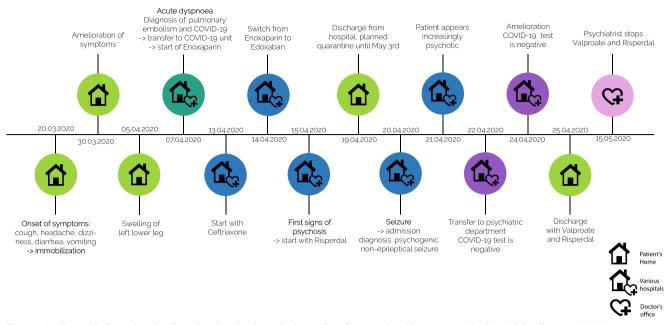

Fig. 2 Timeline. This figure is a timeline, showing the chronological order of events. Graphic was created using Adobe Illustrator 2020

These manifestations are thought to be a result of either hypoxia or inflammatory response [22]. In our patient, however, the seizure was interpreted as psychogenic and clinical as well as imaging studies did not show any neurologic abnormalities. Psychosis is also reported from patients who were not infected with SARS-CoV-2 but feared the infection. Psychosis in these cases necessitated admission to psychiatric wards [21, 23, 24].

A further possibility is that the psychosis might be induced by the venous thromboembolism. More than 50 years ago, an association between venous thromboembolism and psychoses had been described [25]. An association between antipsychotic medication and venous thromboembolism is discussed since many years [26]. In our patient, however, the venous thromboembolism has started before initiation of antipsychotic therapy. Of note, in a case series of patients who developed a psychosis after COVID-19, three out of ten patients also suffered from venous thromboembolism. At present, it is unknown whether patients who develop venous thromboembolism in COVID-19 are more prone to psychosis than patients without.

It is very unlikely that the psychosis in our patient was drug induced. Psychotic reactions as adverse effects are well known in benzodiazepine use, as well as in acute benzodiazepine withdrawal, but also in some antibiotics and glucocorticoids [2, 5]. Our patient, however, did not receive any drug for which psychosis has been described as a side effect, as opposed to other studies in which many patients did receive therapeutics associated with psychotic effects such as steroids [6].

A limitation of the presented case is that no search for a deep vein thrombosis was carried out and thus, venous thrombosis was only a clinical suspicion. Furthermore, we did not perform lumbar puncture to exclude any inflammation of the central nervous system. Since neither clinical nor radiologic signs indicated inflammatory disease of the central nervous system, we considered it highly unlikely. One case report, somewhat similar to our patient, described a psychiatric disorder in a nurse with no prior psychiatric history. Lumbar puncture in this case showed no abnormalities. The psychiatric episode subsided after resolution of COVID symptoms [27].

## Conclusion

We publish this case in order to raise the awareness of thromboembolic complications in connection with COVID-19, not only in hospitalized patients but also in patients who stay immobile at home due to quarantine restrictions. Further research is needed to enhance the awareness of the psychiatric impact of pandemics such as COVID-19.

### **Patient Perspective**

In a phone call follow-up, 32 days after discharge, the patient described himself as fully mentally recovered. The situation in the special COVID-19 isolation ward was a critical experience for him. No previous mental illness had been known in the patient's history, and nevertheless, the situation was too much for him to bare. After the first discharge, he felt unwell and was readmitted on the same day and later transferred to a psychiatric hospital subsequently. The whole experience made him do more sports and lose weight.

#### Code Availability Not applicable.

#### Authors' Contributions

- Nina Makivic:
- · Conceptualization: Lead
- Data curation: Lead
- Supervision: Lead
- Visualization: Lead
- Writing—original draft: Lead
  Writing—review and editing: Lead
- Whiling—Tevlew and e
- Claudia Stöllberger:Conceptualization: Equal
- Data curation: Supporting
- Supervision: Equal
- Visualization: Supporting
- Writing—review and editing: Equal
- Dominic Schauer:
- · Visualization: Supporting
- · Laura Bernhofer:
- Investigation: Supporting
- Erich Pawelka:
- Data curation: Supporting
- Writing-review and editing: Supporting
- · Andreas Erfurth: Writing-review and editing: Supporting
- Franz Weidinger: Writing-review and editing: Supporting

Funding The authors have no relevant financial or non-financial interests to disclose.

Data Availability Not applicable.

## Declarations

**Ethics Approval** See consent for publication.

Consent to Participate Not applicable.

**Consent for Publication** Written informed consent was obtained from the patient for publication of this case report and any accompanying images.

Conflict of Interest The authors declare no competing interests.

# References

- Tang N, Bai H, Chen X, Gong J, Li D, Sun Z. Anticoagulant treatment is associated with decreased mortality in severe coronavirus disease 2019 patients with coagulopathy. J Thromb Haemost. 2020 May;18(5):1094–9. https://doi.org/10.1111/jth.14817.
- Lüttmann RJ, Frese A, Erfurth A, Husstedt IW, Evers S. Corticosteroid-induced acute mania during a cluster headache episode. Cephalalgia. 2001 Oct;21(8):852–4. https://doi.org/10.1046/ j.0333-1024.2001.00255.x.
- Erfurth A, Naber D, Goebel FD. AIDS-Erkrankung und Psychopathologie - Beobachtungen aus dem psychiatrischen Konsiliardienst in einer internistischen Klinik. Fortschritte Neurol Psychiatr. 1989;57(11):469–73. https://doi.org/10.1055/s-2007-1001143.
- 4. Correa-Palacio AF, Hernandez-Huerta D, Gómez-Arnau J, Loeck C, Caballero I. Affective psychosis after COVID-19 infection in a

previously healthy patient: a case report. Psychiatry Res. 2020;290: 113–5. https://doi.org/10.1016/j.psychres.2020.113115.

- Warstler A, Bean J. Antimicrobial-induced cognitive side effects. Ment Health Clin. 2016 Jun;6(4):207–14. https://doi.org/10.9740/ mhc.2016.07.207.
- Parra A, Juanes A, Losada CP, Álvarez-Sesmero S, Santana VD, Martí I, et al. Psychotic symptoms in COVID-19 patients. A retrospective descriptive study. Psychiatry Res. 2020;291:113254. https://doi.org/10.1016/j.psychres.2020.113254.
- Meinel FG, Nance JW, Schoepf UJ, Hoffmann VS, Thierfelder KM, Costello P, et al. Predictive value of computed tomography in acute pulmonary embolism: systematic review and meta-analysis. Am J Med. 2015;128(7):747–759.e2. https://doi.org/10.1016/j. amjmed.2015.01.023.
- Konstantinides SV, Meyer G, Becattini C, Bueno H, Geersing G-J, Harjola V-P, et al. 2019 ESC Guidelines for the diagnosis and management of acute pulmonary embolism developed in collaboration with the European Respiratory Society (ERS). Eur Heart J. 2020;41(4):543–603. https://doi.org/10.1093/eurheartj/ehz405.
- Danzi GB, Loffi M, Galeazzi G, Gherbesi E. Acute pulmonary embolism and COVID-19 pneumonia: a random association? Eur Heart J. 2020;41(19):1858. https://doi.org/10.1093/eurheartj/ ehaa254.
- Poissy J, Goutay J, Caplan M, Parmentier E, Duburcq T, Lassalle F, et al. Pulmonary embolism in COVID-19 patients: awareness of an increased prevalence. Circulation. 2020;142(2):184–6. https://doi. org/10.1161/circulationaha.120.047430.
- Polat V, Bostanci Gİ. Sudden death due to acute pulmonary embolism in a young woman with COVID-19. J Thromb Thrombolysis. 2020;50(1):239–41. https://doi.org/10.1007/s11239-020-02132-5.
- Wichmann D, Sperhake J-P, Lütgehetmann M, Steurer S, Edler C, Heinemann A, et al. Autopsy findings and venous thromboenbolism in patients with COVID-19. Ann Intern Med. 2020;173(4): 268–77. https://doi.org/10.7326/m20-2003.
- Troyer EA, Kohn JN, Hong S. Are we facing a crashing wave of neuropsychiatric sequelae of COVID-19? Neuropsychiatric symptoms and potential immunologic mechanisms. Brain Behav Immun. 2020;87:34–9. https://doi.org/10.1016/j.bbi.2020.04.027.
- Rentero D, Juanes A, Losada CP, Álvarez S, Parra A, Santana V, et al. New-onset psychosis in COVID-19 pandemic: a case series in Madrid. Psychiatry Res. 2020;290:113097. https://doi.org/10.1016/ j.psychres.2020.113097.
- 15. Losee S, Hanson H. COVID-19 Delirium with psychosis: a case report. Med. 2020;73(8):346–9.
- Taquet M, Geddes JR, Husain M, Luciano S, Harrison PJ. 6-month neurological and psychiatric outcomes in 236 379 survivors of COVID-19: a retrospective cohort study using electronic health records. Lancet Psychiatry. 2021. https://doi.org/10.1016/S2215-0366(21)00084-5.
- Brown E, Gray R, Lo Monaco S, O'Donoghue B, Nelson B, Thompson A, et al. The potential impact of COVID-19 on psychosis: a rapid review of contemporary epidemic and pandemic research. Schizophr Res. 2020;222:79–87. https://doi.org/10.1016/j. schres.2020.05.005.
- Helms J, Kremer S, Merdji H, Clere-Jehl R, Schenck M, Kummerlen C, et al. Neurologic features in severe SARS-CoV-2 infection. N Engl J Med. 2020;382(23):2268–70. https://doi.org/ 10.1056/NEJMc2008597.
- Rogers JP, Chesney E, Oliver D, Pollak TA, McGuire P, Fusar-Poli P, et al. Psychiatric and neuropsychiatric presentations associated with severe coronavirus infections: a systematic review and metaanalysis with comparison to the COVID-19 pandemic. Lancet Psychiatry. 2020;7(7):611–27. https://doi.org/10.1016/S2215-0366(20)30203-0.
- 20. Paterson RW, Brown RL, Benjamin L, Nortley R, Wiethoff S, Bharucha T, et al. The emerging spectrum of COVID-19

neurology: clinical, radiological and laboratory findings. Brain. 2020;143(10):3104–20. https://doi.org/10.1093/brain/awaa240.

- Watson CJ, Thomas RH, Solomon T, Michael BD, Nicholson TR, Pollak TA. COVID-19 and psychosis risk: real or delusional concern? Neurosci Lett. 2021;741:135491. https://doi.org/10.1016/j. neulet.2020.135491.
- Ahmad I, Rathore FA. Neurological manifestations and complications of COVID-19: a literature review. J Clin Neurosci. 2020;77: 8–12. https://doi.org/10.1016/j.jocn.2020.05.017.
- Huarcaya-Victoria J, Herrera D, Castillo C. Psychosis in a patient with anxiety related to COVID-19: a case report. Psychiatry Res. 2020;289:113052. https://doi.org/10.1016/j.psychres.2020. 113052.
- 24. Finatti F, Pigato G, Pavan C, Toffanin T, Favaro A. Psychosis in patients in COVID-19-related quarantine: a case series. Prim Care

Companion CNS Disord. 2020;22(3):20102640. https://doi.org/10. 4088/PCC.20102640.

- Kendel K, Fodor S. Lungenembolie und symptomatische Psychose. Dtsch Med Wochenschr. 1968;93(25):1238–41. https://doi.org/10. 1055/s-0028-1105232.
- Maestri TJ, Koenig J, Masuda C, Smith TL, Garcia-Pittman EC. Venous thromboembolism following initiation of atypical antipsychotics in two geriatric patients. Ment Health Clin. 2017;7(2):51–5. https://doi.org/10.9740/mhc.2017.03.051.
- Smith CM, Komisar JR, Mourad A, Kincaid BR. COVID-19associated brief psychotic disorder. BMJ Case Rep. 2020;13(8): e236940. https://doi.org/10.1136/bcr-2020-236940.

**Publisher's Note** Springer Nature remains neutral with regard to jurisdictional claims in published maps and institutional affiliations.