REVIEW



# Review of Loteprednol Etabonate 0.5%/Tobramycin 0.3% in the Treatment of Blepharokeratoconjunctivitis

Francis S. Mah 🕞 · Paul M. Karpecki

Received: August 20, 2021 / Accepted: September 23, 2021 / Published online: October 27, 2021  $\odot$  The Author(s) 2021

# ABSTRACT

Use of a combination corticosteroid and antibiotic in a single formulation is common in the treatment of ocular inflammatory conditions for which corticosteroid therapy is indicated and there exists a risk of superficial bacterial infection. Loteprednol etabonate (LE) is a corticosteroid engineered to maintain potent anti-inflammatory activity while minimizing the risk of undesirable class effects of corticosteroids, such as elevated intraocular pressure and cataract. Tobramycin is a broadspectrum aminoglycoside antibiotic that is considered generally safe and well tolerated. An ophthalmic suspension combining LE 0.5% and tobramycin 0.3% (LE/T) is approved in the US and several other countries. Use of a combination therapy increases convenience, which may promote patient adherence. A systematic literature review was conducted to examine the efficacy and safety of LE/T for ocular inflammatory conditions within the scope of its labeled indications. Results of published studies indicate that LE/T is effective in the treatment of blepharokeratoconjunctivitis in adults, with similar efficacy as dexamethasone 0.1%/tobramycin 0.3%, but is associated with a lower risk of clinically significant increases in intraocular pressure as demonstrated in both efficacy and safety studies and studies with healthy volunteers. Furthermore, studies in children with blepharitis or blepharoconjunctivitis indicate LE/T was well tolerated in this population, although efficacy vs vehicle was not demonstrated, potentially due to improvements in all groups overall and/or limited sample size. Separately, tobramycin demonstrated potent in vitro activity against most bacterial species associated with blepharitis. In conclusion, published data demonstrate the utility of LE/T for the treatment of the various clinical manifestations of blepharokeratoconjunctivitis in adults.

**Keywords:** Combination drug; Intraocular pressure; Ocular inflammation; Loteprednol etabonate; Tobramycin; Topical ophthalmic

F. S. Mah (🖂)

Refractive Surgery Service, Scripps Clinic, 10710 N. Torrey Pines Road, MS 214, La Jolla, CA 92037, USA e-mail: mah.francis@scrippshealth.org

P. M. Karpecki Kentucky Eye Institute, 601 Perimeter Dr, Suite 100, Lexington, KY, USA

#### **Key Summary Points**

The use of a combination corticosteroid and antibiotic is common in ocular inflammatory conditions with a risk of superficial bacterial infection providing patient convenience and potentially improving adherence

A review of the literature indicates loteprednol etabonate 0.5% and tobramycin 0.3% (LE/T) ophthalmic suspension is effective for the treatment of blepharokeratoconjunctivitis in adults with efficacy comparable to that of dexamethasone 0.1%/tobramycin 0.3%, but with a lower propensity to impact intraocular pressure. While the combination appears well tolerated in children with blepharitis or blepharoconjunctivitis, large studies with no confounders are required to demonstrate efficacy compared to vehicle

In vitro, tobramycin demonstrated potent activity against bacterial species implicated in blepharitis

Together, published data demonstrate the utility of LE/T suspension for the treatment of the blepharokeratoconjunctivitis in adults

# INTRODUCTION

There are many ocular inflammatory conditions for which corticosteroid therapy is indicated and there exists a risk of superficial bacterial infection [1], such as ocular surface infections and certain inflammatory diseases, superficial ocular diseases, and some forms of conjunctivitis [1–5]. Corticosteroid/antibiotic combination products are often used to treat these types of conditions [1]. Use of such products is expected to facilitate adherence, be more convenient for the patient [6, 7], and assure that appropriate dosages of both drugs will be delivered simultaneously. Zylet [1], an ophthalmic suspension combining loteprednol etabonate 0.5% (LE) and tobramycin 0.3% (LE/ T) (Zylet<sup>®</sup>; Bausch + Lomb; Bridgewater NJ), was initially approved by the United States (US) Food and Drug Administration in 2004 [8] and is now also approved for use outside the US in several countries including Argentina, Mexico, Brazil, Israel, Morocco, Lebanon, the Philippines, Singapore, China, Thailand, Turkey, and Saudi Arabia. This formulation is indicated for steroid-responsive inflammatory ocular conditions for which a corticosteroid is indicated and either a superficial bacterial ocular infection or a risk of bacterial ocular infection is present. Recommended dosing for LE/tobramycin (LE/T) is 1-2 drops every 4-6 h, although dosing may be increased to every 1–2 h during the first 24 to 48 h of treatment, if indicated.

Loteprednol etabonate is a carbon-20 ester corticosteroid that was retrometabolically designed via modification of the prednisolone molecule with the goal of maintaining potent anti-inflammatory activity while minimizing the risk of undesirable class effects of corticosteroids [9, 10]. Early development studies showed LE to be highly lipophilic with a binding affinity 4.3 times greater than that of dexamethasone for the glucocorticoid receptor [9]. However, LE is rapidly de-esterified to its inactive carboxylic acid metabolite after exerting its pharmacological activity, thus providing the molecule with a high therapeutic index [9, 10]. Studies have demonstrated a low risk of clinically significant intraocular pressure (IOP) elevations with shortand long-term use of LE [11]. LE is also likely less cataractogenic than ketone corticosteroids, because it lacks the ketone at carbon-20 that has been implicated in one of the known pathways of cataract formation [12]. The efficacy of LE as a single agent in reducing inflammation across a range of clinical ocular inflammatory conditions is the focus of a previous review [10].

Tobramycin is an aminoglycoside antibiotic that provides coverage against a broad spectrum of common ocular pathogens [13, 14] and is considered generally safe and well tolerated [15]. This antibiotic has been used to treat infection in a wide range of ocular conditions

Study	Design	Treatments	Efficacy findings	Safety findings	
	(country)	and duration		IOP	Other
Blepharokerat	Blepharokeratoconjunctivitis—adults	dults			
White et al. [24]	Multicenter, randomized, investigator- masked trial (US) (US)	2 weeks of treatment with: (n = 138) DM/T QID (n = 138)	Mean (SD) change from baseline in composite signs and symptoms at day 15 (LE/T vs DM/T): - 15.2 (7.3) vs - 15.6 (7.7); <i>P</i> = NS Investigator global assessment of cured (Grade 0; LE/T vs DM/T) at day 3 (2.2% vs 0.7%), day 7 (20.1%; vs 16.5%), and day 15 (43.6%; vs 40.9%); <i>P</i> = NS for all time points	Mean (SD) IOP change (LE/T vs DM/T) from baseline to day 7 ( $-$ 0.1 [2.2] mm Hg vs 0.6 [2.3] mm Hg. $P = 0.04$ ), day 15 ( $-$ 0.1 [2.4] mm Hg vs 1.0 [3.0] mm Hg, P = 0.01), and overall (1.6 mm Hg vs 2.3 mm Hg. $P = 0.02$ ) †IOP ( $\geq 10$ mm Hg): LE/T, $n = 0$ ; DM/T, n = 1 (0.7%)	<ul> <li>≥ 1 ocular AE (LE/T vs DM/T): 2.9% vs 6.5% LE/T: allergic conjunctivitis, eye irritation, eye pain, ↑1OP (1 subject each)</li> <li>DM/T: ↓ lacrimation, foreign body sensation (1 subject each); punctate keratitis (2 subjects); ↑1OP (5 subjects)</li> <li>No serious ocular AEs</li> <li>No serious ocular AEs</li> <li>≥ 1 nonocular AE</li> <li>LE/T vs DM/T): 2.9% vs 2.9%</li> <li>Discontinuation due to AEs:</li> <li>LE/T: 1 subject (headache)</li> <li>DM/T: 1 subject (allergic conjunctivitis)</li> <li>No elinically meaningful changes in VA or biomicroscopy findings</li> </ul>
Chen et al. [25]	Multicenter, randomized, investigator- masked trial (China)	2 weeks of treatment with: LE/T QID (n = 180) DM/T QID (n = 177)	Significant ( $P < 0.01$ ) improvement from baseline to day 15 in composite signs and symptoms in both treatment groups Mean (SD) change from baseline in composite signs and symptoms at day 15 (LE/T vs DM/T): – 11.6 (4.6) vs – 12.4 (4.7); $P = NS$	Mean IOP change (LE/T vs DM/T) from baseline to day 3 (0.61 mm Hg vs 0.6 1.15 mm Hg ve 1.73 mm Hg, $P < 0.01$ ), and day 15 (1.33 mm Hg vs 2.43 mm Hg, P < 0.01) $\uparrow IOP (\geq 10 mm Hg). LE/T, n = 6 (3.4%);DM/T, n = 13 (7.3%); P = NSOne eye in the DM/T group hadIOP \geq 30 mm Hg$	<ul> <li>≥ 1 ocular AE (LE/T vs DM/T): 13.0% vs 23.2% LE/T: dryness, bacterial keratitis, pain after application, superficial punctate keratitis (1 subject each), instillation site stinging (3 subjects), f1OP &gt; 5 mm Hg (16 subjects)</li> <li>DM/T: instillation site stinging (5 subjects), f1OP (36 subjects)</li> <li>DM/T: instillation site stinging (5 subjects), f1OP (36 subjects)</li> <li>≥ 1 nonocular AE (LE/T vs DM/T): 2.2% vs 1.7%</li> <li>No serious AEs</li> <li>Discontinuation due to AEs: LE/T: 4 subjects (headache)</li> <li>DM/T: 7 subjects</li> <li>No differences between groups in VA or biomicroscopy findings</li> </ul>

Study	Design	Treatments	Efficacy findings	Safety findings	
	(country)	and duration		IOP	Other
Rhee and Mah [21]	Single-center, ran domized, double- masked trial (US)	3–5 days of treatment with: [E/T BID (n = 20) DM/T BID (n = 20)	Severity scores (lower is better) after 3-5 days of treatment (LE/T vs DM/T): Blepharitis: 1.35 vs 0.9 ( $P = 0.02$ ) Discharge: 0.6 vs 0.2 ( $P = 0.03$ ) Conjunctivitis: 0.6 vs 0.15 ( $P = 0.01$ ) Total ocular surface: 3.4 vs 1.8 ( $P = 0.01$ ) No significant difference between groups in corneal punctate epithelial keratopathy scores	No differences between groups in IOP findings (mean IOP similar before and after treatment in both groups) No ↑IOP (≥ 10 mm Hg)	No AEs reported No clinically meaningful changes in VA
Blepharitis—pediatric	<i>sediatric</i>				
Comstock et al. [26]	Comstock Multicenter, et al. [26] randomized, double- masked trial (US)	Warm compresses BID plus: LE/T QID week 1, BID week 2 (n = 72) Vehicle QID week 1, BID week 2 (n = 36)	Efficacy findings ambiguous due to improvements in all treatment groups and use of warm compresses throughout the study	No significant differences between groups on day 1, day 8, or day 15 of treatment No ↑IOP (≥ 10 mm Hg)	<ul> <li>≥ 1 ocular AE (LE/T vs vehicle): 4.2% vs 5.6% LE/T: Meibomian gland dysfunction, corneal staining (1 subject each), conjunctivitis (2 subjects)</li> <li>Vehicle: Meibomian gland dysfunction, erythema of eyelid, eyelid edema (1 subject each)</li> <li>No significant differences between treatments in proportions of subjects with any specific ocular AE</li> <li>No serious ocular AEs</li> <li>≥ 1 nonocular AE (LE/T vs vehicle): 8.3% vs 5.6%</li> <li>Discontinuation due to AEs: 1 subject in LE/T group (rash)</li> <li>No clinically meaningful changes in VA in either treatment group or between treatment groups</li> </ul>

Study	Design	Treatments	Efficacy findings	Safety findings	
	(country)	and duration		IOP	Other
Blepharoconju	Blepharoconjunctivitis—pediatric	ic			
Comstock M et al. [26]	Multicenter, randomized,	2 weeks of treatment	Efficacy findings ambiguous due to improvements in all treatment groups	IOP not evaluated	<ul> <li>2 1 ocular AE (LE/T vs LE vs tobramycin vs vehicle):</li> <li>2.9% vs 11.4% vs 0.0% vs 0.0%</li> </ul>
	double-	with:			LE/T: eye pain (1 subject)
	(US)	LE/T QID $(n = 34)$			LE: eye pain, conjunctivitis, eye discharge, eye inflammation (1 subject each)
		LE 0.5%			No serious ocular AEs
		$\sqrt{n} = 35$			2 1 nonocular AE (LE/T vs LE vs tobramycin vs webicle). 5 9% vs 17 1% vs 17 6% vs 15 2%
		Tobramycin 0.3% OID			Discontinuation due to AEs: 1 subject in the
		(n = 34)			tobramycin group (respiratory distress)
		Vehicle QID			No clinically meaningful changes in VA in either
		(n = 34)			treatment group or between treatment groups

Study	Design	Treatments	Efficacy findings	Safety findings	
	(country)	and duration		IOP	Other
Healthy volunteers	iteers				
Holland	Multicenter,	4 weeks of:	Efficacy not evaluated	Significant †IOP observed at all visits from day	$\geq$ 1 ocular AE (LE/T vs DMT): 14.7% vs 12.0%
et al. [23]	randomized, double- masked trial	LE/T QID (n = 156) DM/T OID		<ul> <li>3 to day 29 with DM/T (P &lt; 0.01); no significant †IOP with LE/T at any visit †IOP significantly greater with DM/T vs LE/T</li> </ul>	LE/T: lacrimation increased, foreign body sensation in eyes, allergic conjunctivitis, corneal erosion (3 subjects each)
	(60)	(n = 150)		at every study visit $\uparrow 1OP (\ge 10 \text{ mm Hg}): LE/T, n = 3 (2.0\%);$	DM/T: lacrimation increased (1 subject), iridocyclitis, iritis (3 subjects each)
				DM/T, $n = 11$ (7.5%); $P = 0.03$	$\uparrow \rm IOP$ reported as an AE for 3 (1.9%) subjects in LE/T group vs 13 (8.7%) in DM/T group $(P<0.01)$
					Sinus headache occurred in 5 subjects in DM/T group $(3.3\%) \text{ vs none in LE/T group } (P=0.03)$
					Reductions in VA of $\geq 2$ lines from baseline observed in 14 (4.6%) eyes in LE/T group vs 23 (7.8%) in DM/T group; significant difference at day 3 only (0.6% vs 3.4%, $P = 0.02$ )
					No clinically significant changes in biomicroscopy or undilated direct ophthalmoscopy results

	Range (µg/ml)	MIC <sub>50</sub> (µg/ml)	MIC <sub>90</sub> (µg/ml)
Acinetobacter spp. $(n = 30)$	$0.06 \ge 64$	0.5	1
Bacillus spp. $(n = 30)$	0.03-4	0.25	2
Corynebacterium and Brevibacterium spp. $(n = 34)$	$\leq 0.008-4$	0.06	2
Cutibacterium (Propionibacterium) spp. $(n = 30)$	$16 \ge 64$	32	32
<i>Enterococcus</i> spp. $(n = 30)$	$2 \ge 64$	16	> 64
Klebsiella spp. $(n = 30)$	0.06-32	0.5	4
<i>Micrococcus</i> and <i>Kocuria</i> spp. $(n = 30)$	1-8	2	4
Moraxella spp. $(n = 30)$	0.06-0.25	0.25	0.25
Neisseria spp. $(n = 30)$	$\leq 0.008-32$	1	8
Rothia spp. $(n = 33)$	$\leq 0.008-32$	4	16
Staphylococcus spp. $(n = 150)$	$0.015 \ge 64$	0.25	8
MSSA (n = 30)	$0.25 \ge 64$	0.25	0.5
MRSA $(n = 30)$	$0.25 \ge 64$	0.5	> 64
MSSE $(n = 30)$	$0.06 \ge 64$	0.12	0.25
MRSE $(n = 30)$	0.06–64	0.12	16
CoNS spp $(n = 30)$	0.015–16	0.06	4
Streptococcus spp. $(n = 30)$	$1 \ge 64$	8	32

Table 2 In vitro potency of tobramycin against bacterial species commonly implicated in blepharitis [29]

CoNS coagulase-negative staphylococci, MRSA methicillin-resistant Staphylococcus aureus, MRSE methicillin-resistant Staphylococcus epidermidis, MSSA methicillin-sensitive Staphylococcus aureus, MSSA methicillin-sensitive Staphylococcus aureus

[13]. For instance, tobramycin has demonstrated high rates of bacterial eradication in patients with bacterial conjunctivitis (94.3–98.5%) [16–19] and blepharoconjunctivitis (bacterial eradication or reduction of potentially pathogenic bacteria in 88.9% of eyes) [20].

This article systematically reviews the published literature on the efficacy and safety of LE/T in the treatment of ocular inflammatory conditions consistent with its labeled indications.

### METHODS

This article reviews previously conducted studies published in the literature and does not contain any new studies performed by any of the authors. A literature search was conducted using PubMed and Embase with no time limitation using the following search terms: "loteprednol" plus "tobramycin." All results were reviewed, and relevant articles were obtained. Bibliographies of identified references and review articles were also searched for additional references of interest. Additionally, abstracts from the following congresses were searched from 2010 to 2021 using the same terms: the Association for Research in Vision and Ophthalmology annual meeting, the American Academy of Ophthalmology annual meeting, and the American Academy of Optometry annual meeting. All articles and abstracts selected for inclusion reported on the use of LE/T for any

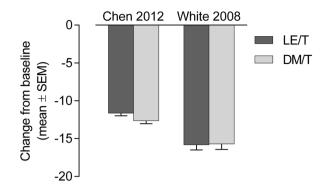

Fig. 1 Mean (SEM) change from baseline in the blepharokeratoconjunctivitis signs and symptoms composite score in two randomized controlled multicenter studies [24, 25]. In both studies, ocular signs included blepharitis (lid hyperemia, lid scaling or crusting, and lid margin hypertrophy), conjunctivitis (conjunctival hyperemia, conjunctival discharge, and conjunctival chemosis), and keratitis (corneal punctate epithelial keratopathy). Ocular symptoms included itchiness, foreign body sensation, blurred vision, light sensitivity, painful or sore eyes, and burning. Each sign and symptom was measured on a 5-point scale from 0 (none) to 4 (severe). In both studies the signs and symptoms composite score could range from 0 to 52. *LE/T* loteprednol etabonate 0.5%/tobramycin 0.3%, *DM/T* dexamethasone 0.1%/tobramycin 0.3%

labeled ophthalmologic conditions or assessment in healthy volunteers.

### RESULTS

The literature search identified ten relevant journal articles, six of which featured clinical trials [21–26], while three featured pooled analyses or metaanalyses of study data [11, 27, 28]. An additional conference abstract was identified featuring a study not found in full manuscript form [29]. Table 1 summarizes the study design and key results from clinical trials of LE/T. Table 2 describes the in vitro potency of tobramycin against bacterial species commonly implicated in blepharitis derived from a recent study of LE/T [29].

# Blepharokeratoconjunctivitis (BKC) in Adults

White et al. [24] conducted a multicenter, randomized, investigator-masked study in the US comparing LE/T (n = 138) with dexamethasone 0.1%/tobramycin 0.3% (DM/T; n = 138) in adults aged 18 and older with BKC. Subjects were instructed to administer the study drug 4 times daily (QID) at approximately 4-h intervals over 14 days. Ocular signs of blepharitis (lid hyperemia, lid scaling or crusting, and lid margin hypertrophy), conjunctivitis (conjunctival hyperemia, conjunctival discharge, and conjunctival chemosis), keratitis (corneal punctate epithelial keratopathy), and symptoms (itchiness, foreign body sensation, blurred vision, light sensitivity, painful and sore eyes, and burning) were assessed or queried by the investigator at baseline and each visit thereafter and scored on a scale from 0 (none) to 4 (severe); the signs and symptoms composite score (sum of all scores) ranged from 0 to 52. Additionally, investigators completed a global assessment by rating overall global changes relative to the previous visit on a scale from 0 (cured) to 3 (worsened). The mean (standard deviation [SD]) signs and symptoms composite score improved from baseline to day 15 in patients treated with LE/T (- 15.2 [7.3]) or DM/T (- 15.6 [7.7]), corresponding to a 78% reduction from baseline in this score for both treatments (Fig. 1); LE/T met the criteria of noninferiority to DM/T with the upper bound of the 90% confidence interval for the difference in change from baseline within the prespecified noninferiority margin of 2.3. Both treatments showed similar changes from baseline to day 3 and day 7, with noninferiority of LE/T to DM/T also demonstrated at these time points. Additionally, there were no statistically significant differences between LE/T and DM/T in the percentage of study eyes considered cured based on investigator global assessment at day 3 (2.2% and 0.7%, respectively), day 7 (20.1% and 16.5%, respectively), or day 15 (43.6% and 40.9%, respectively).

Rates of nonocular adverse events (AEs) and ocular AEs were low in both treatment groups, although five patients in the DM/T group (3.6%) versus only one in the LE/T group (0.7%) experienced an AE of increased IOP. Treatment with DM/T was associated with a small but significantly greater mean (SD) change from baseline in IOP (in mm Hg) compared with LE/T at day 7 (0.6 [2.3] vs - 0.1 [2.2], P = 0.034) and day

15 (1.0 [3.0] vs - 0.1 [2.4], *P* = 0.009). Over the course of the study, twice as many subjects in the DM/T group (14.4%) versus the LE/T group (7.1%) had an increase in IOP of 5–9 mm Hg, and 1 subject in the DM/T group had an IOP elevation of at least 10 mm Hg. Visual acuity (VA) and biomicroscopy findings were unchanged over the course of the study in both treatment groups.

A similarly designed study compared LE/T (n = 180) with DM/T (n = 177) in Chinese adults with BKC [25]. Treatment with LE/T resulted in a statistically significant change from baseline to day 15 in the signs and symptoms composite score (P < 0.001), the primary efficacy endpoint (Fig. 1). As observed in US adults, LE/T and DM/T provided similar reductions from baseline in this score at day 15 (-11.6 [4.6] and -12.4 [4.7], respectively), and LE/T again met the criteria for noninferiority to DM/T with the upper bound of the 90% confidence interval for the difference less than the prespecified margin of 2.5. Results at day 3 and day 7 likewise showed noninferiority of LE/T to DM/T. Ocular AEs occurred in 13.0% of subjects in the LE/T group and 23.2% in the DM/T group, with the most frequent AE in both groups being increased IOP (9.0% versus 20.3%, respectively). Consistent with findings from the US study, the mean change from baseline in IOP (in mm Hg) was significantly greater in the DM/T group compared with the LE/T group at day 3 (1.15 versus 0.61, P = 0.019), day 7 (1.73 versus 0.61, P = 0.001), and day 15 (2.43 versus 1.33, P = 0.004). Overall, twice as many patients in the DM/T group experienced an IOP elevation of > 5 mm Hg compared with the LE/T group (26.0% vs 13.0%; P = 0.002). An increase in IOP  $\geq$  10 mm Hg was experienced by 6 patients (3.4%) in the LE/T group and 13 (7.3%) in the DM/T group (P = 0.096), and 1 subject in the DM/T group had an IOP  $\geq$  30 mm Hg. There were no meaningful findings in biomicroscopy with either treatment, while VA improved to a similar degree from baseline in both treatment groups.

In a pooled analysis of data from these two trials focusing on blepharitis outcomes, LE/T reduced composite blepharitis severity (sum of ratings of lid hyperemia, lid scaling or crusting, and lid margin hypertrophy, each scored on a scale from 0 [none] to 4 [severe]; maximum composite score, 12) from baseline to day 15 and achieved full resolution of blepharitis signs in approximately half of patients after 15 days [27]. Figure 2 shows the mean severity of individual signs and symptoms of blepharitis as well as composite blepharitis severity at each visit. While both treatments demonstrated similar efficacy, LE/T appeared to have an advantage with respect to minimal changes in IOP: increased IOP as an AE was reported for 17/315 subjects (5.4%) in the LE/T group compared with 43/315 subjects (13.7%) in the DM/T group. Overall, 6/315 subjects (1.9%) receiving LE/T and 13/315 (4.1%) DM/T-treated subjects experienced a > 10 mm Hg increase in IOP.

Zhao and colleagues (2021) performed a meta-analysis of published randomized controlled trials of topical steroid and antibiotics for adults with BKC [28]. Of the 43 studies considered, only the 2 summarized above [24, 25] met the authors' inclusion criteria. No significant differences were observed between LE/T and DM/T with respect to mean change from baseline to day 15 in ocular signs and symptoms composite score (95% CI - 0.33 to 1.50; mean difference, 0.58; P = 0.21), blepharit is composite score (95% CI - 0.16 to 0.48; mean difference, 0.16; P = 0.32), conjunctivitis composite score (95% CI - 0.55 to 1.76; mean difference, 0.61; P = 0.30), or keratitis composite score (95% CI, 0.00-0.28; mean difference, 0.14; P = 0.05). Compared with DM/T, LE/T was associated with a lower risk of AEs (8.6% of patients in LE/T group vs 16.5% in DM/T group; risk ratio [RR; 95% CI], 0.52 [0.34, 0.80]; P = 0.003) and a lower risk of elevated IOP by < 10 mm Hg(RR, 0.47 [0.32,0.70]; P = 0.0002). Six patients in the LE/T group and 14 in the DM/T group had elevated IOP > 10 mm Hg(RR, 0.45 [0.18,1.11]; P = 0.08). As expected, results of this metaanalysis were consistent with those of the pooled analysis of these two studies described above [27].

A single-center, randomized, double-masked study compared LE/T and DM/T in 40 patients with at least moderate BKC (total score > 6 out of possible 12 in blepharitis, conjunctivitis,

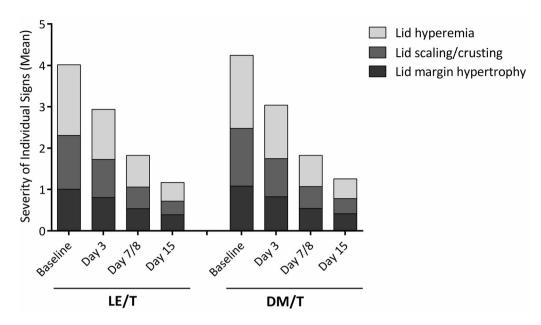

Fig. 2 Mean individual blepharitis sign severity at each study visit. Entirety of stacked bar depicts composite severity [27]. Severity of each sign rated on a 5-point scale of 0 (none) to 4 (severe). *LE/T* loteprednol etabonate 0.5%/tobramycin 0.3%, *DM/T* dexamethasone 0.1%/tobramycin 0.3%. Reproduced from Comstock TL & DeCory HH, Loteprednol etabonate 0.5%/tobramycin 0.3% compared with dexamethasone

ocular discharge, and punctate epithelial keratitis; each graded on a scale from 0 to 3) using twice daily (BID) dosing over 3-5 days of treatment [21]. Results of this study should be interpreted with caution considering the small number of subjects, the reduced dosing frequency relative to the approved regimen for LE/ T, and the short duration of treatment. There were no significant differences between treatment groups in mean pretreatment scores. In contrast to findings from the previous multicenter studies, patients in the DM/T group had significantly lower BKC severity than the LE/T group after 3–5 days of treatment based on blepharitis scores (0.9 versus 1.4, P = 0.017), discharge scores (0.2 versus 0.6, P = 0.025), conjunctivitis scores (0.2 versus 0.6, P = 0.013), and total ocular surface scores (1.8 versus 3.4, P = 0.002). A reduction in corneal punctate epithelial keratopathy was observed in both treatment groups, but the difference between treatments was not statistically significant. No

0.1%/tobramycin 0.3% for the treatment of blepharitis, *Ocul Immunol Inflamm* 2017;25(2):267–274, under the Creative Commons Attribution-NonCommercial-NoDerivatives License which permits non-commercial re-use, distribution, and reproduction in any medium, provided the original work is properly cited and is not altered, transformed, or built upon in any way

AEs were reported in any patients during the study, and there were no significant changes in IOP in either treatment group.

# Blepharitis and Blepharoconjunctivitis in Pediatric Populations

Comstock et al. [26] reported safety findings from two multicenter, randomized, doublemasked studies that evaluated the safety and tolerability of LE/T in children 0–6 years of age. In the first study, 108 subjects with blepharitis were treated with warm compresses BID for 2 weeks in addition to LE/T (n = 72) or vehicle (n = 36); both LE/T and vehicle were administered QID for the first week and BID for the second week. The second study randomized 137 subjects with blepharoconjunctivitis to 14 days of treatment with LE/T (n = 34), LE (n = 35), tobramycin (n = 34), or vehicle (n = 34) administered QID.

In both studies, ocular AEs were infrequent, and none were serious. Additionally, there were no significant differences between LE/T and comparator groups in the frequency of any specific ocular AE. 1 subject receiving LE/T in the first study discontinued treatment because of an AE (moderately severe rash judged possibly related to study drug) compared with no subjects in the vehicle group. In the second study, no subjects in the LE/T, LE, or vehicle group discontinued treatment because of an AE. whereas 1 subject in the tobramycin group discontinued because of an AE of respiratory distress, which was considered unrelated to the study drug. No clinically meaningful changes in VA occurred in either study. IOP was evaluated in the first (blepharitis) study only, and no statistically significant differences in mean IOP were found between LE/T and vehicle on day 1, day 8, or day 15 of treatment; no subject in either treatment group had an IOP increase of  $\geq$ 10 mm Hg. The authors concluded that LE/T treatment was safe and well tolerated in pediatric populations 0 to 6 years of age with blepharitis or blepharoconjunctivitis.

Efficacy findings indicated that treatment with LE/T resulted in similar outcomes as vehicle under the conditions evaluated in these two studies. In the blepharitis study, the majority of patients in either the LE/T or vehicle group showed improvements in signs of blepharitis likely due to the concurrent use of warm compresses. In the blepharoconjunctivitis study, there were no significant differences between treatment groups in mean change from baseline in severity score (sum of eight individual signs) at any of the assessed time points. However, the following individual ocular signs showed significant improvements in the LE/T group vs the comparator groups: at day 3, lid erythema vs vehicle or tobramycin and bulbar conjunctival injection vs tobramycin; at day 7, lid erythema vs vehicle; and at day 15, meibomian plugging vs LE,  $(P \le 0.0493)$ . The small study populations employed in these studies likely contributed to the lack of clear differentiation between the treatment groups.

# Safety and Tolerability in Healthy Volunteers

Holland et al. [23] investigated the effects of LE/ T (n = 156) or DM/T (n = 150), instilled in both eyes QID for 28 days, on IOP and other safety parameters in healthy volunteers in a Phase 4, multicenter, randomized, double-masked study. Ocular AEs were reported in 14.7% of subjects in the LE/T group and 12.0% of those in the DM/T group; other than increased IOP (LE/T, 1.9%; DM/T, 8.7%; P = 0.009), ocular AEs were similar between treatment groups. Statistically significant elevations in IOP over the course of treatment occurred in the DM/T group but not the LE/T group. At all postbaseline study visits, significantly greater mean changes in IOP were observed in the DM/T group versus the LE/T group (day 3 [0.78 vs 0.08 mm Hg], day 8 [1.09 vs 0.08 mm Hg], day 15 [1.48 vs 0.15 mm Hg], day 22 [1.71 vs - 0.01 mm Hg], and day 29 [1.45 vs 0.35 mm Hg]; P < 0.002). Furthermore, a significantly lower proportion of subjects in the LE/T group experienced an IOP increase  $\geq$ 10 mm Hg compared with the DM/T group (3 subjects [2.0%] versus 11 subjects [7.5%]; P = 0.028). Only transient minimal changes in VA were observed, and there were no clinically significant changes in biomicroscopy or undilated direct ophthalmoscopy results in either treatment group.

The ocular comfort and tolerability of LE/T and DM/T in the Phase 4 safety study were reported separately by Bartlett [22] in a companion article. Baseline assessments were completed 5 min after instillation of artificial tears (AT) on day 1, prior to administration of any study drug. For each treatment, mean differences between baseline and the final week of diary assessments were determined for each of seven comfort/tolerability parameters (pain, stinging/burning, irritation, itchiness, foreignbody sensation, dryness, and light sensitivity), with each parameter rated on a scale from 0 (extremely uncomfortable) to 100 (extremely comfortable). The tolerability of LE/T was noninferior to that of DM/T, based on the 97.5% lower confidence bounds for differences between treatments being within - 10 for all seven parameters. Within-treatment analyses of changes from baseline to the final week of diary assessments favored LE/T over AT for pain and favored DM/T over AT for light sensitivity (both P < 0.01). Small but statistically significant advantages in comfort/tolerability were observed for LE/T over DM/T at individual study visits. Combined with IOP results, these findings suggest safety and tolerability advantages of LE/T over DM/T.

#### Effect on IOP: A Pooled Analysis

Sheppard et al. [11] conducted a pooled analysis of the incidence of IOP elevations with various formulations of LE reported in randomized comparative trials in adults that included, among other comparisons, subjects treated with LE/T (n = 491) versus DM/T (n = 485). In that analysis, subjects treated with LE/T had a low (1.8%) risk of clinically significant IOP elevation ( $\geq 10 \text{ mm Hg}$ ) that was almost three times less than that of subjects receiving DM/T (5.2%; Fig. 3).

#### **Antimicrobial Efficacy**

While the antibacterial activity of tobramycin has previously been reported to be the same whether used alone or in combination with prednisolone acetate or prednisolone phosphate in an animal model of keratitis induced by *Pseudomonas aeruginosa* [30], there are no studies to date specifically evaluating the antiinfective efficacy of tobramycin in combination with LE other than an in vitro study submitted as part of the LE 0.5%/T 0.3% (Zylet<sup>®</sup>) NDA filing package demonstrating equivalent antibacterial activity between tobramycin alone and LE/T against the 20 bacterial pathogens listed in the package insert of tobramycin ophthalmic solution (Staphylococci, including Staphylococcus aureus and S. epidermidis [coagulase-positive and coagulase-negative], including penicillinresistant strains; Streptococci, including some of the Group A-beta-hemolytic species, some nonhemolytic species, and some Streptococcus pneumoniae, P. aeruginosa, Escherichia coli, Klebsiella pneumoniae, Enterobacter aerogenes, Proteus mirabilis, Morganella morganii, most

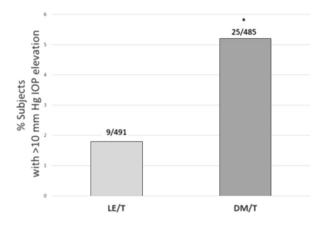

Fig. 3 Cumulative rates of clinically significant IOP elevation (> 10 mm Hg) in head-to-head studies [11]. DM/T dexamethasone 0.1%/tobramycin 0.3% suspension, IOP intraocular pressure, LE/T loteprednol etabonate 0.5%/tobramycin 0.3% suspension. \*P < 0.01 Adapted from Sheppard JD, Comstock TL, & Cavet ME, Impact of the topical ophthalmic corticosteroid loteprednol etabonate on intraocular pressure, Adv Ther 2016;33(4):532-552, under the Creative Commons Attri-4.0 bution International License, (https:// creativecommons.org/licenses/by/4.0), which permits use, duplication, adaptation, distribution, and reproduction in any medium or format

*Proteus vulgaris* strains, *Haemophilus influenzae* and *H. aegyptius*, *Moraxella lacunata*, *Acinetobacter calcoaceticus*, and some *Neisseria* species).

Deom et al. [29] recently evaluated the in vitro antibacterial activity of tobramycin against bacterial species most commonly implicated in blepharitis in their assessment of LE/T for the infectious aspect of this condition. Tobramycin was tested against 487 unique isolates from 14 genera (67 species) cultured from known infections and was found to have low minimum inhibitory concentrations (MICs) against most isolates, including staphylococci and most methicillin-resistance strains thereof. The MIC range, MIC<sub>50</sub> (MICs for 50% of isolates), and MIC<sub>90</sub> (MIC for 90% of isolates) for tobramycin are shown in Table 2. The  $MIC_{50}$ / MIC<sub>90</sub> against the subset of methicillin-sensitive and methicillin-resistant staphylococci were, respectively, 0.25/0.5 and 0.5/> 64 for S. aureus and 0.12/0.25 and 0.12/16 for *S. epidermidis*. These MICs are well below expected tear concentrations of tobramycin following instillation

of a topical drop containing 0.3% tobramycin and led the authors to conclude that combination LE 0.5%/tobramycin 0.3% is a suitable treatment option for blepharitis, including that caused by staphylococcal infection.

# DISCUSSION

Ocular corticosteroids are one of the most potent and effective classes of medication for treatment of ocular inflammation induced by conditions such as conjunctivitis, keratitis, anterior uveitis, and surgical trauma [31, 32]. These agents prevent functional changes and deterioration of vision by suppressing inflammatory mediators and thereby blocking inflammation at many levels [33]. Topical ophthalmic antibiotics are used to protect against potential infection after surgery as well as to treat existing infections by eradicating susceptible organisms [1]. Treatment with a combination corticosteroid and antibiotic is indicated for several ocular inflammatory conditions that may have a risk of superficial bacterial infection. LE/T was introduced in 2004 and remains the only combination ophthalmic formulation of a C-20 ester corticosteroid and an antibiotic. The retrometabolic drug design of LE has resulted in a potent ocular corticosteroid with an excellent safety profile, including a low risk of increased IOP [9-11]. Tobramycin is a broad-spectrum antibiotic [13, 14] that is safe and well tolerated [15]. As described in this review, LE/T has been evaluated extensively in patients with BKC, a chronic inflammatory disorder that encompasses a broad range of clinical manifestations from chronic inflammation of the eyelid margin, to conjunctival congestion and/or follicles, punctate epithelial erosions, corneal infiltrates, and corneal ulcers, to neovascularization and scarring, all of which are associated with bacterial infection/proliferation [24–26]. Given the documented utility of LE/T for this broad inflammatory disorder, it follows that LE/T may be an appropriate treatment for other ocular surface inflammatory conditions that carry a risk of infection, such as contact lens-induced red eye (CLARE) and nonspecific conjunvitivitides [2, 34].

Two large randomized studies demonstrated comparable anti-inflammatory effects of LE/T and DM/T instilled QID in adults with BKC [24, 25]. In addition, a pooled analysis of blepharitis data from these two studies showed similar efficacy of LE/T and DM/T, both given QID, for reducing signs of blepharitis [27], while a recent meta-analysis of all data from these two studies confirmed no differences in improvements in BKC signs and symptoms composite score or in individual blepharitis, keratitis, and conjunctivitis scores between treatments, but fewer IOP elevations with LE/T [28]. Findings from a small single-center study did not replicate the outcomes of these multicenter trials but utilized a reduced dosing regimen inconsistent with the FDA approved dosing recommendations [21].

Studies in healthy adults [22, 23], adults with various ocular conditions [24, 25], and children with blepharitis or blepharoconjunctivitis [26] support the good tolerability and safety of LE/T and suggest that LE/T may be associated with a lower risk of clinically significant increases in IOP compared with DM/T (Fig. 3) [11]. In agreement, in a recent systematic review of randomized controlled trials, dexamethasone 0.05% to 0.1% and LE 0.2% to 0.5% were associated with IOP elevations > 10 mm Hg in 2.3%and 0.9% of patients, respectively, when a medium course of corticosteroids (< 112 applications) was used and in 7.3% and 2.7% of patients, respectively, when patients received extended treatment (> 112 applications) [35]. Similarly, animal studies directly comparing LE with dexamethasone have shown smaller increases in IOP and lower risk of elevated IOP with LE compared to dexamethasone [36, 37]. As well, these data are consistent with multiple studies which reported a low propensity of various LE formulations to cause increases in IOP [10, 11, 38].

Interestingly, while both multicenter, randomized, investigator-masked studies conducted in the US and in China reported lower rates of IOP elevations with LE/T than with DM/T in patients with BKC, rates of clinically significant IOP elevations were relatively higher in the Chinese study population [24, 25]. This finding is consistent with literature suggesting that Asian populations/those with longer axial length may be more susceptible to IOP spikes [39, 40]. Differences in IOP changes between the two studies may also be attributable to differences in study population ages, as younger age has been identified as a potential risk factor for steroid-induced IOP elevation [39, 41, 42], and patients in the study conducted in China were at least 10 years younger than those in the US study.

None of the clinical studies evaluating LE/T reported cataract formation as an adverse effect. Although the short duration of these studies would reduce the risk of steroid-induced cataract development, it is noted that LE (or LE/T) is less likely to induce cataract formation because it lacks a ketone moiety at carbon-20 of the steroid molecule required to form Schiff base intermediates with lens proteins, one of the known pathways in cataractogenesis [12]. Accordingly, there have been very few reports of cataracts/cataract formation with other LE formulations or LE/T based on a review of the Bausch + Lomb adverse event database through September 2020 conducted by Cavet et al. [43] or reported in the FDA Adverse Event Reporting System (FAERS) Public Dashboard since these drugs were approved for marketing in the US [44].

Finally, an increasing number of studies in recent years have demonstrated associations between ocular surface inflammatory conditions/diseases and alterations in normal ocular flora and how such alterations may also lead to infection with opportunistic bacteria. For instance, the ocular microbiota of contact lens wearers has a greater amount of Methylobacterium spp., Acinetobacter spp., and Pseudomonas spp. and is less abundant in Haemophilus spp., coagulase-negative staphylococci, Streptococcus spp., and Corynebacterium spp. compared with healthy eves [45], underscoring contact lens wear as a risk factor for keratitis due to Pseudomonas. A study comparing the ocular surface microbiome in vernal keratoconjunctivitis (VKC) patients with that from healthy subjects showed similar microbial diversity in both groups; however, the bacterial load was higher in VKC patients [46]. Lee et al. [47] observed an increase in the amount of S. aureus, Corynebacterium spp., and certain environmental spp. and a decrease in Propionibacterium spp. in eyes of patients with blepharitis compared to eyes of healthy controls, while Groden et al. [48] reported that while Propionibacterium, Corynebacterium, Staphylococcus, and Acinetobacter species were most commonly isolated from lids of both blepharitis and non-blepharitis patients, commensal skin bacteria (S. epidermidis and Propionibacterium spp.) were found in greater quantities in blepharitis patients. Results from the antibacterial potency study conducted by Deom et al. [29] to assess the potential efficacy of LE/T for blepharitis suggest tobramycin may be ideally suited for this ocular surface inflammatory condition given its broad-spectrum pathogen coverage as well as its in vitro activity against those species potentially at higher than normal bacterial counts in blepharitis. Thus, inclusion of tobramycin in the LE/T formulation is expected not only to address certain opportunistic infecting bacterial pathogens but also to help the eye reestablish its normal, healthy proportions of microbiota. The retained in vitro potency of tobramycin against methicillin-resistant staphylococcal isolates may be beneficial in patients with ocular surface inflammatory conditions at risk of infection with drug-resistant staphylococci such as elderly patients [49].

# CONCLUSION

The results of this systematic literature review demonstrate the utility of LE/T in the treatment of the various clinical manifestations of BKC, a broad inflammatory disorder with an associated risk of bacterial infection. Compared with DM/T, LE/T demonstrates similar efficacy across a range of signs and symptoms within this disorder with a lower propensity for elevated IOP. The in vitro antimicrobial data for tobramycin together with previous published clinical studies support the use of combination LE/T in the treatment of blepharitis, including in staphylococcal blepharitis. Given the in vitro antimicrobial efficacy of tobramycin and the demonstrated utility of LE/T in BKC, use of LE/T in other ocular inflammatory conditions with a risk of bacterial infection, such as CLARE or non-specific conjunctivitis, is warranted.

### ACKNOWLEDGEMENTS

*Funding.* Medical writing assistance and the journal's Rapid Service fees were funded by Bausch + Lomb (a division of Bausch Health US, LLC).

*Medical Writing and Editorial Assistance.* Medical writing and editorial assistance (including literature search) was provided by Churchill Communications (Maplewood, NJ).

*Authorship.* Both authors meet the International Committee of Medical Journal Editors (ICMJE) criteria for authorship for this article, take responsibility for the integrity of the work as a whole, and have given their approval for this version to be published.

*Authorship Contributions.* Francis S. Mah and Paul M. Karpecki both contributed to the concept of this review, directed the literature search, oversaw the drafting of the manuscript, and critically revised each version thereof.

**Disclosures.** Francis S. Mah has served as a consultant for Allergan/AbbVie, Eyevance/Santen, Kala Pharmaceuticals Inc., Novartis, Ocular Science, and Sun Pharmaceutical Industries Ltd. Paul M. Karpecki has served as a paid consultant for Akorn Pharmaceuticals, Alcon, Allergan/AbbVie, Azura Pharmaceuticals, Bausch + Lomb, BlephEx, Bruder Healthcare Company, Eyevance/Santen, Imprimis, Kala Pharmaceuticals, Novartis, OASIS Medical, OcuMedic, Tarsus, and TearClear Corp.

*Compliance with Ethics Guidelines.* This article is based on previously conducted studies and does not contain any new studies with human participants or animals performed by any of the authors.

**Data** Availability. Data sharing is not applicable to this article as no datasets were generated or analyzed during the current study.

Open Access. This article is licensed under a Creative Commons Attribution-Non-Commercial 4.0 International License, which permits any non-commercial use, sharing, adaptation, distribution and reproduction in any medium or format, as long as you give appropriate credit to the original author(s) and the source, provide a link to the Creative Commons licence, and indicate if changes were made. The images or other third party material in this article are included in the article's Creative Commons licence, unless indicated otherwise in a credit line to the material. If material is not included in the article's Creative Commons licence and your intended use is not permitted by statutory regulation or exceeds the permitted use, you will need to obtain permission directly from the copyright holder. To view licence, copy of this visit http:// а creativecommons.org/licenses/by-nc/4.0/.

# REFERENCES

- 1. Comstock TL, Holland EJ. Loteprednol and tobramycin in combination: a review of their impact on current treatment regimens. Expert Opin Pharmacother. 2010;11(5):843–52.
- 2. Sweeney DF, Jalbert I, Covey M, et al. Clinical characterization of corneal infiltrative events observed with soft contact lens wear. Cornea. 2003;22(5):435–42.
- 3. Lim CHL, Stapleton F, Mehta JS. Review of contact lens-related complications. Eye Contact Lens. 2018;44(Suppl 2):S1–10.
- 4. Tavakoli A, Flanagan JL. The case for a more holistic approach to dry eye disease: is it time to move beyond antibiotics? Antibiotics (Basel). 2019;8(3): 88.
- 5. Holland EJ, Fingeret M, Mah FS. Use of topical steroids in conjunctivitis: a review of the evidence. Cornea. 2019;38(8):1062–7.
- 6. Barnebey HS, Robin AL. Adherence to fixed-combination versus unfixed Travoprost 0.004%/Timolol

05% for glaucoma or ocular hypertension: a randomized trial. Am J Ophthalmol. 2017;176:61–9.

- Matossian C. Noncompliance with prescribed eyedrop regimens among patients undergoing cataract surgery—prevalence, consequences, and solutions. Touch Ophthalmol. 2020;13(1):18–22.
- 8. Zylet [package insert]. Tampa, FL: Bausch & Lomb Incorporated; 2019.
- Comstock TL, DeCory HH. Advances in corticosteroid therapy for ocular inflammation: loteprednol etabonate. Int J Inflam. 2012;2012:789623. https:// doi.org/10.1155/2012/789623.
- 10. Comstock TL, Sheppard JD. Loteprednol etabonate for inflammatory conditions of the anterior segment of the eye: twenty years of clinical experience with a retrometabolically designed corticosteroid. Expert Opin Pharmacother. 2018;19(4):337–53.
- 11. Sheppard JD, Comstock TL, Cavet ME. Impact of the topical ophthalmic corticosteroid loteprednol etabonate on intraocular pressure. Adv Ther. 2016;33(4):532–52.
- 12. Manabe S, Bucala R, Cerami A. Nonenzymatic addition of glucocorticoids to lens proteins in steroid-induced cataracts. J Clin Invest. 1984;74(5): 1803–10.
- 13. Wilhelmus KR, Gilbert ML, Osato MS. Tobramycin in ophthalmology. Surv Ophthalmol. 1987;32(2): 111–22.
- 14. Robert PY, Adenis JP. Comparative review of topical ophthalmic antibacterial preparations. Drugs. 2001;61(2):175–85.
- 15. Cagle G, Davis S, Rosenthal A, Smith J. Topical tobramycin and gentamicin sulfate in the treatment of ocular infections: multicenter study. Curr Eye Res. 1981–1982;1(9):523–34.
- Kernt K, Martinez MA, Bertin D, International Tobrex2x Group (Eu), et al. A clinical comparison of two formulations of tobramycin 0.3% eyedrops in the treatment of acute bacterial conjunctivitis. Eur J Ophthalmol. 2005;15(5):541–9.
- 17. Abelson M, Protzko E, Shapiro A, Garces-Soldana A, Bowman L. A randomized trial assessing the clinical efficacy and microbial eradication of 1% azithromycin ophthalmic solution vs tobramycin in adult and pediatric subjects with bacterial conjunctivitis. Clin Ophthalmol. 2007;1(2):177–82.
- Cochereau I, Meddeb-Ouertani A, Khairallah M, et al. 3-day treatment with azithromycin 1.5% eye drops versus 7-day treatment with tobramycin 0.3% for purulent bacterial conjunctivitis: multicentre,

randomised and controlled trial in adults and children. Br J Ophthalmol. 2007;91(4):465–9.

- 19. Protzko E, Bowman L, Abelson M, Shapiro A, Aza-Site Clinical Study Group. Phase 3 safety comparisons for 1.0% azithromycin in polymeric mucoadhesive eye drops versus 0.3% tobramycin eye drops for bacterial conjunctivitis. Invest Ophthalmol Vis Sci. 2007;48(8):3425–9.
- 20. Bloom PA, Leeming JP, Power W, Laidlaw DA, Collum LM, Easty DL. Topical ciprofloxacin in the treatment of blepharitis and blepharoconjunctivitis. Eur J Ophthalmol. 1994;4(1):6–12.
- 21. Rhee SS, Mah FS. Comparison of tobramycin 0.3%/ dexamethasone 0.1% and tobramycin 03%/ loteprednol 0.5% in the management of blepharokeratoconjunctivitis. Adv Ther. 2007;24(1):60–7.
- 22. Bartlett JD, Holland EJ, Usner DW, Paterno MR, Comstock TL. Tolerability of loteprednol/tobramycin versus dexamethasone/tobramycin in healthy volunteers: results of a 4-week, randomized, double-masked, parallel-group study. Curr Med Res Opin. 2008;24(8):2219–27.
- 23. Holland EJ, Bartlett JD, Paterno MR, Usner DW, Comstock TL. Effects of loteprednol/tobramycin vs dexamethasone/tobramycin on intraocular pressure in healthy volunteers. Cornea. 2008;27(1): 50–5.
- 24. White EM, Macy JI, Bateman KM, Comstock TL. Comparison of the safety and efficacy of loteprednol 0.5%/tobramycin 0.3% with dexamethasone 0. 1%/tobramycin 0.3% in the treatment of blepharokeratoconjunctivitis. Curr Med Res Opin. 2008;24(1):287–96.
- 25. Chen M, Gong L, Sun X, et al. A multicenter, randomized, parallel-group, clinical trial comparing the safety and efficacy of loteprednol etabonate 0. 5%/tobramycin 0.3% with dexamethasone 0. 1%/tobramycin 0.3% in the treatment of Chinese patients with blepharokeratoconjunctivitis. Curr Med Res Opin. 2012;28(3):385–94.
- 26. Comstock TL, Paterno MR, Bateman KM, DeCory HH, Gearinger M. Safety and tolerability of loteprednol etabonate 0.5% and tobramycin 0.3% ophthalmic suspension in pediatric subjects. Pediatr Drugs. 2012;14(2):119–30.
- 27. Comstock TL, DeCory HH. Loteprednol etabonate 0.5%/tobramycin 0.3% compared with dexamethasone 0.1%/tobramycin 0.3% for the treatment of blepharitis. Ocul Immunol Inflamm. 2017;25(2): 267–74.
- 28. Zhao L, Sun YJ, Pan ZQ. Topical steroids and antibiotics for adult blepharokeratoconjunctivitis

(BKC): A meta-analysis of randomized clinical trials. J Ophthalmol. 2021;2021:3467620.

- 29. Deom JE, Cavet ME, Sanfilippo CM, DeCory HH. In vitro potency of tobramycin against common bacterial pathogens implicated in blepharitis. Invest Ophthalmol Vis Sci. 2021;62(8):414.
- Engel LS, Callegan MC, Hobden JA, Reidy JJ, Hill JM, O'Callaghan RJ. Effectiveness of specific antibiotic/steroid combinations for therapy of experimental Pseudomonas aeruginosa keratitis. Curr Eye Res. 1995;14(3):229–34.
- Pleyer U, Sherif Z. Corticosteroids in ophthalmology. Ernst Schering Res Found Workshop. 2002;40: 65–81.
- McGhee CN, Dean S, Danesh-Meyer H. Locally administered ocular corticosteroids: benefits and risks. Drug Saf. 2002;25(1):33–55.
- 33. Pavesio CE, Decory HH. Treatment of ocular inflammatory conditions with loteprednol etabonate. Br J Ophthalmol. 2008;92(4):455–9.
- 34. Stapleton F, Keay L, Jalbert I, Cole N. The epidemiology of contact lens related infiltrates. Optom Vis Sci. 2007;84(4):257–72.
- Musleh MG, Bokre D, Dahlmann-Noor AH. Risk of intraocular pressure elevation after topical steroids in children and adults: a systematic review. Eur J Ophthalmol. 2020;30(5):856–66.
- Bodor N, Wu WM. A comparison of intraocular pressure elevating activity of loteprednol etabonate and dexamethasone in rabbits. Curr Eye Res. 1992;11(6):525–30.
- Bhattacherjee P, Paterson CA, Spellman JM, Graff G, Yanni JM. Pharmacological validation of a feline model of steroid-induced ocular hypertension. Arch Ophthalmol. 1999;117(3):361–4.
- 38. Pleyer U, Ursell PG, Rama P. Intraocular pressure effects of common topical steroids for post-cataract inflammation: are they all the same? Ophthalmol Ther. 2013;2(2):55–72.
- Chang DF, Tan JJ, Tripodis Y. Risk factors for steroid response among cataract patients. J Cataract Refract Surg. 2011;37:675–81.

- 40. Sharma A, Kuppermann BD, Bandello F, et al. Intraocular pressure (IOP) after intravitreal dexamethasone implant (Ozurdex) amongst different geographic populations-GEODEX-IOP study. Eye (Lond). 2020;34(6):1063–8.
- Roberti G, Oddone F, Agnifili L, et al. Steroid-induced glaucoma: Epidemiology, pathophysiology, and clinical management. Surv Ophthalmol. 2020;65(4):458–72.
- 42. Shukla D, Vidhya N, Prasad NM, Mahalakshmi R, Kolluru C, Krishnadas R. Evaluation of patient age as a risk factor for intraocular pressure elevation after intravitreal triamcinolone. Am J Ophthalmol. 2007;144:453–4.
- 43. Cavet ME, Sanfilippo CM, DeCory HH. Assessment of ophthalmic steroid class adverse event reports for loteprednol etabonate. Invest Ophthalmol Vis Sci. 2021;62(8):720.
- 44. Cavet ME, Sanfilippo CM, DeCory HH. Assessment of ophthalmic steroid class adverse event reports for loteprednol etabonate. Invest Ophthalmol Vis Sci. 2021;62(8):720. https://iovs.arvojournals.org/ article.aspx?articleid=2774447
- 45. Shin H, Price K, Albert L, Dodick J, Park L, Dominguez-Bello MG. Changes in the eye microbiota associated with contact lens wearing. mBio. 2016;7(2):e00198.
- 46. Vishwakarma P, Mitra S, Beuria T, Barik MR, Sahu SK. Comparative profile of ocular surface microbiome in vernal keratoconjunctivitis patients and healthy subjects. Graefes Arch Clin Exp Ophthalmol. 2021;259(7):1925–33.
- 47. Lee SH, Oh DH, Jung JY, Kim JC, Jeon CO. Comparative ocular microbial communities in humans with and without blepharitis. Invest Ophthalmol Vis Sci. 2012;53(9):5585–93.
- 48. Groden LR, Murphy B, Rodnite J, Genvert GI. Lid flora in blepharitis. Cornea. 1991;10:50–3.
- 49. Asbell PA, Sanfilippo CM, Sahm DF, DeCory HH. Trends in antibiotic resistance among ocular microorganisms in the United States from 2009 to 2018. JAMA Ophthalmol. 2020;138(5):439–50.