

## Regular, narrow QRS, long RP tachycardia – what is the mechanism?

S. Tzeis<sup>1</sup> · S. Pastromas<sup>1</sup> · A. Sikiotis<sup>1</sup> · G. Andrikopoulos<sup>1</sup>

Published online: 16 September 2016  
© The Author(s) 2016. This article is available at SpringerLink with Open Access.

### Answer

The differential diagnosis of a regular, narrow QRS, long-RP tachycardia includes atypical atrioventricular nodal reentry tachycardia (AVNRT), atrial tachycardia and atrioventricular reentry tachycardia (AVRT) via a slowly conducting accessory pathway usually presenting decremental conduction properties.

Ventricular overdrive pacing is the proposed initial diagnostic manoeuvre. During ventricular overdrive pacing the following criteria are assessed: (A) post-pacing response (V-A-V versus V-A-A-V) and (B) post-pacing interval (PPI) minus tachycardia cycle length (TCL). A V-A-A-V response strongly suggests atrial tachycardia, while a V-A-V response is encountered in both AVRT and AVNRT [1]. The PPI-TCL differentiates an atypical AVNRT from an AVRT with a discriminant value of 115 msec (>115 msec suggests atypical AVNRT, while <115 msec an AVRT) [2].

In our case, ventricular overdrive pacing resulted in consistent retrograde atrial capture, V-A-V post-pacing response, with a PPI-TCL of 64 msec which led to the diagnosis of an AVRT (Fig. 1). During mapping, the earliest retrograde atrial activation was identified in a coronary sinus branch, suggestive of a coronary sinus-ventricular accessory pathway (Fig. 2) [3]. Ablation in the area of retrograde atrial prematurity with an irrigating catheter (20 W) resulted in tachycardia termination. Successful ablation was validated by post-ablation para-Hisian pacing, which showed a nodal response and adenosine administration during ventricular pacing.

The diagnosis of an AVRT using a slowly conducting accessory pathway should be taken into consideration in the differential diagnosis of a regular, narrow QRS, long-RP tachycardia even among patients with a first presentation within middle adulthood and an episodic occurrence on Holter recording, suggestive of an atrial tachycardia.

---

✉ S. Tzeis  
stzeis@otenet.gr

<sup>1</sup> Pacing and Electrophysiology Department, Henry Dunant Hospital Center, Athens, Greece





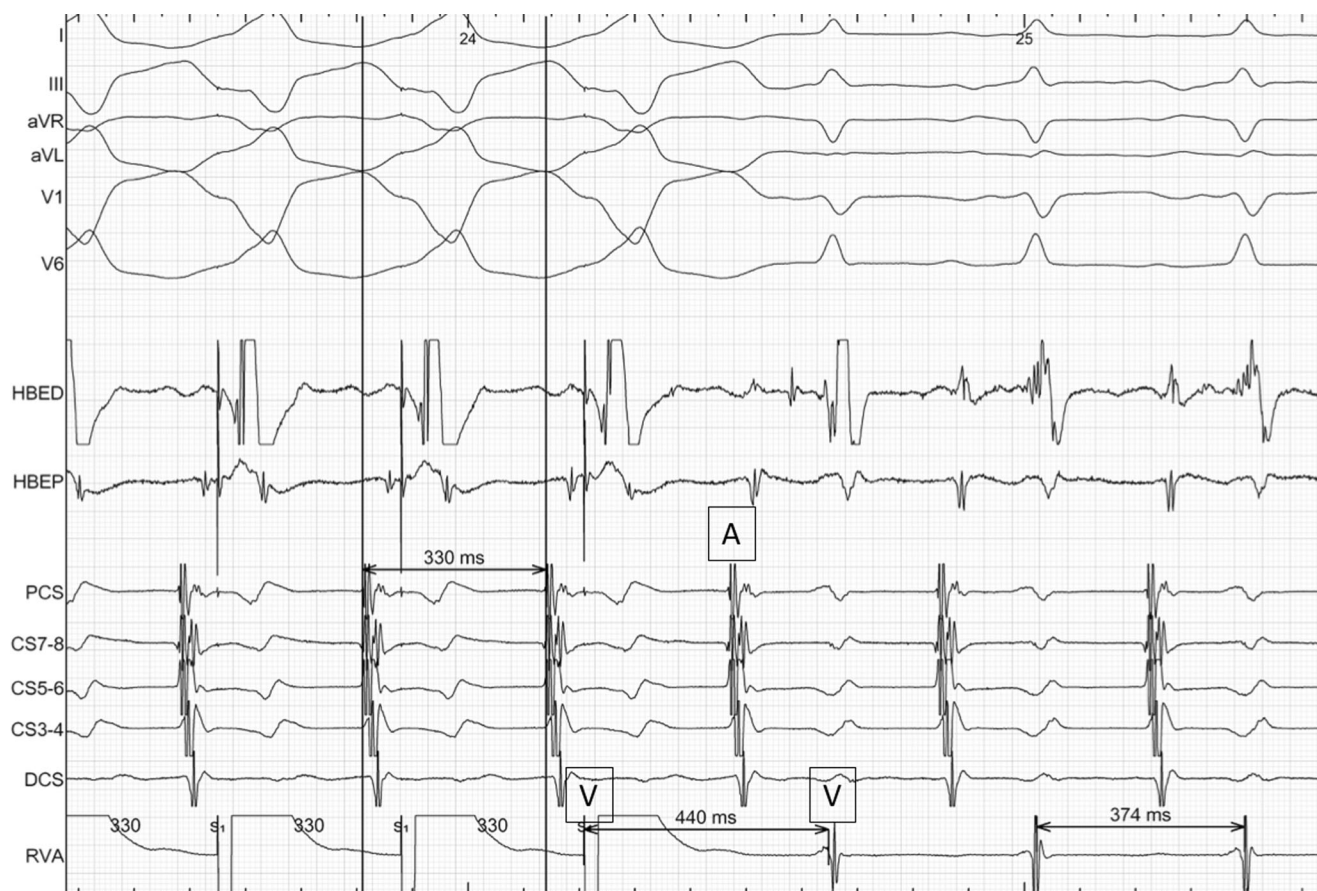

**Fig. 1** Ventricular overdrive pacing from the RV apex with retrograde atrial capture during the regular, long-RP, narrow QRS tachycardia (cycle length 370 ms). The post-pacing response demonstrated a V-A-V pattern with a PPI-TCL <115 msec which leads to the diagnosis of an atrioventricular reentry tachycardia using a slowly conducting accessory pathway. From top to bottom surface ECG leads (I, III, aVR, aVL, V1 and V6) and electrograms recorded from the distal and proximal bipole of a catheter located at the His (HBED: distal bipole, HBEP: proximal bipole) and a decapolar catheter placed in the coronary sinus (PCS: proximal coronary sinus, DCS: distal coronary sinus)



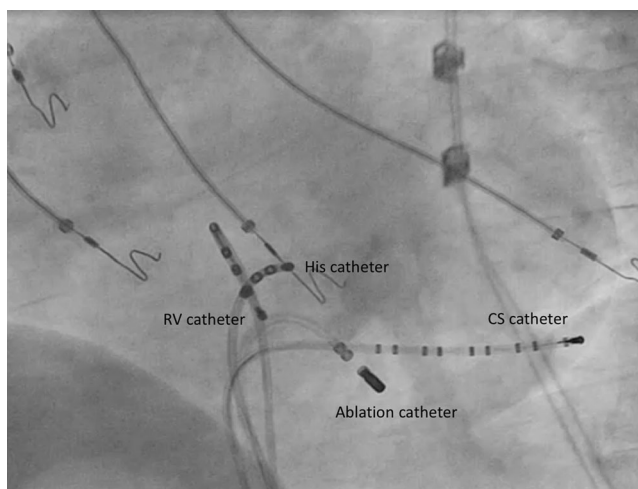

**Fig. 2** Fluoroscopic image of the site of successful ablation of the accessory pathway as shown in a left anterior oblique projection. The course of the trunk of the coronary sinus is demarcated by the decapolar catheter while the ablation catheter is located in a posterior branch of the coronary sinus

**Open Access** This article is distributed under the terms of the Creative Commons Attribution 4.0 International License (<http://creativecommons.org/licenses/by/4.0/>), which permits unrestricted use, distribution, and reproduction in any medium, provided you give appropriate credit to the original author(s) and the source, provide a link to the Creative Commons license, and indicate if changes were made.

## References

1. Veenhuyzen GD, Quinn FR, Wilton SB, et al. Diagnostic pacing maneuvers for supraventricular tachycardia: part 1. *Pacing Clin Electrophysiol.* 2011;34:767–82.
2. Michaud GF, Tada H, Chough S, et al. Differentiation of atypical atrioventricular node re-entrant tachycardia from orthodromic reciprocating tachycardia using a septal accessory pathway by the response to ventricular pacing. *J Am Coll Cardiol.* 2001;38:1163–7.
3. Sun Y, Arruda M, Otomo K, et al. Coronary sinus-ventricular accessory connections producing posteroseptal and left posterior accessory pathways: incidence and electrophysiological identification. *Circulation.* 2002;106:1362–7.

Advertisement placed here.



Bohn  
Stafleu  
van Loghum

---

Springer Media

Houten 2017