

The mystery of the fourth beat

F. van den Brink · I. Frenaij · R. van Tooren

Published online: 4 January 2016

© The Author(s) 2015. This article is published with open access at Springerlink.com

A previously fit and well 37-year-old woman collapsed on her doorstep. Her next door neighbour started cardiopulmonary resuscitation (CPR). A police car arrived at the scene as first responder. An automated external defibrillator was connected and administered two shocks in between which CPR was continued by the police officers. When the ambulance arrived she had a return of spontaneous circulation. Due to massive aspiration she was not intubated. Upon arrival

at the Accident and Emergencies Department, we saw this ECG (Fig. 1). After stabilising the patient and intubating her, the ECG normalised almost completely.

What do you see?

Answer

You will find the answer elsewhere in this issue.

Conflict of interests No conflict of interest reported.

Open Access This article is distributed under the terms of the Creative Commons Attribution License which permits any use, distribution, and reproduction in any medium, provided the original author(s) and the source are credited.

F. van den Brink (✉) · I. Frenaij · R. van Tooren
St Antonius Hospital,
Koekoekslaan 1,
3435 CM Nieuwegein, The Netherlands
e-mail: f.van.den.brink@antoniusziekenhuis.nl

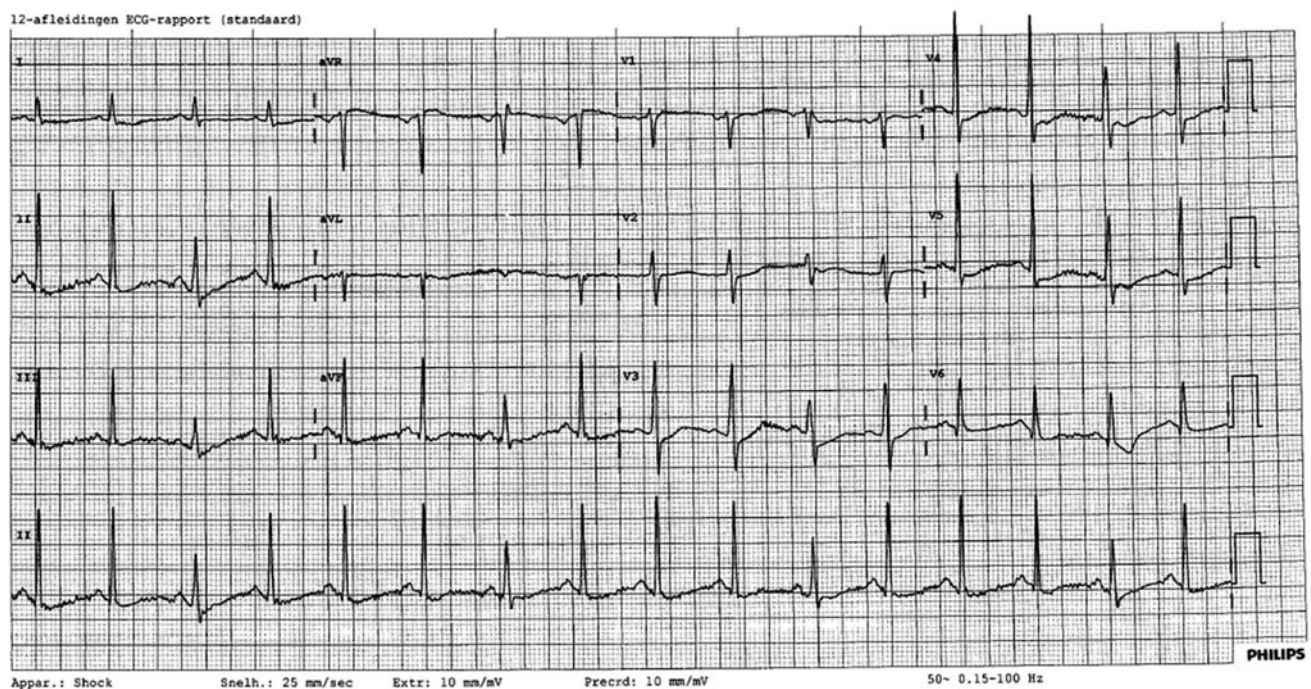

Fig. 1 ECG upon admission

Advertisement placed here.



Houten 2015

Advertisement placed here.



Houten 2015