



# Myocarditis mimicking acute myocardial infarction

J. van Nierop · A. Limburg · C.E.E. van Ofwegen-Hanekamp

Published online: 16 July 2015

© The Author(s) 2015. This article is published with open access at Springerlink.com

We present a 29-year-old male with fever, acute onset of severe chest pain and short-lasting localised ST elevations on the electrocardiogram (Fig. 1), characteristic for acute myocardial infarction. On echocardiography regional wall motion abnormalities were observed in concordance with the electrocardiogram ST vector. Acute coronary angiography showed normal coronaries. Creatinine kinase-MB and high-sensitive troponin levels were 78 and 1.37 U/l at maximum with a characteristic rise and fall suggesting infarction. We hypothesised coronary artery spasm.

Cardiac magnetic resonance (CMR) changed the diagnosis of infarction into myocarditis of the midwall. In retrospect, several clinical features, including leukocytosis and elevated C-reactive protein, could have led to the diagnosis of myocarditis. Lifelong treatment with cardiac medication was prevented. Endomyocardial biopsy is the gold standard for diagnosing myocarditis; however due to its invasive approach it is not common practice [1]. CMR is an accepted diagnostic tool. Image analysis is limited by great clinical variance ranging from chest pain to fulminant heart failure [2, 3]. Using T1 and T2 sequences and late gadolinium enhancement, one can differentiate between myocardial infarction and myocarditis [1]. When Lake-Louise criteria are applied, sensitivity and specificity of CMR proved to be high compared to endomyocardial biopsy [1–4]. Viral myo-

carditis can induce myocardial ischaemia [1, 4]. The exact pathogenesis is unclear. Hypotheses state that ischaemia is a consequence of local endothelial dysfunction, coronary spasms and in situ thrombi formation [4, 5]. Specific epicardial lesions as are shown in Fig. 2 are proof of myocarditis. If no coronary stenosis is seen on CAG, myocarditis may be the cause.

**Conflict of interests** None declared.

**Open Access** This article is distributed under the terms of the Creative Commons Attribution License which permits any use, distribution, and reproduction in any medium, provided the original author(s) and the source are credited.

## References

1. Caforio ALP, Pankaweit S, Arbustini E, et al. Current state of knowledge on aetiology, diagnosis, management, and therapy of myocarditis: a position statement of the European Society of Cardiology Working Group on Myocardial and Pericardial Diseases. *Eur Heart J*. 2013;34:2636–48.
2. Ferreira VM, Piechnik SK, Dall'Armellina E, et al. T1 Mapping for the diagnosis of acute myocarditis using CMR. *JACC: Cardiovascular Imaging*. 2013;6:1048–58.
3. Abdel-Aty H, Boyé P, Zagrosek A, et al. Diagnostic Performance of Cardiovascular Magnetic Resonance in Patients With Suspected Acute Myocarditis—Comparison of Different Approaches. *J Am Coll Cardiol*. 2005;45:1815–22.
4. Cooper LT. Myocarditis. *N Engl J Med*. 2009;360:1526–38.
5. Kühl U, Pauschinger M, Bock T, et al. Parvovirus B19 mimicking acute myocardial infarction. *Circulation*. 2003;108:945–50.

J. van Nierop (✉) · A. Limburg ·  
C.E.E. van Ofwegen-Hanekamp  
Department of Cardiology, Diaconessenhuis,  
Utrecht, The Netherlands  
e-mail: judithvannierop@gmail.com

J. van Nierop  
University Medical Centre Utrecht,  
Utrecht, The Netherlands

**Fig. 1** ECG at presentation with inferior and lateral ST elevations and significant anterior ST depressions



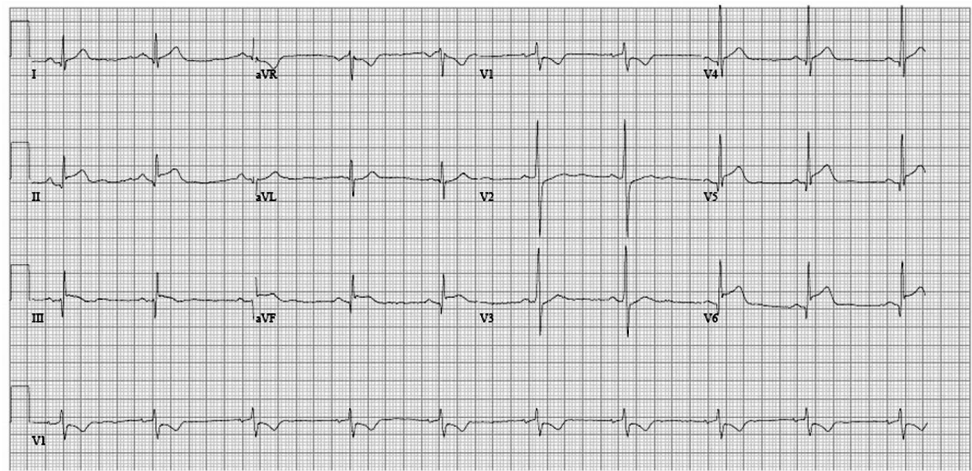

**Fig. 2** MR image of the patient. The white arrow (gadolinium contrast) points to subepicardial inflammation of the midwall, the clue to the diagnosis of myocarditis

