CARDIAC MAGNETIC RESONANCE (E NAGEL AND V PUNTMANN, SECTION EDITORS)



Characterizing Cardiac Involvement in Chronic Kidney Disease Using CMR—a Systematic Review

Kenneth Mangion¹ • Kirsty McDowell¹ • Patrick B. Mark^{1,2} • Elaine Rutherford^{1,2}

Published online: 31 January 2018 © The Author(s) 2018. This article is an open access publication

Abstract

Purpose of Review The aim of the review was to identify and describe recent advances (over the last 3 years) in cardiac magnetic resonance (CMR) imaging in patients with chronic kidney disease (CKD). We conducted a literature review in line with current guidelines.

Recent Findings The authors identified 22 studies. Patients with CKD had left ventricular global and regional dysfunction and adverse remodeling. Stress testing with CMR revealed a reduced stress-response in CKD patients. Native T1 relaxation times (as a surrogate markers of fibrosis) are elevated in CKD patients, proportional to disease duration. Patients with CKD have reduced strain magnitudes and reduced aortic distensibility.

Summary CMR has diagnostic utility to identify and characterize cardiac involvement in this patient group. A number of papers have described novel findings over the last 3 years, suggesting that CMR has potential to become more widely used in studies in this patient group.

Keywords Cardiac magnetic resonance · Chronic kidney disease · T1 mapping · Strain

Abbreviations

Cardiovascular			
Chronic kidney disease			
Cardiac magnetic resonance			
Ejection fraction			
End stage renal disease			
Left ventricle			
Left ventricular hypertrophy			

This article is part of the Topical Collection on *Cardiac Magnetic Resonance*

Elaine Rutherford elaine.rutherford@glasgow.ac.uk

- ¹ Institute of Cardiovascular and Medical Sciences, BHF Cardiovascular Research Centre, University of Glasgow, BHF Building, 126 University Place, Glasgow G12 8TA, UK
- ² Glasgow Renal & Transplant Unit, NHS Greater Glasgow & Clyde, Queen Elizabeth University Hospital, Glasgow, UK

Introduction

Chronic kidney disease (CKD) covers a wide spectrum of pathology, from early, subclinical changes in renal function in patients with multiple co-morbidities to end-stage renal disease (ESRD) where renal replacement therapy is required to sustain life [1]. In high income countries, the prevalence of CKD is approximately 10-13% [2] and estimates suggest that worldwide, in 2013, almost 1 billion people died as a result of CKD [3]. However, individuals with early CKD are more likely to die of cardiovascular (CV) disease than they are to progress to ESRD [4]. Increased CV risk is due to a combination of both traditional risk factors (e.g., hypertension, diabetes, coronary artery disease) and novel factors (e.g., subclinical ischemia, arteriosclerosis, arterial stiffening, hemodynamic insults) [3-5]. As CKD progresses, the risk of CV disease becomes increasingly exaggerated-with an increasing excess of arrhythmia, sudden cardiac death and congestive cardiac failure [5-7].

This excess of CV disease is intrinsically linked to cardiac structural and functional abnormalities, which start to develop early in CKD. These include left ventricular hypertrophy (LVH), ventricular dilation, cardiac dysfunction, and myocardial fibrosis, which together are sometimes referred to as a "uremic cardiomyopathy" [6, 7]. Detection and ultimately reversal of these cardiac abnormalities is an important goal for improving the morbidity and mortality of CKD patients. In recent years, the use of cardiac magnetic resonance (CMR) imaging to detect these abnormalities has been an area of development and CMR use as an investigative tool in this patient group has gained traction.

CMR imaging provides multiparametric information in a single scan, uniquely integrating function with pathology. CMR is the gold standard for quantification of myocardial volumes and function [8]. CMR has superior accuracy and precision when compared with echocardiography [9, 10]. In the CKD population, CMR also has lower inter-observer variability than echocardiography and is thus ideally suited to clinical research [11]. An example of a typical CMR research exam in this patient group is depicted in Fig. 1. In our group, we aim to keep CMR scans under 45 min, reaching a compromise between patient comfort and imaging yield.

There are a number of techniques available for characterizing myocardial function (volumes, ejection fraction (EF), peak systolic strain, strain rate) and pathology (contrastenhanced CMR, parametric mapping) (Table 1).

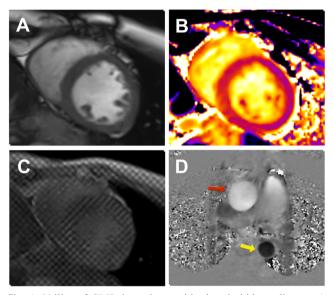

Fig. 1 Utility of CMR in patients with chronic kidney disease. A multiparametric (contrast-free) scan of a participant of the Cardiac Uraemic fibrosis Detection in DiaLysis patiEnts study (CUDDLE study ISRCTN99591655) demonstrates the utility of CMR to assess various indices of cardiovascular function. **a**–**c** Mid-left ventricular short axis slices. **a** Cine imaging (balanced-steady state free precession) used to assess cardiac volumes, mass, and function. **b** T1 parametric mapping (in this case a Modified Look-Locker Inversion Recovery, (MOLLI) sequence) is a technique typically acquired in mid-diastole with the potential to identify diffuse myocardial fibrosis. **c** Tagged CMR is considered to be the gold standard for myocardial strain through postprocessing with harmonic phase algorithm. **d** Phase-contrast imaging is utilized to investigate aortic distensibility (red arrow–ascending aorta, yellow arrow–descending aorta)

CMR has a number of important limitations, including longer examination times than with echocardiography or computed tomography, and lower temporal resolution than echocardiography. CMR is unsuitable for claustrophobic patients, or for patients with hemodynamic instability, as the patient is removed from direct care. Patients with intra-cranial and intra ocular ferromagnetic objects, as well as cochlear implants and certain cardiac pacemakers are contraindicated from undertaking CMR examination [12]. However, despite these limitations, CMR remains an attractive tool for characterizing cardiac pathology within the CKD population and this article aims to summarize recent developments within the field as well as providing a synopsis of recent studies in this population that utilized CMR.

Methodology

In order to provide a focused update on the developments and findings from CMR studies characterizing cardiac involvement in CKD over the last 3 years, a systematic literature review was performed. This was done in accordance with the PRISMA [13] guidelines by two researchers (KM, KMcD) (Fig. 2) who independently searched PubMed and Web-of-Science using the following keywords and variations on them: 'Renal failure', 'Chronic kidney disease', 'Hemodialysis', 'Renal', 'Renal transplant', 'Cardiac magnetic resonance', 'cardiac imaging'.

Our search was restricted to peer-reviewed journals and human subjects. Editorials, reviews, studies with fewer than 10 patients or those not published in English were excluded.

Study Selection

Abstracts of all potential titles were reviewed by KM and KMcD. References of relevant reviews and all full papers were searched to retrieve any additional papers, repeating the process until no new papers were found (Table 2).

The Utility of CMR to Characterize Myocardial Involvement in Patients with Chronic Kidney Disease

Myocardial Remodeling

Utilizing CMR, pediatric and adult patients with CKD and incident HD have recently been reported to have LVH, when matched to healthy controls [15, 20]. In fact, it is well known that a significant proportion of patients with CKD have LV hypertrophy, which is associated with increased mortality [36, 37] and cardiac arrhythmia [36]. This has led to LV mass regression being the focus of a number of clinical trials [19, 38], as, theoretically, this should be associated with a

Table 1 CMR techniques to assess myocardial features of CKD	nyocardial features of CKD		
CMR sequence	Assessment	Utility	Comments
Cine imaging	LV mass LV function, RV function Atrial size Cine-strain	Reference standard Reference standard Strain is theoretically more tightly linked with nume function than TVFF	No geometrical assumptions with CMR. Volumes, EF are dependent on heart rate, blood pressure, inotropic state. No geometrical assumptions if short axis stack used. Cine-strain segmental analysis is not accurate enough for clinical use
Contrast-enhanced MR	Late gadolinium enhancement (scar/fibrosis) Diffise fibrosis obranic scar	with pump-tunction that LVLL. Standard in clinical CMR practice to identify focal or diffuse scar I onitindinal relaxation (T1 ms) Pre and	for contrast use. Gadolinium-based contrast agents contraindicated in patients with eGFR < 30 ml/min/1.73 m ² Gadolinium-based contrast scorts contraindicated in
11 mappung (pre- and post- contrast)	Diffuention states inflammation	post gadolinium contrast T1 mapping and hematocrit can calculate segmental Extra-cellular volume fraction. Can be used to identify diffuse fibrosis, edema.	Dationinum-teased contrast agents contrantoted in patients with eGFR < 30 mJ/min/1.73 m ²
T2 mapping T2* mapping	Oedema Iron overload	Transverse decay (T2, ms). Standard in clinical CMR or identifying myocardial edema. Gold standard in non-invasive assessment of iron overload.	Can only be reliably used at 1.5T. Higher artifact rate at 3.0T.
Bespoke strain techniques (tagging, phase-contrast imaging) Phase-contrast imaging	Peak systolic strain, strain rate, early diastolic strain rate Aortic pulse wave velocity, flow	Tagging is the gold standard for strain assessment. Standard CMR assessment of aortic flow.	Time consuming analysis. Bespoke strain techniques prolong imaging time.
Adenosine-stress perfusion imaging Dobutamine stress imaging Blood oxygen level dependent imaging	Inducible perfusion defect Inducible wall-motion abnormality T2* signal reduction with reduction	Typically requires clinician supervision Typically requires clinician supervision Non- invasive assessment of myocardial	Gadolinium-based contrast agents contraindicated in patients with eGFR < 30 mJ/min/1.73 m ² Theoretical risk of inducing ventricular arrhythmias, angina. Still a research tool. not routinely available in clinical practice.
	in myocardial oxygenation	microcirculation	

LV left ventricle, EF ejection fraction, eGFR electronic glomerular filtration rate

Fig. 2 Flow chart of review process

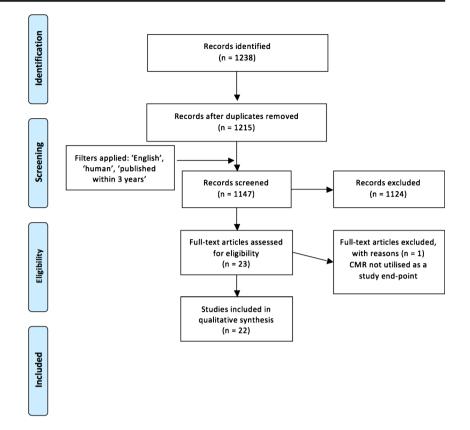

reduction in mortality and sudden cardiac death. Surprisingly, a recent meta-analysis [39] looking at 73 trials and over 6500 patients did not identify a clear association between LV mass regression and mortality. A possible explanation for this is that most of the studies (87%) utilized echocardiography to quantify LV mass. One of the advantages of CMR is the use of a retrospectively ECG-gated axial stack of cine imaging to accurately delineate endo- and epicardial borders at end-diastole and systole [40]. This obviates the need for assumptions that the left ventricle is an ellipsoid object, such as with the biplane equation used in echocardiography. In the future, a meta-analysis of only CMR studies considering LV mass regression would of course be of interest, but currently there are insufficient numbers of CMR studies to make this a meaningful exercise.

Avoidance of fluid overload and targeting blood pressure control in patients on HD may prevent LV dilation and remodeling, and result in LV mass regression—a recent observational study demonstrated that a greater indexed LV mass was independently associated with greater systolic blood pressure and with greater LV indexed end diastolic volume [24].

As an alternative to conventional hemodialysis, nocturnal hemodialysis holds promise. Two recent studies have investigated whether the avoidance of significant fluid shifts by performing dialysis overnight for longer periods of time or more frequently than three times per week might result in myocardial remodeling and regression in LV hypertrophy. Both studies demonstrated LV mass regression [18, 25], this may have been related to better BP control [23]. When the authors of one of these studies [25] looked at associates of adverse cardiac remodeling in their study population over the year of their study follow up they found volume and pressure overload were the biggest factors contributing to negative myocardial changes. Following this logic, it is not surprising that more frequent, or longer nocturnal dialysis led to LV mass regression [22]. Neither of these two studies was fully randomized but their findings were in keeping with an earlier randomized study [41]. While these findings are encouraging, the next step would be to establish whether this CMR detected myocardial remodeling translates into improved clinical outcomes.

Further insights into the acute effects of HD and hemodiafiltration on myocardial function were recently described in an ambitious study where patients underwent CMR imaging during their dialysis therapy [16••]. The authors of this study must be commended for overcoming multiple logistical challenges in order to address this issue. Both modalities resulted in reduced global and regional myocardial contractile function during treatment, with the severity being proportional to ultrafiltration rate and BP reduction with partial recovery post therapy. Performing CMR during dialysis is no simple feat and must be relatively arduous for both patients and professionals involved. For this reason, it is highly likely that

 Table 2
 Relevant articles published in the last 3 years assessing cardiac involvement in CKD utilizing CMR

Author	Year	Population	Renal patients	Main findings
Incidental findings Rutherford et al., [14]	2017	ESRD	161	15% clinical significant incidental findings in this population.
Myocardial structure and function Arnold et al., [15]	ion 2016	ESRD (pediatric)	25	Compared to controls, pediatric ESRD patients had higher
Buchanan et al., [16••]	2016	ESRD	12	LV mass, reduced cardiac output. Intra-dialytic CMR revealed transient segmental LV systolic dysfunction.
Dundon et al., [17]	2014	Post-renal transplant	18	AV fistula ligation post-transplant was associated with a regression in LV mass, improvement in RV function.
Friesen et al., [18]	2015	ESRD	11	Nocturnal hemodialysis was associated with regression in LV and RV mass.
Odudu et al., [19]	2015	ESRD	73	Patients undergoing cooler HD experienced a regression in LV mass and had improved aortic distensibility.
Odudu et al., [20]	2016	ESRD	54	ESRD patients had reduced magnitudes of peak systolic strain as assessed using tagged CMR, reduced aortic distensibility, and higher LV mass, when compared to controls.
Patel et al., [21]	2014	Renal transplant	119	Left ventricular hypertrophy and left atrial dilatation pre-transplant were independent predictors of mortality
Ross et al., [22]	2016	ESRD	67	LV remodeling at 1 year might be related to volume and pressure overload related to hemodialysis.
Sarak et al., [23]	2017	ESRD	57	Change in mean arterial pressure correlated with change in indexed LV mass over a 1 year period of either conventional or nocturnal hemodialysis.
Wald et al., [24]	2014	ESRD	56	Ventricular dilatation appears to be an independent determinant of LV mass
Wald et al., [25]	2016	ESRD	67	Patients switched to nocturnal HD experienced a regression in LV mass when compared with patients on conventional HD.
Ischemia assessment Parnham et al., [26]	2015	Renal transplants	20	Myocardial perfusion reserve index was reduced in renal transplant recipients when compared with hypertensive controls using
Parnham et al., [27]	2016	ESRD, Renal transplant	23, 10	adenosine-stress CMR. CKD patients have a reduced myocardial oxygen response to adenosine stress, potentially due to renal function
Ripley et al., [28]	2014	ESRD	41	Dobutamine stress CMR is well tolerated and safe in patients with ESRD with no serious adverse effects.
Advanced CMR assessment Edwards et al., [29•]	2015	CKD	43	Patients with early CKD had higher T1 and ECV values, and lower global longitudinal strain when compared with hypertensive patients and healthy controls.
Gimpel et al., [30]	2017	ESRD	20	Phase-contrast CMR identified diastolic dysfunction
Graham-Brown et al., [31•]	2016	ESRD	35	ESRD on long-term dialysis had higher T1 relaxation times and reduced peak longitudinal and circumferential strain when compared with healthy volunteers.
Graham-Brown et al., [32]	2017	ESRD	20	T1 is unaffected by patient fluid status; T1 analysis is a reproducible technique, accounting for intra- and inter- observer variability, and inter-center variability.
Holman et al., [33]	2017	ESRD	10	T2* CMR identified hepatic but not cardiac iron loading in 80% of patients taking iron supplementation.
Rutherford et al., [34•]	2016	ESRD	33	ESRD patients had higher T1 relaxation times and reduced peak longitudinal strain when compared with healthy volunteers.
Tolouian et al., [35]	2016	ESRD	17	T2* CMR identified hepatic but not cardiac iron loading in 50% of patients taking iron supplementation.

LV left ventricle, ESRD end stage renal disease, CKD chronic kidney disease, CMR cardiac magnetic resonance

studies of this nature will involve very small numbers of patients only. A large-scale clinical trial involving this method of imaging is currently not practical.

However, slightly larger studies are possible in the dialysis population by making small changes to in-center dialysis regimens. For example, Odudu has demonstrated in a study of 73 incident HD patients that cooling dialysate fluid could potentially slow cardiac remodeling, with patients randomized to cooled dialysis versus normal HD regimen experiencing a reduction in LV mass and volumes at 1 year [19]. In this study, there was no improvement in ejection fraction which was the study primary outcome, however peak systolic strain, which is perhaps a more sensitive marker of cardiac function, was preserved by the intervention. Assessment of myocardial strain using CMR is a developing area of interest within the renal population and is discussed further later in this review.

Candidates for renal transplantation could potentially be risk-stratified based on CMR imaging data recently reported [21], with pre-transplantation LV hypertrophy and left atrial dilatation being independent predictors of mortality post-transplantation. A possible treatment for LV hypertrophy regression post-transplantation is the ligation of any patent arterio-venous fistulae [17].

Myocardial Tissue Characterization

One of the big challenges of imaging the renal population is that it is not possible to use gadolinium-based contrast agents in ESRD patients because of concerns regarding nephrogenic systemic fibrosis [42]. This has therefore stimulated interest in the nephrology community in alternative techniques to quantify tissue abnormalities such as parametric mapping. Native T1 mapping measures the longitudinal relaxation of hydrogen ions after applying inversion magnetization pulses [43, 44]. If renal function is good enough to permit the use of gadolinium-based contrast agents, post-contrast T1 maps may be acquired, and utilizing the serum hematocrit, then the extra-cellular volume fraction can be calculated [45]. If native T1 time is prolonged, then this may represent a tissue abnormality such as an increase in interstitial space (fibrosis, amyloid deposition), or edema (myocardial infarction or inflammation, e.g., myocarditis). T2 mapping measures the transverse decay time of hydrogen ions, and the main cause of raised T2 values is edema (myocardial infarction or inflammation) [46]. T2* mapping has been developed in view of the paramagnetic properties of iron (present as ferritin and hemosiderin) in the myocardium and liver [46]. Thus, iron deposition (from iron supplementation, or due to intra-myocardial hemorrhage) results in a low T2* signal on parametric mapping.

CKD is associated with myocardial interstitial fibrosis [47]. Recent research has described how native T1 values were higher than controls in patients with early stage CKD [29•], ESRD on hemodialysis for <6 months [34•] and in patients on hemodialysis for >12 months [31•]. In fact, looking at septal native T1 values (ms)

across the three publications, native T1 values increase with a longer duration of hemodialysis supporting the fact that the degree of interstitial fibrosis is proportional to the disease duration.

A further paper recently published describes native T1 mapping as a robust technique with excellent intraobserver, inter-observer, and inter-study variability assessment [32]. T1 acquisition on T1MES phantoms [48] between two centers, as well as inter-center analysis of native T1 datasets acquired in patients with CKDderived comparable T1 values, supporting the use of parametric mapping as an exploratory endpoint in multicenter studies. However, tissue correlation of native T1 mapping in the renal population has not yet been done and some may argue that before it becomes a standard imaging sequence in renal CMR studies this hurdle should be overcome.

T2* mapping has been applied to patients with CKD to investigate for potential iron overload. This is as these patients get erythropoietin and parenteral iron infusions for iron deficiency to due reduced iron absorption and release from tissues [49]. Interestingly, 50% of the patients in one group [35] and 80% in another recently described group [33] had reduced hepatic T2* signal in keeping with iron overload. There was, however, no evidence of myocardial iron loading in either study.

Myocardial Strain Assessment

There are several techniques for assessing myocardial strain with CMR. This is of importance in the renal population, as there is emerging evidence that patients with renal disease have abnormal strain despite normal LV ejection fraction. The bespoke strain methods include phase-contrast [50], tagging [51], displacement encoding with stimulated echoes (DENSE) [52, 53], and cine-derived strain [54, 55].

Myocardial tagging derives strain estimation by imaging and tracking tissue markers ("tags") induced by changes to the tissue magnetization [51]. Tagging is considered as the gold standard reference method for CMR strain [56]. Feature-tracking (FT) involves retrospective motion tracking of cine imaging. While vendor dependent, most cine-strain techniques derive strain by tracking the displacement of the endo- and epicardial borders, while taking into account columns of pixels in the myocardium [54]. While the derivation of strain from cine imaging has utility in keeping scanning time short in this patient group, there is a trade-off with greater measurement variability when compared to bespoke strain techniques [55, 57].

Patients with early CKD have been described to have reduced global longitudinal strain and strain rate compared with controls utilizing FT [29•]. This trend was observed in HD patients <6 months vintage utilizing tagging [20] and FT [34•], and in HD patients > 6 months vintage [31•]. Interesting insights from a pediatric population [30] utilizing phase-contrast describe markedly reduced early diastolic ventricular function in CKD patients without LV hypertrophy on CMR. Abnormalities in myocardial strain could therefore represent some of the first detectable changes in the hearts of CKD patients and in future may even have a role in screening or identifying patients with subclinical disease, who are theoretically at greater risk of more advanced cardiac disease.

Assessment of Myocardial Ischemia

Myocardial ischemia assessment with CMR can be dichotomized into the assessment of inducible wall-motion abnormalities by infusing dobutamine or by the use of vasodilator-stress perfusion testing to identify an inducible perfusion defect. The use of dobutamine infusion results in a rise in the myocardial metabolic demand, through chronotropic stimulation. Myocardial segments subtended by a stenosed coronary artery are unable to meet the metabolic demands, and appear hypokinetic [58]. Dynamic LV outflow tract obstruction can occur, resulting in false positive wall motion "abnormalities."

Vasodilator-stress testing makes use of vasodilator agents such as adenosine or regadenoson causing a $3-5\times$ fold coronary vasodilatation in normal coronary arteries, while stenosed vessels are unable to vasodilate to the same extent. The infusion of gadolinium contrast at peak stress and at rest enables the clinician to identify regions of inducible ischemia. This is one of the most sensitive non-invasive techniques available for the identification of myocardial ischemia [59, 60]. This technique is however unsuitable in patients with reduced eGFR [58]. Blood oxygen level dependent (BOLD) CMR is similar to T2* mapping in making use of the paramagnetic effect of deoxyhemoglobin to observe a signal drop, in tissues with reduced tissue oxygenation, due to epicardial coronary artery stenosis or impaired microcirculation [61].

The safety and feasibility of dobutamine stress CMR was recently described in patients with ESRD [28]. 93% of the patients achieved 85% of the age-predicted heart rate. Ten percent of the completed stress scans were positive for inducible wall motion abnormalities and there were no serious adverse events reported. Adenosine-stress CMR was utilized in renal transplant recipients with no known coronary artery disease, with the myocardial perfusion reserve index (an assessment of perfusion) being reported as being lower in transplant recipients when compared with hypertensive controls [26]. CMR angiography was also acquired in this patient group, with 35% of the patients having 50% coronary artery stenosis. Adenosine-stress CMR coupled with BOLD was investigated in patients with ESRD and in transplanted patients without known coronary artery disease [27]. The mean signal intensity in both patients with CKD and in patients post-transplant were lower than that acquired in hypertensive individuals or in normal controls, with the lowest myocardial oxygen response to stress being in CKD patients on dialysis, then in CKD patients pre dialysis. Renal transplantation recipients appeared to have an improved tissue oxygen response, but still significantly different from healthy volunteers.

Aortic Stiffness

Arterial stiffening, through arteriosclerosis, is one of the earliest signs of subclinical cardiac involvement of CKD [62]. CMR enables the measurement of aortic pulse wave velocity by contouring the ascending and descending aorta on phasecontrast MR to derive the temporal shift and thus pulse wave velocity [63]. Aortic distensibility can be calculated by contouring a short axis view of the ascending aorta on cine imaging and obtaining an aortic pulse pressure via brachial cuff [63].

Patients with a 3 months HD vintage had reduced aortic distensibility and increased aortic pulse wave velocity when compared to healthy controls [20]. Aortic distensibility was preserved in a study group of HD patients using cooled dialysate fluid [19]. Studies suggest that increased arterial stiffness and reduced aortic distensibility are pathophysiologically associated with arterial hypertension and an increase in LV loading. This in turn leads to LV hypertrophy, which is in turn associated with adverse events. Thus, detecting reduced aortic distensibility in patients with CKD has the potential to be an early biomarker of circulatory dysfunction.

Non-Cardiac Findings on a Cardiac Scan

While the main focus of CMR scans is to assess myocardial changes in CKD patients, the initial coronal, longitudinal, and transverse planes of the thoracic cavity and upper abdomen are acquired by radiographers for study planning. This leads to imaging a significant volume of the patients' bodies beyond the organ of interest, which may reveal important pathology. While this is not directly relevant to characterizing myocardial disease involvement, we felt this is an important point to discuss in view of increased use of CMR in studies in patients with CKD. Recently, a paper reported the incidence of noncardiac findings in a CKD stage 5 population as being seven times greater than what was previously reported in an allcomers CMR study [14, 64]. While this study was limited by its retrospective nature, researchers utilizing CMR in renal populations should consider its findings seriously. It is the responsibility of researchers to ensure that there are robust reporting pathways in place for any obtained images and that all individuals are fully informed about the potential consequences of incidental findings.

Limitations and Challenges of CMR in this Population

While there has been excellent progress in characterizing cardiac involvement in chronic kidney disease over the last 3 years, there are a number of important limitations, which the authors encountered on reviewing these papers. Most of the studies carried out were observational in nature, not randomized, and investigated small numbers of patients (n < 25). There is a lack of prognostic utility of these novel imaging markers described in the review. There is potential through collaborative work of randomized, multicenter studies assessing the prognostic utility of these markers on composite endpoints.

Another important challenge in this patient group is the relation of timing of imaging to dialysis and the resultant fluctuant fluid changes, which could give differing hemodynamic measurements depending on loading conditions. This is especially important in multicenter studies.

Conclusions

Over the last 3 years, there have been a number of studies investigating the CV system in patients with CKD utilizing CMR. This shows that CMR is a multiparametric tool with diagnostic utility in this patient group. While further work needs to be undertaken in these patients, there is potential for CMR-derived endpoints to be utilized in larger studies in this group of patients.

Authors' Contributions KM and KMcD performed the systematic review independently. All authors provided intellectually important content to the study and manuscript.

Funding Dr. Rutherford is supported by Kidney Research UK (Innovation Grant IN02/2013) and Darlinda's charity for Renal Research. Dr. Mangion is supported by a British Heart Foundation fellowship (FS/15/54/31639), NHS R&D endowment fund (GN16ON418).

Compliance with Ethical Standards

Conflict of Interest The University of Glasgow has a research agreement with Siemens Healthcare UK.

No author has any conflict of interest to declare.

Patrick Mark reports personal fees from Astrazeneca, personal fees from Vifor, personal fees from Eli Lilly, grants from Boehringer Ingelheim, personal fees from Astellas, other from Pharmacosmos, personal fees from Novartis, outside the submitted work. All other authors declare that they have no conflict of interest.

Human and Animal Rights and Informed Consent All reported studies/ experiments with human or animal subjects performed by the authors have been previously published and complied with all applicable ethical standards (including the Helsinki declaration and its amendments, institutional/national research committee standards, and international/national/institutional guidelines). **Open Access** This article is distributed under the terms of the Creative Commons Attribution 4.0 International License (http:// creativecommons.org/licenses/by/4.0/), which permits unrestricted use, distribution, and reproduction in any medium, provided you give appropriate credit to the original author(s) and the source, provide a link to the Creative Commons license, and indicate if changes were made.

References

Papers of particular interest, published recently, have been highlighted as:

- Of importance
- •• Of major importance
- Glassock RJ, Warnock DG, Delanaye P. The global burden of chronic kidney disease: estimates, variability and pitfalls. Nat Rev Nephrol. 2017;13(2):104–14. https://doi.org/10.1038/nrmeph.2016.163.
- Ene-Iordache B, Perico N, Bikbov B, Carminati S, Remuzzi A, Perna A, et al. Chronic kidney disease and cardiovascular risk in six regions of the world (ISN-KDDC): a cross-sectional study. Lancet Glob Health. 2016;4(5):e307–19. https://doi.org/10.1016/ S2214-109X(16)00071-1.
- GBD 2013 Mortality and causes of death collaborators. Global, regional, and national age-sex specific all-cause and causespecific mortality for 240 causes of death, 1990–2013: a systematic analysis for the Global Burden of Disease Study 2013. The Lancet. 2015;385(9963):117–71.
- Gansevoort RT, Correa-Rotter R, Hemmelgarn BR, Jafar TH, Heerspink HJL, Mann JF, et al. Chronic kidney disease and cardiovascular risk: epidemiology, mechanisms, and prevention. Lancet Lond Engl. 2013;382(9889):339–52. https://doi.org/10.1016/ S0140-6736(13)60595-4.
- U.S. Renal Data System. USRDS [Internet]. USRDS 2007 Annual Data Report: Atlas of End-Stage Renal Disease in the United States, National Institutes of Health, National Institute of Diabetes and Digestive and Kidney Diseases, Bethesda, MD, 2007. Available from: https://www.usrds.org/atlas07.aspx.
- Chronic Kidney Disease Prognosis Consortium, Matsushita K, van der Velde M, Astor BC, Woodward M, Levey AS, et al. Association of estimated glomerular filtration rate and albuminuria with allcause and cardiovascular mortality in general population cohorts: a collaborative meta-analysis. Lancet Lond Engl. 2010;375(9731): 2073–81.
- Go AS, Chertow GM, Fan D, McCulloch CE, Hsu C. Chronic kidney disease and the risks of death, cardiovascular events, and hospitalization. N Engl J Med. 2004;351(13):1296–305. https://doi. org/10.1056/NEJMoa041031.
- Kramer CM, Barkhausen J, Flamm SD, Kim RJ, Nagel E. Standardized cardiovascular magnetic resonance imaging (CMR) protocols, society for cardiovascular magnetic resonance: board of trustees task force on standardized protocols. J Cardiovasc Magn Reson. 2008;10(1):35. https://doi.org/10.1186/1532-429X-10-35.
- Bellenger NG, Burgess MI, Ray SG, Lahiri A, Coats AJ, Cleland JG, et al. Comparison of left ventricular ejection fraction and volumes in heart failure by echocardiography, radionuclide ventriculography and cardiovascular magnetic resonance; are they interchangeable? Eur Heart J. 2000;21(16):1387–96. https://doi.org/10. 1053/euhj.2000.2011.
- Grothues F, Smith GC, Moon JCC, Bellenger NG, Collins P, Klein HU, et al. Comparison of interstudy reproducibility of cardiovascular magnetic resonance with two-dimensional echocardiography in

normal subjects and in patients with heart failure or left ventricular hypertrophy. Am J Cardiol. 2002;90(1):29–34. https://doi.org/10. 1016/S0002-9149(02)02381-0.

- Stewart GA, Foster J, Cowan M, Rooney E, McDonagh T, Dargie HJ, et al. Echocardiography overestimates left ventricular mass in hemodialysis patients relative to magnetic resonance imaging. Kidney Int. 1999;56(6):2248–53. https://doi.org/10.1046/j.1523-1755.1999.00786.x.
- 12. Dill T. Contraindications to magnetic resonance imaging. Heart. 2008;94(7):943–8. https://doi.org/10.1136/hrt.2007.125039.
- PRISMA [Internet]. [cited 2015 Oct 9]. Available from: http:// www.prisma-statement.org/statement.htm.
- Rutherford E, JR W-MC, Patel RK, Houston JG, Roditi G, Struthers AD, et al. Research cardiac magnetic resonance imaging in end stage renal disease—incidence, significance and implications of unexpected incidental findings. Eur Radiol. 2017;27(1):315–24. https://doi.org/10.1007/s00330-016-4288-4.
- Arnold R, Schwendinger D, Jung S, Pohl M, Jung B, Geiger J, et al. Left ventricular mass and systolic function in children with chronic kidney disease-comparing echocardiography with cardiac magnetic resonance imaging. Pediatr Nephrol Berl Ger. 2016;31(2):255–65. https://doi.org/10.1007/s00467-015-3198-z.
- 16.•• Buchanan C, Mohammed A, Cox E, Köhler K, Canaud B, Taal MW, et al. Intradialytic cardiac magnetic resonance imaging to assess cardiovascular responses in a short-term trial of hemodiafiltration and hemodialysis. J Am Soc Nephrol. 2016;ASN.2016060686. Technically and logistically complex study investigating the intra-dialytic myocardial hemodynamic and biomechanical changes. Novel findings.
- Dundon BK, Torpey DK, Nelson AJ, Wong DTL, Duncan RF, Meredith IT, et al. Beneficial cardiovascular remodeling following arterio-venous fistula ligation post-renal transplantation: a longitudinal magnetic resonance imaging study. Clin Transpl. 2014;28(8): 916–25. https://doi.org/10.1111/ctr.12402.
- Friesen T, Jassal DS, Zhu M, Eng F, Rigatto C, Tangri N, et al. Cardiovascular remodeling during long-term nocturnal home hemodialysis. Clin Exp Nephrol. 2015;19(3):514–20. https://doi.org/ 10.1007/s10157-014-0992-z.
- Odudu A, Eldehni MT, McCann GP, CW MI. Randomized controlled trial of individualized dialysate cooling for cardiac protection in hemodialysis patients. Clin J Am Soc Nephrol CJASN. 2015;10(8):1408–17. Randomised control trial of CKD patients allocated to usual hemodialysis care versus cooled dialysis. Patients undergoing cooler HD experienced a regression in LV mass and had improved aortic distensibility.
- Odudu A, Eldehni MT, McCann GP, Horsfield MA, Breidthardt T, McIntyre CW. Characterisation of cardiomyopathy by cardiac and aortic magnetic resonance in patients new to hemodialysis. Eur Radiol. 2016;26(8):2749–61. https://doi.org/10.1007/s00330-015-4096-2.
- Patel RK, Pennington C, Stevens KK, Taylor A, Gillis K, Rutherford E, et al. Effect of left atrial and ventricular abnormalities on renal transplant recipient outcome—a single-center study. Transplant Res [Internet]. 2014 Dec 3 [cited 2017 Sep 25];3. Available from: http://www.ncbi.nlm.nih.gov/pmc/articles/ PMC4261520/.
- Ross BA, Wald R, Goldstein MB, Yuen DA, Leipsic J, Kiaii M, et al. Relationships between left ventricular structure and function according to cardiac MRI and cardiac biomarkers in end-stage renal disease. Can J Cardiol. 2017;33(4):501–7. https://doi.org/10.1016/j. cjca.2016.11.021.
- Sarak B, Wald R, Goldstein MB, Deva DP, Leipsic J, Kiaii M, et al. Relationship between changes in blood pressure and left ventricular mass over 1 year in end-stage renal disease. J Hypertens. 2017;35(8):1709–16. https://doi.org/10.1097/HJH. 000000000001353.

- Wald R, Goldstein MB, Wald RM, Harel Z, Kirpalani A, Perl J, et al. Correlates of left ventricular mass in chronic hemodialysis recipients. Int J Card Imaging. 2014;30(2):349–56. https://doi.org/ 10.1007/s10554-013-0337-0.
- Wald R, Goldstein MB, Perl J, Kiaii M, Yuen D, Wald RM, et al. The association between conversion to in-centre nocturnal hemodialysis and left ventricular mass regression in patients with end-stage renal disease. Can J Cardiol. 2016;32(3):369–77. https://doi.org/10. 1016/j.cjca.2015.07.004.
- Parnham S, Gleadle JM, Leong D, Grover S, Bradbrook C, Woodman RJ, et al. Myocardial perfusion is impaired in asymptomatic renal and liver transplant recipients: a cardiovascular magnetic resonance study. J Cardiovasc Magn Reson. 2015;17(1):56. https://doi.org/10.1186/s12968-015-0166-5.
- Parnham S, Gleadle JM, Bangalore S, Grover S, Perry R, Woodman RJ, et al. Impaired myocardial oxygenation response to stress in patients with chronic kidney disease. J Am Heart Assoc Cardiovasc Cerebrovasc Dis [Internet]. 2015 Aug 10 [cited 2017 Sep 24];4(8). Available from: http://www.ncbi.nlm.nih.gov/pmc/ articles/PMC4599475/.
- Ripley DP, Kannoly S, Gosling OE, Hossain E, Chawner RR, Moore J, et al. Safety and feasibility of dobutamine stress cardiac magnetic resonance for cardiovascular assessment prior to renal transplantation. J Cardiovasc Med Hagerstown Md. 2014;15(4): 288–94. https://doi.org/10.2459/JCM.0000000000029.
- 29. Edwards NC, Moody WE, Yuan M, Hayer MK, Ferro CJ, Townend JN, et al. Diffuse interstitial fibrosis and myocardial dysfunction in early chronic kidney disease. Am J Cardiol. 2015;115(9):1311–7. Advanced CMR imaging can identify changes in myocardial tissue in the earliest stages of chronic kidney disease.
- Gimpel C, Jung BA, Jung S, Brado J, Schwendinger D, Burkhardt B, et al. Magnetic resonance tissue phase mapping demonstrates altered left ventricular diastolic function in children with chronic kidney disease. Pediatr Radiol. 2017;47(2):169–77. https://doi.org/ 10.1007/s00247-016-3741-5.
- 31.• Graham-Brown MP, March DS, Churchward DR, Stensel DJ, Singh A, Arnold R, et al. Novel cardiac nuclear magnetic resonance method for noninvasive assessment of myocardial fibrosis in hemodialysis patients. Kidney Int. 2016;90(4):835–44. Advanced CMR imaging identifies myocardial tissue changes in chronic kidney disease patients with a longer mean hemodialysis vintage (21 months), compared with healthy volunteers.
- Graham-Brown MPM, Rutherford E, Levelt E, March DS, Churchward DR, Stensel DJ, et al. Native T1 mapping: inter-study, inter-observer and inter-center reproducibility in hemodialysis patients. J Cardiovasc Magn Reson. 2017;19(1):21. https://doi.org/ 10.1186/s12968-017-0337-7.
- Holman R, Olynyk JK, Kulkarni H, Ferrari P. Characterization of hepatic and cardiac iron deposition during standard treatment of anaemia in haemodialysis. Nephrology. 2017;22(2):114–7. https:// doi.org/10.1111/nep.12735.
- 34. Rutherford E, Talle MA, Mangion K, Bell E, Rauhalammi SM, Roditi G, et al. Defining myocardial tissue abnormalities in endstage renal failure with cardiac magnetic resonance imaging using native T1 mapping. Kidney Int [Internet]. [cited 2016 Sep 12]; Available from: http://www.sciencedirect.com/science/article/pii/ S0085253816302988. Advanced CMR imaging identifies myocardial tissue changes in chronic kidney disease patients with a mean hemodialysis vintage of 6 months, compared with healthy volunteers.
- Tolouian R, Mulla ZD, Diaz J, Aguila J, Ramos-Duran L. Liver and cardiac iron deposition in patients on maintenance hemodialysis by magnetic resonance imaging T2. Iran J Kidney Dis. 2016;10(2):68– 74.

- Parfrey PS, Foley RN, Harnett JD, Kent GM, Murray DC, Barre PE. Outcome and risk factors for left ventricular disorders in chronic uraemia. Nephrol Dial Transplant. 1996;11(7):1277–85.
- Stack AG, Saran R. Clinical correlates and mortality impact of left ventricular hypertrophy among new ESRD patients in the United States. Am J Kidney Dis. 2002;40(6):1202–10. https://doi.org/10. 1053/ajkd.2002.36881.
- Chand S, Chue CD, Edwards NC, Hodson J, Simmonds MJ, Hamilton A, et al. Endothelial nitric oxide synthase single nucleotide polymorphism and left ventricular function in early chronic kidney disease. PLoS ONE [Internet]. 2015 Jan 22 [cited 2017 Sep 24];10(1). Available from: http://www.ncbi.nlm.nih.gov/pmc/ articles/PMC4303420/.
- 39. Badve SV, Palmer SC, Strippoli GFM, Roberts MA, Teixeira-Pinto A, Boudville N, et al. The validity of left ventricular mass as a surrogate end point for all-cause and cardiovascular mortality outcomes in people with CKD: a systematic review and meta-analysis. Am J Kidney Dis. 2016;68(4):554–63. https://doi.org/10.1053/j. ajkd.2016.03.418.
- 40. Schulz-Menger J, Bluemke DA, Bremerich J, Flamm SD, Fogel MA, Friedrich MG, et al. Standardized image interpretation and post processing in cardiovascular magnetic resonance: Society for Cardiovascular Magnetic Resonance (SCMR) Board of Trustees Task Force on Standardized Post Processing. J Cardiovasc Magn Reson. 2013;15(1):35. https://doi.org/10.1186/1532-429X-15-35.
- Chan CT, Greene T, Chertow GM, Kliger AS, Stokes JB, Beck GJ, et al. Effects of frequent hemodialysis on ventricular volumes and left ventricular remodeling. Clin J Am Soc Nephrol CJASN. 2013;8(12):2106–16. https://doi.org/10.2215/CJN.03280313.
- 42. Collidge TA, Thomson PC, Mark PB, Traynor JP, Jardine AG, Morris STW, et al. Gadolinium-enhanced MR imaging and nephrogenic systemic fibrosis: retrospective study of a renal replacement therapy cohort. Radiology. 2007;245(1):168–75. https://doi.org/10.1148/radiol.2451070353.
- Taylor AJ, Salerno M, Dharmakumar R, Jerosch-Herold M. T1 mapping: basic techniques and clinical applications. JACC Cardiovasc Imaging. 2016;9(1):67–81. https://doi.org/10.1016/j. jcmg.2015.11.005.
- Puntmann VO, Peker E, Chandrashekhar Y, Nagel E. T1 mapping in characterizing myocardial disease. Circ Res. 2016;119(2):277– 99. https://doi.org/10.1161/CIRCRESAHA.116.307974.
- Kellman P, Hansen MS. T1-mapping in the heart: accuracy and precision. J Cardiovasc Magn Reson. 2014;16(1):2. https://doi. org/10.1186/1532-429X-16-2.
- 46. Mangion K, Corcoran D, Carrick D, Berry C. New perspectives on the role of cardiac magnetic resonance imaging to evaluate myocardial salvage and myocardial hemorrhage after acute reperfused STelevation myocardial infarction. Expert Rev Cardiovasc Ther. 2016: 1–12.
- Mark PB, Johnston N, Groenning BA, Foster JE, Blyth KG, Martin TN, et al. Redefinition of uremic cardiomyopathy by contrastenhanced cardiac magnetic resonance imaging. Kidney Int. 2006;69(10):1839–45. https://doi.org/10.1038/sj.ki.5000249.
- 48. Captur G, Gatehouse P, Kellman P, Heslinga FG, Keenan K, Bruehl R, et al. A T1 and ECV phantom for global T1 mapping quality assurance: the T1 mapping and ECV standardisation in CMR (T1MES) program. J Cardiovasc Magn Reson. 2016;18(1):W14. https://doi.org/10.1186/1532-429X-18-S1-W14.
- KDOQI, National Kidney Foundation. KDOQI clinical practice guidelines and clinical practice recommendations for anemia in chronic kidney disease. Am J Kidney Dis. 2006;47(5 Suppl 3): S11–145.
- van Dijk P. Direct cardiac NMR imaging of heart wall and blood flow velocity. J Comput Assist Tomogr. 1984;8(3):429–36. https:// doi.org/10.1097/00004728-198406000-00012.

- Axel L, Dougherty LMR. Imaging of motion with spatial modulation of magnetization. Radiology. 1989;171(3):841–5. https://doi. org/10.1148/radiology.171.3.2717762.
- Aletras AH, Ding S, Balaban RS, Wen H. DENSE: Displacement encoding with stimulated echoes in cardiac functional MRI. J Magn Reson. 1999;137(1):247–52. https://doi.org/10.1006/jmre.1998. 1676.
- Zhong X, Spottiswoode BS, Meyer CH, Kramer CM, Epstein FH. Imaging three-dimensional myocardial mechanics using navigatorgated volumetric spiral cine DENSE MRI. Magn Reson Med. 2010;64(4):1089–97. https://doi.org/10.1002/mrm.22503.
- Hor KN, Baumann R, Pedrizzetti G, Tonti G, Gottliebson WM, Taylor M, et al. Magnetic resonance derived myocardial strain assessment using feature tracking. J Vis Exp. 2011;48:e2356–6.
- 55. Mangion K, Gao H, McComb C, Carrick D, Clerfond G, Zhong X, et al. A novel method for estimating myocardial strain: assessment of deformation tracking against reference magnetic resonance methods in healthy volunteers. Sci Rep. 2016;6(1):38774. https:// doi.org/10.1038/srep38774.
- 56. Amundsen BH, Helle-Valle T, Edvardsen T, Torp H, Crosby J, Lyseggen E, et al. Noninvasive myocardial strain measurement by speckle tracking echocardiography: validation against sonomicrometry and tagged magnetic resonance imaging. J Am Coll Cardiol. 2006;47(4):789–93. https://doi.org/10.1016/j.jacc. 2005.10.040.
- Wu L, Germans T, Güçlü A, Heymans MW, Allaart CP, van Rossum AC. Feature tracking compared with tissue tagging measurements of segmental strain by cardiovascular magnetic resonance. J Cardiovasc Magn Reson. 2014;16(1):10. https://doi.org/ 10.1186/1532-429X-16-10.
- Nandalur KR, Dwamena BA, Choudhri AF, Nandalur MR, Carlos RC. Diagnostic performance of stress cardiac magnetic resonance imaging in the detection of coronary artery disease: a meta-analysis. J Am Coll Cardiol. 2007;50(14):1343–53. https://doi.org/10.1016/ j.jacc.2007.06.030.
- Nagel E, Klein C, Paetsch I, Hettwer S, Schnackenburg B, Wegscheider K, et al. Magnetic resonance perfusion measurements for the noninvasive detection of coronary artery disease. Circulation. 2003;108(4):432–7. https://doi.org/10.1161/01.CIR. 0000080915.35024.A9.
- Greenwood JP, Maredia N, Younger JF, Brown JM, Nixon J, Everett CC, et al. Cardiovascular magnetic resonance and singlephoton emission computed tomography for diagnosis of coronary heart disease (CE-MARC): a prospective trial. Lancet Lond Engl. 2012;379(9814):453–60. https://doi.org/10.1016/S0140-6736(11) 61335-4.
- 61. Bauer WR, Nadler W, Bock M, Schad LR, Wacker C, Hartlep A, et al. The relationship between the BOLD-induced T2 and T2*: a theoretical approach for the vasculature of myocardium. Magn Reson Med. 1999;42(6):1004–10. https://doi.org/10.1002/(SICI) 1522-2594(199912)42:6<1004::AID-MRM2>3.0.CO;2-M.
- Edwards NC, Ferro CJ, Townend JN, Steeds RP. Aortic distensibility and arterial-ventricular coupling in early chronic kidney disease: a pattern resembling heart failure with preserved ejection fraction. Heart Br Card Soc. 2008;94(8):1038–43. https://doi.org/10.1136/ hrt.2007.137539.
- Wentland AL, Grist TM, Wieben O. Review of MRI-based measurements of pulse wave velocity: a biomarker of arterial stiffness. Cardiovasc Diagn Ther. 2014;4(2):193–206. https://doi.org/10. 3978/j.issn.2223-3652.2014.03.04.
- Chan PG, Smith MP, Hauser TH, Yeon SB, Appelbaum E, Rofsky NM, et al. Noncardiac pathology on clinical cardiac magnetic resonance imaging. JACC Cardiovasc Imaging. 2009;2(8):980–6. https://doi.org/10.1016/j.jcmg.2009.04.014.