GUIDELINE



Reference guide for the diagnosis of adult primary immune thrombocytopenia, 2023 edition

Hirokazu Kashiwagi¹ · Masataka Kuwana² · Mitsuru Murata³ · Naoki Shimada⁴ · Toshiro Takafuta⁵ · Jun Yamanouchi⁶ · Hisashi Kato⁷ · Takaaki Hato⁸ · Yoshiaki Tomiyama⁷ · Committee for Reference Guide for diagnosis of adult ITP Research Team for Coagulopathy and Other Intractable Diseases supported by the Ministry of Health, Labor and Welfare Science Research Grant Project: Research on Health Care Policy for Intractable Diseases

Received: 4 August 2023 / Revised: 29 September 2023 / Accepted: 2 October 2023 / Published online: 13 November 2023 © The Author(s) 2023

Abstract

Primary immune thrombocytopenia (ITP) is an autoimmune disorder characterized by isolated thrombocytopenia due to accelerated platelet destruction and impaired platelet production. Diagnosis of ITP is still challenging because ITP has been diagnosed by exclusion. Exclusion of thrombocytopenia due to bone marrow failure is especially important in Japan because of high prevalence of aplastic anemia compared to Western countries. Hence, we propose a new diagnostic criteria involving the measurement of plasma thrombopoietin (TPO) levels and percentage of immature platelet fraction (RP% or IPF%); 1) isolated thrombocytopenia with no morphological evidence of dysplasia in any blood cell type in a blood smear, 2) normal or slightly increased plasma TPO level (< cutoff), 3) elevated RP% or IPF% (> upper limit of normal), and 4) absence of other conditions that potentially cause thrombocytopenia including secondary ITP. A diagnosis of ITP is made if conditions 1-4 are all met. Cases in which criterion 2 or 3 is not met or unavailable are defined as "possible ITP," and diagnosis of ITP can be made mainly by typical clinical course. These new criteria enable us to clearly differentiate ITP from aplastic anemia and other forms of hypoplastic thrombocytopenia and can be highly useful in clinical practice for avoiding unnecessary bone marrow examination as well as for appropriate selection of treatments.

Keywords Immune thrombocytopenia · Diagnosis · Thrombopoietin · Immature platelet fraction

The Japanese version of this reference guide was published in Jpn J Clin Hematol (Rinsho Ketsueki), in press.

Hirokazu Kashiwagi kashi@hp-blood.med.osaka-u.ac.jp

- ¹ Department of Blood Transfusion, Osaka University Hospital, Suita, Osaka 565-0871, 2-15, Yamadaoka, Japan
- ² Department of Allergy and Rheumatology, Nippon Medical School Graduate School of Medicine, Tokyo, Japan
- ³ Center for Clinical Medical Research, International University of Health and Welfare, Ohtawara, Tochigi, Japan
- ⁴ Center for Basic Medical Research, International University of Health and Welfare, Ohtawara, Tochigi, Japan

Introduction

In Japan, primary immune thrombocytopenia (ITP) has conventionally been diagnosed according to the diagnostic criteria revised in 1990 by the former Ministry of Health and Welfare Research Committee. These diagnostic criteria primarily involve diagnosis by exclusion. Certain aspects

- ⁵ Department of Internal Medicine, Hiroshima City Funairi Citizens Hospital, Hiroshima, Hiroshima, Japan
- ⁶ Division of Blood Transfusion and Cell Therapy, Ehime University Hospital, Toon, Ehime, Japan
- ⁷ Department of Hematology and Oncology, Graduate School of Medicine, Osaka University, Suita, Osaka, Japan
- ⁸ Japanese Red Cross Ehime Blood Center, Matsuyama, Ehime, Japan

of these criteria warranted revision: for example, plateletassociated IgG (PAIgG), as used here, was of little diagnostic value due to a lack of specificity [1]; while bone marrow examination, which is considered necessary, does not yield findings specific to ITP [2]. Most notably, aplastic anemia can be misdiagnosed as ITP when anemia is preceded by thrombocytopenia in the early stage, and bone marrow examination does not always reveal hypoplasia depending on the puncture site [3]. Roughly 10% of cases diagnosed as refractory ITP are bone marrow failure [4], and differentiating ITP from aplastic anemia is considered more important in Japan, where the prevalence of aplastic anemia is markedly higher that in the West [5]. Our research group has tackled this issue for many years. In 2006, we proposed diagnostic criteria incorporating anti-GPIIb/IIIa antibodyproducing B cells (ELISPOT), platelet-associated (PA) anti-GPIIb/IIIa antibodies, plasma thrombopoietin (TPO) levels, and percentage of reticulated platelets (RP%) [6]. Here, we have proposed new diagnostic criteria involving the measurement of plasma TPO levels and percentage of immature platelet fraction, which includes RP%. These biomarkers reflect the pathology of ITP, which is characterized by a shortened platelet lifespan associated with platelet destruction and relatively maintained platelet production [7]. While our diagnostic criteria resemble the previous criteria in that they emphasize the exclusion of many other diseases, these new criteria enable clear differentiation of ITP from aplastic anemia and other forms of hypoplastic thrombocytopenia.

Therefore, our new diagnostic criteria can be highly useful in clinical practice for avoiding unnecessary bone marrow examination as well as appropriate selection of treatments.

Diagnostic criteria (Table 1)

Detailed explanations of diagnostic criteria

ALL of the following

- ① Thrombocytopenia ($< 100,000/\mu$ L).
- Absence of anemia (excluding anemia due to bleeding and iron deficiency anemia)
- ③ Normal leukocyte count (but may present with slightly abnormal leukocyte count)
- ④ No morphological evidence of dysplasia in any blood cell type in a blood smear

ITP does not demonstrate any hematopoietic abnormalities other than thrombocytopenia. However, microcytic anemia due to bleeding and/or iron deficiency is frequently observed. In contrast, macrocytic anemia (MCV \geq 110) is unusual in ITP and requires bone marrow examination to exclude other diseases, such as myelodysplastic syndrome (MDS). In addition, while mild leukopenia and leukocytosis

Table 1 Diagnostic criteria

Thrombocytopenia (<100,000/µL)

Absence of anemia (excluding anemia due to bleeding and/or iron deficiency)

- Normal leukocyte count (but may present with mild abnormal leukocyte count)
- No morphological evidence of dysplasia in any blood cell type in a blood smear
- 2. Normal or slightly increased plasma TPO level (< cutoff)*2
- 3. Elevated percentage of immature platelet fraction (RP% or IPF%; >ULN)
- 4. Absence of other conditions that potentially cause thrombocytopenia including secondary ITP*3

ULN upper limit of normal

A diagnosis of ITP is made if conditions 1-4 above are all met

Cases in which criterion 2 or 3 is not met or unavailable are defined as "possible ITP". A diagnosis of ITP can be made if the patient is a glycoprotein (GP)-specific platelet-antibody positive, increased GP-specific platelet antibody-producing B cells, or typical clinical course

¹Bone marrow examination is strongly recommended to rule out other diseases if peripheral blood demonstrates any of the following findings: leukocyte count < 3000 or \geq 10,000/µL, MCV \geq 110, neutrophils < 30% or lymphocytes \geq 50%, presence of immature leukocytes

²The cutoff is 300 pg/mL with a R&D Systems ELISA Kit and 70 pg/mL with a MBL kit (TPO-CLEIA)

³Includes drug-related thrombocytopenia, radiation injury, aplastic anemia, myelodysplastic syndrome (MDS), paroxysmal nocturnal hemoglobinuria (PNH), systemic lupus erythematosus (SLE), leukemia, malignant lymphoma, bone marrow metastasis of cancer cells, disseminated intravascular coagulation (DIC), thrombotic thrombocytopenic purpura (TTP), hypersplenism, megaloblastic anemia, sepsis, infections (tuberculosis, etc.), sarcoidosis, and huge hemangioma such as Kasabach-Merritt syndrome. Congenital diseases involving thrombocytopenia include Bernard–Soulier syndrome, Wiskott–Aldrich syndrome, MYH9-related disease and Upshaw–Schulman syndrome

^{1.} ALL of the following^{*1}

are not uncommon in ITP, bone marrow examination is strongly recommended in the event of any of the following: leukocyte count $< 3000/\mu$ L or $\ge 10,000/\mu$ L, immature or morphological abnormal leukocytes in a peripheral blood smear, reduced neutrophil levels, or elevated lymphocyte levels.

Normal or slightly increased plasma TPO level

TPO is constantly produced primarily by the liver, while plasma TPO levels are regulated by its binding and clearance via TPO receptors (c-MPL) expressed on platelets and megakaryocytes [8]. Thus, plasma TPO levels are inversely proportional to the rate of platelet production, and plasma TPO levels dramatically increase in hypoplastic thrombocytopenia such as aplastic anemia. In sharp contrast, in ITP, both enhanced platelet destruction accelerating the disappearance of platelet-bound TPO from plasma and the relatively preserved number of megakaryocytes keep plasma TPO levels to remain normal to slightly elevated despite thrombocytopenia. A recent study in mice has revealed a novel mechanism of TPO regulation in which desialylated senescent platelets are phagocytosed via hepatocyte Ashwell-Morell receptors, promoting the production of TPO [9]. While anti-GPIb α antibodies can promote desially lation [10], the presence of anti-GPIb α antibodies in ITP has not been found to affect plasma TPO levels in humans [11]. Thus, this novel mechanism of TPO regulation remains elusive in humans.

As shown by many studies, measurement of plasma TPO level is incredibly useful for differentiating between ITP and hypoplastic thrombocytopenia [12–30]. However, in chronic hepatitis, while TPO levels are normal to slightly elevated, the progression of fibrosis causes TPO levels to decrease [22, 30–32]. While thrombotic thrombocytopenic purpura (TTP) and antiphospholipid syndrome (APS) are similar to ITP in terms of plasma TPO levels [12, 19], plasma TPO levels are elevated in severe cases of disseminated intravascular coagulation [19, 33–35]. They are also normal to slightly elevated in congenital thrombocytopenia [24, 27]. Plasma TPO levels range from normal to high in MDS, as discussed in detail later.

Most studies have used the R&D Systems ELISA Kit (Quantikine, Minneapolis, MN, USA, for research use only) to measure plasma TPO levels with normal ranges of 40 – 120 pg/mL [20, 23, 27, 36, 37]. In our previous studies that used the R&D Systems kit, the mean level of plasma TPO in healthy individuals was 83.9 ± 11.7 (50–126) pg/ml, with levels ≤ 142 pg/mL (mean + 5 SD) considered normal [7]. In differentiation between ITP and non-ITP, 300 pg/mL is the most sensitive and specific value; therefore, with the R&D Systems kit, 300 pg/mL is used as the cutoff for plasma TPO level [6, 37].

A chemiluminescent enzyme immunoassay (CLEIA)based TPO measurement kit (TPO-CLEIA, MBL, Japan) for clinical diagnostic use has recently been developed in Japan; with this kit, a TPO level of 300 pg/mL with the R&D Systems kit is equivalent to 70 pg/mL with the TPO-CLEIA, which is therefore used as the cutoff of this TPO-CLEIA kit [29].

Elevated immature platelet fraction (RP% or IPF%)

In ITP, immune mechanisms enhance platelet destruction and shorten platelet lifespan, causing the percentage of immature platelets to increase. Patients with ITP also exhibit increased larger immature platelets compared to healthy subjects [38]. The standard method to detect immature platelets is to identify RNA-rich platelets in flow cytometry using thiazole orange as reticulated platelets (RP), as with the detection of reticulocytes [39, 40]. However, RP measurement is complicated and not standardized yet, making it unsuitable as a laboratory test. A recently developed method enables measurement of immature platelet fraction (IPF) with an automated hemocytometer (Sysmex, Japan). However, this method has several drawbacks: measurement in terms of IPF may not necessarily be identical to RP; measurements were strongly affected by schistocytes, and data obtained from severe thrombocytopenia were less reliable due to extremely small platelet measurement counts, especially in older devices (Sysmex XE series) [41]. The new XN-Series and XR-Series, which use dedicated staining reagents and a dedicated measurement channel, were developed to overcome these drawbacks, and have sensitivity and specificity similar to those for RP% [41–44].

As reported by many studies, elevated RP% and IPF% have been observed in ITP [6, 22, 23, 30, 36, 41, 45-67]. However, increased RP% and IPF% are not specific to ITP; rather, they are also observed in DIC, TTP, and other forms of thrombocytopenia caused primarily by enhanced platelet consumption [66, 67]. Values of IPF% vary in MDS and other hematologic malignancies. It is worth noting that IPF% is likely high in MDS with poor prognostic chromosomal abnormalities including chromosome 7 [53, 55, 56, 68, 69]. In addition, IPF% is more greatly affected by platelet size than RP%. Therefore, IPF% is often markedly elevated in MYH9-related disease, Bernard-Soulier syndrome, and other congenital macrothrombocytopenia [61, 70]. When IPF% is markedly elevated in comparison to platelet count (platelet count \geq 50,000/µL and IPF \geq 10%), the possibilities of MDS and congenital macrothrombocytopenia must be considered.

Because normal values of RP% and IPF% have not been standardized, values exceeding the upper limit of normal (ULN) are considered elevated.

Other diseases that can cause thrombocytopenia can be ruled out.

Major diseases to differentiate from ITP will be discussed later.

Supplemental explanations for diagnostic criteria

- A diagnosis of ITP is made if conditions 1 4 above are all met
- Cases in which criterion 2 or 3 is not met or unavailable are defined as "possible ITP". A diagnosis of ITP can be made if the patient is glycoprotein (GP)-specific platelet-antibody positive, the patient demonstrates increased GP-specific antiplatelet antibody-producing B cells, or a typical clinical course

A typical case of ITP meets all conditions 1-4. In particular, a combination of plasma TPO level and IPF% can distinguish ITP from hypoplastic thrombocytopenia with high sensitivity and specificity [6, 22, 23, 30, 47]. However, plasma TPO levels occasionally exceed standard levels, and plasma TPO levels in acute phase of ITP may be higher as compared in chronic ITP [71]. We recommend to repeat measurement of plasma TPO levels with high TPO levels in typical ITP cases. Regarding elevated immature platelet fraction (RP% or IPF%), many studies have reported that RP% and IPF% are elevated in 60-95% and $\geq 80\%$ of ITP cases, respectively. However, some ITP patients did not show elevation of these markers [6, 23, 41, 50, 51, 56, 57, 62]. Therefore, cases that do not meet the criteria for either plasma TPO level or elevated percentage of immature platelet fraction are diagnosed as "possible ITP". When possible, a diagnosis of ITP should be made based on GP-specific platelet antibodies or a GP-specific antiplatelet antibody-producing B cell (ELISPOT) test [6]. If these tests are unavailable, ITP can be diagnosed based on clinical course, particularly the effects of corticosteroid therapy and/or high-dose immunoglobulin therapy.

Diagnostic procedure (Fig. 1)

Figure 1 shows the flowchart for diagnosing ITP. We have introduced plasma TPO level and immature platelet fraction in the diagnostic criteria. While these biomarkers reflect the pathology of ITP, they do not constitute a specific test for ITP exclusively. Therefore, it is crucial to carefully differentiate ITP from other diseases that cause thrombocytopenia.

The key points in the diagnostic procedure are described below.

1) Ruling out pseudothrombocytopenia

Pseudothrombocytopenia is first ruled out when there are no abnormalities other than thrombocytopenia and no bleeding symptoms. Pseudothrombocytopenia is a state in which platelets agglutinate in vitro, causing the hemocytometer to yield a low platelet count. While pseudothrombocytopenia is considered to occur most commonly due to antibodies recognizing GPIIb/IIIa that has undergone structural alteration in the presence of EDTA [72, 73], platelets can also agglutinate in the presence of citrate and blood collection with heparin, though the detailed mechanism of agglutination has not yet been determined [74]. It is important to confirm the presence of platelet aggregates in a peripheral blood smear. When possible, assessing platelet count immediately following blood collection without any anticoagulant can yield a more accurate result. Also, although extremely rare, cold agglutinins are reported to cause pseudothrombocytopenia [75].

- 2) Basic assessment
 - Disease history
 - Family history
 - Physical findings
 - Complete blood count (CBC)
 - Peripheral blood smear
 - Biochemical examination

Diagnostic interviews should confirm the course of thrombocytopenia and bleeding symptoms, previous infections, comorbidities, medications used, and family history of thrombocytopenia. The nature of bleeding symptoms should be noted carefully. Purpura in ITP often typically range in size from petechiae to ecchymosis. Mucosal bleeding (epistaxis, gastrointestinal bleeding, hematuria, etc.) is frequently observed in more serious cases of thrombocytopenia, and fatal intracranial hemorrhage occurs in roughly 1% of adults and 0.4% of children with ITP [76]. Intraarticular bleeding, intramuscular bleeding, and other deep hemorrhages observed in conditions such as hemophilia are rare. Adults with ITP often do not demonstrate bleeding symptoms.

As for peripheral blood findings, bone marrow examination is strongly recommended to rule out other diseases in the following cases: anemia other than iron deficiency or hemolytic anemia is observed, leukocyte count is abnormal (<3000/µL or \geq 10,000/µL), a peripheral blood smear reveals the presence of immature leukocytes or morphological defects, neutrophil count is decreased, or lymphocyte count is increased. In a biochemical examination, liver dysfunction, increased LD, and inflammatory findings require particular attention. While ITP shows an increased percentage of large platelets, congenital macrothrombocytopenia

Fig. 1 Flowchart of ITP diagnosis Anemia due to bleeding and iron deficiency anemia should be excluded. Bone marrow examination is strongly recommneded in the event of any of the following: leukocyte $count < 3000/\mu L \text{ or} \ge 10,000/$ µL, immature or morphological abnormal leukocytes in a peripheral blood smear, reduced neutrophil levels, or elevated lymphocyte levels. Cutoff values are 300 pg/ml with the R&D Systems kit and 70 pg/ml with TPO-CLEIA (MBL). APS antiphospholipid syndrome, DIC disseminated intravascular coagulation, GP platelet glycoprotein, MDS myelodysplastic syndrome, SLE systemic lupus erythematosus, TPO thrombopoietin, TTP thrombotic thrombocytopenia purpura, ULN: upper limit of normal

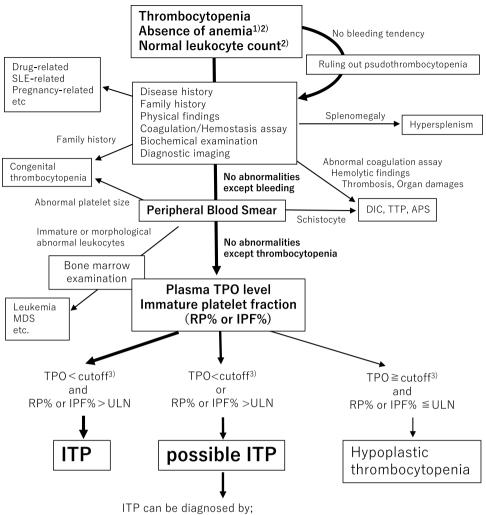

GP-specific platelet-antibody positive,

or increased GP-specific platelet antibody-producing B cells,

should be considered in the event of markedly increased large to giant platelets. Ruling out SLE, which frequently occurs in secondary ITP, requires consideration of antinuclear antibodies and complements as well as examination of physical abnormalities such as fever, arthralgia/arthritis, and findings in the skin (erythema, etc.), kidneys, lungs, heart, and central nervous system [77].

- 3) Tests to perform next
 - · Coagulation/hemostasis assay
 - Confirmation of hemolysis findings (bilirubin, LD, haptoglobin, and schistocytes)
 - Diagnostic imaging
 - Helicobacter pylori test
 - HIV, HBV, and HCV

When a routine coagulation/hemostasis assay (PT, aPTT, fibrinogen, FDP) reveals abnormalities, DIC and other diseases should be excluded. When hemolysis findings (elevated bilirubin, elevated LD, decreased haptoglobin) are observed, a Coombs test should be performed, and the possibility of Evans syndrome should be considered. When a Coombs test is negative, or in the event of neurological symptoms, renal dysfunction, or schistocytes, ADAMTS13 activity should be measured to rule out TTP. Imaging should be considered to assess for splenomegaly. Testing should also be performed for *H. pylori*, HIV, HBV, and HCV, all of which are potentially associated with ITP.

4) Testing is performed when evident abnormalities other than thrombocytopenia are not observed

or typical clinical course.

• Immature platelet fraction (RP% or IPF%)

When the above tests do not reveal any evident abnormalities other than thrombocytopenia, plasma TPO levels and immature platelet fraction (RP% or IPF%) are measured, and ITP is diagnosed based on the criteria described above.

Diseases to differentiate from ITP and their characteristics

1) Congenital (hereditary) thrombocytopenia

Congenital thrombocytopenia is a rare disease but is reported to account for roughly 15% of diagnoses of refractory ITP [4]. Congenital thrombocytopenia not only poses a risk of unnecessary treatment such as splenectomy due to misdiagnosis as ITP but can also involve nephritis, deafness, and cataract in MYH9-related disease as well as leukemia in FPD-AML; therefore, careful differentiation of ITP and congenital thrombocytopenia is required [78]. In diagnosing ITP, it is important to confirm the family history and thoroughly review peripheral blood smear findings. Congenital thrombocytopenia can be classified by platelet size: MYH9-related disease, Bernard-Soulier syndrome, and GPIIb/IIIa-induced thrombocytopenia, which are relatively frequent, are classified as congenital "macro" thrombocytopenia. MYH9-related disease presents with $\geq 50\%$ giant platelets and characteristic leukocyte inclusion bodies [79]. In congenital macrothrombocytopenia, IPF% is often markedly high compared to platelet count, a characteristic that facilitates differentiation from ITP [61, 70].

2) Drug-related thrombocytopenia

Drug-related thrombocytopenia is broadly divided into two types: non-immune-mediated, which is typified by anticancer drug induced myelosuppression, and immune-mediated. More than 300 drugs have been reported to induce immune thrombocytopenia [80]. Drug-related immune thrombocytopenia typically manifests 5 - 10 days following drug administration and not uncommonly presents with a dramatically reduced platelet count ($\leq 20,000/\mu$ L). Known mechanisms involved in drug-related immune thrombocytopenia include the following: i) hapten-dependent antibodies: drug binds to platelet membranes as haptens and react with antibodies (penicillin, cephalosporins); (ii) quinine-type antibodies: drug binds to antibody Fab and membrane GP, enhancing antibody affinity and binding to platelet GP (quinine, vancomycin, rifampicin, etc.); (iii) autoantibody induction: drug induces the formation of platelet autoantibody that reacts in a non-drug-dependent fashion (procarbazine, gold salts,

etc.); (iv) immune complexes: drug/PF4 immune complex activates platelets via FcγRIIa (heparin) [81].

3) Gestational thrombocytopenia

Thrombocytopenia is observed in approximately 10% of all pregnant women, roughly 70% of those cases being gestational thrombocytopenia. Although its pathology is unknown, it typically occurs in the second to third trimester; thrombocytopenia is mild, with platelet count typically \geq 70,000/µL. Gestational thrombocytopenia spontaneously remits 1-2 months after delivery without triggering fetal or neonatal thrombocytopenia. Since there is no clear method for distinguishing between gestational thrombocytopenia and ITP in pregnancy, it is important to carefully observe the course of thrombocytopenia when it first appears during pregnancy. Caution is required when gestational thrombocytopenia involves hemolysis findings. Although rare, congenital TTP (Upshaw-Schulman syndrome) should be considered as a possibility, and ADAMTS13 activity should be measured [82]. Refer to other guidelines regarding diseases to consider in relation to thrombocytopenia during pregnancy [83].

4) Aplastic anemia

Aplastic anemia is characterized by marrow hypoplasia from immune attack on hematopoietic cells of unknown etiology, resulting in pancytopenia [84]. During its course, some patients who were initially diagnosed as aplastic anemia develop MDS or acute myeloid leukemia [85]; and bone marrow aspiration and biopsy are needed to assess clonal evolution. However, chromosomal abnormalities are also detected in some patients with aplastic anemia [86]. Abnormalities in chromosome 7 (monosomy 7, etc.) are known to be associated with a high risk of progression to MDS/acute myeloid leukemia and poor prognoses [87, 88]. In contrast, some abnormalities such as trisomy 8 [89, 90], del(13q) [91, 92], and loss of heterozygosity in the short arm of chromosome 6 (6pLOH) [93] are unrelated to poor prognosis. While bone marrow in aplastic anemia is characterized by hypoplastic bone marrow with fatty replacement, the residual patchy hematopoiesis may affect accurate assessment of hematopoiesis by aspiration and/or biopsy. Therefore, magnetic resonance imaging (MRI) is useful to assess a homogeneous fatty bone marrow observed in aplastic anemia [94].

In some cases of aplastic anemia, isolated thrombocytopenia can be observed in its early stage, making it difficult to differentiate from ITP, and roughly 10% of patients with refractory ITP are misdiagnosis of bone marrow failure including aplastic anemia [4]. In bone marrow examination, the number of megakaryocytes is an important point for differentiation. Although there are no specific findings in the bone marrow with ITP, the number of megakaryocytes is generally normal to increased. In contrast, the number of megakaryocytes is decreased in aplastic anemia. Immature platelet fraction and plasma TPO level, which we have proposed here as diagnostic criteria for ITP, are highly effective for the differential diagnosis. Significant differences between aplastic anemia and ITP are the lack of an increased immature platelet fraction and a markedly increased plasma TPO level in the case of aplastic anemia [12–18, 20–24, 26–29]. Increased PNH clones, which are detected in 30% – 60% of cases of aplastic anemia, may also be useful in the differential diagnosis between ITP and aplastic anemia [95].

5) MDS

MDS occurs most frequently among elderly adults. Among patients with MDS, 80-85% present with anemia, 30-65% present with thrombocytopenia, and 40-50% present with neutropenia [96]. Although MDS often involves reductions in at least two types of blood cells, 1-10% of patients demonstrate only thrombocytopenia, hindering differentiation from ITP [97–101]. Patients with MDS sometimes demonstrate markedly increased IPF%. Such cases often demonstrate markedly heterogeneous platelet size and chromosomal abnormalities including chromosome 7 with poor prognoses [68]. Plasma TPO levels vary greatly from normal to high [22, 30, 31]. Notably, patients with markedly elevated plasma TPO levels often have increased PNH-type cells and respond to ciclosporin [102, 103], a pathology surmised to resemble that of aplastic anemia. As illustrated above, MDS and ITP are difficult to differentiate based on immature platelet fraction and plasma TPO level. Proactive bone marrow examination is recommended for differentiating ITP from MDS in the following instances: high MCV [104], abnormal leukocyte count, blood cell morphological defects, the appearance of immature leukocytes, or abnormal neutrophil-lymphocyte ratio, or refractory cases of ITP.

6) Thrombocytopenia with increased thrombus formation: DIC, TTP, APS, etc

In thrombocytopenic diseases such as DIC, TTP, and APS, increased thrombus formation may induce enhanced platelet consumption, in turn causing thrombocytopenia. While TTP dominantly present symptoms associated with thrombus formation, TTP occasionally exhibits bleeding tendency with severe thrombocytopenia resembling ITP. These diseases often demonstrate the same trends observed for ITP in immature platelet fraction and plasma TPO level, which have been adopted in this guideline as diagnostic criteria for ITP [12, 19, 33–35, 66, 67]. For DIC, coagulation and fibrinolytic system testing, namely FDP, fibrinogen, and prothrombin time, are useful for diagnosis. We recommend differentiation of TTP from ITP based on confirmation of schistocytes in a peripheral blood smear and hemolysis findings (elevated LD, decreased haptoglobin, etc.) and consideration of clinical findings such as nephropathy and neurologic symptoms. Differentiation of TTP from ITP via measurement of ADAMTS13 activity is particularly important when hemolysis findings are observed. As for APS, in the event of thrombosis, habitual abortion, or other clinical findings indicative of APS, an antiphospholipid antibody test should be performed. For all the above diseases, diagnostic criteria and therapeutic guidelines have been published; refer to these when differentiating these diseases from ITP [105–108].

7) Secondary ITP

Underling diseases of secondary ITP include connective tissue diseases (SLE, mixed connective tissue disease, Sjögren's syndrome, etc.), lymphoproliferative disease, chronic hepatitis, and HIV infection. Primary and secondary ITP share the same pathogenic process, mediated through immune dysregulation consisting primarily of antiplatelet autoantibodies. This hinders differentiation based on diagnostic criteria 1 – 3 [109–111]. Therefore, exclusion of secondary ITP is based on detailed interviews, physical findings, and test results specific to underlying diseases (e.g. virus tests). SLE often involves not only thrombocytopenia but also decreased neutrophil, lymphocyte, and erythrocyte counts, with the frequency of lymphocytopenia serving as useful information. Pancytopenia is also found in patients with cirrhosis when portal hypertension is complicated. Although the thrombocytopenia observed in SLE is mediated mainly by secondary ITP, other pathogenic mechanisms, such as amegakaryocytic thrombocytopenia, DIC, thrombotic microangiopathy, APS, and non-specific platelet destruction associated with immune complexes account for thrombocytopenia in SLE.

Other tests associated with ITP diagnosis

a) Detection of antiplatelet autoantibodies

Although PAIgG has high sensitivity in ITP diagnosis, it lacks specificity; a positive result for PAIgG cannot be used as a maker for diagnosing ITP [112, 113]. One conceivable reason for this poor disease specificity is that PAIgG includes not only platelet autoantibodies but also nonspecific IgG attached to platelets. To overcome this flaw, methods have been developed to detect platelet antibodies that recognize platelet membrane glycoproteins (GP); such methods include monoclonal antibody-specific immobilization of platelet antigen (MAIPA) [114] and modified antigen capture ELISA (MACE) [115], which involve capturing target antigens with monoclonal antibodies and detecting autoantibodies against them with ELISA. The most common target antigens are GPIIb/IIIa and GPIb/IX; antibodies against GPIIb/IIIa alone, GPIb/IX alone, and both are detected in 68%, 18%, and 15% of ITP patients, respectively [116, 117]. Although the sensitivity of these GP-specific platelet antibodies in ITP diagnosis remains 49–66%, their specificity is 80–90%, meaning that a positive result enables a proactive diagnosis of ITP [117–119]. Furthermore, the detection of antibodies or the number of target antigens may be related to the remission and seriousness of ITP [120]. However, measurement of these GP-specific platelet antibodies is currently only at the laboratory level.

b) Detection of anti-platelet antibody-producing B cells (ELISPOT)

In circulation, GP-specific platelet antibodies are primarily bound to platelet membrane surfaces, requiring techniques to lyse platelets for detection of these antibodies. Therefore, an assay using the enzyme-linked immunospot (ELISPOT) principle has been proposed to detect anti-platelet antibodyproducing B cells [121, 122]. Specifically, mononuclear cells isolated from the patient's peripheral blood are cultured on the solid-phased membranes of GP (GPIIb/IIIa, GPIb, etc.), followed by detection of anti-GP antibodies. While ELISPOT is useful for differentiating ITP from MDS and aplastic anemia, the method is not widespread as a standard laboratory test because the assay requires immediate separation after blood drawing. Assays using this principle can be developed into kits, and measurements can be outsourced to testing centers.

c) Bone marrow examination

The primary purpose of bone marrow examination in ITP diagnosis is to rule out diseases other than ITP. Although bone marrow examination has indisputably played a role in differentiating ITP from diseases such as MDS and aplastic anemia, recent studies have claimed that bone marrow examination is unnecessary in this regard [123–126]. Guidelines and consensus reports have also stressed that bone marrow examination is unnecessary [127, 128]. However, bone marrow examination has been conventional until now, with 50% of examinations reported to have been unnecessary [129]. There are no bone marrow findings unique to ITP; increased megakaryocytes, which are considered characteristic of ITP, are observed in only 25% of cases; and the sensitivity and specificity of bone marrow examination in ITP diagnosis are considered to be 24% and 90%, respectively [130]. Bone marrow examination may be necessary for circumstances such as the following: abnormal hematological findings

other than thrombocytopenia (including smear findings), splenomegaly, lymphadenopathy, advanced age (≥ 60 or \geq 65 years), treatment refractoriness, and planned use of TPO receptor agonists [131]. Although criteria for assessing abnormal hematological findings are lacking in evidence, potential criteria include the following: anemia, morphological abnormalities of blood cells, the appearance of immature leukocytes, abnormal leukocyte count, abnormal neutrophil ratio or lymphocyte ratio, and high MCV. The present diagnosis reference guide also recommends bone marrow examination when the above findings are observed. In actual bone marrow examinations, factors such as nucleated cell count, megakaryocyte count, morphological abnormalities in all three lineages of blood cells, B cell and T cell clonality, and chromosomal abnormalities should be examined. At present, the indication for bone marrow examination might be difficult to determine based on the proposed diagnostic markers (immature platelet fraction and plasma TPO level). However, we assume that our proposed diagnostic markers would contribute to the more accurate diagnosis of ITP, which would make bone marrow examination less frequent.

d) Other tests (Ig quantitation, antiphospholipid antibodies, thyroid-related tests, antinuclear antibodies, and DAT)

Due to potential comorbid common variable immunodeficiency, IgG, A, and M should be quantitated as part of testing for ITP [128]. Results for anti-cardiolipin antibodies, lupus anticoagulant, and other antiphospholipid antibodies are positive in 25–30% of patients with ITP [132– 134]. Immunoglobulins should be quantitated before using TPO receptor agonists or similar agents to assess the risk of thrombosis. A positive result for antinuclear antibodies suggests the possibility of chronic or secondary ITP [135, 136]. Tests for antithyroid antibodies and thyroid dysfunction should also be performed because these are often present in patients with ITP [137]. The possibility of comorbid autoimmune hemolytic anemia (Evans syndrome) should also be considered in direct Coombs testing.

Conclusion

Measurement of the combination of immature platelet fraction and plasma TPO level in appropriate cases enable clear differentiation of ITP from hypoplastic thrombocytopenia, which has sometimes been difficult in the past. However, it remains crucial to rule out many other diseases by several screening examinations. Further evaluation of the validity of our diagnostic criteria is necessary.

Acknowledgements This reference guide for diagnosis of adult ITP was created under the auspices of the Ministry of Health, Labor and

Welfare Science Research Grant Project, Research Team for Blood Coagulation and Other Intractable Diseases (Research Representative: Eriko Morishita). We would like to express our sincere gratitude to all the team members for their valuable input.

Declarations

Conflict of interest For this work: Hirokazu Kashiwagi: consulting fee (Medical &Biological Laboratories Co. Ltd) lecture fee (Novartis, Sysmex Corporation, Kissei Pharmaceutical Co., Ltd), Jun Yamanouchi: lecture fee (Chugai Pharmaceutical Co., Ltd.), Takaaki Hato: lecture fee (Novartis), Yoshiaki Tomiyama: consulting fee (Sysmex Corporation, Medical &Biological Laboratories Co. Ltd), lecture fee (Novartis, Kyowa Kirin Co., Ltd., Kissei Pharmaceutical Co., Ltd.).

Open Access This article is licensed under a Creative Commons Attribution 4.0 International License, which permits use, sharing, adaptation, distribution and reproduction in any medium or format, as long as you give appropriate credit to the original author(s) and the source, provide a link to the Creative Commons licence, and indicate if changes were made. The images or other third party material in this article are included in the article's Creative Commons licence, unless indicated otherwise in a credit line to the material. If material is not included in the article's Creative Commons licence and your intended use is not permitted by statutory regulation or exceeds the permitted use, you will need to obtain permission directly from the copyright holder. To view a copy of this licence, visit http://creativecommons.org/licenses/by/4.0/.

References

- Kelton JG, Murphy WG, Lucarelli A, et al. A prospective comparison of four techniques for measuring platelet-associated IgG. Br J Haematol. 1989;71(1):97–105.
- Fujimura K. Idiopathic thrombocytopenic purpura. J Jpn Soc Intern Med. 2009;98:1619–26 ((Japanese)).
- Nishimura R, Mase S, Araki R, et al. Massive hyper-reactive hematopoietic nests in bilateral iliac bones in a patient with mild aplastic anemia. Pediatr Blood Cancer. 2014;61(10):1903–4.
- Miltiadous O, Hou M, Bussel JB. Identifying and treating refractory ITP: difficulty in diagnosis and role of combination treatment. Blood. 2020;135(7):472–90.
- Nakao S, et al. Refernce guide for the practice of aplastic anemia. R1 revision. 2020. http://zoketsushogaihan.umin.jp/file/2020/02. pdf, Accessed June 2023 (Japanese)].
- Kuwana M, Kurata Y, Fujimura K, et al. Preliminary laboratory based diagnostic criteria for immune thrombocytopenic purpura: evaluation by multi-center prospective study. J Thromb Haemost. 2006;4(9):1936–43.
- Kashiwagi H, Tomiyama Y. Pathophysiology and management of primary immune thrombocytopenia. Int J Hematol. 2013;98(1):24–33.
- Kaushansky K. The molecular mechanisms that control thrombopoiesis. J Clin Invest. 2005;115(12):3339–47.
- Grozovsky R, Begonja AJ, Liu K, et al. The Ashwell-Morell receptor regulates hepatic thrombopoietin production via JAK2-STAT3 signaling. Nat Med. 2015;21(1):47–54.
- Li J, van der Wal DE, Zhu G, et al. Desialylation is a mechanism of Fc-independent platelet clearance and a therapeutic target in immune thrombocytopenia. Nat Commun. 2015;6:7737.
- Porcelijn L, Schmidt DE, van der Schoot CE, Vidarsson G, de Haas M, Kapur R. Anti-glycoprotein Ibα autoantibodies do not

impair circulating thrombopoietin levels in immune thrombocytopenia patients. Haematologica. 2020;105:e172–4.

- 12. Makar RS, Zhukov OS, Sahud MA, Kuter DJ. Thrombopoietin levels in patients with disorders of platelet production: diagnostic potential and utility in predicting response to TPO receptor agonists. Am J Hematol. 2013;88(12):1041–4.
- Porcelijn L, Folman CC, Bossers B, et al. The diagnostic value of thrombopoietin level measurements in thrombocytopenia. Thromb Haemost. 1998;79(6):1101–5.
- Emmons RV, Reid DM, Cohen RL, et al. Human thrombopoietin levels are high when thrombocytopenia is due to megakaryocyte deficiency and low when due to increased platelet destruction. Blood. 1996;87(10):4068–71.
- Kosugi S, Kurata Y, Tomiyama Y, et al. Circulating thrombopoietin level in chronic immune thrombocytopenic purpura. Br J Haematol. 1996;93(3):704–6.
- Kunishima S, Tahara T, Kato T, Kobayashi S, Saito H, Naoe T. Serum thrombopoietin and plasma glycocalicin concentrations as useful diagnostic markers in thrombocytopenic disorders. Eur J Haematol. 1996;57(1):68–71.
- Ichikawa N, Ishida F, Shimodaira S, Tahara T, Kato T, Kitano K. Regulation of serum thrombopoietin levels by platelets and megakaryocytes in patients with aplastic anaemia and idiopathic thrombocytopenic purpura. Thromb Haemost. 1996;76(2):156–60.
- Mukai HY, Kojima H, Todokoro K, et al. Serum thrombopoietin (TPO) levels in patients with amegakaryocytic thrombocytopenia are much higher than those with immune thrombocytopenic purpura. Thromb Haemost. 1996;76(5):675–8.
- Hiyoyama K, Wada H, Shimura M, et al. Increased serum levels of thrombopoietin in patients with thrombotic thrombocytopenic purpura, idiopathic thrombocytopenic purpura, or disseminated intravascular coagulation. Blood Coagul Fibrinolysis. 1997;8(6):345–9.
- Hou M, Andersson PO, Stockelberg D, Mellqvist UH, Ridell B, Wadenvik H. Plasma thrombopoietin levels in thrombocytopenic states: implication for a regulatory role of bone marrow megakaryocytes. Br J Haematol. 1998;101(3):420–4.
- 21. Hirayama Y, Sakamaki S, Matsunaga T, et al. Concentrations of thrombopoietin in bone marrow in normal subjects and in patients with idiopathic thrombocytopenic purpura, aplastic anemia, and essential thrombocythemia correlate with its mRNA expression of bone marrow stromal cells. Blood. 1998;92(1):46–52.
- 22. Koike Y, Yoneyama A, Shirai J, et al. Evaluation of thrombopoiesis in thrombocytopenic disorders by simultaneous measurement of reticulated platelets of whole blood and serum thrombopoietin concentrations. Thromb Haemost. 1998;79(6):1106–10.
- 23. Kurata Y, Hayashi S, Kiyoi T, et al. Diagnostic value of tests for reticulated platelets, plasma glycocalicin, and thrombopoietin levels for discriminating between hyperdestructive and hypoplastic thrombocytopenia. Am J Clin Pathol. 2001;115(5):656–64.
- 24. Gouin-Thibault I, Cassinat B, Chomienne C, Rain JD, Najean Y, Schlageter MH. Is the thrombopoietin assay useful for differential diagnosis of thrombocytopenia? Analysis of a cohort of 160 patients with thrombocytopenia and defined platelet life span. Clin Chem. 2001;47(9):1660–5.
- Kappers-Klunne MC, de Haan M, Struijk PC, van Vliet HH. Serum thrombopoietin levels in relation to disease status in patients with immune thrombocytopenic purpura. Br J Haematol. 2001;115(4):1004–6.
- Gu J, Lu L, Xu R, Chen X. Plasma thrombopoietin levels in patients with aplastic anemia and idiopathic thrombocytopenic purpura. Chin Med J (Engl). 2002;115(7):983–6.

- 27. Vianello F, Vettore S, Tezza F, et al. Serum thrombopoietin and cMpl expression in thrombocytopenia of different etiologies. Hematol Rep. 2014;6(1):4996.
- Khaspekova SG, Shustova ON, Golubeva NV, Vasiliev SA, Mazurov AV. Relationships of mean platelet volume and plasma thrombopoietin with glycocalicin levels in thrombocytopenic patients. Acta Haematol. 2015;133(3):295–9.
- 29. Nishikawa Y, Nishida S, Kuroda K, Kashiwagi H, Tomiyama Y, Kuwana M. Development of an Automated Chemiluminescent Enzyme Immunoassay for Measuring Thrombopoietin in Human Plasma. *Diagnostics (Basel)*. 2022; 12 (2).
- Koh KR, Yamane T, Ohta K, Hino M, Takubo T, Tatsumi N. Pathophysiological significance of simultaneous measurement of reticulated platelets, large platelets and serum thrombopoietin in non-neoplastic thrombocytopenic disorders. Eur J Haematol. 1999;63(5):295–301.
- Español I, Hernández A, Muñiz-Diaz E, Ayats R, Pujol-Moix N. Usefulness of thrombopoietin in the diagnosis of peripheral thrombocytopenias. Haematologica. 1999;84(7):608–13.
- Koruk M, Onuk MD, Akçay F, Savas MC. Serum thrombopoietin levels in patients with chronic hepatitis and liver cirrhosis, and its relationship with circulating thrombocyte counts. Hepatogastroenterology. 2002;49(48):1645–8.
- Shimizu M, Konishi A, Nomura S. Examination of biomarker expressions in sepsis-related DIC patients. Int J Gen Med. 2018;11:353–61.
- Hong KH, Kim HK, Kim JE, Jung JS, Han KS, Cho HI. Prognostic value of immature platelet fraction and plasma thrombopoietin in disseminated intravascular coagulation. Blood Coagul Fibrinolysis. 2009;20(6):409–14.
- 35. Connolly-Andersen AM, Sundberg E, Ahlm C, et al. Increased thrombopoiesis and platelet activation in hantavirus-infected patients. J Infect Dis. 2015;212(7):1061–9.
- Del Vecchio GC, Giordano P, Tesse R, Piacente L, Altomare M, De Mattia D. Clinical significance of serum cytokine levels and thrombopoietic markers in childhood idiopathic thrombocytopenic purpura. Blood Transfus. 2012;10(2):194–9.
- 37. Kuwana M, Okazaki Y, Satoh T, Asahi A, Kajihara M, Ikeda Y. Initial laboratory findings useful for predicting the diagnosis of idiopathic thrombocytopenic purpura. Am J Med. 2005;118(9):1026–33.
- Kemble S, Dalby A, Lowe GC, et al. Analysis of Preplatelets and Their Barbell Platelet Derivatives by Imaging Flow Cytometry. *Blood Adv.* 2022.
- 39. Kienast J, Schmitz G. Flow cytometric analysis of thiazole orange uptake by platelets: a diagnostic aid in the evaluation of thrombocytopenic disorders. Blood. 1990;75(1):116–21.
- Richards EM, Baglin TP. Quantitation of reticulated platelets: methodology and clinical application. Br J Haematol. 1995;91(2):445-51.
- 41. Sakuragi M, Hayashi S, Maruyama M, et al. Clinical significance of IPF% or RP% measurement in distinguishing primary immune thrombocytopenia from aplastic thrombocytopenic disorders. Int J Hematol. 2015;101(4):369–75.
- 42. Tanaka Y, Gondo K, Maruki Y, et al. Performance evaluation of platelet counting by novel fluorescent dye staining in the XN-series automated hematology analyzers. J Clin Lab Anal. 2014;28(5):341–8.
- 43. Wada A, Takagi Y, Kono M, Morikawa T. Accuracy of a new platelet count system (PLT-F) depends on the staining property of its reagents. PLoS ONE. 2015;10(10): e0141311.
- 44. Kono M, Matsuhiroya S, Nakazawa F, Kaido M, Wada A, Tomiyama Y. Morphological and optical properties of human immature platelet-enriched population produced in immunodeficient mice. Platelets. 2019;30(5):652–7.

- 45. Saxon BR, Blanchette VS, Butchart S, Lim-Yin J, Poon AO. Reticulated platelet counts in the diagnosis of acute immune thrombocytopenic purpura. J Pediatr Hematol Oncol. 1998;20(1):44–8.
- 46. Takubo T, Yamane T, Hino M, Ohta K, Koh KR, Tatsumi N. Clinical significance of simultaneous measurement of reticulated platelets and large platelets in idiopathic thrombocytopenic purpura. Haematologia (Budap). 2000;30(3):183–92.
- 47. Rajantie J, Javela K, Joutsi-Korhonen L, Kekomäki R. Chronic thrombocytopenia of childhood: use of non-invasive methods in clinical evaluation. Eur J Haematol. 2004;72(4):268–72.
- Sakakura M, Wada H, Abe Y, et al. Usefulness of measurement of reticulated platelets for diagnosis of idiopathic thrombocytopenic purpura. Clin Appl Thromb Hemost. 2005;11(3):253–61.
- 49. Diquattro M, Gagliano F, Calabrò GM, et al. Relationships between platelet counts, platelet volumes and reticulated platelets in patients with ITP: evidence for significant platelet count inaccuracies with conventional instrument methods. Int J Lab Hematol. 2009;31(2):199–206.
- Abe Y, Wada H, Tomatsu H, et al. A simple technique to determine thrombopoiesis level using immature platelet fraction (IPF). Thromb Res. 2006;118(4):463–9.
- Jung H, Jeon HK, Kim HJ, Kim SH. Immature platelet fraction: establishment of a reference interval and diagnostic measure for thrombocytopenia. Korean J Lab Med. 2010;30(5):451–9.
- 52. Barsam SJ, Psaila B, Forestier M, et al. Platelet production and platelet destruction: assessing mechanisms of treatment effect in immune thrombocytopenia. Blood. 2011;117(21):5723–32.
- Strauss G, Vollert C, von Stackelberg A, Weimann A, Gaedicke G, Schulze H. Immature platelet count: a simple parameter for distinguishing thrombocytopenia in pediatric acute lymphocytic leukemia from immune thrombocytopenia. Pediatr Blood Cancer. 2011;57(4):641–7.
- Meintker L, Haimerl M, Ringwald J, Krause SW. Measurement of immature platelets with Abbott CD-sapphire and sysmex XE-5000 in haematology and oncology patients. Clin Chem Lab Med. 2013;51(11):2125–31.
- Vaughan J, Wiggill T, Munster M. Immature platelet fraction levels in a variety of bone marrow pathologies in South African HIV-positive patients with thrombocytopenia. Hematology. 2014;19(7):417–23.
- Adly AA, Ragab IA, Ismail EA, Farahat MM. Evaluation of the immature platelet fraction in the diagnosis and prognosis of childhood immune thrombocytopenia. Platelets. 2015;26(7):645–50.
- 57. Naz A, Mukry SN, Shaikh MR, Bukhari AR, Shamsi TS. Importance of immature platelet fraction as predictor of immune thrombocytopenic purpura. Pak J Med Sci. 2016;32(3):575–9.
- Liu WJ, Bai J, Guo QL, Huang Z, Yang H, Bai YQ. Role of platelet function and platelet membrane glycoproteins in children with primary immune thrombocytopenia. Mol Med Rep. 2016;14(3):2052–60.
- Rubak P, Kristensen SD, Hvas AM. Flow cytometric analysis of platelet cyclooxygenase-1 and -2 and surface glycoproteins in patients with immune thrombocytopenia and healthy individuals. Platelets. 2017;28(4):387–93.
- 60. Cybulska A, Meintker L, Ringwald J, Krause SW. Measurements of immature platelets with haematology analysers are of limited value to separate immune thrombocytopenia from bone marrow failure. Br J Haematol. 2017;177(4):612–9.
- 61. Ferreira FLB, Colella MP, Medina SS, et al. Evaluation of the immature platelet fraction contribute to the differential diagnosis of hereditary, immune and other acquired thrombocytopenias. Sci Rep. 2017;7(1):3355.
- 62. McDonnell A, Bride KL, Lim D, Paessler M, Witmer CM, Lambert MP. Utility of the immature platelet fraction in pediatric immune thrombocytopenia: Differentiating from bone

marrow failure and predicting bleeding risk. *Pediatr Blood Cancer*. 2018; 65 (2).

- 63. Jeon K, Kim M, Lee J, et al. Immature platelet fraction: a useful marker for identifying the cause of thrombocytopenia and predicting platelet recovery. Medicine (Baltimore). 2020;99(7): e19096.
- Jeon MJ, Yu ES, Kang KW, et al. Immature platelet fraction based diagnostic predictive scoring model for immune thrombocytopenia. Korean J Intern Med. 2020;35(4):970–8.
- 65. Pereira KN, de Carvalho JAM, Paniz C, Moresco RN, da Silva JEP. Diagnostic characteristics of immature platelet fraction for the assessment of immune thrombocytopenia. Thromb Res. 2021;202:125–7.
- Kickler TS, Oguni S, Borowitz MJ. A clinical evaluation of high fluorescent platelet fraction percentage in thrombocytopenia. Am J Clin Pathol. 2006;125(2):282–7.
- Briggs C, Kunka S, Hart D, Oguni S, Machin SJ. Assessment of an immature platelet fraction (IPF) in peripheral thrombocytopenia. Br J Haematol. 2004;126(1):93–9.
- 68. Sugimori N, Kondo Y, Shibayama M, et al. Aberrant increase in the immature platelet fraction in patients with myelodysplastic syndrome: a marker of karyotypic abnormalities associated with poor prognosis. Eur J Haematol. 2009;82(1):54–60.
- 69. Psaila B, Bussel JB, Frelinger AL, et al. Differences in platelet function in patients with acute myeloid leukemia and myelodysplasia compared to equally thrombocytopenic patients with immune thrombocytopenia. J Thromb Haemost. 2011;9(11):2302–10.
- Miyazaki K, Koike Y, Kunishima S, et al. Immature platelet fraction measurement is influenced by platelet size and is a useful parameter for discrimination of macrothrombocytopenia. Hematology. 2015;20(10):587–92.
- Olcay L, Yenicesu I, Yetgin S. Soluble P-selectin, interleukin 6, and thrombopoietin levels in children with acute and chronic idiopathic thrombocytopenic purpura and their relationship with mega-dose methylprednisolone therapy: a pilot study. J Pediatr Hematol Oncol. 2002;24(9):742–5.
- Pegels JG, Bruynes EC, Engelfriet CP, von dem Borne AE. Pseudothrombocytopenia: an immunologic study on platelet antibodies dependent on ethylene diamine tetra-acetate. Blood. 1982;59(1):157–61.
- 73. Fiorin F, Steffan A, Pradella P, Bizzaro N, Potenza R, De Angelis V. IgG platelet antibodies in EDTA-dependent pseudothrombocytopenia bind to platelet membrane glycoprotein IIb. Am J Clin Pathol. 1998;110(2):178–83.
- Scavone M, Bossi E, Podda GM, Cattaneo M. MgSO(4) anticoagulant prevents pseudothrombocytopenia by preserving the integrity of the platelet GPIIb-IIIa complex. Br J Haematol. 2021;192(6):e144–8.
- 75. Kurata Y, Hayashi S, Jouzaki K, Konishi I, Kashiwagi H, Tomiyama Y. Four cases of pseudothrombocytopenia due to platelet cold agglutinins. Rhinsho Ketsueki. 2006;47(8):781–6 ((**Japanese**)).
- 76. Hato T, Shimada N, Kurata Y, et al. Risk factors for skin, mucosal, and organ bleeding in adults with primary ITP: a nationwide study in Japan. Blood Adv. 2020;4(8):1648–55.
- 77. Aringer M, Costenbader K, Daikh D, et al. 2019 European League Against Rheumatism/American College of Rheumatology Classification Criteria for Systemic Lupus Erythematosus. Arthritis Rheumatol. 2019;71(9):1400–12.
- Balduini CL. Treatment of inherited thrombocytopenias. Haematologica. 2022;107(6):1278–92.
- Noris P, Biino G, Pecci A, et al. Platelet diameters in inherited thrombocytopenias: analysis of 376 patients with all known disorders. Blood. 2014;124(6):e4–10.

- Drug-Induced Thrombocytopenia. Platelets on the Web. Vol. 2022. https://www.ouhsc.edu/platelets/ditp.html. Accessed Nov. 2022
- Vayne C, Guéry EA, Rollin J, Baglo T, Petermann R, Gruel Y. Pathophysiology and Diagnosis of Drug-Induced Immune Thrombocytopenia. *J Clin Med.* 2020; 9 (7).
- Sakai K, Fujimura Y, Nagata Y, et al. Success and limitations of plasma treatment in pregnant women with congenital thrombotic thrombocytopenic purpura. J Thromb Haemost. 2020;18(11):2929–41.
- 83. Miyakawa Y, Kashwiagi H, Takafuta T, et al. Consensus report for the management of pregnancy with primary immune thrombocytopenia. Rhinsho Ketsueki. 2014;55(8):934–47 ((**Japanese**)).
- Young NS, Calado RT, Scheinberg P. Current concepts in the pathophysiology and treatment of aplastic anemia. Blood. 2006;108(8):2509–19.
- de Planque MM, Bacigalupo A, Wursch A, et al. Long-term follow-up of severe aplastic anaemia patients treated with antithymocyte globulin. Severe aplastic anaemia working party of the european cooperative group for bone marrow transplantation (EBMT). Br J Haematol. 1989;73(1):121–6.
- Gupta V, Brooker C, Tooze JA, et al. Clinical relevance of cytogenetic abnormalities at diagnosis of acquired aplastic anaemia in adults. Br J Haematol. 2006;134(1):95–9.
- Afable MG 2nd, Tiu RV, Maciejewski JP. Clonal evolution in aplastic anemia. Hematology Am Soc Hematol Educ Program. 2011;2011:90–5.
- Negoro E, Nagata Y, Clemente MJ, et al. Origins of myelodysplastic syndromes after aplastic anemia. Blood. 2017;130(17):1953-7.
- Hosokawa K, Sugimori N, Katagiri T, et al. Increased glycosylphosphatidylinositol-anchored protein-deficient granulocytes define a benign subset of bone marrow failures in patients with trisomy 8. Eur J Haematol. 2015;95(3):230–8.
- Maciejewski JP, Risitano A, Sloand EM, Nunez O, Young NS. Distinct clinical outcomes for cytogenetic abnormalities evolving from aplastic anemia. Blood. 2002;99(9):3129–35.
- Ishiyama K, Karasawa M, Miyawaki S, et al. Aplastic anaemia with 13q-: a benign subset of bone marrow failure responsive to immunosuppressive therapy. Br J Haematol. 2002;117(3):747–50.
- Hosokawa K, Katagiri T, Sugimori N, et al. Favorable outcome of patients who have 13q deletion: a suggestion for revision of the WHO "MDS-U" designation. Haematologica. 2012;97(12):1845–9.
- Geary CG, Harrison CJ, Philpott NJ, Hows JM, Gordon-Smith EC, Marsh JC. Abnormal cytogenetic clones in patients with aplastic anaemia: response to immunosuppressive therapy. Br J Haematol. 1999;104(2):271–4.
- Negendank W, Weissman D, Bey TM, et al. Evidence for clonal disease by magnetic resonance imaging in patients with hypoplastic marrow disorders. Blood. 1991;78(11):2872–9.
- 95. Young NS, Maciejewski JP. Genetic and environmental effects in paroxysmal nocturnal hemoglobinuria: this little PIG-A goes "Why? Why? Why?" J Clin Invest. 2000;106(5):637–41.
- Bonadies N, Rovó A, Porret N, Bacher U. When Should We Think of Myelodysplasia or Bone Marrow Failure in a Thrombocytopenic Patient? A Practical Approach to Diagnosis. *J Clin Med.* 2021; 10 (5).
- Kuroda J, Kimura S, Kobayashi Y, Wada K, Uoshima N, Yoshikawa T. Unusual myelodysplastic syndrome with the initial presentation mimicking idiopathic thrombocytopenic purpura. Acta Haematol. 2002;108(3):139–43.
- 98 Menke DM, Colon-Otero G, Cockerill KJ, Jenkins RB, Noel P, Pierre RV. Refractory thrombocytopenia. A myelodysplastic

syndrome that may mimic immune thrombocytopenic purpura. Am J Clin Pathol. 1992;98(5):502–10.

- 99. Sashida G, Takaku TI, Shoji N, et al. Clinico-hematologic features of myelodysplastic syndrome presenting as isolated thrombocytopenia: an entity with a relatively favorable prognosis. Leuk Lymphoma. 2003;44(4):653–8.
- Waisbren J, Dinner S, Altman J, et al. Disease characteristics and prognosis of myelodysplastic syndrome presenting with isolated thrombocytopenia. Int J Hematol. 2017;105(1):44–51.
- 101. Gupta R, Soupir CP, Johari V, Hasserjian RP. Myelodysplastic syndrome with isolated deletion of chromosome 20q: an indolent disease with minimal morphological dysplasia and frequent thrombocytopenic presentation. Br J Haematol. 2007;139(2):265–8.
- 102. Saito C, Ishiyama K, Yamazaki H, Zaimoku Y, Nakao S. Hypomegakaryocytic thrombocytopenia (HMT): an immunemediated bone marrow failure characterized by an increased number of PNH-phenotype cells and high plasma thrombopoietin levels. *Br J Haematol*. 2016.
- 103. Nakao S, Ishiyama K. Hypomegakaryocytic thrombocytopenia and increased number of PNH-phenotype cells - an emerging subgroup of myelodysplastic syndrome showing frequent response to immunosuppression - RESPONSE to Rafferty & Leach. Br J Haematol. 2018;182(1):154–5.
- Nagao T, Hirokawa M. Diagnosis and treatment of macrocytic anemias in adults. J Gen Fam Med. 2017;18(5):200–4.
- 105. Asakura H, Takahashi H, Uchiyama T, et al. Proposal for new diagnostic criteria for DIC from the Japanese society on thrombosis and hemostasis. Thrombsis J. 2016;14:42.
- Matsumoto M, Fujimura Y, Wada H, et al. Diagnostic and treatment guidelines for thrombotic thrombocytopenis purpura (TTP) 2017 in Japan. Int J Hematol. 2017;106(1):3–15.
- 107. Committee on revision of diagnostic criteria of atypical hemolytic uremic syndrome. Practical guide for atypical hemolytic uremic syndrome (aHUS) 2015. 2015: https://www.jsn. or.jp/ guideline/pdf/ahus_2016–2012.pdf (Japanese) Accessed June 2023]
- Ministry of Health, Labor and Welfare Research Group on Autoimmune Diseases. Diagnostic criteria of primary antiphospholipid syndrome. https://www.nanbyou.or.jp/wp-content/uploads/ upload_files/File/048-201704-kijyun.pdf. (Japanese) Accessed June 2023]
- Kuwana M, Kaburaki J, Okazaki Y, Miyazaki H, Ikeda Y. Two types of autoantibody-mediated thrombocytopenia in patients with systemic lupus erythematosus. Rheumatology (Oxford). 2006;45(7):851–4.
- Kajihara M, Kato S, Okazaki Y, et al. A role of autoantibodymediated platelet destruction in thrombocytopenia in patients with cirrhosis. Hepatology. 2003;37(6):1267–76.
- 111. Kajihara M, Okazaki Y, Kato S, et al. Evaluation of platelet kinetics in patients with liver cirrhosis: similarity to idiopathic thrombocytopenic purpura. J Gastroenterol Hepatol. 2007;22(1):112–8.
- 112. Kelton JG, Powers PJ, Carter CJ. A prospective study of the usefulness of the measurement of platelet-associated IgG for the diagnosis of idiopathic thrombocytopenic purpura. Blood. 1982;60(4):1050–3.
- 113. Kelton JG, Vrbensky JR, Arnold DM. How do we diagnose immune thrombocytopenia in 2018? Hematology Am Soc Hematol Educ Program. 2018;2018(1):561–7.
- Kiefel V, Santoso S, Weisheit M, Müeller-Eckhardt C. Monoclonal antibody-specific immobilization of platelet antigens (MAIPA): a new tool for the identification of platelet-reactive antibodies. Blood. 1987;70(6):1722–6.

- 115. Ishida F, Saji H, Maruya E, Furihata K. Human platelet-specific antigen, Siba, is associated with the molecular weight polymorphism of glycoprotein Ib alpha. Blood. 1991;78(7):1722–9.
- Tomiyama Y, Kosugi S. Autoantigenic epitopes on platelet glycoproteins. Int J Hematol. 2005;81(2):100–5.
- 117. McMillan R, Wang L, Tani P. Prospective evaluation of the immunobead assay for the diagnosis of adult chronic immune thrombocytopenic purpura (ITP). J Thromb Haemost. 2003;1(3):485–91.
- 118. Brighton TA, Evans S, Castaldi PA, Chesterman CN, Chong BH. Prospective evaluation of the clinical usefulness of an antigen-specific assay (MAIPA) in idiopathic thrombocytopenic purpura and other immune thrombocytopenias. Blood. 1996;88(1):194–201.
- 119. Porcelijn L, Schmidt DE, Oldert G, et al. Evolution and utility of antiplatelet autoantibody testing in patients with immune thrombocytopenia. Transfus Med Rev. 2020;34(4):258–69.
- 120. Al-Samkari H, Rosovsky RP, Karp Leaf RS, et al. A modern reassessment of glycoprotein-specific direct platelet autoantibody testing in immune thrombocytopenia. Blood Adv. 2020;4(1):9–18.
- 121. Kuwana M, Okazaki Y, Kaburaki J, Ikeda Y. Detection of circulating B cells secreting platelet-specific autoantibody is useful in the diagnosis of autoimmune thrombocytopenia. Am J Med. 2003;114(4):322–5.
- 122. Kuwana M, Okazaki Y, Ikeda Y. Detection of circulating B cells producing anti-GPIb autoantibodies in patients with immune thrombocytopenia. PLoS ONE. 2014;9(1): e86943.
- 123. Jubelirer SJ, Harpold R. The role of the bone marrow examination in the diagnosis of immune thrombocytopenic purpura: case series and literature review. Clin Appl Thromb Hemost. 2002;8(1):73–6.
- 124. Ahmad Z, Durrani NU, Hazir T. Bone marrow examination in ITP in children: is it mandatory ? J Coll Physicians Surg Pak. 2007;17(6):347–9.
- Sachs UJ. Diagnosing immune thrombocytopenia. Hamostaseologie. 2019;39(3):250–8.
- 126. Westerman DA, Grigg AP. The diagnosis of idiopathic thrombocytopenic purpura in adults: does bone marrow biopsy have a place? Med J Aust. 1999;170(5):216–7.
- Neunert C, Terrell DR, Arnold DM, et al. American Society of Hematology 2019 guidelines for immune thrombocytopenia. Blood Adv. 2019;3(23):3829–66.
- 128. Provan D, Arnold DM, Bussel JB, et al. Updated international consensus report on the investigation and management of primary immune thrombocytopenia. Blood Adv. 2019;3(22):3780–817.
- Lozano ML, Revilla N, Gonzalez-Lopez TJ, et al. Real-life management of primary immune thrombocytopenia (ITP) in adult patients and adherence to practice guidelines. Ann Hematol. 2016;95(7):1089–98.
- Mahabir VK, Ross C, Popovic S, et al. A blinded study of bone marrow examinations in patients with primary immune thrombocytopenia. Eur J Haematol. 2013;90(2):121–6.
- Cooper N. State of the art how I manage immune thrombocytopenia. Br J Haematol. 2017;177(1):39–54.
- 132. Kim KJ, Baek IW, Yoon CH, Kim WU, Cho CS. Thrombotic risk in patients with immune thrombocytopenia and its association with antiphospholipid antibodies. Br J Haematol. 2013;161(5):706–14.

- 133. Pierrot-Deseilligny Despujol C, Michel M, Khellaf M, et al. Antiphospholipid antibodies in adults with immune thrombocytopenic purpura. Br J Haematol. 2008;142(4):638–43.
- 134. Ruggeri M, Tosetto A, Palandri F, et al. Thrombotic risk in patients with primary immune thrombocytopenia is only mildly increased and explained by personal and treatment-related risk factors. J Thromb Haemost. 2014;12(8):1266–73.
- 135. Altintas A, Ozel A, Okur N, Cil T, Pasa S, Ayyildiz O. Prevalence and clinical significance of elevated antinuclear antibody test in children and adult patients with idiopathic thrombocytopenic purpura. J Thromb Thrombolysis. 2007;24(2):163–8.
- 136. Moulis G, Germain J, Comont T, et al. Newly diagnosed immune thrombocytopenia adults: Clinical epidemiology,

exposure to treatments, and evolution. Results of the CAR-MEN multicenter prospective cohort. *Am J Hematol*. 2017; 92 (6): 493–500.

 Cheung E, Liebman HA. Thyroid disease in patients with immune thrombocytopenia. Hematol Oncol Clin North Am. 2009;23(6):1251–60.

Publisher's Note Springer Nature remains neutral with regard to jurisdictional claims in published maps and institutional affiliations.