ENDOCRINE IMAGING



Thyroid metastasis from lung carcinoid detected by ⁶⁸Ga-DOTATOC PET/CT

Domenico Albano 10 · Raffaele Giubbini · Francesco Bertagna 1

Received: 16 February 2021 / Accepted: 19 March 2021 / Published online: 5 April 2021 © The Author(s) 2021

A 62-year-old woman with a history of atypical lung carcinoid with mediastinal lymph nodes metastases previously treated with left pneumectomy and hilum-mediastinal lymph node dissection (pT3N2M0; 2 mitoses/10HPF and 25% Ki-67 index), underwent a restaging 68gallium DOTATOC positron emission tomography/computed tomography (⁶⁸Ga-DOTATOC PET/CT). PET/CT images were acquired 60 min after the intra-venous injection of 198 MBq of ⁶⁸Ga-DOTATOC on a Discovery 690 tomograph (GE; Milwaukee, Wis; 64-slice CT, 80 mA, 120 kV; 2.5 min/bed; 256 × 256 matrix, 60-cm field of view).

⁶⁸Ga-DOTATOC PET/CT images revealed an increased radiotracer uptake corresponding to an external iliac lymph node and a focal uptake on the lower part of the right lobe of the thyroid (Fig. 1). Thyroid function, serum calcitonin and carcinoembryonic antigen were measured and were in the reference range. Subsequent ultrasound ultrasound detected a solid, hypoechoic with irregular margin single thyroid nodule of the left thyroid lobe and fine-needle aspiration cytology (FNAC) was performed and showed a cytological and immunohistochemical pattern consistent of thyroid metastasis from lung carcinoid. The immunohistochemical analyses revealed a strong immunoreactivity to Chromogranin A and synaptophysin. Thus, the finding was

considered as thyroid metastasis of neuroendocrine nature, probably of lung carcinoid.

Metastases to thyroid gland are very uncommon despite the high vascularization of this organ. Breast, lung, stomach and renal cell carcinoma are the most common primary site of localization of thyroid metastases. Instead, thyroid metastases from neuroendocrine cancer are even more rare and may be difficult to differentiate from medullary thyroid carcinoma.

A physiological diffuse faint thyroid uptake with ⁶⁸Ga-DOTA peptides is common, due to the somatostatin receptors expression in normal thyroid tissue, while focal increased radiotracer uptake are usually corresponding to differentiated thyroid carcinoma or thyroid nodules [1, 2]. Diffuse thyroid ⁶⁸Ga-DOTA uptake is usually due to thyroiditis nature [1].

The finding of a thyroid metastasis from lung carcinoid detected by ⁶⁸Ga-DOTATOC PET/CT is exceptional with only one case in literature [3]. In conclusion, this report underlines the importance of further investigations need of incidental findings in the thyroid at ⁶⁸Ga-DOTA PET/CT, especially in patients with anamnesis positive for neuroendocrine lesions, potentially pivotal for an adequate patient management.

Nuclear Medicine, University of Brescia and ASST Spedali Civili Brescia, Brescia, Italy



Endocrine (2021) 74:202–203 203

Fig. 1 Maximum intensity projection (MIP) showing a mild increased DOTATOC uptake on right iliac lymph node (slim arrow) and focal high uptake on the right thyroid lobe (thick arrow) (A). Axial noncontrast enhanced CT showing a nodule of 18 mm on the lower part of the right thyroid lobe (B), axial PET (C) and PET/CT fused images with the increased uptake corresponding to the nodule detected by CT (D). Axial CT (E), PET (F) and PET/ CT fused (G) images showing a right external iliac lymph node

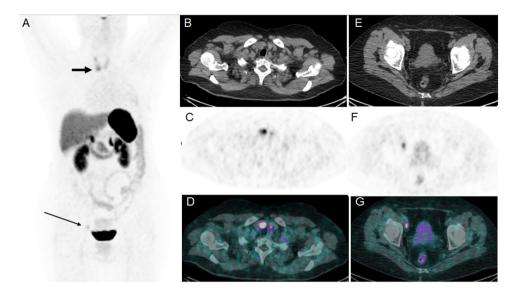

Acknowledgements Open access funding provided by Università degli Studi di Brescia within the CRUI-CARE Agreement.

Compliance with ethical standards

Conflict of interest The authors declare no competing interests.

Ethical approval All procedures performed in studies involving human participants were in accordance with the ethical standards of the institutional and/or national research committee and with the 1964 Helsinki declaration and its later amendments or comparable ethical standards. For this type of study formal consent is not required.

Informed consent Informed consent was obtained from all individual participant included in the study.

Publisher's note Springer Nature remains neutral with regard to jurisdictional claims in published maps and institutional affiliations.

Open Access This article is licensed under a Creative Commons Attribution 4.0 International License, which permits use, sharing, adaptation, distribution and reproduction in any medium or format, as long as you give appropriate credit to the original author(s) and the

source, provide a link to the Creative Commons license, and indicate if changes were made. The images or other third party material in this article are included in the article's Creative Commons license, unless indicated otherwise in a credit line to the material. If material is not included in the article's Creative Commons license and your intended use is not permitted by statutory regulation or exceeds the permitted use, you will need to obtain permission directly from the copyright holder. To view a copy of this license, visit http://creativecommons.org/licenses/by/4.0/.

References

- P. Nockel, C. Millo, X. Keutgen et al. The rate and clinical significance of incidental thyroid uptake as detected by gallium-68 DOTATATE positron emission tomography/computed tomography. Thyroid 26, 831–835 (2016)
- J. Kunikowska, R. Matyskiel, A. Zemczak et al. How often do we see incidental 68Ga-DOTATATE thyroid uptake in PET/CT in patients with neuroendocrine tumours? Endokrynol. Pol. 66, 231–236 (2015)
- L. Leccisotti, M. Lorusso, E. Giannetta et al. 68Ga-DOTATOC PET/CT in thyroid metastases of lung carcinoid. Clin. Nucl. Med. 43, e492–e494 (2018)

