GI IMAGE





Internal Herniation of the Small Bowel Through a Mesosalpinx Defect: GI Image

Carolina Castro Ruiz 1,2 D · Maurizio Zizzo 1,2 · Valerio Annessi 1

Received: 12 January 2021 / Accepted: 16 January 2021 / Published online: 9 February 2021 © 2021 The Author(s)

Keywords Mesosalpinx · Broad ligament · Internal hernia · Small bowel obstruction

A 33-year-old Caucasian woman presented to our attention with generalized abdominal tenderness, abdominal distension, and vomiting. Her last bowel movement was 3 days before admission to the emergency room. Past medical and surgical history was unremarkable. On physical examination, abdominal distension with diffuse tenderness on palpation and a reduction of bowel sounds on auscultation were present. Laboratory studies were normal. An abdominal CT scan showed a closed-loop image in the right iliac fossa lateral to the uterine body, dilated small bowel loops containing air-fluid levels, and a fluid collection posterior to the closed loop (Fig. 1).

Exploratory laparoscopy was performed, identifying the herniation of the penultimate ileal loop through a congenital defect of the right mesosalpinx (Figs. 2 and 3). An enlargement of the mesosalpinx defect by scissors was required to free the irreducible loop. There

 Carolina Castro Ruiz carolina.castroruiz85@gmail.com; carolina.castroruiz@ausl.re.it

Maurizio Zizzo maurizio.zizzo@ausl.re.it

Valerio Annessi valerio.annessi@ausl.re.it

- Surgical Oncology Unit, Azienda Unità Sanitaria Locale-IRCCS di Reggio Emilia, Via Giovanni Amendola 2, 42122 Reggio Emilia, Italy
- ² Clinical and Experimental Medicine Ph.D. Program, University of Modena and Reggio Emilia, Modena, Italy

were no signs of ischemia or tissue damage. The defect was closed with an X 3-0 absorbable stitch. Exploration of the contralateral broad ligament was negative for defects.

The broad ligament of the uterus is a double-layer fold of peritoneum that attaches the lateral portions of the uterus to the lateral pelvic sidewalls; it is divided into mesometrium, mesosalpinx (mesentery of the fallopian tubes), and mesovarium. The presence of a defect on the broad ligament can cause chronic pelvic pain, also known as the Allen-Masters syndrome. This type of hernia is very rare, accounting for 7% of all internal hernias and for 0.9% of all small bowel obstructions (SBO). 1,2

The pathogenesis of the defects on the mesosalpinx is unknown; it can be congenital or secondary to surgery, pelvic inflammatory disease, or delivery trauma. Clinical presentation may vary from an acute onset with intense abdominal pain due to obstruction and strangulation of the small bowel to a chronic pelvic pain caused by intermittent herniation of the bowel through the defect. 1,2

Preoperative diagnosis of internal hernia through a mesosalpinx defect can be very difficult, and even though the usefulness of a CT scan has been reported, it does not always make an accurate preoperative diagnosis.^{2,3}

Historically the gold standard for treatment of SBO has been open surgery. The first case of internal hernia through the broad ligament treated with laparoscopic surgery was reported by Guillem et al. in 2003. Even though laparoscopy has become a standard of



Fig. 1 CT scan. (a) Coronal CT scan section showing small-bowel dilatation (white arrowheads). (b) Left oblique CT scan section showing a closed-loop image in the right iliac fossa (black arrow) and herniated loop with thickened walls (black arrowhead). (c) Transverse CT scan section showing thickening of the broad ligament (red mark)

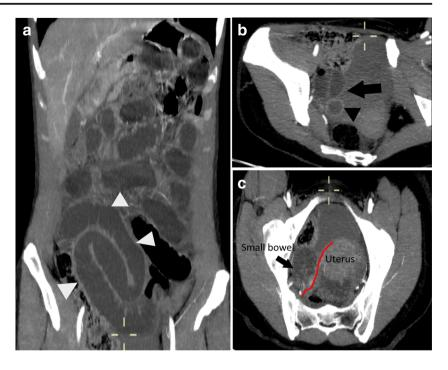

treatment in various surgical procedures, its application remains somewhat unclear in the treatment of SBO.

Internal hernias through the broad ligament defects should be taken into consideration as a differential diagnosis in SBO of mechanical nature, particularly in multiparas women with no previous surgical procedures. Exploratory laparoscopy ought to be kept in mind as a valid tool for treatment and in some cases as a diagnostic tool as well, especially in young women with SBO. During surgery the contralateral broad ligament should always be explored for defects and when present repaired.

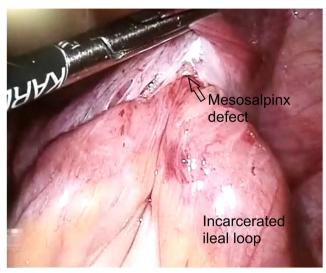

Fig. 2 Laparoscopic view of the incarcerated intestinal loop within the right mesosalpinx defect

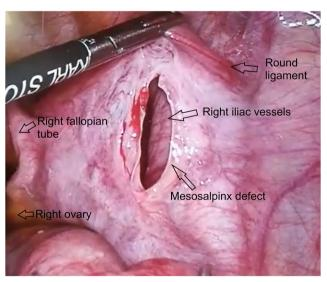

Fig. 3 Laparoscopic view of the right mesosalpinx defect after reduction of the incarcerated intestinal loop



Acknowledgements Special thanks go to Annalisa Gallina MD from the Radiology Department of our institution, for the acquisition and elaboration of radiologic images.

Author Contribution Carolina Castro Ruiz: Study design, clinical data acquisition and literature search, study draft, and review and approval of the final draft. She is accountable for all aspects of the study.

Maurizio Zizzo: Study design, clinical data acquisition and literature search, and review and approval of the final draft. He is accountable for all aspects of the study.

Valerio Annessi: Contribution to the conception of the study, revising, and approval of the final draft. He is accountable for all aspects of the study.

Declarations

Conflict of Interest All authors disclose any financial and personal relationship with other people or organizations that could bias the present paper.

Informed Consent Written informed consent was obtained from the patient for publication of this case report and accompanying images. A copy of the written consent is available for review by the Editor-in-Chief of this journal on request.

Open Access This article is licensed under a Creative Commons Attribution 4.0 International License, which permits use, sharing, adaptation, distribution and reproduction in any medium or format, as long as you give appropriate credit to the original author(s) and the source,

provide a link to the Creative Commons licence, and indicate if changes were made. The images or other third party material in this article are included in the article's Creative Commons licence, unless indicated otherwise in a credit line to the material. If material is not included in the article's Creative Commons licence and your intended use is not permitted by statutory regulation or exceeds the permitted use, you will need to obtain permission directly from the copyright holder. To view a copy of this licence, visit http://creativecommons.org/licenses/by/4.0/.

References

- H. Demir, B. Scoccia. Internal Herniation of Adnexa Through a Defect of the Broad Ligament: Case Report and Literature Review, J. Minim. Invasive Gynecol 2010;17:110–112. https://doi.org/10. 1016/j.jmig.2009.10.002.
- R. Bangari, D. Uchil. Laparoscopic management of internal hernia of small intestine through a broad ligament defect, J. Minim. Invasive Gynecol 2012;19:122–124. https://doi.org/10.1016/j.jmig.2011.09. 001.
- P. Guillem, C. Cordonnier, F. Bounoua, P Adams, G Duval. Small bowel incarceration in a broad ligament defect. Surg Endosc 2003;17:161.

Publisher's Note Springer Nature remains neutral with regard to jurisdictional claims in published maps and institutional affiliations.

