CLINICAL STUDY



Clinical characteristics and prognostic factors of adult patients with pilocytic astrocytoma

Maximilian J. Mair¹ · Adelheid Wöhrer² · Julia Furtner³ · Anika Simonovska¹ · Barbara Kiesel⁴ · Stefan Oberndorfer⁵ · Karl Ungersböck⁶ · Christine Marosi¹ · Felix Sahm⁷ · Johannes A. Hainfellner² · Karl Rössler⁴ · Matthias Preusser¹ · Georg Widhalm⁴ · Anna S. Berghoff¹

Received: 10 February 2020 / Accepted: 18 April 2020 / Published online: 27 April 2020 © The Author(s) 2020

Abstract

Introduction Pilocytic astrocytoma (PA) is the most common primary brain neoplasm in children and treated in curative intent with gross total resection (GTR). However, PA is rare in adults, resulting in limited knowledge on the natural clinical course. This study aimed to describe the clinical course and identify prognostic factors of adult patients with PA.

Methods 46 patients ≥ 18 years at diagnosis of PA and neurosurgical resection or biopsy between 2000 and 2018 were identified from the Neuro-Biobank of the Medical University of Vienna. In two cases with differing histopathological diagnosis at recurrence, DNA methylation analysis was performed using Illumina Infinium HumanMethylation850 BeadChip (850 k) arrays and the Molecular Neuropathology classifier. Clinico-pathological features were correlated with patient outcomes. Results Median age at diagnosis was 32.5 years (range: 19–75) and median Ki67 proliferation index was 2.8% (0.5–13.4%). Tumor location significantly correlated with resectability (p < 0.001). Tumor progression or recurrence was observed in 9/46 (19.6%) patients after a median follow up time of 53.0 months (range 0.5–300). 5-year overall and progression-free survival rates were 85.3% and 70.0%, respectively. 2/9 (22.2%) patients presented with histological changes in the recurrent tumor specimen. In detail, methylation classification redefined the histological diagnosis to anaplastic astrocytoma with piloid features and glioma in one patient, each. Age > 40 and higher body mass index (BMI) were associated with impaired

Conclusions Tumor recurrence or progression in adult PA patients was higher than the one reported in pediatric patients. Higher age and BMI were associated with impaired prognosis.

Keywords Pilocytic astrocytoma · Adult · Low-grade glioma · Primary CNS tumor

- ☐ Georg Widhalm georg.widhalm@meduniwien.ac.at
- Division of Oncology, Department of Medicine I, Medical University of Vienna, Vienna, Austria

progression-free and overall survival (p < 0.05).

- Division of Neuropathology and Neurochemistry, Department of Neurology, Medical University of Vienna, Vienna, Austria
- Department of Radiology and Biomedical Imaging, Medical University of Vienna, Vienna, Austria
- Department of Neurosurgery, Medical University of Vienna, Waehringer Guertel 18-20, 1090 Vienna, Austria

- Department of Neurology, University Clinic of St. Pölten, St. Pölten, Austria
- Department of Neurosurgery, University Clinic of St. Pölten, St. Pölten, Austria
- Department of Neuropathology, Institute of Pathology, Ruprecht-Karls University Heidelberg, and Clinical Cooperation Unit Neuropathology, German Consortium for Translational Cancer Research (DKTK), German Cancer Research Center (DKFZ), Heidelberg, Germany



Introduction

Pilocytic astrocytomas (PA) occur with an age-adjusted incidence rate of 0.91/100,000 per year and are the most common primary central nervous system tumor in children and adolescents [1]. In young adults, the incidence declines as PA account for only 0.8% of CNS tumors in patients older than 19 years in contrast to 11.4% in 0-19 years-old patients [1]. In the current WHO classification of Central Nervous Tumours, PA are classified as grade I tumors with a characteristically well-circumscribed growth pattern [2]. In consequence, gross total resection (GTR) is the main treatment approach to achieve cure in pediatric as well as adult patients. 10-year overall survival after GTR reaches more than 90% in the pediatric population [3]. So far only limited data on the prognostic assessment of adult PA patients exists, as most series were rather small and frequently did not include patients aged > 50 years. Indeed, the prognostic value of GTR, age and locations was controversially discussed based on previously published small series and population-based studies [4–7]. In line, the application of adjuvant therapy approaches including radiation in case of incomplete resection was a matter of debate in adult PA patients. Further insights on prognostic assessment in adult PA patients are needed to ensure precise selection. Therefore, we aimed to analyze a broader pattern of clinical factors and the association with clinical course in a large adult PA cohort treated at a tertiary care center.

Methods

Patient cohort

Patients aged ≥ 18 years at diagnosis and histological confirmation of pilocytic (PA) or pilomyxoid astrocytoma (PMA) and treated between 2000 and 2018 were identified from the Neuro-Biobank of the Medical University of Vienna. Histological diagnosis was confirmed by a boardcertified neuropathologist. Clinical data were collected by chart review. Pre-operative resectability (resectable or unresectable) was estimated from two board-certified neurosurgeons (K.R., G.W.) based on preoperative imaging. Invasion of tumor tissue into neighboring structures was retrieved from surgical reports. The extent of surgical resection was obtained from postoperative imaging. Recorded symptoms included new-onset headache, visual disturbances, symptoms of elevated intracranial pressure (ICP), vertigo, motoric and sensory deficits, psychiatric symptoms such as personality changes or mood-related

symptoms, seizures, ataxia and speech disturbances. Highly symptomatic disease was defined by presence of at least 3 of the above-mentioned symptoms. Patient data were collected in a password-secured database (FileMaker Pro® Advanced 17, FileMaker Inc., Santa Clara, CA, USA) and were handled anonymously.

Tissue-based analysis

Formalin-fixed, paraffin-embedded (FFPE) tumor tissue blocks were cut with a regular microtome for further immunohistochemical and methylation analysis. Immunohistochemistry for Ki67 was performed by an automated slide processing system (Autostainer Plus Link, Dako, Glostrup, Denmark; MIB-1/clone M7240, Dako) as previously described [8]. The Ki67 proliferation index was obtained by counting 500 cells in the most densely stained area and is given as a percentage (0–100%). Methylation analysis was performed of samples with resection at recurrence and differing histological features as compared to the first resection. DNA extracted from FFPE tissue was analyzed as described previously using Illumina Infinium HumanMethylation850 BeadChip (850 k) arrays (Illumina, San Diego, CA, USA) [9]. Samples were classified using the previously published Molecular Neuropathology classifier [10].

Statistical analysis

Overall survival (OS) was calculated as the time span between first radiological diagnosis and all-cause death or last follow up for patients that were still alive. Progression-free survival (PFS) was defined as the time from first radiological diagnosis to progression/recurrence or all-cause death or last follow up, where the date of progression was retrieved from the first radiological report expressing the suspicion of tumor recurrence or progression. Chi square test and Fisher's exact test were applied as appropriate. Survival estimates were calculated using the Kaplan Meier method and survival differences between groups were analyzed by applying the log-rank test. Results were considered significant at a p-value of < 0.05. Cases with missing data were excluded from the respective analyses. As the purpose of this exploratory study was the generation of hypotheses, no adjustment for multiple testing was applied [11]. Statistical analysis was performed using IBM SPSS Statistics 25 (IBM, Armonk, NY, USA) and GraphPad Prism 8 for Mac (La Jolla, CA, USA).



Results

Patients' characteristics

46 patients with a median age of 32.5 years (range: 19–75 years) at diagnosis were included in this study. Notably, 7/46 (15.2%) patients were aged 50 years or older at time of diagnosis. 26/46 (56.5%) patients were male, while 20/46 (43.5%) were female, with a resulting male-to-female ratio of 1.3:1. Of note, there were no patients with a confirmed diagnosis of a genetic syndrome such as neurofibromatosis. Table 1 summarizes further patients' characteristics.

Symptomatic burden of adult pilocytic astrocytoma patients

Median Karnofsky Performance Scale (KPS) at diagnosis was 90% (range: 70–100%). Most patients presented with new-onset headache (30/46, 65.2%), followed by visual disturbances (16/46, 34.8%), symptoms of elevated ICP (13/46, 28.3%), vertigo (13/46, 28.3%), motoric deficits (9/46, 19.6%), sensory symptoms (8/46, 17.4%), psychiatric symptoms (6/46, 13.3%), seizures (4/46, 8.7%), ataxia (4/46, 8.7%) and speech disturbances (2/46, 4.3%). 17/46 patients (37.0%) presented with highly symptomatic disease.

Ki67 proliferation index in pilocytic astrocytoma patients

The Ki67 proliferation index could be evaluated in 35/46 (76.1%) patients, with a median of 2.8% (range: 0.5–13.4%). No correlation between age at diagnosis and Ki67 proliferation index was observed (Spearman's r = -0.041, p = 0.814).

Tumor location and resectability in adult pilocytic astrocytoma patients

Preoperative imaging was available for further analysis in 34/46 (73.9%) patients, as in the other patients preoperative imaging was performed not in the center and therefore not available for the analysis. 20/34 (58.8%) patients presented with supratentorial location, while infratentorial lesions were observed in 14/34 (41.2%) patients. Among the supratentorial located lesions, 8/34 (17.4%) tumors were located in the optic nerve with hypothalamic involvement, 4/34 (17.4%) in the optic nerve without hypothalamic involvement and 8/34 (17.4%) in the cerebral hemispheres. Most infratentorial lesions were located in the cerebellar hemispheres (6/34, 17.6%), followed by cerebellar lesions with involvement of the brainstem (5/34, 14.7%) and lower

brainstem/spinal lesions (3/34, 8.8%, Fig. 1a). Location did not correlate with symptomatic burden (p = 0.937, Fisher's exact test).

Based on pre-operative imaging, resectability could be assessed in 34/46 (73.9%) patients. Gross total resection (GTR) was judged possible in 20/34 (58.8%) patients, while 14/34 (41.2%) lesions were already pre-surgically classified as unresectable. All tumors in the cerebral and cerebellar hemispheres, 3/5 (40.0%) tumors located in the cerebellar/brainstem, 2/4 (50.0%) tumors in the optic nerve and 1/8 (12.5%) in the optic nerve with hypothalamic involvement were classified as resectable. All tumors in the lower brain stem/spinal region were assessed as unresectable. In consequence, tumor localization correlated with resectability (p<0.001, Fisher's exact test, Fig. 1b).

Clinical course of pilocytic astrocytoma patients

All patients underwent histological confirmation of PA either by primary resection or biopsy. Postoperative imaging for the evaluation of the extent of resection was available in 32/46 (69.6%) patients. GTR was achieved in 18/32 (56.3%) patients. In 2 patients, GTR was possible based on pre-operative imaging but no postoperative imaging to judge the extent of resection was available. STR was achieved in 1/32 (3.1%) patients. An extended biopsy was performed in 5/32 (15.6%), while stereotactic biopsies were obtained in 8/32 (25.0%) patients. Extents of resection according to tumor location are given in Fig. 1c. GTR could be achieved in 18/18 cases where the lesion had been classified as resectable based on preoperative imaging. In none of the patients undergoing resection, invasion of tumor tissue into neighboring structures was documented in surgery reports. None of the included patients received adjuvant radiotherapy or chemotherapy after surgery.

Local recurrence of totally resected PA (as estimated by the resecting neurosurgeon) was seen in 1/25 (4%) patients where GTR was performed, while progression of incompletely resected or biopsied PA (as documented in surgery reports) was observed in 7/18 (38.9%) patients. 3 patients experienced 2 or more tumor recurrences/progressions. One patient was lost to follow-up immediately after the diagnosis of tumor recurrence. The clinical course of patients with documented tumor progression is illustrated in Fig. 1d.

Treatment was initiated in all patients with PA recurrence/progression. 6/8 (75.0%) patients with recurrence/progression were re-resected and STR was achieved in 5/8 (62.5%) patients, whereas one patient was biopsied only. 2/8 (25.0%) patients were treated with gamma knife. Systemic therapy was applied in 2/9 (22.2%) patients as a salvage treatment after PA recurrence/progression. The used agents were vinblastine and bevacizumab in one patient and combined, temozolomide-based radio-chemotherapy in



 Table 1 Baseline and treatment characteristics

	n=46	%
Gender		
Male	26	56.5
Female	20	43.5
Age at diagnosis (years)		
Median (range)	32.5 (19–75)	
≤40	32	69.6
40–49	7	15.2
50–69	5	10.9
≥70	2	4.3
Histology		
Pilocytic astrocytoma (WHO Grade I)	44	95.7
Pilomyxoid astrocytoma (WHO Grade II)	2	4.3
Ki67 proliferation index at first diagnosis		
Median (range)	2.8% (0.5–13.4%)	
Karnofsky performance score at presentation	,	
Median (range)	90% (70–100%)	
BMI at presentation $(n=37)$	` ,	
Median (range)	22.84 (16.65–46.30)	
Symptoms at presentation	(,	
New-onset headache	30	65.2
Visual disturbances	16	34.8
Symptoms of elevated ICP	13	28.3
Vertigo	13	28.3
Motoric	9	19.6
Sensory	8	17.4
Psychiatric symptoms	6	13.0
Seizures	4	8.7
Ataxia	4	8.7
Speech disturbance	2	4.3
Symptomatic burden at presentation	_	
≤2 symptoms	29	63.0
>2 symptoms	17	37.0
Tumor location/resectability ^a	34	37.0
Optic nerve with hypothalamic involvement	8	23.5
Resectable	1	25.5
Unresectable	7	
Optic nerve without hypothalamic involvement	4	11.8
Resectable	2	11.0
Unresectable	2	
Cerebral hemispheres	8	23.5
Resectable	8	25.5
Unresectable	0	
Cerebellar hemispheres	6	17.6
Resectable	6	17.0
Unresectable	0	
Cerebellar with brainstem involvement	5	14.7
Resectable	3	14.7
Unresectable	2	
Lower brainstem/spinal	3	8.8
Resectable	0	0.0
Unresectable	3	



Table 1 (continued)

	n=46	%	
Primary resection	46	100.0	
Available postoperative imaging	32	69.6	
Gross total resection	18	39.1	
Subtotal resection	1	2.2	
Extended biopsy	5	15.6	
Biopsy	8	17.4	
Dexamethasone use at first diagnosis/perioperatively			
Yes	23	50.0	
No	9	19.6	
Unknown	14	30.4	
Treatments at first progression	8	17.4	
Primary resection	6	13.0	
Subtotal resection	5	10.9	
Biopsy	1	2.2	
Gamma knife radiosurgery	2	4.3	
Adjuvant radiochemotherapy	1	2.2	
Median follow up in months (range)	53.0 (0.5–300.1)		

MRI magnetic resonance imaging

^aOnly for patients with available preoperative imaging

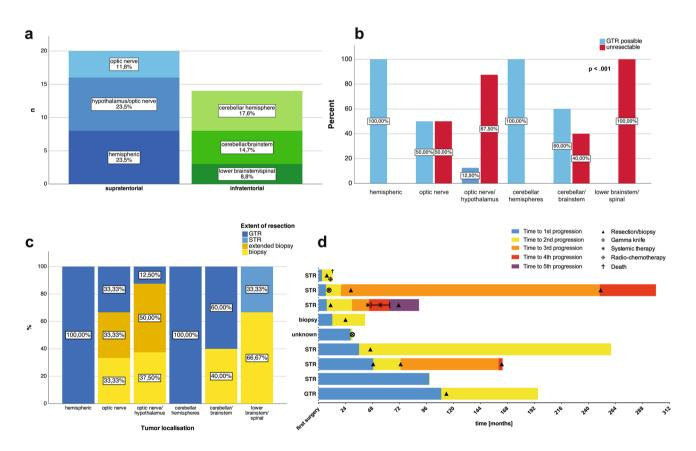

Fig. 1 Clinical characteristics of the described cohort. **a** Tumor localization. Percentages are based on the cohort with available preoperative imaging (n=34). **b** Resectability according to different tumor localisations (p<0.001, Fisher's exact test). **c** Extents of resection according to different tumor localisations. **d** Clinical course in

patients with tumor progression after first resection. Extents of resection are given as estimated by the resecting neurosurgeon. Timelines start at time of first surgery and end at last follow-up or death, unless specified otherwise



the patient diagnosed with glioblastoma in the recurrence setting.

In 2/9 (22.2%) patients with PA recurrence/progression the histological characteristics of the recurrent/progressive specimen differed from the initial diagnosis of PA. Recurrent/progressive tumor tissues were histologically classified as glioma (not otherwise specified) and glioblastoma in one patient each. Based on DNA methylation, histological classification was revised in both patients. Although initial diagnosis of PA was confirmed by the methylation classifier, the recurrent sample was classified as of glioma, not otherwise specified (NOS). In the second patient with changes in the histological characteristics, methylation classification yielded the diagnosis of anaplastic astrocytoma with piloid features.

Outcomes and survival analysis

The distribution of risk factors associated with prognosis in our cohort is illustrated in Fig. 2. Median PFS was 136.3 months and median OS was not reached after a median follow up of 53.0 months (Fig. 3a, b). Survival rates at 5 years were 85.3% and 70.0% for OS and PFS, respectively.

Univariate survival analyses are given in Table 2. Patients with an age over 40 had significantly shorter PFS (median PFS: 44.9 vs. n.r., p=0.046, log-rank test; Fig. 3c) and OS (136.3 vs. not reached; p<0.001; log-rank test; Fig. 3d) than younger individuals. Further, patients with a BMI higher than the median (> 22.84 kg/m²) had shorter PFS (PFS 99.4 months vs. n.r.; p=0.045, log-rank test, Fig. 3e) and OS (OS 136.3 months vs n.r.; p=0.038; log-rank test; Fig. 3f).

Of note, Ki67 proliferation index did not correlate with PFS (p=0.400) and OS (p=0.600).

Although not statistically significant, resectability was tendentially associated with higher PFS (n.r. vs. 99.4 months, p=0.052, Fig. 3g) and OS (n.r. vs. 136.3 months, p=0.107, Fig. 3h) as patients with unresectable lesions presented with a numerically shorter PFS and OS. Survival plots with respect to extent of resection and tumor location are given in Fig. 3i, j for PFS and OS, respectively. Median PFS was only reached in cerebellar/brain stem, non-GTR (79.9 months), lower brainstem/spinal, non-GTR (99.4 months) and optic, non-GTR (136.3 months) patients. Median OS was only reached in cerebellar/brain stem, non-GTR (79.9 months) and optic, non-GTR (136.3 months) patients. Statistical analysis was omitted due to small sample sizes.

Discussion

PA is a rare disease in adults, resulting in only limited knowledge on the clinical course and risk factors for tumor recurrence or progression. Here, we investigated the

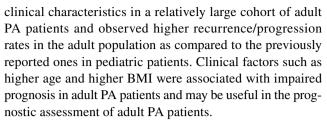

The recurrence/progression rate in the present adult PA cohort was 19.6% and thereby notably higher than the average recurrence rate of 10% reported in pediatric PA patients [12]. Indeed, also the median PFS time of 136.3 months was shorter than the one reported in children with PA [13]. Previous series including 10 to 127 adult PA patients reported median PFS times ranging from 16.5 months to > 178.8 months [4, 6, 14–18]. In the present cohort, age < 40 years was associated with improved PFS and OS. Clinical aggressive courses including leptomeningeal dissemination [19, 20], drop metastases [21] and even skeletal metastases were reported more frequently in adult PA patients [22]. The differences in the clinical course of adult and pediatric PA patients might be caused by different biological backgrounds [23, 24]. PI3K/AKT pathway alterations were more frequently observed in a cohort containing also adult patients and were associated with signs of anaplasia as well as with a clinically more aggressive behavior [24]. In the Surveillance, Epidemiology and End Results (SEER) program study, adults performed significantly worse compared to pediatric patients, even if cancer-specific survival was chosen as endpoint instead of all-cause mortality [7]. Despite the knowledge of increased recurrence risk in adult patients, the therapeutic concept of pediatric and adult patients does currently not differ. As in other glioma subtypes, gross-total resection was tendentially associated with improved prognosis, supporting that maximum safe neurosurgical resection should be performed in every patient with PA whenever possible. Of note, neurosurgical resectability and extent of resection depends on tumor site and invasion of the tumor into surrounding structures. In our cohort, all tumors located in the cerebral and cerebellar hemispheres were classified as resectable based on preoperative imaging, while all tumors in the lower brain stem were unresectable due to complex tumor location.

Adjuvant radiation after subtotal resection remains controversial, as the only so far conducted clinical trial did not include patients over 50 years and concentrated on patients with very favorable prognostic factors [25]. Other retrospective series indicate an added clinical benefit of radiation in case of unfavorable prognosis, however based on the limited available data, treatment decisions have to be made on an individual basis and should include tumor- and patient-specific parameters for prognostic assessment [17].

Histological transformation to diffuse lower-grade glioma or glioblastoma was observed in our adult PA cohort.



Fig. 2 Distribution of risk factors associated with prognosis in our cohort. a Age \leq and > 40 years at diagnosis in the entire cohort (n=46). b BMI (where available, n=38). c Extents of resection as determined by postoperative imaging (n=32, postoperative imaging not available in 14/46 patients)

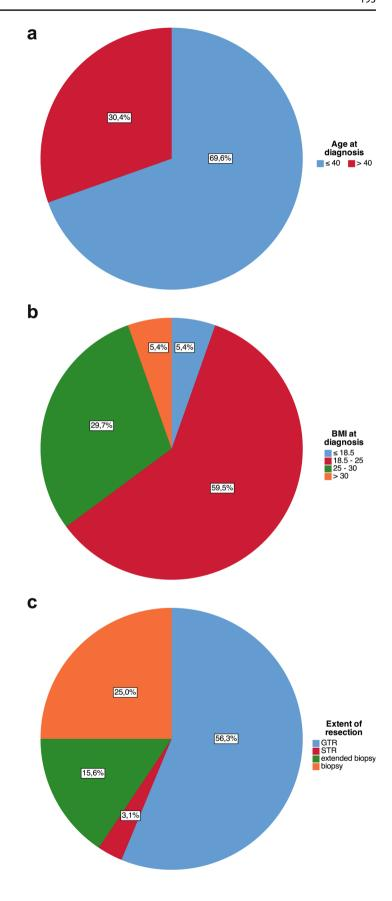



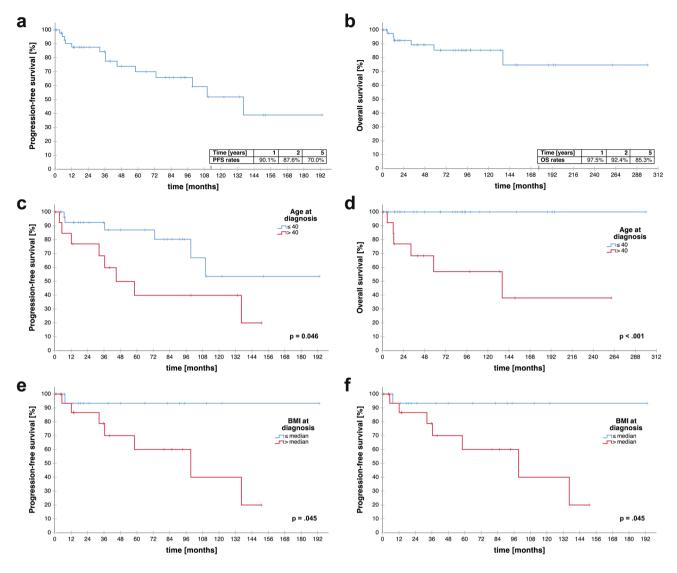

Fig. 3 Overall and progression-free survival analysis. **a** PFS and **b** OS of the entire cohort. **c**, **d** PFS/OS according to age at first diagnosis (\leq 40 versus>40 years). **e**, **f** PFS/OS according to BMI at first diagnosis (\leq median versus> median in the cohort). **g**, **h** PFS/OS

according to resectability (GTR achievable vs. unresectable). i, j PFS/OS according to tumor site and extent of resection. p-values are given as determined by the log-rank test

Similar cases of histological transformation were reported in both children and adults [26–30]. As the molecular drivers of transformation remain unknown, actual misdiagnosis due to impaired diagnostic possibilities and close histological resemblance of CNS tumors has to be considered [7]. The morphology-concentrated diagnostic approach in neuropathology is challenged by similar features in small tumor samples. Inclusion of objective molecular analysis is increasingly applied to ensure precise diagnosis [2, 10]. Here, methylation profiles were used to address these limitations of morphology-based diagnosis in order to provide a more accurate, objective diagnostic tool, allowing diagnosis also in smaller samples or in samples with unspecific histologic features [10]. Methylation profiles were shown to identify

distinct CNS tumor types, correlate with survival prognosis and even identified new tumor subtypes based on particular methylation profiles [9, 31]. Indeed, in the present cohort re-classification using the methylation pattern supported the initial PA diagnosis in the patient with histological change to glioma, not otherwise specified (NOS). In another patient, the diagnosis was reclassified to anaplastic astrocytoma with piloid features, as it was also observed previously where histological diagnoses of PA were reclassified to anaplastic PA, ependymoma, rosette-forming glioneuronal tumor or even diffuse midline glioma (H3K27M-mutant) or IDH-wildtype glioblastoma [10], underscoring the additional diagnostic potential of methylation classification in selected cases.



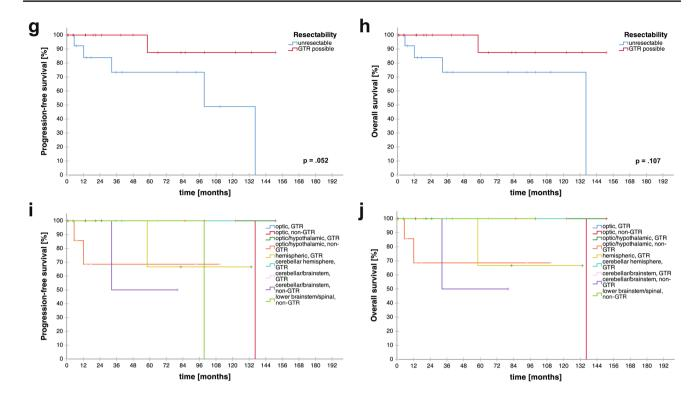

Fig. 3 (continued)

Table 2 Univariate survival analysis

Survival analysis (univariate)		Median PFS [months]	p value (log rank test)	Median OS [months]	p value (log rank test)
Gender	Male	73.0	0.060	n.r	0.240
	Female	136.3		136.3	
Age	≤40	n.r	0.046	n.r	< 0.001
	>40	44.9		136.3	
BMI	≤median	n.r	0.045	n.r	0.038
	> median	99.4		136.3	
KPS	>80	n.r	0.804	n.r	0.435
	≤80	136.3		n.r	
Symptoms	≤2	n.r	0.729	n.r	0.736
	>2	136.3		n.r	
Ki-67 proliferation index	≤2.6%	n.r	0.400	n.r	0.600
	> 2.6%	n.r		n.r	
Dexamethasone use at first diagnosis/resection	Yes	99.4	0.134	n.r	0.448
	No	n.r		n.r	
Tumor location	Supratentorial	136.3	0.945	136.3	0.509
	Infratentorial	n.r		n.r	
Resectability	GTR achievable	n.r	0.052	n.r	0.107
	Unresectable	99.4		136.3	

p values in bold indicate numbers below the level of significance (p < 0.05)

PFS progression-free survival, OS overall survival, n.r. not reached, BMI body mass index, KPS Karnofsky Performance Scale, GTR gross total resection, STR subtotal resection



Higher BMI at diagnosis was statistically associated with impaired PFS and OS in the present PA cohort. Higher BMI was previously reported as an independent prognostic factor in various extracranial cancer entities [32, 33] and in the context of brain tumors, as higher pre-diagnostic BMI was associated with impaired survival prognosis in patients suffering from high-grade glioma [34, 35]. The complex metabolic condition of obesity associated with hyperglycemia, insulin resistance and elevated release of fatty acids might promote growth signals resulting in enhanced tumor growth [36]. Further, adipose tissue-derived hormones (adipokines) might impact the immune system and thereby enhance tumor growth, further adding to the multiple interactions of obesity and tumor growth [37]. With regard to metabolic comorbidities, 3 patients in our cohort had a history of type 2 diabetes mellitus and 1 of them was diagnosed with hyperlipidemia, while no other metabolic conditions were reported in our cohort. As a proof of concept, calorie-restricted ketogenic diet was associated with tumor control in a preclinical glioblastoma model, supporting that metabolic conditions can impact CNS tumor cell growth [38]. However, given the potentially harmful consequences of diets during a cancer treatment, controlled exercise rather than dietary restrictions should be considered as an addition to the overall treatment plan [39, 40].

Certainly, the limitations of a retrospective singlecenter analysis have to be considered in the interpretation of the present data. Furthermore, due to the low patient number, multivariate survival analyses could not be performed. In addition, MRI data at diagnosis was not available for the whole cohort. Methylation analysis of cases with a change of histology at recurrence was not possible at initial samples due to low tumor cell content. Further in-depth investigation of driver mutations including the BRAFV600E status would be of interest, however we concentrated on clinical parameters as routine testing of BRAFV600E mutation was not available in out cohort. However, due to the rare occurrence of PA in adults, there are only limited reports describing the clinical course of PA in a non-pediatric cohort. Indeed, with 46 patients available for analysis, the present cohort is among the largest published so far. In contrast to previous studies, also patients > 50 years could be included in the analysis providing an important, clinically well characterized cohort to study prognostic parameters in adult PA patients. The population-based Surveillance, Epidemiology and End Results (SEER) program study could include as much as 865 patients, however the amount of clinical data is limited and the study therefore mainly concentrated on survival. Therefore, the observed correlations should be validated in an independent, ideally prospective multi-centric cohort.



Conclusion

Our study provides further insights into the clinical course of PA in adults treated at a tertiary care center. PA in adults seem to be characterized by a more aggressive clinical course compared to PA in pediatric patients. Malignant transformation can be observed occasionally and might impact the impaired prognosis of adult PA patients. We further support the importance of maximal safe resection in PA patients as non-resectable cases as determined by tumor location presented with higher recurrence/progression rates. BMI and age were associated with survival prognosis and might be considered for prognostic assessment of adult PA patients.

Acknowledgements Open access funding provided by Medical University of Vienna. This study was performed within the PhD thesis project of Maximilian Mair with the title "Clinical and immunological characteristics associated with lower-grade glioma prognosis" in the Clinical Neurosciences (CLINS) program at the Medical University of Vienna. We thank Irene Erber and Laura Dörner for excellent technical assistance and Thomas Rötzer for assistance in Ki-67 evaluation.

Author contributions Contribution to study design and its implementation: MJM, AW, JF, AS, BK, SO, KU, CM, FS, JAH, KR, MP, GW, ASB; Data analysis and interpretation: MJM, AW, JF, AS, BK, SO, KU, CM, FS, JAH, KR, MP, GW, ASB; Manuscript writing and editing: MJM, AW, JF, AS, BK, SO, KU, CM, FS, JAH, KR, MP, GW, ASB.

Funding This study was funded by an unrestricted research grant from Roche and the research budget of the Medical University of Vienna. Felix Sahm is a fellow of the Else-Kröner Excellence Program of the Else Kröner-Fresenius Stiftung (EKFS).

Compliance with ethical standards

Conflict of interest Anna Sophie Berghoff has research support from Daiichi Sankyo and honoraria for lectures, consultation or advisory board participation from Roche Bristol-Meyers Squibb, Merck, Daiichi Sankyo as well as travel support from Roche, Amgen and AbbVie. Matthias Preusser has received honoraria for lectures, consultation or advisory board participation from the following for-profit companies: Bayer, Bristol-Myers Squibb, Novartis, Gerson Lehrman Group (GLG), CMC Contrast, GlaxoSmithKline, Mundipharma, Roche, BMJ Journals, MedMedia, Astra Zeneca, AbbVie, Lilly, Medahead, Daiichi Sankyo, Sanofi, Merck Sharp & Dome, Tocagen. The following forprofit companies have supported clinical trials and contracted research conducted by MP with payments made to his institution: Böhringer-Ingelheim, Bristol-Myers Squibb, Roche, Daiichi Sankyo, Merck Sharp & Dome, Novocure, GlaxoSmithKline, AbbVie. Felix Sahm has received research support from Agilent, honoraria for speaker's bureau and travel support from Medac, Illumina and Agilent as well as honoraria for advisory board participation from AbbVie. Georg Widhalm received travel support from NX Development Corp. All other authors declare that they have no conflict of interest related to the present study.

Ethical approval This retrospective chart review study was performed in accordance with the ethical standards of the Ethics Committee of the Medical University of Vienna (Approval No. 1166/2019) and with the Helsinki Declaration of 1964 and its later amendments.

Open Access This article is licensed under a Creative Commons Attribution 4.0 International License, which permits use, sharing, adaptation, distribution and reproduction in any medium or format, as long as you give appropriate credit to the original author(s) and the source, provide a link to the Creative Commons licence, and indicate if changes were made. The images or other third party material in this article are included in the article's Creative Commons licence, unless indicated otherwise in a credit line to the material. If material is not included in the article's Creative Commons licence and your intended use is not permitted by statutory regulation or exceeds the permitted use, you will need to obtain permission directly from the copyright holder. To view a copy of this licence, visit http://creativecommons.org/licenses/by/4.0/.

References

- Ostrom QT, Gittleman H, Truitt G et al (2018) CBTRUS Statistical Report: primary brain and other central nervous system tumors diagnosed in the United States in 2011–2015. Neuro Oncol. https://doi.org/10.1093/neuonc/noy131
- Louis DN, Perry A, Reifenberger G et al (2016) The 2016 World Health Organization classification of tumors of the central nervous system: a summary. Acta Neuropathol 131:803–820. https://doi. org/10.1007/s00401-016-1545-1
- Georgakis MK, Karalexi MA, Kalogirou EI et al (2017) Incidence, time trends and survival patterns of childhood pilocytic astrocytomas in Southern-Eastern Europe and SEER, US. J Neurooncol 131:163–175. https://doi.org/10.1007/s11060-016-2284-9
- Nelson AJ, Zakaria R, Jenkinson MD, Brodbelt AR (2019) Extent of resection predicts risk of progression in adult pilocytic astrocytoma. Br J Neurosurg. https://doi.org/10.1080/02688 697.2018.1549315
- Stüer C, Vilz B, Majores M et al (2007) Frequent recurrence and progression in pilocytic astrocytoma in adults. Cancer 110:2799– 2808. https://doi.org/10.1002/cncr.23148
- Ye JM, Ye MJ, Kranz S, Lo P (2015) A 10 year retrospective study of surgical outcomes of adult intracranial pilocytic astrocytoma. J Clin Neurosci 21:2160–2164. https://doi.org/10.1016/j. jocn.2014.04.015
- Johnson DR, Brown PD, Galanis E, Hammack JE (2012) Pilocytic astrocytoma survival in adults: analysis of the surveillance, epidemiology, and end results program of the National Cancer Institute. J Neurooncol 108:187–193. https://doi.org/10.1007/s11060-012-0829-0
- Berghoff AS, Ilhan-Mutlu A, Dinhof C et al (2015) Differential role of angiogenesis and tumour cell proliferation in brain metastases according to primary tumour type: analysis of 639 cases. Neuropathol Appl Neurobiol 41:e41–e55. https://doi.org/10.1111/ nan.12185
- Sahm F, Schrimpf D, Stichel D et al (2017) DNA methylationbased classification and grading system for meningioma: a multicentre, retrospective analysis. Lancet Oncol 18:682–694. https:// doi.org/10.1016/S1470-2045(17)30155-9
- Capper D, Jones DTW, Sill M et al (2018) DNA methylationbased classification of central nervous system tumours. Nature 555:469–474. https://doi.org/10.1038/nature26000
- Bender R, Lange S (2001) Adjusting for multiple testing—when and how? J Clin Epidemiol 54:343–349. https://doi.org/10.1016/ S0895-4356(00)00314-0
- Saunders DE, Phipps KP, Wade AM, Hayward RD (2010) Surveillance imaging strategies following surgery and/or radiotherapy for childhood cerebellar low-grade astrocytoma. J Neurosurg Pediatr 102:172–178. https://doi.org/10.3171/ped.2005.102.2.0172
- Dodgshun AJ, Maixner WJ, Hansford JR, Sullivan MJ (2016) Low rates of recurrence and slow progression of pediatric pilocytic

- astrocytoma after gross-total resection: justification for reducing surveillance imaging. J Neurosurg Pediatr 17:569–572. https://doi.org/10.3171/2015.9.peds15449
- Ellis JA, Waziri A, Balmaceda C et al (2009) Rapid recurrence and malignant transformation of pilocytic astrocytoma in adult patients. J Neurooncol 95:377–382. https://doi.org/10.1007/s1106 0-009-9935-z
- Ryu HH, Jung TY, Lee GJ et al (2015) Differences in the clinical courses of pediatric and adult pilocytic astrocytomas with progression: a single-institution study. Child's Nerv Syst 31:2063–2069. https://doi.org/10.1007/s00381-015-2887-z
- Bell D, Chitnavis BP, Al-Sarraj S et al (2004) Pilocytic astrocytoma of the adult—clinical features, radiological features and management. Br J Neurosurg 18:613–616
- Ishkanian A, Laperriere NJ, Xu W et al (2011) Upfront observation versus radiation for adult pilocytic astrocytoma. Cancer 117:4070–4079. https://doi.org/10.1002/cncr.25988
- Theeler BJ, Ellezam B, Sadighi ZS et al (2014) Adult pilocytic astrocytomas: clinical features and molecular analysis. Neuro Oncol 16:841–847. https://doi.org/10.1093/neuonc/not246
- Figueiredo EG, Rosemberg S, Machado AGG et al (2005) Leptomeningeal dissemination of pilocytic astrocytoma at diagnosis in childhood: two cases report. Arq Neuropsiquiatr 61:842–847. https://doi.org/10.1590/s0004-282x2003000500025
- van der Wal EPJ, Azzarelli B, Edwards-Brown M (2003) Malignant transformation of a chiasmatic pilocytic astrocytoma in a patient with diencephalic syndrome. Pediatr Radiol 33:207–210. https://doi.org/10.1007/s00247-002-0828-y
- Obana WG, Cogen PH, Davis RL, Edwards MS (1991) Metastatic juvenile pilocytic astrocytoma. Case report. J Neurosurg 75:972–975. https://doi.org/10.3171/jns.1991.75.6.0972
- 22. Konar SK, Nandeesh BN, Sandhya M et al (2018) Pilocytic astrocytoma with spontaneous malignant transformation with intracranial and skeletal dissemination: case report and review of the literature. Br J Neurosurg. https://doi.org/10.1080/02688 697.2018.1472214
- Rodriguez FJ, Scheithauer BW, Burger PC et al (2010) Anaplasia in pilocytic astrocytoma predicts aggressive behavior. Am J Surg Pathol 34:147–160. https://doi.org/10.1097/PAS.0b013e3181 c75238
- Rodriguez EF, Scheithauer BW, Giannini C et al (2011) PI3K/ AKT pathway alterations are associated with clinically aggressive and histologically anaplastic subsets of pilocytic astrocytoma. Acta Neuropathol 121:407–420. https://doi.org/10.1007/s0040 1-010-0784-9
- Brown PD, Anderson SK, Carrero XW et al (2015) Adult patients with supratentorial pilocytic astrocytoma: long-term follow-up of prospective multicenter clinical trial NCCTG-867251 (alliance). Neuro-Oncol Pract 2:199–204. https://doi.org/10.1093/nop/npv03
- Zoeller GK, Brathwaite CD, Sandberg DI (2010) Malignant transformation of an optic pathway glioma without prior radiation therapy. J Neurosurg Pediatr 5:507–510. https://doi.org/10.3171/2009.12.peds09173
- Coelho J, Nunes S, Salgado D (2015) Spontaneous malignant transformation of a pilocytic astrocytoma of cerebellum. Child Neurol Open 2:1–5. https://doi.org/10.1177/2329048x14566813
- Sasaki T, Saito R, Kumabe T et al (2014) Transformation of adult cerebellar pilocytic astrocytoma to glioblastoma. Brain Tumor Pathol 31:108–112. https://doi.org/10.1007/s10014-013-0154-0
- Privett BJ, Liubinas SV, Tsui A et al (2011) Pilocytic astrocytoma with neoplastic gemistocytes undergoing spontaneous transformation to glioblastoma multiforme without prior radiotherapy. J Clin Neurosci 18:705–707. https://doi.org/10.1016/j.jocn.2010.09.005
- Kleinman GM, Schoene WC, Walshe TM 3rd, Richardson EPJ (1978) Malignant transformation in benign cerebellar



- astrocytoma. Case report. J Neurosurg 49:111–118. https://doi.org/10.3171/jns.1978.49.1.0111
- 31. Sturm D, Orr BA, Toprak UH et al (2016) New brain tumor entities emerge from molecular classification of CNS-PNETs. Cell 164:1060–1072. https://doi.org/10.1016/j.cell.2016.01.015
- 32. Greenlee H, Unger JM, LeBlanc M et al (2017) Association between body mass index and cancer survival in a pooled analysis of 22 clinical trials. Cancer Epidemiol Biomark Prev 26:21–29. https://doi.org/10.1158/1055-9965.EPI-15-1336
- Bhaskaran K, dos-Santos-Silva I, Leon DA et al (2018) Association of BMI with overall and cause-specific mortality: a population-based cohort study of 3.6 million adults in the UK. Lancet Diabetes Endocrinol 6:944–953. https://doi.org/10.1016/S2213-8587(18)30288-2
- 34. Siegel EM, Nabors LB, Thompson RC et al (2013) Prediagnostic body weight and survival in high grade glioma. J Neurooncol 114:79–84. https://doi.org/10.1007/s11060-013-1150-2
- Hopkins BD, Goncalves MD, Cantley LC (2016) Obesity and cancer mechanisms: cancer metabolism. J Clin Oncol 34:4277–4283. https://doi.org/10.1200/JCO.2016.67.9712
- Chambless LB, Parker SL, Hassam-Malani L et al (2012) Type 2 diabetes mellitus and obesity are independent risk factors for poor outcome in patients with high-grade glioma. J Neurooncol 106:383–389. https://doi.org/10.1007/s11060-011-0676-4

- 37. Gati A, Kouidhi S, Marrakchi R et al (2014) Obesity and renal cancer: role of adipokines in the tumor-immune system conflict. Oncoimmunology 3:1–8. https://doi.org/10.4161/onci.27810
- Mukherjee P, Augur ZM, Li M et al (2019) Therapeutic benefit of combining calorie-restricted ketogenic diet and glutamine targeting in late-stage experimental glioblastoma. Commun Biol 2:200. https://doi.org/10.1038/s42003-019-0455-x
- Lemke D, Pledl H-W, Zorn M et al (2016) Slowing down glioblastoma progression in mice by running or the anti-malarial drug dihydroartemisinin? Induction of oxidative stress in murine glioblastoma therapy. Oncotarget 7:56713–56725
- Levin GT, Greenwood KM, Singh F et al (2016) Exercise improves physical function and mental health of brain cancer survivors: two exploratory case studies. Integr Cancer Ther 15:190–196. https:// doi.org/10.1177/1534735415600068

Publisher's Note Springer Nature remains neutral with regard to jurisdictional claims in published maps and institutional affiliations.

