# ASTUTE CLINICIAN REPORT

# Phenotypic Variations of Cartilage Hair Hypoplasia: Granulomatous Skin Inflammation and Severe T Cell Immunodeficiency as Initial Clinical Presentation in Otherwise Well Child with Short Stature

Liza J. McCann • Jo McPartland • Dawn Barge • Lisa Strain • David Bourn • Eduardo Calonje • Julian Verbov • Andrew Riordan • George Kokai • Chris M. Bacon • Michael Wright • Mario Abinun

Received: 9 September 2013 / Accepted: 24 October 2013 / Published online: 12 November 2013 © Springer Science+Business Media New York 2013

**Abstract** We report a child with short stature since birth who was otherwise well, presenting at 2.8 years with progressive granulomatous skin lesions when diagnosed with severe T cell immunodeficiency. When previously investigated for short stature, and at the time of current investigations, she had no radiological skeletal features characteristics for cartilage hair hypoplasia, but we found a disease causing *RMRP* (RNase mitochondrial RNA processing endoribonuclease) gene mutation. Whilst search for HLA matched unrelated donor for haematopoietic

L. J. McCann Department of Paediatric Rheumatology, Alder Hey Children's NHS Foundation Trust, Liverpool, UK

J. McPartland · G. Kokai Department of Paediatric Pathology, Alder Hey Children's NHS Foundation Trust, Liverpool, UK

#### D. Barge

Regional Immunology Laboratory, Newcastle upon Tyne Hospitals NHS Foundation Trust, Newcastle upon Tyne, UK

L. Strain · D. Bourn · M. Wright Northern Molecular Genetics Service, Newcastle upon Tyne Hospitals NHS Foundation Trust, Newcastle upon Tyne, UK

## E. Calonje

St John's Institute of Dermatology, St Thomas' Hospital, London, UK

J. Verbov Department of Paediatric Dermatology, Alder Hey Children's NHS Foundation Trust, Liverpool, UK

## A. Riordan

Department of Paediatric Infectious Diseases, Alder Hey Children's NHS Foundation Trust, Liverpool, UK

🖄 Springer

stem cell transplantation (HSCT) was underway, she developed rapidly progressive EBV-related lymphoproliferative disorder requiring laparotomy and small bowel resection, and was treated with anti-B cell monoclonal antibody and eventually curative allogeneic HSCT. Screening for *RMRP* gene mutations should be part of immunological evaluation of patients with 'severe and/ or combined' T cell immunodeficiency of unknown origin, especially when associated with short stature and regardless of presence or absence of radiological skeletal features.

C. M. Bacon

Department of Cellular Pathology, Newcastle upon Tyne Hospitals NHS Foundation Trust, Newcastle upon Tyne, UK

C. M. Bacon Northern Institute for Cancer Research, Newcastle University, Newcastle upon Tyne, UK

M. Wright Institute of Genetic Medicine, Newcastle University, Newcastle upon Tyne, UK

## M. Abinun

Department of Paediatric Immunology, Newcastle upon Tyne Hospitals NHS Foundation Trust, Newcastle upon Tyne, UK

M. Abinun Institute of Cellular Medicine, Newcastle University, Newcastle upon Tyne, UK

M. Abinun (🖂) Royal Victoria Infirmary, Old COPD Office Block, Queen Victoria Rd, Newcastle upon Tyne NE1 4LP, UK e-mail: mario.abinun@ncl.ac.uk Keywords Cartilage-hair hypoplasia · granulomatous inflammation · RNase mitochondrial RNA processing endoribonuclease · severe T cell immunodeficiency · EBV driven lymphoproliferative disease

### Abbreviations

CHH	Cartilage-hair hypoplasia
RNA	Ribonucleic acid
RMRP	RNA component of the mitochondrial RNA
	processing
CID	Combined immunodeficiency
HSCT	Haematopoietic stem cell transplantation
EBV	Epstein–Barr virus
LPD	Lymphoproliferative disorder
BCG	Bacillus Calmette-Guerin
ESR	Erythrocyte sedimentation ratio
CRP	C reactive protein
Ig	Immunoglobulin
DNA	Deoxyribonucleic acid
ENA	Extractible nuclear antigen
VCA	Virus capsid antigen
CMV	Cytomegalovirus
VZV	varicella zoster virus
CD	Cluster of differentiation
TCR	T cell receptor
PCR	Polymerase chain reaction
HHV	Human herpes virus
HLA	Human leukocyte antigen
URD	Unrelated donor
GvHD	Graft versus host disease
TNF	Tumour necrosis factor

## Introduction

Cartilage-hair hypoplasia (CHH) (MIM #250250) is a rare autosomal recessive syndrome characterized by clinical features of metaphyseal dysplasia (short-limbed dwarfism) and light-coloured hypoplastic hair, bone marrow failure, defective spermatogenesis, an increased risk of Hirschsprung disease and malignancies, and variable degree of immunodeficiency [1]. CHH is caused by mutations of the untranslated *RMRP* gene, which encodes for the RNA component of the mitochondrial RNA processing (*RMRP*) endoribonuclease complex. Disease-causing mutations in *RMRP* result in disruption of ribosomal processing and cell cycle progression in rapidly dividing cells such as lymphocytes and chondrocytes, thus explaining the pleiotropy of clinical manifestations [2–4].

Despite individual variability, it has been recently shown that functional lymphocyte abnormalities are an integral component of CHH, with defects in thymic generation of T lymphocytes and in peripheral T-cell proliferation, cell cycle control, and activation-induced cell death [5]. In patients with clinical and laboratory features of (severe) T cell and/or combined immunodeficiency (CID) such as failure to thrive, recurrent severe infections (bacterial, fungal, viral), lymphopaenia with absent/low 'naïve' T cells and/or T cell function [5, 6], allogeneic haematopoietic stem cell transplantation (HSCT) is the only curative treatment, although the skeletal abnormalities and the growth failure remains unaffected [7].

Here we report progressive granulomatous inflammation as a leading clinical presentation of CHH due to *RMRP* gene mutation in an otherwise well child with short stature since birth, but no radiological features of skeletal dysplasia, associated with severe T cell immunodeficiency resulting in EBVrelated lymphoproliferative disease (LPD), eventually cured by allogeneic HSCT.

## **Case Report**

A 2 year 8 month female, the first child of unrelated Caucasian parents, presented with a 12 months history of initially small painless erythematous lesion affecting the right arm, gradually progressing in size (Fig. 1a–b), and a smaller lesion on the right leg. Except for recent ear infection with fever (38.6 °C), there was no history of infections, bowel symptoms, foreign travel or exposure to mycobacteria (tuberculosis). She was fully vaccinated (except BCG), and had been previously investigated for persistent short stature since birth (height <0.4th percentile with mid-parental height of 50th percentile; weight 2nd percentile) but no underlying reason was found. She was short but proportionate, with fine blond hair, and with normal nails, teeth, body lanugo hair and sweating.

Initial investigations revealed raised inflammatory markers (ESR 96 mm/h; CRP 131 mg/l), significant neutropaenia (ANC 0.01-0.11×10e9/L), non-haemolytic anaemia (Hb 8.6 g/l, negative direct Coombs test, normal serum bilirubin), variable lymphopaenia (3.3-1.95×10e9/L), elevated serum immunoglobulin (Ig) M (4.62 g/l; range 0.5-2.0), and negative antinuclear, double stranded-DNA, ENA and antineutrophil antibodies. Bacterial, mycobacterial and fungal cultures (blood, skin) were negative, and viral serology nondiagnostic (positive EBV VCA IgM and IgG, CMV IgG, and negative VZV IgG and Parvovirus B19 IgM and IgG). Chest and bone (skeletal survey) radiography and abdominal ultrasound were normal. Bone marrow aspiration and biopsy (trephine) showed somewhat reduced erythroid series, and a reactive picture with significant left shift and good myeloid activity with increased numbers of eosinophils, although with a lack of maturation. The initial skin biopsy (Fig. 1c-e) demonstrated CD3+ lymphocyte infiltrate and a T cell clone by T cell receptor (TCR) gene rearrangement analysis; EBV in-situ hybridization was negative as were mycobacterial PCR and fungal stains.

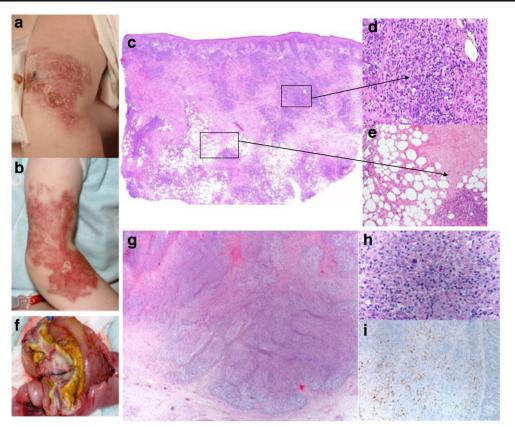

Fig. 1 Granulomatous lesions (skin) and EBV lymphoproliferative disorder (small bowel). Right arm, cutaneous granulomatous lesion: **a** initial; **b** after 6 months progression. Histopathology, skin biopsy: **c** Prominent focally diffuse dermal and subcutaneous lympho-histiocytic infiltrate suggesting lymphoma; **d** Poorly formed granulomas, composed of epithelioid histiocytes; **e** Focal areas of necrosis in the subcutaneous tissue. Resected 17 cm of small bowel, EBV-LPD: **f** Lobulated, ulcerated, partially necrotic tumour (4 cm in diameter); **g** Tumorous mass: small intestine containing diffuse infiltrate/sheets of atypical large centroblastic lymphoid cells amongst which are scattered larger, more pleomorphic forms; background of small reactive lymphocytes, macrophages, scattered eosinophils and plasma cells. **h** High power: Hodgkin/Reed–

Further immunological investigations showed normal neutrophil oxidative burst and protective antibody titres to haemophilus influenzae type b (1.0 mg/l; range 1.0–20), tetanus (0.66 IU/ml; range 0.1–10) and pneumococcus (>0.35 mcg/l for 11/13 tested strains). However, she was found to have severe T cell immunodeficiency (Table I, Fig. 2) and viral infections (by PCR, EBV  $5.5 \times 10e4$  and HHV6  $2 \times 10e3$  (copies/ml) in blood, sapovirus in stool, adenovirus in nasal swab, and few EBVpositive cells were detected in the second skin biopsy).

Based on the features of short stature since birth, severe T cell immunodeficiency and unusual granulomatous skin inflammation, in spite of normal bone radiography (Fig. 3), we searched for disease-causing mutations in the *RMRP* gene. Compound heterozyosity for a 13 bp duplication in the promoter (g.-26\_-14 dup TACTACTCTGTGA) inherited from the mother (new mutation) and a nucleotide substitution

Sternberg cells set singly in a mixed inflammatory background with numerous eosinophils. **i** Immunohistochemical staining: centroblastic and pleomorphic B cells (express CD20, Pax5, CD30 and MUM1), most are cyclin D1-negative but several aggregates of positive cells morphologically suggestive of atypical lymphoid cells are present throughout. EBV-EBER in situ hybridisation shows strong widespread positivity; the pleomorphic cells express EBV-LMP1. The Ki67 proliferation fraction is high (approximately 80 %). Staining for CD2, CD3 and CD5 highlights the reactive T-cell population. In situ hybridisation of immunoglobulin light chains shows the plasma cells to be polytypic. *EBV-EBER* EBV-encoded RNA, *EBV-LMP1* EBV-latent membrane protein 1, *CD* cluster of differentiation

(g.4C>T) close to the transcription initiation site inherited from the father (previously reported) confirmed the diagnosis (2,3). The severe T cell immunodeficiency and persistent EBV viraemia were indications for HSCT. However, before an unrelated (URD) donor was identified she developed abdominal pain and distension, fever and raised CRP (150 mg/l). Exploratory laparotomy revealed an ileal tumorous mass (Fig. 1f) which was resected and confirmed to be EBVrelated diffuse large B-cell lymphoma (Fig. 1g-i). She was treated with anti-B cell monoclonal antibody (rituximab), and in June 2012 received 11.1×10e6/kg CD34+ peripheral blood stem cells from a 10/10 HLA matched URD after conditioning with alemtuzumab, treosulfan and fludarabine. Engraftment was uneventful (platelets day + 11; neutrophils day + 15) resulting in 100 % donor chimaerism. Complications post-HSCT included transient grade 2 acute (skin, gut) graft versus

Table I	Immunologic	parameters I: a/Peri	pheral blood lymr	hocyte markers a	and b/Mitogen s	timulated T cell proliferation
---------	-------------	----------------------	-------------------	------------------	-----------------	--------------------------------

Age	2.8 year	3 year (Post-rituximab)	(NV)
a/Lymphocytes (cells/µl)	3602	909	(2-8000)
CD3+T cells (cells/µl)	1885	721	(900-4500)
CD3+/CD8+T cells (cells/µl)	714	250	(300–1600)
CD3+/CD4-/CD45RA+/CD27+ (% T cells)	4 %	6 %	
CD3+/CD4-/CD45RA+/CD27+ (cells/µl)	75	43	
CD3+/CD4-/CD45RA+/CD27- (% T cells)	0	0	
CD3+/CD4+T cells (cells/µl)	459	243	(500-2400)
CD3+/CD4+/CD45RA+/CD27+ (% T cells)	<1 %	<1 %	
HLA-DR+/CD3+T cells (% T cells)	50 %	26 %	
T cell receptor alpha/beta (% T cells)	43 %	n/a	
T cell receptor gamma/delta (% T cells)	57 %	n/a	
CD19+B cells (cells/µl)	1064	0	(200–2100)
CD19+CD27-IgD+ (% B cells)	71 %	n/a	
CD19+CD27+IgD+ (% B cells)	22 %	n/a	
CD19+CD27+IgD- (% B cells)	4 %	n/a	
CD3-/CD56+/CD16+ NK cells (cells/µl)	615	172	(100–1000)
MHC class I and II expression	Normal		
CD40 expression on B cells	Normal		
b/Mitogen stimulated T cell proliferation			(Control)
Background (cpm)	2695		(2741)
РНА	6429		(165591)
Anti-CD3	106910		(142813)
PMA+Ionophore	67039		(154643)

(CD3+/CD4+/CD45RA+/CD27+)—markers for 'naïve' CD4+T cells; (CD3+/CD4-/CD45RA+/CD27+)—markers for 'naïve' CD8+ (CD4-)T cells; (CD3+/CD4-/CD45RA+/CD27-)—markers for "effector" CD8+ T cells

Profound T cell deficiency is demonstrated by complete absence of CD4+ naïve T cells and very low numbers of CD8+ 'naïve' T cells, so that most of the present T cells are of the memory population. This is confirmed by the functional in vitro tests of T cell proliferation showing strikingly reduced proliferation to PHA, but preserved capacity to proliferate to anti-CD3 and PMA mitogens. No antigen-specific T cell proliferation assays were performed. Severe T cell dysregulation is demonstrated by inverted CD4+/CD8+ ratio, very high percentage of 'activated' (CD3+/HLA-DR+) T cells, moderate oligoclonality of T lymphocytes expressing TCR-alpha/beta (as shown in Fig. 2), with unusually high proportion of T lymphocytes expressing TCR-gamma/delta (usually <10 %) (no clonality studies of this cell population were performed). Some of these features may be due to the chronic viral (EBV) infection, although there is a complete lack of the 'effector' CD8+ T cell population (CD45RA+/CD27-) which would otherwise be expected to be expanded

*CD* cluster of differentiation; *NK* natural killer; *HLA* human leukocyte antigen; *MHC* major histocompatibility complex; *PHA* phytohaemmaglutinin; *PMA* pokeweed mitogen; *cpm* counts per minute; *IL* interleukin

host disease (GvHD) at 3 weeks, treated with corticosteroids and TNF-alpha blocking agent (infliximab), autoimmune cytopenias (Coombs positive haemolytic anaemia, thrombocytopaenia and neutropaenia) at 3 months, treated with corticosteroids, immunomodulatory high-dose intravenous Ig (IVIg) and rituximab, and viral reactivation and/or new infections (parainfluenza III, adenovirus, HHV6, rhinovirus, coronavirus, norovirus) of which only persistent HHV6 viraemia (10e4–10e5/ml) and biopsy-proven enterocolitis needed treatment (ganciclovir, valganciclovir, foscarnet). One year post-HSCT she is well with markedly receded granulomatous skin lesions, only on IVIg substitution and azithromycin prophylaxis. Chimaerism remains 100 % donor in myeloid, T and B cell lineages, she has normal numbers of naïve 'early thymic emigrant' T cells, in vitro proliferation to PHA, and emerging B cells and serum IgM post-rituximab.

# Discussion

The clinical features of CHH are more heterogeneous than usually thought [1, 2], with marked variability of immunological phenotype [5, 6, 8] and radiographic features [9]. Importantly for the diagnostic process, as illustrated by our case, the Fig. 2 Immunologic parameters II: TCR V-beta family pattern. Skewed usage of TCR V-beta family, with increased number of expansions seen in the CD4+ population, and increased number and size of expansions in the CD4- (CD8+) population. See Table Legend for further explanation. *CD* cluster of differentiation, *TCR* T cell receptor

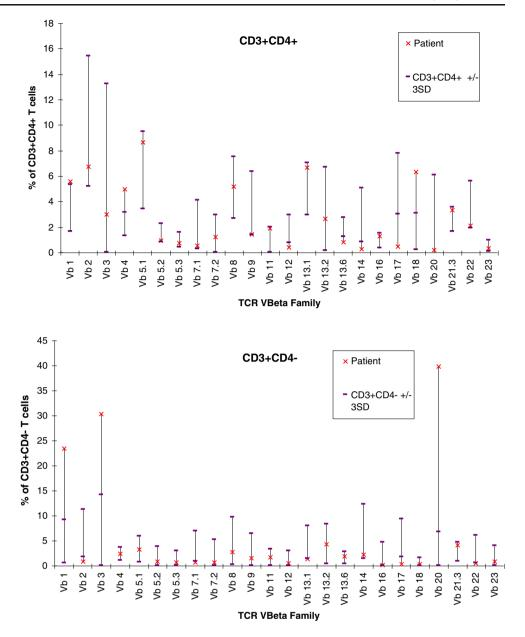

characteristic skeletal abnormalities should not always be expected to be present, particularly in early childhood [9, 10]. Bone marrow failure is common, as in our patient, with hypoplastic anaemia reported in ~80 %, lymphopaenia in ~60 %, and neutropaenia in ~25 % of patients [11].

Skin granulomatous inflammation can be caused by infections (mycobacteria in particular), inflammatory conditions (sarcoidosis, inflammatory bowel disease, Blau syndrome etc.), but may also be a feature of primary immunodeficiency disorders associated with marked immune dysregulation such as common variable immunodeficiency, chronic granulomatous disease, combined/T cell immunodeficiency, etc. [reviewed in 12]. Omenn syndrome has been reported in patients with *RMRP* mutations [13], and a variety of patients classified as 'short-limbed skeletal dysplasia with combined immunodeficiency' (MIM 200900) presented with skin features such as ectodermal dysplasia [14] and granulomatous lesions [15]. Moshous et al. described inflammatory granulomas as a new clinical feature in 4 out of a series of 21 patients with CHH [16], and a further case of extensive granulomatous lesions was reported recently in a foetus [17]. Similar to ours, these 5 patients with proven *RMRP* mutation had severe CD4 T cell lymphopaenia [16, 17]. Even in otherwise clinically 'mild' phenotype [10], severe T cell lymphopaenia should not be undermined. Our patient clearly demonstrated one of the hallmarks of severely impaired T cell immunity due to *RMRP* mutation, the poor handling of the herpes family of viruses, with development of life-threatening EBV-related LPD [1, 5].

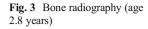

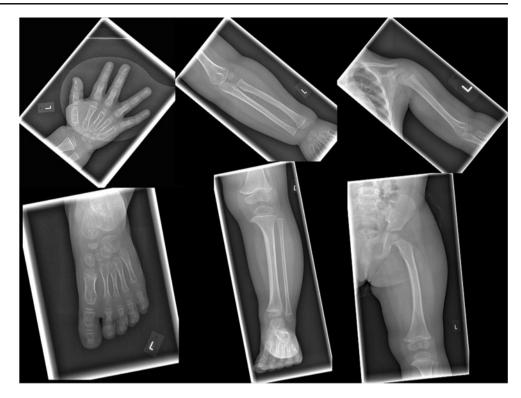

The only curative therapy is allogeneic HSCT [7], highlighted by the 'natural history' observed during the long-term follow up of a child diagnosed with CHH at the age 8 years, who at the age 32 years presented with relapsing EBV-related anaplastic large cell lymphoma and granulomatous lymphomatoid papulosis, both conditions being part of the spectrum of primary cutaneous CD30+ T cell LPD, and who died 14 years after the primary diagnosis of lymphoma in spite of several courses of chemotherapy [18]. A recent insight in the role of dysregulated long non-coding RNAs in cancer initiation and progression, in the case of *RMRP* specifically related to leukemia and lymphoma [19] further expands our understanding of the well recognised increased incidence of cancer in patients with CHH, particularly non-Hodgkin lymphoma and basal cell carcinoma [20].

All this evidence strongly suggests that patients with severely impaired T cell immunity due to *RMRP* mutation should be classified in the group of "severe and/or combined primary immunodeficiencies" [21–24].

## Summary

We present a patient with granulomatous lesions and severe T cell immunodeficiency due to *RMRP* gene mutation, who developed rapidly progressive and life-threatening EBV-related LPD.

Screening for *RMRP* gene mutations should be part of immunological evaluation of patients with 'severe and/or

combined' immunodeficiency of unknown origin, especially if associated with short stature and/or granulomatous inflammatory lesions, irrespective of presence or absence of radiographic features characteristic for cartilage hair hypoplasia.

Allogeneic haematopoietic stem cell transplantation is the only curative treatment for immunodeficiency, while growth failure remains unaffected.

Acknowledgments We are grateful to Drs Ali Al-Sharqi, Poonam Dharmaraj, Helen Campbell and Eileen Baildam, Alder Hey Children's NHS Foundation Trust, Liverpool and the staff at the Children's Bone Marrow Transplantation Unit, Great North Children's Hospital, Royal Victoria Infirmary, Newcastle upon Tyne Hospitals NHS Foundation Trust, for their involvement in management of the patient.

## Declaration of Funding None.

**Conflict of Interest** The authors declare that they have no conflict of interest.

**Consent** Informed consent has been obtained from the patient's parents for the case report and medical photographs used in this manuscript. All studies have been performed in accordance with the 1964 Declaration of Helsinki and its later amendments.

**Contributor's Statement** Liza J McCann, Jo McPartland, George Kokai, Chris Bacon, Julian Verbov and Andrew Riordan were involved in direct patient care and/or diagnostic process, provided patient data, and reviewed and approved the manuscript.

Dawn Barge performed and interpreted the immunological investigations results for the manuscript, and reviewed and approved the manuscript. Eduardo Calonje interpreted the histopathology findings of the skin biopsy, and reviewed and approved the manuscript.

Lisa Strain and David Bourn performed and interpreted the genetic mutation analysis, and reviewed and approved the manuscript.

Michael Wright was involved in direct patient care and diagnostic process, interpreted the skeletal radiography and genetic mutation analysis, and reviewed and approved the manuscript.

Mario Abinun was involved in direct patient care and diagnostic process, and wrote the manuscript.

#### References

- Abinun M, Kaitila I, Casanova JL. Immunodeficiencies with associated manifestations of skin, hair, teeth, and skeleton. In: Ochs HD, Smith CIE, Puck JM, editors. Primary immunodeficiency diseases. A molecular and genetic approach. (2nd ed). Oxford University Press; 2007. pp. 513–24
- Thiel CT, Mortier G, Kaitila I, Reis A, Rauch A. Type and level of *RMRP* functional impairment predicts phenotype in the cartilage hair hypoplasia–anauxetic dysplasia spectrum. Am J Hum Genet. 2007;81:519–29.
- Thiel CT, Rauch A. The molecular basis of the cartilage-hair hypoplasia-anauxetic dysplasia spectrum. Best Pract Res Clin Endocrinol Metab. 2011;25:131–42.
- Rogler LE, Kosmyna B, Moskowitz D, Bebawee R, Rahimzadeh J, Kutchko K, et al. Small RNAs derived from lncRNA RNase MRP have gene-silencing activity relevant to human cartilage hair hypoplasia. Hum Mol Genet. 2013. doi:10.1093/hmg/ddt427.
- De la Fuente MA, Recher M, Rider NL, Strauss KA, Morton DH, Adair M, et al. Reduced thymic output, cell cycle abnormalities, and increased apoptosis of T lymphocytes in patients with cartilage-hair hypoplasia. J Allergy Clin Immunol. 2011;128(1):139–46.
- Kavadas FD, Giliani S, Gu Y, Mazzolari E, Bates A, Pegoiani E, et al. Variability of clinical and laboratory features among patients with ribonuclease mitochondrial RNA processing endoribonuclease gene mutations. J Allergy Clin Immunol. 2008;122:1178–84.
- Bordon V, Gennery AR, Slatter MA, Vandecruys E, Laureys G, Veys P, et al. Clinical and immunologic outcome of patients with cartilage hair hypoplasia after hematopoietic stem cell transplantation. Blood. 2010;116(1):27–35.
- Notarangelo LD, Roifman CM, Giliani S. Cartilage-hair hypoplasia: molecular basis and heterogeneity of the immunological phenotype. Curr Opin Allergy Clin Immunol. 2008;8:534–9.
- Kwan A, Manning MA, Zollars LK, Hoyme HE. Marked variability in the radiographic features of cartilage-hair hypoplasia: case report and review of the literature. Am J Med Genet A. 2012;158A(11): 2911–6.
- Türkkanı-Asal G, Alanay Y, Turul-Özgür T, Zenker M, Thiel C, Rauch A, et al. Mild clinical phenotype and subtle radiographic

findings in an infant with cartilage-hair hypoplasia. Turk J Pediatr. 2009;51:493-6.

- Makitie O, Rajanite J, Kaitila I. Anaemia and macrocytosis—unrecognized features in cartilage-hair hypoplasia. Acta Paediatr. 1992;81: 1026–9.
- Petersen HJ, Smith AM. The role of the innate immune system in granulomatous disorders. Front Immunol. 2013;4:120. doi:10.3389/ fimmu.2013.00120.
- Roifman CM, Gu Y, Cohen A. Mutations in the RNA component of RNase mitochondrial RNA processing might cause Omenn syndrome. J Allergy Clin Immunol. 2006;117:897–903.
- Gatti RA, Platt N, Pomerance HH, Hong R, Langer LO, Kay HEM, et al. Hereditary lymphopenic agammaglobulinemia associated with a distinctive form of short-limbed dwarfism and ectodermal dysplasia. J Pediatr. 1969;75(4):675–84.
- Gotoff SP, Esterly NB, Gottbrath E, Liebner EJ, Lajvardi SR. Granulomatous reaction in an infant with combined immunodeficiency and short-limbed dwarfism. J Pediatr. 1972;80(6):1010–7.
- Moshous D, Meyts I, Fraitag S, Janssen CEI, Debre M, Suarez F, et al. Granulomatous inflammation in cartilage-hair hypoplasia: risks and benefits of anti-TNF-a mAbs. J Allergy Clin Immunol. 2011;128: 847–53.
- Crahes M, Saugier-Veber P, Patrier S, Aziz M, Pirot N, Brasseur-Daudruy M, et al. Foetal presentation of cartilage hair hypoplasia with extensive granulomatous inflammation. Eur J Med Genet. 2013;56(7):365–70.
- Taskinen M, Jeskanen L, Karjalainen-Lindsberg ML, Mäkitie A, Mäkitie O, Ranki A. Combating cancer predisposition in association with idiopathic immune deficiency: a recurrent nodal and cutaneous T-cell lymphoproliferative disease in a patient with cartilage-hair hypoplasia. Clin Lymphoma Myeloma Leuk. 2013;13(1):73–6.
- Shi X, Sun M, Liu H, Yao Y, Song Y. Long non-coding RNAs: a new frontier in the study of human diseases. Cancer Lett. 2013;339(2): 159–66.
- Makite O, Pukkala E, Teppo L, Kaitila I. Increased incidence of cancer in patients with cartilage-hair hypoplasia. J Pediatr. 1999;134:315–8.
- Liston A, Enders A, Siggs OM. Unravelling the association of partial T cell immunodeficiency and immune regulation. Nat Rev Immunol. 2008;8:545–58.
- 22. Al-Herz W, Bousfiha A, Casanova JL, Chapel H, Conley ME, Cunningham-Rundles C, et al. Primary immunodeficiency diseases: an update on the classification from the International Union of Immunological Societies Expert Committee for Primary Immunodeficiency. Front Immunol. 2011;2:54. doi:10.3389/fimmu. 2011.00054.
- Roifman CM, Somech R, Kavadas F, Pires L, Nahum A, Dalal I, et al. Defining combined immunodeficiecny. J Allergy Clin Immunol. 2012;130:177–83.
- Maggina P, Gennery AR. Classification of primary immunodeficiency: need for a revised approach. J Allergy Clin Immunol. 2013;131(2):292–4.