

Polypoidal choroidal vasculopathy in a case with retinitis pigmentosa

Tomoka Ishida · Muka Moriyama ·
Kei Morohoshi · Yuu Furuse · Taiko Fukuda ·
Kyoko Ohno-Matsui

Received: 16 February 2012 / Accepted: 11 October 2012 / Published online: 7 November 2012
© The Author(s) 2012. This article is published with open access at Springerlink.com

Abstract There have been no reports describing polypoidal choroidal vasculopathy (PCV) in eyes with retinitis pigmentosa (RP). A 63-year-old woman who had been diagnosed as having RP was referred to us because of sudden onset of blurred vision in her right eye. Fundusoscopic examination revealed retinal findings typical of RP in both eyes. The macular area of the right fundus showed polypoidal lesions with massive hemorrhages. Fluorescein angiography and indocyanine green angiography showed multiple polypoidal lesions. Optical coherence tomography showed a large hemorrhagic retinal pigment epithelial (RPE) detachment and polypoidal lesions. The PCV subsided after three applications of anti-vascular endothelial growth factor (VEGF) therapy and a single application of photodynamic therapy, but “mottled lesions” with hyper- and hypofluorescence appeared temporal to the macula after disappearance of hemorrhage. We present a case of PCV in an eye with RP. Further studies are necessary to clarify whether anti-VEGF therapies could affect RPE status in eyes with RP.

Keywords Polypoidal choroidal vasculopathy (PCV) · Retinitis pigmentosa (RP) · Ranibizumab ·

Indocyanine green angiography · Fluorescein angiography

Background

Macular choroidal neovascularization (CNV) is a relatively rare complication of RP [1–3]. PubMed search with “CNV” and “retinitis pigmentosa (RP)” on 14 September 2012 extracted only three articles [1–3] reporting a case with classic CNV diagnosed angiographically. However, PubMed search with “polypoidal choroidal vasculopathy (PCV)” and “retinitis pigmentosa” on the same date did not extract any articles. We present a case with development of PCV in an eye with RP.

Subject and observations

A 63-year-old woman presented with sudden onset of blurred vision in her right eye. She had been diagnosed as having retinitis pigmentosa (RP) without systemic complications. No members of her family had been diagnosed with RP. At initial examination, best-corrected visual acuity (BCVA) was 0.2 in the right eye and 1.0 in the left. Visual field examination using Goldmann perimetry showed concentric constriction of the field bilaterally and paracentral scotoma in the right eye. Fundusoscopic examination revealed retinal findings typical of RP, such as bone

T. Ishida · M. Moriyama · K. Morohoshi ·
Y. Furuse · T. Fukuda · K. Ohno-Matsui (✉)
Department of Ophthalmology and Visual Science, Tokyo
Medical and Dental University, 1-5-45 Yushima,
Bunkyo-ku, Tokyo 113-0034, Japan
e-mail: k.ohno.oph@tmd.ac.jp

spicule-like pigmentation, attenuated retinal vessels, and waxy pallor of optic disc in both eyes (Fig. 1). The macular area of the right fundus showed polypoidal lesions between the optic disc and central fovea accompanied by massive hemorrhages. Fluorescein angiography (FA) showed two points with dye leakage, and indocyanine green angiography (IA) showed multiple polypoidal lesions (Fig. 2c, d). Optical coherence tomography (OCT) showed a large hemorrhagic retinal pigment epithelial detachment (PED) and polypoidal lesion (Fig. 2b).

After three consecutive intravitreal injections of 0.05 ml (0.5 mg) ranibizumab (IVR), a single application of photodynamic therapy (PDT) was performed. At 7 months after the last intravitreal ranibizumab injection and 2 months after PDT (Fig. 2e–h), the subretinal hemorrhage was decreased and polypoidal lesions became flat on OCT (Fig. 2f), although PED remained unchanged. Mottled lesions with hyper- and hypopigmentation appeared temporal to the macula after disappearance of hemorrhage (Fig. 2g). At the final visit, constriction of visual field had not progressed and BCVA was maintained during follow-up.

Conclusions

Although the pathogenesis of PCV has not been fully clarified, PCV has been reported to occur in association

with other retinal degenerative disorders such as tilted disc syndrome, high myopia, angioid streaks [4, 5], and central serous chorioretinopathy [6]. Martine et al. suggested the possibility that various factors such as impaired choroidal blood flow and degeneration of retinal pigmented epithelium could cause development of PCV [4]. In addition to RPE alterations, it has been reported that reduction of choroidal blood flow in clinical settings as well as histomorphological changes of choroidal blood vessels occur in eyes with RP [7–9].

The PCV in our patient subsided after three injections of ranibizumab and a single application of PDT. We performed PDT to obtain closure of polypoidal lesions. Although there have been no reports of PCV in RP, the two case reports [2, 3] describing classic CNV in RP found that the CNV in these two patients responded well to IVB.

Adverse effects of intravitreal injections of anti-vascular endothelial growth factor (VEGF) drugs in eyes with RP have not been reported, whether this therapy was to treat CNV [2, 3] or cystoid macular edema [10, 11]. In our patient, mottled fluorescence with a mixture of hypo- and hyperpigmentation appeared temporal to the macula after disappearance of hemorrhage. The RPE alterations observed in our patient appear similar to what was found to develop in four young females with classic CNV treated by PDT [12], and further studies are necessary to clarify whether such RPE alterations develop in association with RP.

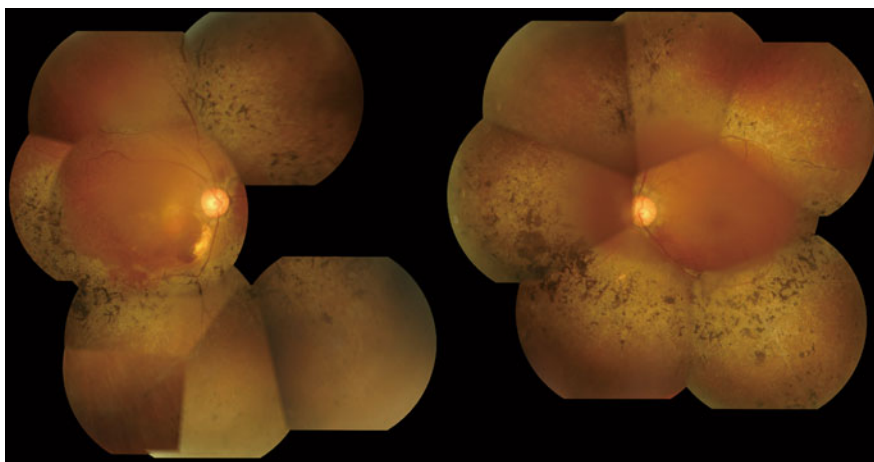

Fig. 1 Color fundus photographs of both eyes showing findings typical of retinitis pigmentosa, such as bone spicule-like pigmentation, attenuated retinal vessels, and waxy pallor of optic disc

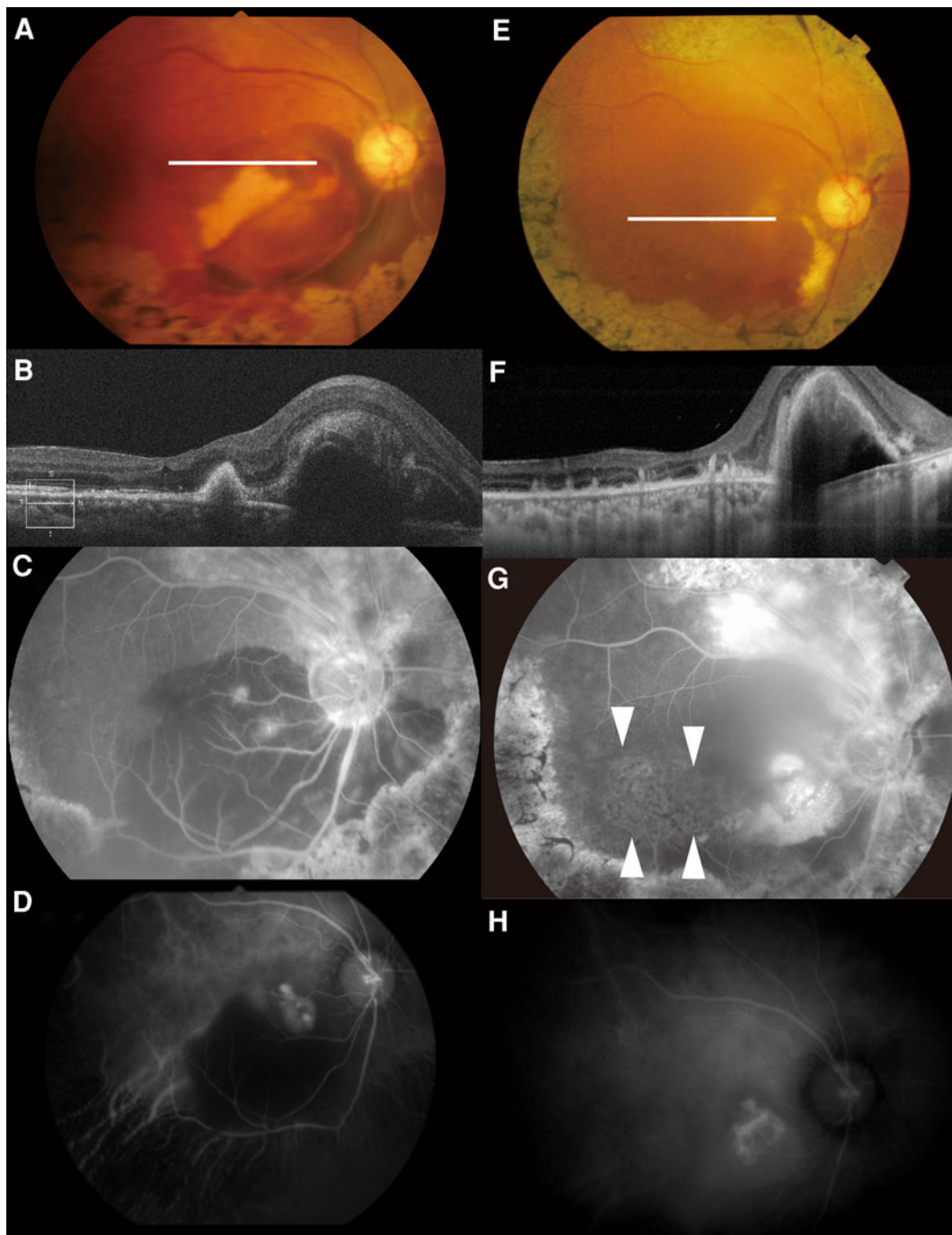

Fig. 2 Retinal findings before (**a–d**) and after (**e–h**) intravitreal injection of ranibizumab (IVR) and photodynamic therapy (PDT). **a** Color fundus photograph of right fundus, showing the massive hemorrhage in the macula. **b** Optical coherence tomography (OCT) of right fundus, showing a large hemorrhagic retinal pigment epithelial detachment (PED) and polypoidal lesion. **c** Fluorescein angiography (FA) after 3 min of dye injection of right fundus, showing two points with dye leakage. **d** Indocyanine

green angiography (IA) after 3 min of dye injection of right fundus, showing multiple polypoidal lesions. **e** Right fundus after treatment, showing the decrease of subretinal hemorrhage. **f** OCT after treatment, showing flat polypoidal lesions. **g** FA after 5 min of dye injection, showing mottled lesions with hyper- and hypofluorescence in the temporal region of macula (*arrowheads*). **h** IA after 10 min of dye injection of right fundus showing remnant polypoidal lesions with vascular networks

Open Access This article is distributed under the terms of the Creative Commons Attribution License which permits any use, distribution, and reproduction in any medium, provided the original author(s) and the source are credited.

References

1. Filippo M, August FD, Anita L, Albert LA (2000) Hereditary retinal dystrophies and choroidal neovascularization. *Grafe's Arch Clin Exp Ophthalmol* 238:760–764
2. Malik A, Sood S, Narang S (2010) Successful treatment of choroidal neovascular membrane in retinitis pigmentosa with intravitreal bevacizumab. *Int Ophthalmol* 30:425–428
3. Battaglia PM, De Benedetto U, Knutsson KA, Scotti F, Librando A, Bandello F, et al. Juxtafoveal choroidal neovascularization associated with retinitis pigmentosa treated with intravitreal bevacizumab. *J Ocul Pharmacol Ther* 2011 Dec7. [Epub ahead of print]
4. Martine MF, Pierre-Loic C, Maddalena QE, Anita L (2006) Polypoidal choroidal vasculopathy in tilted disk syndrome and high myopia with staphyloma. *Am J Ophthalmol* 142:970–975
5. BGi Stephanie, Maddalena QM, Martine MF (2010) Polypoidal choroidal vasculopathy in a patient with angioid streaks secondary to pseudoxanthoma elasticum. *Graefes Arch Clin Exp Ophthalmol* 248:1845–1848
6. Takashi U, Ryo O, Yuji I, Aya I, Hidenori T, Takuhiro Y et al (2009) Background comparison of typical age-related macular degeneration and polypoidal choroidal vasculopathy in Japanese patients. *Ophthalmology* 116:2400–2406
7. Falsini B, Anselmi GM, Marangoni D, D'Esposito F, Fadda A, Di Renzo A et al (2011) Subfoveal choroidal blood flow and central retinal function in retinitis pigmentosa. *Invest Ophthalmol Vis Sci* 52:1064–1069
8. Langham ME, Kramer T (1990) Decreased choroidal blood flow associated with retinitis pigmentosa. *Eye* 4:374–381
9. Kelly S, Diana LS, Andrew SG (2009) Review and update: current treatment trends for patients with retinitis pigmentosa. *Optometry* 80:384–401
10. Artunay O, Yuzbasioqlu E, Rasier R, Sengul A, Bahcecioğlu H (2009) Intravitreal ranibizumab in the treatment of cystoid macular edema associated with retinitis pigmentosa. *J Ocul Pharmacol Ther* 25:545–550
11. Melo GB, Farah ME, Aggio FB (2007) Intravitreal injection of bevacizumab for cystoid macular edema in retinitis pigmentosa. *Acta Ophthalmol Scand* 85:461–463
12. Postelmans L, Pasteels B, Coquelet P, El Ouardighi H, Verouqstraete C, Schmidt-Erfurth U (2004) Severe pigment epithelium alterations in the treatment area following photodynamic therapy for classic choroidal neovascularization in young females. *Am J Ophthalmol* 138:803–808