ORIGINAL PAPER



Impact of myocardial injury on regional left ventricular function in the course of acute myocarditis with preserved ejection fraction: insights from segmental feature tracking strain analysis using cine cardiac MRI

L. Weber^{1,2} · J. M. Sokolska^{3,4} · T. Nadarevic^{1,5} · M. Karolyi¹ · B. Baessler¹ · X. Fischer⁶ · M. Sokolski^{3,4} · J. von Spiczak^{1,7} · M. Polacin^{1,7} · I. Matziris¹ · H. Alkadhi¹ · M. Robert^{1,3,7}

Received: 22 December 2021 / Accepted: 14 March 2022 / Published online: 31 March 2022 © The Author(s) 2022

Abstract

The aim of this study was to provide insights into myocardial adaptation over time in myocyte injury caused by acute myocarditis with preserved ejection fraction. The effect of myocardial injury, as defined by the presence of late gadolinium enhancement (LGE), on the change of left ventricular (LV) segmental strain parameters was evaluated in a longitudinal analysis. Patients with a first episode of acute myocarditis were enrolled retrospectively. Peak radial (PRS), longitudinal (PLS) and circumferential (PCS) LV segmental strain values at baseline and at follow-up were computed using feature tracking cine cardiac magnetic resonance imaging. The change of segmental strain values in LGE positive (LGE+) and LGE negative (LGE-) segments was compared over a course of 89 ± 20 days. In 24 patients, 100 LGE+ segments and 284 LGE- segments were analysed. Between LGE+ and LGE- segments, significant differences were found for the change of segmental PCS (p < 0.001) and segmental PRS (p = 0.006). LGE + segments showed an increase in contractility, indicating recovery, and LGE- segments showed a decrease in contractility, indicating normalisation after a hypercontractile state or impairment of an initially normal contracting segment. No significant difference between LGE+ and LGE- segments was found for the change in segmental PLS. In the course of acute myocarditis with preserved ejection fraction, regional myocardial function adapts inversely in segments with and without LGE. As these effects seem to counterbalance each other, global functional parameters might be of limited use in monitoring functional recovery of these patients.

Keywords Cardiac magnetic resonance imaging \cdot Late gadolinium enhancement \cdot Myocarditis \cdot Myocardial strain \cdot Feature tracking strain analysis

Abbreviations

AHA	American Heart Association
BMI	Body mass index
BSA	Body surface area
b-SSFP	Balanced steady-state free precession

M. Robert robert.manka@usz.ch

- ¹ Institute of Diagnostic and Interventional Radiology, University Hospital Zurich, University of Zurich, Raemistrasse 100, 8091 Zurich, Switzerland
- ² Department of Radiology, Cantonal Hospital Winterthur, Winterthur, Switzerland
- ³ Department of Cardiology, University Heart Center, University Hospital Zurich, University of Zurich, Zurich, Switzerland

CH	Chamber
CI	Confidence interval
ECG	Electrocardiogram
EF	Ejection fraction
ESC	European Society of Cardiology

- ⁴ Department of Heart Diseases, Wroclaw Medical University, Wroclaw, Poland
- ⁵ Department of Radiology, University Hospital Centre Rijeka, Rijeka, Croatia
- ⁶ Department of Sport, Exercise and Health, University of Basel, Basel, Switzerland
- ⁷ Institute for Biomedical Engineering, University and ETH Zurich, Zurich, Switzerland

FWHM	Full width half maximum
kg	Kilogram
LGE	Late gadolinium enhancement
LV	Left ventricle
mm ³	Cubic millimeter
mmol	Millimole
MRI	Magnetic resonance imaging
ms	Milliseconds
PCS	Peak circumferential strain
PLS	Peak longitudinal strain
PRS	Peak radial strain
RV	Right ventricle
SCMR	Society of Cardiovascular Magnetic Resonance
SD	Standard deviation
SMD	Standardised mean difference

Introduction

Acute myocarditis represents an inflammation of the myocardium, mostly caused by viral infection and frequently affecting young individuals. The clinical presentation is often unspecific, varying from subclinical disease and flulike symptoms to a fulminant, infarct-like presentation with acute heart failure, arrhythmia, and sudden cardiac death [1, 2]. Myocarditis is frequently accompanied by electrocardiographic (ECG) alterations and elevated cardiac enzymes as a sign of myocardial ischemia, while left ventricular (LV) ejection fraction (EF) is often preserved [1, 3–5]. Whilst most patients recover completely, some develop myocardial dysfunction resulting in dilated cardiomyopathy. Although there is increasing research pertaining to the pathophysiology of myocarditis in regard to myocardial dysfunction, the effect of focal myocyte injury on regional function over the course of the disease remains poorly understood [6].

Cardiac magnetic resonance imaging (MRI) is the most sensitive imaging modality for the diagnosis and follow-up of patients with myocarditis, as it enables the combination of functional and morphological data in a multiparametric approach with high accuracy [7–11]. Moreover, cardiac MRI with late gadolinium enhancement (LGE) imaging can confirm myocyte injury and fibrotic transformation in the course of the disease. Subepicardial, multifocal patchy distribution of LGE in a non-ischemic pattern is characteristic of myocarditis [12, 13].

Myocardial dysfunction, as a typical characteristic of an inflammatory process, can be detected by visual assessment on cardiac MRI cine imaging; however, it is not always apparent in segments with LGE and is unspecific. Due to the frequent multifocal, patchy distribution of LGE, it was assumed that the surrounding myocardium might compensate the focal defect by increasing its own contractility, resulting in preserved regional and global function [10]. However, data supporting this hypothesis is lacking.

In current cardiac MRI practice, evaluation of myocardial contractility is generally performed by visual assessment on cine images, with inherent observer dependency [14]. Over the past years, feature tracking strain analysis using cine cardiac MRI was developed as a tool for the quantitative assessment of myocardial deformation, with the potential to detect subtle kinetic disorders and having the advantage of being less observer dependent [15–21].

The aim of this study was to provide insights into myocardial adaptation caused by myocyte injury over the course of acute myocarditis in a longitudinal analysis. The effect of myocardial injury, as defined by the presence of LGE, on change of left ventricular (LV) segmental strain parameters by feature tracking cardiac magnetic resonance (MRI) was evaluated.

Materials and methods

Study population

We retrospectively enrolled consecutive patients who underwent baseline and follow-up cardiac MRI due to suspected myocarditis between January 2016 and December 2019 at our institution. Individuals treated as inpatients with their first clinical episode of myocarditis were included. Myocarditis was defined by the current European Society of Cardiology (ESC) guidelines [22]. Simultaneously the updated 2018 cardiac MRI criteria for non-ischemic myocardial inflammation had to be fulfilled, including positive late gadolinium enhancement imaging and presence of edema, either qualitatively on T2 black blood images or as global or regional increased T2 relaxation times on T2 mapping [10]. Patients with reduced LV EF or with any other medical condition possibly associated with a wall motion disorder or with presence of LGE were excluded from the study. Furthermore, outpatients and patients who did not undergo follow-up within six months after the first scan were excluded. Additionally, as segmental strain parameters are known to slightly depend on magnetic field strength, patients who underwent their follow-up cardiac MRI on a different scanner or both scans on the less often used 3.0T scanner were excluded [23, 24]. Finally, patients with incomplete cardiac MRI datasets and those who refused to provide written informed consent were excluded. Figure 1 displays the study flow chart.

Clinical data and laboratory values were collated from the patients' electronic records. For the acute phase of myocarditis, peak inflammatory laboratory values and peak cardiac enzymes from serial blood sampling during hospitalisation

Fig. 1 Study flow chart

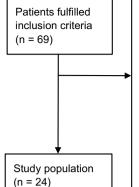

were obtained. Clinical and laboratory follow-up was performed close to the follow-up MRI examination.

Cardiac MR imaging

Cardiac MRI investigations were performed on a 1.5T system (Achieva, Philips Medical Systems, Best, The Netherlands) using a dedicated cardiac 5-channel phased array coil. For functional and feature tracking strain analysis, retrospectively triggered balanced steady-state free precession (b-SSFP) sequences in expiratory breath hold technique were acquired as a short axis stack covering the whole LV; repetition time 3.3 ms, echo time 1.6 ms, flip angle = 60° , spatial resolution = $8 \times 1.5 \times 1.5$ mm³, in addition to three standard long axis views (2 chamber (CH), 3 CH and 4 CH). To visualise myocardial edema, fat saturated T2-weighted images were acquired in short axis orientation. Mapping sequences were only acquired in part of the population, which is why the data is not displayed under results. LGE imaging was performed 10 min after administration of 0.2 mmol/kg contrast agent (Gadovist, Bayer Healthcare, Germany) using a gradient-spoiled turbo fast-field-echo sequence with a non-selective 180° inversion pre-pulse in end diastole. The optimal inversion time was obtained from a Look Locker sequence.

MR imaging analysis

Cardiac MRI data was analysed on a commercially available post-processing software (Intellispace Portal, Version 8, Philips Healthcare). Volumetric analysis was performed according to the current guidelines of the Society of Cardiovascular Magnetic Resonance (SCMR). LV and right ventricular (RV) volumes, as well as LV myocardial mass were indexed to the calculated body surface area [25]. Global myocardial fibrosis was quantified using the full width at half maximum (FWHM) method [26]. Distribution of LGE was reported as subepicardial, intramural or subendocardial,

Excluded due to:
Reduced LV EF (n = 2)
Other condition with possible wall motion abnormality or positive LGE: collagenosis (n = 4), eosinophilic disorder (n = 3), coronary artery disease (n = 2), congenital heart disease (n = 2), sepsis (n = 2), malignancy under chemotherapy (n = 2), chronic tuberculosis with mediastinal and pulmonary manifestations (n = 1)
Recurrent disease (n = 5)
Prolonged follow-up period (n = 3)
Scans performed on 3.0 T scanner (n = 11)
Incomplete cardiac MRI dataset (n = 2)
Missing informed consent (n = 6)

using the 16-segment model of the American Heart Association (AHA) [27].

A dedicated software (Segment CMR, Version 3, Medviso, Lund, Sweden) was used for feature tracking strain analysis of cardiac MRI cine images, known for its excellent intra- and interobserver reproducibility [18, 28]. The software computes myocardial strain curves from inter-frame deformation fields derived by non-rigid image registration [29]. To ensure comparability, the same reader, who followed a clear protocol, performed strain analysis. Circumferential and radial strain was assessed using basal, midventricular, and apical short axis images. The basal slice was defined as the slice immediately basal to the tips of the papillary muscles, the apical slice as the first slice on which no definite papillary muscle could be delineated any more.

Longitudinal strain was assessed using 2-chamber, 3-chamber, and 4-chamber long axis slides. Endo- and epicardial contours were drawn manually, and propagated automatically throughout the cardiac cycle. The quality of propagation was checked visually, and if necessary, manual contouring was adapted and propagation was repeated. Segmental strain parameters were derived according to the 16-segment model of the AHA.

Late gadolinium enhancement imaging and strain analysis are illustrated in Fig. 2.

Statistics analysis

Population characteristics are presented using means and standard deviations (SD) for continuous variables as well as counts and percentages for categorical variables. Descriptive statistics (histograms) were applied to test the normality of data. The Student's t test for paired samples was used to compare clinical characteristics between baseline and follow-up.

Strain values of specific segments are displayed as means and standard deviations of their absolute values. Since segmental strain values are known to show different distributions in different segments [18, 29], these values were

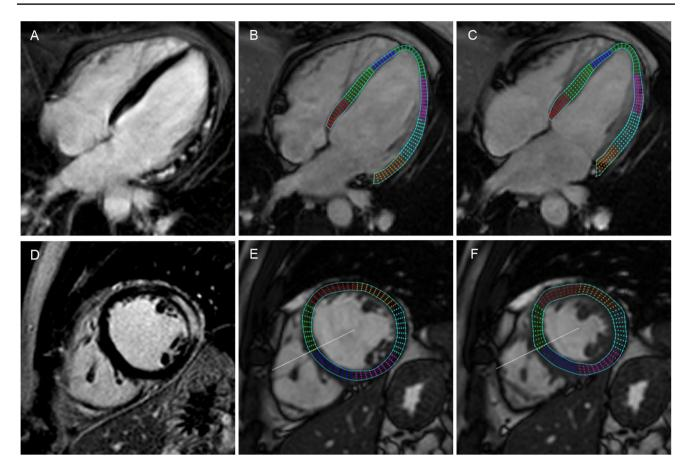

Fig. 2 Example of Late Gadolinium Enhancement imaging and feature tracking strain analysis by cardiac magnetic resonance in a patient with acute myocarditis. A representative 4 chamber (A) and a short axis midventricular LGE image (D) show extensive involvement of the lateral left ventricular wall. Longitudinal strain analysis is

z-standardised in order to summarise LGE+ and LGE- segments for comparison at baseline.

Change in segmental strain values from baseline to follow-up was computed by subtracting baseline values from follow-up values. These changes were expressed as their standardised mean difference (SMD) with 95% confidence intervals (CI). The strain values of all LGE+ and LGE- segments were compared using a Student's t test for unpaired samples.

Statistical significance was set as a two-sided p-value of < 0.05. All statistical analyses were computed using the STATA version 15.0 (StataCorp, College Station, TX, USA).

Results

Patient characteristics

performed in the long axis view as represented by an enddiastolic (**B**) and endsystolic 4 chamber slice (**C**). Circumferential and radial strain analysis is assessed using short axis slices as represented by an enddiastolic (**E**) and endsystolic (**F**) midventricular slice

demographic and clinical characteristics of the study population are displayed in Table 1. The average length of stay in our hospital was 4.5 ± 2.3 days. On average, the baseline cardiac MRI scan was conducted 4.6 ± 3.1 days and the follow-up cardiac MRI scan 93.6 ± 19.9 days after admission. Table 2 shows clinical characteristics, as well as laboratory and ECG parameters for each time point.

Late gadolinium enhancement

Consistent with the study inclusion criteria, LGE was present in all patients. At baseline, a total of 100 LGE+ and 284 LGE- segments were detected. This corresponds to an average of 4.2 ± 2.8 affected segments per patient. The segmental distribution of LGE is listed in Table 3. LGE was most frequently present in the inferolateral basal (n = 18, 72%), inferolateral midventricular (n = 15, 60%) and anterolateral midventricular (n = 12, 48%) segments. Antero- and inferoseptal basal as well as anteroseptal

Table 1Characteristics ofmyocarditis patients at baseline	Parameter	n=24
nijoearanas panenas ar casenne	Demographics, basic vital signs and body indices	
	Gender (male/female)	20 (83%)/4 (17%)
	Age (years)	28.9 ± 10.7
	Height (cm)	175.9 ± 8.1
	Weight (kg)	77.2 ± 10.9
	BMI (kg/m ²)	25.0 ± 3.3
	BSA (m ²)	1.9 ± 0.2
	Heart rate (bpm)	81.3 ± 23.2
	Blood pressure systolic/diastolic (mmHg)	$126.0 \pm 13.7 / 77.2 \pm 12.1$
	ECG Criteria consistent with myocarditis	
	ST-segment elevation > 0.1 mV in at least one lead	9 (38%)
	ST-segment depression > 0.1 mV in at least one lead	3 (13%)
	T-inversion in at least one lead	11 (46%)
	Clinical symptoms consistent with myocarditis	
	Acute chest pain	21 (88%)
	Dyspnoea	4 (17%)
	Palpitations/arrhythmia symptoms/syncope	5 (21%)
	History of prior infection	
	Flue like/respiratory	15 (63%)
	Gastrointestinal	5 (21%)
	Other ^a	2 (8%)
	Cardiovascular risk factors	
	Arterial hypertension	none
	Diabetes	1 (4%)
	Dyslipidaemia	none
	Smoking	14 (58%)
	Active	11 (46%)
	Exclusion of coronary artery disease	
	Invasive coronary angiography	9 (38%)
	Cardiac computed coronary angiography	7 (29%)
	Clinically (age < 30 years)	6 (25%)

Data are means ± standard deviations (SD) or number of patients with percentages in parentheses bpm Beats per minute, BMI body mass index, BSA body surface area (Mosteller), ecg electrocardiogram ^aDental extraction/exanthema

midventricular segments were not affected in any of the study patients. Overall, the pattern of LGE+ segments was predominantly subepicardial (93%).

At follow-up, the number of LGE+ segments had decreased to an average of 2.8 ± 2.5 per patient with no new segments detected. The pattern of affected segments remained similar, with inferolateral basal and midventricular segments being most frequently affected.

The summarised amount of LGE, calculated by the FWHM method, was inter-individually highly variable (mean at baseline = $6.5 \pm 3.9\%$), and declined significantly from baseline to follow-up (p = 0.023).

Global functional parameters

LV ejection fraction as well as global strain values are displayed in Table 2. Patients showed an average LV EF of $56 \pm 4.5\%$. There was no significant difference of global peak longitudinal strain (PLS; p = 0.337), global peak radial strain (PRS; p = 0.223), or global peak circumferential strain (PCS; p = 0.625) values between baseline and follow-up assessment.

 Table 2
 Clinical and cardiac

 MRI characteristics at baseline
 and follow-up

Parameter	Baseline	Follow-up	p-value
Laboratory criteria			
hs troponin max (ng/l)	898.2±733.6	$6.5 \pm 4.0 \ (n = 20)$	< 0.001
CK max (U/I)	380.5 ± 289.5	$142.1 \pm 116.6 (n = 18)$	0.004
Myoglobine max (µg/l)	85.4 ± 106.3	$27.8 \pm 7.1 (n = 14)$	0.027
NT pro BNP max $(ng=l)$	795.9 ± 1640.5	$27.0 \pm 23.9 (n = 21)$	0.044
CRP max (ml/l)	40.4 ± 40.3	$1.3 \pm 1.4 (n = 22)$	< 0.001
White blood cell count max (G/l)	9.8 ± 2.9	$6.6 \pm 1.3 (n = 22)$	< 0.001
Cardiac MRI			
LVEDVi (ml/m ²)	90.6 ± 13.3	87.2 ± 11.7	0.034
LVESVi (ml/m ²)	40.0 ± 8.2	38.3 ± 8.0	0.155
LVEF (%)	56.0 ± 4.5	56.4 ± 4.7	0.691
LVMassi (g/m ²)	52.9 ± 11.6	47.5 ± 8.9	0.001
RVEDVi (ml/m ²)	86.9 ± 14.1	85.4 ± 11.2	0.302
RVESVi (ml/m ²)	36.4 ± 8.0	37.5 ± 7.7	0.368
RVEF	58.4 ± 4.6	56.4 ± 5.3	0.078
LGE quantification (FWHM)	6.5 ± 3.8	4.5 ± 4.7	0.023
Global Peak Strain Parameters			
GLS	-13.0 ± 2.0	-13.3 ± 1.6	0.337
GRS	34.9 ± 7.9	33.0 ± 9.5	0.223
GCS	-17.6 ± 2.6	-17.2 ± 4.3	0.625

Data are means \pm standard deviations (SD)

Unless otherwise specified: n=24

max maximum during hospitalisation, hs troponine high sensitive troponine, CK creatine kinase, NT pro BNPN-terminal pro b-type natriuretic peptide, CRPC-reactive protein, LVEDVi left ventricular end diastolic volume / body surface area (BSA), LVESVi left ventricular end systolic volume (BSA), LVEF left ventricular ejection fraction, LVMassi left ventricular myocardial mass (BSA), RVEDVi right ventricular end diastolic volume (BSA), RVESVi right ventricular end systolic volume (BSA), RVEF right ventricular ejection fraction, LGE late gadolinium enhancement, FWHM full width half maximum, GLS global peak longitudinal strain, GRS global peak radial strain, GCS global peak circumferential strain

Baseline regional functional parameters

Absolute values of segmental strains at baseline and at follow-up are displayed in Table 3. For segmental PCS at baseline, the sum of all z-standardised values of LGE+ segments showed lower strain values compared to LGE- segments (p < 0.001). For PRS (p=0.163) and PLS (p=0.701) at baseline, segmental strain values in LGE+ and LGE- segments did not show a significant difference.

Change in segmental strain values

Changes in peak segmental strain values from baseline to follow-up for LGE+ and LGE- segments are displayed in Fig. 3. Standardised mean difference of segmental strain values in LGE+ and LGE- segments differed significantly for PCS (p < 0.001) and PRS (p = 0.006), but showed no difference for PLS (p = 0.387). PCS showed an increase of contractility in LGE+ segments (standardised mean difference (SMD) = -0.36; 95% CI -0.58 to -0.14) and a decrease in LGE- segments (SMD = 0.19; 95% CI 0.05 to 0.33).

Likewise, PRS of LGE + segments showed a trend towards higher contractility (SMD = -0.12; 95% CI -0.08 to 0.31), whereas LGE- segments tended towards lower contractility (SMD = -0.19; 95% CI = -0.29 to -0.08). Concerning PLS, we observed no significant change over time in LGE+(SMD = -0.13; 95% CI -0.35 to 0.09) and LGE- segments (SMD = -0.02; 95% CI -0.14 to 0.10).

Discussion

To the best of our knowledge, this is the first study focusing on the regional effect of myocyte injury on myocardial function during the course of acute myocarditis with preserved ejection fraction, using feature tracking strain analysis. Thus, the study provides insights into the potential mechanisms of myocardial dysfunction and its compensatory mechanisms.

Feature tracking strain analysis was able to depict differences in LGE+ segments compared to LGE- segments for PCS and PRS. On the one hand, LGE+ segments showed a significant improvement in PCS and a trend towards

	N of LGE+at		Peak circumferential strain	'n		Peak radial strain	ıl strain			Peak longit	Peak longitudinal strain		
	baseline	Baseline		Follow-up		Baseline		Follow-up		Baseline		Follow-up	
		LGE+	LGE-	LGE+	LGE-	LGE+	LGE-	LGE+	LGE-	LGE+	LGE-	LGE+	LGE-
Basal segments													
Anterior	2 (8%)	-16 ± 1	-18 ± 5	-13 ± 1	-16 ± 5	18 ± 1	39 ± 11	21 ± 2	39 ± 13	-13 ± 9	-13 ± 8	-15 ± 5	-15 ± 5
Anteroseptal	0 (0%)		-19 ± 4		-17 ± 4		21 ± 13		25 ± 12		-17 ± 7		-18 ± 6
Inferoseptal	(%0) 0		-18 ± 4		-18 ± 5		16 ± 11		17 ± 11		-22 ± 6		-21 ± 6
Inferior	10 (40%)	-6 ± 3	- 9±7	-10 ± 4	-9 ± 5	39 ± 16	32 ± 17	42 ± 11	32 ± 15	-31 ± 7	- 24±7	-30 ± 6	-27 ± 9
Inferolateral	18 (72%)	-13 ± 3	-14 ± 5	-14 ± 3	-16 ± 5	27 ± 12	35 ± 24	32 ± 11	37 ± 16	-27 ± 8	-26 ± 13	-32 ± 9	-32 ± 10
Anterolateral	9 (36%)	-16 ± 3	-18 ± 6	-15 ± 4	-17 ± 5	29 ± 10	40 ± 17	30 ± 7	32 ± 11	-14 ± 9	-17 ± 7	-20 ± 8	-18 ± 8
Midventricular segments	gments												
Anterior	3 (12%)	-17 ± 6	-21 ± 4	- 14±4	-18 ± 5	42 ± 18	45 ± 11	43 ± 9	38 ± 11	-13 ± 3	-16 ± 5	-14 ± 7	-16 ± 4
Anteroseptal	1 (4%)	-19 ± 0	-18 ± 3	-16 ± 0	-16 ± 6	41 ± 0	32 ± 11	26 ± 0	28 ± 12	-17 ± 0	-13 ± 5	-19 ± 0	-11 ± 4
Inferoseptal	0 (0%)		-18 ± 3		-18 ± 4		35 ± 9		32 ± 12		-9 ± 6		-8 ± 4
Inferior	4 (16%)	-8 ± 2	-10 ± 4	-10 ± 6	-12 ± 3	27 ± 8	36 ± 9	39 ± 6	36 ± 12	-7 ± 5	-10 ± 5	- 6±6	-11 ± 3
Inferolateral	15 (60%)	-12 ± 5	-16 ± 6	-16 ± 3	-11 ± 8	38 ± 13	39 ± 10	46 ± 9	38 ± 14	-9 ± 4	-12 ± 5	-10 ± 4	-10 ± 6
Anterolateral	12 (48%)	-10 ± 4	-13 ± 3	-12 ± 5	- 14±4	42 ± 9	42 ± 11	39 ± 15	40 ± 11	-10 ± 6	-8 ± 6	-8 ± 3	-7±6
Apical segments													
Anterior	9 (36%)	-23 ± 6	-22 ± 5	-24 ± 7	-18 ± 7	43 ± 9	37 ± 15	40 ± 13	28 ± 15	-12 ± 5	-11 ± 2	-12 ± 4	-11 ± 3
Anteroseptal	2 (8%)	-24 ± 4	-27 ± 5	-24 ± 2	-25 ± 8	27 ± 2	27 ± 13	17 ± 8	24 ± 16	-8 ± 3	-11 ± 3	-1 ± 12	-11 ± 4
Inferoseptal	4 (16%)	-19 ± 6	-22 ± 5	-27 ± 5	-22 ± 7	42±6	39 ± 11	33 ± 13	34 ± 14	-7 ± 3	-8 ± 5	-8 ± 2	-8 ± 4
Inferior	11 (44%)	-17 ± 7	-18 ± 4	-20 ± 7	-15 ± 9	49 ± 11	43 ± 16	46 ± 15	38 ± 17	-8±4	-9 ± 3	-9 ± 3	-8 ± 3

Fig. 3 Change in segmental strain values from baseline to follow-up. Bars indicate the standardised mean difference (SMD) and error bars their 95% confidence interval. As peak circumferential strain and peak longitudinal strain are expressed as negative percentages, negative SMD indicates increase, positive SMD indicates decrease in contractility. For peak radial strain the inverse is the case. LGE+Segments with late gadolinium enhancement, LGE-Segments without late gadolinium enhancement

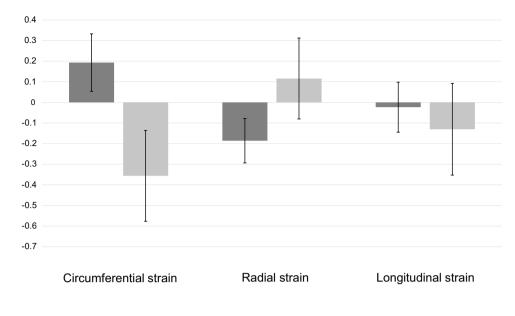

■LGE- ■LGE+

improvement in PRS, indicating recovery. On the other hand, LGE– segments showed a reduction in PCS and PRS indicating normalisation from an initially hypercontractile state or impairment of an initially normal contracting segment. For PLS, no significant change could be observed.

Our data supports the hypothesis that myocyte injury in the acute stage of myocarditis leads to regional myocardial dysfunction and recovers over time. Adjacent myocardium, which was affected to a lesser extent or completely unaffected, seems to react with an initial hypercontractility to compensate and seems to normalise once recovery sets in. An alternative explanation for the inverse reaction of initially unaffected segments would be the development of a scar, however in the absence of progression of LGE, this appears less likely.

There is limited data in the literature on the correlation between presence of LGE and segmental myocardial strain parameters. However, as a proof of concept for this study, Tahir et al. [18] found reduced radial segmental strain values in LGE+ segments or in directly adjacent segments in a cohort of competitive triathletes, using the same feature tracking analysis software. In a small study of 10 children with acute myocarditis, Uppu et al. [30] found a moderate correlation between segmental PLS values derived by echocardiographic two-dimensional speckle-tracking strain analysis and presence of LGE in cardiac MRI. Meindl et al. [31] similarly found reduced segmental longitudinal strain in 2D echocardiography in the inferior and inferolateral segments, which in their study as well were often affected by LGE.

Regarding the course of global peak strain values in acute myocarditis, Luetkens et al. [32] found significant improvement of global LV strain values from baseline to follow-up.

Conversely, our study showed no significant change in global peak systolic strain values. However, these results might not be directly comparable due to differences in study populations, as there were patients with reduced ejection fraction and being of older age included in Luetkens et al. [32].

The present data shows that compensatory mechanisms of the LV myocardium occurs over the course of acute myocarditis in patients with preserved ejection fraction. At the segmental level, LGE + and LGE – segments adapt inversely in PCS and PRS. Meanwhile global strain parameters remain unchanged over time, underlining the limited utility of global function parameters to track functional recovery over the course of acute myocarditis in patients with preserved ejection fraction.

PLS shows no significant changes at either segmental or global level. Whether the lack of change is due to a limitation of the software used in the study, or a lack of remodelling possibilities cannot be determined from our data.

In the acute phase of myocarditis, reduced global strain values have been observed in several studies [16, 17, 21, 30–32]. According to our research topic, which should cover the temporal course of myocarditis, we did not correlate the results using an additional healthy control group. However, the values of the control group of Tahir et al. [18] should be reasonably comparable, since a similar scanner was used and the strain analysis was performed with the same software. In our myocarditis population, global circumferential strain values are similar to the control cohort evaluated by Tahir et al. [18], whereas global longitudinal and radial strain values are restricted. This suggests that the circumferential strain can acutely adapt, whereas radial and longitudinal strain has less potential for adaptation.

Since circumferential strain is thought to contribute more to the LVEF than longitudinal strain [33], this could explain why patients with acute myocarditis often have a preserved LVEF despite high myocardial damage, represented by a substantial increase in cardiac biomarkers, ECG changes, and LGE.

LV end-diastolic volume decreased significantly from baseline to follow-up in our study. Importantly, LV dilatation has an influence on strain values due to the change in the fibre course [34, 35]. However, as this is a minor change and its effects should be globally noticeable, we do not assume that this is a source of error in our study.

Our study has several limitations, foremost the retrospective design. While accurate diagnosis of myocarditis remains a challenge, the gold standard of endomyocardial biopsy (EMB) was not performed in this study. However, EMB also has its limitations, mostly resulting from sampling error. Therefore, we applied narrow inclusion criteria and considered only patients with high clinical suspicion of acute myocarditis, according to the ESC Guidelines and positive cardiac MRI criteria for myocardial inflammation, renowned for improving diagnostic accuracy [10, 36]. To minimise confounding, every patient with a relevant comorbidity, which could have an impact on myocardial function, was excluded. Narrow inclusion criteria resulted in a small, but precisely defined population, which conversely might not be generalisable to other myocarditis patient, in particular those without LGE. Moreover, to minimise technical errors we included only patients scanned on the same MRI machine and with identical protocol parameters. Finally, visual qualitative assessment of LGE and segmental strain analysis were performed using the widely used 16-segment model of the AHA. However, due to the focal nature of the disease, taking into account only a single representative basal, midventricular, and apical short axis slice for segmental radial and circumferential strain analysis, as well as a single long axis slice (2CH, 3CH, 4CH) for segmental longitudinal strain analysis might result in a sampling error. The effect of edema as another marker of myocardial inflammation on myocardial function has not been studied, however might have an impact on our results as well.

Conclusion

This study provides insights into the potential mechanisms of myocardial dysfunction and its compensatory mechanisms over the course of acute myocarditis with preserved ejection fraction derived from segmental feature tracking strain analysis. Our results indicate that compensatory mechanisms are highest for circumferential segmental strain parameters and lowest for longitudinal segmental strain parameters. LGE+ segments show an increase in contractility, indicating recovery. LGE– segments show a decrease in contractility, indicating normalisation after a hypercontractile state or an impairment of an initially normal contracting segment. These effects seem to counterbalance each other, resulting in unchanged global function parameters (LVEF and global strain parameters), which suggests that these parameters might be of limited use in monitoring functional recovery in these patients. Future studies with a larger number of patients and a longer follow-up period are required to further improve our understanding of the underlying pathophysiological process, as well as assessing the long-term effects of the disease on myocardial function.

Acknowledgements Tin Nadarevic is a beneficiary of the 2019 European Society of Radiology (ESOR) Visiting Scholarship Program in Cardiac Imaging 2019 at the Department of Cardiology, University Hospital Zurich, Switzerland. Justyna M. Sokolska is a beneficiary of the Polish National Agency for Academic Exchange in "The Iwanow-ska Programme" at the Department of Cardiology, University Hospital Zurich, Switzerland. Mateusz Sokolski is a beneficiary of the 2018 European Society of Cardiology (ESC) Training Grant at the Department of Cardiology, University Hospital Zurich, Switzerland. Ioannis Matziris is a beneficiary of the 2019 European Society of Cardiology (ESC) Training Grant at the Department of Cardiology, University Hospital Zurich, Switzerland. Sokolski I Sabeneficiary of the 2019 European Society of Cardiology (ESC) Training Grant at the Department of Cardiology, University Hospital Zurich, Switzerland. Sokolski I Sabeneficiary of the 2019 European Society of Cardiology (ESC) Training Grant at the Department of Cardiology, University Hospital Zurich, Switzerland. Sokolski I Sabeneficiary of the 2019 European Society of Cardiology (ESC) Training Grant at the Department of Cardiology, University Hospital Zurich, Switzerland.

Author contributions LW: Conceptualization, Data curation, Investigation, Methodology, Project administration, Software, Supervision, Visualization, Writing-original draft, Writing-review and editing. JMS: Investigation, Validation, Writing-review and editing. TN: Investigation, Validation, Writing-review and editing. MK: Investigation, Validation, Writing-original draft, Writing-review and editing. BB: Conceptualization, Data curation, Methodology, Software, Supervision, Writing-original draft, Writing-review and editing. XF: Data curation, Formal analysis, Methodology, Software, Visualization, Writing-original draft, Writing-review and editing. MS: Investigation, Writing-review and editing. JS: Conceptualization, Writing-review and editing. MP: Conceptualization, Writing-review and editing. HA: Conceptualization, Resources, Supervision, Writing-original draft, Writing-review and editing. MR: Conceptualization, Methodology, Project administration, Resources, Software, Supervision, Visualization, Writing-original draft, Writing-review and editing.

Funding Open access funding provided by University of Zurich. This research did not receive any specific grant from funding agencies in the public, commercial, or not-for-profit sectors.

Declarations

Conflict of interest The authors declared no conflicts of interest.

Ethical approval This study had local institutional and ethics committee approval.

Informed consent All patients provided written informed consent.

Consent to publish Not applicable.

Open Access This article is licensed under a Creative Commons Attribution 4.0 International License, which permits use, sharing, adaptation, distribution and reproduction in any medium or format, as long

as you give appropriate credit to the original author(s) and the source, provide a link to the Creative Commons licence, and indicate if changes were made. The images or other third party material in this article are included in the article's Creative Commons licence, unless indicated otherwise in a credit line to the material. If material is not included in the article's Creative Commons licence and your intended use is not permitted by statutory regulation or exceeds the permitted use, you will need to obtain permission directly from the copyright holder. To view a copy of this licence, visit http://creativecommons.org/licenses/by/4.0/.

References

- Francone M, Chimenti C, Galea N, Scopelliti F, Verardo R, Galea R, Carbone I, Catalano C et al (2014) CMR sensitivity varies with clinical presentation and extent of cell necrosis in biopsy-proven acute myocarditis. JACC Cardiovasc Imaging 7(3):254–263. https://doi.org/10.1016/j.jcmg.2013.10.011
- Cooper LT Jr (2009) Myocarditis. N Engl J Med 360(15):1526– 1538. https://doi.org/10.1056/NEJMra0800028
- Jereczek-Fossa BA, Surgo A, Maisonneuve P, Maucieri A, Gerardi MA, Zerini D, Marvaso G, Ciardo D et al (2019) Late toxicity of image-guided hypofractionated radiotherapy for prostate: nonrandomized comparison with conventional fractionation. Radiol Med 124(1):65–78. https://doi.org/10.1007/s11547-018-0937-9
- Nucifora G, Miani D, Di Chiara A, Piccoli G, Artico J, Puppato M, Slavich G, De Biasio M et al (2013) Infarct-like acute myocarditis: relation between electrocardiographic findings and myocardial damage as assessed by cardiac magnetic resonance imaging. Clin Cardiol 36(3):146–152. https://doi.org/10.1002/clc.22088
- Ammirati E, Moroni F, Sormani P, Peritore A, Milazzo A, Quattrocchi G, Cipriani M, Oliva F et al (2017) Quantitative changes in late gadolinium enhancement at cardiac magnetic resonance in the early phase of acute myocarditis. Int J Cardiol 231:216–221. https://doi.org/10.1016/j.ijcard.2016.11.282
- Imanaka-Yoshida K (2020) Inflammation in myocardial disease: From myocarditis to dilated cardiomyopathy. Pathol Int 70(1):1– 11. https://doi.org/10.1111/pin.12868
- Baeßler B, Schaarschmidt F, Stehning C, Schnackenburg B, Maintz D, Bunck AC (2015) A systematic evaluation of three different cardiac T2-mapping sequences at 1.5 and 3T in healthy volunteers. Eur J Radiol 84(11):2161–2170. https://doi.org/10. 1016/j.ejrad.2015.08.002
- Thavendiranathan P, Walls M, Giri S, Verhaert D, Rajagopalan S, Moore S, Simonetti OP, Raman SV (2012) Improved detection of myocardial involvement in acute inflammatory cardiomyopathies using T2 mapping. Circ Cardiovasc Imaging 5(1):102–110. https://doi.org/10.1161/circimaging.111.967836
- Ferreira VM, Piechnik SK, Dall'Armellina E, Karamitsos TD, Francis JM, Ntusi N, Holloway C, Choudhury RP et al (2013) T(1) mapping for the diagnosis of acute myocarditis using CMR: comparison to T2-weighted and late gadolinium enhanced imaging. JACC Cardiovasc Imaging 6(10):1048–1058. https://doi.org/ 10.1016/j.jcmg.2013.03.008
- Ferreira VM, Schulz-Menger J, Holmvang G, Kramer CM, Carbone I, Sechtem U, Kindermann I, Gutberlet M et al (2018) Cardiovascular magnetic resonance in nonischemic myocardial inflammation: expert recommendations. J Am Coll Cardiol 72(24):3158–3176. https://doi.org/10.1016/j.jacc.2018.09.072
- Berg J, Kottwitz J, Baltensperger N, Kissel CK, Lovrinovic M, Mehra T, Scherff F, Schmied C et al (2017) Cardiac magnetic resonance imaging in myocarditis reveals persistent disease activity despite normalization of cardiac enzymes and inflammatory parameters at 3-month follow-up. Circ Heart Fail. https://doi.org/ 10.1161/circheartfailure.117.004262

- Friedrich MG, Sechtem U, Schulz-Menger J, Holmvang G, Alakija P, Cooper LT, White JA, Abdel-Aty H et al (2009) Cardiovascular magnetic resonance in myocarditis: a JACC white paper. J Am Coll Cardiol 53(17):1475–1487. https://doi.org/10.1016/j.jacc. 2009.02.007
- Stensaeth KH, Hoffmann P, Fossum E, Mangschau A, Sandvik L, Klow NE (2012) Cardiac magnetic resonance visualizes acute and chronic myocardial injuries in myocarditis. Int J Cardiovasc Imaging 28(2):327–335. https://doi.org/10.1007/s10554-011-9812-7
- Redheuil AB, Kachenoura N, Laporte R, Azarine A, Lyon X, Jolivet O, Frouin F, Mousseaux E (2007) Interobserver variability in assessing segmental function can be reduced by combining visual analysis of CMR cine sequences with corresponding parametric images of myocardial contraction. J Cardiovasc Magn Reson 9(6):863–872. https://doi.org/10.1080/10976640701693626
- Scatteia A, Baritussio A, Bucciarelli-Ducci C (2017) Strain imaging using cardiac magnetic resonance. Heart Fail Rev 22(4):465– 476. https://doi.org/10.1007/s10741-017-9621-8
- Baeßler B, Schaarschmidt F, Dick A, Michels G, Maintz D, Bunck AC (2016) Diagnostic implications of magnetic resonance feature tracking derived myocardial strain parameters in acute myocarditis. Eur J Radiol 85(1):218–227. https://doi.org/10.1016/j.ejrad. 2015.11.023
- Baeßler B, Treutlein M, Schaarschmidt F, Stehning C, Schnackenburg B, Michels G, Maintz D, Bunck AC (2017) A novel multiparametric imaging approach to acute myocarditis using T2-mapping and CMR feature tracking. J Cardiovasc Magn Reson 19(1):71. https://doi.org/10.1186/s12968-017-0387-x
- Tahir E, Starekova J, Muellerleile K, Freiwald E, von Stritzky A, Münch J, Avanesov M, Weinrich JM et al (2019) Impact of myocardial fibrosis on left ventricular function evaluated by feature-tracking myocardial strain cardiac magnetic resonance in competitive male triathletes with normal ejection fraction. Circ J 83(7):1553–1562. https://doi.org/10.1253/circj.CJ-18-1388
- Gastl M, Gotschy A, Polacin M, Vishnevskiy V, Meyer D, Sokolska J, Tanner FC, Alkadhi H et al (2019) Determinants of myocardial function characterized by CMR-derived strain parameters in left ventricular non-compaction cardiomyopathy. Sci Rep 9(1):15882. https://doi.org/10.1038/s41598-019-52161-1
- Polacin M, Karolyi M, Eberhard M, Gotschy A, Baessler B, Alkadhi H, Kozerke S, Manka R (2021) Segmental strain analysis for the detection of chronic ischemic scars in non-contrast cardiac MRI cine images. Sci Rep 11(1):12376. https://doi.org/10.1038/ s41598-021-90283-7
- André F, Stock FT, Riffel J, Giannitsis E, Steen H, Scharhag J, Katus HA, Buss SJ (2016) Incremental value of cardiac deformation analysis in acute myocarditis: a cardiovascular magnetic resonance imaging study. Int J Cardiovasc Imaging 32(7):1093–1101. https://doi.org/10.1007/s10554-016-0878-0
- 22. Caforio AL, Pankuweit S, Arbustini E, Basso C, Gimeno-Blanes J, Felix SB, Fu M, Heliö T et al (2013) Current state of knowledge on aetiology, diagnosis, management, and therapy of myocarditis: a position statement of the European Society of Cardiology Working Group on Myocardial and Pericardial Diseases. Eur Heart J 34(33):2636–2648. https://doi.org/10.1093/eurheartj/eht210
- Mangion K, Clerfond G, McComb C, Carrick D, Rauhalammi SM, McClure J, Corcoran DS, Woodward R et al (2016) Myocardial strain in healthy adults across a broad age range as revealed by cardiac magnetic resonance imaging at 1.5 and 3.0T: Associations of myocardial strain with myocardial region, age, and sex. J Magn Reson Imaging 44(5):1197–1205. https://doi.org/10.1002/ jmri.25280
- 24. Schuster A, Morton G, Hussain ST, Jogiya R, Kutty S, Asrress KN, Makowski MR, Bigalke B et al (2013) The intra-observer reproducibility of cardiovascular magnetic resonance myocardial feature tracking strain assessment is independent of field strength.

Eur J Radiol 82(2):296–301. https://doi.org/10.1016/j.ejrad.2012. 11.012

- 25. Schulz-Menger J, Bluemke DA, Bremerich J, Flamm SD, Fogel MA, Friedrich MG, Kim RJ, von Knobelsdorff-Brenkenhoff F et al (2013) Standardized image interpretation and post processing in cardiovascular magnetic resonance: Society for Cardiovascular Magnetic Resonance (SCMR) board of trustees task force on standardized post processing. J Cardiovasc Magn Reson 15(1):35. https://doi.org/10.1186/1532-429x-15-35
- Gräni C, Eichhorn C, Bière L, Kaneko K, Murthy VL, Agarwal V, Aghayev A, Steigner M et al (2019) Comparison of myocardial fibrosis quantification methods by cardiovascular magnetic resonance imaging for risk stratification of patients with suspected myocarditis. J Cardiovasc Magn Reson 21(1):14. https://doi.org/10.1186/s12968-019-0520-0
- 27. Cerqueira MD, Weissman NJ, Dilsizian V, Jacobs AK, Kaul S, Laskey WK, Pennell DJ, Rumberger JA et al (2002) Standardized myocardial segmentation and nomenclature for tomographic imaging of the heart. A statement for healthcare professionals from the Cardiac Imaging Committee of the Council on Clinical Cardiology of the American Heart Association. Circulation 105(4):539–542. https://doi.org/10.1161/hc0402.102975
- Barreiro-Pérez M, Curione D, Symons R, Claus P, Voigt JU, Bogaert J (2018) Left ventricular global myocardial strain assessment comparing the reproducibility of four commercially available CMR-feature tracking algorithms. Eur Radiol 28(12):5137– 5147. https://doi.org/10.1007/s00330-018-5538-4
- Morais P, Marchi A, Bogaert JA, Dresselaers T, Heyde B, D'Hooge J, Bogaert J (2017) Cardiovascular magnetic resonance myocardial feature tracking using a non-rigid, elastic image registration algorithm: assessment of variability in a real-life clinical setting. J Cardiovasc Magn Reson 19(1):24. https://doi.org/10. 1186/s12968-017-0333-y
- 30. Uppu SC, Shah A, Weigand J, Nielsen JC, Ko HH, Parness IA, Srivastava S (2015) Two-dimensional speckle-tracking-derived segmental peak systolic longitudinal strain identifies regional myocardial involvement in patients with myocarditis and

normal global left ventricular systolic function. Pediatr Cardiol 36(5):950–959. https://doi.org/10.1007/s00246-015-1105-9

- Meindl C, Paulus M, Poschenrieder F, Zeman F, Maier LS, Debl K (2021) Patients with acute myocarditis and preserved systolic left ventricular function: comparison of global and regional longitudinal strain imaging by echocardiography with quantification of late gadolinium enhancement by CMR. Clin Res Cardiol 110(11):1792–1800. https://doi.org/10.1007/s00392-021-01885-0
- Luetkens JA, Petry P, Kuetting D, Dabir D, Schmeel FC, Homsi R, Schild HH, Thomas D (2018) Left and right ventricular strain in the course of acute myocarditis: a cardiovascular magnetic resonance study. Rofo 190(8):722–732. https://doi.org/10. 1055/a-0585-0271
- Stokke TM, Hasselberg NE, Smedsrud MK, Sarvari SI, Haugaa KH, Smiseth OA, Edvardsen T, Remme EW (2017) Geometry as a confounder when assessing ventricular systolic function: comparison between ejection fraction and strain. J Am Coll Cardiol 70(8):942–954. https://doi.org/10.1016/j.jacc.2017.06.046
- Buckberg GD, Hoffman JI, Coghlan HC, Nanda NC (2015) Ventricular structure-function relations in health and disease: part II. Clinical considerations. Eur J Cardiothorac Surg 47(5):778–787. https://doi.org/10.1093/ejcts/ezu279
- Buckberg GD, Nanda NC, Nguyen C, Kocica MJ (2018) What is the heart? Anatomy, function, pathophysiology, and misconceptions. J Cardiovasc Develop Dis. https://doi.org/10.3390/jcdd5 020033
- 36. Luetkens JA, Faron A, Isaak A, Dabir D, Kuetting D, Feisst A, Schmeel FC, Sprinkart AM et al (2019) Comparison of original and 2018 Lake Louise Criteria for diagnosis of acute myocarditis: results of a validation cohort. Radiol Cardiothorac Imaging. https://doi.org/10.1148/ryct.2019190010

Publisher's Note Springer Nature remains neutral with regard to jurisdictional claims in published maps and institutional affiliations.