



Correction: Endoscopic ultrasound-guided tissue acquisition for the histopathological diagnosis of autoimmune pancreatitis

Atsushi Kanno¹ · Kiichi Tamada¹ · Noriyoshi Fukushima² · Alan Kawarai Lefor³ · Hironori Yamamoto¹

Published online: 21 January 2023

© The Author(s), under exclusive licence to The Japan Society of Ultrasonics in Medicine 2023

Correction: Journal of Medical Ultrasonics (2021) 48:555–563

<https://doi.org/10.1007/s10396-021-01144-9>

In the original publication of the article, the Fig. 4d was missing from this article; the figure should have appeared as shown below.

The original article has been corrected.

The original article can be found online at <https://doi.org/10.1007/s10396-021-01144-9>.

✉ Atsushi Kanno
atsushih@jichi.ac.jp

¹ Division of Gastroenterology, Department of Medicine, Jichi Medical University, 3311-1 Yakushiji, Shimotsuke, Tochigi 329-0498, Japan

² Department of Pathology, Jichi Medical University, Shimotsuke, Japan

³ Department of Surgery, Jichi Medical University, Shimotsuke, Japan

Fig. 4 Histological sampling process. **a** Pushing the collected specimen onto the glass slide. **b** Transferring the tubular solid mass into a Petri dish filled with formalin. **c** Cutting and removing the white portion of the specimen with a disposable injection needle. **d** Placing the white mass in a container containing formalin



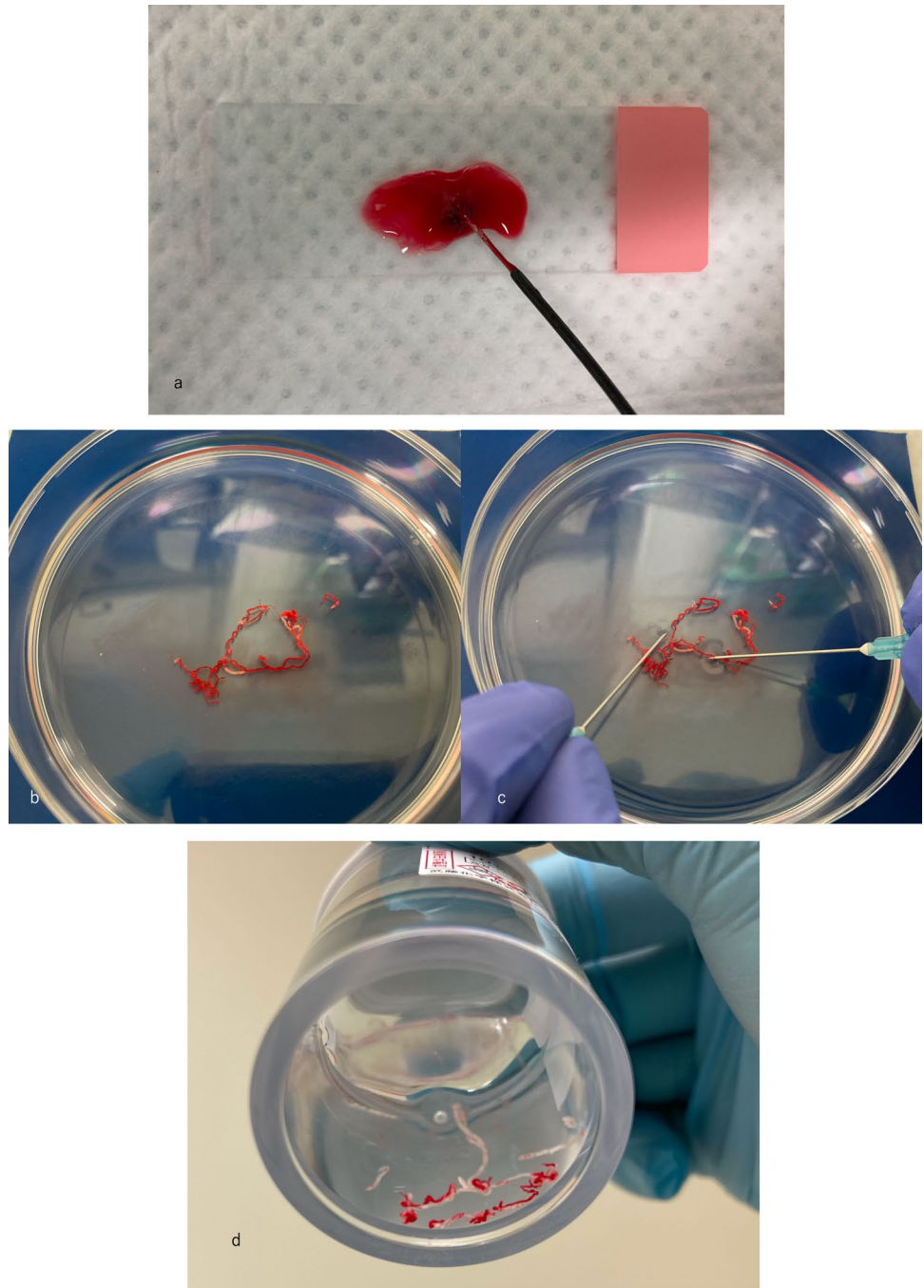

Publisher's Note Springer Nature remains neutral with regard to jurisdictional claims in published maps and institutional affiliations.