



Correction to: Feasibility of intraoperative ultrasound of the small bowel during Crohn's disease surgery

V. Celentano^{1,2} · R. Beable¹ · C. Ball¹ · K. G. Flashman¹ · R. Reeve¹ · C. Fogg³ · M. Harper² · A. Higginson¹

Published online: 6 February 2023
© The Author(s) 2023

**Correction to: Techniques in Coloproctology (2020)
24:965–969**

<https://doi.org/10.1007/s10151-020-02268-9>

In this article the wrong figure appeared as Fig. 5; the figure should have appeared as shown below.

The original article has been corrected.

Open Access This article is licensed under a Creative Commons Attribution 4.0 International License, which permits use, sharing, adaptation, distribution and reproduction in any medium or format, as long as you give appropriate credit to the original author(s) and the source, provide a link to the Creative Commons licence, and indicate if changes were made. The images or other third party material in this article are included in the article's Creative Commons licence, unless indicated otherwise in a credit line to the material. If material is not included in the article's Creative Commons licence and your intended use is not permitted by statutory regulation or exceeds the permitted use, you will need to obtain permission directly from the copyright holder. To view a copy of this licence, visit <http://creativecommons.org/licenses/by/4.0/>.

Publisher's Note Springer Nature remains neutral with regard to jurisdictional claims in published maps and institutional affiliations.

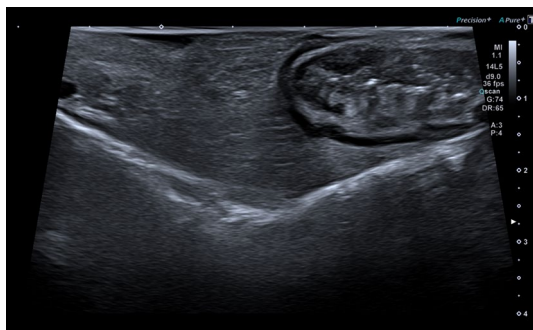

Fig. 5 Mesenteric thickening on intraoperative ultrasound. *Thickening of the small bowel mesentery

The original article can be found online at <https://doi.org/10.1007/s10151-020-02268-9>.

✉ V. Celentano
valeriocelentano@yahoo.it

¹ Queen Alexandra Hospital, Portsmouth Hospitals NHS Trust, Portsmouth, UK

² University of Portsmouth, Portsmouth, UK

³ University of Southampton, Southampton, UK