

P.-S. Koh • A.C. Roslani • M. Leow • C.L. Ng • G.E. Lee

Faculty of Medicine, University of Malaya, Kuala Lumpur, Malaysia

Locally advanced anourogenital verrucous carcinoma: a multidisciplinary approach



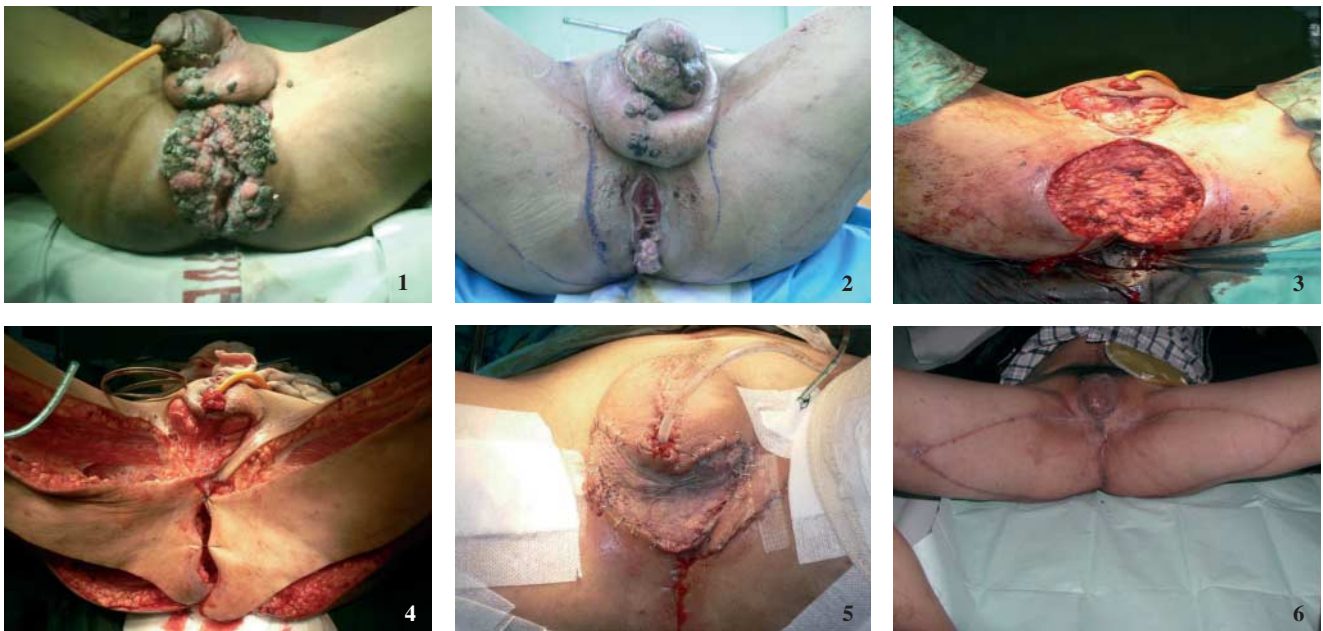

The optimum management of verrucous carcinoma is uncertain owing to its rarity. A multidisciplinary approach should be taken when contemplating surgery for locally advanced lesions.

1 A fungating anal tumour with palpable groin nodes and warty lesions over the penis and scrotum. The tumour was resected abdominoperineally. Histology confirmed anourogenital verrucous carcinoma. **2** Warty recurrences occurred in the perineal wound within a month of surgery. **3** Large perineal defect following wide local excision with penile amputation and urethrostomy. **4** Bilateral medial thigh V-Y fasciocutaneous advancement flaps. **5** Scrotal defects closed by split-thickness skin grafting. **6** Wound healing uncomplicated with no evidence of recurrence at 3 months.