HISTORY OF NEUROLOGY



Sir Gordon Morgan Holmes (1876–1965): one of the founders of modern neurology

Jarosław Jerzy Sak¹ · Andrzej Grzybowski^{2,3} · Jacek Baj⁴

Received: 16 July 2017 / Accepted: 27 October 2017 / Published online: 7 November 2017 © The Author(s) 2017. This article is an open access publication

Abstract Sir Gordon Morgan Holmes (1876–1965) was one of the most important founders of modern neurology and a great teacher and scientist. He was the first scientist to challenge the theory of the unitary function of the cerebellum and described cerebellar disorders. Holmes together with Thomas Grainger Stewart (1877–1957) described 40 cases of the rebound phenomenon in cerebellar disease (Stewart-Holmes maneuver or Stewart-Holmes test). He also described the symptoms of inherited neurodegenerative spinocerebellar ataxia involving the olivary nucleus (Gordon-Holmes syndrome). Independently from the Australian neurologist William John Adie (1886–1935), he described the partial iridoplegia (Holmes-Adie pupil or Holmes-Adie syndrome). His teaching skills became clearly visible in Goulstonian and Croonian lectures dedicated to spinal cord injuries.

 $\textbf{Keywords} \ \, \text{Gordon Morgan Holmes} \cdot \text{Stewart-Holmes} \\ \text{maneuver} \cdot \text{Stewart-Holmes test} \cdot \text{Gordon-Holmes syndrome} \cdot \\ \text{Holmes-Adie pupil}$

- Department of Ethics and Human Philosophy, Medical University of Lublin, ul. Staszica 4/6 (Collegium Maximum), 20-081 Lublin, Poland
- Department of Ophthalmology, Poznań City Hospital, ul. Szwajcarska 3, 61-285 Poznań, Poland
- Department of Ophthalmology, University of Warmia and Mazury, Olsztyn, Poland
- Department of Normal Anatomy, Medical University of Lublin, ul. Jaczewskiego 4 (Collegium Anatomicum), 20-090 Lublin, Poland

Introduction

2016 marks the 140th anniversary of the birth of an Irish neurologist Sir Gordon Morgan Holmes (1876–1965) (Fig. 1) who through his research on the cerebellum and the visual cortex made a significant contribution to the development of neurology. He is also considered one of the most important founders of modern neurology and a great teacher and scientist [1, 2]. Nowadays, neurologists use eponyms such as Gordon-Holmes syndrome and Holmes-Adie syndrome in symptomatologic descriptions. What is more, the Stewart-Holmes test is still an important part of neurological diagnostics.

Biographical sketch

Holmes was born on January 22, 1876, in Dillon House, Castlebellingham (County Louth, Ireland) 40 miles north of Dublin. He had three brothers and three sisters. His father Gordon Holmes was a farmer from the Louth County. Holmes' choice of a medical career was probably influenced by his mother's Kathleen's passing away when he was just a child [2, 3]. The first stage of his education was at the Dundalk Educational Institute where despite his struggle with dyslexia, he was an excellent pupil [3]. He graduated from his medical studies at Trinity College in Dublin in 1897, obtaining a B.A., Senior Moderator in Natural Science degree. In the beginning of his career, he worked as a ship's surgeon on a ship sailing to New Zealand. After returning from the Antipodes a year later, thanks to the Stewart Scholarship in Nervous and Mental Diseases from Trinity College, he was able to participate in a foreign scientific internship at the Senckenberg Institute in Frankfurt-am-Main (Germany) [2, 3]. He gained his knowledge in comparative anatomy and histology of the nervous



170 Neurol Sci (2018) 39:169–171



Fig. 1 Sir Gordon Morgan Holmes (1876–1965). Photo made by Stoneman W, 16 June 1933. Source: National Portrait Gallery, London. http://www.npg.org.uk/collections/search/portraitLarge/mw109878/Sir-Gordon-Morgan-Holmes

system under the direction of Carl Weigert (1845-1904) and in neuroanatomy under Ludwig Edinger (1855–1918) [1–3]. Edinger, appreciating the abilities of the young doctor, offered him a job as an assistant [1]. However, in 1903, Holmes decided to return to the British Isles and tie his professional career for subsequent years with the National Hospital for Nervous Diseases, Queen Square in London, which apart from the Pitié-Salpêtrière Hospital in Paris, was one of the two most important European neurological centers of that time [3]. Initially, he worked there as a house-physician and then as a Resident Medical Officer [1-3]. In 1903, Holmes also obtained his MD degree. In 1906, he became the director of clinical research, and in 1909, was appointed honorary physician to the National Hospital. This position allowed him to develop a private neurological practice on Harley Street in London. During this time, he also served as a consulting physician to the Charing Cross Hospital and the Royal Ophthalmic Hospital (Moorfields Eye Hospital) [3]. Since 1909, he carried out intensive research in neuroanatomy and neuropathology and since 1911 also in the field of neurophysiology. In 1910, he was going to join an expedition to the South Pole organized by Robert Falcon Scott (1868–1912); however; these plans were ruined due to a ruptured Achilles tendon [3]. Scott's expedition reached the South Pole in 1912, but the way back turned out tragic for all of the participants. Each year, Holmes organized a three-day boat trips on the Thames from Oxford to London for his co-workers and students. After the outbreak of the First World War in 1914,

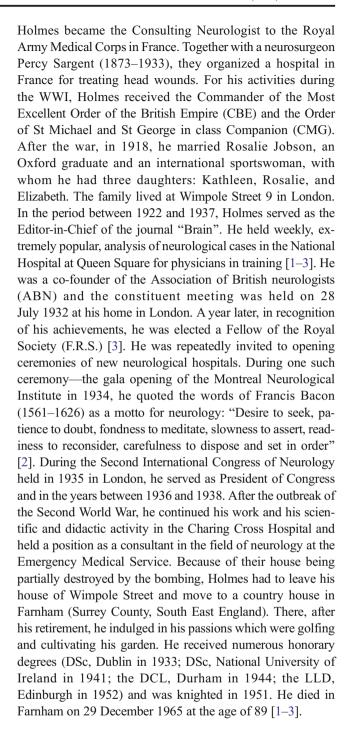

Holmes' scientific achievements

Prior to the outbreak of the WWI Holmes, together with Henry Head (1861–1940) worked on the identification of visual pathways [4]. He was a careful researcher who during the WWI made numerous observations on the dysfunctions of the cerebellum, spinal cord, and visual impairments among patients with gunshot wounds [5]. It should be underlined that the development of military technology during the WWI



Neurol Sci (2018) 39:169–171

indirectly contributed to the advancement of knowledge about pathophysiology of the occipital cortex and the visual pathways. The bullets fired from rifles with low caliber but high kinetic energy relatively easily penetrated the skull without making cavitation or shock waves in the brain and neither the US marine Borps Doughboy helmet nor the British "Brodie" helmets were good protection for the occipital part of the soldiers' heads [6, 7]. Skull fractures and occipital cortex damage were quite frequent on the WWI battlefields due to gunshot wounds. Therefore, Holmes as well as other physicians had numerous opportunities to conduct observations and analyzes, which in turn significantly contributed to the progress of understanding of the visual pathways [5–7]. Holmes in collaboration with the Ophthalmic Surgeon Consulting William Lister (1868–1944) performed perimetry on over 400 wounded soldiers. He mapped the line trajectory of gunshot wounds using X-rays and cross-sectional models of skull and brain [7]. He included his observations in among others the Goulstonian Lectures [8]. In 1918, Holmes described six cases of a visual disorientation with optic ataxia and bilateral posterior parietal cortex lesions which were due to perforating gunshot injuries of the head (Bálint-Holmes syndrome) [9].

He was also the first scientist to challenge the theory of the unitary function of the cerebellum and described cerebellar disorders through the following symptoms ataxia, asthenia, adiadochokinesia, and rebound [10]. Holmes together with Thomas Grainger Stewart (1877–1957) [1] described and explained 40 cases of the rebound phenomenon in cerebellar disease (Stewart-Holmes maneuver or Stewart-Holmes test) [11]. Holmes also described the symptoms of inherited neurodegenerative spinocerebellar ataxia involving the olivary nucleus (Gordon-Holmes syndrome). In 1931, independently from the Australian neurologist William John Adie (1886–1935), with whom he worked during his stay in France, he described the partial iridoplegia (Holmes-Adie pupil or Holmes-Adie syndrome) [12].

Holmes' impact on contemporary neurology

It is worth to underline that Holmes' achievements in mapping the visual pathways have had a decisive impact on the progress of neurological knowledge although many other researchers including Pierre Marie (1853–1940), Walthur Poppelreuter (1886–1939), George Riddoch (1888–1947), or Sir Charles Symonds (1890–1978) conducted similar research in this field [6, 7]. Holmes accurately identified the main features of the retinal projection on the cortex. The method of testing the visual pathways used by Holmes in the WWI was also applied during similar research conducted in wounded soldiers of the WWII [6]. Holmes also contributed to the

increase of knowledge of cerebellar disorders. The Stewart-Holmes test permanently entered the arsenal of neurological disorders diagnostic methods. Essential for modern neurological diagnostics is the Holmes-Adie syndrome, which is differentiated from the generalized neuropathy [13]. What is more, recent research suggests a genetic predisposition of the Gordon-Holmes syndrome [14].

Author Contributions The authors alone are responsible for the content and writing of this paper.

Compliance with ethical standards

Conflict of interest The authors declare that they have no conflict of interest.

Open Access This article is distributed under the terms of the Creative Commons Attribution 4.0 International License (http://creativecommons.org/licenses/by/4.0/), which permits unrestricted use, distribution, and reproduction in any medium, provided you give appropriate credit to the original author(s) and the source, provide a link to the Creative Commons license, and indicate if changes were made.

References

- Walshe FM (1966) Sir Gordon Morgan Holmes, C.M.G., C.B.E., F.R.S. Nature 209:853–854
- Penfield W (1967) Obituaries. Sir Gordon Morgan Holmes (1876-1965). J Neurol Sci 5:185–192
- Beighton P, Beighton G (1997) Holmes, Sir Gordon (1876-1965).
 In: The person behind the syndrome. Springer-Verlag Ltd., London, pp 82–83
- Head H, Holmes GM (1911) Sensory disturbances from cerebral lesions. Brain 34:102–254
- Holmes GM (1917) The symptoms of acute cerebellar injuries due to gunshot injuries. Brain 40:461–535
- Lanska DJ (2014) Holmes, Gordon. In: Aminoff MJ, Daroff RB (eds) Encyclopedia of the Neurological Sciences, vol 1. Elsevier Academic Press, Cambridge, pp 605–607
- Lanska DJ (2016) Elaboration of the visual pathways from the study of war-related cranial injuries: the period from the Russo-Japanese War to World War I. Front Neurol Neurosci 38:31–42
- Holmes GM (1915) On spinal injuries of warfare. Goulstonian Lectures. BMJ 2:769–774 815–21, 855–61
- Holmes GM (1918) Disturbances of visual orientation. Br J Ophthalmol 2:449–468
- Holmes GM. (1922) On the clinical symptoms of cerebellar disease.
 Croonian Lectures. Lancet 202: lecture I:1177–182, 1231–1237 and lecture II:59–65,111–115
- Stewart G, Holmes GM (1904) Symptomatology of cerebellar tumours: a study of forty cases. Brain 27:522–591
- Holmes G (1931) Partial iridoplegia associated with symptoms of other disease of the nervous system. Tr Ophth Soc UK 51:209–228
- Bremner FD, Smith SE (2007) Bilateral tonic pupils: Holmes Adie syndrome or generalised neuropathy? Br J Ophthalmol 91:1620–1623
- Husain N, Yuan Q, Yen YC, Pletnikova O, Sally DQ, Worley P, Bichler Z, Shawn Je H (2017) TRIAD3/RNF216 mutations associated with Gordon Holmes syndrome lead to synaptic and cognitive impairments via Arc misregulation. Aging Cell 16:281–292

