Cell Tissue Res (2015) 362:689–690
DOI 10.1007/s00441-015-2284-7

ERRATUM

# Erratum to: Molecular organization and fine structure of the human tectorial membrane: is it replenished?

**Hisamitsu Hayashi[1,2] · Annelies Schrott-Fischer[3] · Rudolf Glueckert[3] · Wei Liu[4] · Willi Salvenmoser[5] · Peter Santi[6] · Helge Rask-Andersen[1]**

Published online: 18 September 2015


**Erratum to: Cell and Tissue Research**
**DOI 10.1007/s00441-015-2225-5**

The original version of this article inadvertently contained a mistake. Figure 6a (left inset); **the scale value was shown as 10 μm but should be 1 mm**.

The online version of the original article can be found at: http://dx.doi.org/10.1007/s00441-015-2225-5.

✉ Hisamitsu Hayashi
hisamitsu.hayashi@surgsci.uu.se

✉ Rudolf Glueckert
rudolf.glueckert@i-med.ac.at

Annelies Schrott-Fischer
annelies.schrott@i-med.ac.at

Wei Liu
lwoo24@gmail.com

Willi Salvenmoser
willi.salvenmoser@uibk.ac.at

Peter Santi
psanti@umn.edu

Helge Rask-Andersen
helge.rask-andersen@akademiska.se

[1] Department of Surgical Sciences, Head and Neck Surgery, Section of Otolaryngology, Uppsala University Hospital, Uppsala SE-751 85, Sweden

[2] Department of Otolaryngology, Gifu University Graduate School of Medicine, 1-1 Yanagido, Gifu, Gifu 501-1194, Japan

[3] Department of Otolaryngology, Medical University of Innsbruck, Anichstr. 35, A-6020 Innsbruck, Austria

[4] Department of Surgical Sciences, Section of Otolaryngology, Uppsala University Hospital, Uppsala SE-751 85, Sweden

[5] Institute of Zoology, University of Innsbruck, Innsbruck, Austria

[6] Department of Otolaryngology, University of Minnesota, Lions Research Building, 2001 Sixth St. SE, Minneapolis, MN 55455, USA

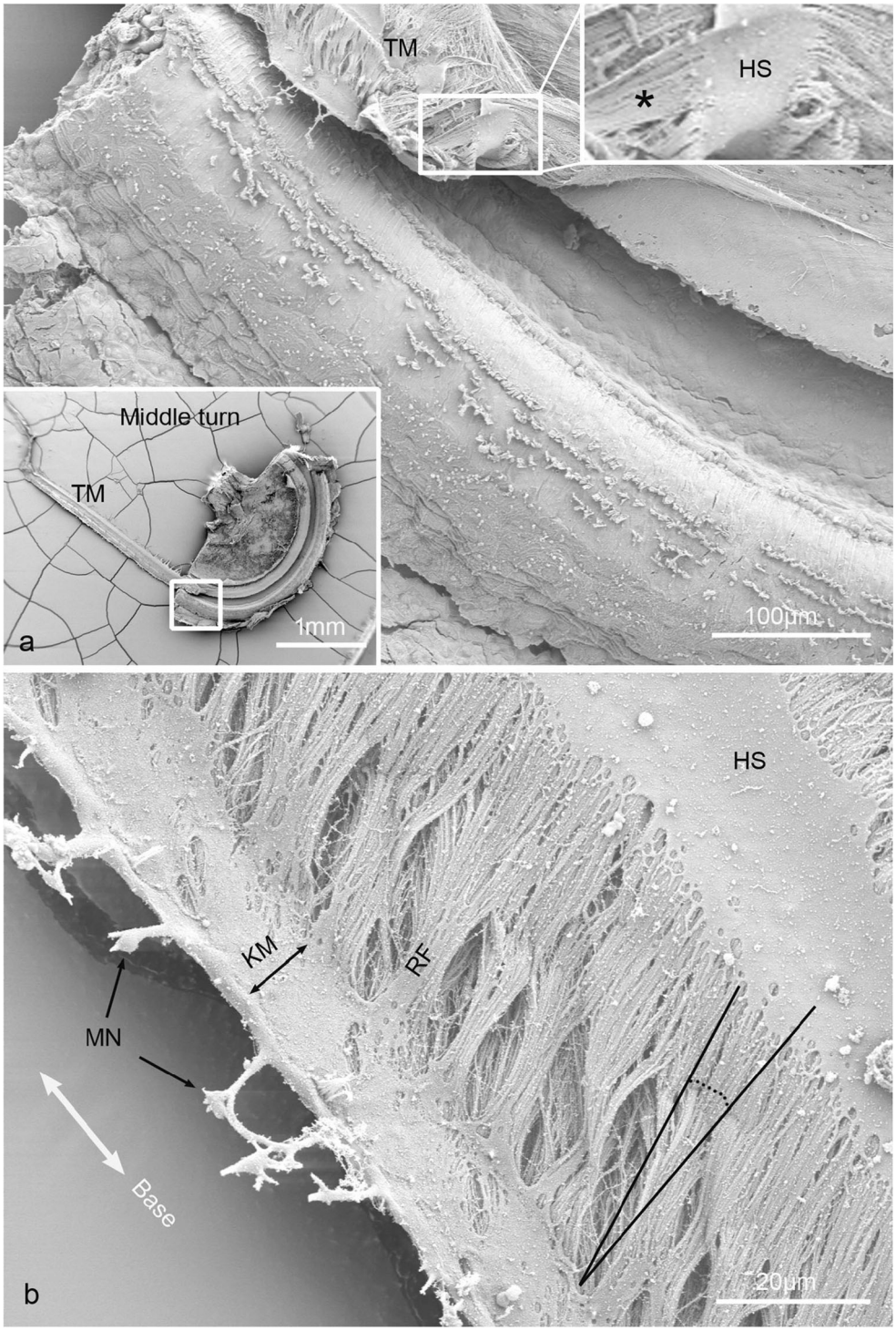


**Fig. 6** SEM of the inferior surface of the human tectorial membrane. **a** The tectorial membrane was "stripped" away from the acoustic crest and placed with its inferior surface facing upwards (*left inset*). The *framed area* is magnified (middle turn). The *right inset* shows Hensen's stripe with radial fibers (*asterisk*) running from the marginal net. *HS* Hensen's stripe, *TM* tectorial membrane. 55-year-old male. **b** Radial fiber (*RF*) bundles run along the inferior surface and merge with the HS and Kimura's membrane (*KM*). *MN* marginal net