RESEARCH



Toxoplasma gondii infection in goats: serological, pathological, and clinical monitoring during gestation

Júnior Mário Baltazar de Oliveira¹ · Bruno Pajeú e Silva¹ · Müller Ribeiro-Andrade² · Wagnner José Nascimento Porto² · Renata Pimentel Bandeira de Melo¹ · José Wilton Pinheiro Junior¹ · Andréa Alice da Fonseca Oliveira¹ · Rinaldo Aparecido Mota¹

Received: 2 May 2022 / Accepted: 19 August 2022 / Published online: 30 August 2022 © The Author(s), under exclusive licence to Springer-Verlag GmbH Germany, part of Springer Nature 2022

Abstract

This study aimed to evaluate *Toxoplasma gondii* infection in pregnant goats. The goats were divided into two groups: group one (G1) comprised of 31 pregnant goats naturally infected with *T. gondii*, and group two (G2) comprised of seven uninfected pregnant goats from a flock with a history of abortion due to toxoplasmosis. Serological investigation, ultrasonography, and clinical testing were performed on all goats during gestation. Serum samples from goats and their offspring (precolostral) were collected to evaluate the vertical transmission of *T. gondii*. Samples from placentas and aborted fetuses were also collected for molecular and histopathological analysis. Results showed that in G1, estrus recurrence occurred in 22.6% (7/31) of the goats, embryonic death in 3.3% (1/31), and abortion in 19.4% (6/31). An increase in anti-*T. gondii* antibodies was observed in G1 goats at day 150 of pregnancy. *T. gondii* DNA was detected in 42.8% (3/7) of aborted fetuses and was associated with histopathological lesions caused by this parasite. Moreover, toxoplasmosis in field conditions caused by genotype ToxoDB #1 in pregnant goats resulted in severe reproductive loss in the flock.

Keywords Caprine · Toxoplasmosis · Reproductive loss · Abortion · Pregnant goats

Introduction

Toxoplasmosis is caused by the obligate intracellular protozoan *Toxoplasma gondii* that infects a wide variety of warm-blooded animals. *T. gondii* infection in goats is highly prevalent worldwide and is considered an important cause of reproductive disorders (Dubey 2010). The main route of *T. gondii* transmission in goats is horizontal and occurs through the ingestion of food or water contaminated with sporulated

Section Editor: Berit Bangoura

Júnior Mário Baltazar de Oliveira died due to COVID-19 during the preparation of this paper.

Rinaldo Aparecido Mota rinaldo.mota@hotmail.com

¹ Department of Veterinary Medicine, Universidade Federal Rural de Pernambuco, Rua Dom Manoel de Medeiros, Dois Irmãos, Recife, Pernambuco 52171-900, Brazil

² Institute of Biological Sciences and Health, Universidade Federal de Alagoas, Av. Lourival Melo Mota, Tabuleiro Do Martins, Maceió, Alagoas 57072-900, Brazil oocysts of the parasite (Tzanidakis et al. 2012). However, congenital transplacental transmission may also contribute to the maintenance and dissemination of the protozoan infection in flocks (Dubey 2010).

Transplacental transmission can occur endogenously when there is a reactivation of the parasite in chronically infected animals due to changes in immune response patterns during pregnancy, or exogenously, when animals become infected with sporulated oocysts during pregnancy (Trees and Williams 2005). *T. gondii* causes tissue lesions in infected animals (Uggla and Buxton 1990). These lesions are characterized microscopically by areas of necrosis and inflammation, and the presence of mononuclear cells has been observed in the central nervous system, liver, and lungs of aborted fetuses (Dubey 1989). In the placenta of infected animals, areas of necrosis and calcification of the cotyledonary mesenchymal cells have been observed (Unzaga et al. 2014), and in cases of acute infection, thrombosis and infarct areas have been observed in the caruncles (Castaño et al. 2014).

Although previous studies have shown transplacental vertical transmission in goats experimentally infected with *T. gondii* oocysts (Lafi et al. 2014) and in naturally infected

goats (Misurová et al. 2009), few studies have focused on the importance of this type of transmission in goat herds naturally infected with the protozoan.

Due to the paucity of data on the dynamics of natural *T. gondii* infection in pregnant goats, the objective of this study was to describe the clinical, serological, molecular, and histopathological findings in aborted fetuses and placentas of goats naturally infected with *T. gondii*.

Materials and methods

Ethical approval

This study was approved by the Ethics Committee on Animal Use of *Universidade Federal Rural de Pernambuco* (license number 122/2015) and was conducted following the ethical principles of animal experimentation adopted by the Brazilian College of Animal Experimentation.

Experimental design: sampling and clinical monitoring

Initially, 52 adult goats were selected for inclusion in this study. The goats were divided into two groups: group 1 (G1) comprised of 41 multiparous goats positive in Enzymelinked immunosorbent assay (ELISA) for *T. gondii*, and group 2 (G2) or the control group comprised of 11 goats serologically negative for *T. gondii* in the ELISA test. The reproductive management of all goats followed a breeding season using the male effect to induce estrus. Pregnancy was confirmed by transrectal ultrasound (Ultrasson model Mind-ray Dp-2200) 30 days after natural mating. Ultrasonography was performed every month to monitor fetal viability until delivery. After the pregnancy was confirmed, 31 goats were maintained in G1 and 7 were maintained in G2. Clinical and serological parameters were evaluated in all goats along with the analysis of the aborted fetuses and placentas.

ELISA revealed that all goats included in the experiment were negative for *Neospora caninum*, *Brucella* spp., *Chlamydophila abortus*, *Coxiella burnetii*, and *Campylobacter* spp.

Goats were kept in an intensive system, in their original farm that is located in Northeast Brazil, and fed with corn silage (*Zea mays*), elephant grass (*Pennisetum purpureum*), and concentrated feed twice daily. They had free access to water and mineral supplements ad libitum.

IgG response in pregnant goats

To study the kinetics of anti-*T. gondii* antibodies during pregnancy, 31 pregnant goats from G1 and seven from G2 were monitored serologically using ELISA at 30-day

intervals during the gestation period. Blood samples were collected by puncturing the jugular vein in tubes without anticoagulant (Vacutainer® type), and the samples were kept at room temperature until clot retraction occurred. Subsequently, the samples were centrifuged at $1090 \times g$ for 10 min to separate the serum and stored at -20 °C until serological processing.

Evaluation of the vertical transmission rate (precolostral serology)

To evaluate the vertical transmission rate of *T. gondii* in G1 goats, precolostral serum samples were collected from all kids after parturition but before colostrum ingestion to investigate the presence of antibodies using the indirect immunofluorescence assay (IFA).

Monitoring abortion cases

Goats from G1 that aborted during the experiment underwent clinical examination. Blood was collected from these goats to investigate the presence of antibodies against *T. gondii* at the time of abortion using ELISA. Aborted fetuses were inspected for macroscopic lesions, and the brain, thymus, lungs, heart, liver, and skeletal muscle were collected and stored in 10% buffered formalin for histopathological processing. Brain samples were also collected for extraction of the genomic DNA and PCR analysis.

Analysis of T. gondii DNA and placental histopathology

Sixteen placentas from G1 goats and seven placentas from G2 goats were subjected to molecular and histopathological evaluation to identify the lesions associated with *T. gondii*.

Laboratory analysis

Enzyme-linked immunosorbent assay (ELISA)

ELISA was performed to detect IgG antibodies against *T. gondii* in G1 and G2 goats. A soluble antigen from the *T. gondii* RH strain was used to sensitize the microplates at a concentration of 10^5 tachyzoites/well in carbonate-bicarbonate-buffered solution (0.1 M, pH=9.6) with a volume of 100 µL per well.

The plates were read using a spectrophotometer (Model Multiskan GO N/S 1510–01,885; Fisher Scientific®) at a wavelength of 405 nm (OD405). Optical density values were converted to relative index percent (RIPC) using the formula: RIPC = [(OD405 sample – OD405 negative control)/ (OD405 positive control – OD405 negative control)] × 100. An RIPC score of \geq 10 indicated a positive result. Sera

previously tested and known to be positive and negative for *T. gondii* were included as controls (Álvarez-García et al. 2003).

Indirect immunofluorescence assay (IFA)

The IFA was used to detect anti-*T. gondii* IgG antibodies in the precolostral serum samples from kids. *T. gondii* RH strain tachyzoites were used as antigen. Positive and negative controls were included on all slides. Samples were considered positive when tachyzoites exhibited total peripheral fluorescence and titers \geq 16 (Seefeldt et al. 1989).

DNA extraction and PCR

DNA was extracted from tissue samples (brain and placental cotyledons) obtained from the aborted fetuses of G1 goats using the Wizard Genomic DNA Purification System Kit (Promega®, Madison, WI, USA) according to the manufacturer's protocol. The concentration of DNA in all samples was determined using spectrophotometry (Multiskan GO, Thermo Scientific) and adjusted to 100 ng/ μ L. *T. gondii* DNA was detected using a single-tube nested PCR with the external primers TgNN1-TgNN2 and internal primers TgNP1-TgNP2. These primers amplify a 227-bp fragment within the ITS1 region of the parasite DNA (Hurtado et al. 2001).

A suspension of *T. gondii* tachyzoites (RH strain, 10⁴ tachyzoites/mL) and ultrapure water was used as positive or negative control, respectively. The amplified PCR products were separated by electrophoresis on a 1.5% agarose gel stained with BlueGreen (LGC® Biotecnologia, Cotia, São Paulo, Brazil) and visualized under UV light.

Histopathological analysis

Samples of the brain, thymus, lungs, heart, liver, and muscles of the aborted fetuses and placental cotyledons were processed following the routine steps of dehydration, diaphanization, and paraffin inclusion. The tissue blocks were cut into 5- μ m-thick slices using a microtome and mounted on slides. Subsequently, the tissue sections were stained with hematoxylin and eosin (HE) according to the protocol described by Luna (1968) and examined under an optical microscope to determine the presence of lesions compatible with *T. gondii* infection (Pereira-Bueno et al. 2004).

Statistical analysis

The relative index percent (RIPC) values were expressed as mean \pm standard deviation and were analyzed for normality using Kolmogorov–Smirnov and Shapiro–Wilk tests. The analysis of variance (F-test) was used to compare the

RIPC values, and Tukey's HSD test was used to compare the mean IgG concentration. In addition, Kruskal–Wallis test was used to evaluate whether there was a difference between the mean IgG concentration of the goats that aborted during pregnancy. IBM SPSS Statistics software (version 23.0) was used for data analysis and a *p*-value < 0.05 was considered statistically significant.

Results

Clinical monitoring of the pregnant goats

Thirty-eight pregnant goats (G1 = 31 and G2 = 7) were evaluated in this study. In G1, estrus recurrence occurred in 22.6% (7/31), embryonic death in 3.3% (1/31), and abortion in 19.4% (6/31) of the goats. The clinical findings were as follows: dehydration in 66.7% (4/6), hyperthermia and congestion of episcleral vessels in 50.0% (3/6), and placenta retention in 33.3% (2/6). In G2, no clinical signs were observed.

IgG response to T. gondii in pregnant goats

Serology results are shown in Fig. 1. In G1, an increase in the mean antibody concentration was observed at day 150 of gestation compared to that at day 90 and day 120. There was no statistical difference (p > 0.05) in the mean antibody concentration during pregnancy in G2 goats.

Evaluation of the vertical transmission rate (precolostral serology)

Precolostral serum samples were collected from 32 kids of G1 goats. The vertical transmission rate observed in these goats was 34.3% (11/32). Two precolostral serum samples had titers of 1:16, four had 1:32 titers, and five had titers of 1:64. IFA revealed that anti-*T. gondii* antibodies were not present in all seven offspring of G2 goats.

Monitoring abortion cases

Seven aborted fetuses from six G1 goats were collected during the study. Serology results of the goats that aborted showed an increase in RIPC values at the time of abortion; however, there was no significant difference (p > 0.05) between the analyzed means (Table 1).

Histopathological findings compatible with *T. gondii* infection were observed in the brain and liver of the aborted fetuses. Gliosis and neuronal necrosis were observed in 28.5% (2/7) and mononuclear cell infiltration in the hepatic parenchyma was observed in 71.4% (5/7) of the analyzed samples. Brain samples from three aborted fetuses (42.8%;

Fig. 1 Mean and standard deviation of antibody concentration (RIPC) during gestational monitoring of goats that calved. Different letters on the same line indicate statistical difference (p < 0.05) between the moments

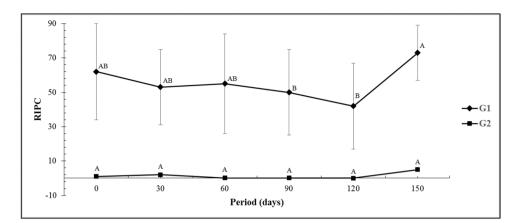

Table 1Monitoring of serology(RIPC) of goats that aborted

Goat	Gestation (days)	Period (days)					
		0	30	60	90	120	135
Goat 1 ⁺	60	7787	3038	7988*			
Goat 2	72	63,266	86,448	52,125	82,079*		
Goat 3	123	88,011	87,030	86,048	40,502	78,068*	
Goat 4	109	50,725	52,509	67,634	46,527	51,869*	
Goat 5	116	23,125	25,194	6185	14,325	29,895*	
Goat 6	132	79,147	138,154	94,175	118,607	64,600	95,275*

*Sample obtained on abortion day; ⁺the goat seroconverted in the collection following the abortion and was included in the G1

 Table 2
 PCR results and histopathological examination for toxoplasmosis in aborted fetuses

Sample	PCR	Histopathological findings	
Fetus 1	Positive	Gliosis, neuronal necrosis and mononuclear infiltrate in the hepatic parenchyma	
Fetus 2	Negative	Mononuclear infiltrate in the hepatic parenchyma	
Fetus 3	Negative	-	
Fetus 4	Positive	Mononuclear infiltrate in the hepatic parenchyma	
Fetus 5	Positive	Gliosis, neuronal necrosis and mononuclear infiltrate in the hepatic parenchyma	
Fetus 6	Negative	-	
Fetus 7	Negative	Mononuclear infiltrate in the hepatic parenchyma	

3/7) were PCR-positive for *T. gondii*. A summary of the results of the diagnostic tests (PCR and histopathological analysis) for toxoplasmosis in aborted fetuses is given in Table 2.

Analysis of T. gondii DNA and placental histopathology

Two placentas (2/16) collected from G1 goats were PCRpositive for *T. gondii* DNA. One of the PCR-positive placentas had extensive areas of fibrinoid necrosis and calcification. The main histopathological findings of G1 placentas were diffuse mononuclear infiltrate in 62.5% (10/16), necrosis in 43.7% (7/16), and calcification in 18.7% (3/16) (Fig. 2). Neither histological lesions nor parasite DNA was detected in the placentas of G2 goats.

Discussion

In our study, serological, histopathological, and molecular methods were used to monitor the aborted fetuses of goats naturally infected with *T. gondii* in Brazil. Despite the vast literature on toxoplasmosis in goats worldwide, there are few studies on clinical characteristics, serological monitoring, histopathological analysis, and vertical transmission in naturally infected flocks.

Serological investigation of G1 goats during pregnancy revealed that the levels of parasite-specific antibodies were increased at day 150 of gestation compared to that at day 90 and 120. This might be due to reduced innate immune response during gestation, which would have provided a favorable environment for reactivation and multiplication of the parasite in infected goats (Innes et al. 2005). One of the main immunological defense mechanisms triggered by *T. gondii* infection is the modulation of the cellular response through the production of proinflammatory cytokines, such as interferon- γ (IFN- γ) and interleukin-12 (IL-12) by Th1

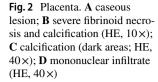

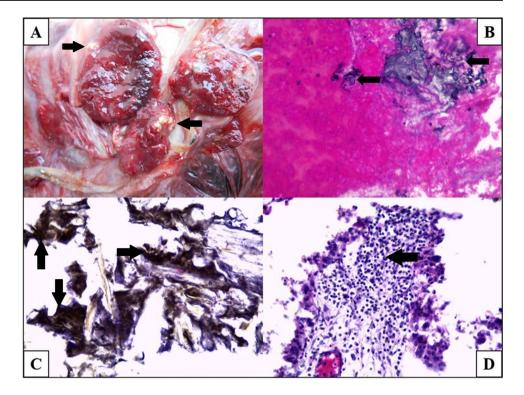

lymphocytes (Tan et al. 2011; Dupont et al. 2012). However, during gestation, there is a decrease in the immune response by Th1 lymphocytes (cellular) and increase in the Th2 lymphocyte response (humoral), which favors infection by intracellular agents such as *T. gondii* (Menzies et al. 2008). This change in the immune response pattern during pregnancy may have facilitated the reactivation of the infection and explains the increase in mean IgG concentration close to parturition in G1 goats.

In G2, one seronegative goat aborted on day 60 of gestation and seroconverted to *T. gondii*. The fetus of this goat was negative for *T. gondii* on PCR; however, histopathological lesions compatible with toxoplasmosis, such as gliosis and hepatic mononuclear infiltrate, were observed. The data from this goat suggest that it was a case of exogenous toxoplasmosis that probably occurred due to the ingestion of sporulated oocysts. The negative serology of this goat may be explained by acute infection without sufficient humoral response at the time of abortion. In experimental studies, humoral response occurs after 14 days of infection depending on the serological technique and the *T. gondii* strain (Conde et al. 2001; Wanderley et al. 2013).

In our study, abortions and embryonic deaths resulted in a 22.6% decrease in the lambing rate of G1 goats. The presence of *T. gondii* DNA in 42.8% of the aborted fetuses was associated with histopathological lesions, which confirms that *T. gondii* was the primary cause of abortions that resulted in significant economic loss in this flock. In sheep and goats, primary maternal infections may cause embryonic death and resorption, fetal death and mummification, abortion, stillbirth, and neonatal death. The disease is more severe in goats than in sheep (Lindsay and Dubey 2020).

There are few studies on the impact of T. gondii infection in goats during pregnancy. In our study, abortion occurred in the middle and final third of gestation. Congenital infection may occur following maternal infection during pregnancy, and the severity of the disease depends on the immune status of the mother, parasite genotype, and the stage of pregnancy at the time of infection (Lindsay and Dubey 2020). A wide spectrum of clinical signs occurs in congenitally infected goat's kids. Castaño et al. (2016) reported that the concentration and virulence of the protozoan strain affect pregnancy and multiplication of the parasite in fetal and placental tissues may result in abortion at any stage of gestation. T. gondii isolates of this study were previously characterized by Oliveira et al. (2018) as clonal lineage type II (genotype ToxoDB #1) and were shown to be intermediate virulence in mice.

We observe that transplacental transmission (34.3%) is an important route of infection of this protozoan to the fetus. In the present study, IFAT was used for evaluation of goat precolostral serum samples according to Seefeldt et al. (1989) who reported that IFAT was more effective than ELISA for detecting *T. gondii* antibodies in serum samples from aborted ovine fetuses. We believe that transplacental transmission in our study is of exogenous type because during the experiment, it was possible to observe that cats of different ages had free access to the facilities, feed deposits,

and drinking fountains. Cats are the definitive hosts of *T. gondii* (Dubey 2005) and are considered the main risk factor for toxoplasmosis in goats (Anderlini et al. 2011; Nunes et al. 2013; Liu et al. 2015).

Our findings agree with those of Rahman et al. (2015), who reported that exogenous transplacental transmission in goats is the most relevant in Bangladesh, indicating that oocysts ingestion plays a role in the maintenance of endemicity of *T. gondii* in goats. In our study, the presence of cats in the farm was a determining factor in the introduction of *T. gondii* to this flock.

Histopathological analysis of aborted fetuses revealed that areas of necrosis and non-suppurative inflammatory reactions in fetal tissues are frequently associated with *T. gondii* infection (Caldeira et al. 2011; Moreno et al. 2012). In placentas, the presence of mononuclear infiltrate, areas of necrosis and calcification, and detection of *T. gondii* DNA are indicators of active protozoan infection in the cotyledonary tissue (Pereira-Bueno et al. 2004; Van Den Brom et al. 2012). This active infection may result in decreased supply of oxygen to the fetus during gestation (Penning et al. 1994; Juan-Sallés et al. 2011; Castaño et al. 2014). Further research on the pathogenesis of lesions caused by *T. gondii* will aid in better understanding of the consequences of toxoplasmosis in pregnant goats.

Conclusion

Natural *T. gondii* infection in pregnant goats results in severe reproductive loss of the flock. Moreover, the infection severely compromises reproduction in goats producing serologically positive offspring through transplacental transmission. It is recommended to monitor the presence of felines close to the food and water source to avoid exogenous transmission of the parasite to pregnant goats.

Acknowledgements This publication is a posthumous tribute by the advisor Rinaldo Mota to Oliveira JMB, a young scientist with a promising career and a victim of the COVID-19 pandemic in Brazil.

Author contribution Conceptualization and study design: RAM and AAFO. Investigation and sample collection: JMBO and BPS. Laboratorial analysis: JMBO, BPS, RPBM, and MRA. Data analysis: RAM, JMBO, WJNP, and JWPJ. Supervision: RAM, AAFO, and WJNP. Writing — original draft: RAM and JMBO. All authors reviewed the manuscript.

Funding This work was supported by the CAPES (Coordenação de Aperfeiçoamento de Pessoal de Nível Superior) through a doctoral scholarship given to Oliveira JMB.

Data availability All relevant data generated during this study are included in the article.

Declarations

Competing interests The authors declare no competing interests.

Ethics approval All procedures performed in studies involving animals were in accordance with the ethical standards of the institution or practice at which the studies were conducted. The study was approved by the Ethics Committee in Animal Use at *Universidade Federal Rural de Pernambuco* (UFRPE) (license number 122/2015).

Consent to participate Not applicable.

Consent for publication Not applicable.

Conflict of interest The authors declare no competing interests.

References

- Álvarez-García G, Collantes-Fernández E, Costa E, Rebordosa X, Ortega-Mora LM (2003) Influence of age and purpose for testing on the cut-off selection of serological methods in bovine neosporosis. Vet Res 34:341–352. https://doi.org/10.1051/vetres
- Anderlini GA, Mota RA, Faria EB, Cavalcanti EFTSF, Valença RMB, Pinheiro Júnior JW, de Albuquerque PPF, de Souza Neto OL (2011) Occurrence and risk factors associated with infection by *Toxoplasma gondii* in goats in the State of Alagoas, Brazil. Rev Soc Bras Med Trop 44:157–162. https://doi.org/10.1590/S0037-86822011005000017
- Caldeira FHB, Ubiali DG, de Godoy I, Dutra V, de Aguiar DM, Melo ALT, Riet-Correa F, Colodel EM, Pescador CA (2011) Outbreak of caprine abortion by *Toxoplasma gondii* in Midwest Brazil. Pesq Vet Bras 31:933–937. https://doi.org/10.1590/S0100-736X2011001100001
- Castaño P, Fuertes M, Ferre I, Fernández M, Ferreras MDC, Moreno-Gonzalo J, González-Lanza C, Katzer F, Regidor-Cerrillo J, Ortega-Mora LM, Pérez V, Benavides J (2014) Placental thrombosis in acute phase abortions during experimental *Toxoplasma gondii* infection in sheep. Vet Res 45:1–12. https://doi.org/10. 1186/1297-9716-45-9
- Castaño P, Fuertes M, Regidor-Cerrillo J, Ferre I, Fernández M, Ferreras MC, Moreno-Gonzalo J, González-Lanza C, Pereira-Bueno J, Katzer F, Ortega-Mora LM, Pérez V, Benavides J (2016) Experimental ovine toxoplasmosis: Influence of the gestational stage on the clinical course, lesion development and parasite distribution. Vet Res 47:1–14. https://doi.org/10.1186/s13567-016-0327-z
- Conde M, Molina Caballero JM, Rodríguez-Ponce E, Ruiz A, González J (2001) Analysis of IgG response to experimental infection with RH *Toxoplasma gondii* in goats. CIMID 24:197–206. https://doi. org/10.1016/S0147-9571(00)00027-8
- Dubey JP (1989) Lesions in goats fed *Toxoplasma gondii* oocysts. Vet Parasitol 32:133–144. https://doi.org/10.1016/0304-4017(89) 90114-3
- Dubey JP (2005) Unexpected oocyst shedding by cats fed *Toxoplasma* gondii tachyzoites : in vivo stage conversion and strain variation. Vet Parasit 133:289–298. https://doi.org/10.1016/j.vetpar.2005. 06.007
- Dubey JP (2010) Toxoplasmosis of animal and humans, 2nd edn. CRC Press, Boca Raton, Florida
- Dupont CD, Christian DA, Hunter CA (2012) Immune response and immunopathology during toxoplasmosis. Semin Immunopathol 34:793–813. https://doi.org/10.1007/s00281-012-0339-3
- Hurtado A, Aduriz G, Moreno B, Barandika J, García-Pérez AL (2001) Single tube nested PCR for the detection of *Toxoplasma gondii*

in fetal tissues from naturally aborted ewes. Vet Par 102:17–27. https://doi.org/10.1016/S0304-4017(01)00526-X

- Innes EA, Wright S, Bartley P, Maley S, Macaldowie C, Esteban-Redondo I, Buxton D (2005) The host-parasite relationship in bovine neosporosis. Vet Immunol Immunopathol 108:29–36. https://doi.org/10.1016/j.vetimm.2005.07.004
- Juan-Sallés C, Mainez M, Marco A, Sanchís AMM (2011) Localized toxoplasmosis in a ring-tailed lemur (*Lemur catta*) causing placentitis, stillbirths, and disseminated fetal infection. J Vet Diagn Invest 23:1041–1045. https://doi.org/10.1177/1040638711416963
- Lafi SQ, Giadinis ND, Papadopoulos E, Filioussis G, Koutsoumpas A (2014) Ovine and caprine toxoplasmosis: experimental study. Pak Vet J 34:50–53
- Lindsay DS, Dubey JP (2020) Neosporosis, toxoplasmosis, and sarcocystosis in ruminants: an update. Veterinary Clinics: Food Animal Practice 36(1):205–222
- Liu Z, Li J, Pan H (2015) Seroprevalence and risk factors of *Toxoplasma gondii* and *Neospora caninum* infections in small ruminants in China. Prev Vet Med 118:488–492. https://doi.org/10.1016/j.prevetmed.2014.12.017
- Luna LC (1968) Manual of histologic staining: methods of the Armed Forces Institute of Pathology, 3rd edn. McGraw, New York
- Menzies FM, Henriquez FL, Roberts CW (2008) Immunological control of congenital toxoplasmosis in the murine model. Immunol Lett 115:83–89. https://doi.org/10.1016/j.imlet.2007.10.009
- Misurová L, Svobodová V, Pavlata L, Dvorak R (2009) Titers of specific antibodies against *Toxoplasma gondii* in goat and their kids. Acta Vet Brno 78:259–266. https://doi.org/10.2754/avb2009780 20259
- Moreno B, Collantes-Fernández E, Villa A, Navarro A, Regidor-Cerrillo J, Ortega-Mora LM (2012) Occurrence of *Neospora caninum* and *Toxoplasma gondii* infections in ovine and caprine abortions. Vet Parasitol 187:312–318. https://doi.org/10.1016/j.vetpar.2011. 12.034
- Nunes FVA, Vaez JR, Pinheiro RR, Cavalcante ACR, Vitor RWA, Ahid SMM (2013) Soroprevalência e fatores associados à infecção por *Toxoplasma gondii* em caprinos de propriedades rurais do município de Mossoró, RN. Pesq Vet Bras 33:565–570. https://doi.org/ 10.1590/S0100-736X2013000500002
- Oliveira JMB, de Almeida JC, de Melo RPB, de Barros LD, Garcia JL, Andrade MR, Porto WJN, Regidor-Cerrillo J, Ortega-Mora LM, da Oliveira AAF, Mota RA (2018) First description of clonal lineage type II (genotype #1) of *Toxoplasma gondii* in abortion outbreak in goats. Exp Parasitol 188:21–25. https://doi.org/10. 1016/j.exppara.2018.03.008
- Penning DH, Grafe MR, Hammond R, Matsuda Y, Patrick J, Richardson B (1994) Neuropathology of the near-term and midgestation ovine fetal brain after sustained in utero hypoxemia. Am J Obstet Gynecol 170:1425–1432. https://doi.org/10.1016/S0002-9378(94) 70175-X
- Pereira-Bueno J, Quintanilla-Gozalo A, Pérez-Pérez V, Álvarez-García G, Collantes-Fernández E, Ortega-Mora LM (2004) Evaluation of ovine abortion associated with *Toxoplasma gondii* in Spain by different diagnostic techniques. Vet Parasitol 121:33–43. https:// doi.org/10.1016/j.vetpar.2004.02.004

- Pescador CA, Oliveira EC, Pedroso PMO, Bandarra PM, Okuda LH, Corbellini LG, Driemeier D (2007) Perdas reprodutivas associadas com infecção por *Toxoplasma gondii* em caprinos no sul do Brasil. Pesq Vet Bras 27:167–171. https://doi.org/10.1590/S0100-736X2007000400007
- Rahman M, Alauddin M, Hossain KMM, Islam MH, Kitoh K, Nagamune K, Takashima Y (2015) Prevalence and dynamics of antibodies against *Toxoplasma gondii* in kids born from naturally infected goats. Parasitol Int 64:389–391. https://doi.org/10.1016/j. parint.2015.05.015
- Seefeldt SL, Kirkbride CA, Dubey JP (1989) Comparison of enzymelinked immunosorbent assay, indirect fluorescent antibody test, and direct agglutination test for detecting *Toxoplasma gondii* antibodies in naturally aborted ovine fetuses. J Vet Diagn Invest 1:124–127. https://doi.org/10.1177/104063878900100206
- Tan F, Hu X, Luo FJ, Pan CW, Chen XG (2011) Induction of protective Th1 immune responses in mice by vaccination with recombinant *Toxoplasma gondii* nucleoside triphosphate hydrolase-II. Vaccine 29:2742–2748. https://doi.org/10.1016/j.vaccine.2011.01.089
- Trees AJ, Williams DJL (2005) Endogenous and exogenous transplacental infection in *Neospora caninum* and *Toxoplasma gondii*. Trends Parasitol 21:558–561. https://doi.org/10.1016/j.pt.2005. 09.005
- Tzanidakis N, Maksimov P, Conraths FJ, Kiossis E, Brozos C, Sotiraki S, Schares G (2012) *Toxoplasma gondii* in sheep and goats: seroprevalence and potential risk factors under dairy husbandry practices. Vet Parasitol 190:340–348. https://doi.org/10.1016/j. vetpar.2012.07.020
- Uggla A, Buxton D (1990) Immune responses against *Toxoplasma* and *Sarcocystis* infections in ruminants: diagnosis and prospects for vaccination. Rev Sci Tech 9:441–462
- Unzaga JM, Moré G, Bacigalupe D, Rambeaud M, Pardini L, Dellarupe A, De Felice L, Gos ML, Venturini MC (2014) *Toxoplasma* gondii and *Neospora caninum* infections in goat abortions from Argentina. Parasitol Int 63:865–867. https://doi.org/10.1016/j. parint.2014.07.009
- Van Den Brom R, Lievaart-Peterson K, Luttikholt S, Peperkamp K, Wouda W, Vellema P (2012) Abortion in small ruminants in the Netherlands between 2006 and 2011. Tijdschr Diergeneeskd 137:450–457
- Wanderley FS, Porto WJN, Câmara DR, da Cruz NLN, Feitosa BCDO, Freire RL, de Moraes EPBX, Mota RA (2013) Experimental vaginal infection of goats with semen contaminated with the "CPG" strain of *Toxoplasma gondii*. J Parasitol 99:610–613. https://doi. org/10.1645/12-126.1

Publisher's note Springer Nature remains neutral with regard to jurisdictional claims in published maps and institutional affiliations.

Springer Nature or its licensor holds exclusive rights to this article under a publishing agreement with the author(s) or other rightsholder(s); author self-archiving of the accepted manuscript version of this article is solely governed by the terms of such publishing agreement and applicable law.