#### **REVIEW ARTICLE**



# An update on ophthalmological perspectives in oculodermal melanocytosis (Nevus of Ota)

Solmaz Abdolrahimzadeh<sup>1,2</sup> • Damiano Maria Pugi<sup>1</sup> • Priscilla Manni<sup>1</sup> • Clemente Maria Iodice<sup>3</sup> • Federico Di Tizio<sup>2</sup> • Flavia Persechino<sup>4</sup> • Gianluca Scuderi<sup>1,2</sup>

Received: 16 March 2022 / Revised: 7 June 2022 / Accepted: 29 June 2022 / Published online: 19 July 2022 © The Author(s) 2022

#### **Abstract**

**Purpose** To provide a review of the literature on oculodermal melanocytosis (ODM) with a focus on the diagnostic and therapeutic implications of multimodal imaging techniques in the management of ophthalmic complications.

**Methods** The authors carried out a literature search on PubMed, Medline, and Scopus of English language articles published on ODM through August 2021. This review presents traditional and novel diagnostic methods in the diagnosis and follow-up of patients with particular emphasis on addressing the role of imaging in the management of the ophthalmic complications of the condition towards improving current practice patterns.

Results ODM is a rare, prevalently unilateral, congenital condition that presents with brown or blue/gray flat asymptomatic lesions of the skin, mucosae, episclera/sclera, and uvea localized within the territory of distribution of the ophthalmic and mandibular branches of the trigeminal nerve. Glaucoma and predisposition to uveal melanoma are the main ophthalmic complications. Diagnosis and management are through comprehensive opthalmological examination and traditional imaging methods such as ultrasonography and fluorescein/indocyanine green angiography as pigmentation of the fundus can conceal subtle retinal and choroidal alterations. Anterior segment optical coherence tomography and ultrasound biomicroscopy are used to evaluate the anterior segment and the ciliary body in the presence of glaucoma or melanoma of the anterior uveal tract. Fundus autofluorescence and retinal pigment epithelium (RPE) alterations are of aid in the differential diagnosis between choroidal nevi and melanoma. Enhanced depth imaging spectral domain optical coherence tomography offers outstanding in vivo evaluation of the dimensions and details of tumors or nevi and surrounding choroidal tissues and small choroidal melanomas may show distortions of the retinal and sub-retinal profile, presence of intra and sub-retinal fluid, abnormalities of the RPE, and compression of the choriocapillaris.

**Conclusions** Novel multimodal imaging techniques are significant in the diagnosis and management of the ophthalmic complications of ODM. Fundus autofluorescence and enhanced depth spectral domain optical coherence tomography have adjunctive value in the detection of early-stage melanoma and differential diagnosis between nevi and melanoma. Awareness of current and emerging imaging techniques can propagate improved standardized definition and assessment of the complications of ODM.

Keywords Oculodermal melanocytosis · Nevus of Ota · Glaucoma · Uveal melanoma · Multimodal imaging

Solmaz Abdolrahimzadeh and Damiano Maria Pugi contributed equally to this work.

- Solmaz Abdolrahimzadeh solmaz.abdolrahimzadeh@uniroma1.it
- Ophthalmology Unit, Mental Health, Neurosciences, and Sense Organs (NESMOS) Department, Faculty of Medicine and Psychology, University of Rome Sapienza, Rome, Italy
- St. Andrea Hospital, Via di Grottarossa 1035/1039, 00189 Rome, Italy
- Multidisciplinary Department of Medical Surgical and Dental Sciences, Eye Clinic, University of Campania Luigi Vanvitelli, Naples, Italy
- Department of Clinical and Molecular Medicine, Sapienza University of Rome, Rome, Italy



#### Kev messages

#### What was known before:

- Ophthalmologic diagnosis and follow-up is fundamental in the care for patients with oculodermal melanocytosis.
- Clinical examination and traditional imaging methods such as ultrasound biomicroscopy and fluorescein/indocyanine angiography are valid tools in the management of the ophthalmic complications of oculodermal melanocytosis.

#### What is known now:

- Novel multimodal imaging techniques such as optical coherence tomography and fundus autofluorescence play an
  increasingly critical role in the management of the ophthalmic complications of oculodermal melanocytosis.
- Together with traditional diagnostic methods, the current trend in ophthalmology is to define and propagate standardized clinical guidelines with the additional use of multi-modal imaging methods.

#### Introduction

Oculodermal melanocytosis (ODM) or nevus of Ota is an asymptomatic, flat melanocytic lesion of the skin, and mucosae characterized by brown or blue-gray coloration, oval-shape, and poorly defined contours that can involve the episclera, sclera, and uvea of the eye [1]. It is localized within the territory of distribution of the ophthalmic and mandibular branches of the trigeminal nerve causing frequent esthetic issues. Glaucoma is one of the main ophthalmic complications and, although the melanocytosis has a benign nature, patients are predisposed to the development of uveal, orbital, and brain melanoma [2, 3]. Pigmentation of the fundus can often mask small changes [4]; thus, multimodal imaging is paramount in the detection of subtle retinal and choroidal alterations to diagnose melanoma in the early stages. This improves patient survival especially since uveal melanoma in ODM carries twice the risk of metastasis compared to uveal melanoma in eyes without ODM [5]. The present review is an analysis of the literature regarding the diagnosis, follow-up, and management of the ocular complications of ODM with updates on novel imaging methods.

# General features and etiopathogenesis

ODM is a congenital, non-hereditary nevus, although the degree of pigmentation may increase with adolescence, adulthood, aging, and pregnancy [6]. The lesion may present a wide range of coloration due to the accumulation of melanocyte cells in a stratified manner in the dermis [7]. ODM occurs in just one eye in 90% of cases [8]. In a third of cases, only periocular skin is affected, while additional involvement of ocular tissues is reported in 66% [9] (Fig. 1). ODM does not have a propensity to recede over time; however, pigmentation may vary especially during the premenopausal period [7]. The incidence in Asians is 1–2 per 1000, whereas Caucasians are less frequently

involved. There is notable difference in gender manifestation with women being five times more afflicted and this is possibly related to hormonal stimulation [10, 11]. The etiopathogenesis is linked to an alteration of the dorso-lateral migratory pathway and melanoblasts from the neural crest between the second and the eighth gestation week of embryogenesis [12].

#### Classification

ODM was first described by Ota and Tanino in 1939, who proposed a classification based on the extension of the cutaneous manifestations: (1) minimum involvement with

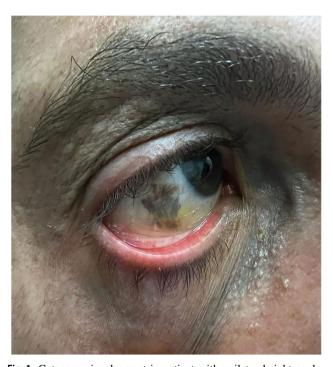

**Fig. 1** Cutaneous involvement in patient with unilateral right oculodermal melanocytosis. Evident periocular cutaneous gray-blue pigmentation that extends from the eyebrow to beneath the lower eyelid



four subtypes (orbitary, zygomatic, frontal, and wing of nose), (2) medium involvement (upper and lower eyelid, periocular region, cheekbone, temple, wing, and root of nose), (3) severe involvement (type 2 plus parietal and temporal regions of the scalp, forehead, eyebrow, and nose), (4) bilateral involvement (found in about 10% of cases) [13]. Hirayama and Suzuki proposed a classification based on histopathological features: superficial dominant, diffuse, deep dominant, and deep [14]. Chan et al. proposed differentiation based on response to laser treatment: ODM without periorbital involvement, no other birthmark or extracutaneous involvement; ODM with periorbital involvement, no other birthmark or extracutaneous involvement; ODM with other birthmark but without extracutaneous involvement; ODM with extracutaneous involvement [15]. Huang et al. proposed a classification based on the innervation area of the trigeminal nerve branches: type I, II, and III involve pigmentation macules of the first, second, and third trigeminal nerve branches, respectively; type IV denotes bilateral lesion and pigmentation macules of the cheeks; type V is associated with other complications [16]. Vishnevskia-Dai et al. proposed a new classification based on ocular involvement (conjunctiva/sclera/iris/choroid) and the extent of ocular pigmentation by number of quadrants [17].

#### **Ocular involvement**

# **Episclera and sclera**

Accumulation of melanocyte cells at scleral and episcleral level stands out as the most common finding in ODM, most frequently in the superior temporal followed by the lower medial regions [18]. Other tissues potentially involved by infiltration of pigment are the conjunctiva, cornea, and anterior surface of the crystalline lens [19] (Fig. 2).

#### Iris

Patients with ODM frequently show iris heterochromia because of unilateral iris melanocytosis (Fig. 3). In rare cases, this can be associated with a velvety appearance owing to iris mammillations that are small-pigmented, homogenous nodules. Vishnevskia-Dai et al. described the loss of iris crypts due to increased thickness and reduction of flexibility of the iris stroma [17]. Iris mammillations are usually associated with increased intraocular pressure (IOP) and predisposition to intraocular melanoma [20] and should be differentiated from the Lisch nodules of neurofibromatosis type 1, which are pleomorphic in appearance, lighter in color, and bilateral [20, 21].

Fig. 2 Slit lamp image of the anterior segment in a patient with unilateral right oculodermal melanocytosis. Episcleral and scleral pigmentation in the right eye is clearly visible

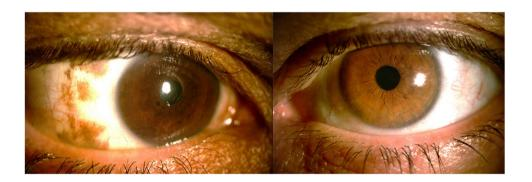

Fig. 3 Slit lamp image of the anterior segment in a patient with unilateral right oculodermal melanocytosis. There is iris heterochromia with a darker brown coloration and less visibility of the iris crytae of the right eye. Paralimbal episcleral and scleral melanocytosis is also visible in the right eye

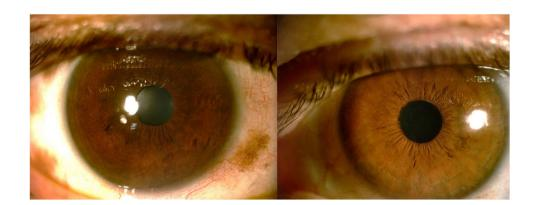



An iris melanoma should be suspected in the presence of an elevated iris mass especially if it shows features such as elevated intraocular pressure, iris seeding, ciliary body invasion, extraocular extension, or growth [22].

# **Ciliary body**

Ocular melanocytosis can lead to development of ciliary body melanoma. Evaluation of the ciliary body with UBM at regular intervals can be helpful for early detection of ciliary body melanoma in eye with ocular melanocytosis [23]. Although there are well-defined criteria for the diagnosis of small choroidal melanoma, such criteria do not exist for small melanoma of the ciliary body. A possible distinguishing factor could be lesion growth, but it has been shown that even nevi can grow slowly over long periods of time [24]. The most common technique to obtain tissue for definite diagnosis is needle biopsy for cytopathologic examination [24].

#### **Fundus oculi**

The fundus oculi generally shows a darker color in the affected with respect to the fellow eye (Fig. 4). The cause is excessive

Fig. 4 Bilateral fundus photographs and near infrared reflectance (NIR) images of the posterior pole in a patient with unilateral right oculodermal melanocytosis. There is a diffuse darker coloration and rare mottled focal hyperpigmention of the right (A) with respect to the left (B) fundus. The fundus tessellation is more evident in the left, unaffected, eye. There is asymmetric optic nerve excavation between the two eyes. The NIR image of the right eye (C) is notably darker with a mottled appearance and reduced visibility of choroidal vessels with respect to the left eye (D)

choroidal pigmentation that can occasionally give rise to pigmentary mottling and dots. Fine et al. illustrated the case of an optic disk hemangioblastoma, which was presumably embryologically related to ODM due to the neuroectodermal nature of both lesions [25]. Kumar et al. reported on a patient showing a singular association between ODM and primary retinitis pigmentosa [26].

# **Ocular complications**

#### Glaucoma

Open-angle glaucoma may develop because of the abnormalities of the irido-corneal angle or the accumulation of pigment in the trabecular meshwork and Schlemm's canal resulting in aqueous humor outflow obstruction [27, 28]. Glaucoma is normally ipsilateral to the pigmentation and occurs in 10% of patients with ODM and periodic follow-up is highly recommended [29]. Glaucoma can also develop when ODM is associated with other neuro-oculocutaneous diseases, such as the Sturge-Weber syndrome, Klippel-Trenáunay syndrome, and phakomatosis pigmentovascularis [30–34].

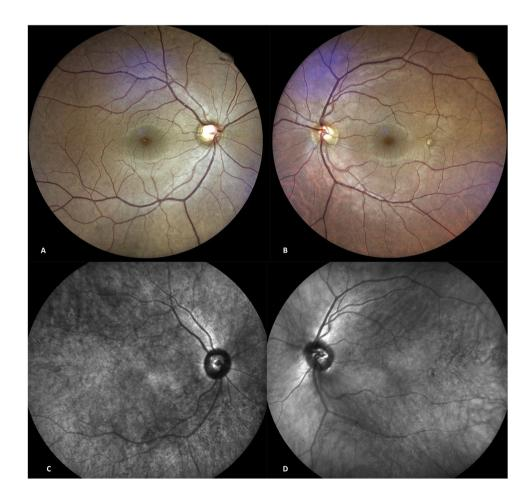



#### Melanoma

ODM increases the risk of developing melanoma of the periorbital skin, uveal tract, orbit, and central nervous system. Uveal melanoma develops more frequently in the white population but cases in Asians have also been described. It is estimated that one out of 400 white patients with pre-existing ODM develops uveal melanoma during their lifetime [35] and ODM is up to 35 times more common in patients with uveal melanoma [36]. ODM is also a risk factor for the development of atypical presentations of uveal melanoma, such as bilateral and multifocal melanoma [23, 37]. A somatic activating mutation of the guanine nucleotide-binding protein (GNAQ) gene or a biallelic mutation of the BAP1 gene was reported in 85% of uveal melanomas and 15% of ODM [38]. GNAQ and BAP1 mutations were reported to predispose to metastatic tumor progression [39]. Pan et al. described three cases of choroidal melanoma in Chinese patients with ODM with genome studies showing a potential correlation between the mutation of FAM111B and DSC2 genes and tumor development [40].

Shields et al. examined 7872 patients with uveal melanoma and evaluated the weight of the simultaneous presence of ODM on the rate of metastasis and death. They reported patients with uveal melanoma associated with ODM have double the risk for metastasis compared with those with no melanocytosis and suggested follow-up every 6 months in order to enable early detection of any possible melanoma [5].

Cases of cutaneous melanoma in ODM have been reported in the literature. Patterson et al. described a papulous lesion developing from a macular pigmentary region that was diagnosed as a cutaneous melanoma [41] and Baroody et al. analyzed a melanoma of the deep dermis [42]. Rarely, melanoma can infiltrate the orbital area [43] or affect meningeal nervous tissue [44].

### **Associated conditions**

The pigmentary cells in ODM can involve retrobulbar fat, periostium, extra ocular muscles, palate, buccal mucosa, tympanic membrane, and meningeal tissue [45]. Several cases of meningeal melanocytoma have been described [46]. Luo et al. outlined a rare case of association with vitiligo [47], while Alvarez-Cuesta et al. depicted a case of ODM with ipsilateral deafness [48]. Furthermore, ODM may overlap with other neuro-oculo-cutaneous conditions and the phakomatoses [32, 34].

# **Diagnosis**

Diagnosis requires a multidisciplinary approach including dermatological and ophthalmological evaluation. The dermatological manifestations can create psychological issues for the patient due to esthetic implications, while the ophthalmological involvement can lead to severe eye complications.

#### **Dermatological evaluation**

Dermatological evaluation is primarily carried out with noninvasive dermatoscopy, although diagnosis is not always straightforward. Reflectance confocal microscopy is a noninvasive, in vivo, real-time histological imaging technique that enables to obtain high-resolution images of the cutaneous lesions showing pigmentary spindle-shaped cells scattered within the collagen of the dermis [49]. This virtual biopsy enables to distinguish between the high refractivity or homogeneity of dendritic cells of ODM compared to the pleomorphism of shape and size of melanocyte cells [50]. Cutaneous biopsy can provide more definite diagnosis and hematoxylin–eosin staining enables adequate assessment of melanocytic cells, as they appear bipolar, dendritic, and fragmented within packages of collagen with an irregular distribution [51].

# Ophthalmological evaluation of the anterior segment

The approach to the anterior segment is through the use of the slit lamp, tonometry, gonioscopy, ultrasound biomicroscopy, and anterior segment optical coherence tomography (ASOCT).

#### Slit lamp, gonioscopy, and tonometry

Slit lamp examination enables to observe the site and extension of pigmentation, heterochromia of the iris, and iris mammillations. Gonioscopy can reveal the possible presence of pigment in the irido-corneal angle. Although a specific pattern of angle pigment distribution and accumulation in ODM patients is not described in the literature, its role in the pathogenesis of glaucoma is well recognized [52]. Both iris melanocytosis and pigment dispersion syndrome can be associated with pigmentary glaucoma caused by deposition of pigment in the trabecular meshwork. Whereas glaucoma associated with pigment dispersion syndrome is usually bilateral, glaucoma due to iris melanocytosis is usually unilateral and limited to the involved eye [53, 54].



#### Ultrasound biomicroscopy

Ultrasound biomicroscopy (UBM) is an immersion technique that uses high-frequency ultrasound to obtain high-resolution in vivo images of the anterior segment, with acquisition of images at a depth of 4–5 mm and a resolution of 25–50 µm. This technique has numerous applications including assessment of the anterior chamber angle, evaluation of alterations and tumors of the iris and ciliary body, and measurement of anterior and posterior chamber dimensions. Velazquez-Martin et al., in a retrospective observational case series, used UBM to analyze ciliary body alterations in patients with unilateral ODM using the unaffected fellow eyes for comparison and found increased thickness and reflectivity of the ciliary body due to both augmented melanocyte cells and increased pigmentation [23]. The presence of pigmentary lesions involving the iris in the context of ODM should lead to further assessment with UBM. The ciliary body is evaluated by UBM to check for the presence of a tumor and to measure the dimensions of the tumor [55]. In glaucoma associated with ODM, angle amplitude abnormalities, and the increase in size of the iris, the ciliary body due to pigment accumulation can be detected [56].

### Anterior segment optical coherence tomography

ASOCT is an imaging method with an axial resolution of 15 µm and a wavelength of 1300 nm that enables the acquisition of images of the anterior segment. In ODM, ASOCT allows the assessment of the conjunctiva, sclera, cornea, and irido-corneal angle. Although the method provides good imaging of the frontal surface of pigmentation, it has limited ability to penetrate deeper for the assessment of the posterior margins of pigmented lesions and the ciliary body [57]. In the study of glaucoma associated with ODM, ASOCT may help by creating cross-sectional images of the irido-corneal angle, iris, and anterior chamber in order to obtain quantitative parameters [58].

# Ophthalmological evaluation of the posterior segment

The evaluation of the fundus oculi is necessary in order to periodically monitor choroidal pigmentation, excavation of the optic disk, and possible development of melanomas. Evaluation involves indirect ophthalmoscopy or biomicroscopy and multimodal imaging with fundus autofluorescence (FAF), fluorescein angiography (FA), indocyanine green angiography (ICGA), spectral domain OCT (SDOCT), OCT angiography, and ultrasonography.

#### **Fundus autofluorescence**

FAF is a noninvasive method that enables to evaluate the retinal pigment epithelium (RPE). It is based on the emission

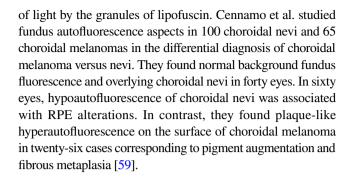

# Fluorescein angiography and indocyanine green angiography

FA is a method used for the evaluation of the retinal circulation by administering an intravenous bolus of fluorescein sodium salt. Normally, the details of the choroidal circulation is not visible when the RPE is intact. ICGA, carried out with a water-soluble dye with high protein binding capacity that does not pass through the fenestrations of the choriocapillaris, is used in the study of the choroidal circulation owing to the ability of infrared radiation emitted by indocyanine to penetrate through the normal ocular pigments. On FA, choroidal melanoma shows areas of blotched hyper-fluorescence, late staining linked to the presence of a mass and areas of diffuse hyper-fluorescence due to the sub-retinal localization of overlying fluid. In contrast, a choroidal nevus typically remains hypo-fluorescent without overlying RPE leaks. ICGA shows an area of hyper/hypo-fluorescence depending on the size of the tumor, whereas nevi tend to demonstrate hypofluorescence if compared to the surrounding choroid [60, 61].

#### Spectral domain optical coherence tomography

Spectral domain OCT (SDOCT) is a technique that uses a light source with a wavelength of around 850 nm to visualize all retinal layers with great resolution and sensitivity. The enhanced depth imaging mode (EDI-SDOCT) enables evaluation of the choroid up to the scleral-choroidal interface and is fundamental in detecting early changes associated with development of melanoma.

Pellegrini et al. used EDI-SDOCT in 15 patients with unilateral choroidal melanocytosis and compared the features with the un-involved fellow eye. They reported defects in the myoid zone and the ellipsoid junctions in involved eyes. Choroidal features were a "smooth anterior choroidal contour, and thinned or compressed choriocapillaris, thinned or thickened medium vessels, and thinned large vessels." Furthermore, they found that mean subfoveal choroidal thickness was increased by 23% and choroidal perivascular tissue was increased by 51% in the study eye. The authors speculated that melanocytosis increases choroidal thickness owing to increased tissue cellularity since they found an increased ratio between perivascular stromal thickness and entire choroidal thickness, measuring 66% in the affected and 54% in the fellow eye, respectively [4] (Fig. 5).



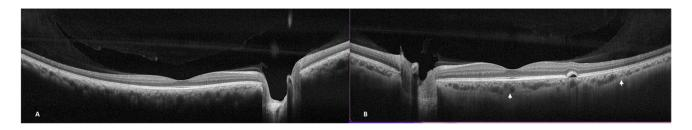

**Fig. 5** Spectral domain optical coherence tomography in a patient with unilateral right oculodermal melanocytosis. The horizontal line scan shows similar retinal structure and thickness in both eyes. In the right eye, the choroidal scleral junction is not visible due to increased

choroidal thickness (A), whereas this is clearly visible in the unaffected left eye (B) (incidental presence of small temporal macular pigment epithelial detachment in the left eye)

Possible evidence of uveal melanoma shown with SDOCT is distortions of the retinal and sub-retinal profile, presence of intra and sub-retinal fluid, and abnormalities of the RPE such as atrophy, accumulations of lipofuscin, compression of the choriocapillaris, and presence of domeshaped choroidal masses [62].

EDI-SDOCT enables measurement of the height and diameter of posterior choroidal lesions that are too small to be identified using ultrasonography [63]; furthermore, the latter may overestimate height of lesions. Daitch et al. described a patient with heterochromia and unilateral ODM where a small subclinical choroidal melanoma was diagnosed presenting as a choroidal mass with overlying sub-retinal fluid and shaggy photoreceptors on EDI-SDOCT [64].

Shields et al. reviewed a series of 37 eyes with small choroidal melanoma and reported that EDI-SDOCT offers an outstanding in vivo evaluation of tumor dimensions and cross-sectional details of both the tumor and surrounding choroidal tissue. Compared to choroidal nevi, small choroidal melanomas more frequently showed increased tumor thickness, sub-retinal lipofuscin deposition, sub-retinal fluid, and RPE atrophy. The authors reported that small choroidal melanomas tended to show shaggy (irregular, elongated, and presumed swollen) photoreceptors, disappearance of the external limiting membrane and junction between inner and outer segments, inner plexiform layer and ganglion cell layer irregularities, and intraretinal edema [65].

SDOCT enables to analyze the neuronal and axonal components of the retina and optic disk with parameters such as retinal fiber layer/ganglion cell layer/inner plexiform layer thickness, ganglion cell complex (GCC) thickness, optic nerve head (ONH), and peripapillary retinal nerve fiber layer (RNFL) thickness. These parameters may present changes in glaucoma associated with ODM [66].

#### Optical coherence tomography angiography

Optical coherence tomography angiography (OCTA) is a noninvasive high-resolution imaging technique that enables to visualize the retinal and choroidal circulation. Quantitative and qualitative evaluation of the superficial and deep retinal vascular plexuses, the choriocapillaris flow area, and the foveal avascular zone (FAZ) can be assessed. Thus, the microvascularity of the macular area in uveal melanomas can be studied. The FAZ may or may not be enlarged in both the superficial and deep vascular plexuses. In choroidal nevus, OCTA shows a hyporeflective mass that does not significantly alter choroidal vascularization and the EPR-Bruch's membrane complex [67].

#### Ultrasonography

Ultrasonography represents the cardinal imaging method when opacities of the lens and the cornea are present or in cases where a thorough evaluation of intraocular tumors is needed. Both mono-dimensional (A-scan) or bi-dimensional (B-scan) modes should be integrated. The use of posterior segment ultrasonography in melanoma is indicated in the assessment of tumor mass size and in the follow-up after radiation therapy. Differential diagnosis is with choroidal metastasis, choroidal hemangioma, and nevi.

A-scans for melanoma show low to medium internal reflectivity, sound attenuation pattern (angle k), and rapid spontaneous echo signals that point out blood flow in tumor vessels [68, 69]. On B-scans, choroidal melanomas can be dome, mushroom, or collar-button shaped in cases where the tumor penetrates the Bruch's membrane or presents in a diffuse fashion. Furthermore, B-scan distinctive traits are acoustic quiet zone, shadowing behind the mass, uniform consistency with no relevant acoustic interfaces, low to medium reflectivity, heartbeat-synchronized vascularity, and choroidal excavation [70].

Nevi on A-scan ultrasonography show high internal reflectivity. Differential diagnosis of nevi from melanomas through ultrasonography is based on the evaluation of both mass thickness and base diameter. Masses under 1 mm of thickness, diagnosed as nevi, do not tend to convert into melanomas; however, the cutoff for potential melanomas



is above 2 mm in thickness, 7 mm of base diameter, and evident signs of growth [71]. Choroidal hemangioma presents high internal reflectivity on A-scan ultrasonography, in contrast to low to medium internal reflectivity in choroidal melanomas [72].

#### **Treatment**

Patients with ODM pursue esthetic treatment solutions due to emotional stress issues of physical deformity. The best results are when skin surgery is performed within the early stages of disease. Cryotherapy, dermabrasion, and skin grafting have not been effective and currently laser therapy represents the best approach [73]. Q-switched (QS) laser considerably reduces side effects such as post-inflammatory hyperpigmentation or hypopigmentation by providing short pulses of energy [74]. Amaki et al. found that QS Nd:YAG laser is an effective and safe measure for scleral treatment in the selective laser trabeculoplasty mode on 13 patients. Reported side effects were edema and mild subconjunctival hemorrhages which resolved after a few days and 2 weeks, respectively [75].

Bum-Joo Cho et al. described scleral allograft overlay in eight eyes of 7 patients with scleral nevus of Ota and reported good esthetic outcome and minimal complications [76]. Tae-im Kim et al. used flipped scleral flap surgery to remove ODM pigmentation as superficial sclera is more pigmented than the deeper sections; however, this surgery is longer, more complex, and complete removal of all abnormal pigmentation is rarely achieved [77]. Jung et al. reported good results with superficial sclerectomy. This method reduces operating times and the scleral bed is smoother [78]. However, the set back is possible over-weakening of the sclera due to estimation of the depth of sclerectomy during surgery. Mularoni et al. reported a case where ASOCT images were acquired prior to sclerectomy in order to better evaluate the depth of surgery that was then performed with a precalibrated diamond blade [79].

#### Glaucoma treatment

Management of glaucoma in ODM requires a thorough clinical assessment to classify the type of glaucoma and make a well-balanced decision for the most appropriate medical and/ or surgical treatment [29]. Among the first-line IOP lowering drugs are prostaglandin analogues and alpha-agonists. Beta-blockers and carbonic anhydrase inhibitors are second-line treatment due to their systemic adverse effects and lack of effectiveness, respectively. In open-angle glaucoma, laser trabeculoplasty (SLT) can be used as first-choice treatment or in association with medical therapy [80]. Chaiwat et al. described acutely elevated IOP ipsilateral to ODM together with anterior uveitis in five patients. All patients positively

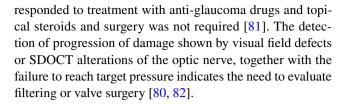

#### **Uveal melanoma treatment**

The treatment of uveal melanoma aims to preserve vision and to prevent metastatic diffusion. Almost 50% of patients with uveal melanomas are shown to develop metastasis 15 years after diagnosis [83]. The principal options for local small size melanoma are transpupillary thermotherapy and radiotherapy subdivided in brachytherapy and proton beam radiotherapy [84]. Ultrasound, used intraoperatively, highly improves the precision of tumor localization for brachytherapy and proton beam radiotherapy [85].

ODM has the potential to undergo malignant transformation to melanoma, where it commonly presents in one of two locations: retro-orbital (within the intraconal space) or in the uveal tract [86]. The treatment of melanoma associated with ODM is similar to melanoma not associated with ODM [36]. There are a few case reports or case series in the literature specifically on ODM associated with uveal melanoma. Qiong et al. described three cases of uveal melanoma in ODM; two patients were surgically treated with vitrectomy and local tumor resection and one patient was given transpupillary thermotherapy [87]. Al-Sadhan et al. reported a case of uveal melanoma associated with ODM. Diagnosis of melanoma was confirmed after histological examination of the enucleated eye [88]. Rao et al. and Fallon et al. reported enucleation in multifocal choroidal melanomas in ODM [89, 90]. Daitch et al. described a case of melanoma diagnosed with EDI-SDOCT and treated with plaque radiotherapy. In these cases, the risk of metastasis is greater and early treatment is recommended [64].

#### **Conclusions**

ODM poses esthetic challenges because of visible facial pigmentary alterations but also increases the risk of glaucoma and uveal melanoma in patients. Ophthalmologists have a decisive role in the early diagnosis and management of these ocular complications. Traditional imaging and novel imaging methods with EDI-SDOCT and OCTA are valid and promising methods to facilitate the early diagnosis and management of potentially sight and life-threatening complications.

Funding Open access funding provided by Università degli Studi di Roma La Sapienza within the CRUI-CARE Agreement.

Data availability Not applicable.



#### **Declarations**

**Ethical approval** This article does not contain any studies with human participants or animals performed by any of the authors.

**Consent for publication** Informed consent for publication was obtained for the figures.

**Conflict of interest** The authors declare no competing interests.

Open Access This article is licensed under a Creative Commons Attribution 4.0 International License, which permits use, sharing, adaptation, distribution and reproduction in any medium or format, as long as you give appropriate credit to the original author(s) and the source, provide a link to the Creative Commons licence, and indicate if changes were made. The images or other third party material in this article are included in the article's Creative Commons licence, unless indicated otherwise in a credit line to the material. If material is not included in the article's Creative Commons licence and your intended use is not permitted by statutory regulation or exceeds the permitted use, you will need to obtain permission directly from the copyright holder. To view a copy of this licence, visit http://creativecommons.org/licenses/by/4.0/.

# References

- Baykal C, Yılmaz Z, Sun GP, Büyükbabani N (2019) The spectrum of benign dermal dendritic melanocytic proliferations. J Eur Acad Dermatol Venereol 33:1029–1041. https://doi.org/10.1111/jdv.15492
- Kaliki S, Shields CL (2017) Uveal melanoma: relatively rare but deadly cancer. Eye (Lond) 31:241–257. https://doi.org/10.1038/ eye.2016.275
- Blodi FC (1975) Ocular melanocytosis and melanoma. Am J Ophthalmol 80:389–395. https://doi.org/10.1016/0002-9394(75) 90523-1
- Pellegrini M, Shields CL, Arepalli S, Shields JA (2014) Choroidal melanocytosis evaluation with enhanced depth imaging optical coherence tomography. Ophthalmology 121:257–261. https://doi. org/10.1016/j.optha.2013.08.030
- Shields CL, Kaliki S, Livesey M, Walker B, Garoon R, Bucci M, Feinstein E, Pesch A, Gonzalez C, Lally S, Mashayekhi A, Shields JA (2013) Association of ocular and oculodermal melanocytosis with the rate of uveal melanoma metastasis: analysis of 7872 consecutive cases. JAMA Ophthalmol 131:993–1003. https://doi.org/ 10.1001/jamaophthalmol.2013.129
- Zhang Q, Jiang P, Tan C, Yang G (2017) Clinical profile and triggering factors for acquired, bilateral nevus of Ota-like macules. Cutan Ocul Toxicol 36:327–330. https://doi.org/10.1080/15569 527.2017.1287191
- Cronemberger S, Calixto N, Freitas HL (2011) Nevus of Ota: clinical-ophthalmological findings. Rev Bras Oftalmol 70:278–283
- Sekar S, Kuruvila M, Pai HS (2008) Nevus of Ota: a series of 15 cases. Indian J Dermatol Venereol Leprol 74:125–127. https://doi. org/10.4103/0378-6323.39695
- Goyal S, Uwaydat SH, Phillips PH, Schaefer GB (2014) Bilateral familial nevus of Ota. J AAPOS 18:609–610. https://doi.org/10. 1016/j.jaapos.2014.07.169
- Chan HHL, Kono T (2003) Nevus of Ota: clinical aspect and management. Skin Med 2:89–97. https://doi.org/10.1111/j.1540-9740.2003.01706.x
- Swann PG, Kwong E (2010) The naevus of Ota. Clin Exp Optom 93:264–267. https://doi.org/10.1111/j.1444-0938.2010.00484.x

- Benson MT, Rennie IG (1992) Hemi-naevus of Ota: perturbation of neural crest differentiation as a likely mechanism. Graefes Arch Clin Exp Ophthalmol 230:226–229. https://doi.org/10.1007/ BF00176293
- Ota M, Tanino H (1939) Nevus fusco-caeruleus ophthalmo-maxillaris and melanosis bulbi. Tokyo Fji Shinshi 63:1243–1245
- Hirayama T, Suzuki T (1991) A new classification of Ota's nevus based on histopathological features. Dermatologica 183:169–172. https://doi.org/10.1159/000247663
- Chan HH, Lam LK, Wong DS, Leung RS, Ying SY, Lai CF, Ho WS, Chua JK (2001) Nevus of Ota: a new classification based on the response to laser treatment. Laser Surg Med 28:267–272. https://doi.org/10.1002/lsm.1049
- Huang WH, Wang HW, Sun QN, Jin HZ, Liu YH, Ma DL, Zuo YG, Zheng HY, Wan K, Jing Q, Zhao YL (2013) A new classification of nevus of Ota. Chin Med J (Engl) 126:3910–3914
- Vishnevskia-Dai V, Moroz I, Davidy T, Zloto K, Birger Y, Fabian ID, Ben Simon G, Priel A, Zloto O (2020) Naevus of Ota: clinical characteristics and proposal for a new ocular classification and grading system. Br J Ophthalmol 105:42–47. https://doi.org/10.1136/bjophthalmol-2019-313984
- Plateroti AM, Scavella V, Abdolrahimzadeh B, Plateroti R, Rahimi S (2017) An update on oculodermal melanocytosis and rare associated conditions. Semin Ophthalmol 32:524–528. https://doi.org/10.3109/08820538.2015.1118133
- Teekhasaenee C, Ritch R, Rutnin U, Leelawongs N (1990) Ocular findings in oculodermal melanocytosis. Arch Ophthalmol 108:1114–1120. https://doi.org/10.1001/archopht.1990.01070 100070037
- Ragge NK, Acheson J, Murphree AL (1996) Iris mammillations: significance and associations. Eye (Lond) 10:86–89. https://doi. org/10.1038/eye.1996.13
- Recupero SM, Plateroti R, Abdolrahimzadeh S, De Dominicis M, Giustini S, Noviello MR, Calvieri S (1996) Lisch nodules in neurofibromatosis type 1: relationship to age and cutaneous neurofibromas. Ann Ophthalmol-Glaucoma 28:178–183
- Harbour JW, Augsburger JJ, Eagle RC Jr (1995) Initial management and follow-up of melanocytic iris tumors. Ophthalmology 102:1987–1993. https://doi.org/10.1016/s0161-6420(95)30765-8
- Velazquez-Martin JP, Krema H, Fulda E, Yücel YH, Simpson ER, Pavlin CJ (2013) Ultrasound biomicroscopy of the ciliary body in ocular/oculodermal melanocytosis. Am J Ophthalmol 155:681–687. https://doi.org/10.1016/j.ajo.2012.10.006
- Taban M, Sears JE, Singh AD (2007) Ciliary body naevus. Eye (Lond) 21:1528–3150
- Fine HF, Shields JA, Fisher YL, Yannuzzi LA (2008) Optic disc hemangioblastoma (capillary hemangioma) with ipsilateral oculodermal melanocytosis. Jpn J Ophthalmol 52:233–234. https:// doi.org/10.1007/s10384-007-0520-8
- 26. Kumar A, Singh J (1985) Nevus of Ota with primary retinitis pigmentosa: a syndrome? Can J Ophthalmol 20:261–263
- Magarasevic L, Abazi Z (2013) Unilateral open-angle glaucoma associated with the ipsilateral nevus of Ota. Case Rep Ophthalmol Med 2013:924937. https://doi.org/10.1155/2013/924937
- Abdolrahimzadeh S, Fameli V, Mollo R, Contestabile MT, Perdicchi A, Recupero SM (2015) Rare diseases leading to childhood glaucoma: epidemiology, pathophysiogenesis, and management. Biomed Res Int 2015:781294. https://doi.org/10.1155/2015/781294
- Thavikulwat AT, Edward DP, AlDarrab A, Vajaranant TS (2019) Pathophysiology and management of glaucoma associated with phakomatoses. J Neurosci Res 97:57–69. https://doi.org/10.1002/ jnr.24241
- Wu HE, Li TN, Jin CL, Liu YB (2020) Neurofibromatosis type 1 with Becker's Nevus and Nevus of Ota. Indian J Dermatol 65:81–83. https://doi.org/10.4103/ijd.IJD\_645\_18



- Namiki T, Takahashi M, Nojima K, Ueno M, Hanafusa T, Tokoro S, Yokozeki H (2017) Phakomatosis pigmentovascularis type IIb: a case with Klippel-Trenáunay syndrome and extensive dermal melanocytosis as nevus of Ota, nevus of Ito and ectopic Mongolian spots. J Dermatol 44:32–33. https://doi.org/10.1111/1346-8138.13505
- 32. Yang Y, Guo X, Xu J, Ye Y, Liu X, Yu M (2015) Phakomatosis pigmentovascularis associated with Sturge-Weber syndrome, Ota nevus, and congenital glaucoma. Medicine (Baltimore) 94:1025. https://doi.org/10.1097/md.000000000001025
- Abdolrahimzadeh S, Scavella V, Felli L, Cruciani F, Contestabile MT, Recupero SM (2015) Ophthalmic alterations in the Sturge-Weber syndrome, Klippel-Trenaunay syndrome, and the phakomatosis pigmentovascularis: an independent group of conditions? Biomed Res Int 2015;786519. https://doi.org/10.1155/2015/786519
- Abdolrahimzadeh S, Plateroti AM, Recupero SM, Lambiase A (2016) An update on the ophthalmologic features in the phakomatoses. J Ophthalmol 2016:3043026. https://doi.org/10.1155/2016/3043026
- Singh AD, De Potter P, Fijal BA, Shields CL, Shields JA, Elston RC (1998) Lifetime prevalence of uveal melanoma in white patients with oculo(dermal) melanocyotosis. Ophthalmology 105:195–198
- Gonder JR, Shields JA, Albert DM, Augsburger JJ, Lavin PT (1982) Uveal malignant melanoma associated with ocular and oculodermal melanocytosis. Ophthalmology 89:953–960. https://doi.org/10.1016/s0161-6420(82)34694-1
- Singh AD, Shields CL, Shields JA, De Potter P (1996) Bilateral primary uveal melanoma. Bad luck or bad genes? Ophthalmology 103:256–262
- Abdolrahimzadeh S, Pugi DM, de Paula A, Scuderi G (2021)
   Ocular manifestations in phakomatosis pigmentovascularis: current concepts on pathogenesis, diagnosis, and management. Surv Ophthalmol 66:482–492. https://doi.org/10.1016/j.survophthal. 2020.10.002
- Konstantinov NK, Berry TM, Elwood HR, Zlotoff BJ (2018)
   Nevus of Ota associated with a primary uveal melanoma and intracranial melanoma metastasis. Cutis 102:E2–E4
- Pan X, Zheng S (2019) Clinical and genetic characteristics of nevus of Ota with choroidal melanoma in Chinese. Ophthalmic Genet 40:338–341. https://doi.org/10.1080/13816810.2019.16500 73
- Patterson CR, Acland K, Khooshabeh R (2009) Cutaneous malignant melanoma arising in an acquired naevus of Ota. Australas J Dermatol 50:294–296. https://doi.org/10.1111/J.1440-0960.2009. 00562 x
- Baroody M, Holds JB (2004) Extensive locoregional malignant melanoma transformation in a patient with oculodermal melanocytosis. Plast Reconstr Surg 113:317–322. https://doi.org/10.1097/ 01.PRS.0000095957.25132.A1
- Mokhtarzadeh A, Harrison AR, Maltry AC (2017) Malignant orbital melanoma associated with oculodermal melanocytosis. Ophthalmology 124:561. https://doi.org/10.1016/j.ophtha.2016. 08 048
- Shima S, Sato S, Moteki Y, Inoue T, Suzuki K, Niimi Y, Okada Y (2018) Supratentorial meningeal melanoma with nevus of Ota a case report. NO Shinkei Geka 46:139–145. https://doi.org/10.11477/mf.1436203690
- Maguire J, Holt D (2019) Nevus of Ota an intraoral presentation: a case report. J Med Case 13:174. https://doi.org/10.1186/ s13256-019-2194-5
- Kuo KL, Lin CL, Wu CH, Chang CH, Tsai HP, Loh JK, Lieu AS, Su YF (2019) Meningeal melanocytoma associated with nevus of Ota: analysis of twelve reported cases. World Neurosurg 127:311– 320. https://doi.org/10.1016/j.wneu.2019.03.113

- 47. Luo XY, Xu AE, Li JC, Guan CP (2010) Naevus of Ota associated with segmental vitiligo: a case report. J Eur Acad Dermatol Venereol 24:611–612. https://doi.org/10.1111/j.1468-3083.2009.
- Alvarez-Cuesta CC, Raya-Aguado C, Vázquez-López F, García PB, Pérez-Oliva N (2002) Nevus of Ota associated with ipsilateral deafness. J Am Acad Dermatol 47:257–259. https://doi.org/10. 1067/mjd.2002.108591
- Zeng X, Qiu Y, Xiang W (2020) In vivo reflectance confocal microscopy for evaluating common facial hyperpigmentation. Skin Res Technol 26:215–219. https://doi.org/10.1111/srt.12782
- Grechenig C, Cinotti E, Labeille B, Langmann G, Perrot JL, Schatz O, Tarmann L, Wedrich A, Wackernagel W, Zalaudek I, Haybaeck J, Schwab C (2018) Examination of the melanocytes of the Nevus of Ota with in vivo reflectance confocal microscopy: 15 cases. J Eur Acad Dermatol Venereol 32:241–242. https://doi. org/10.1111/jdv.14783
- Elmas ÖF, Kilitçi A (2020) Dermoscopic findings of nevus of Ota.
   Balkan Med J 37:116–118. https://doi.org/10.4274/balkanmedj.galenos.2019.2019.11.46
- Di Pippo M, Ciancimino C, Scuderi L, Perdicchi A (2020) An iconic case of pigmentary glaucoma: brief review of the literature.
   Case Rep Ophthalmol 11:377–384. https://doi.org/10.1159/00050
- Okafor K, Vinod K, Gedde SJ (2017) Update on pigment dispersion syndrome and pigmentary glaucoma. Curr Opin Ophthalmol 28:154–160. https://doi.org/10.1097/icu.00000 00000000352
- Scuderi G, Contestabile MT, Scuderi L, Librando A, Fenicia V, Rahimi S (2019) Pigment dispersion syndrome and pigmentary glaucoma: a review and update. Int Ophthalmol 39:1651–1662. https://doi.org/10.1007/s10792-018-0938-7
- Marigo FA, Finger PT, McCormick SA, Iezzi R, Esaki K, Ishikawa H, Liebmann JM, Ritch R (2000) Iris and ciliary body melanomas: ultrasound biomicroscopy with histopathologic correlation. Arch Ophthalmol 118:1515–1521. https://doi.org/10.1001/ archopht.118.11.1515
- Blumen-Ohana E, Hamelin N, Nordmann JP (2004) Glaucoma and ultrasound biomicroscopy. J Fr Ophtalmol 27:469–476. https://doi.org/10.1016/S0181-5512(04)96166-9
- Bianciotto C, Shields CL, Guzman JM, Romanelli-Gobbi M, Mazzuca D Jr, Green WR, Shields JA (2011) Assessment of anterior segment tumors with ultrasound biomicroscopy versus anterior segment optical coherence tomography in 200 cases. Ophthalmology 118:1297–1302. https://doi.org/10.1016/j.ophtha.2010.11.011
- 58. Wang D, Lin S (2016) New developments in anterior segment optical coherence tomography for glaucoma. Curr Opin Ophthalmol 27:111–117. https://doi.org/10.1097/ICU.000000000000000000243
- Cennamo G, Romano MR, Velotti N, Breve MA, de Crecchio G, Cennamo G (2017) Fundus autofluorescence of choroidal nevi and melanoma. Acta Ophthalmol 96:102–104. https://doi.org/10. 1111/aos.13413
- Jager MJ, Shields CL, Cebulla CM, Abdel-Rahman MH, Grossniklaus HE, Stern MH, Carvajal RD, Belfort RN, Jia R, Shields JA, Damato BE (2020) Uveal melanoma Nat Rev Dis Primers 6:24. https://doi.org/10.1038/s41572-020-0158-0
- Kubicka-Trzaska A, Starzycka M, Romanowska-Dixon B (2002) Indocyanine green angiography in the diagnosis of small choroidal tumours. Ophthalmologica 216:316–319. https://doi.org/10.1159/ 000066177
- 62. Muscat S, Parks S, Kemp E, Keating D (2004) Secondary retinal changes associated with choroidal naevi and melanomas documented by optical coherence tomography. Br J Ophthalmol 88:120–124. https://doi.org/10.1136/BJO.88.1.120



- Torres VL, Brugnoni N, Kaiser PK, Singh AD (2011) Optical coherence tomography enhanced depth imaging of choroidal tumors. Am J Ophthalmol 151:586–593. https://doi.org/10.1016/j. ajo.2010.09.028
- Daitch Z, Shields CL, Say EAT, Mashayekhi A, Shields JA (2016) Submillimeter choroidal melanoma detection by enhanced depth imaging optical coherence tomography in a patient with oculodermal melanocytosis. Ret Cases Brief Rep 10:6–10. https://doi. org/10.1097/ICB.0000000000000162
- Shields CL, Kaliki S, Rojanaporn D, Ferenczy SR, Shields JA (2012) Enhanced depth imaging optical coherence tomography of small choroidal melanoma: comparison with choroidal nevus. Arch Ophthalmol 130:850–856. https://doi.org/10.1001/archo phthalmol.2012.1135
- An G, Omodaka K, Hashimoto K, Tsuda S, Shiga Y, Takada N, Kikawa T, Yokota H, Akiba M, Nakazawa T (2019) Glaucoma diagnosis with machine learning based on optical coherence tomography and color fundus images. J Healthc Eng 209:4061313. https://doi.org/10.1155/2019/4061313
- Ghassemi F, Mirshahi R, Fadakar K, Sabour S (2018) Optical coherence tomography angiography in choroidal melanoma and nevus. Clin Ophthalmol 12:207–214. https://doi.org/10.2147/ OPTH.S148897
- 68. Goldberg MF, Hodes BL (1977) Ultrasonographic diagnosis of choroidal malignant melanoma. Surv Ophthalmol 22:29–40. https://doi.org/10.1016/0039-6257(77)90026-1
- Singh N, Fonkeu Y, Lorek BH, Singh AD (2019) Diagnostic A-scan of choroidal tumors: comparison of quantified parameters. Ocul Oncol Pathol 5:358–368. https://doi.org/10.1159/000495350
- Van Gool CA, Thijssen JM, Verbeek AM (1991) B-mode echography of choroidal melanoma: echographic and histologic aspects of choroidal excavation. Int Ophthalmol 15:327–334. https://doi.org/10.1007/BF00128952
- Kaiserman I, Kaiserman N, Pe'er J (2006) Long term ultrasonic follow up of choroidal naevi and their transformation to melanoma. Br J Ophthalmol 90:994–998. https://doi.org/10.1136/BJO. 2006.090738
- Singh AD, Kaiser PK, Sears JE (2005) Choroidal hemangioma.
   Ophthalmol Clin North Am 18:151–161. https://doi.org/10.1016/J.OHC.2004.07.004
- Hosaka Y, Onizuka T, Ichinose M, Yoshimoto S, Okubo F, Hori S, Keyama A (1995) Treatment of nevus Ota by liquid nitrogen cryotherapy. Plast Reconstr Surg 95:703–711. https://doi.org/10. 1097/00006534-199504000-00012
- Kilmer SL, Anderson RR (1993) Clinical uses of Q-switched ruby and Q-switched Nd:YAG lasers for treatment of tattoos. J Dermatol Surg Oncol 19:330–338. https://doi.org/10.1111/j.1524-4725. 1993.tb00354.x
- Amaki S, Kobayashi M, Tanaka M (2019) Laser therapy for ocular lesions of naevus of Ota. Australas J Dermatol 60:81–82. https:// doi.org/10.1111/ajd.12914
- Cho BJ, Kwon J-W, Han YK, Kim JH, Wee WR, Lee JH (2010) Cosmetic improvement of nevus of Ota by scleral allograft overlay. Can J Ophthalmol 46:428–430. https://doi.org/10.1016/j.jcjo. 2011.07.006

- Kim TI, Yoon J, Choi J, Tchah H (2005) Flipped scleral flap surgery for reduction of ocular pigmentation in oculodermal melanosis. Cornea 24:482

  –485. https://doi.org/10.1097/01.ico.0000151546.00489.c9
- 78. Mularoni A, Rania L, Forlini M, Marcheggiani EB, Imburgia A (2021) Utility of anterior segment optical coherence tomography in the surgical planning of superficial sclerectomy in oculodermal melanocytosis (nevus of Ota): a case report and review of literature. Am J Ophthalmol case Rep 23:101179. https://doi.org/10.1016/jajoc.2021.101179
- Jung S, Kwon T, Zhang CC, Chuck RS, Kwon JW (2017) A novel surgical approach for oculodermal melanocytosis: superficial sclerectomy. Eye Contact Lens 43:253–256. https://doi.org/10.1097/ ICL.00000000000000263
- Araie M, Chew P, RojanoPongpun P (2002) Oculodermal melanocytosis. J Glaucoma 11:454–457. https://doi.org/10.1097/00061 198-200210000-00015
- Teekhasaenee C, Ritch R, Rutnin U, Leelawongs N (1990) Glaucoma in oculodermal melanocytosis. Ophthalmology 97:562–570. https://doi.org/10.1016/S0161-6420(90)32540-x
- Lee H, Choi SS, Kim SS, Hong YJ (2001) A case of glaucoma associated with Sturge-Weber syndrome and Nevus of Ota. Korean J Ophthalmol 15:48–53. https://doi.org/10.3341/kjo.2001. 15.1.48
- Kujala E, Makitie T, Kivela T (2003) Very long term prognosis of patients with malignant uveal melanoma. Invest Ophthalmol Vis Sci 44:4651–4659. https://doi.org/10.1167/iovs.03-0538
- Damato B, Patel I, Campbell IR, Mayles HM, Errington RD (2005) Local tumor control after 106Ru brachytherapy of choroidal melanoma. Int Radiat Onclo Biol Phys 63:385–391. https://doi.org/10.1016/j.ijrobp.2005.02.017
- Chang MY, Kamrava M, Demanes DJ, Leu M, Agazaryan N, Lamb J, Moral JN, Almanzor R, McCannel TA (2012) Intraoperative ultrasonography-guided positioning of iodine 125-plaque brachytherapy in the treatment of choroidal melanoma. Ophthalmology 119:1073–1077. https://doi.org/10.1016/j.ophtha.2011.11.011
- Williams NM, Gurnani P, Labib A, Nuesi R, Nouri K (2021) Melanoma in the setting of nevus of Ota: a review for dermatologists.
   Int J Dermatol 60:523–532. https://doi.org/10.1111/ijd.15135
- Yang Q, Wei WB, Yang WL, Bin L, Wang GL (2010) Choroidal malignant melanoma in patients with oculodermal melanocytosis: report of three cases. Chinese Med J123:111–113
- 88. Al-Sadhan Y, Shawaf S, Tabbara K (2006) Oculodermal melanosis with choroidal melanoma in a black patient: a case report. Eye (lond) 20:1437–1438. https://doi.org/10.1038/sj.eye.6702299
- Rao R, Honavar SG, Mulay K (2019) Multifocal choroidal melanoma in oculodermal melanocytosis in an Asian Indian. Indian J Ophthalmol 67:2089–2091. https://doi.org/10.4103/IJO.ijo\_1773\_18
- Fallon SJ, Shields CN, Di Nicola M (2019) Trifocal choroidal melanoma in an eye with oculodermal melanocytosis: a case report. Indian J Ophthalmol 67:2092–2094. https://doi.org/10.4103/ijo. IJO\_493\_19

**Publisher's note** Springer Nature remains neutral with regard to jurisdictional claims in published maps and institutional affiliations.

