### **CORNEA**



# Morphological characterization and clinical effects of stromal alterations after intracorneal ring segment implantation in keratoconus

Loïc Hamon<sup>1</sup> · Ursula Schlötzer-Schrehardt<sup>2</sup> · Fidelis A. Flockerzi<sup>3</sup> · Berthold Seitz<sup>1</sup> · Loay Daas<sup>1</sup>

Received: 21 October 2021 / Revised: 16 January 2022 / Accepted: 20 January 2022 / Published online: 2 February 2022 © The Author(s) 2022

### Abstract

**Purpose** To analyze the histological and (ultra)structural stromal tissue changes after femtosecond (Fs) laser–assisted intracorneal ring segment (ICRS) implantation and their refractive and topographic effects in patients with keratoconus.

**Methods** This monocentric retrospective case series included 15 consecutive patients with clinical peri-segmental lamellar channel deposits after treatment with Fs-ICRS implantation for keratoconus. The stromal changes were investigated using in vivo confocal microscopy. Two patients underwent a penetrating keratoplasty after the Fs-ICRS implantation; the explanted corneas were processed for histopathology and transmission electron microscopy (TEM). Refractive and topographic effects were investigated comparing the uncorrected (UDVA) and corrected (CDVA) distance visual acuity, spherical equivalent (SE), flat (K1), steep (K2), and steepest (Kmax) keratometry before and after detection of lamellar channel deposits.

**Results** In vivo confocal microscopy revealed diffuse linear and focal granular hyperreflective structures. Histologically, there was mild proliferation of fibroblasts and fibrosis. TEM demonstrated focal accumulations of degenerated keratocytes with cytoplasmic lipid inclusions. There were no significant changes for UDVA ( $\Delta = 0.0 \pm 0.2 \log MAR$ ; p = 0.67), CDVA ( $\Delta = 0.0 \pm 0.1 \log MAR$ ; p = 0.32), SE ( $\Delta = 0.1 \pm 0.9 \log D$ ; p = 0.22), K1 ( $\Delta = 0.3 \pm 1.0 \log D$ ); p = 0.28), K2 ( $\Delta = 0.1 \pm 0.9 \log D$ ); p = 0.51), and Kmax ( $\Delta = 0.3 \pm 1.5 \log D$ ); p = 0.17).

**Conclusions** Two types of structural stromal changes were identified: (1) diffuse peri-segmental fibrosis and (2) lamellar channel deposits. These structural changes showed no evidence of a relevant refractive or topographic effect.

 $\textbf{Keywords} \ \ \text{Keratoconus} \cdot \text{Intracorneal ring segments} \cdot \text{Ultrastructural changes} \cdot \text{Lamellar channel deposits} \cdot \text{Peri-segmental fibrosis}$ 

# Key messages

- Besides the potential complications associated with intracorneal ring segments (ICRS) implantation, unavoidable stromal tissue alterations such as peri-segmental fibrosis and intrastromal lamellar channel deposits have been frequently observed.
- These stromal alterations do not seem to affect the refractive and topographic results.
- However, these structural changes exist and must raise concerns about the "reversibility" of ICRS implantation.

Department of Pathology, Saarland University Medical Center (UKS), Homburg, Saar, Germany



Department of Ophthalmology, Saarland University Medical Center (UKS), Kirrberger Straße 100, Bld. 22, 66421 Homburg, Saar, Germany

Department of Ophthalmology, Universitätsklinikum Erlangen, Friedrich-Alexander-Universität Erlangen-Nürnberg, Erlangen, Germany

### Introduction

Intracorneal ring segments (ICRS) are crescent-shaped arcs of polymethylmethacrylate (PMMA) developed to be surgically inserted into the deep corneal stroma for the purpose of remodeling the corneal curvature. Originally developed to reversibly treat mild myopia [1-4], ICRS have been first introduced in 2000 by Colin et al. as an option to treat keratoconus (KC) patients [5]. Since 2004 and the approval of the Food and Drug Administration (FDA) for Intacs (Addition Technology Inc., Des Plaines, IL, USA) [6], the surgical procedure has been proven effective in improving the refractive and topographic outcomes of patients with KC [7-11], and the method has been extended to a larger spectrum of corneal ectasia, such as pellucid marginal degeneration (PMD) [12-14] and corneal ectasias after laser vision correction (LVC), e.g., after laser in situ keratomileusis (LASIK) [15, 16].

Currently, there are several ICRS available on the market, designed to be implanted into the 5–6 mm, 6–7 mm, or 7–8 mm optical zone of the cornea. The Intacs SK (for "Severe Keratoconus") (Addition Technology Inc., Des Plaines, IL, USA) was developed for the 6–7 mm optical zone with the aim to correct larger myopic and astigmatic refractive errors in more advanced forms of corneal ectasia [17]. More recently, new designs with asymmetric progressive thickness emerged to treat KC with specific asymmetric phenotypes in corneal topography such as "duck" and "snowman" phenotypes [18, 19].

ICRS implantation is associated with potential complications such as infectious keratitis, asymmetric or superficial segment displacement, segment extrusion, posterior corneal perforations, corneal stromal edema around the incision, extension of the incision towards the central visual axis, halos, and glares [10, 20]. These complications have become rarer since the tunnel creation for the insertion of ICRS is no longer performed mechanically but commonly carried out using femtosecond laser (Fs laser) [20, 21]. Besides these complications, intrastromal structural changes such as peri-segmental fibrosis [22] and intrastromal lamellar channel deposits have been observed with slit lamp, in vivo confocal microscopy and optical coherence tomography [4, 23-27]. Still, the exact nature and mechanism of these structural changes remain currently unclear.

The purposes of this study were:

(1) To characterize the morphological and (ultra)structural tissue changes of stromal alterations and deposits after Fs-ICRS implantation, including slit lamp examination, in vivo confocal microscopy, histopathology, and transmission electron microscopy (TEM).

(2) To analyze the potential effect of stromal lamellar channel deposits on the refractive and topographic outcomes of the procedure.

## Materials and methods

This retrospective single-center study was conducted at the Department of Ophthalmology, Saarland University Medical Center in Homburg/Saar (UKS), Germany. The study was conducted in accordance with the Declaration of Helsinki and was approved by the local ethical committee (Ethikkommission der Ärztekammer des Saarlandes) with no. 202/20.

This study included 15 out of 160 patients (9.4%) from our Homburg Keratoconus Center (HKC) [28] treated with Fs-ICRS implantation for keratectasia between 03/2012 and 09/2020. The indication for Fs-ICRS implantation was an unsatisfactory CDVA combined with an intolerance to contact lenses. Before the implantation, each patient had a clear central cornea and a peripheral corneal thickness (PCT) of at least 450 µm in the 6-7 mm optical zone (implantation zone). All patients underwent a Fs laser-assisted ICRS implantation (Intacs SK-Addition Technology Inc., Des Plaines, IL, USA) in the deep corneal stroma (80% stromal depth) in the 6-7 mm optical zone between 03/2012 and 09/2020. The Fs laser technology (IntraLase FS laser; Johnson & Johnson Vison, Santa Ana, CA, USA) was used, with an energy of 1.5 mJ, to create the 360° circular tunnel in the deep stroma and the incision to insert the ring segments. Insertion was carried out manually. The following ICRS thicknesses and arc length had been individually selected, depending on the patient's preoperative corneal astigmatism, coma, and ectasia topographic pattern, according to the manufacturer's nomogram (AJL Ophthalmic S.A., Minao, Spain) [29]:  $1 \times 450 \,\mu\text{m}/150^{\circ}$  (2 patients);  $2 \times 450 \,\mu\text{m}/150^{\circ}$  (3 patients);  $2 \times 400 \,\mu\text{m}/150^{\circ}$  (6 patients),  $1 \times 350 \,\mu\text{m}/150^{\circ}$  $+1 \times 210 \,\mu\text{m}/150^{\circ}$  (2 patients);  $1 \times 400 \,\mu\text{m}/150^{\circ} + 1 \times 21$  $0 \mu m/150^{\circ}$  (1 patient), and  $1 \times 450 \mu m/150^{\circ} + 1 \times 210 \mu m$ /150° (1 patient). Implantation of the ICRS was carried out in all 15 eyes without intraoperative complications at the Department of Ophthalmology at Saarland University Medical Center (UKS) in Homburg/Saar (Germany) by two experienced corneal/refractive surgeons [9, 10]. In all patients, a bandage contact lens (AIR OPTIX® Night&Day Aqua, Ciba Vision GmbH, Großwallstadt, Germany) was applied postoperatively for 1 week. Prednisolone acetate 10 mg/ml eyedrops (ED) and moxifloxacin hydrochloride 0.5% ED were applied alternately 6 times daily for 2 weeks. After 2 weeks, moxifloxacin ED were stopped and prednisolone acetate ED were then gradually reduced by 1 drop weekly. Preservative-free lubricant ED (Optive UD



eye drops; Allergan Pharmaceuticals, Westport, Ireland) were additionally applied 6 times daily. All patients still presented a clear peri-segmental stroma at  $191 \pm 143$  days postoperative and thereafter developed various degrees of intrastromal lamellar channel deposits, which were diagnosed with the slit lamp at  $375 \pm 217$  days (Fig. 1A–B).

The uncorrected visual acuity (UDVA) [logMAR], (spectacle-)corrected distance visual acuity (CDVA) [logMAR], spherical equivalent (SE) [dioptries, D], flat (K1) [D] and steep (K2) [D] anterior keratometry (3.2 mm zone), and the steepest anterior keratometry (Kmax) [D] (measured using a Scheimpflug camera Pentacam HR (OCULUS GmbH, Wetzlar, Germany)) were compared for all 15 patients between before (absence of) and after (presence of) visible intrastromal lamellar channel deposits on slit lamp examination using a Wilcoxon signed-rank test. Statistical analysis was performed with SPSS Version 20.0.0 for Windows (SPSS Inc., Chicago, IL, USA). Values are expressed as mean ± SD (minimum—maximum). *P*-values < 0.05 were considered significant.

In vivo confocal imaging of the cornea was performed for 5 (33.3%) out of 15 patients, at the day of slit lamp diagnosis, using a confocal scanning laser ophthalmoscope Heidelberg Retina Tomograph HRT 3 with a Rostock Cornea Module for confocal cornea microscopy (Heidelberg Engineering GmbH, Heidelberg, Germany).

Two of these patients underwent a penetrating excimer laser–assisted keratoplasty [30, 31] (both 8.0/8.1 mm diameter, double cross stitch suture [32, 33]) 3.1 and 7.0 years after Fs-ICRS implantation due to high residual irregular astigmatism with decreasing visual acuity. The procedures were uncomplicated. We recovered the 2 explanted recipient corneal tissues with implanted ICRS segments for analysis.

The first explanted cornea was entirely fixed in neutral buffered 4% formaldehyde and processed for histopathological analysis. After embedding in paraffin, sections were obtained and stained with hematoxylin/eosin (H/E) and masson-trichrome staining [34].

Fig. 1 Slit lamp images of corneas after ICRS implantation to treat keratoconus. A
Two intracorneal ring segments (ICRS) (Intacs SK) in the
6–7 mm optical zone, without manifest clinical evidence of intrastromal lamellar channel deposits. B The same two ICRS (Intacs SK) 3 years later with clinical manifestation of intrastromal lamellar channel deposits around the ICRS (arrows)

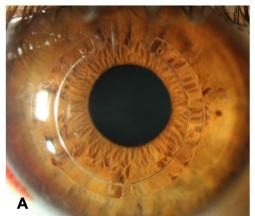

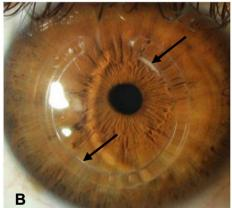

The second explanted cornea was entirely fixed in 3% cacodylate-buffered glutaraldehyde and processed for TEM analysis. After post-fixation in 2% buffered osmium tetroxide for 1 h, the tissue was dehydrated and embedded in epoxy resin (Epon). Semi-thin and ultra-thin sections were cut on a Reichert-Ultracut (Cambridge Instruments, Nussloch, Germany), stained with toluidine blue, contrasted with uranyl acetate/lead citrate, and examined with an electron microscope (EM 906E; Carl Zeiss Microscopy, Oberkochen, Germany) [35].

### Results

The patient group included 11 males (73.3%) and 4 females (26.6%), mean age was  $33 \pm 12$  years old. Thirteen (13) patients (86.6%) were treated for KC, 1 (6.6%) for PMD, and 1 (6.6%) for post-LASIK keratectasia. Postoperative values for analyzed parameters in the absence and presence of visible lamellar channel deposits on slit lamp examination are summarized in Table 1.

Comparing the postoperative values in the absence and presence of lamellar channel deposits (Fig. 2), neither the UDVA, with  $0.4 \pm 0.2$  (0.1–0.8) logMAR in absence and  $0.4 \pm 0.3$  (0.1–1.3) logMAR in presence of lamellar channel deposits (p = 0.67), nor the CDVA, with  $0.2 \pm 0.1$ (0.1-0.6) logMAR in absence and  $0.2 \pm 0.2$  (0-0.6) log-MAR in presence of lamellar channel deposits (p = 0.32), showed significant increase or decrease after clinical manifestation of lamellar channel deposits. Mean SE also did not show significant changes with  $-3.0 \pm 4.2$ (-0.25 to - 17.50) D in absence and  $-2.9 \pm 4.3$  (+0.50) to – 17.25) D in presence of lamellar channel deposits (p = 0.22). There were no statistically significant changes of both anterior surface main meridian K1 and K2, with a mean K1 of  $44.4 \pm 3.4$  (39.8-50.2) D in absence and  $44.7 \pm 3.2$  (39.9–51.9) D in presence of lamellar channel deposits (p = 0.28), and a mean K2 of  $48.7 \pm 3.5$ 

Table 1 Refractive and topographic outcomes before (in absence of [Abs.]) and after (in presence of [Pres.]) slit lamp detection of lamellar channel (LCD) deposits in patients treated with Fs-ICRS implantation

|                           | Total Transfer of the Control | •               |             |                |                 |                |                |                 |             |                |                 |                  |                |                 |                |                |                 |             |
|---------------------------|-------------------------------|-----------------|-------------|----------------|-----------------|----------------|----------------|-----------------|-------------|----------------|-----------------|------------------|----------------|-----------------|----------------|----------------|-----------------|-------------|
|                           | UDVA [LogMAR]                 | ogMAR]          |             | CDVA [LogMAR]  | ogMAR]          |                | SE [D]         |                 |             | K1 [D]         |                 |                  | K2 [D]         |                 |                | Kmax [D]       |                 |             |
| Patient                   | Abs. of<br>LCD                | Pres. of<br>LCD | δb          | Abs. of<br>LCD | Pres. of<br>LCD | δ <sup>b</sup> | Abs. of<br>LCD | Pres. of<br>LCD | ρρ          | Abs. of<br>LCD | Pres. of<br>LCD | $\nabla_{\rm p}$ | Abs. of<br>LCD | Pres. of<br>LCD | Δ <sup>b</sup> | Abs. of<br>LCD | Pres. of<br>LCD | α           |
| -                         | 0.2                           | 0.4             | 0.2         | 0.2            | 0.2             | 0              | -2.00          | - 1.75          | 0.25        | 47.4           | 48.8            | 1.4              | 51.0           | 51.3            | 0.3            | 0.09           | 63.5            | 3.5         |
| 2                         | 0.4                           | 0.3             | 0.1         | 0.1            | 0.2             | 0.1            | -1.75          | -2.75           | 1.00        | 44.5           | 45.3            | 8.0              | 48.1           | 46.4            | 1.7            | 53.6           | 52.1            | 1.5         |
| 3                         | 0.4                           | 0.4             | 0           | 0.1            | 0.1             | 0              | -4.50          | - 3.50          | 1.00        | 45.7           | 45.6            | 0.1              | 47.2           | 47.7            | 0.5            | 53.7           | 53.1            | 9.0         |
| 4                         | 0.4                           | 0.4             | 0           | 0.2            | 0.3             | 0.1            | -2.00          | - 2.00          | 0           | 45.7           | 44.9            | 8.0              | 49.6           | 49.7            | 0.1            | 56.7           | 56.5            | 0.2         |
| 5                         | 0.3                           | 0.2             | 0.1         | 0.1            | 0.1             | 0              | -1.50          | -1.75           | 0.25        | 41.7           | 41.7            | 0                | 45.6           | 45.6            | 0              | 54.8           | 53.6            | 1.2         |
| 9                         | 0.3                           | 0.5             | 0.2         | 0.1            | 0.1             | 0              | -17.5          | - 17.5          | 0           | 51.9           | 51.9            | 0                | 56.7           | 56.7            | 0              | 72.9           | 72.9            | 0           |
| 7                         | 9.0                           | 0.3             | 0.3         | 0.2            | 0.1             | 0.1            | -1.75          | - 2.00          | 0.25        | 41.5           | 42.9            | 1.4              | 46.6           | 45.5            | 1.1            | 50.5           | 50.8            | 0.3         |
| 8                         | 0.1                           | 0.1             | 0           | 0.1            | 0               | 0.1            | -2.25          | -2.00           | 0.25        | 43.1           | 43.3            | 0.2              | 46.6           | 47.3            | 0.7            | 49.2           | 50.6            | 1.4         |
| 6                         | 0.7                           | 0.5             | 0.2         | 0.4            | 0.2             | 0.2            | -3.75          | -6.25           | 2.5         | 4.4            | 46.7            | 2.3              | 49.5           | 51.2            | 1.7            | 58.1           | 54.8            | 3.3         |
| 10                        | 0.4                           | 0.4             | 0           | 0.2            | 0.2             | 0              | -0.50          | -0.25           | 0.25        | 41.5           | 41.3            | 0.2              | 47.9           | 47.7            | 0.2            | 52.7           | 51.9            | 8.0         |
| 11                        | 0.5                           | 0.5             | 0           | 0.4            | 0.4             | 0              | -0.50          | -0.25           | 0.25        | 41.2           | 42.4            | 1.2              | 45.0           | 46.3            | 1.3            | 51.8           | 51.4            | 0.4         |
| 12                        | 8.0                           | 1.3             | 0.5         | 9.0            | 9.0             | 0              | -1.75          | 0               | 1.75        | 39.8           | 39.9            | 0.1              | 47.4           | 48.0            | 9.0            | 56.4           | 56.4            | 0           |
| 13                        | 0.4                           | 0.4             | 0           | 0.3            | 0.3             | 0              | -1.50          | -1.50           | 1.50        | 43.0           | 43.2            | 0.2              | 47.2           | 47.1            | 0.1            | 56.3           | 55.7            | 9.0         |
| 14                        | 0.5                           | 9.0             | 0.1         | 0.3            | 0.3             | 0              | -3.00          | -3.00           | 0           | 50.2           | 48.5            | 1.7              | 56.3           | 55.6            | 0.7            | 72.6           | 71.8            | 8.0         |
| 15                        | 0.3                           | 0.4             | 0.1         | 0.2            | 0.1             | 0.1            | -0.25          | 0.50            | 0.25        | 0.44           | 43.8            | 0.2              | 46.4           | 46.6            | 0.2            | 50.0           | 49.9            | 0.1         |
| Mean SD                   | $0.4\pm0.2$                   | $0.4\pm0.3$     | $0.0\pm0.2$ | $0.2\pm0.1$    | $0.2\pm0.2$     | $0.0\pm0.1$    | $-3.0\pm4.2$   | $-2.9\pm4.3$    | $0.1\pm0.9$ | $44.4 \pm 3.4$ | $44.7\pm3.2$    | $0.3\pm1.0$      | $48.7 \pm 3.5$ | $48.8 \pm 3.5$  | $0.1\pm0.9$    | $56.6\pm7.2$   | $56.3\pm7.3$    | $0.3\pm1.5$ |
| $\mathrm{p}^{\mathrm{a}}$ | 0.67                          |                 |             | 0.32           |                 |                | 0.22           |                 |             | 0.27           |                 |                  | 0.51           |                 |                | 0.17           |                 |             |

<sup>2</sup>Calculated with nonparametric Wilcoxon signed-rank test

<sup>b</sup>Absolute difference between the follow-ups with absence and presence of lamellar channel deposits

Lamellar channel deposits; Absence of LCD, postoperative follow-up before slit lamp detection of lamellar channel deposits (191±143 days postoperative); Presence of LCD, postoperative Fs, femtosecond (laser assisted); ICRS, intracorneal ring segment; UDVA, uncorrected distance visual acuity (logMAR); CDVA, (spectacle-)corrected distance visual acuity (logMAR); SE, spherical equivalent (D); K1, flat simulated keratometry (3.2 mm central) (D); K2, steep simulated keratometry (3.2 mm central) (D); LCD, follow-up after slit lamp detection of lamellar channel deposits (375±217 days postoperative); SD, standard deviation



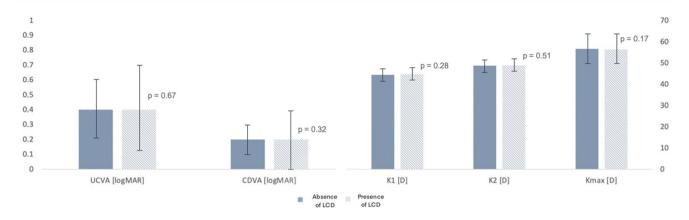

**Fig. 2** Comparison of UDVA, BCVA, and keratometry before and after slit lamp detection of lamellar channel deposits. UDVA, uncorrected distance visual acuity (logMAR); CDVA, (spectacle-) corrected distance visual acuity (logMAR); K1, flat simulated keratometry (3.2 mm central) (D); K2, steep simulated keratometry (3.2 mm central) (D); Kmax, steepest simulated keratometry (over-

all) (D); LCD, Lamellar channel deposits; Absence of LCD, post-operative follow-up before slit lamp detection of lamellar channel deposits (191 $\pm$ 143 days postoperative); Presence of LCD, postoperative follow-up after slit lamp detection of lamellar channel deposits (375 $\pm$ 217 days postoperative)

(45.0-56.7) D in absence and  $48.8 \pm 3.5$  (45.5-56.7) D in presence of lamellar channel deposits (p=0.51). Mean Kmax also did not show significant changes,

with  $56.6 \pm 7.2$  (49.2–72.9) D in absence and  $56.3 \pm 7.3$  (49.9–72.9) D in presence of lamellar channel deposits (p = 0.17).

Fig. 3 In vivo confocal microscopy of the stromal perisegmental zone around ICRS. A Slit lamp image of the examined cornea with mild lamellar channel deposits (boxed areas show localization of in vivo confocal imaging). B Granular highly hyperreflective deposits of different sizes (arrow) in the free space between stroma (St) and ICRS (\*), compatible with lipid inclusions. C Linear hyperreflective structures compatible with fibrosis (arrow). D Mild hyperreflectivity at the upper end of the segment, without typical granular or linear formation, compatible with mild fibrosis (arrows)

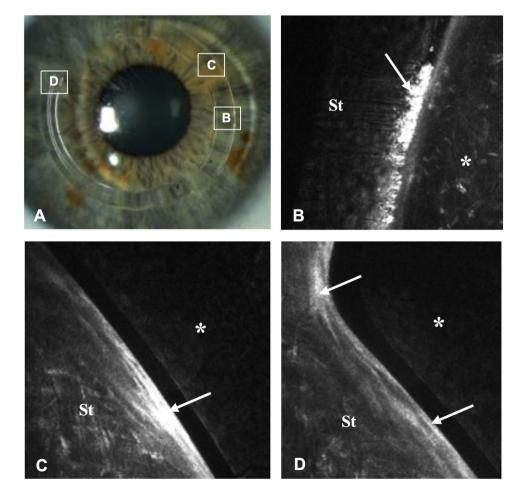



The in vivo confocal microscopy showed two types of hyperreflective structures (Fig. 3A–D): (1) focal granular highly hyperreflective structures following a peri-segmental lamellar formation, compatible with lamellar channel deposits; (2) diffuse linear mildly hyperreflective structures all around the ICRS, compatible with peri-segmental fibrosis.

The histopathological examination of the first explanted cornea showed a proliferation of fibroblasts with mild fibrosis. As expected, no lipids could be visualized as these were dissolved during the preparation process (Fig. 4A–D).

TEM of the second explanted cornea showed perisegmental fibrotic stromal changes within a narrow zone of 3 to 15  $\mu$ m. Within this zone, amorphous and vacuolar materials were found to be interspersed between the condensed collagen fibers (Fig. 5A–E). Few degenerative keratocytes containing cytoplasmic lipid inclusions were occasionally observed in this zone (Fig. 5F). In regions of clinical lamellar channel deposits, focal accumulations of degenerative keratocytes containing large amounts of cytoplasmic lipid inclusions could be visualized (Fig. 6A–D).

### Discussion

Since 1991 and the first ICRS implanted in humans [36], significant improvements in design [25], tunnel creation [37], and segment insertion techniques have led to better post-surgical outcomes [10] and reduction of complications [21].

Nevertheless, unavoidable tissue alterations remain such as peri-segmental lamellar channel deposits or fibrosis.

These alterations were already described at the premises of the development of PMMA corneal implants in animal models, where crystalline deposits were observed [38, 39]. The hypothesis for those lamellar channel deposits was an abnormal cholesterol production induced by post-surgical stress on keratocytes. These deposits were also observed during the first human clinical studies [40]. Ruckhofer et al. analyzed these deposits using in vivo confocal imaging and scanning electron microscopy on explanted ICRS [24] and supported the hypothesis of lipid deposits in the free space between the ICRS and the stromal tissue. This hypothesis is reinforced as these deposits tend to disappear after removal of the segment [4]. Nevertheless, Ruckhofer et al. did not defend the hypothesis of lipid synthesis by stressed keratocytes but assumed a phagocytosis of lipids accumulated in the peri-segmental space by the keratocytes [25]. Twa et al. also analyzed those lamellar channel deposits in an explanted human cornea with history of ICRS implantation in KC, using histology (oil red O staining), TEM, and immunohistochemistry. They found evidence of saturated and unsaturated lipid droplets of cholesterol ester and triglycerides in the keratocytes adjacent to the ICRS, but no manifest extracellular accumulation [26].

The present study also reveals highly hyperreflective granular inclusions in the free space between the ICRS and the stroma in the in vivo confocal microscopy, compatible with lipid deposits, supporting the observations of

Fig. 4 Histopathology of an explanted cornea with ICRS after penetrating keratoplasty. A Masson-trichrome staining: Overview (boxed areas show localization of higher magnification images). B Massontrichrome staining: Mild proliferation of fibroblasts with mild fibrosis (arrow), no signs of inflammation or neovascularization. C Masson-trichrome staining: Moderate proliferation of fibroblasts without clear fibrosis, no relevant inflammation, no neovascularization, **D** H/E staining: mild fibrosis (condensed area \*) (Ep, epithelium; Dm, Descemet membrane)

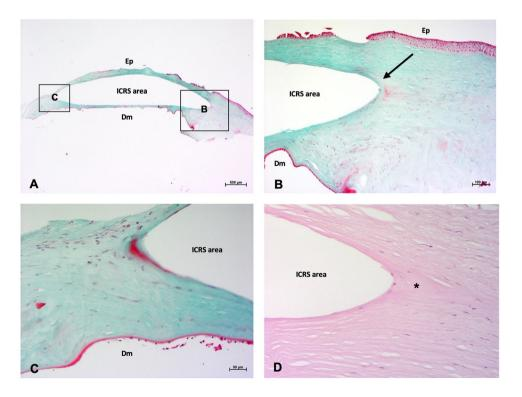



Fig. 5 Transmission electron microscopy of an explanted cornea with ICRS after penetrating keratoplasty. A Overview in semi-thin section (boxed area shows localization of electron micrographs). B Normal collagenous stroma around the lumen. C Narrow zone (3-15 µm) of fibrotic stromal changes (\*) with inclusion of amorphous material between collagen fibers and degenerative keratocytes. D Zone of fibrotic changes (\*) with vacuolar inclusions. E Plaques of amorphous material (\*). F Focal accumulation of cellular material, probably keratocytes. No inflammatory changes (Ep, epithelium; Kc, keratocyte; Lu, lumen; St, stroma)



Ruckhofer et al. in the early 2000s on eyes treated for mild myopia [23–25]. TEM analysis performed on the explanted cornea also showed intracellular lipid droplets, as well as extracellular vacuolar inclusions, which could represent—as demonstrated by Twa et al. [26, 39]—areas of previous cholesterol inclusions, extracted during the preparation of the tissue for TEM. Histological analysis did not reveal any lipid inclusion, probably due to the dissolution of these during the preparation process for light microscopy [41].

In addition to the lamellar channel deposits, we also pointed out the diffuse presence of condensed and linear fibrotic tissue around the ICRS in in vivo confocal microscopy, histopathology, and TEM. This fibrosis was already described after ICRS implantation but also after other types of refractive surgery such as myopic photorefractive keratectomy (PRK) [42] or laser in situ keratomileusis (LASIK) [43], or after corneal injury [44, 45]. It is supposedly a wound-healing reaction with remodeling of



Fig. 6 Transmission electron microscopy of an explanted cornea with ICRS after penetrating keratoplasty—zone with clinical evidence of linear channel deposits. A Overview in semi-thin section showing focal accumulation of foamy keratocytes in the border region to the ICRS (boxed area shows localization of electron micrographs). B, C Keratocytes showing accumulation of cytoplasmic lipid granules. D Intracellular lipid granules in detail (Kc, keratocyte; LG, lipid granules; Lu, lumen; Nu, nucleus; St, stroma)

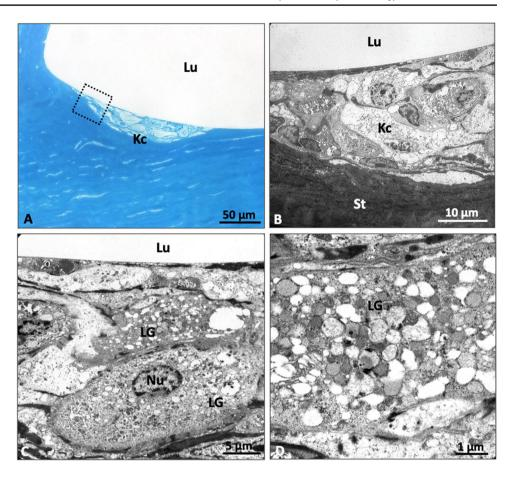

corneal stroma and collagen synthesis [46]. Samimi et al. characterized these fibers as type IV collagen [41].

Stromal fibrosis and lamellar channel deposits lead to structural changes in the stroma which could theoretically influence the postoperative refractive and topographic results. This issue has already been investigated by some authors who demonstrated a lack of significant impairment of outcomes [23, 25]. The present study showed no significant difference between postoperative examinations in absence or in presence of lamellar channel deposits for UDVA, CDVA, SE, K1, K2, and Kmax, remaining consistent with the existing literature.

Nevertheless, these structural changes exist and extreme cases of tissue alterations after ICRS implantation were reported [47]. This must raise concerns about the "reversibility" of ICRS implantation, a term historically used to promote the procedure as an option to treat mild myopia. ICRS implantation has already proven to be reversible regarding the refractive and topographic changes after ICRS explantation [48, 49]. Structural changes also appear to be partially reversible. Spontaneous reversibility of lamellar channel deposits has been observed, generally from 24 months postoperatively [50]. In the case of ICRS explantation, the lamellar channel deposits disappear [4] and the peri-segmental fibrotic tissue tends to normalize [41].

The present findings are consistent with the existing literature and suggest a comparable pathophysiology of stromal tissue alterations in corneas treated with (Fs-)ICRS implantation for mild myopia and for KC. The potential stiffening effects of these structural changes are still unclear and subject to controversy. Further studies, including biomechanical analysis, are necessary to evaluate the potential role of peri-segmental fibrosis on KC stabilization, even without additional riboflavin UV-A crosslinking.

**Acknowledgements** The authors thank Ms. Christina Turner (director's assistant, Department of Ophthalmology, Saarland University Medical Center (UKS), Homburg/Saar, Germany) for the English editing of the manuscript.

Funding Open Access funding enabled and organized by Projekt DEAL.

**Data availability** Data and material were provided and collected in the Department of Ophthalmology, Saarland University Medical Center (UKS), Homburg/Saar, Germany. Data will be made available after publication on reasonable request.

### **Declarations**

The authors attest that they meet the current ICMJE criteria for authorship.

Conflict of interest The authors declare no competing interests.



Open Access This article is licensed under a Creative Commons Attribution 4.0 International License, which permits use, sharing, adaptation, distribution and reproduction in any medium or format, as long as you give appropriate credit to the original author(s) and the source, provide a link to the Creative Commons licence, and indicate if changes were made. The images or other third party material in this article are included in the article's Creative Commons licence, unless indicated otherwise in a credit line to the material. If material is not included in the article's Creative Commons licence and your intended use is not permitted by statutory regulation or exceeds the permitted use, you will need to obtain permission directly from the copyright holder. To view a copy of this licence, visit <a href="http://creativecommons.org/licenses/by/4.0/">http://creativecommons.org/licenses/by/4.0/</a>.

### References

- Nosé W, Neves RA, Burris TE, Schanzlin DJ, Belfort Júnior R (1996) Intrastromal corneal ring: 12-month sighted myopic eyes. J Refract Surg 12:20–28
- Schanzlin DJ, Asbell PA, Burris TE, Durrie DS (1997) The intrastromal corneal ring segments. Phase II results for the correction of myopia. Ophthalmology 104:1067–1078. https://doi.org/10.1016/s0161-6420(97)30183-3
- Burris TE (1998) Intrastromal corneal ring technology: results and indications. Curr Opin Ophthalmol 9:9–14. https://doi.org/ 10.1097/00055735-199808000-00003
- Ruckhofer J, Stoiber J, Alzner E, Grabner G (2000) Intrastromal corneal ring segments (ICRS, KeraVision Ring, Intacs): clinical outcome after 2 years. Klin Monatsbl Augenheilkd 216:133–142. https://doi.org/10.1055/s-2000-10533
- Colin J, Cochener B, Savary G, Malet F (2000) Correcting keratoconus with intracorneal rings. J Cataract Refract Surg 26:1117–1122. https://doi.org/10.1016/s0886-3350(00)00451-x
- Food and Drug Administration (2004) INTACS prescription inserts for keratoconus - H040002. Food and Drug Administration H040002:1–12
- Miranda D, Sartori M, Francesconi C, Allemann N, Ferrara P, Campos M (2003) Ferrara intrastromal corneal ring segments for severe keratoconus. J Refract Surg 19:645–653
- Ertan A, Colin J (2007) Intracorneal rings for keratoconus and keratectasia. J Cataract Refract Surg 33:1303–1314. https://doi. org/10.1016/j.jcrs.2007.02.048
- El-Husseiny M, Tsintarakis T, Eppig T, Langenbucher A, Seitz B (2013) Intacs intracorneal ring segments in keratoconus. Ophthalmologe 110:823–829. https://doi.org/10.1007/s00347-013-2821-2
- El-Husseiny M, Daas L, Langenbucher A, Seitz B (2016) Intracorneal ring segments to treat keratectasia - interim results and potential complications. Klin Monbl Augenheilkd 233:722–726. https://doi.org/10.1055/s-0042-108653
- Seitz B, Daas L, Hamon L, Xanthopoulou K, Goebels S, Spira-Eppig C, Razafimino S, Szentmáry N, Langenbucher A, Flockerzi E (2021) The stage-appropriate therapy of keratoconus. Ophthalmologe 118:1069–1088. https://doi.org/10.1007/s00347-021-01410-8
- Rodriguez-Prats J, Galal A, Garcia Lledo M, De La Hoz F, Alió JL (2003) Intracorneal rings for the correction of pellucid marginal degeneration. J Cat Refract Surg 29:1421–1424. https://doi.org/ 10.1016/s0886-3350(02)02038-2
- Ertan A, Bahadir M (2006) Intrastromal ring segment insertion using a femtosecond laser to correct pellucid marginal corneal degeneration. J Cataract Refract Surg 32:1710–1716
- Piñero DP, Alio JL, Morbelli H, Uceda-Montanes A, El Kady B, Coskunseven E, Pascual I (2009) Refractive and corneal

- aberrometric changes after intracorneal ring implantation in corneas with pellucid marginal degeneration. Ophthalmology 116:1656–1654. https://doi.org/10.1016/j.ophtha.2009.06.002
- Barbara A, Shehadeh-Masha'our R, Garzozi HJ, (2004) Intacs after laster in situ keratomileusis and photorefractive keratectomy. J Cataract Refract Surg 30:1892–1895. https://doi.org/10.1016/j.jcrs.2004.01.041
- Piñero DP, Alio JL, Uceda-Montanes A, El-Kady B, Pascual I (2009) Intracorneal ring segment implantation in corneas with post-laser in situ keratomileusis keratectasia. Ophthalmology 116:1665–1674. https://doi.org/10.1016/j.ophtha.2009.05.030
- Sansanayudh W, Bahar I, Kumar NL, Shehadeh-Mashour R, Ritenour R, Singal N, Rootman DS (2010) Intrastromal corneal ring segment SK implantation for moderate to severe keratoconus. J Cataract Refract Surg 36:110–113. https://doi.org/10.1016/j.jcrs. 2009 07 040
- Baptista PM, Marques JH, Neves MM, Gomes M, Oliveira L (2020) Asymmetric thickness intracorneal ring segments for keratoconus. Clin Ophthalmol 14:4415–4421. https://doi.org/10.2147/ OPTH.S283387
- Sardiña RC, Arango A, Alfonso JF, Álvarez de Toledo J, Piñero DP (2021) Prospective clinical evaluation of the effectiveness of asymmetric intracorneal ring with variable thickness and width for the management of keratoconus. J Cataract Refract Surg 47:722– 730. https://doi.org/10.1097/j.jcrs.0000000000000525
- Coskunseven E, Kymionis GD, Tsiklis NS, Atun S, Arslan E, Siganos CS, Jankov M, Pallikaris IG (2011) Complications of intrastromal corneal ring segment implantation using a femtosecond laser for channel creation: a survey of 850 eyes with keratoconus. Acta Ophthalmol 8954-8957. https://doi.org/10.1111/j. 1755-3768.2009.01605.x
- Struckmeier AK, Hamon L, Flockerzi E, Munteanu C, Seitz B, Daas L (2021) Comparison of femtosecond laser versus mechanical dissection for ICRS and MyoRing implantation - a meta-analysis. Cornea. https://doi.org/10.1097/ICO.0000000000002937
- Quantock AJ, Kincaid MC, Schanzlin DJ (1995) Stromal healing following explantation of an ICR (intrastromal corneal ring) from a nonfunctional eye. Arch Ophthalmol 113:208–209. https://doi. org/10.1001/archopht.1995.01100020092036
- Ruckhofer J, Twa MD, Schanzlin DJ (2000) Clinical characterization of lamellar channel deposits after Intacs. J Cataract Refract Surg 26:1470–1476. https://doi.org/10.1016/s0886-3350(00)00575-7
- Ruckhofer J, Böhnke M, Alzner E, Grabner G (2000) Confocal microscopy after implantation of intrastromal corneal ring segments. Ophthalmology 107:2144–2151. https://doi.org/10.1016/ s0161-6420(00)00387-0
- Ruckhofer J (2002) Clinical and histological studies on the intrastromal corneal ring segments (ICRS, Intacs). Klin Monatsbl Augenheilkd 219:557–574. https://doi.org/10.1055/s-2002-34421
- Twa MD, Kash RL, Costello M, Schanzlin DJ (2004) Morphologic characteristics of lamellar channel deposits in the human eye: a case report. Cornea 23:412–420. https://doi.org/10.1097/00003 226-200405000-00021
- Wirbelauer C, Winkler J, Scholz C, Häberle H, Pham DT (2003) Experimental imaging of intracorneal ring segments with optical coherence tomography. J Refract Surg 19:367–371
- Goebels S, Seitz B, Langenbucher A (2013) Diagnostics and stage-oriented therapy of keratoconus: introduction to the Homburg Keratoconus Center (HKC). Ophthalmologe 110:808–809. https://doi.org/10.1007/s00347-013-2917-8
- Addition Technology (2011) Intacs® SK pre-surgical planning guide & comprehensive nomogram. Addition Technology Inc
- Seitz B, Langenbucher A, Kus MM, Küchle M, Naumann GO (1999) Nonmechanical corneal trephination with the excimer laser improves outcome after penetrating keratoplasty. Ophthalmology 106:1156–1165. https://doi.org/10.1016/S0161-6420(99)90265-8



- Seitz B, Langenbucher A, Naumann GO (2011) Perspectives of excimer laser-assisted keratoplasty. Ophthalmologe 108:817–824. https://doi.org/10.1007/s00347-011-2333-x
- Hoffmann F (1976) Suture technique for perforating keratoplasty.
   Klin Monatsbl Augenheilkd 169:584–590
- Suffo S, Seitz B, Daas L (2021) The Homburg cross-stitch marker for double-running sutures in penetrating keratoplasty. Klin Monbl Augenheilkd 238:808–814. https://doi.org/10.1055/a-1275-0807
- Masson P (1929) Some histological methods; trichrome stainings and their preliminary technique. J Tech Methods 12:75–90
- Schlötzer-Schrehardt U, Küchle M, Naumann GOH (1991) Electron-microscopic identification of pseudoexfoliation material in extrabulbar tissue. Arch Ophthalmol 109:565–570. https://doi.org/10.1001/archopht.1991.01080040133044
- Nosé W, Neves RA, Schanzlin DJ, Belfort Júnior R (1993) Intrastromal corneal ring one-year results of first implants in humans: a preliminary nonfunctional eye study. Refract Corneal Surg 9:452–458
- Coskunseven E, Kymionis GD, Tsiklis NS, Atun S, Arslan E, Jankov MR, Pallikaris IG (2008) One-year results of intrastromal corneal ring segment implantation (KeraRing) using femtosecond laser in patients with keratoconus. Am J Ophthalmol 145:775– 779. https://doi.org/10.1016/j.ajo.2007.12.022
- Parks RA, McCarey BE, Knight PM, Storie BR (1993) Intrastromal crystalline deposits following hydrogel keratophakia in monkeys. Cornea 12:29–34. https://doi.org/10.1097/00003226-199301000-00006
- Twa MD, Ruckhofer J, Kash RL, Costello M, Schanzlin DJ (2003) Histologic evaluation of corneal stroma in rabbits after intrastromal corneal ring implantation. Cornea 22:146–152. https://doi.org/10.1097/00003226-200303000-00014
- Burris TE, Baker PC, Ayer CT, Loomas BE, Mathis ML, Silvestrini TA (1993) Flattening of central corneal curvature with intrastromal corneal rings of increasing thickness: an eye-bank eye study. J Cataract Refract Surg 19:182–187. https://doi.org/10.1016/s0886-3350(13)80404-x
- 41. Samimi S, Leger F, Touboul D, Colin J (2007) Histopathological findings after intracorneal ring segment implantation in

- keratoconic human corneas. J Cataract Refract Surg 33:247–253. https://doi.org/10.1016/j.jcrs.2006.08.059
- Böhnke M, Thaer A, Schipper I (1998) Confocal microscopy reveals persisting stromal changes after myopic photorefractive keratectomy in zero haze corneas. Br J Ophthalmol 82:1393– 1400. https://doi.org/10.1136/bjo.82.12.1393
- Ivarsen A, Laurberg T, Møller-Pedersen T (2003) Characterisation of corneal fibrotic wound repair at the LASIK flap margin. Br J Ophthalmol 87:1272–1278. https://doi.org/10.1136/bjo.87.10.1272
- Torricelli AA, Santhanam A, Wu J, Singh V, Wilson SE (2016)
   The corneal fibrosis response to epithelial-stromal injury. Exp Eye Res 142:110–118. https://doi.org/10.1016/j.exer.2014.09.012
- 45. Wilson SE (2020) Corneal wound healing. Exp Eye Res 197:108089. https://doi.org/10.1016/j.exer.2020.108089
- Maguen E, Rabinowitz YS, Regev L, Saghizadeh M, Sasaki T, Ljubimov AV (2008) Alterations of extracellular matrix components and proteinases in human corneal buttons with INTACS for post-laser in situ keratomileusis keratectasia and keratoconus. Cornea 27:565–573. https://doi.org/10.1097/ICO.0b013e318165b1cd
- Hamon L, Seitz B, Daas L (2022) Intrastromal fibrosis and lipid deposits twenty years after intracorneal ring segment implantation for treatment of mild myopia. J Fr Ophtalmol 45:147–150. https:// doi.org/10.1016/j.jfo.2021.06.018
- Chan SM, Khan HN (2002) Reversibility and exchangeability of intrastromal corneal ring segments. J Cataract Refract Surg 28:676–681. https://doi.org/10.1016/s0886-3350(01)01172-5
- Asbell PA, Uçakhan OO, Abbott RL, Assil KA, Burris TE, Durrie DS, Lindstrom RL, Schanzlin DJ, Verity SM, Waring GO 3rd (2001) Intrastromal corneal ring segments: reversibility of refractive effect. J Refract Surg 17:25–31
- Kaufman MB, Dhaliwal DK (2011) Spontaneous improvement of channel deposits following Intacs implantation. J Refract Surg 27:303–305. https://doi.org/10.3928/1081597X-20100804-03

**Publisher's note** Springer Nature remains neutral with regard to jurisdictional claims in published maps and institutional affiliations.

