



Visual deterioration in patients with photoreceptor loss after retinal reattachment surgery

Sana Rasool¹ · Megha Kaushik² · Rishika Chaudhary^{2,3,4} · Karen Blachford¹ · Martin Berry · Robert A. H. Scott³ · Ann Logan^{5,6} · Richard J. Blanch^{2,3,4,7}

Received: 7 June 2021 / Revised: 19 October 2021 / Accepted: 7 December 2021 / Published online: 26 January 2022
© Crown 2022

Abstract

Purpose Assess the relationship between photoreceptor degeneration and visual function after retinal reattachment surgery (RRS) in a prospective cohort.

Methods Patients with rhegmatogenous retinal detachment (RRD) were reviewed before and 6 months after vitreoretinal surgery. Optical coherence tomographical thickness of the outer nuclear layer (ONL), outer retinal segment (ORS), retinal pigmented epithelium to ellipsoid zone (RPE-EZ) and external limiting membrane to EZ (ELM-EZ) were recorded 6 months post-operatively. These were compared to best corrected visual acuity (BCVA) and retinal sensitivity (Humphrey visual field).

Results Thirteen macula-off and 8 macula-on RRD patients were included. The mean ONL thickness was higher after macula-on RRD compared to macula-off RRD ($97.70 \pm 3.62 \mu\text{m}$ vs. $73.10 \pm 4.98 \mu\text{m}$). In all RRD eyes, every $1 \mu\text{m}$ decrease in ONL thickness correlated with a 0.052 dB decrease and in retinal sensitivity and every $1 \mu\text{m}$ decrease in ORS thickness was associated with a 0.062 dB reduction in retinal sensitivity. ORS, ELM-EZ and RPE-EZ thickness did not correlate with BCVA post-RRS.

Conclusion There was greater ONL and ORS thinning following macula-off compared to macula-on RRD. Correlations between ONL and ORS thinning with decreased retinal sensitivity may be explained by RRD-induced photoreceptor death.

Key messages

- Retinal detachment causes photoreceptor apoptosis and foveal cone morphology after reattachment correlates with visual acuity.
- We show that photoreceptor degeneration, assessed by outer nuclear layer thickness, is associated with both corresponding retinal sensitivity on visual field analysis and visual acuity.

Keywords Retinal detachment · Photoreceptors · Apoptosis · Visual field · Visual acuity · OCT

✉ Richard J. Blanch
R.J.Blanch@bham.ac.uk

¹ Sandwell & West Birmingham NHS Trust, Birmingham, UK

² Department of Ophthalmology, University Hospitals Birmingham NHS Foundation Trust, Birmingham, UK

³ Neuroscience & Ophthalmology, Institute of Inflammation and Ageing, University of Birmingham, Birmingham, UK

⁴ National Institute of Health Research Surgical Reconstruction and Microbiology Centre, University Hospitals Birmingham NHS Foundation Trust, Birmingham, UK

⁵ Axolotl Consulting Ltd, Droitwich WR9 0JS, Worcestershire, UK

⁶ Division of Biomedical Sciences, Warwick Medical School, University of Warwick, CV4 7HL Coventry, UK

⁷ Academic Department of Military Surgery & Trauma, Royal Centre for Defence Medicine, Birmingham, UK

thickness was calculated using a built-in segmentation algorithm by the manufacturer's proprietary software (Fig. 2b). The outer retinal segment (ORS) thickness was measured from the external limiting membrane (ELM) to Bruch's membrane in each of the 9 ETDRS macula subfields also via the manufacturer's inbuilt segmentation software (Fig. 2c). The ONL and ORS thickness were compared to corresponding individual points on the visual field. An Ophthalmologist (SR) used inbuilt callipers to measure the distance between the inner RPE border and outer ellipsoid zone border (RPE-EZ) and the outer ELM border to the outer ellipsoid zone border (ELM-EZ) at a single point at the fovea (Fig. 2d, 2e). Both ELM-EZ and RPE-EZ thickness were compared to BCVA.

Patients were divided into 2 groups based on the retinal attachment status of the macula (macula-on and macula-off) immediately before RRS. Macula status was confirmed by clinical examination before repair and intra-operatively at the start of each vitrectomy. Pre-operative OCT was not

undertaken, and thus subclinical submacular fluid in the macula-on group amounting to partial macula detachment cannot be excluded. Statistical comparisons were made between RRD affected eyes and unaffected eyes. For statistical analysis, Snellen visual acuity was converted into the logarithm of the minimum angle of resolution (logMAR). Eyes with a visual acuity of finger count or hand movements were assigned logMAR values of 2.0 and 3.0, respectively [20]. The effect of ONL, ORS, ELM-EZ and RPE-EZ thickness on visual acuity and retinal sensitivity was modelled using generalised estimating equations (GEE) to account for the inclusion of data from both eyes of each subject and multiple corresponding retinal OCT and visual field data points (significant differences between means, including 2-way interaction terms in the initial model and sequential removal of terms, were set at p values > 0.05). Sensitivity analysis used a chained equations method to impute five datasets for analysis of the effect of missing and excluded values. Analyses were performed in

Fig. 2 Spectral domain optical coherence tomography. **a** Cross-sectional automated segmentation of the outer nuclear layer (ONL) between the outer plexiform layer (OPL) and external limiting membrane (ELM) in a normal eye of an adult male. **b** ONL thickness in the 9 macula subfields in the corresponding eye. **c** Cross-sectional automated segmentation of the outer retinal segment (ORS) measured from the external limiting membrane (ELM) to Bruch's membrane (BM). **d** Thickness measured with inbuilt callipers between the inner retinal pigmented epithelium to the outer ellipsoid zone border (RPE-EZ) at the trough of foveal dip. **e** Thickness measured with inbuilt callipers between the outer external limiting membrane border to the outer ellipsoid zone border (ELM-EZ) at the trough of foveal dip



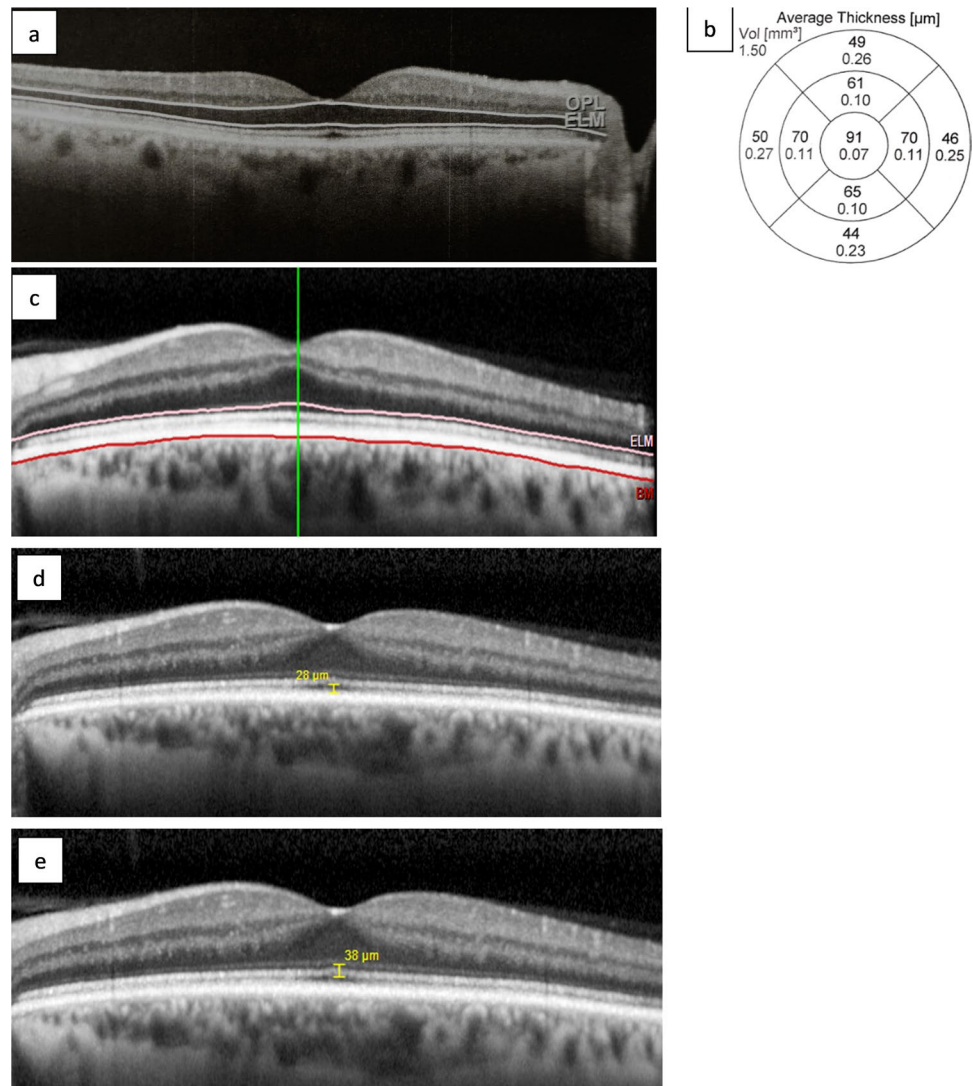

SPSS version 24 (IBM, Armonk, NY, USA) and means were compared using the Student *t*-test.

Results

Twenty-four patients were recruited. Three in the macula-off RRD group were excluded from the analysis because post-operative cystoid macula edema distorted the retinal architecture. No patient had post-operative subretinal fluid at the macula. Thirteen with macula-off RRD and 8 with macula-on RRD were included. Two patients did not have a 6 month BCVA recorded, both in the macula-on RRD group. There was male predominance in the macula-off group (Table 1). The mean duration

of symptoms for macula-off RRD was 3.9 weeks compared to 6.5 weeks for macula-on RRD patients. The mean duration between presentation and RRS was 12 days for the macula-off RRD group and 8 days for the macula-on RRD group. All patients had 3-port pars plana vitrectomy. Concurrent cataract surgery was not performed in any case. Eleven patients had cataract in the affected eye (8 macula-off RRD), two had no cataract and two were pseudophakic. Cataract status was not documented for 6 patients. There was a significant difference in the mean BCVA between patients with coexistent cataract and those without cataract (logMAR 1.37 versus 0.27, $p=0.02$). No patients had any relevant systemic or other ocular co-morbidities including high myopia. Patient demographics, OCT and visual field data are summarised in Table 1.

Table 1 Patient characteristics and 6-month post-operative optical coherence tomography and Humphrey visual field measurements in the macula-off and macula-on rhegmatogenous retinal detachment (RRD) groups

	Macula-off RRD	Macula-on RRD
Age, mean \pm SD (range)	69.7 \pm 10.2 (51–85)	62.4 \pm 7.7 (49–74)
Sex, N		
Male	11	5
Female	2	3
Best corrected visual acuity, mean \pm SD LOGMAR		
At presentation	1.74 \pm 1.04	–0.1 \pm 0.13
6 months post-operative	0.76 \pm 0.51	0.42 \pm 0.54
Duration of symptoms, mean \pm SD weeks (range)	3.9 \pm 3.2 (1–11)	6.5 \pm 4.9 (1–12)
Duration from presentation to surgery, mean \pm SD days (range)	12.4 \pm 19.3 (0–70)	7.6 \pm 20.8 (0–59)
Central retinal thickness, mean \pm SD μm (range)		
Affected eyes	312.73 \pm 46.23 (234–381)	321.71 \pm 46.99 (252–369)
Unaffected eyes	322.25 \pm 89.67 (264–602)	306.88 \pm 36.40 (254–349)
Outer nuclear layer thickness, mean \pm SD μm		
Affected eyes	73.10 \pm 4.98	97.70 \pm 3.62
Unaffected eyes	93.75 \pm 4.99	95 \pm 9.81
Outer retinal segment thickness, mean \pm SD μm		
Affected eyes	91.50 \pm 8.66	93.00 \pm 4.40
Unaffected eyes	91.83 \pm 4.61	92.14 \pm 3.63
RPE-EZ, mean \pm SD μm		
Affected eyes	21.67 \pm 6.27	26.00 \pm 9.01
Unaffected eyes	26.75 \pm 5.86	24.50 \pm 3.25
ELM-EZ, mean \pm SD μm		
Affected eyes	32.89 \pm 5.51	40.86 \pm 10.17
Unaffected eyes	37.67 \pm 5.83	37.12 \pm 4.05
Retinal sensitivity, mean \pm SD dB		
Affected eyes	28.3 \pm 2.72	30.2 \pm 2.27
Unaffected eyes	30.4 \pm 4.21	31.3 \pm 1.73
Mean deviation, mean \pm SD dB		
Affected eyes	–4.16 \pm 2.12	–3.7 \pm 3.17
Unaffected eyes	–3.44 \pm 9.18	–0.9 \pm 2.00
Pattern standard deviation, mean \pm SD dB		
Affected eyes	2.03 \pm 0.48	2.88 \pm 2.62
Unaffected eyes	2.49 \pm 1.58	2.35 \pm 1.46

SD, standard deviation; RPE-EZ, retinal pigmented epithelium–ellipsoid zone; ELM-EZ, external limiting membrane–ellipsoid zone

Six months post-RRS, the mean ONL thickness modelled across the 9 EDTRS grid areas was $97.70 \pm 3.62 \mu\text{m}$ after macula-on RRS compared to $73.10 \pm 4.98 \mu\text{m}$ after macula-off RRS ($p=0.008$).

The mean age in the macula-on RRD group was 62.4 ± 7.7 years and was 69.7 ± 10.2 years in the macula-off RRD group. ONL thickness declined with every year of advancing age by $0.475 \mu\text{m}$ ($0.006\text{--}0.945$; $p=0.047$), and there was no evidence that this differed between macula-on RRD eyes, macula-off RRD eyes and unaffected eyes. In the macula-off RRD group, the ONL was $10.7 \mu\text{m}$ ($3.35\text{--}18.1$) thinner than in the macula-on group.

Outer retinal thickness and HVF retinal sensitivity

In all affected and unaffected eyes (in both macula-on and -off groups), ONL thickness 6 months after RRS strongly correlated with retinal sensitivity ($p=0.001$). Eyes affected by RRD had a reduction in retinal sensitivity of 1.874 dB ($0.44\text{--}3.31$) compared to unaffected eyes. Retinal sensitivity was reduced by 0.052 dB ($0.021\text{--}0.084$) per μm reduction in ONL thickness after both macula-off and macula-on RRD (supplementary Figure). The type of RRD (macula-on vs. macula-off) did not predict retinal sensitivity when ONL thickness was included in the model ($p=0.619$) and similarly age, symptom duration and time between presentation and RRS (all included in the initial GEE model) were not independently associated with retinal sensitivity.

After accounting for missing data (those of patients excluded for cystoid macular edema), there was still an association between ONL thickness and retinal sensitivity. A sensitivity analysis with 5 imputed data sets in macula-on (8 patients) and -off eyes (13 patients) yielded pooled results consistent with the primary analysis, i.e. with every 1 μm decrease in ONL thickness, a reduction in retinal sensitivity of 0.109 dB ($0.038\text{--}0.180$) was recorded. There was also an association between ORS thickness and localised retinal sensitivity ($p=0.032$), whereby every 1 μm decrease in ORS thickness was associated with a 0.062 dB ($0.005\text{--}0.119$) reduction in retinal sensitivity.

Outer retinal thickness and BCVA

The mean BCVA for macula-off RRD improved from logMAR 1.74 ± 1.04 pre-operatively to 0.76 ± 0.51 post-operatively ($p=0.004$), but did not change significantly for macula-on RRD (-0.1 ± 0.13 to 0.42 ± 0.54 , $p=0.210$).

Visual acuity at 6 months post-RRS was positively associated with ONL thickness in the central EDTRS subfield ($p=0.012$). With every 1 μm increase in ONL thickness, there was an improvement in logMAR visual acuity of 0.008 ($0.002\text{--}0.015$). However, this relationship was lost when RRD

type (macula-on and -off) and eye status (affected and unaffected) covariates were added to the GEE model ($p=0.945$). After accounting for missing data by analysing pooled results from the 5 imputed datasets, ONL thickness did not correlate with 6 month BCVA ($p=0.289$). There was no association between ELM-EZ, RPE-EZ or central ORS thickness and BCVA. Age, duration of symptoms and time from presentation to RRS were also not independently associated with BCVA.

Qualitative OCT analysis

The macula-on RRD patients all retained normal outer retinal structure at the fovea. Of the macula-off RRD patients, 3 showed recovered outer retinal structures at the fovea (representative image in Fig. 3a), whilst the remainder showed persistent disruption of the outer retina (representative image in Fig. 3b).

Discussion

We investigated the relationship between outer retinal thickness and visual acuity and perimetric retinal sensitivity. Central ONL thickness strongly associated with retinal sensitivity and less strongly with BCVA.

The association between ONL thickness and BCVA was lost when macula status of the detachment was added to the GEE model, consistent with macula-off RRD reducing both

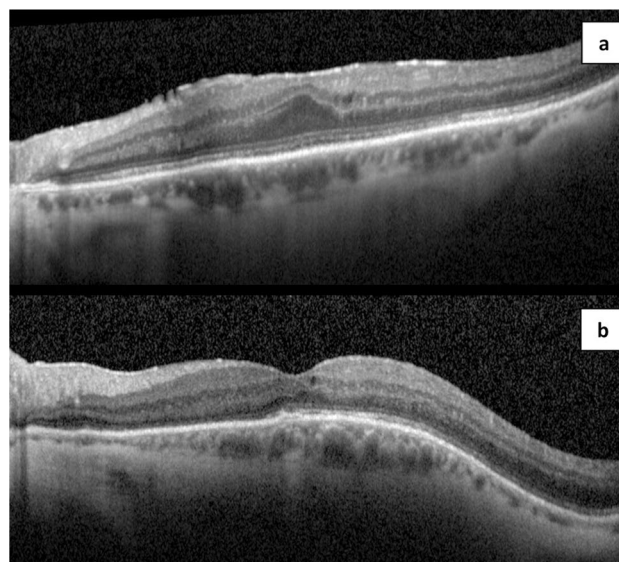

Fig. 3 Optical coherence tomography structural appearance 6 months post retinal reattachment surgery. **a** Recovered outer retinal structures post macula-off rhegmatogenous retinal detachment repair. **b** Disrupted outer retinal structures post macula-off rhegmatogenous retinal detachment repair

ONL thickness and visual acuity and suggesting that the relationship between ONL thickness and BCVA is mediated by the occurrence of a macula-off RRD.

The associations between ONL thickness and retinal sensitivity and visual acuity support the hypothesis that photoreceptor apoptosis after macula-off retinal detachment contributes to reduced visual function. Because we used clinical examination to distinguish macula-off and -on RRD, it is possible that some macula-on RRD patients may have had subclinical subretinal fluid in the macula, limiting our ability to make distinctions between the relationships in macula-on as opposed to macula-off RRD. A recent smaller study after macula-off RRD repair found similar changes in photoreceptor morphology measured by adaptive optics OCT and retinal sensitivity [21]. Some retinal detachment studies have also shown an association between visual acuity and central ONL thickness [17, 22], photoreceptor morphology and cone packing density [8, 9, 11, 18]. However, as reflected in our study, this relationship has previously been found to be tenuous. For example, in early glaucoma, visual field defects correlate more with contrast acuity than visual acuity and, in age-related macular degeneration, visual field defects and contrast sensitivity are associated with navigational impairment at least as much as visual acuity [23–25], suggesting that visual acuity does not completely characterise the functional effects of photoreceptor loss after RRD.

Whilst significant recovery in photoreceptor morphology could be expected to occur by 6 to 12 months after RRS, inner segment thickness may continue to increase beyond the 12-month post-operative period [18]. Thus, in this study, the effect of photoreceptor survival on visual acuity and the central visual field after RRD may have been masked by delayed recovery of outer or inner segment morphology. The association between ORS thickness and localised retinal sensitivity supports the additional importance of recovery of the photoreceptor inner and outer segment on localised retinal function, whilst the lack of association between RPE-EZ and ELM-EZ and visual acuity suggests that other factors, such as the ultrastructural relationship between the cone outer segments and RPE cone sheath, may also mediate reduced visual acuity. Foveal ELM-EZ and RPE-EZ thickness may be increased by distorted retinal architecture at the centre of the fovea or may be decreased by photoreceptor damage or loss, both of which could reduce visual acuity, meaning that no overall effect of changes in ELM-EZ and RPE-EZ distances may be seen when both effects are present. In addition, another larger study found an association between RPE-EZ and visual acuity at multiple time-points after RRS, suggesting that the present study may be underpowered with respect to this outcome [26]. ORS automated measurements averaged across each of the 9 ETDRS fields would be expected to be less affected by focal disturbances to retinal anatomy and measurement error. Additional

variation in visual function may derive from cataract development, which probably explains the difference in retinal sensitivity between affected and unaffected eyes.

The duration of symptoms and time to RRS were not independently associated at 6 months post-RRS with either BCVA, retinal sensitivity, or ONL thickness. Whilst it was expected that a reduction in ONL thickness would occur between macula-off RRD onset and RRS as photoreceptor apoptosis proceeds until reattachment, we did not find an association. This may relate to inconsistent reporting by patients of the exact dates of symptom onset and duration or an inconsistent relationship between onset of symptoms and onset of RRD. In addition, human and animal studies suggest that photoreceptor apoptosis peaks 2–3 days after RRD. However, the median time from presentation to repair of macula-off RRD was 5 days (interquartile range 5–8.5), meaning that most of the macula-off detachments were repaired after peak apoptosis [13]. It is also possible that the study was underpowered with respect to this outcome.

The relationship between age and photoreceptor density has previously been reported [27]. However, we did not find an association between age and visual acuity or retinal sensitivity, which may be attributed to masking confounders discussed above such as follow-up interval, coexistent disease, e.g. cataract, and small sample size especially with respect to incomplete post-operative BCVA data. As the mean BCVA was worse in patients with coexistent cataract, this may have masked some of the relationship between BCVA and retinal morphology.

We have shown that central retinal sensitivity, as assessed by Humphrey perimetry and visual acuity, correlate with ONL thickness after macula-off RRS, providing evidence that photoreceptor degeneration after RRS contributes to reduced visual function.

Supplementary Information The online version contains supplementary material available at <https://doi.org/10.1007/s00417-021-05519-z>.

Funding This study/project is funded by the National Institute for Health Research (NIHR) Surgical Reconstruction and Microbiology Research Centre (SRMRC). The views expressed are those of the author(s) and not necessarily those of the NIHR or the Department of Health and Social Care.

Open Access This article is licensed under a Creative Commons Attribution 4.0 International License, which permits use, sharing, adaptation, distribution and reproduction in any medium or format, as long as you give appropriate credit to the original author(s) and the source, provide a link to the Creative Commons licence, and indicate if changes were made. The images or other third party material in this article are included in the article's Creative Commons licence, unless indicated otherwise in a credit line to the material. If material is not included in the article's Creative Commons licence and your intended use is not permitted by statutory regulation or exceeds the permitted use, you will need to obtain permission directly from the copyright holder. To view a copy of this licence, visit <http://creativecommons.org/licenses/by/4.0/>.

References

- Mitry D, Charteris DG, Fleck BW, Campbell H, Singh J (2010) The epidemiology of rhegmatogenous retinal detachment: geographical variation and clinical associations. *Br J Ophthalmol* 94:678–684. <https://doi.org/10.1136/bjo.2009.157727>
- Ross WH (2002) Visual recovery after macula-off retinal detachment. *Eye (Lond)* 16:440–446. <https://doi.org/10.1038/sj.eye.6700192>
- Pastor JC, Fernández I, Rodríguez de la Rúa E, Coco R, Sanabria-Ruiz Colmenares MR, Sánchez-Chicharro D, Martinho R, Ruiz Moreno JM, García Arumi J, Suárez de Figueroa M, Giraldo A, Manzanás L (2008) Surgical outcomes for primary rhegmatogenous retinal detachments in phakic and pseudophakic patients: the Retina 1 Project—report 2. *Br J Ophthalmol* 92:378–382. <https://doi.org/10.1136/bjo.2007.129437>
- Chaudhary R, Scott RAH, Wallace G, Berry M, Logan A, Blanch RJ (2020) Inflammatory and fibrogenic factors in proliferative vitreoretinopathy development. *Translational Vision Science & Technology* 9:1–17. <https://doi.org/10.1167/tvst.9.3.23>
- Murakami Y, Notomi S, Hisatomi T, Nakazawa T, Ishibashi T, Miller JW, Vavvas DG (2013) Photoreceptor cell death and rescue in retinal detachment and degenerations. *Prog Retin Eye Res* 37:114–140. <https://doi.org/10.1016/j.preteyeres.2013.08.001>
- Blanch RJ, Ahmed Z, Berry M, Scott RA, Logan A (2012) Animal models of retinal injury. *Invest Ophthalmol Vis Sci* 53:2913–2920. <https://doi.org/10.1167/iovs.11-8564>
- Delyfer MN, Raffélsberger W, Mercier D, Korobelnik JF, Gaudric A, Charteris DG, Tadayoni R, Metge F, Caputo G, Barale PO, Ripp R, Muller JD, Poch O, Sahel JA, Leveillard T (2011) Transcriptomic analysis of human retinal detachment reveals both inflammatory response and photoreceptor death. *PLoS ONE* 6:e28791. <https://doi.org/10.1371/journal.pone.0028791>
- Kim JH, Park DY, Ha HS, Kang SW (2012) Topographic changes of retinal layers after resolution of acute retinal detachment. *Invest Ophthalmol Vis Sci* 53:7316–7321. <https://doi.org/10.1167/iovs.12-10155>
- Saleh M, Debellemanni G, Meillat M, Tumahai P, Bidaut Garnier M, Flores M, Schwartz C, Delbosc B (2014) Quantification of cone loss after surgery for retinal detachment involving the macula using adaptive optics. *Br J Ophthalmol* 98:1343–1348. <https://doi.org/10.1136/bjophthalmol-2013-304813>
- Ra E, Ito Y, Kawano K, Iwase T, Kaneko H, Ueno S, Yasuda S, Kataoka K, Terasaki H (2017) Regeneration of photoreceptor outer segments after scleral buckling surgery for rhegmatogenous retinal detachment. *Am J Ophthalmol* 177:17–26. <https://doi.org/10.1016/j.ajo.2017.01.032>
- Potic J, Bergin C, Giacuzzo C, Daruich A, Pournaras JA, Kowalczyk L, Behar-Cohen F, Konstantinidis L, Wolfensberger TJ (2018) Changes in visual acuity and photoreceptor density using adaptive optics after retinal detachment repair. *Retina*. <https://doi.org/10.1097/IAE.0000000000002378>
- Carpineto P, Aharrh-Gnama A, Ciciarelli V, Borrelli E, Petti F, Aloia R, Lamolinara A, Di Nicola M, Mastropasqua L (2016) Subretinal fluid levels of signal-transduction proteins and apoptosis molecules in macula-off retinal detachment undergoing scleral buckle surgery. *Invest Ophthalmol Vis Sci* 57:6895–6901. <https://doi.org/10.1167/iovs.16-20372>
- Arroyo JG, Yang L, Bula D, Chen DF (2005) Photoreceptor apoptosis in human retinal detachment. *Am J Ophthalmol* 139:605–610. <https://doi.org/10.1016/j.ajo.2004.11.046>
- Tumahai P, Saas P, Ricouard F, Biichle S, Puyraveau M, Laheurte C, Delbosc B, Saleh M (2016) Vitreous microparticle shedding in retinal detachment: a prospective comparative study. *Invest Ophthalmol Vis Sci* 57:40–46. <https://doi.org/10.1167/iovs.15-17446>
- Cardier JE, Schulte T, Kammer H, Kwak J, Cardier M (1999) Fas (CD95, APO-1) antigen expression and function in murine liver endothelial cells: implications for the regulation of apoptosis in liver endothelial cells. *FASEB J* 13:1950–1960. <https://doi.org/10.1096/fasebj.13.14.1950>
- Yang D, Elnor SG, Chen X, Field MG, Petty HR, Elnor VM (2011) MCP-1-activated monocytes induce apoptosis in human retinal pigment epithelium. *Invest Ophthalmol Vis Sci* 52:6026–6034. <https://doi.org/10.1167/iovs.10-7023>
- Park DH, Choi KS, Sun HJ, Lee SJ (2018) Factors associated with visual outcome after macula-off rhegmatogenous retinal detachment surgery. *Retina* 38:137–147. <https://doi.org/10.1097/IAE.0000000000001512>
- Kobayashi M, Iwase T, Yamamoto K, Ra E, Murotani K, Matsui S, Terasaki H (2016) Association between photoreceptor regeneration and visual acuity following surgery for rhegmatogenous retinal detachment. *Invest Ophthalmol Vis Sci* 57:889–898. <https://doi.org/10.1167/iovs.15-18403>
- Begum G, O'Neill J, Blachford K, Rauz S, Scott RAH, Logan A, Blanch RJ (2018) Transforming growth factor beta 2 as a biomarker for detection of disease progression of proliferative vitreoretinopathy. *Invest Ophthalmol Vis Sci* (in press)
- Holladay JT (2004) Visual acuity measurements. *J Cataract Refract Surg* 30:287–290. <https://doi.org/10.1016/j.jcrs.2004.01.014>
- Reumueller A, Wassermann L, Salas M, Karantonis MG, Sacu S, Georgopoulos M, Drexler W, Pircher M, Pollreisz A, Schmidt-Erfurth U (2019) Morphological and functional assessment of photoreceptors after macula-off retinal detachment with adaptive-optics OCT and microperimetry. *Am J Ophthalmol*. <https://doi.org/10.1016/j.ajo.2019.12.015>
- Han KJ, Lee YH (2018) Optical coherence tomography automated layer segmentation of macula after retinal detachment repair. *PLoS ONE* 13:e0197058. <https://doi.org/10.1371/journal.pone.0197058>
- Klein BE, Klein R, Lee KE, Cruickshanks KJ (1998) Performance-based and self-assessed measures of visual function as related to history of falls, hip fractures, and measured gait time. *The Beaver Dam Eye Study Ophthalmology* 105:160–164. [https://doi.org/10.1016/s0161-6420\(98\)91911-x](https://doi.org/10.1016/s0161-6420(98)91911-x)
- Hassan SE, Lovie-Kitchin JE, Woods RL (2002) Vision and mobility performance of subjects with age-related macular degeneration. *Optom Vis Sci* 79:697–707
- Hawkins AS, Szlyk JP, Ardickas Z, Alexander KR, Wilensky JT (2003) Comparison of contrast sensitivity, visual acuity, and Humphrey visual field testing in patients with glaucoma. *J Glaucoma* 12:134–138
- Terauchi G, Shinoda K, Matsumoto CS, Watanabe E, Matsumoto H, Mizota A (2015) Recovery of photoreceptor inner and outer segment layer thickness after reattachment of rhegmatogenous retinal detachment. *Br J Ophthalmol* 99:1323–1327. <https://doi.org/10.1136/bjophthalmol-2014-306252>
- Panda-Jonas S, Jonas JB, Jakobczyk-Zmija M (1995) Retinal photoreceptor density decreases with age. *Ophthalmology* 102:1853–1859. [https://doi.org/10.1016/s0161-6420\(95\)30784-1](https://doi.org/10.1016/s0161-6420(95)30784-1)

Publisher's Note Springer Nature remains neutral with regard to jurisdictional claims in published maps and institutional affiliations.