HEAD AND NECK



Bacterial colonization of Montgomery salivary bypass tubes after hypopharyngeal reconstruction in head and neck cancer patients

Stefan Grasl¹ · Stefan Janik¹ · Matthaeus Christoph Grasl¹ · Bernhard Parschalk¹ · Boban M. Erovic² · Georg Haymerle¹

Received: 8 October 2019 / Accepted: 9 December 2019 / Published online: 17 December 2019 © The Author(s) 2019

Abstract

Background Hypopharyngeal reconstruction after salvage pharyngolaryngectomy results in high postoperative morbidity. The use of salivary bypass tubes can reduce pharyngocutaneous fistula (PCF) formation. The influence of bacterial colonization has not been described in literature.

Methods Bacterial swipes from 26 consecutive patients reconstructed after laryngopharyngectomy in combination with Montgomery salivary bypass tubes (MSBT) were analyzed in regards to PCF formation.

Results PCF occurred in 2 untreated primary and in 9 salvage laryngopharyngectomies, respectively. Bacterial colonization showed high rates of gram-negative pathogens and drug resistance to standard Ampicillin treatment. Type of bacteria was not associated with fistula formation. Antibiotic resistance was found in 6 out 11 patients (54%) with PCF.

Conclusions We identified high rates of antibiotic-resistant Gram-negative pathogens on MSBT. Although not statistically significant, PCF were found more frequently in drug-resistant patients. Bacterial colonization of hypopharyngeal reconstructions should therefore be taken into account for perioperative prophylaxis.

Keywords Bacterial colonization \cdot Montgomery salivary bypass tube \cdot Head and neck cancer \cdot Hypopharyngeal reconstruction \cdot Retrospective

Introduction

Hypopharyngeal reconstruction after extensive oncologic resections of the larynx and hypopharynx depict a vast impact on postoperative morbidity. A variety of local and free flaps have been described to diminish fistula formation, strictures, prolonged hospitalization or delayed initiation of adjuvant therapy. However, in patients with preoperative radiotherapy the fistula rate remains at 10–50% [1–3]. The most frequently used flaps are the radial forearm free flap (RFFF), the anterolateral thigh flap (ALT) and the pectoralis major myocutaneous flap (PMMF) with a low donor-site morbidity [4–6]. Several studies show improved results by

placing salivary bypass tubes beyond the pharyngoesophageal anastomosis to prevent direct contact of saliva causing postoperative fistula formation and delayed wound healing [7, 8].

On the other hand microbial colonization of Provox voice prosthesis has been shown to be associated with reduced device lifetime. The most frequently described yeast species on voice prostheses were *Candida albicans*, *Candida krusei* and *Candida tropicalis*. Bacterial colonization, however, included *Staphylococcus aureus*, *Pseudomonas aeruginosa*, *Escherichia coli*, *Proteus mirabilis*, and *Streptococcus agalactiae* [9].

Bacterial colonization of surgical sites in the pharynx and the larynx has been described to be highly sensitive to antibiotic treatment. An association with healing complications, however, has not been described yet [10]. We therefore examined the clinical significance of bacterial colonization of Montgomery salivary bypass tubes (MSBT) on pharyngocutaneous fistula (PCF) formation in patients after hypopharyngeal reconstruction.

Georg Haymerle georg.haymerle@meduniwien.ac.at

¹ Department of Otorhinolaryngology, Head and Neck Surgery, Medical University of Vienna, Waehringer Guertel 18-20, 1090 Vienna, Austria

² Institute of Head and Neck Diseases, Evangelical Hospital Vienna, Vienna, Austria

Material and methods

Patients

26 consecutive patients treated for primary or recurrent laryngeal or hypopharyngeal squamous cell carcinoma with laryngectomy or pharyngolaryngectomy at the Department of Otorhinolaryngology, Head and Neck Surgery of the Medical University of Vienna, Austria between January 2012 and April 2016 were included in this study. Patients were reconstructed with radial forearm free flap (RFFF), serratus anterior free flap (SAFF) or pectoralis major myocutaneous flap (PMMF) or a combination of two flaps in case of circumferential defects. MSBT were inserted during surgery. Socio-demographic and clinicopathologic data, history of radiotherapy and outcome data were obtained from hospital medical reports. Bacteriology swipes from the MSBT were taken at the time of removal. Additional swipes were taken from fistulas when detected. Bacterial colonization was correlated with postoperative complications including flap failure, fistula and stricture formation, bleeding, delayed wound healing and elongated hospitalization.

The institutions' clinical department for microbiology performed bacteriology analysis and drug-resistance patterns according to standard protocols. This study was approved by the ethics committee of the Medical University of Vienna (Ref. No. 1375/2012).

Surgery

Laryngectomy or pharyngolaryngectomy was performed according to standard operation procedures after panendoscopy and histologic verification. Neck dissections were performed prior to tumor resection and reconstruction. A two-team approach was used in cases of free flap reconstruction. The size of the flap was measured after tumor resection. Harvesting of RFFF, PMMF and SAFF was performed as described previously [11–13]. PMMF was used with a skin island to reconstruct pharyngeal defects with a mean size of 5×6 cm. The mean size of the rectangular shaped RFFF was 8×11 cm (range 7–12 cm).

MSBT were placed intraoperatively from the base of the tongue past the distal anastomosis of the hypopharyngeal reconstruction. The surgeon selected the MSBT size (12–18 mm) by matching it to the internal diameter of the proximal esophagus. The MSBT was thereafter fixated by two nasogastric feeding tubes, which were placed through the MSBT and sutured to the nasal columella to prevent accidental displacement. In case of circumferential defects, flaps were wrapped around it followed by reconstruction using the t-shaped Connell suture as well as a two-layered closure with the pharyngeal constrictor muscle.

Arteries for free flap anastomosis included the superior thyroid artery in 4 cases and the facial artery in 6 cases. Recipient veins included the facial vein in 4 cases, the external jugular vein in 4 cases and the internal jugular vein in 2 cases. All RFFF and PMMF skin island donor sites were closed using skin grafts from the lower extremities. Tube feeding was started on the first postoperative day until barium swallow examination between the 10th and 12th postoperative days excluded pharyngocutaneous fistulas (PCF) and the MSBT could be removed.

Demographic and pathologic data were expressed as mean values with standard deviation and summarized using descriptive statistics. Recurrence and survival rates were calculated from the date of first diagnosis to the event of interest.

Results

Demographics

Our study cohort of 26 consecutive patients comprised 3 female and 23 male patients with a mean age of 64 years (range 50-78 years). 16 patients were treated for laryngeal carcinoma whereas 8 patients for hypopharyngeal carcinoma and 2 patients for recurrent disease of the neopharynx. T-stage included 2 patients with stage II, 7 with stage III and 16 with stage IV disease, respectively. Pathology included primary squamous cell carcinomas (SCC) in 5 patients (19%), recurrent SCC in 16 patients (54%). Recurrent SCC was found in the larynx in 14 patients and in the hypopharynx in 2 patients (Table 1). Two patients were treated for recurrent SCC in the neopharynx after prior laryngectomy, respectively. 15 patients with recurrent SCC had undergone prior radiotherapy whereas 3 patients had undergone transoral laser resection of the primary tumor. Patients with primary SCC were treated with postoperative radiotherapy. 12 patients (46%) were smokers and 9 patients (35%) were reported with regular alcohol consumption.

Hypopharyngeal reconstruction

Free flap selection was decided after carcinoma resection according to the size of the defect and the availability of soft tissue. The RFFF was used in combination with the PMMF for recurrent disease of the neopharynx after prior laryngectomy or patients with hypopharyngeal SCC (4 patients). The PMMF alone was used in 11 patients. In 6 patients with recurrent SCC (4 laryngeal, 2 hypopharyngeal) the SAFF were used. In 6 cases no flap was used when primary closure was feasible (Table 1). MSBT was used in 19 patients Table 1Summary of patientdemographics, history,staging, hospitalization andreconstructive procedurein 26 head and neck cancerpatients after partial or totalpharyngectomy

	With MSBT $(n=19)$	Without MSBT $(n=7)$	Total $(n=26)$ 64 (50–78)		
Mean age (range)	64 (50–78)	61 (53–70)			
Localisation					
Larynx	12 (63)	4 (57)	16 (61)		
Hypopharynx	5 (26)	3 (43)	8 (31)		
Neopharynx	2 (11)	0	2 (8)		
T-stage					
T2	3 (16)	0	3 (11)		
Т3	4 (21)	3 (43)	7 (27)		
T4	12 (63)	4 (57)	16 (62)		
Prior radiotherapy	14 (74)	5 (71)	19 (73)		
Mean hospital stay (days, range)	40 (11–116)	27 (7–52)	36 (7–116)		
Reconstruction					
PMMF	7 (37)	4 (57)	11 (43)		
RFFF+PMMF	4 (21)	0	4 (15)		
SAFF	4 (21)	1 (14)	5 (19)		
No flap	4 (21)	2 (29)	6 (23)		

Number of patients (%) except stated otherwise

MSBT Montgomery salivary bypass tube, PMMF pectoral major myocutaneous flap, RFFF radial forearm free flap, SAFF serratus anterior free flap

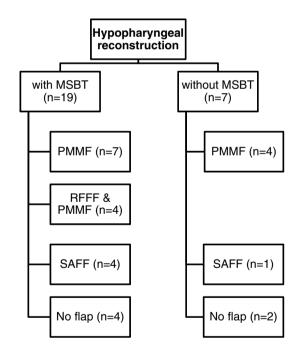

Fig. 1 Flowchart diagram showing hypopharyngeal reconstruction with or without the Montgomery salivary bypass tube (MSBT) and regional or free flaps

(Fig. 1). 14 of these patients had undergone prior radiotherapy. Ampicillin with sulbactam was used as standard peri- and postoperative prophylaxis. Three patients received clindamycin due to intolerance of penicillin.

Bacterial colonization

The MSBT was placed during the operation with the proximal flange at the base of the tongue and the distal portion past the inferior anastomosis. It was fixed to nasogastric rubber tubes and sutured to the anterior nasal septum. The mean time until removal was 17 days with a range of 5–30 days because of delayed wound healing or PCF formation.

All patients received peri- and postoperative antibiotic prophylaxis (22 patients ampicillin and sulbactam, 3 patients clindamycin, 1 patient tygacil). Bacterial swipes were taken at the time of removal. Bacterial colonization of MSBT consisted of Klebsiella pneumoniae, Klebsiella oxytoca, Pseudomonas aeruginosa, Escherichia coli and Viridans streptococcus. Pathogens found in PCF included Staphylococcus aureus, Enterobacter aerogenes, Actinomyces turicensis and Serratia marcescens. Drug resistance patterns showed that in 9 patients Gram-negative bacteria were not sensitive to ampicillin. One patient treated with clindamycin showed resistant Viridans streptococci. No correlation between type of bacterial colonization and fistula formation or delayed wound healing was found. However, in 6 out of 11 patients (54%) with PCF antibioticresistant bacteria were found compared to 2 drug-sensitive patients. In 3 patients, drug-resistance patterns were not available (Table 2).

Table 2Formation of pharyngocutaneous fistulas (PCF) accordingto type of bacterial colonization of 19Montgomery salivary bypasstubes (MSBT) and 6 patients without MSBT after hypopharyngealreconstruction

Bacteriology	PCF	No PCF
Klebsiella pneumoniae	3	0
Klebsiella oxytoca	0	2
Pseudomonas aeruginosa	1	1
Escherichia coli	0	1
Staphylococcus aureus	1	0
Enterobacter aerogenes	1	1
Actinomyces turicensis	1	0
Serratia marcescens	1	0
Viridans streptococcus	0	1
Antiobiotic resistance	6	2
N/A	3	9
Total	11	15

PCF pharyngocutaneous fistula, N/A not available

Outcome

There were no perioperative deaths. The mean duration of hospitalization in the entire study population was 29 days (range 7–116 days). Complications occurred in 58% of patients (n=15). These included flap failure (n=2), PCF (n=11), stricture (n=2), bleeding or hematoma (n=7) and delayed wound healing (n=6) (Table 3). Two SAFF had to be replaced with PMMF due to flap failure. In one patient flap necrosis occurred 10 days after surgery and was caused by major postoperative delirium. In the second patient, arterial thrombosis distal to the anastomosis was observed intraoperatively and could not been redeemed by microvascular revision. Hence the flap was

replaced during the same operation by a PMMF. Patients with postoperative complications stayed 45 days (range 7–116 days) compared to 24 days (range 11–44 days) in patients without complications. Patients with a MSBT stayed 40 days (range 7–52 days) compared to 27 days (range 11–116 days) in patients without MSBT.

In 11 patients (42%) postoperative PCF were found at an average of 23 days (range 7–40 days) after surgery. In particular, PCF occurred in 2 out of 5 (40%) with primary and 9 out of 19 (47%) salvage laryngopharyngectomies. Eight of these patients had elevated CRP levels at the time of fistula detection or surgical revision. Four patients had been reconstructed with a PMMF, one patient with RFFF and PMMF and 2 patients with SAFF. In 4 patients with fistula formation no flap had been used (Table 3). Fistula revision was performed by refreshment of the tissue, suture of the leakage and application of fibrin sealant. In 5 patients an additional PMMF was used for fistula closure. One of these patients developed an oesophagotreacheal fistula and was treated with a permanent G-tube.

Seven patients had to be revised due to postoperative hematomas of the flap donor site or bleeding of the primary site. Proximal tube migration was reported in one patient but was easily repositioned in local anesthesia. Eleven patients (42%) were able to resume oral alimentation, 9 patients (35%) needed a G-tube. The mean followup of all patients included in this study was 15 months. At the end of the follow-up period, 15 patients were alive without evidence of disease, 6 patients were alive with evidence of disease and 5 patients died (3 died due to disease, 2 died of other cause). One of these patients died 3 weeks after operation due to heart failure in the hospitalization room.

Table 3 Incidence of
postoperative complications
(n = 29) according to clinical
parameters

_	Flap failure	Fistula	Stricture	Bleeding hematoma	Wound healing
Primary SCC $(n=5)$	1 (20)	2 (40)	0	0	3 (60)
Recurrent SCC $(n=21)$	2 (10)	9 (43)	2 (9)	7 (33)	3 (14)
Prior RT $(n=19)$	2 (11)	9 (47)	2 (11)	5 (26)	3 (16)
Flap type					
PMMF $(n=11)$	1 (9)	4 (36)	0	2 (18)	3 (27)
RFFF+PMMF $(n=4)$	0	1 (25)	1 (25)	2 (50)	1 (25)
SAFF $(n=6)$	1 (17)	2 (33)	1 (17)	2 (33)	1 (17)
No flap $(n=5)$	0	4 (66)	0	1 (17)	1 (17)
With MSBT $(n = 19)$	2 (11)	8 (42)	2 (11)	6 (32)	4 (21)
Without MSBT $(n=7)$	0	3 (43)	0	1 (14)	2 (29)
Total $(n=29)$	2 (9)	11 (42)	2 (7)	7 (27)	6 (23)

Number of complications (%) except stated otherwise

SCC squamous cell carcinoma, RT radiotherapy, PMMF pectoral major myocutaneous flap, RFFF radial forearm free flap, SAFF serratus anterior free flap, MSBT Montgomery salivary bypass tube

Discussion

Postoperative complications such as delayed wound healing and fistula formation after laryngectomy and pharyngectomy are common and depict a great socioeconomic challenge. The insertion of MSBT in local or general anesthesia has been described a useful tool to treat pharyngocutaneous fistulas after laryngectomy [7, 14]. Even though the prophylactic use of MSBT with fasciocutaneous flaps has been recommended to prevent severe complications, the rate of fistulas remains high in pretreated head and neck cancer patients [15]. A study on 103 patients with hypopharyngeal defects showed that intraoperative placement of salivary bypass tubes reduces the fistula formation from 22 to 7%. However, in patients with secondary reconstruction the fistula rate was still given at 35% [16]. It seems that placing salivary bypass tubes beyond the pharyngoesophageal anastomosis and thereby restricting the amount of direct contact of saliva with the mucosa does not prevent fistula formation in all patients. Poor oral hygiene, cigarette smoking and poor nutritional status account for microbial colonization [17]. There might be other factors leading to mechanical decay of the tube itself or the pressure of the tubes weakening the mucosa of the neopharynx. We therefore aimed to identify the type of bacterial colonization on MSBT in patients undergoing laryngectomy with partial or total pharyngectomy for laryngeal or hypopharyngeal SCC and to analyze the influence on the rate of postoperative complications.

In 15 out of 26 consecutive patients 29 postoperative complications occurred, which represents an overall rate of 58%. This is line with a previous publication by Lopez and co-workers who reported a complication rate of 53% in 55 patients reconstructed with RFFF or ALT and MSBT [8]. In particular we found 22 complications in 10 patients with MSBT compared to 6 complications in 5 patients without MSBT. Surprisingly, the use of MSBT did not prevent fistula formation in our study population. Flap failure, PCF, stricture, bleeding or hematoma and delayed wound healing were found in both groups. The development of complications, however, led to prolonged hospitalization. The mean duration of hospitalization in patients with complications was 45 days compared to 24 days without complications. Interestingly, also patients with MSBT stayed 40 days compared to only 27 days without MSBT.

A study by Fusconi and colleagues investigated the in vivo biofilm formation on Montgomery tracheal Safe-T-Tubes in regards to patient discomfort and clinical failure [18]. They concluded that mechanical decay might partly be explained by the release of inflammatory enzymes.

Bacterial colonization of the MSBT in our study included *Klebsiella pneumoniae*, *Klebsiella oxytoca*, Pseudomonas aeruginosa, Escherichia coli, Staphylococcus aureus, Enterobacter aerogenes and resident oropharyngeal flora. This is in accordance to a study by Yang and co-workers who correlated contamination of surgical wounds with postoperative infections. They found Pseudomonas aeruginosa and Enterococcus faecalis to play a greater role than typical oral commensals. They describe a rapid increase in resistance to clindamycin [19]. A change of oral colonization towards Gram-negative species during hospitalization is known [20]. In our study, type of bacteria did not correlate with postoperative complications such as PCF and stricture formation. Interestingly, however, we observed a high proportion of Gram-negative bacteria including Pseudomonas aeruginosa on MSBT and postoperative fistulas. In particular, we found high rates of ampicillin-resistant Gram-negative pathogens.

According to elevated CRP levels in our patients, at the time when the swipes were taken, we assume an infectious cause for PCF formation. We therefore suggest early bacterial swipes a standard routine in patients after hypopharyngeal reconstruction. Hence the standard antibiotic prophylaxis could be changed from ampicillin to piperacillin.

We acknowledge the heterogeneity of our study population. In these difficult-to-treat patients we observed an overall postoperative complication rate of 58%. There was no correlation between bacterial colonization of MSBT. However, we observed high rates of Gram-negative pathogens and drug resistance to the standard antibiotic therapy at our institution. Biofilm research has been shown to be more complex than identifying individual species due to microbial interaction [21].

Montgomery salivary bypass tubes in combination with free flaps have been described as successful in the reconstruction of the hypopharynx. This is the first study to examine the clinical relevance of bacterial colonization of MSBT in head and neck cancer patients. We observed high rates of Gram-negative bacteria with drug resistance to standard antibiotic prophylaxis. Although in a limited number of patients we observed more PCF in drug-resistant patients. Increasing rates of resistance should be taken into account for future antibiotic prophylaxis and indicate the need for an effective alternative. We therefore need more clinical studies to improve the perioperative antibiotic treatment in high-risk patients.

Acknowledgements Open access funding provided by Medical University of Vienna.

Compliance with ethical standards

Conflict of interest Stefan Grasl, Stefan Janik, Matthaeus Ch. Grasl, Bernhard Parschalk, Boban M. Erovic and Georg Haymerle declare that they have no competing interests and no financial disclosures.

Open Access This article is licensed under a Creative Commons Attribution 4.0 International License, which permits use, sharing, adaptation, distribution and reproduction in any medium or format, as long as you give appropriate credit to the original author(s) and the source, provide a link to the Creative Commons licence, and indicate if changes were made. The images or other third party material in this article are included in the article's Creative Commons licence, unless indicated otherwise in a credit line to the material. If material is not included in the article's Creative Commons licence and your intended use is not permitted by statutory regulation or exceeds the permitted use, you will need to obtain permission directly from the copyright holder. To view a copy of this licence, visit http://creativecommons.org/licenses/by/4.0/.

References

- Parzefall T, Wolf A, Czeiger S, Frei K, Formanek M, Erovic BM (2016) Effect of postoperative use of diclofenac on pharyngocutaneous fistula development after primary total laryngopharyngectomy: results of a single-center retrospective study. Head Neck 38(Suppl 1):E1515–E1520
- Clark JR, Gilbert R, Irish J, Brown D, Neligan P, Gullane PJ (2006) Morbidity after flap reconstruction of hypopharyngeal defects. Laryngoscope 116:173–181
- Anthony JP, Singer MI, Deschler DG, Dougherty ET, Reed CG, Kaplan MJ (1994) Long-term functional results after pharyngoesophageal reconstruction with the radial forearm free flap. Am J Surg 168:441–445
- Sagar B, Marres HA, Hartman EH (2010) Hypopharyngeal reconstruction with an anterolateral thigh flap after laryngopharyngeal resection: results of a retrospective study on 20 patients. J Plast Reconstr Aesthet Surg 63:970–975
- Wei FC, Jain V, Celik N, Chen HC, Chuang DC, Lin CH (2002) Have we found the ideal soft-tissure flap? An experience with 672 anterolateral thigh flaps. Plast Reconstr Surg 109:2219–2226
- Yu P, Robb GL (2005) Pharyngoesophageal reconstruction with the anterolateral thigh flap: a clinical and functional outcomes study. Plast Reconstr Surg 116:1718–1724
- Sevilla García MA, Suárez Fente V, Rodrigo Tapia JP, Llorente Pendás JL (2006) Montgomery salivary bypass tube: a simple solution for pharyngocutaneous fistulas. Acta Otorrinolaringol Esp 57:467–470
- Lopez F, Obeso S, Camporro D, Fueyo A, Suárez C, Llorente JL (2013) Outcomes following pharyngolaryngectomy with fasciocutaneous free flap reconstruction and salivary bypass tube. Laryngoscope 123:591–596
- Tićac B, Tićac R, Rukavina T et al (2010) Microbial colonization of tracheoesophageal voice prostheses (Provox2) following total laryngectomy. Eur Arch Otorhinolaryngol 267:1579–1586

- Rózalska M, Weber-Dabrowska B, Józefowicz-Korczyńska M (2001) Colonization of post-operative wounds by endogenous gram-negative rods in patients after laryngectomy. Med Dosw Mikrobiol 53:197–206
- Scharpf J, Esclamado RM (2003) Reconstruction with radial forearm flaps after ablative surgery for hypopharyngeal cancer. Head Neck 25:261–266
- Fabian RL (1988) Pectoralis major myocutaneous flap reconstruction of the laryngopharynx and cervical esophagus. Laryngoscope 98:1227–1231
- Ugurlu K, Karsidag T, Akcal A, Karsidag S, Yazar M, Seven H (2011) Bare serratus anterior free flap in the reconstruction of the partial pharyngoesophageal defect. J Craniofac Surg 22:1010–1012
- Rodrigo Tapia JP, Llorente Pendás JL, Suárez Nieto C (2004) Insertion of Montgomery salivary bypass tube under local anesthesia in patients with pharyngocutaneous fistula following total laryngectomy. Acta Otorrhinolaringol Esp 55:244–246
- León X, Quer M, Burgués J (1999) Montgomery salivary bypass tube in the reconstruction of the hypopharynx cost-benefit study. Ann Otol Rhinol Laryngol 108:864–868
- Punthakee X, Zaghi S, Nabili V, Knott PD, Blackwell KE (2013) Effects of salivary bypass tubes on fistula and stricture formation. Jama Facial Plast Surg 15:219–225
- Johnson JT, Yu VL (1991) Role of anaerobic bacteria in postoperative wound infections following oncologic surgery of the head and neck. Ann Otol Rhinol Laryngol 154:46–48
- Fusconi M, Lo Vasco VR, Delfini A et al (2013) Is Montgomery tracheal Safe-T-Tube clinical failure induced by biofilm? Otolaryngol Head Neck Surg 149:269–276
- Yang CH, Chew KY, Solomkin JS, Lin PY, Chiang YC, Kueo YR (2013) Surgical site infections among high-risk patients in cleancontaminated head and neck reconstructive surgery: concordance with preoperative oral flora. Ann Plast Surg 71:55–60
- Johnson WG, Pierce AK, Sanford JP (1969) Changing pharyngeal bacterial flora of hospitalized patients. Emergence of gramnegative bacilli. N Engl J Med 281:1137–1140
- Mangram AJ, Horan TC, Pearson ML et al (1999) Guideline for prevention of surgical site infection, 1999. Hospital infection control practices advisory committee. Infect Control Hosp Epidemiol 20:250–278

Publisher's Note Springer Nature remains neutral with regard to jurisdictional claims in published maps and institutional affiliations.