

## Spiral CT virtual bronchoscopy with multiplanar reformatting in the evaluation of post-intubation tracheal stenosis: comparison between endoscopic, radiological and surgical findings

Mohamed Shehata Taha · Badr Eldin Mostafa ·  
Marwa Fahmy · Maha Khaled A. Ghaffar ·  
Enas Abdel Ghany

Published online: 27 January 2009  
© Springer-Verlag 2009

**Erratum: Eur Arch Otorhinolaryngol**  
DOI 10.1007/s00405-008-0854-y

Owing to an unfortunate oversight, the wrong figures were published in this article. The correct figures are shown here together with their legends.

**Fig. 1** **a** Sagittal reconstruction showing a suprastomal stenosis.  
**b** Virtual endoscopic view showing the lesion



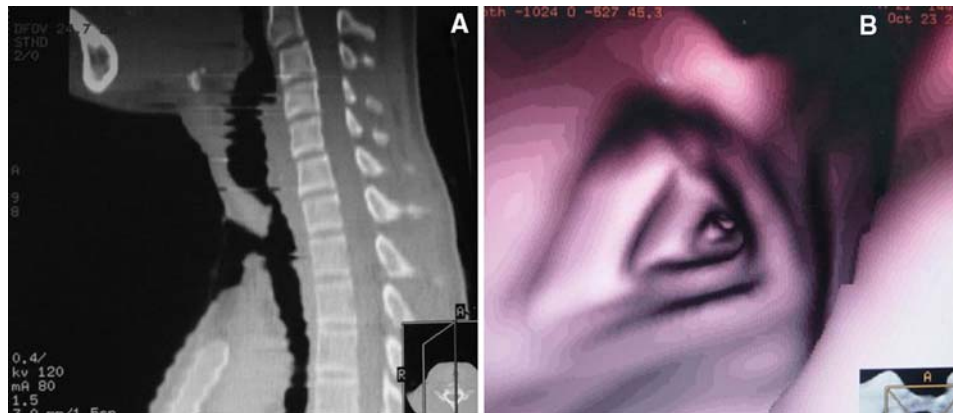

The online version of the original article can be found under  
doi:10.1007/s00405-008-0854-y.

M. S. Taha · B. E. Mostafa (✉)  
The Department of Otorhinolaryngology,  
Ain-Shams University, 48 Ibn el Nafeess Street,  
Nasr City, Cairo 11371, Egypt  
e-mail: bmostafa@entainshams.com; bmostafa@yahoo.com

M. Fahmy · M. K. A. Ghaffar · E. A. Ghany  
The Department of Radiology, Ain-Shams University,  
48 Ibn el Nafeess Street, Nasr City, Cairo 11371, Egypt



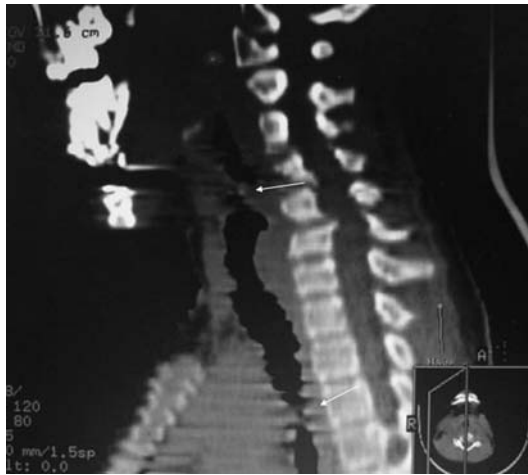

**Fig. 2** Sagittal reconstruction showing two levels of stenosis