GENERAL GYNECOLOGY



Distinctive pattern of left-right asymmetry of ovarian benign teratomas in Chinese population: a 12-year-long cross-sectional study

Xiaoqing He^{1,2,3} · Xiaoya Zhao^{1,2,3} · Xiaofeng Wang^{1,2,3} · Guiling Liang^{1,2,3} · Hang Qi^{1,2,3} · Chenfeng Zhu^{1,2,3} · Zhen Huang^{1,2,3} · Jian Zhang^{1,2,3}

Received: 1 May 2020 / Accepted: 28 October 2020 / Published online: 11 January 2021 © The Author(s) 2021

Abstract

Purpose Given the lack of research on the left–right asymmetry of ovarian teratoma among Chinese patients, this study aimed to determine the lateral distribution and related clinical characteristics of Chinese ovarian teratoma patients treated at a single center.

Methods We conducted a cross-sectional study of surgical patients pathologically diagnosed with ovarian teratomas in the gynecology inpatient department of the International Peace Maternity and Child Health Hospital in Shanghai between July 2006 and July 2018.

Results Of the 4417 patients with ovarian teratoma, 3835 were finally analyzed. There were 2030 (53.24%) cases of rightsided benign ovarian teratoma versus 1783 (46.76%) cases of left-sided benign teratoma (P < 0.001). The recurrence rate of benign ovarian teratoma was 4.2%; recurrence occurred more often on the left side (left vs. right=55 vs. 45%, P=0.033). Compared with the right-sided ovarian teratoma patients, left-sided ones had significantly high recurrence risk (OR 1.430; 95% CI 1.03–1.99). The rate of ovarian torsion in patients with ovarian mature cystic teratomas (MCTs) during intrauterine pregnancy was 3.17 versus 1.72% in non-pregnant MCT patients (P=0.049). For those MCT patients with intrauterine pregnancy, ovarian torsion occurs more often on the right side (left vs. right=16.67 vs. 83.33%, P=0.028).

Conclusion This study confirms a distinctive right-side dominance of benign ovarian teratomas. Compared with the right side, recurrent ovarian teratomas occur more often on the left side, requiring close follow-up. Intrauterine pregnancy may increase the risk of ovarian torsion, particularly on the right side, in MCT patients.

Keywords Ovarian teratoma · Left-right asymmetry · Ovarian torsion · Recurrence

Background

Ovarian teratomas (OTs) are the most common neoplasms of the ovary, constituting 10-20% of all ovarian tumors in adults and almost half of all ovarian tumors in children, and these tumors originated from three layers, namely ectoderm, mesoderm, and endoderm [1, 2]. Generally, OTs could be classified as mature cystic teratomas (MCTs), monodermal

☐ Jian Zhang zhangjian_ipmch@sjtu.edu.cn teratomas, ovarian immature teratomas (OITs), etc. [3, 4]. MCTs are the most common subtypes found in the ovary, which account for approximately 95% of all germ cell tumors [5, 6].

Most OTs are asymptomatic and usually discovered during pelvic examination, and complications include ovarian torsion, malignant degeneration, tumor rupture, ovarian vein thrombophlebitis, etc., resulting in sepsis and thrombosis of the inferior vena cava and renal veins [7–9]. Inferior vena cava thrombosis can cause serious complications such as pulmonary embolism that can be life-threatening [9, 10]. Another rare but serious complication of OTs is anti-N-methyl-D-aspartate receptor (NMDAR) encephalitis, which results in a characteristic syndrome presenting with prominent psychiatric symptoms or, less frequently, memory deficits, followed by a rapid decline of the level

¹ Department of Obstetrics and Gynecology, School of Medicine, International Peace Maternity and Child Health Hospital, Shanghai Jiaotong University, Shanghai, China

² Shanghai Key Laboratory Embryo Original Diseases, Shanghai, China

³ Shanghai Municipal Key Clinical Specialty, Shanghai, China

of consciousness, central hypoventilation, seizures, involuntary movements, and dysautonomia [11].

Ismail et al. indicated that 80-90% of ovarian thrombosis occurs on the right ovary, which accounts for 25% of pulmonary embolism and 5% of deaths in complicated cases, and the right-side dominance of ovarian MCTs may improve such risk [9]. However, the lateral distribution of OTs remains controversial to date. Previous studies suggested that right-side MCTs account for 43.5-72.2% [9,12–16] with a bilateral incidence of 8–15%. Paolo Vercellini found no significant difference in the left-right distribution of MCTs. Mumtaz Khan et al. [13] found the leftside predominance in the MCTs (left vs. right = 64.3 vs. 35.7%). Few studies have focused on the left-right distributions of OITs and monodermal teratomas. Understanding the left-right asymmetry of OTs could help us develop a follow-up plan for patients and prevent OT recurrence and ovarian torsion caused by OTs. However, results of all aforementioned studies were based on a relatively small sample size and different populations, focused only on MCTs, and barely have information of the lateral distribution of OTs in China. Given the lack of research on the right-left asymmetry of OT among Chinese patients, this hospital-based cross-sectional study aimed to determine the lateral distribution and related clinical characteristics of Chinese OT patients in a single center.

Materials and methods

Study design and participants

This hospital-based cross-sectional study was conducted in the gynecology inpatient department of the International Peace Maternity and Child Health Hospital in Shanghai, which is a maternity hospital with more than 10,000 gynecological operations per year. Women pathologically diagnosed with teratomas [38] between July 2006 and July 2018 were included, and their previous OTs during this period were counted as gynecological and surgical history. To avoid the effect of racial difference, non-Chinese patients were left out. Patients diagnosed with non-OTs or OT patients with non-ovarian malignant tumors were excluded. Patients with only one ovary or diagnosed with bilateral OTs were ruled out. OT patients with malignant ovarian epithelial tumors or other malignant ovarian germ cell tumors were also excluded.

This study was approved by the institutional review board of the International Peace Maternity and Child Health Hospital in Shanghai, China (GKLW-2018-41), in accordance with the ethical standards of the Declaration of Helsinki. In addition, participant's information was kept confidential.

Data collection

We obtained all patients' data retrospectively from the EMR system of the hospital. Data included demographic characteristics (such as age and nationality), gynecological and surgical history (such as number of previous oophorectomy, side of last ovarian cyst, treatment of last ovarian cyst), clinical features (such as main symptoms and complications), surgery record, and pathological result.

In our study, OTs could be classified as benign OTs and malignant teratomas. Benign OTs are usually categorized by the number of germ layers involved: MCTs (derived from at least two of the three germ cell layers) and monodermal OTs (derived from predominantly or solely of one tissue type, including struma ovarii, carcinoid tumors and neural tumors) [3]. Malignant OTs could be categorized by the same way into OITs (originated from more than one germ layer) and malignant monodermal OTs (originated from one germ layer).

Statistical analysis

Pearson's χ^2 test was used to explore the association between clinical characteristics and lateralities of OTs. One-way analysis of variance was performed to compare the average age and tumor diameter among different categories, age groups, and lateralities of OTs. Linear regression calculated the *P* value for trend. The binominal test was used to investigate the left–right asymmetry of OTs in different categories and age groups, proposing the null hypothesis that the probability of OTs in left/right ovary is 50%, against the alternative hypothesis that the probability of OTs in left/ right ovary is not 50%. OR and 95% CI were obtained for variables in the multivariate logistic regression model. All statistical analyses were performed using R 3.6.1 and IBM SPSS statistics 25. All *P* values less than 0.05 were considered statistically significant.

Results

Overall lateral distribution pattern of OT

As shown in the flowchart (Fig. 1), we identified 4417 hospitalized surgical patients diagnosed with OTs between July 2006 and July 2018, of which 582 patients were excluded; finally, a total of 3835 patients with unilateral OTs were analyzed. There was a right-side dominance of benign ovarian OT distribution (right vs. left=2030 (53.24%) vs. 1783 (46.76%), P < 0.001). Among benign OTs, MCTs showed distribution asymmetries on both sides (P < 0.001);

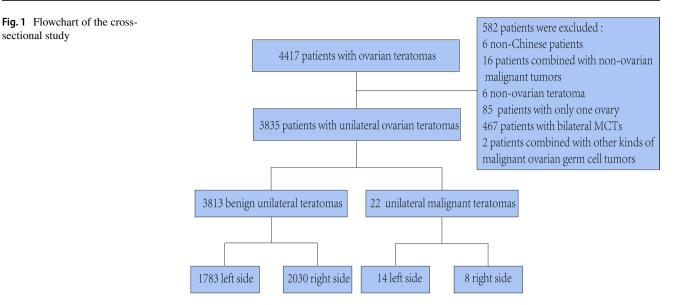

MCTs = mature cystic teratomas

meanwhile, left-right distribution of monodermal teratomas was comparable. There was more malignant OTs on the left side than on the right side, but no statistically significant difference was found (left vs. right = 14 (63.64%) vs. 8 (36.36%), P = 0.286), neither in OITs nor in malignant monodermal teratomas (Table 1).

Lateral distribution pattern by clinical characteristics

Main symptoms

Table 1Classification ofunilateral ovarian teratoma

As shown in Table 2, approximately 84% of benign OTs are asymptomatic, of which MCTs occur in 84.11% and monodermal teratomas in 77.94% of the patients. The main symptoms (abdominal mass, abdominal discomfort, acute

abdominal pain, and compression symptom) in MCTs and monodermal teratomas were similar on both sides (MCTs, P = 0.289; monodermal teratomas, P = 0.823), and three patients with left-sided MCTs developed neurological symptoms. The main symptoms of malignant OTs were abdominal discomfort and abdominal mass, without significant difference on the two sides (P = 0.673).

Age at diagnosis

Patients' age at diagnosis ranged from 8 to 82 years. In Table 2, the average age (mean \pm standard deviation (SD), years) of patients with benign OTs (34.05 \pm 10.49 years) was similar to that of patients with malignant OTs (30.32 \pm 13.41 years) (P=0.097). Among benign OT patients, on average, MCT patients (33.90 \pm 10.40 years)

	Total	Left		Right		P value ^a
		n	(%)	n	(%)	
Benign ovarian teratoma	3813	1783	(46.76)	2030	(53.24)	< 0.001
MCT	3745	1752	(46.78)	1993	(53.22)	< 0.001
Monodermal teratoma ^b	68	31	(45.59)	37	(54.41)	0.545
Malignant ovarian teratoma	22	14	(63.64)	8	(36.36)	0.286
OIT	19	11	(57.89)	8	(42.11)	0.648
Malignant monodermal teratoma ^c	3	3	(100.00)	0	(0.00)	0.250
Total	3835	1797	(46.86)	2038	(53.14)	< 0.001

MCT ovarian mature teratoma, OIT ovarian immature teratoma

^aBinomial test

^bOf the 68 cases of benign monodermal teratoma, 66 cases had struma ovarii and 2 cases had epidermoid cysts

^cThree cases of malignant monodermal teratomas were malignant struma ovarii

Archives of Gynecology and Obstetrics (2021) 303:729-737

	Total	Left side		Right side		P value
	n	n	(%)	n	(%)	
Main symptom of unilateral ovarian teratomas						
Benign ovarian teratomas						
MCT						
Asymptomatic	3150	1485	(47.14)	1665	(52.86)	0.289 ^a
Abdominal mass	56	23	(41.07)	33	(58.93)	
Abdominal distension/chronic abdominal pain	390	171	(43.85)	219	(56.15)	
Acute abdominal pain	73	33	(45.21)	40	(54.79)	
Constipation/frequent micturition	73	37	(50.68)	36	(49.32)	
Mental and nervous symptoms	3	3	(100.00)	0	(0.00)	
Monodermal teratomas						0.823 ^a
Asymptomatic	53	25	(47.17)	28	(52.83)	
Abdominal mass	3	2	(66.67)	1	(33.33)	
Abdominal distension/chronic abdominal pain	5	2	(40.00)	3	(60.00)	
Acute abdominal pain	3	1	(33.33)	2	(66.67)	
Constipation / frequent micturition	4	1	(25.00)	3	(75.00)	
Malignant ovarian teratomas						
OIT						
Asymptomatic	4	3	(75.00)	1	(25.00)	0.673 ^a
Abdominal mass	5	3	(60.00)	2	(40.00)	
Abdominal distension/chronic abdominal pain	2	1	(50.00)	1	(50.00)	
Acute abdominal pain	1	1	(100.00)	0	(0.00)	
Constipation/frequent micturition	5	2	(40.00)	3	(60.00)	
Repeated fever of unknown origin	1	0	(0.00)	1	(100.00)	
Abdominal uterine bleeding	1	1	(100.00)	0	(0.00)	
Malignant monodermal teratomas						
Asymptomatic	3	3	(100.00)	0	(0.00)	NA
Age of patients with unilateral ovarian teratomas (m	ean \pm SD, year)					
Benign ovarian teratomas	34.05 ± 10.49	34.17 ± 10.50		33.94 ± 10.49		0.495 ^b
MCT	33.90 ± 10.40	34.06 ± 10.46		33.77 ± 10.36		0.395 ^b
Monodermal teratomas	41.97 ± 12.31	40.58 ± 11.22		43.14 ± 13.20		0.398 ^b
Malignant ovarian teratomas	30.32 ± 13.41	32.36 ± 15.52		26.75 ± 8.33		0.358 ^b
OIT	26.26 ± 8.85	25.91 ± 9.60		26.75 ± 8.33		0.845 ^b
Malignant monodermal teratomas	56.00 ± 6.25	56.00 ± 6.25		0		NA
Diameter of unilateral teratomas (mean \pm SD, cm)						
Benign ovarian teratomas	5.88 ± 2.62	5.91 ± 2.55		5.85 ± 2.68		0.499 ^b
MCT	5.86 ± 2.60	5.89 ± 2.53		5.82 ± 2.65		0.447 ^b
Monodermal teratomas	7.03 ± 3.40	6.84 ± 3.26		7.20 ± 3.56		0.670 ^b
Malignant ovarian teratomas	15.82 ± 8.44	15.64 ± 9.30		16.17 ± 7.39		0.906 ^b
OIT	17.93 ± 7.71	19.35 ± 8.17		16.17 ± 7.39		0.481 ^b
Malignant monodermal teratomas	6.00 ± 2.65	6.00 ± 2.65		0		NA
Recurrence of benign teratomas, n/N (%) ^c	160/3813 (4.20)	88/1783 (4.94)	(55.00)	72/2030 (3.55)	(45.00)	0.033 ^a
МСТ	150/3745 (4.01)	83/1752 (4.74)	(55.33)	67/1993 (3.36)	(44.67)	0.037 ^a
Monodermal teratomas	10/68 (14.71)	5/31 (16.13)	(50.00)	5/37 (13.51)	(50.00)	0.762 ^a

Table 2 Clinical characteristics in unilateral ovarian teratoma

MCT mature cystic teratomas, OIT ovarian immature teratomas, malignant teratoma 19 cases OIT + 3 cases malignant struma ovarii

^aPearson's χ^2 test

^bOne-way analysis of variance (ANOVA)

^cRecurrence is defined as one or more occurrence of previous ovarian teratomas

were younger than those of monodermal teratoma patients $(41.97 \pm 12.31 \text{ years})$ (P < 0.001). Among malignant OT patients, OIT patients (26.26 ± 8.85 years) were apparently younger than malignant monodermal OT patients (56.00 ± 6.25 years) (P < 0.001). However, the average patient age on diagnosis of both benign and malignant OTs, as well as MCTs, monodermal OTs, OITs, and malignant monodermal OTs, on the two sides were similar (Table 2). Figure 2 indicates no remarkable difference in the left–right distribution of age in neither MCT nor monodermal teratoma patients. Given the small sample size of malignant OT patients, we failed to further explore the lateral distribution pattern by subgroups of age.

Maximum diameter of OTs

The average diameter (mean \pm SD, cm) of benign OTs (5.88 \pm 2.62 cm) was apparently smaller than that of malignant OTs (15.82 \pm 8.44 cm) (P < 0.001). Among benign OTs, the average diameter of MCTs (5.86 \pm 2.60 cm) was smaller than that of monodermal teratomas (7.03 ± 3.40 cm) (P < 0.001). Among malignant OTs, the average diameter of OITs (17.93 \pm 7.71 cm) was more significant than that of malignant monodermal teratomas (6.00 ± 2.65) (P = 0.021). Furthermore, the diameter showed a significant downtrend along with age in both benign and malignant teratomas (Fig. 3a, b). Among benign teratomas, compared with MCTs, monodermal teratomas did not show a significant downtrend in diameter (Fig. 3c, d). Nonetheless, the average diameter of teratomas was similar in the two sides of the aforementioned categories (Table 2).

Association of lateral distribution pattern and clinical outcomes

Recurrence of benign OTs

Table 2 shows that the recurrence rate of benign OTs was 4.2%, recurrence occurs more often on the left side (left vs. right = 55 vs. 45%, P = 0.033). Among benign OTs, monodermal teratomas recur more often than MCTs (14.71 vs. 4.01%, P < 0.001, Pearson's χ^2 test). For MCTs, recurrence occurs more often on the left side (left vs. right = 55.33 vs. 44.67%, P = 0.037), and the multivariate logistic regression analysis also indicated that the left side was significantly related to recurrence (odds ratio (OR) 1.430; 95% confidence interval (CI) 1.029–1.986).

Complications

Anti-NMDAR encephalitis

Three MCT patients developed neurological symptoms and were finally diagnosed with anti-NMDAR encephalitis, which all developed on the left side. They were treated with ventilatory and immunotherapy, and oophorocystectomies were performed as soon as their vital signs were stable.

Ovarian torsion

The total ovarian torsion rate was 1.93% (benign vs. malignant = 1.89 vs. 9.09%, P = 0.066, Fisher's exact test), without left–right asymmetry (Table 3). The rate of ovarian torsion in MCT patients with intrauterine pregnancy (none of the monodermal or malignant teratoma) was 3.17%, which was higher than the 1.72% of non-pregnant MCT patients (P = 0.049). Moreover, compared with the absence of left–right asymmetry of ovarian torsion among non-pregnant MCT patients, among the 379 MCT patients with intrauterine pregnancy, ovarian torsion was more likely to occur on

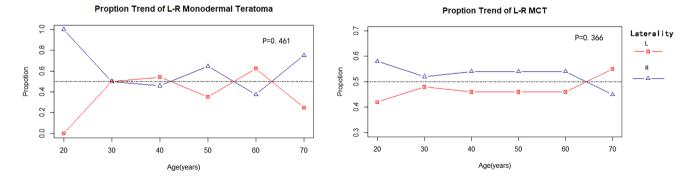

Fig. 2 Line chart displaying the left-right (L-R) distribution of unilateral mature cystic teratomas (MCT) and monodermal teratomas among different age groups

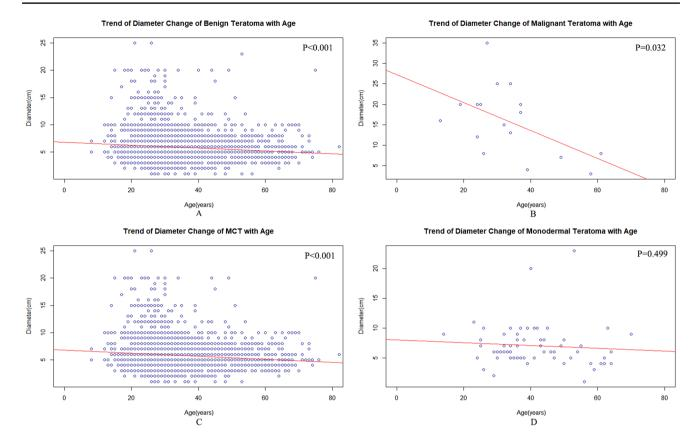

Fig. 3 Scatter plots indicate the relation between age and diameter of ovarian mass among benign teratomas (a), malignant teratomas (b), mature cystic teratomas (c), monodermal teratomas (d)

	Left side		Right side	P value	
	n/N (%)	(%)	n/N (%)	(%)	
Ovarian torsion ^a	31/1797 (1.73)	(41.89)	43/2038 (2.11)	(58.11)	0.387 ^b
Benign ovarian teratoma	29/1783 (1.63)	(40.28)	43/2030 (2.12)	(59.72)	0.266 ^b
MCT	27/1752 (1.54)	(38.57)	43/1993 (2.16)	(61.43)	0.165 ^b
Monodermal teratoma	2/31 (6.45)	(100.00)	0	(0.00)	NA
Malignant ovarian teratoma	2/14 (4.29)	(100.00)	0	(0.00)	NA
Ovarian torsion of teratomas co	mbined with intraut	erine pregnan	cy ^c		
MCT	2/181 (1.11)	(16.67)	10/198(5.05)	(83.33)	0.028 ^b

MCT mature cystic teratoma, SD standard deviation, malignant teratoma ovarian immature teratoma + malignant monodermal teratoma

^aTwo cases of ovarian torsion in malignant teratomas were both ovarian immature teratomas ^bPearson's χ^2 test

^cZero case of ovarian torsion combined with intrauterine pregnancy in malignant teratoma or monodermal teratoma

the right side (left vs. right = 16.67 vs. 83.33%, P = 0.028, Table 3).

Discussion

In this study, we found a distinctive pattern of rightside dominance of benign OTs. Moreover, malignant OTs showed no significant difference in the distribution

Table 3 Ovarian torsion of unilateral teratoma

between the two sides. Compared with right-sided benign OT patients, the left-sided ones had a significantly increased risk of recurrence. MCT patients with intrauterine pregnancy more often experienced ovarian torsion than non-pregnant MCT patients (3.17 vs. 1.72%, P = 0.049). Among MCT patients with intrauterine pregnancy, ovarian torsion occurs more often on the right side (left vs. right = 16.67 vs. 83.33%, P = 0.028).

In this study, there was a right-side dominance of benign OTs among Chinese women, as was previously reported by Ismail et al. and Khan et al. [9, 13]. The left-right asymmetry of organ positioning and morphologies are common in humans, which are established during embryonic development and under genetic control [17]. Roychoudhuri et al.'s [18] study of 306,214 patients has shown that the left-right asymmetry of many cancers may be explained by the larger organ size on that side. Moreover, Roychoudhuri et al. [19] reflected a right-side predominance in 288 cases of ovarian germ cell cancers; however, they did not report ovarian tumor size and category information. Another study has also shown a right-side dominance (right at 50.1% vs. left at 35.1%) among 427 cases of ovarian dysgerminoma. Compared with higher occurrence of left-sided malignant OTs in our study, it was reasonable to assume that difference may exist in the left-right distribution among different categories of ovarian germ cell cancers. This discrepancy in left-right distribution of ovarian germ cell cancers between our study and previous studies might be due to the small sample size or use of different categories of ovarian germ cell cancers. This is an interesting topic worth exploring in the future.

Furthermore, Møller et al. [20] indicated that the incidence of germ cell cancer increased sharply around the age of onset of puberty and decreased with increase in age, which is in line with our result. Thus, it is reasonable to speculate that the right-side dominance of OT may be associated with the left–right asymmetry of follicles and ovulation. Kaku et al. [1]. suggested that OTs originate from post-meiotic oocytes or ova; that is, the higher the number post-meiotic oocytes or ova, the higher the probability of teratomas. Previous studies indicated that the right ovary contains a large number of antral follicles and tended to ovulate more often than the left ovary (54–64%) [21–24]. Therefore, it is plausible to consider that the right-sided predominant follicle population is attributable to the right-side dominance of benign OTs.

However, at present, the genetic, molecular, and other mechanisms of the right predominance of the follicle population are unclear. A possible explanation of the distinctive pattern of left–right asymmetry is the difference in the circulation within the right and left ovaries; as regards venous drainage, right-side veins drain directly into the inferior vena cava; nevertheless, left-sided veins drains via the renal vein into the inferior vena cava. In our study, there was no left–right asymmetry when considering the average age, neither in benign nor in malignant OTs. The average patient age in the present study is similar to that in a previous study [16]. However, for benign OTs, MCT patients were younger than monodermal teratoma patients on average; for malignant OTs, OIT patients were younger than malignant monodermal teratoma patients on average. It appears that patients with OIT that originated solely from one germ layer were older than those with OIT that originated from at least two germ layers. As no study has compared the age of diagnosis of different categories of OTs, whether the composition of OTs affects average age or not is still unclear.

Contrary to the result of the present study, Chun et al. [12] also suggested that the size of right-side MCTs is more significant than left-sided MCTs because of the small sample size (n = 56). Furthermore, it is more plausible to believe that different kinds of OTs may have similar tumor size on two sides. The tumor diameter also showed a significant downtrend along with age, both in benign and malignant OTs, which agreed with the finding of Kim et al. [25] that younger patients have larger OT than older patients.

A previous study suggested that gravidity, parity, cyst size, surgical approach, and rupture during operation did not affect the recurrence of OTs; bilateral teratomas have higher recurrence rate than unilateral teratomas, without comparing left–right side distribution among unilateral teratomas [26]. In the present study, recurrent benign teratomas were more likely to occur on the left side, especially for MCTs, but without some related clinical details. Teratomas with higher recurrence rate should be followed closely.

A systematic review of 174 cases of OT-associated encephalitis showed no significant left–right distribution difference in neither MCTs nor OITs [27]. In our study, the anti-NMDAR encephalitis in three MCT patients all developed on the left side, and it may be occasionally affected by the low incidence of anti-NMDAR encephalitis.

The total torsion rate of MCTs in our study (1.87%) is lower than that in previous studies (3.25–16%) [28], but all these studies were conducted before 1994. Owing to the improvement of medical treatment, majority of OTs may be detected and treated before complications developed.

Previous studies have noted the right-sided predominance of adnexal torsion [29, 30]. In our study, the ovarian torsion rate in the two sides was comparable among different categories of OTs, while MCT patients with intrauterine pregnancy had higher risk for torsional damage, especially on the right side. Yaakov Melcer et al. [31] Indicated that ultrasound findings suggestive of benign cystic teratoma (OR 7.8. 95% CI 1.2–49.4) and location of the ultrasound pathology on the right side (OR 4.7. 95% CI 1.9–11.9) were positively associated with adnexal torsion. Ovarian torsion in pregnant women is a concern; several small case series studies compared the adnexal torsion between pregnant and non-pregnant women [32–35]. A previous study suggested that in vitro fertilization is a risk factor of ovarian torsion; especially in women with induced ovulation, this phenomenon may be persistent in functional ovarian cyst [36]. All these studies did not focus on the lateral distribution of ovarian torsion in pregnant women.

Adnexal torsion results from the increased weight of ovarian cyst, longer length of ovarian and suspensory ligaments, or OT. It is the most common complication of MCTs [28]. The right-sided predominance could be considered a result of the right-sided dominance of OT, longer length of right inherent ligament, and active bowel movements of the right terminal ileum and appendix. Moreover, the colon occupying the left side of the pelvic cavity may prevent left adnexal from twisting [37]. During pregnancy, the rotation to the right was found in two-thirds of the gravid uterus, while the rotation to the left was found in one-third of cases. This may explain the left–right asymmetry of ovarian torsion in pregnant MCT patients with intrauterine pregnancy.

Limitations

This study has several limitations, as it our analysis primarily relied on retrospective data. We retrieved patients' clinical information directly from the electronic medical records (EMR) to ensure accuracy and reliability of data, such as age, surgical diagnosis, and surgical history. Given the limitation of the EMR system, we failed to retrieve some potentially important factors, such as hormone concentration and conception method. Moreover, this was a single-center study; thus, it would be challenging to address the detection rate of adnexal torsion. Furthermore, asymptomatic patients may be missed. A multicenter study may reduce these limitations.

Conclusion

In this study, we found a right-side lateral dominance of benign OT, and malignant OT showed no significant difference between the two sides. Recurrent OT occurs more often on the left side than on the right side; thus, cases should be followed closely. MCT patients with intrauterine pregnancy may have increased risk of ovarian torsion; moreover, among these MCT patients with intrauterine pregnancy, ovarian torsion is more likely to occur on the right side. We should be more cautious about treating abdominal pain in MCT patients with intrauterine pregnancy and MCT patients trying to conceive. Acknowledgements We appreciated all the participants in this study and all the staff at International Peace Maternal and Child Health Hospital for their precise data recording.

Author contributions JZ: project development and manuscript editing. XH: data collection, data analysis and manuscript writing. ZH: data collection. XW: data collection. GL: data collection. HQ: data collection. CZ: data collection. XZ: data collection. The final version of manuscript has been approved by all authors.

Funding This work was supported by National Key Research and Development Program (Grant number 2018YFC1002102) and Shanghai Municipal Key Clinical Specialty, Shanghai, China (Grant number shslczdzk01802).

Availability of data and materials The datasets used and analyzed during the current study are available from the corresponding author on reasonable request.

Compliance with ethical standard

Conflict of interest We declare that we have no financial and personal relationships with other people or organizations that can inappropriately influence our work; there is no professional or other personal interest of any nature or kind in any product, service and/or company that could be construed as influencing the position presented in, or the review of, the manuscript entitled.

Ethical approval This study was approved by the institutional review board of the International Peace Maternity and Child Health Hospital in Shanghai, China; Approval number GKLW-2018-41.

Consent to participate Not applicable.

Consent to publish Not applicable.

Open Access This article is licensed under a Creative Commons Attribution 4.0 International License, which permits use, sharing, adaptation, distribution and reproduction in any medium or format, as long as you give appropriate credit to the original author(s) and the source, provide a link to the Creative Commons licence, and indicate if changes were made. The images or other third party material in this article are included in the article's Creative Commons licence, unless indicated otherwise in a credit line to the material. If material is not included in the article's Creative Commons licence and your intended use is not permitted by statutory regulation or exceeds the permitted use, you will need to obtain permission directly from the copyright holder. To view a copy of this licence, visit http://creativecommons.org/licenses/by/4.0/.

References

- Kaku H, Usui H, Qu J (2016) Mature cystic teratomas arise from meiotic oocytes, but not from pre-meiotic oogonia. Genes Chromosom Cancer 55:355–364. https://doi.org/10.1002/gcc.22339
- Damjanov I, Linder J (1996) Anderson's Pathology, 10th edn. Mosby, USA
- Outwater EK, Siegelman ES, Hunt JL (2001) Ovarian teratomas: tumor types and imaging characteristics. Radiographics 21:475– 490. https://doi.org/10.1148/radiographics.21.2.g01mr09475
- Roth LM, Talerman A (2006) Recent advances in the pathology and classification of ovarian germ cell tumors. Int J Gynecol

Pathol 25:305–320. https://doi.org/10.1097/01.pgp.0000225844 .59621.9d

- Katsube Y, Berg J, Silverberg S (1982) Epidemiologic pathology of ovarian tumors: a histopathologic review of primary ovarian neoplasms diagnosed in the Denver Standard Metropolitan Statistical Area, 1 July-31 December 1969 and 1 July-31 December 1979. Int J Gynecol Pathol 1:3–16. https://doi.org/10.1097/00004 347-198201000-00003
- Koonings PP, Campbell K, Mishell J, Grimes D (1989) Relative frequency of primary ovarian neoplasms: a 10-year review. Obstet Gynecol 74:921–926. https://doi.org/10.1016/0020-7292(90)90378-X
- Saba L, Guerriero S, Sulcis R, Virgilio B, Melis G, Mallarini G (2009) Mature and immature ovarian teratomas: CT, US and MR imaging characteristics. Eur J Radiol 72:454–463. https://doi. org/10.1016/j.ejrad.2008.07.044
- Choudhary S, Fasih N, Innes MM, Marginean C (2009) Imaging of ovarian teratomas: appearances and complications. J Med Imag Radiat Oncol 53(5):480–488
- Ismail S (2005) An evaluation of the incidence of right-sided ovarian cystic teratoma visualized on sonograms. JDMS 21:336–342. https://doi.org/10.1177/8756479305279035
- Yassa N, Ryst E (1999) Ovarian vein thrombosis: a common incidental finding in patients who have undergone total abdominal hysterectomy and bilateral salpingo-oophorectomy with retroperitoneal lymph node dissection. AJR Am J Roentgenol 172:45–47. https://doi.org/10.2214/ajr.172.1.9888736
- Seki M, Suzuki S, Iizuka T, Shimizu T, Nihei Y, Suzuki N, Dalmau J (2008) Neurological response to early removal of ovarian teratoma in anti-NMDAR encephalitis. J Neurol Neurosurg Psychiatry 79:324–326. https://doi.org/10.1136/jnnp.2007.136473
- Chun S, Jeon GH, Cho HJ, Ji YI (2012) Comparison between incidence of right-and left-sided ovarian cystic teratomas. J Reproduct Endocrinol 4:43–48
- 13. Khan MM, Sharif N, Ahmad S (2014) Morphological spectrum of mature ovarian teratoma. Gomal J Med Sci 12:76–80
- Abide ÇY, Ergen EB (2018) Retrospective analysis of mature cystic teratomas in a single center and review of the literature. Turk J Obstet Gynecol 15:95. https://doi.org/10.4274/tjod.86244
- 15. Salamat MS (2010) Robbins and Cotran: pathologic basis of disease, 8th edn. Saunders, PA
- Ayhan A, Bukulmez O, Genc C, Karamursel BS, Ayhan A (2000) Mature cystic teratomas of the ovary: case series from one institution over 34 years. Eur J Obstet Gynecol Reprod Biol 88:153–157. https://doi.org/10.1016/S0301-2115(99)00141-4
- Ibañes M, Izpisúa Belmonte JC (2009) Left–right axis determination. Wiley Interdiscip Rev Syst Biol Med 1:210–219. https://doi. org/10.1002/wsbm.31
- Roychoudhuri R, Putcha V, Møller H (2006) Cancer and laterality: a study of the five major paired organs (UK). Cancer Causes Control 17:655–662. https://doi.org/10.1007/s10552-005-0615-9
- Mueller CW, Topkins P, Lapp WA (1950) Dysgerminoma of the ovary: an analysis of 427 cases. Am J Obstet Gynecol 60:153–159
- Moller H, Evans H (2003) Epidemiology of gonadal germ cell cancer in males and females. APMIS 111:43–48. https://doi.org/ 10.1034/j.1600-0463.2003.11101071.x
- Potashnik G, Insler V, Meizner I, Sternberg M (1987) Frequency, sequence, and side of ovulation in women menstruating normally. Br Med J (Clin Res Ed) 294:219. https://doi.org/10.1136/ bmj.294.6566.219
- Check JH, Dietterich C, Houck MA (1991) Ipsilateral versus contralateral ovary selection of dominant follicle in succeeding cycle. Obstet Gynecol 77:247–249. https://doi.org/10.1097/00006250-199102000-00016
- 23. Fukuda M, Fukuda K, Andersen CY, Byskov AG (2000) Rightsided ovulation favours pregnancy more than left-sided ovulation.

Hum Reprod 15:1921–1926. https://doi.org/10.1093/humre p/15.9.1921

- Jokubkiene L, Sladkevicius P, Valentin L (2012) Ovarian size and vascularization as assessed by three-dimensional grayscale and power Doppler ultrasound in asymptomatic women 20–39 years old using combined oral contraceptives. Contraception 86:257–267. https://doi.org/10.1016/j.contraception.2011.12.013
- Kim MJ, Kim NY, Lee D, Yoon B, Choi D (2011) Clinical characteristics of ovarian teratoma: age-focused retrospective analysis of 580 cases. Am J Obstet Gynecol 205(32):e31-34. https://doi. org/10.1016/j.ajog.2011.02.044
- Song Y, Zhu L, Lang J (2007) Recurrent mature ovarian teratomas: retrospective analysis of 20 cases. Zhongua Yi Xue Za Zhi 87:1184–1186
- Florance NR, Davis RL, Lam C, Szperka C, Zhou L, Ahmad S, Campen CJ, Moss H, Peter N, Gleichman AJ, Glaser CA, Lynch DR, Rosenfeld MR, Dalmau J (2009) Anti–N-methyl-D-aspartate receptor (NMDAR) encephalitis in children and adolescents. Ann Neurol 66:11–18. https://doi.org/10.1002/ana.21756
- Comerci JT, Licciardi F, Bergh PA, Gregori C, Breen JL (1994) Mature cystic teratoma: a clinicopathologic evaluation of 517 cases and review of the literature. Obstet Gynecol 84:22–28
- Chiou S-Y, Lev-Toaff AS, Masuda E, Feld RI, Bergin D (2007) Adnexal torsion. J Ultrasound Med 26:1289–1301. https://doi. org/10.7863/jum.2007.26.10.1289
- Descargues G, Tinlot-Mauger F, Gravier A, Lemoine JP, Lc M (2001) Adnexal torsion: a report on forty-five cases. Eur J Obstet Gynecol Reprod Biol 98:91–96. https://doi.org/10.1016/s0301 -2115(00)00555-8
- Melcer Y, Maymon R, Pekar-Zlotin M, Vaknin Z, Pansky M, Smorgick N (2018) Does she have adnexal torsion? Prediction of adnexal torsion in reproductive age women. Arch Gynecol Obstet 297(3):685–690. https://doi.org/10.1007/s00404-017-4628-x
- Hasson J, Tsafrir Z, Azem F, Bar-On S, Almog B, Mashiach R, Seidman D, Lessing JB, Grisaru D (2010) Comparison of adnexal torsion between pregnant and nonpregnant women. Am J Obstet Gynecol 202:536.e531-536. https://doi.org/10.1016/j. ajog.2009.11.028
- Ginath S, Shalev A, Keidar R, Kerner R, Condrea A, Golan A, Sagiv R (2012) Differences between adnexal torsion in pregnant and nonpregnant women. J Minim Invasive Gynecol 19:708–714. https://doi.org/10.1016/j.jmig.2012.07.007
- Pansky M, Feingold M, Maymon R, Ami IB, Halperin R, Smorgick N (2009) Maternal adnexal torsion in pregnancy is associated with significant risk of recurrence. J Minim Invasive Gynecol 16:551–553. https://doi.org/10.1016/j.jmig.2009.05.003
- Zanetta G, Mariani E, Lissoni A, Ceruti P, Trio D, Strobelt N, Mariani S (2003) A prospective study of the role of ultrasound in the management of adnexal masses in pregnancy. BJOG 110:578– 583. https://doi.org/10.1046/j.1471-0528.2003.02940.x
- Gorkemli H, Camus M, Clasen K (2002) Adnexal torsion after gonadotrophin ovulation induction for IVF or ICSI and its conservative treatment. Arch Gynecol Obstet 267:4–6. https://doi. org/10.1007/s00404-001-0251-x
- Wang Y, Xie Y, Wu X, Li L, Ma Y, Wang X (2013) Laparoscopic management of pedicle torsion of adnexal cysts. Oncol Lett 5:1707–1709. https://doi.org/10.1007/s00404-001-0251-x
- 38. Eble JN (2003) Pathology and genetics of tumours of the breast and female genital organs. IARC, Lyon

Publisher's Note Springer Nature remains neutral with regard to jurisdictional claims in published maps and institutional affiliations.