CORRESPONDENCE



Hemorrhagic lesion with detection of infected endothelial cells in human bornavirus encephalitis

Friederike Liesche-Starnecker^{1,2} • Martina Schifferer^{3,4} · Jürgen Schlegel¹ · Yannik Vollmuth¹ · Dennis Rubbenstroth⁵ · Claire Delbridge¹ · Jens Gempt⁶ · Stefan Lorenzl⁷ · Lea Schnurbus⁷ · Thomas Misgeld^{3,4} · Marco Rosati⁸ · Martin Beer⁵ · Kaspar Matiasek⁸ · Silke Wunderlich⁹ · Tom Finck¹⁰

Received: 12 April 2022 / Revised: 20 May 2022 / Accepted: 20 May 2022 / Published online: 3 June 2022 © The Author(s) 2022

Abbreviations

BE	Bornavirus encephalitis
BoDV-1	Borna disease virus 1
CSF	Cerebrospinal fluid
H&E	Hematoxylin and eosin
MRI	Magnet resonance imaging
RT-qPCR	Reverse transcriptase quantitative polymerase
	chain reaction
SWI	Susceptibility weighted imaging

Even though the number of confirmed cases of bornavirus encephalitis (BE) rises constantly, the epidemiological risk of this fatal disease is still underrecognized. Human infection with Borna disease virus 1 (BoDV-1) was first proven in 2018 [3, 6] and the neuropathology of BE described in a systematic analysis of autopsies briefly thereafter [4].

Herein, we report on a BE patient exhibiting brain hemorrhage that was detected in magnet resonance imaging (MRI)

Silke Wunderlich and Tom Finck contributed equally to this manuscript and share the senior authorship.

Friederike Liesche-Starnecker friederike.liesche-starnecker@uka-science.de

- ¹ Department of Neuropathology, School of Medicine, Institute of Pathology, Technical University of Munich, Munich, Germany
- ² Medical Faculty, Institute of Pathology and Molecular Diagnostics, University of Augsburg, Stenglinstraße 2, 86156 Augsburg, Germany
- ³ Institute of Neuronal Cell Biology and Munich Cluster of Systems Neurology (SyNergy), Technical University of Munich, Munich, Germany
- ⁴ German Center for Neurodegenerative Diseases, Munich, Germany
- ⁵ Institute of Diagnostic Virology, Friedrich-Loeffler-Institut, Greifswald-Insel Riems, Germany

and confirmed by histopathology post mortem. Moreover, we demonstrate that encephalic vessels can be infected by BoDV-1.

In December 2020, a 64-year-old otherwise healthy patient from Southern Germany developed flu-like symptoms. Ten days after first symptoms, progressive confusion and speech disorders resulted in hospitalization. Because of a clinically insignificant, subsegmental pulmonary embolism, mild anticoagulation with heparin was induced. Coagulation parameters were in the therapeutic range at all times. Despite treatment, the patient's condition quickly deteriorated. MRI revealed restricted diffusivity as surrogate for cytotoxic changes and FLAIR hyperintensity as sign for edema predominantly in the basal nuclei, the insular and hippocampal region. Cerebrospinal fluid (CSF) analyses revealed an inflammatory syndrome and progressive blood-brain-barrier dysfunction. Because of inconspicuous microbiological und virologic workup (including negative CSF testing for BoDV-1 RNA), autoimmune encephalitis was assumed and treatment with high-dose corticosteroids and plasma exchange initiated. On day 26, a hemorrhagic

- ⁶ Department of Neurosurgery, School of Medicine, Klinikum Rechts der Isar, Technical University of Munich, Munich, Germany
- ⁷ Department of Neurology, University Hospital Agatharied, Agatharied, Germany
- ⁸ Section of Clinical and Comparative Neuropathology, Centre for Clinical Veterinary Medicine, Ludwig-Maximilian University of Munich, Munich, Germany
- ⁹ Department of Neurology, School of Medicine, Klinikum Rechts der Isar, Technical University of Munich, Munich, Germany
- ¹⁰ Department of Neuroradiology, School of Medicine, Klinikum Rechts der Isar, Technical University of Munich, Munich, Germany

transformation in the left insular region was seen in MRI (Fig. 1a, b).

Due to lack of improvement, a brain biopsy from the caput of the left caudate nucleus was retrieved by neurosurgery on day 28. The biopsy revealed a pronounced lymphocytic infiltration (Fig. 1c) and strong glial and microglial activation. Eosinophilic intranuclear inclusion bodies of Cowdry type B were detected (Fig. 1d). Strikingly, prominent hemorrhagic changes were globally present. Due to typical histopathology (except for the hemorrhage), BoDV-1 immunohistochemistry was performed showing a positive

precipitation. The definite diagnosis of BE was made on day 37. Presence of BoDV-1 RNA was confirmed by RTqPCR as described earlier [5, 6]. Therapy with favipiravir was initiated on day 36, but did not result in any changes of the clinical condition. Progressive encephalitic changes involving the brainstem led to the patient's death on day 43. The family gave informed consent to autopsy. Brain autopsy revealed a hemorrhage with maximal diameter of 1.2 cm in the left striatum, as described in MRI. The bleeding was surrounded by macrophages (Fig. 1e). Nearby vessels were highly infiltrated with lymphocytes. Strikingly, BoDV-1

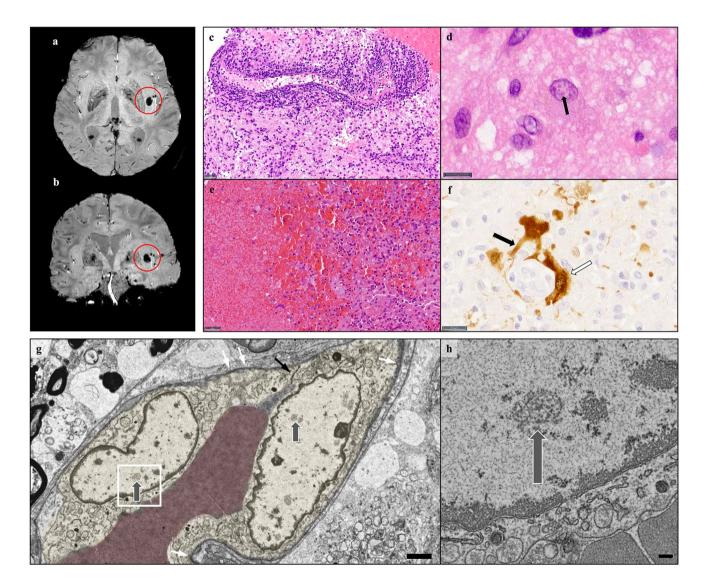

Fig. 1 a, **b** MRI susceptibility weighted imaging (SWI) reveals a subinsular hemorrhage (red circles) 26 days after onset of symptoms. **c**, **d** Hematoxylin and eosin (HE) of a biopsy from the left caudate nucleus shows strong lymphocytic infiltrates (**c**, scale bar 20 μ m) and astrocytes with eosinophilic intranuclear inclusion bodies (**d**, scale bar 10 μ m). **e**, **f** In autoptic material, the hemorrhage with surrounding macrophages was seen (**e**, HE, scale bar 50 μ m). Strikingly, a positive immunoreaction for BoDV-1 was detected in components of

vessels (white arrow) and endfeet of astrocytes (black arrow) (**f**, scale bar 20 μ m). **g** Electron microscopy shows two infected endothelial cells (yellow) with replication centers (grey arrows). For orientation, tight junctions (black arrow) and basal membranes (white arrows) are marked (scale bar 2 μ m). **h** Higher magnification view of **g** (area within rectangle) displays detailed architecture of a viral replication center (arrow; scale bar 200 nm) immunohistochemistry showed a clear positive reaction in cell components of small vessels and end feet of astrocytes (Fig. 1f). This finding was corroborated by electron microscopy, which revealed viral replication centers in endothelial cells (Fig. 1g, h), and extravascular erythrocytes. Furthermore, our ultrastructural analysis revealed regions of demyelinated axons.

Otherwise, typical neuropathological changes of human BE that can be summarized as lymphocytic, sclerosing meningoencephalitis with microglial nodules and eosino-philic inclusion bodies [2] consistent with previous descriptions [1, 4] were also present.

This is the first report of a hemorrhagic lesion observed during BE in humans. Moreover, we proved virus infiltration of cell components of vessels by detection of BoDV-1 nucleoprotein and viral RNA replication centers, the latter clearly showing an endothelial involvement. This raises the question, if the observed hemorrhage is cause or consequence of this endothelial infection. Since BoDV-1 is a noncytopathogenic virus [7], direct damage to the endothelium and bleeding as consequence would be contradictory to the virus' nature. The infection of the vessels as consequence of the bleeding and pronounced hypoxic changes is a comprehensible pathomechanism. We hypothesize that the infection of the endothelium resulted from pre-damage of the vessels and might have spread from close infected astrocytes.

Even though this report is based on an individual case, it gives important new insights into the neuropathology of human BE.

Acknowledgements We would like to thank S. Baur, Ch. Schustetter, K. Stingl, and P. Meyer for their excellent technical assistance. This work was partly supported by Grants from the German Federal Ministry of Education and Research within the research consortium "ZooBoCo" (Grant no. 01KI1722A). TM and MS were supported by the Deutsche Forschungsgemeinschaft (DFG) via TRR 274/1 2020 (Projects Z01—ID 408885537) and the Munich Center for Systems Neurology (SyNergy EXC 2145—ID 390857198).

Author contributions All authors contributed to the study conception and design. Material preparation, data collection and analysis were performed by FL-S, SW, TF, MS, YV, DR, CD, KM, JG, LS and SL. JS and TM supervised the project. The first draft of the manuscript was written by FL-S, MS, TF and SW. JS edited the manuscript. All authors read, reviewed and approved the final manuscript.

Funding Open Access funding enabled and organized by Projekt DEAL.

Declarations

Conflict of interest All authors declare that there are no conflicts of interest.

Ethics approval All procedures performed in this study were in accordance with the ethical standards of the institutional and/or national research committee and with the 1964 Helsinki Declaration and its later amendments or comparable ethical standards. This study was approved by the local ethical committee of the Technical University Munich (577/19 S-SR).

Open Access This article is licensed under a Creative Commons Attribution 4.0 International License, which permits use, sharing, adaptation, distribution and reproduction in any medium or format, as long as you give appropriate credit to the original author(s) and the source, provide a link to the Creative Commons licence, and indicate if changes were made. The images or other third party material in this article are included in the article's Creative Commons licence, unless indicated otherwise in a credit line to the material. If material is not included in the article's Creative Commons licence and your intended use is not permitted by statutory regulation or exceeds the permitted use, you will need to obtain permission directly from the copyright holder. To view a copy of this licence, visit http://creativecommons.org/licenses/by/4.0/.

References

- Finck T, Liesche-Starnecker F, Probst M, Bette S, Ruf V, Wendl C et al (2020) Bornavirus encephalitis shows a characteristic magnetic resonance phenotype in humans. Ann Neurol. https://doi. org/10.1002/ana.25873
- Joest E, Degen K (1911) Untersuchungen über die pathologische Histologie, Pathogenese und postmortale Diagnose der seuchenhaften Gehirn-Rückenmarksentzündung (Bornaschen Krankheit) des Pferdes. Z Infkrkh Haustiere, pp 1–98
- Korn K, Coras R, Bobinger T, Herzog SM, Lucking H, Stohr R et al (2018) Fatal encephalitis associated with Borna disease virus 1. N Engl J Med 379:1375–1377. https://doi.org/10.1056/NEJMc 1800724
- Liesche F, Ruf V, Zoubaa S, Kaletka G, Rosati M, Rubbenstroth D et al (2019) The neuropathology of fatal encephalomyelitis in human Borna virus infection. Acta Neuropathol. https://doi.org/ 10.1007/s00401-019-02047-3
- Niller HH, Angstwurm K, Rubbenstroth D, Schlottau K, Ebinger A, Giese S et al (2020) Zoonotic spillover infections with Borna disease virus 1 leading to fatal human encephalitis, 1999–2019: an epidemiological investigation. Lancet Infect Dis. https://doi. org/10.1016/S1473-3099(19)30546-8
- Schlottau K, Forth L, Angstwurm K, Hoper D, Zecher D, Liesche F et al (2018) fatal encephalitic borna disease virus 1 in solidorgan transplant recipients. N Engl J Med 379:1377–1379. https:// doi.org/10.1056/NEJMc1803115
- Stitz L, Bilzer T, Planz O (2002) The immunopathogenesis of Borna disease virus infection. Front Biosci 7:d541-555. https:// doi.org/10.2741/A793

Publisher's Note Springer Nature remains neutral with regard to jurisdictional claims in published maps and institutional affiliations.