

Z Rheumatol 2021 · 80:588–589

<https://doi.org/10.1007/s00393-021-01033-z>

Published online: 6 July 2021

© Springer Medizin Verlag GmbH, ein Teil von Springer Nature 2021



# Erratum to: Diagnostic value of the CD 15 focus score in two-stage revision arthroplasty of periprosthetic joint infections. High specificity in diagnosing infect eradication

C. Liewen<sup>1</sup> · V. T. Krenn<sup>2</sup> · R. Dieckmann<sup>3</sup> · L. Bause<sup>4</sup> · M. Liebisch<sup>2</sup> · A. Niemeier<sup>5</sup> · A. Trampuz<sup>6</sup> · V. Krenn<sup>1</sup>

<sup>1</sup> MVZ-Zentrum für Histologie, Zytologie und Molekulare Diagnostik Trier GmbH, Trier, Germany

<sup>2</sup> Fakultät für Medizin, Sigmund Freud PrivatUniversität Wien, Vienna, Austria

<sup>3</sup> Krankenhaus der Barmherzigen Brüder Trier, Trier, Germany

<sup>4</sup> St. Josef-Stift Sendenhorst, Sendenhorst, Germany

<sup>5</sup> Department of Orthopedics, University Medical Center Hamburg-Eppendorf, Hamburg, Germany

<sup>6</sup> Center for Musculoskeletal Surgery (CMSC), Charité—Universitätsmedizin Berlin, Berlin, Germany

---

### Erratum to:

Z Rheumatol 2020

<https://doi.org/10.1007/s00393-020-00941-w>

Dear Reader,

In the original online version of the article, **Fig. 2** was incorrect. Please refer to the corrected **Fig. 2**.

The original article has been corrected.

### Corresponding address

**Prof. Dr. med. V. Krenn**

MVZ-Zentrum für Histologie, Zytologie und Molekulare Diagnostik Trier GmbH  
Max-Planck-Straße 5, 54296 Trier, Germany  
Krenn@patho-trier.de

---

The online version of the original article can be found under <https://doi.org/10.1007/s00393-020-00941-w>.

**Modified Consensus Classification of Endoprosthetic Pathology**  
Type I – Type IX



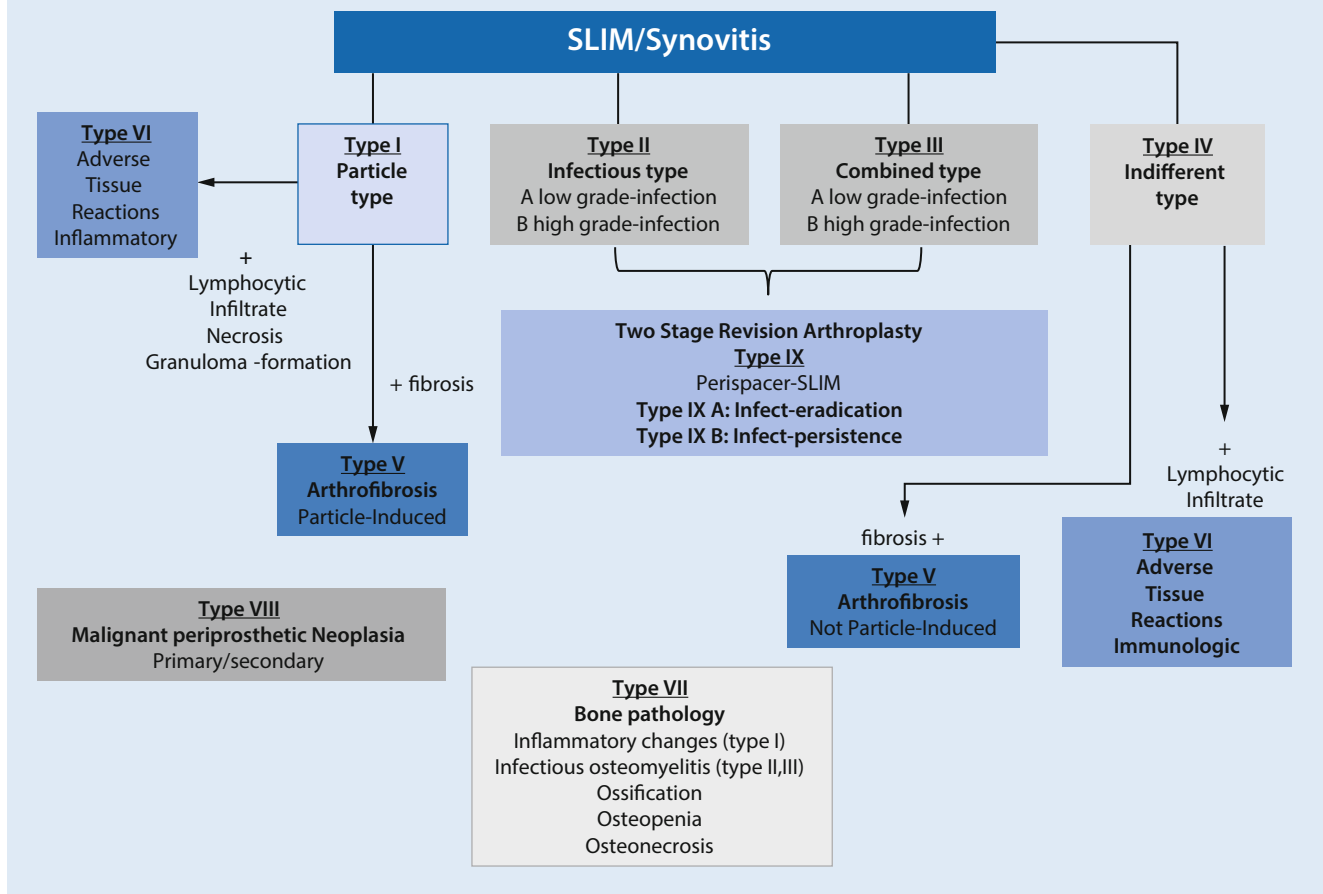

**Fig. 2** ▲ Proposal of the revised SLIM/synovitis classification