Dustin Newell Ke Nie Jeon-Hor Chen Chieh-Chih Hsu Hon J. Yu Orhan Nalcioglu Min-Ying Su

Selection of diagnostic features on breast MRI to differentiate between malignant and benign lesions using computer-aided diagnosis: differences in lesions presenting as mass and non-mass-like enhancement

Received: 1 April 2009 Revised: 27 July 2009 Accepted: 5 August 2009

Published online: 30 September 2009

© The Author(s) 2009.

This article is published with open access at

Springerlink.com

Dustin Newell and Ke Nie contributed equally

D. Newell · K. Nie · J.-H. Chen · H. J. Yu · O. Nalcioglu · M.-Y. Su (⋈) Tu & Yuen Centre for Functional Onco-Imaging (CFOI), University of California, Irvine Hall 164, Irvine, 92697-5020, CA, USA

e-mail: msu@uci.edu Tel.: +1-949-8244925 Fax: +1-949-8243481

J.-H. Chen · C.-C. Hsu Department of Radiology, China Medical University Hospital, Taichung, Taiwan

Abstract *Purpose:* To investigate methods developed for the characterisation of the morphology and enhancement kinetic features of both mass and non-mass lesions, and to determine their diagnostic performance to differentiate between malignant and benign lesions that present as mass versus non-mass types. Methods: Quantitative analysis of morphological features and enhancement kinetic parameters of breast lesions were used to differentiate among four groups of lesions: 88 malignant (43 mass, 45 non-mass) and 28 benign (19 mass, 9 non-mass). The enhancement kinetics was measured and analysed to obtain transfer constant (K^{trans}) and rate constant $(k_{\rm en})$. For each mass eight shape/ margin parameters and 10 enhancement texture features were obtained. For the lesions presenting as nonmass-like enhancement, only the texture parameters were obtained. An artificial neural network (ANN) was used to build the diagnostic model. Results: For lesions presenting as mass, the four selected morphological features could reach an area under the ROC curve (AUC) of 0.87 in differentiating between malignant and benign lesions. The kinetic parameter $(k_{\rm ep})$ analysed from the hot spot of the tumour reached a comparable AUC of 0.88. The combined morphological and kinetic features improved the AUC to 0.93, with a sensitivity of 0.97 and a specificity of 0.80. For lesions presenting as non-mass-like enhancement, four texture features were selected by the ANN and achieved an AUC of 0.76. The kinetic parameter $k_{\rm ep}$ from the hot spot only achieved an AUC of 0.59, with a low added diagnostic value.

Conclusion: The results suggest that the quantitative diagnostic features can be used for developing automated breast CAD (computer-aided diagnosis) for mass lesions to achieve a high diagnostic performance, but more advanced algorithms are needed for diagnosis of lesions presenting as non-mass-like enhancement.

Keywords Diagnostic performance · Mass and non-mass breast lesions · Pharmacokinetic enhancement parameters · Quantitative morphology and texture features · Computer-aided diagnosis · Artificial neural network

Introduction

MR technology has advanced tremendously in the 30 years since the first breast MR imaging was performed. Dynamic contrast-enhanced MRI (DCE-MRI) is now a well-established clinical imaging technique. It is recommended

for the screening of women with an aggregate lifetime breast cancer risk of more than 20% [1]. Breast MRI is also employed throughout all stages of management, from detection, diagnosis, pre-operative staging, therapy response monitoring and surveillance [2–5]. This trend is demonstrated by the nearly 40% per year increase in breast

MR studies performed in the USA over the past 10 years [6].

Currently, breast MR demonstrates a high sensitivity in the range of 93–100%. As many benign lesions also show enhancement or other atypical features on MRI, the primary weakness of DCE-MRI remains its low specificity, reported to be in the range of 37–97% [1–9]. The cost of MRI itself in addition to the cost of invasive follow-up procedures associated with such mediocre specificity has limited its broader implementation as a screening tool for the general population [1].

For evaluation, traditionally, diagnostic impressions are generated by visual examination of morphology features and contrast enhancement kinetics using descriptors established in the BI-RADS (Breast Imaging-Reporting and Data System) lexicon [10-12]. The commercially available computer-aided diagnosis (CAD) systems presently in use display the suspicious lesions based on enhancement above a threshold level, and the enhancement kinetics from the lesion is also shown [13–16]. Analyses of morphological features are left to the radiologist, and then all information needs to be integrated by the radiologist to make a final diagnostic impression. The interpretation of morphological features is subject to high inter-observer variability, resulting in differential diagnostic performance being highly dependent on the level of experience of the radiologist [17, 18]. Therefore, these commercial systems are in fact "computer-aided display systems", not a true CAD that gives an intellectual impression about the suspicion level of the lesion. However, they did provide a very efficient way to extract the most essential information. Further efforts to add capabilities for quantitative characterisation of morphological features into the CAD systems will be very helpful, particularly to mammographers who are not experienced in interpreting breast MRI [19, 20].

Typically, the first step in evaluating lesion morphology on breast MRI is to classify the lesion as a mass, a focal lesion, or a non-mass-like enhancement. The BI-RADS breast MRI lexicon [11] gives the following clear definitions for mass and non-mass-like enhancement: "Mass—A mass is a three-dimensional space-occupying lesion that comprises one process, usually round, oval, lobular, or irregular in shape"; "Non-mass-like enhancement—Enhancement of an area that is not a mass. This includes enhancement patterns that may extend over small or larger regions, and whose internal enhancement characteristics can be described as a pattern discrete from normal surrounding breast parenchyma." In the case of mass-type lesions there are several parameters that can be used for constructing the differential diagnosis. For example, spiculation (morphology), rim enhancement (texture) and the wash-out kinetic pattern are typical features of malignant lesions; whereas smooth margin (morphology), low and homogeneous enhancement (texture) and a persistent kinetic pattern typically indicate a benign mass. The diagnostic features to differentiate between mass-type malignant and benign lesions are readily available. On the other hand, diagnosis of nonmass-like enhancement lesions is much more challenging. Malignant lesions such as ductal carcinoma in situ (DCIS) and invasive lobular cancer (ILC) are likely to present as non-mass-like enhancement [11, 12, 21, 22]. Benign fibrocystic changes, which also appear as non-mass-like enhancement, are a frequent finding on DCE-MRI [23]. Unlike mass lesions, non-mass-like enhancement lesions exhibit poorly defined boundaries, leading to difficulty in the analysis of morphology [13, 24]. Furthermore, the malignant non-mass lesions often do not show the typical wash-out pattern in enhancement kinetics, so this very useful diagnosis criterion for mass lesions has a limited diagnostic value for non-mass lesions [25, 26].

Extensive research has been undertaken to build quantitative diagnostic models for breast MRI, similar to the mammography CAD system that gives a diagnostic impression. Typically the analysis system will characterise the morphological features as well as the enhancement kinetics of the lesion (either using automated or manual lesion segmentation), then build a classifier based on those features that yield the highest diagnostic performance [27–29]. However, most studies in the past have only focused on analysing mass lesions. Although the efficacy of kinetic analysis in the diagnosis of non-mass lesions has been investigated, little was done to investigate the morphological features. In a previous work, we developed a quantitative morphology and texture analysis method to select features for the diagnosis of mass lesions [29]. In this study we apply the developed methods to characterise the morphology and enhancement kinetic features of both mass and non-mass lesions, and to investigate the diagnostic performance to differentiate between malignant and benign lesions that present as mass versus non-mass types. The diagnostic features analysed using the presented method may be potentially used to build a true breast MRI CAD that can give intellectual impression, such as BI-RADS score, for each lesion.

Materials and methods

Patients

A total of 116 histology-proven lesions, 88 malignant (43 mass, 45 non-mass) and 28 benign (19 mass, 9 non-mass) lesions, were analysed in this study. These cases were selected from a research study database collected from 2004 to 2006. Patients with suspicious findings or with biopsy-proven cancer were invited to participate in a breast MRI research study. Only cases with a clearly visible lesion in a clean background were selected. Cases with multiple poorly differentiable lesions, locally advanced diseases receiving neoadjuvant chemotherapy, or with severe

motion artefact, were excluded. The age of patients with malignant cancer ranged from 31 to 80 years (53±11, median 50), and the patients with benign diseases were younger, range 30–74 years old (49 ± 11 , median 47). Masstype lesions were determined based on the clear boundaries and strong enhancements. Lesions presenting as non-masslike enhancement (or lesions without mass effect) were identified as those presenting diffuse enhancement with illdefined tumour margins. An experienced radiologist evaluated each lesion and determined whether it should be designated a mass or a non-mass. Table 1 summarises the histological types of these four groups of lesions. This research was approved by the institutional review board and in compliance with Health Insurance Portability and Accountability Act (HIPAA) regulations. Written informed consent was obtained from all subjects.

MRI acquisition and lesion ROI drawing

All MR studies were conducted at 1.5 T (Eclipse, Philips Medical Systems, Cleveland, OH). Patients were positioned prone into the dedicated breast coil. Dynamic imaging was performed utilising a T1-weighted 3D gradient echo (RF-FAST) pulse sequence, with TR= 8.1 ms, TE=4.0 ms, flip angle=20°, matrix size=256×128, field of view (FOV) between 32 and 38 cm for bilateral axial view imaging. The slice thickness was 4 mm, and a total of 32 slices were used to cover the entire breast. Temporal resolution was 42 s for each dynamic acquisition. After acquiring four sets of unenhanced baseline images, the contrast medium

(Omniscan®, GE Healthcare, New Jersey, USA, 0.1 mmol/kg) was administered as a bolus injection at the beginning of the fifth acquisition. Twelve sets of post-contrast enhanced images were obtained.

For quantitative evaluation, the lesion ROI (region of interest) was manually outlined based on the subtraction images at 1-min post-injection (sixth frame—third frame), by a well-trained operator (DN) using an in-house program written in MATLAB. The ROI for each case was confirmed by an experienced radiologist (JHC). The resulting ROIs from all slices of one lesion were combined in order to analyse 3D information for the entire lesion.

Quantitative analysis of lesion shape features and enhancement texture

Shape features

Eight features were used to describe the shape of a lesion: volume, surface area, compactness, NRL (normalised radial length) mean, sphericity, NRL entropy, NRL ratio and roughness. Compactness is defined as the ratio of the square of the surface area to the volume of the lesion—with a sphere having the lowest compactness index and an irregular undulating shape, such as a spiculated lesion, having a higher compactness index. The features based on the normalised radial length (NRL) describe contours and the finer shape of the lesion. NRL is defined as the Euclidean distance from the object's centre (centre of mass) to each of its contour pixels and normalised relative to the maximum radial length of the lesion [27, 29]. For non-mass

Table 1 Histological types of lesions in the four groups: malignant mass, benign mass, malignant non-mass and benign non-mass

Tumour group	Number	Percentage	
Malignant mass	43	37	
IDC (invasive ductal carcinoma)	27	23	
DCIS (ductal carcinoma in situ)	4	3.5	
ILC (invasive lobular carcinoma)	8	7	
Mixed	4	3.5	
Benign mass	19	16	
Fibroadenoma	15	13	
Mixed	4	3	
Malignant non-mass	45	39	
IDC (invasive ductal carcinoma)	9	8	
DCIS (ductal carcinoma in situ)	12	10	
ILC (invasive lobular carcinoma)	16	14	
Mixed	8	7	
Benign non-mass	9	8	
Fibrocystic changes	8	7	
Mixed	1	1	

lesions, as there were no clearly defined boundaries, these shape parameters could not be reliably analysed.

Texture features

Radiographically, texture is defined as a repeating pattern of local variations in image intensity, and is characterised by the spatial distribution of intensity levels in a particular area. Haralick et al. defined 10 grey-level co-occurrence matrix (GLCM) enhancement features (energy, maximum probability, contrast, homogeneity, entropy, correlation, sum average, sum variance, difference average and difference variance) to describe texture [30], and these features were used to characterise lesions with and without mass effect.

Kinetic features

The contrast enhancement kinetics was measured from the whole tumour ROI, as well as from the hot spot within the ROI. The hot spot was automatically searched within the whole tumour ROI as the area of 3×3 pixels showing the strongest enhancement on the subtraction image at 1-min after contrast injection. A mean signal intensity was calculated by averaging over the nine pixels of the hot spot ROI, or all pixels within the whole tumour ROI. The percentage enhancement was calculated as the increased signal intensity at each post-contrast frame normalised by the pre-contrast signal intensity (the averaged signal from all four time frames before the injection of contrast agent). The percentage enhancement time course was fitted to a two-compartmental pharmacokinetic Tofts model to characterise the uptake of contrast material in the lesion. The transfer constant (K^{trans}) represents contrast uptake in percentage/minute, and the rate constant (k_{ep}) captures the washout rate in units of 1/min.

Statistical analysis

An artificial neural network (ANN) was used to select the optimal feature set to differentiate between malignant and benign tumours. The structure contains one input layer with the number of nodes corresponding to the number of input variables, one hidden layer and one output node from 0 to 1 indicating level of malignancy, where 0 means absolutely benign and 1 means absolutely malignant. Different neural network architectures with hidden nodes from 2 to the number of input nodes were tested. A stochastic gradient descent with the mean squared error function was used as the learning algorithm. The optimal architecture was chosen as the one for which the validation error was lowest.

After the topology was chosen, the diagnostic features in each category (shape, texture, kinetic parameters) were selected to identify those yielding the highest discrimination thus achieving the optimal diagnostic performance. Every analysed parameter had different values and ranges; and to avoid bias, the values of each parameter from all lesions were normalised to have zero mean and unit variance before training. Forward search strategy was applied to find the optimal feature subset, which was obtained when the trained classifier produced the least error rate. To control for over-fitting, the potential feature set was limited to no more than four in the shape and texture category. The selected features from all categories were then considered in a combined model.

Four-fold cross validation was used to evaluate the generated classifier. All cases were first randomly assigned into four sub-cohorts, with each sub-cohort containing approximately the same proportion of benign and malignant cases. Three sub-cohorts were combined as the training set and the remaining sub-cohort was used as the validating set. This process was repeated by randomizing the cases assigned to the training and validation sets to find the optimized diagnostic classifier. Then, the determined diagnostic classifier could be used to predict a lesion being malignant or benign based on the threshold level. The sensitivity and specificity in the entire dataset were calculated from a full range of thresholds (0.0-1.0 with 0.05 interval). The ROC curve was then constructed from all data points at different thresholds by plotting sensitivity versus 1-specificity. The ROC curves for differentiating between (i) malignant and benign mass lesions, (ii) malignant and benign non-mass-like enhancement lesions, and finally (iii) all malignant and all benign lesions, were generated. The area under the ROC curve (AUC) was calculated for comparison. All analyses were performed using the LNKnet package (http://www.ll.mit.edu/IST/lnknet/).

Results

Differentiation between malignant and benign lesions presenting as mass

Figure 1 shows an example of a malignant mass (invasive ductal cancer), and Fig. 2 shows the magnified view of the tumour ROI drawn on three different slices of this lesion. Figure 3 shows a benign mass (fibroadenoma and adenosis). Table 2 summarises the diagnostic performance of morphology (shape and texture) and kinetic features for lesions with mass effect. The selected anatomical features included two shape (compactness and NRL entropy) and two texture (homogeneity, grey-level sum average) parameters. Utilisation of these four features resulted in an AUC of 0.87. The kinetic parameter from the hot spot ($k_{\rm ep}$) could reach a comparable AUC of 0.88. When combining

these five parameters into a unified diagnostic model, the AUC was further improved to 0.93. Using the optimal cutoff value selected by the used ANN software, this combined classifier achieved a sensitivity of 0.97 and a specificity of 0.80. The ROC curves from the morphological and kinetic analysis, and from the combined features are shown in Fig. 4a. Compared with the hot spot $k_{\rm ep}$, the $k_{\rm ep}$ analysed from the whole tumour ROI had a worse diagnostic performance, only reaching AUC=0.75. The results also demonstrated that the hot spot analysis should be used for diagnosis.

Differentiation between malignant and benign lesions presenting as non-mass-like enhancement

Figure 5 shows an example of a malignant lesion without mass effect (ductal carcinoma in situ), and Fig. 6 shows a benign lesion without mass effect (fibrocystic changes). The anatomical features only included texture, because the shape features could not be reliably defined due to lack of clear lesion boundaries. Four texture features were selected by ANN, including grey-level sum average, grey-level max probability, grey-level correlation, grey-level energy, and they achieved an AUC of 0.76 (Table 2), which was worse than the result for the mass lesions. The AUC was 0.59 for hot spot analysis and 0.55 for whole tumour ROI analysis, which was only slightly better than the random guess probability of AUC=0.5. Therefore, neither the kinetic parameters analysed from the hot spot nor those analysed from the whole tumour ROI could be used to differentiate between the non-masstype benign and malignant lesions. Adding the kinetic parameter (hot spot k_{ep}) to the selected texture parameters did not improve the diagnostic performance much, only to AUC=0.78. The ROC curves from the texture and kinetic analysis, and from combined features are shown in Fig. 4b.

Differentiation between all malignant and all benign lesions

For differentiating between all malignant and benign lesions, the following three texture features were selected: homogeneity, grey-level max probability and grey-level sum average, which achieved an AUC of 0.81. After a kinetic parameter (hot spot $k_{\rm ep}$) was added, the AUC was improved to 0.86. The results are also summarised in Table 2, and the ROC curves are shown in Fig. 4c.

Discussion

Previous investigations have reported the selection of quantitative morphological and kinetic characteristics for building the computer-aided diagnosis models for lesions shown on breast MRI. Most reported works were for masses and rarely for lesions presenting as non-mass-like enhancement, primarily because of the challenges in defining the lesion extent for computer-based analysis. Nevertheless, given the very limited utility of kinetic enhancement data for the non-mass lesions, identifying diagnostic morphological features is even more important [14, 22, 25, 26, 31]. In this study, we compared four breast lesion groups: malignant mass, benign mass, malignant non-mass and benign non-mass, and investigated how they could be differentiated. Quantitative analysis was used to characterise the shape (only for masses), and the texture and kinetic features (for all lesions). An artificial neural network was used to search features to form diagnostic classifiers that can best differentiate between malignant and benign lesions.

The development of automated CAD for breast MRI is in the early stages in comparison with the well-established CAD systems for mammography. Most research has focused on the classification of mass-type lesions. Chen et al. published four papers using a dataset of 77 malignant and 44 benign lesions. One study used region growing for

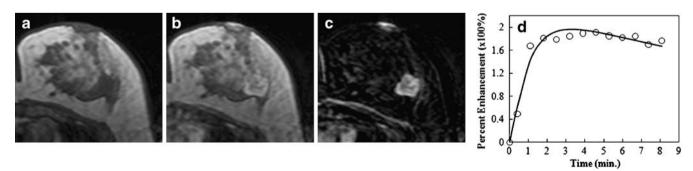

Fig. 1 An example of a malignant mass (invasive ductal cancer) from a 43-year-old patient, showing an unenhanced non-fat-saturated T1-weighted image (a), enhanced image taken at 1 min after injection (b), subtraction image (c), and the enhancement

kinetics normalised to the unenhanced signal intensity (d). The lesion demonstrates lobulated rim enhancement and shows the typical malignant enhancement kinetics pattern with rapid wash-in followed by wash-out

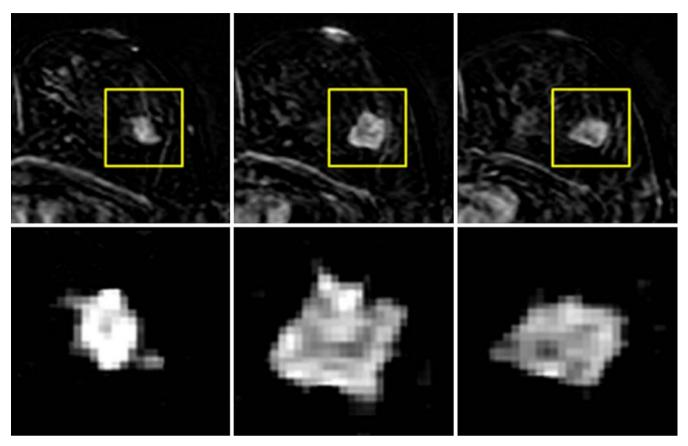

Fig. 2 The magnified view of the tumour ROI drawn from three slices of the mass lesion shown in Fig. 1. The subtraction image at 1-min after contrast injection is shown. The in-plane resolution is 1.4×1.4 mm, and the slice thickness is 4 mm. There is no visible

spiculation, which may be due to the relatively low spatial resolution, as well as any slight motion between pre- and post-contrast images

lesion segmentation for the analysis of enhancement kinetic features [32]. The remaining three studies used fuzzy c-means (FCM)-based lesion segmentation: one reported methodology alone [33], one analysed kinetic features [13], and the other analysed texture [34]. The differentiation between the malignant and benign groups

was analysed using Student's t test. Meinel et al. [20] analysed the kinetic data and a limited set of morphological features, and demonstrated that providing these features to radiologists may enhance their diagnostic performance, regardless of their experience level. Gibbs et al. [35] analysed enhancement and texture features based on

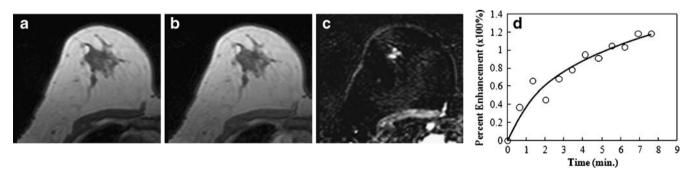

Fig. 3 An example of a benign mass (fibroadenoma and adenosis) from a 54-year-old patient, showing an unenhanced non-fat-saturated T1-weighted image (a), enhanced image taken at 1 min after injection (b), subtraction image (c), and the enhancement kinetics normalised to the unenhanced signal intensity (d). The

lesion is lobulated and shows non-enhancing internal septations on the subtraction image. The enhancement kinetics curve shows a slow initial enhancement and a persistent enhancement pattern during the 8 min following injection of contrast agent

Table 2 Diagnostic performance for differentiating between malignant and benign lesions

Differential diagnosis	Sensitivity	Specificity	Accuracy	AUC
Mass type malignant vs. benign				
Morphology (shape + texture)	0.95	0.74	0.89	0.87
Kinetics (hot spot)	0.91	0.74	0.91	0.88
Kinetics (whole lesion)	0.91	0.42	0.74	0.75
Morphology + kinetics (hot spot)	0.97	0.80	0.90	0.93
Non-mass type malignant vs. benign				
Morphology (texture)	0.87	0.56	0.81	0.76
Kinetics (hot spot)	0.79	0.35	0.72	0.59
Kinetics (whole lesion)	0.79	0.33	0.72	0.55
Morphology + kinetics (hot spot)	0.87	0.66	0.81	0.78
All malignant vs. all benign				
Morphology (texture)	0.84	0.72	0.84	0.81
Kinetics (hot spot)	0.82	0.60	0.81	0.79
Kinetics (whole lesion)	0.82	0.50	0.74	0.61
Morphology + kinetics (hot spot)	0.86	0.72	0.87	0.86

manually drawn ROIs in 45 malignant and 34 benign lesions, and found that 'grey-level entropy' and 'homogeneity' were the most important features for lesion differentiation. In one study published by our group [29], we used neural networks to select shape and texture features to differentiate between 43 malignant and 28 benign mass lesions, and further attempted to establish the link between selected quantitative features and the descriptors defined in the BI-RADS lexicon. Szabo et al. [36] reported the selection of diagnostic features by neural network using a database of 75 malignant and 30 benign lesions. The morphology features were analysed visually by radiologists based on manually drawn ROIs. Leinsinger et al. [37]

used neural network clustering to characterise 92 diagnostically challenging breast lesions in DCE-MRI which were categorized as BI-RADS III lesions in mammography, and found improvement in the discrimination between malignant and benign indeterminate lesions in comparison with a standard evaluation method. Overall, these results demonstrated that it is feasible to build a quantitative diagnostic model, particularly for mass lesions. In the present study, we used eight shape, 10 GLCM texture and two kinetic parameters to characterise each mass. The diagnostic performance based on two shape features (compactness and NRL entropy) and two texture features (homogeneity and grey-level sum average) could reach

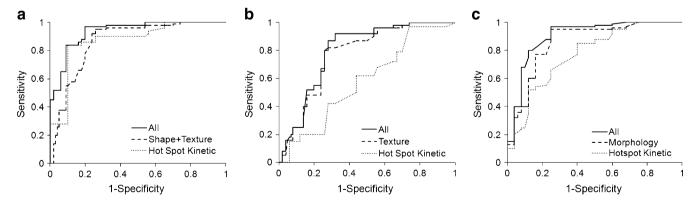

Fig. 4 The ROC curves from the ANN analysis for the lesions presenting as mass (a), lesions presenting as non-mass-like enhancement (b), and all lesions (c). For mass lesions the area under ROC curve (AUC) is 0.87 based on morphological features, 0.88 based on hot spot $k_{\rm ep}$, and improves to 0.93 using combined morphological and kinetic features. For non-mass-like lesions, the

AUC is 0.76 based on texture features, only 0.59 based on hot spot $k_{\rm ep}$, and slightly improves to 0.78 using combined texture and kinetic features. For all lesions, the AUC is 0.81 based on texture features, 0.79 based on hot spot $k_{\rm ep}$, and 0.86 using combined texture and kinetic features

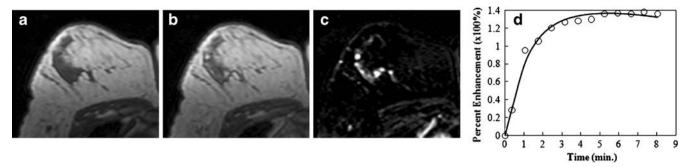

Fig. 5 An example of a malignant lesion presenting as non-mass-like enhancement (ductal carcinoma in situ) from a 47-year-old patient, showing an unenhanced non-fat-saturated T1-weighted image (a), enhanced image taken at 1 min after injection (b), subtraction image (c), and the enhancement kinetics normalised to

the unenhanced signal intensity (d). The lesion demonstrates a linear clumped enhancement pattern on the subtraction image. The enhancement kinetics curve shows rapid wash-in and reaches a plateau

AUC=0.87. When using the hot spot kinetic parameter $k_{\rm ep}$, it could reach a comparable AUC=0.88, and when using these five parameters together the AUC was further improved to 0.93. This finding demonstrates that the combination of the kinetic enhancement data and morphology information in a systematic model is the most effective and comprehensive approach to the diagnosis of masses.

Masses typically represent invasive ductal cancers and solid benign tumours (such as fibroadenoma and adenosis). Lesions presenting as non-mass-like enhancement have long been recognised as an important manifestation of certain breast cancers, in particular for DCIS and ILC [14, 22]. Diagnosis of these lesions is challenging because the enhancement of normal tissues and some benign processes, such as fibrocystic change, might show similar appearances [12, 21, 38, 39]. Radiological diagnosis of these non-mass-like enhancement lesions relies on the common descriptors defined in the BI-RADS lexicon [11]. The distribution patterns are diverse and can be described as focal, linear, ductal, segmental, regional, multiple regions and diffuse. These lesions usually have fat or normal

glandular tissues interspersed between the enhancing malignant tissues, making the definition of boundaries difficult [16]. A literature review of breast MRI diagnosis for non-mass lesions based on the BI-RADS lexicon shows a wide variation. For example, ductal enhancement is considered suspicious for cancer with a positive predictive value (PPV) ranging from 26% to 58.5% [40, 41]. Segmental enhancement has a PPV ranging from 67% to 100% for carcinoma [41-43]. While these distribution patterns may be easily assessed by visual examination, they are difficult to assess by using quantitative evaluation methods. Furthermore, when the boundary could not be defined well, although some mathematical formulae could be used to calculate the shape parameters (as used for masses), they might not be reliable. Therefore, we chose not to analyse the shape features.

Apart from the distribution pattern, the internal enhancement patterns within the enhanced area defined in the BI-RADS lexicon may also be used for diagnosis, including homogeneous, heterogeneous, stippled/punctuate, clumped and reticular/dendritic. Stippled/punctate enhancements are more likely to represent normal breast

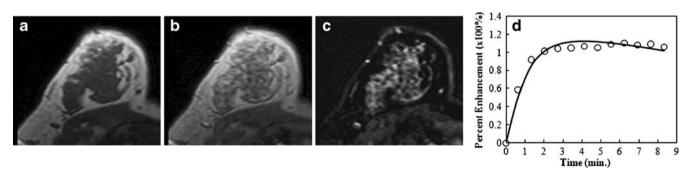

Fig. 6 An example of a benign lesion presenting as non-mass-like enhancement (fibrocystic changes) from a 49-year-old patient, showing an unenhanced non-fat-saturated T1-weighted image (a), enhanced image taken at 1 min after injection (b), subtraction image (c), and the enhancement kinetics normalised to the unenhanced

signal intensity (d). The fibrocystic changes in the right breast show diffuse heterogeneous enhancements on the subtraction image. The enhancement kinetics curve is similar to the DCIS case shown in Fig. 5, showing rapid wash-in and reaching a plateau

tissue or fibrocystic changes, and thus a low likelihood of malignancy, while clumped enhancement has a higher chance of being malignant [16, 42, 43]. The internal enhancement patterns may be quantitatively characterised based on the texture features, as demonstrated in our previous publication [29].

The sensitivity and specificity of DCE-MRI are, in general, much lower for the diagnosis of non-mass-like enhancement lesions compared with masses [26, 44]. Approximately 30% of invasive lobular cancer [14] and DCIS [22, 45] show low enhancements with the persistent kinetic pattern. A study published by Jansen et al. [25] examined 34 benign and 78 malignant lesions and investigated whether enhancement kinetics could improve diagnosis by considering lesions with and without mass effect separately. The enhancement kinetics was measured from manually drawn ROI, and analysed using a threeparameter empirical mathematical model. It was found that for non-mass-like enhancement lesions there was no statistical difference in the kinetic features between malignant and benign lesions. Another study published by Goto et al. [26] analysed 60 benign and 144 malignant breast lesions, and the lesions were also separated into mass and non-mass types. The morphology and enhancement kinetic data were evaluated by radiologists based on BI-RADS descriptors. It was reported that the presence of early enhancement added no diagnostic value to the standard morphological analysis. In fact, in the breast cancer case review session of the 2008 annual meeting of the RSNA (Radiological Society of North America), one speaker suggested that there is no need to analyse the enhancement kinetics of non-mass-like enhancement lesions, because it does not add diagnostic value.

In the present study a quantitative analysis method was used to extract the enhancement texture and the kinetic features of non-mass-like enhancement lesions. The AUC based on four selected texture features reached 0.76, which was worse than the AUC of 0.87 for mass lesions using two shape and two texture features. The enhancement kinetic data could only achieve an AUC of 0.59 using the hot spot analysis and 0.55 using the whole tumour ROI analysis. Regardless of the analysis method, the AUC was only slightly higher than the random guess of 0.5, suggesting a very low diagnostic value. Overall, our results were consistent with findings reported in the literature [24, 26, 38]. Nonetheless, there are other features that may be used to improve the diagnosis of non-mass-like enhancement lesions that were not considered in the present study. For example, evaluation based on symmetry between two breasts was commonly used by radiologists, which was also a feature defined in the BI-RADS MRI lexicon. Similar quantitative analysis strategies using computer algorithms to analyse symmetry can be considered. Schmitz et al. [46] proposed to analyse the vascularity score, and found that when the score was added to the standard morphologic and kinetic data analysis the

diagnostic accuracy was increased significantly. Further improvements in imaging techniques to obtain more information might help as well. Veltman et al. [47] combined the high temporal resolution images during initial enhancement (fast dynamic analysis) with the high spatial resolution images (slow dynamic analysis) and showed that combined analyses resulted in a significant improvement of diagnostic performance. MR spectroscopy has also been shown to have a high diagnostic value for non-mass-like enhancement lesions. If the MRS can be added into the image acquisition protocol, the diagnostic performance may be improved [48]. The signal to noise ratio of the choline peak (or the concentration if using a quantitative method) may be built into the diagnostic model in the CAD system.

One limitation that should be clearly noted is the relatively low spatial resolution of images analysed in the present study. The cases were collected several years ago, and the imaging protocol used at that time was not comparable to the current recommendation of 1 mm×1 mm in-plane resolution, and slice thickness of less than 2.5 mm [49, 50]. The inadequate spatial resolution was clearly demonstrated in Fig. 2 in that no spiculation was observed in this typical malignant mass-type lesion. In our quantitative analysis, the parameter "roughness" is sensitive to the spiculated margin, but it is not selected as a diagnostic feature. As seen in Fig. 2, when the spiculation was not revealed in the ROI, these two parameters might not truly capture the margin feature, and thus could not contribute to the diagnosis. Therefore, the value of this work is more on the presented method rather than the results. If another diagnostic dataset collected using the currently recommended imaging protocol are available, a similar analysis can be applied, and the generated diagnostic features may be used in the current clinical setting. They may be used to give a likelihood of a lesion being malignant or benign, or to further relate this likelihood to a BI-RADS score. This approach will provide the basis for developing a true CAD system, similar to the CAD for mammography that gives intellectual impression.

In summary, our study demonstrated that it is possible to build a quantitative diagnostic model for diagnosing mass-type lesions with a high sensitivity (0.97) and a reasonable specificity (0.80). However, further improvement is needed for diagnosis of lesions that present as non-mass-like enhancement. In this study we have shown that the texture features may be used to characterise the internal enhancement pattern, and to build a diagnostic model. However, the performance was inferior compared with the diagnosis of masses. Other shape-based analysis not relying on the precise boundary of the lesion, for example based on symmetrical analysis with respect to the contralateral breast tissue enhancements, may be developed to evaluate the distribution pattern; also MRS or other adjunct imaging techniques may provide additional helpful information.

Acknowledgement This work was supported in part by NIH/NCI CA90437, CA121568 and CBCRP 9WB-0020, 14GB-0148, as well as a grant from the National Science Council in Taiwan, NSC-97-2314-B-039-031.

Open Access This article is distributed under the terms of the Creative Commons Attribution Noncommercial License which permits any noncommercial use, distribution, and reproduction in any medium, provided the original author(s) and source are credited.

References

- 1. Saslow D, Boetes C, Burke W, Harms S, Leach MO, Lehman CD, Morris E, Pisano E, Schnall M, Sener S, Smith RA, Warner E, Yaffe M, Andrews KS, Russell CA (2007) American Cancer Society guidelines for breast screening with MRI as an adjunct to mammography. CA Cancer J Clin 57:75–89. doi:10.3322/canjclin.57.2.75
- Tillman GF, Orel SG, Schnall MD (2002) Effect of breast magnetic resonance imaging on the clinical management of women with early-stage breast carcinoma. J Clin Oncol 20:3413–3423. doi:10.1200/JCO.2002.08.600
- Kuhl CK, Schrading S, Leutner CC (2005) Mammography, breast ultrasound, and magnetic resonance imaging for surveillance of women at high familial risk for breast cancer. J Clin Oncol 23:8469–8476. doi:10.1200/ JCO.2004.00.4960
- Schelfout K, Van Goethem M, Kersschot E, Colpaert C, Schelfhout AM, Leyman P, Verslegers I, Biltjes I, Van Den Haute J, Gillardin JP, Tjalma W, Van Der Auwera JC, Buytaert P, De Schepper A (2004) Contrast-enhanced MR imaging of breast lesions and effect on treatment. Eur J Surg Oncol 30:501– 507. doi:10.1016/j.ejso.2004.02.003
- 5. Kuhl CK, Schrading S, Bieling HB, Wardelmann E, Leutner CC, Koenig R, Kuhn W, Schild HH (2007) MRI for diagnosis of pure ductal carcinoma in situ: a prospective observational study. Lancet 370:485–492. doi:10.1016/S0140-6736(07)61232-X
- Bassett LW, Dhaliwal SG, Eradat J, Khan O, Farria DF, Brenner RJ, Sayre JW (2008) National trends and practices in breast MRI. Am J Roentgenol 191:332–339. doi:10.2214/ AJR.07.3207
- Zhang Y, Fukatsu H, Naganawa S, Satake H, Sato Y, Ohiwa M, Endo T, Ichihara S, Ishigaki T (2002) The role of contrast-enhanced MR mammography for determining candidates for breast conservation surgery. Breast Cancer 9:231–239. doi:10.1007/ BF02967595

- Mumtaz H, Hall-Craggs MA, Davidson T, Walmsley K, Thurell W, Kissin MW, Taylor I (1997) Staging of symptomatic primary breast cancer with MR imaging. AJR Am J Roentgenol 169:417– 424
- Boné B, Péntek Z, Perbeck L, Veress B (1997) Diagnostic accuracy of mammography and contrast-enhanced MR imaging in 238 histologically verified breast lesions. Acta Radiol 38:489–496
- Jansen SA, Fan X, Karczmar GS, Abe H, Schmidt RA, Newstead GM (2008) Differentiation between benign and malignant breast lesions detected by bilateral dynamic contrast-enhanced MRI: a sensitivity and specificity study. Magn Reson Med 59:747–754. doi:10.1002/mrm.21530
- American College of Radiology (ACR) (2003) Breast Imaging Reporting and Data System (BI-RADS) Breast Imaging Atlas. ACR, Reston
- 12. Rosen EL, Smith-Foley SA, DeMartini WB, Eby PR, Peacock S, Lehman CD (2007) BI-RADS MRI enhancement characteristics of ductal carcinoma in situ. Breast J 13:545–550. doi:10.1111/j.1524-4741.2007.00513
- Chen W, Giger ML, Bick U, Newstead GM (2006) Automatic identification and classification of characteristic kinetic curves of breast lesions on DCE-MRI. Med Phys 33:2878–2887. doi:10.1118/1.2210568
- Kinkel K, Hylton NM (2001) Challenges to interpretation of breast MRI. J Magn Reson Imaging 13:821–829. doi:10.1002/jmri.1117
- 15. Kuhl CK, Mielcareck P, Klaschik S, Leutner C, Wardelmann E, Gieseke J, Schild HH (1999) Dynamic breast MR imaging: are signal intensity time course data useful for differential diagnosis of enhancing lesions? Radiology 211:101–110
- 16. Schnall MD, Blume J, Bluemke DA, DeAngelis GA, DeBruhl N, Harms S, Heywang-Köbrunner SH, Hylton N, Kuhl CK, Pisano ED, Causer P, Schnitt SJ, Thickman D, Stelling CB, Weatherall PT, Lehman C, Gatsonis CA (2006) Diagnostic architectural and dynamic features at breast MR imaging: multicenter study. Radiology 238:42–53. doi:10.1148/ radiol.2381042117

- Piccoli CW (1997) Contrast-enhanced breast MRI: factors affecting sensitivity and specificity. Eur Radiol. 7 Suppl 5:281–288. doi:10.1007/PL00006909
- Stoutjesdijk MJ, Fütterer JJ, Boetes C, van Die LE, Jager G, Barentsz JO (2005) Variability in the description of morphologic and contrast enhancement characteristics of breast lesions on magnetic resonance imaging. Invest Radiol 40:355–362
- 19. Chan HP, Sahiner B, Helvie MA, Petrick N, Roubidoux MA, Wilson TE, Adler DD, Paramagul C, Newman JS, Sanjay-Gopal S (1999) Improvement of radiologists' characterization of mammographic masses by using computer-aided diagnosis: an ROC study. Radiology 212:817–827
- Meinel LA, Stolpen AH, Berbaum KS, Fajardo LL, Reinhardt JM (2007) Breast MRI lesion classification: improved performance of human readers with a backpropagation neural network computer-aided diagnosis (CAD) system. J Magn Reson Imaging 25:89– 95. doi:10.1002/jmri.20794
- Facius M, Renz DM, Neubauer H, Böttcher J, Gajda M, Camara O, Kaiser WA (2007) Characteristics of ductal carcinoma in situ in magnetic resonance imaging. Clin Imaging 31:394– 400. doi:10.1016/j. clinimag.2007.04.030
 Raza S, Vallejo M, Chikarmane SA,
- Raza S, Vallejo M, Chikarmane SA, Birdwell RL (2008) Pure ductal carcinoma in situ: a range of MRI features. AJR Am J Roentgenol 191:689–699. doi:10.2214/AJR.07.3779
- 23. van den Bosch MA, Daniel BL, Mariano MN, Nowels KN, Birdwell RL, Fong KJ, Desmond PS, Plevritis S, Stables LA, Zakhour M, Herfkens RJ, Ikeda DM (2005) Magnetic resonance imaging characteristics of fibrocystic change of the breast. Invest Radiol. 40:436–441
- 24. Wedegärtner U, Bick U, Wörtler K, Rummeny E, Bongartz G (2001) Differentiation between benign and malignant findings on MR-mammography: usefulness of morphological criteria. Eur Radiol 11:1645–1650. doi:10.1007/s003300100885

- 25. Jansen SA, Fan X, Karczmar GS, Abe H, Schmidt RA, Giger M, Newstead GM (2008) DCEMRI of breast lesions: is kinetic analysis equally effective for both mass and nonmass-like enhancement. Med Phys 35:3102–3109. doi:10.1118/1.2936220
- 26. Goto M, Ito H, Akazawa K, Kubota T, Kizu O, Yamada K, Nishimura T (2007) Diagnosis of breast tumors by contrast-enhanced MR imaging: comparison between the diagnostic performance of dynamic enhancement patterns and morphologic features. J Magn Reson Imaging 25:104–112. doi:10.1002/jmri.20812
- Gibbs P, Turnbull LW (2003) Textural analysis of contrast-enhanced MR images of the breast. Magn Reson Med 50:92–98. doi:10.1002/mrm.10496
- Gilhuijs KG, Giger ML, Bick U (1998) Computerized analysis of breast lesions in three dimensions using dynamic magnetic-resonance imaging. Med Phys 25:1647–1654. doi:10.1118/1.598345
- 29. Nie K, Chen JH, Yu HJ, Chu Y, Nalcioglu O, Su MY (2008) Quantitative analysis of lesion morphology and texture features for diagnostic prediction in breast MRI. Acad Radiol 15:1513–1525. doi:10.1016/j. acra.2008.06.005
- Haralick RM, Shanmugam K, Dinstein I (1973) Texture features for image classification. IEEE Trans SMC 3:610–621. doi:10.1109/TSMC.1973.4309314
- 31. Mussurakis S, Buckley DL, Horsman A (1997) Dynamic MRI of invasive breast cancer: assessment of three region-of-interest analysis methods. J Comput Assist Tomogr 21:431–438
- Chen W, Giger ML, Lan L, Bick U (2004) Computerized interpretation of breast MRI: investigation of enhancement-variance dynamics. Med Phys 31:1076–1082. doi:10.1118/1.1695652
- Chen W, Giger ML, Bick U (2006) A fuzzy c-means (FCM)-based approach for computerized segmentation of breast lesions in dynamic contrastenhanced MR images. Acad Radiol 13:63–72. doi:10.1016/j. acra.2005.08.035

- 34. Chen W, Giger ML, Li H, Bick U, Newstead GM (2007) Volumetric texture analysis of breast lesions on contrast-enhanced magnetic resonance images. Magn Reson Med 58:562–571. doi:10.1002/mrm.21347
- 35. Liney GP, Sreenivas M, Gibbs P, Garcia-Alvarez R, Turnbull LW (2006) Breast lesion analysis of shape technique: semiautomated vs manual morphological description. J Magn Reson Imaging 23:493–498. doi:10.1002/ jmri.20541
- 36. Szabó BK, Wiberg MK, Boné B, Aspelin P (2004) Application of artificial neural networks to the analysis of dynamic MR imaging features of the breast. Eur Radiol 14:1217–1225. doi:10.1007/s00330-004-2280-x
- Leinsinger G, Schlossbauer T, Scherr M, Lange O, Reiser M, Wismüller A (2006) Cluster analysis of signal-intensity time course in dynamic breast MRI: does unsupervised vector quantization help to evaluate small mammographic lesions? Eur Radiol 16:1138–1146. doi:10.1007/s00330-005-0053-936
- 38. Kuhl CK (2007) The current status of breast MR imaging. pt I. choice of technique, image interpretation, diagnostic accuracy, and transfer to clinical practice. Radiology 244:356–378. doi:10.1148/radiol.2442051620
- Kuhl CK (2006) Concepts for differential diagnosis in breast MR imaging. Magn Reson Imaging Clin N Am 14:305–328. doi:10.1016/j. mric.2006.07.002
- Liberman L, Morris EA, Dershaw DD, Abramson AF, Tan LK (2003) Ductal enhancement on MR imaging of the breast. AJR Am J Roentgenol 181:519– 525
- 41. Liberman L, Morris EA, Lee MJ, Kaplan JB, LaTrenta LR, Menell JH, Abramson AF, Dashnaw SM, Ballon DJ, Dershaw DD (2002) Breast lesions detected on MR imaging: features and positive predictive value. AJR Am J Roentgenol 179:171–178
- 42. Tozaki M, Igarashi T, Fukuda K (2006) Breast MRI using the VIBE sequence: clustered ring enhancement in the differential diagnosis of lesions showing non-masslike enhancement. AJR Am J Roentgenol 187:313–321. doi:10.2214/AJR.05.0881

- 43. Tozaki M, Fukuda K (2006) Highspatial-resolution MRI of non mass like breast lesions: interpretation model based on BIRADS MRI descriptors. AJR Am J Roentgenol 187:330–337. doi:10.2214/AJR.05.0998
- Orel SG, Mednonca MH, Reynolds C, Schnall MD, Solin LJ, Sullivan DC (1997) MR imaging of ductal carcinoma in situ. Radiology 202:413–420
- 45. Kriege M, Brekelmans CT, Boetes C, Besnard PE, Zonderland HM, Obdeijn IM, Manoliu RA, Kok T, Peterse H, Tilanus-Linthorst MM, Muller SH, Meijer S, Oosterwijk JC, Beex LV, Tollenaar RA, de Koning HJ, Rutgers EJ, Klijn JG, Magnetic Resonance Imaging Screening Study Group (2004) Efficacy of MRI and mammography for breast-cancer screening in women with a familial or genetic predisposition. N Engl J Med 351:427–437
- 46. Schmitz AC, Peters NH, Veldhuis WB et al (2008) Contrast-enhanced 3.0-T breast MRI for characterization of breast lesions: increased specificity by using vascular maps. Eur. Radiol. 18:355–364. doi:10.1007/s00330-007-0766-z
- 47. Veltman J, Stoutjesdijk M, Mann R et al (2008) Contrast-enhanced magnetic resonance imaging of the breast: the value of pharmacokinetic parameters derived from fast dynamic imaging during initial enhancement in classifying lesions. Eur Radiol 18:1123–1133. doi:10.1007/s00330-008-0870-8
- Bartella L, Thakur SB, Morris EA, Dershaw DD, Huang W, Chough E, Cruz MC, Liberman L (2007) Enhancing nonmass lesions in the breast: evaluation with proton (1 H) MR spectroscopy. Radiology 245:80–87. doi:10.1148/radiol.2451061639
 Mann RM, Kuhl CK, Kinkel K, Boetes
- 49. Mann RM, Kuhl CK, Kinkel K, Boetes C (2008) Breast MRI: guidelines from the European Society of Breast Imaging. Eur Radiol 18:1307–1318. doi:10.1007/s00330-008-0863-7
- Neri E (2007) Image processing in radiology: current applications.
 Springer-Verlag, New York