

## Erratum to: Snowstorm testes

Eduardo Kaiser Ururahy Nunes Fonseca <sup>1</sup>, Fernando Ide Yamauchi,<sup>1,2</sup>  
Leonardo Lima Borges,<sup>3,4</sup> Miguel José Francisco Neto,<sup>1</sup> Ronaldo Hueb Baroni<sup>1</sup>

<sup>1</sup>Imaging Department, Hospital Israelita Albert Einstein, Av. Albert Einstein, 627, São Paulo 05652-901, Brazil

<sup>2</sup>INRAD, HC-FMUSP, R. Dr. Ovidio Pires de Campos, 75, São Paulo 05403-010, Brazil

<sup>3</sup>Urology Department, Hospital Israelita Albert Einstein, Av. Albert Einstein, 627, São Paulo 05652-901, Brazil

<sup>4</sup>Instituto do Câncer do Estado de São Paulo (ICESP) - FMUSP, Av. Dr. Arnaldo, 251, São Paulo 01246-000, Brazil

### Erratum to:Abdom Radiol (2017) DOI: 10.1007/s00261-017-1110-y

In the published version of this article Figs. 1 and 2 were interchanged. The correct images are as follows:



Fig. 1. Falling snow. Downloaded from <https://pixabay.com/en/blizzard-snow-flurry-snowflakes-91900/>.

The online version of the original article can be found under doi:  
[10.1007/s00261-017-1110-y](https://doi.org/10.1007/s00261-017-1110-y).

Correspondence to: Eduardo Kaiser Ururahy Nunes Fonseca; email:  
edukaiser\_unf@hotmail.com



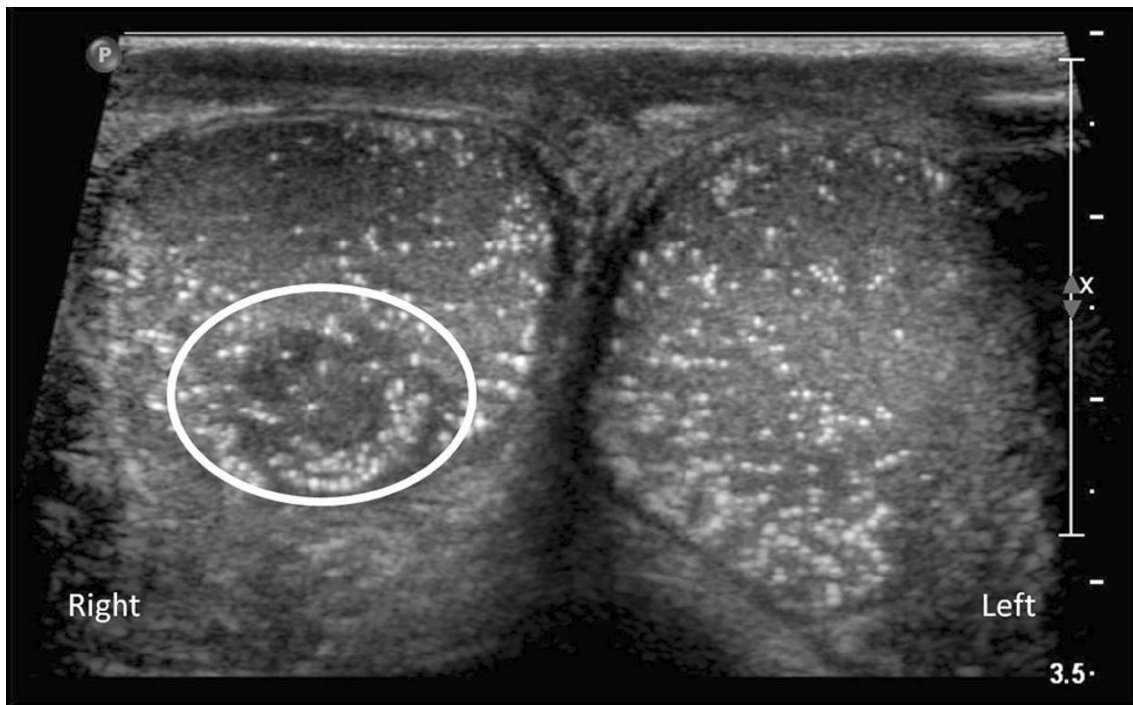

**Fig. 2.** Ultrasonography in transverse view showing innumerable tiny echogenic foci scattered within the parenchyma of both testes, producing “snowstorm testes.” A hypoechoic

nodule (*circle*) is seen in the *right* testicle, proven at pathology to be a seminoma.