CORRECTION



Correction to: Multiple cardiovascular involvements in Behçet's disease: unique utility of ¹⁸F-FDG PET/CT in diagnosis and follow-up

Xiao-Ying Xi¹ · Wei Gao² · Xiao-Juan Guo³ · Wei Jiang² · Yuan-Hua Yang⁴ · Juan-Ni Gong⁴ · Min-Fu Yang¹

Published online: 27 June 2019

© Springer-Verlag GmbH Germany, part of Springer Nature 2019

Correction to: European Journal of Nuclear Medicine and Molecular Imaging

https://doi.org/10.1007/s00259-019-04365-w

Figure c of the original version of this article was not converted properly. The correct figure is presented here.

Pre-therapy Post-therapy

| Pre-therapy | Post-therapy | Post-ther

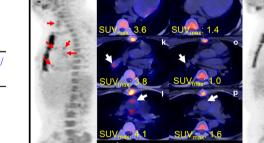

Pre-therapy

Post-therapy

8.0

The online version of the original article can be found at https://doi.org/ 10.1007/s00259-019-04365-w

- ✓ Juan-Ni Gong juannigong2018@126.com
- Min-Fu Yang minfuyang@126.com
- Department of Nuclear Medicine, Beijing Chaoyang Hospital, Capital Medical University, 8th Gongtinanlu Rd, Chaoyang District, Beijing 100020, China
- Department of Ultrasound, Beijing Chaoyang Hospital, Capital Medical University, Beijing, China
- Department of Radiology, Beijing Chaoyang Hospital, Capital Medical University, Beijing, China
- Department of Respiratory and Critical Care, Beijing Chaoyang Hospital, Capital Medical University, 8th Gongtinanlu Rd, Chaoyang District, Beijing 100020, China

The original article has been corrected.

Publisher's note Springer Nature remains neutral with regard to jurisdictional claims in published maps and institutional affiliations.

