#### SCIENTIFIC ARTICLE



# Increased sagittal diameter of the vertebral arch aids in diagnosis of lumbar spondylolysis

Shi-Zheng Chen<sup>1,2,3</sup> • An-Ni Tong<sup>3</sup> • He-Hu Tang<sup>1,2</sup> • Zhen Lv<sup>1,2</sup> • Shu-Jia Liu<sup>1,2</sup> • Jie-Sheng Liu<sup>1,2</sup> • Jun-Wei Zhang<sup>1,2,3</sup>

Received: 26 August 2020 / Revised: 19 October 2020 / Accepted: 20 October 2020 / Published online: 28 October 2020 (© The Author(s) 2020

#### Abstract

Objective To identify a diagnostic indicator of lumbar spondylolysis visible in plain X-ray films.

**Methods** One hundred and seventy-two patients with low back pain who received X-ray and computerized tomography (CT) examinations were identified and studied. They were divided into three groups: the spondylosis without spondylolisthesis (SWS) group, comprising 67 patients with bilateral pars interarticularis defects at L5 and without spondylolisthesis, the isthmic spondylolisthesis (IS) group, comprising 74 patients with L5/S1 spondylolisthesis and bilateral L5 pars interarticularis defects, and the control group, comprising 31 patients with low back pain but without spondylolysis. The sagittal diameters of the vertebral arch (SDVAs) of L4 and L5 were measured in lateral X-ray image, and the differences in SDVA between L4 and L5 (DSL4-5) in each case were calculated and analyzed.

**Results** There were no significant differences in demographic characteristics among the three groups. In the SWS and IS groups, the SDVA of L5 was significantly longer than the SDVA of L4 (p < 0.001), whereas no significant difference found in the control group (p > 0.05). DSL4-5, in which the SDVA of L4 was subtracted from the SDVA of L5, significantly differed among the three groups (p < 0.001), and the normal threshold was provisionally determined to be 1.55 mm.

**Conclusions** In bilateral L5 spondylolysis, the SDVA of L5 is wider than the SDVA of L4, and this difference is greater in isthmic spondylolisthesis. This sign in lateral X-rays may provide a simple and convenient aid for the diagnosis of spondylolysis.

Keywords Spondylolysis · Lumbar vertebrae · X-rays

#### Abbreviations

| L4      | Lumbar 4  |
|---------|---|
| SDVA    | Sagittal diameter of the vertebral arch           |
| D S L 4 | -Difference in SDVA between L4 and L5, calculated |
| 5       | by subtracting SDVA of L4 from the SDVA of L5     |
| PID     | Pars interarticularis defect                      |
| IS      | Isthmic spondylolisthesis                         |
| SWS     | Spondylosis without spondylolisthesis             |
| LBP     | Low back pain                                     |
| CT      | Computerized tomography                           |
|         |   |

☑ Jun-Wei Zhang 13910158172@163.com

# Introduction

Spondylolysis, derived from the Greek words spondylos (vertebra) and lysis (defect) [1-3], is defined as a unilateral or bilateral defect or abnormality of the pars interarticularis and surrounding lamina and pedicle. Approximately 80% of patients with spondylolysis are asymptomatic, and the defect is found incidentally. Spondylolysis can be a cause of low back pain (LBP) in children, adolescents, and adults, arising on hyperextension and worsening with activity [4]. In clinical practice, a considerable number of people with LBP receive outpatient treatment. Among them, patients with spondylolysis complain of hamstring tightness and/or neurologic symptoms such as occasional pain radiating to the buttocks or proximal lower extremities [5]. After physical examination, physicians often order a lumbar X-ray as the primary imaging test. This test may provide direct or indirect evidence of structural lesions in the lumbar spine. If a deformity is found in the X-rays, such as narrowing of the intervertebral space, spondylolysis, or osteoporosis, a diagnosis can be

<sup>&</sup>lt;sup>1</sup> Department of Spine and Spinal Cord Surgery, China Rehabilitation Research Center, Beijing, China

<sup>&</sup>lt;sup>2</sup> Department of Orthopedic Surgery, Capital Medical University, Beijing, China

<sup>&</sup>lt;sup>3</sup> Faculty of Rehabilitation Medicine, Capital Medical University, Beijing, China

made. Unfortunately, these signs may be absent, and pars interarticularis defects (PID) are often difficult to see in Xrays, especially if there is no spondylolisthesis, in which case the patients are likely to be scheduled for further imaging, such as CT and MRI. However, in some facilities, no such devices may be available, or these tests may not be possible for cost-effectiveness reasons. Therefore, physicians are advised to review the plain X-ray film again, particularly the lateral view, because a sign of lumbar spondylolysis may be present on plain X-ray film. The aim of our study was to identify a diagnostic indicator of lumbar spondylolysis visible on plain X-ray films.

## Materials and methods

## **Study participants**

Clinical materials, including X-rays and CT images of patients with LBP who visited our outpatient department between February 2012 and December 2017, were collected and reviewed. The inclusion criteria required the outline of the posterior wall and the spinous process of the L4 and L5 vertebrae to be accurately identifiable, and spondylolysis was diagnosed by using CT scans. Cases with vertebral fracture, spinal deformity, tumor, infection, rheumatism, metabolic disease, or radiographs of poor quality were excluded. One hundred and seventy-two patients were included and divided into three groups. Sixtyseven patients (36 males and 31 females; age, median  $\pm$  interquartile range,  $47.0 \pm 17.0$  years) with bilateral pars interarticularis defects (PID) only at L5, but without spondylolisthesis, were placed in the spondylosis without spondylolisthesis (SWS) group; 74 patients (38 males and 36 females; age:  $54.0 \pm 18.5$  years) with L5/S1 spondylolisthesis and bilateral L5 PID were placed in the isthmic spondylolisthesis (IS) group and 31 patients (19 males and 12 females, age:  $58.0 \pm$ 26.0 years) with LBP but no abnormalities in lumbar spine images were classified as the control group (Table 1).

## **Radiological assessment**

Synapse 3.2.1 (FUJIFILM MEDICAL SYSTEM, USA, Inc.) software was used to view and measure the images. First, the plain X-ray and CT images were carefully scrutinized to confirm the diagnosis and grouping of the patients. Then in the lateral view of the lumbar X-rays, for L4 or L5, the midpoint of the posterior vertebral wall was marked as A. The point at the root of the corresponding spinous process, on the outer line of the lamina and closest to point A, was marked as B. The AB distance was defined as the sagittal diameter of the vertebral arch (SDVA). Care was taken to select point B, which is the closest point to A on the ventral side of the spinous cancellous bone, rather than point C on the ventral side of the lamina. AC is well known to represent the median sagittal diameter of the spinal canal. However, in such images, point C is usually difficult to find, whereas point B is much clearer (Figs. 1 and 2). For each participant, the SDVAs of L4 and L5 were measured, and the differences between the SDVAs of L4 and L5 were calculated by subtracting the SDVA of L4 from the SDVA of L5; this difference is denoted DSL4-5. Two physicians measured the film for each patient separately, and the mean of the two measurements was used as the value in each case. To demonstrate the contribution of DSL4-5 to the diagnosis of spondylolysis, we reviewed all the images once more, then divided the patients into two groups on the basis of L4 bilateral PID being directly seen or not seen on the plain X-ray films.

#### **Statistical analysis**

The intraclass coefficient was used to analyze the repeatability between the two physicians' measurements. Pearson's Chisquare test was applied to compare the sex of the participants, and the Kruskal-Wallis test was used to compare the age, SDVA-L4, SDVA-L5, and DSL4-5 among groups. Wilcoxon rank sum test was used to investigate the differences in the SDVA of L4 and the SDVA of L5 among groups.

| Group   | п  | Sex<br>Male              | Female | Age (year)               | SDVA (mm)<br>L4          | L5                        | DSL4-5 (mm)               |  |  |
|---------|----|--------------------------|--------|--------------------------|--------------------------|---------------------------|---------------------------|--|--|
| SWS     | 67 | 36                       | 31     | $47.0\pm17.0$            | $22.76\pm3.61$           | $28.08\pm9.70$            | $5.60\pm9.00$             |  |  |
| IS      | 74 | 38                       | 36     | $54.0\pm18.5$            | $22.84\pm2.69$           | $34.37\pm7.07$            | $10.80\pm 6.15$           |  |  |
| Control | 31 | 19                       | 12     | $58.0\pm26.0$            | $23.62\pm1.87$           | $23.45\pm2.18$            | $0.10\pm0.50$             |  |  |
| Р       |    | $p > 0.05 \ (p = 0.646)$ |        | $p > 0.05 \ (p = 0.059)$ | $p > 0.05 \ (p = 0.176)$ | $p < 0.05 \; (p < 0.001)$ | $p < 0.05 \; (p < 0.001)$ |  |  |

 Table 1
 Characteristics of patients with spondylolysis and normal participants

Continuous variables are presented as median  $\pm$  interquartile range

SWS spondylolysis without spondylolisthesis, IS isthmic spondylolisthesis, SDVA sagittal diameter of the vertebral arch, DSL4-5 difference between the SDVAs of L4 and L5, calculated by subtracting the SDVA of L4 from the SDVA of L5

Fig. 1 Images of the spondylolysis and control groups, and measurement of the sagittal diameter of the vertebral arch (SDVA) on radiographs. a X-ray from the spondylosis without spondylolisthesis (SWS) group. b X-ray from the isthmic spondylolisthesis (IS) group; c Xray from the control group. d, e Measurement of the sagittal diameter of the vertebral arch (SDVA). A: the midpoint of the posterior vertebral wall, B: the point at the root of the corresponding spinous process, on the outer line of the lamina, closest to point A

ROC curve analysis was performed to assess the accuracy of the new measurement method and to provide a possible threshold. P < 0.05 was considered statistically significant.

# Results

There was no difference in sex and age among the three groups (p > 0.05; Table 1).

In the SWS, IS, and control groups, the average SDVA of L4 was  $22.76 \pm 3.61$  mm,  $22.84 \pm 2.69$  mm, and  $23.62 \pm 1.87$  mm, respectively, whereas that of L5 was  $28.08 \pm 9.70$  mm,  $34.37 \pm 7.07$  mm, and  $23.45 \pm 2.18$  mm, respectively, and the DSL4-5 was  $5.60 \pm 9.00$  mm,  $10.80 \pm 6.15$  mm, and  $0.10 \pm 0.50$  mm, respectively (Table 1). There were statistically significant differences in the SDVA of L5 and DSL4-5 among the three groups (p < 0.001), but no significant difference in

the SDVA of L4 (p > 0.05). Regarding intra group differences, the L4 and L5 difference in the IS group was largest, followed by the SWS group, and there was no significant difference between L4 and L5 in the control group.

Seventy (49.6%) of 141 patients in the SWS and IS groups were able to be diagnosed by direct evidence of PID on the plain X-ray radiographs. Among the remaining 71 cases, 60 were found to have a significant enlargement of DSL4-5 (Fig. 3).

The inter-observer reliability of the image measurements was high (ICC = 0.966, CI: 0.955-0.975), and the area under the ROC curve was 0.907 (Fig. 4). The cut-off value found by using the Youden index showed high sensitivity (0.858) and specificity (1.0). The threshold of DSL4-5 was determined to be 1.55 mm by analysis of the ROC curve. One hundred and twenty-one cases (85.8%) in all 141 patients with spondylolysis and 50 patients (74.6%) in the SWS group were

**Fig. 2** Illustration of key points in SDVA measurement. Selecting B as the closest point to A on the ventral side of the spinous cancellous bone. AC represents the median sagittal diameter of the spinal canal

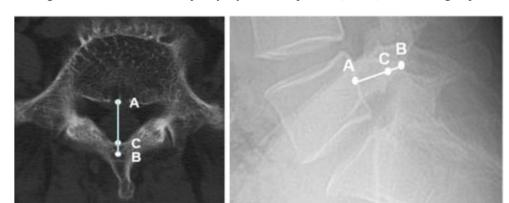

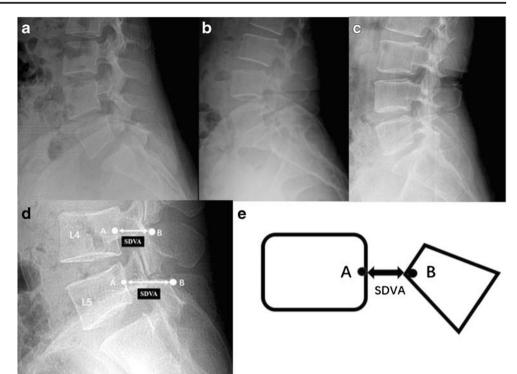

**Fig. 3** Diagnosis of spondylolysis by using plain Xray film and DSL4-5; 85% of the patients with no direct evidence of PID on the lateral view showed abnormal DSL4-5, which led to the diagnosis of spondylolysis

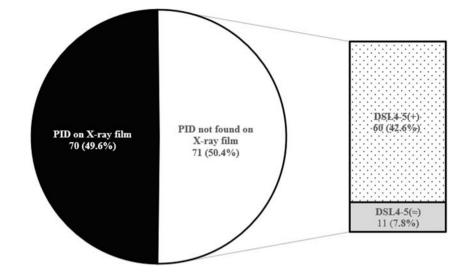

able to be diagnosed with PID by using DLS4-5 and this threshold.

# Discussion

Approximately 25% of patients with lumbar spondylolysis have low back pain or sciatica because of muscular and ligamentous strain, facet degeneration, spinal or foraminal stenosis, and associated disk degeneration or herniation [6, 7]. Isthmic spondylolysis is multifactorial in nature. Masharawi has grouped the factors into four clusters: anatomic, according to the size and shape of the vertebrae [8];

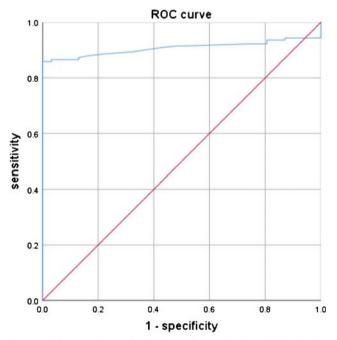

Fig. 4 ROC curve of the DSL4-5 diagnosis model of spondylolysis. The large area under the ROC curve indicates the high accuracy of our method

developmental, congenital, or hereditary [9]; spinal alignment [10]; and activity, stress intensity, and movement [10, 11]. The determinants of whether lumbar spondylolysis will develop into LBP or spondylolisthesis are not well understood. Early detection and therapy for isthmus defects may prevent the progression of spondylolysis, and helping patients avoid surgical interventions such as arthrodesis or direct pars repair is important [12].

Diagnosis of spondylolysis is mainly established by imaging of the spine, such as through X-ray, CT, single-photon emission computed tomography (SPECT), or MRI. The most common examination is X-ray imaging. Amato et al. have reported that diagnosing spondylolysis by X-ray anterolateral and bilateral oblique films is sufficient, with a diagnosis rate of 96.5% on the basis of five views (anteroposterior, lateral, 45° right and left oblique views, and collimated lateral views) [13]. The "collar" of a "Scottish dog" which represents lysis in the pars on the oblique radiographic views of the spine is thought to constitute evidence for diagnosis. Plain films are also useful to detect other anomalies of the vertebra and surrounding structures, such as spondylolisthesis, scoliosis, and spina bifida [14]. CT allows for visualization of more details of vertebral morphology and has been found to be the most accurate method for detecting the course and the extent of pars defects, with a sensitivity of 90% [15-17]. MRI, which causes little harm because of the lack of ionizing radiation, is a valuable tool for early diagnosis of spondylolytic lesions and for patients with neurological deficits. Although CT, SPECT, and MRI may provide greater diagnostic accuracy, some hospitals are unable to complete these examinations because of a lack of imaging equipment. Furthermore, CT and SPECT should be carefully used, particularly in children and adolescents, because of radiation exposure [15]. Because a plain X-ray film was usually already available before we decided to use CT to confirm our assessments, scrutinizing the film was a good alternative to ordering a CT or MRI.

Plain film is not only the first choice in initial diagnosis but can be easily performed by almost every hospital or clinic, thus greatly reducing the equipment requirements. Miller et al. have noted that there is no significant difference between AP and lateral views versus additional oblique views in the sensitivity of spondylolysis diagnosis (78% vs. 72%, p = 0.39) [15]. Therefore, this method enables the most economical use of medical resources; making the diagnosis on the basis of only by AP and lateral radiographs is also safest and most ideal for patients. Though Amato et al. have reported that 80% of spondylolysis cases can be observed by AP and lateral radiography [13], other studies have improved the diagnose rate by measuring on AP or lateral view. For example, G. Ravichandran has reported that using the position of adjacent spinous processes on AP radiographs can be used to diagnose spondylolysis, because its spinous processes may deviate from the midline or rotate [18]. D. Bryk et al. have reported a spinous process step-off sign, in which the process sequence is no longer smooth, and there is a step-like change in lateral view [19]. H. Saraste et al. have reported that the ratio of posterior to anterior height of L5 vertebral body is smaller in spondylolysis and spondylolisthesis [20]. Jin Yin et al. have suggested that an increase in pelvic incidence (PI) and a decrease in the sacral table angle (STA) might indicate spondylolysis [21]. Our study provides a simple diagnostic method from lateral plain film; this method is similar to the wide-canal sign in MRI [22]. The use of DSL4-5 may facilitate rapid diagnosis of spondylolysis.

According to clinical anatomy studies, greater inter-facet distance and lordosis [8], more frontally oriented lower lumbar facets [9], wider and longer vertebrae body dimensions, a relatively longer spinous process, longer isthmus and lamina, a longer and larger vertebral canal ("spinous process step-off sign" [19] or "wide-canal sign" [22]) and a more lordotic vertebrae body [9, 11] can be found in spondylolysis. In particular, an elongated isthmus [10] and isolated posterior element subluxation [11] in spondylolysis may explain why the SDVA of L5 was longer than that of L4 in our study. The absolute value of SDVA was not recommended as a diagnostic criterion because it was likely to be influenced by factors such as race, age, BMI, and sex. DSL4-5, the difference between the adjacent segments within an individual, which effectively avoids the influence of the abovementioned factors, was thus used in the present study.

The normal resolution of the human eye is 1 arc min, which means that a physician can distinguish two points 0.1 mm apart on a screen 30 cm away [23]. Hence, the difference of 1.55 mm can easily be recognized by the naked eye. In this study, though only 49.6% of SWS and IS cases could be diagnosed by observation of the isthmus on lateral radiographs, the diagnostic efficiency was then improved by examination of DSL4-5 (Fig. 4). Therefore, relatively accurate diagnosis of lumbar spondylolysis and isthmic spondylolisthesis

could be achieved by using a single plain X-ray image. The diagnostic procedure was simple and did not require complex imaging examinations or calculations. The emphasis of this study was on how to improve the diagnosis of lumbar spondylosis when only a plain A-P and lateral views of X-ray are taken, as is often done in most hospitals or clinics. The "Scottish dog" sign may have high accuracy in diagnosing spondylolysis but requires an oblique film to additionally be taken. Thus, the two signs could not be compared directly. However, such a comparison would be an interesting topic worthy of further study.

In summary, in patients with bilateral spondylolysis at L5, the SDVA was greater in L5 than L4, and this difference was easily identifiable in lateral X-ray views. This finding indicated the separation of the spinous process and vertebral body, as if they are saying good bye to each other. This sign may provide a simple and convenient way to diagnose spondylolysis.

**Funding** This study was funded by the National Key Research and Development Program (No. 2018YFC2002600 and No. 2019YFB1312505).

#### **Compliance with ethical standards**

**Ethical approval** This study was approved by the Medical Ethics Committee of the China Rehabilitation Research Center, Beijing, China. All procedures performed in studies involving human participants were in accordance with the ethical standards of the institutional and national research committee and with the 1964 Helsinki declaration and its later amendments or comparable ethical standards.

**Conflict of interest** The authors declare that they have no conflict of interest.

**Open Access** This article is licensed under a Creative Commons Attribution 4.0 International License, which permits use, sharing, adaptation, distribution and reproduction in any medium or format, as long as you give appropriate credit to the original author(s) and the source, provide a link to the Creative Commons licence, and indicate if changes were made. The images or other third party material in this article are included in the article's Creative Commons licence, unless indicated otherwise in a credit line to the material. If material is not included in the article's Creative Commons licence and your intended use is not permitted by statutory regulation or exceeds the permitted use, you will need to obtain permission directly from the copyright holder. To view a copy of this licence, visit http://creativecommons.org/licenses/by/4.0/.

### References

- Lawrence KJ, Elser T, Stromberg R. Lumbar spondylolysis in the adolescent athlete. Phys Ther Sport. 2016;20:56–60.
- Leone A, Cianfoni A, Cerase A, Magarelli N, Bonomo L. Lumbar spondylolysis: a review. Skelet Radiol. 2011;40(6):683–700.
- Herman MJ, Pizzutillo PD. Spondylolysis and spondylolisthesis in the child and adolescent: a new classification. Clin Orthop Relat Res. 2005;434:46–54.

- 4. Austevoll IM, Hermansen E, Fagerland M, et al. Decompression alone versus decompression with instrumental fusion the NORDSTEN degenerative spondylolisthesis trial (NORDSTEN-DS); study protocol for a randomized controlled trial. BMC Musculoskelet Disord. 2019;20(1):7.
- Nielsen E, Andras LM, Skaggs DL. Diagnosis of spondylolysis and spondylolisthesis is delayed six months after seeing nonorthopedic providers sidsmasnp. Spine Deform. 2018;6(3):263–6.
- Wiltse LL. The effect of the common anomalies of the lumbar spine upon disc degeneration and low back pain. Orthop Clin North Am. 1971;2:569–82.
- Rauch RA, Jinkins JR. Lumbosacral spondylolisthesis associated with spondylolysis. Neuroimaging Clin North Am. 1993;3:543–5.
- Chung SB, Lee SJ, Hoon K, et al. Significance of interfacet distance, facet joint orientation, and lumbar lordosis in spondylolysis. Clin Anat. 2012;25(3):391–7.
- Masharawi YM, Najenson DA, Steinberg N, et al. Lumbar facet orientation in spondylolysis: a skeletal study. Spine (Phila Pa 1976). 2007;32(6):E176–80.
- MASHARAWI Y. Lumbar shape characterizations of the neural arch and vertebral body in spondylolysis: a comparative skeletal study. sacss. Clin Anat. 2012;25(2):224–30. https://doi.org/10. 1002/ca.21203.
- Ulmer JL, Mathews VP, Elster AD, King JC. Lumbar spondylolysis without spondylolisthesis: recognitions of isolated posterior element subluxation on sagittal MR. AJNR Am J Neuroradiol. 1995;16(7):1393–8.
- Lim MR, Yoon SC, Green DW. Symptomatic spondylolysis: diagnosis and treatment. Curr Opin Pediatr. 2004;16(1):37–46.
- Amato M, Totty WG, Gilula LA. Spondylolysis of the lumbar spine: demonstration of defects and laminal fragmentation. Radiology. 1984;153(3):627–9.
- 14. Patel DR, Kinsella E. Evaluation and management of lower back pain in young athletes. Transl Pediatr. 2017;6(3):225–35.

- Miller R, Beck NA, Sampson NR, Zhu X, Flynn JM, Drummond D. Imaging modalities for low back pain in children: a review of spondylosis and undiagnosed mechanical back pain. J Pediatr Orthop. 2013;33(3):282–8.
- Viana SL, Viana MA, de Alencar EL. Atypical, unusual, and misleading imaging presentations of spondylolysis. Skelet Radiol. 2015;44(9):1253–62.
- Kalichman L, Kim DH, Li L, Guermazi A, Berkin V, Hunter DJ. Spondylolysis and spondylolisthesis: prevalence and association with low back pain in the adult community-based population. Spine (Phila Pa 1976). 2009;34(2):199–205.
- Ravichandran G. A radiologic sign in spondylolisthesis. AJR Am J Roentgenol. 1980;134(1):113–7.
- Bryk D, Rosenkranz W. True spondylolisthesis and pseudospondylolisthesis: the spinous process sign. Can Assoc Radiol J. 1969;20:53–6.
- Saraste H. Long-term clinical and radiological follow-up of spondylolysis and spondylolisthesis. J Pediatr Orthop. 1987;7(6): 631–8.
- 21. Yin J, Peng BG, Li YC, et al. Differences of sagittal lumbosacral parameters between patient with lumbar spondylolysis and normal adults. Chin Med J. 2016;129(10):1166–70.
- 22. Ulmer JL, Elster AD, Mathews VP, King JC. Distinction between degenerative and isthmic spondylolisthesis on sagittal MR images: importance of increased anteroposterior diameter of the spinal canal (wide canal sign). AJR Am J Roentgenol. 1994;163(2):411–6.
- International Standard. Ophthalmic optics-visual acuity testingstandard and clinical optotypes and their presentation. ISO. 2017;8596:2017(E).

Publisher's note Springer Nature remains neutral with regard to jurisdictional claims in published maps and institutional affiliations.