## **CASE REPORT**

**Open Access** 



# Successful management of gastric remnant necrosis after proximal gastrectomy using a double elementary diet tube: a case report

Atsushi Gakuhara<sup>\*</sup>, Shuichi Fukuda, Tomoyuki Tsujimoto, Hideo Tomihara, Katsuya Ohta, Kotaro Kitani, Kazuhiko Hashimoto, Hajime Ishikawa, Jin-ichi Hida and Masao Yukawa

## Abstract

**Background:** The stomach has many incoming vessels and is resistant to ischemia due to the rich microvascular network within its submucosal layer. Although reports of gastric remnant necrosis after gastrectomy have been rare, mortality rates remain substantially high when present. A double elementary diet (W-ED) tube, which can be used for both enteral feeding and gastrointestinal tract decompression, has been developed for anastomotic leakage and postoperative nutritional management after upper gastrointestinal surgery. The current report presents a case of gastric remnant necrosis after proximal gastrectomy that was successfully managed through conservative treatment with a W-ED tube.

**Case presentation:** A 73-year-old male was referred to our hospital for an additional resection after endoscopic submucosal dissection (ESD) for gastric cancer. Endoscopic findings showed an ESD scar on the posterior wall of the upper portion of the stomach, while computed tomography (CT) showed no obvious regional lymph node enlargement and distant metastases. The patient subsequently underwent laparoscopic proximal gastrectomy and esophagogastrostomy but developed candidemia on postoperative day 7. On postoperative day 14, endoscopy revealed gastric ischemic changes around the anastomotic site, suggesting that the patient's candidemia developed due to gastric necrosis. His vital signs remained normal, while the gastric remnant ischemia was localized. Given that surgery in the presence of candidemia was considered extremely risky, conservative treatment was elected. A W-ED tube was placed nasally, after which enteral feeding was initiated along with gastrointestinal tract decompression. Although the patient subsequently developed anastomotic leakage due to gastric remnant necrosis, local control was achieved and conservative treatment was continued. On postoperative day 52, healing of the gastric remnant necrosis and anastomotic leakage was confirmed, after which the patient started drinking water. Although balloon dilation was required due to anastomotic stenosis, the patient was able to resume oral intake and was discharged on postoperative day 88.

**Conclusions:** Herein, we present our experience with a case of gastric remnant necrosis after proximal gastrectomy, wherein conservative management was achieved using a W-ED tube. In cases involving high operative risk, the management should be mindful of gastric remnant necrosis as a post-gastrectomy complication.

Keywords: Proximal gastrectomy, Gastric remnant necrosis, Double elementary diet tube, Conservative treatment

## Background

\*Correspondence: agakuhara@gmail.com Department of Gastroenterological Surgery, Kindai University Nara Hospital, 1248-1, Otoda-cho, Ikoma, Nara 630-0293, Japan



The stomach has numerous incoming vessels and is resistant to ischemia due to the rich microvascular network in its submucosal region [1, 2]. Although reports of gastric remnant necrosis after gastrectomy have been

© The Author(s) 2020. **Open Access** This article is licensed under a Creative Commons Attribution 4.0 International License, which permits use, sharing, adaptation, distribution and reproduction in any medium or format, as long as you give appropriate credit to the original author(s) and the source, provide a link to the Creative Commons licence, and indicate if changes were made. The images or other third party material in this article are included in the article's Creative Commons licence, unless indicated otherwise in a credit line to the material. If material is not included in the article's Creative Commons licence and your intended use is not permitted by statutory regulation or exceeds the permitted use, you will need to obtain permission directly from the copyright holder. To view a copy of this licence, visit http://creativecommons.org/licenses/by/4.0/.

rare [3-7], mortality rates have been considerably high when present [6, 7]. A double elementary diet (W-ED) tube, which can be used for both enteral feeding and gastrointestinal tract decompression [8-11], had been developed for anastomotic leakage and postoperative nutritional management after upper gastroenterological surgery [8-12]. Herein, we report a case of gastric remnant necrosis after proximal gastrectomy that was successfully managed through conservative treatment with a W-ED tube.

## **Case presentation**

A 73-year-old man underwent endoscopy for follow-up after endoscopic submucosal dissection (ESD), with findings showing a new lesion on the posterior wall of the upper portion of the gastric body. Although additional ESD had been performed, the pathology report revealed indistinct margins and an unknown depth. The submucosa was highly fibrotic, which made it difficult to dissect the submucosa and cause tears in the tumor, making it difficult to assess the margins and depth. The patient requested additional excision and was referred to our department. Pathological findings of the ESD specimen were as follows: tub1, 18 \* 10 mm, pTX, INFa, pUL0, Ly0, V0. Endoscopy showed an ESD scar on the posterior wall of the upper gastric body, while computed tomography (CT) revealed no obvious regional lymph node enlargement or distant metastasis.

The patient was on medication for hypertension and hyperlipidemia; had undergone vascular replacement for an abdominal aortic aneurysm, vascular replacement surgery for an abdominal aortic aneurysm, and surgery to bypass the right common femoral artery and popliteal artery for atherosclerosis obliterans; and had been placed on aspirin and ethylicosapentate. It was a high-risk case and we also explained to him an option of follow-up, but since he wanted an additional resection, we planned proximal gastrectomy.

After admission, preoperative heparinization was started, followed by laparoscopic proximal gastrectomy, D1+lymph node dissection, and esophagogastrostomy. Gastrectomy was performed at the line leaving approximately 1/2 of the stomach and preserved the right gastric artery and right gastroepiploic artery. Esophagogastrostomy was performed by anastomosing the anterior gastric wall and the posterior esophageal wall using a linear stapling device, while the common foramen was closed by hand-sewn suturing. The surgery was completed in 6 h and 48 min with a total blood loss of 299 mL and no blood transfusion. Abdominal drainage tubes were placed anterior to the anastomosis and under the left diaphragm.

On postoperative day (POD) 3, however, the patient developed a fever of 39 °C, with unremarkable abdominal symptoms and drainage fluid characteristics, as well as high C-reactive protein at 19 mg/dL, for which antimicrobial medication was started. Although no abdominal symptoms or drainage fluid abnormalities had been noted thereafter, the patient underwent an oral contrast study and CT on POD 8 due to his persistent febrile status (Fig. 1a), with findings showing no obvious sources of inflammation. Blood cultures taken on POD 7 showed evidence of candidemia, for which antifungal drugs were started. Despite antifungal drug treatment, no improvement in febrile status was noted, while CT on POD 13 (Fig. 1b) showed no obvious findings of anastomotic leakage or abscess formation. Endoscopy was thus performed to assess the internal gastrointestinal tract, including the anastomosis on POD 14, subsequently revealing ischemic changes in the gastric side of the anastomosis (Fig. 2a and b), which explained the development of candidemia. Discussions were then made regarding whether conservative treatment or reoperation would be appropriate. Given that the patient's vital signs were normal, gastric ischemia was localized, and surgery in the presence of candidemia was considered extremely risky, we opted for conservative treatment.

On the same day, a W-ED tube (16 Fr, 150 cm; manufactured by Covidien Japan), which allows for simultaneous enteral feeding and gastrointestinal tract decompression, was placed nasally (Fig. 3), and enteral nutrition (oligomeric formula, 1800 kcal/day) was started. Due to exacerbation of inflammation, the patient temporarily needed a high-flow nasal cannula for respiratory control. On POD 20, however, the inflammation showed a trend toward improvement. Dark red drainage fluid was observed from the drainage tube anterior to the anastomosis, while endoscopy findings on POD 24 showed gastric ischemia and anastomotic failure (Fig. 2c and d). As CT showed no obvious abscess formation and peritonitis (Fig. 1c), local drainage was considered to have been controlled by the abdominal drainage tube and W-ED tube. The drainage volume from the anterior anastomotic drain tube was less than 5 ml/day and the drainage volume from the W-ED tube was 50-100 ml/day, which reduced the inflow of drainage to the anterior anastomotic drain side. Considering that the patient's vital signs remained stable, local drainage was well controlled, and the extent of necrosis was localized, we decided to continue conservative treatment. Collagen peptides were subsequently added to his enteral nutrition to promote wound healing. Endoscopy on POD 46 showed necrotic tissue shedding and mucosal neoformation (Fig. 2e and f). Moreover, the anterior drainage tube at the anastomosis was observed on endoscopy. Accordingly, the anterior

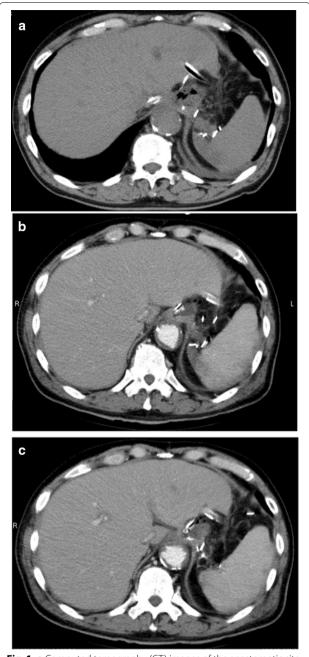

**Fig. 1 a** Computed tomography (CT) images of the anastomotic site on post-operative day (POD) 8. **b** CT image of the anastomotic site on POD 13. (C) CT image of anastomotic site on POD 24

wall side of the anastomosis was considered to have dropped out due to necrosis. Furthermore, the periphery of the anastomosis showed mucosal neogenesis after necrotic tissue prolapse, while the route of the abdominal drain tube was fistulized. The drain tube was shallowly extracted and adjusted to allow the opening to heal and close. On POD 52, drainage contrast study showed closure of the anastomotic leakage, after which the patient was allowed to start drinking water. While endoscopy on POD 60 showed healing of gastric necrosis and closure of the anastomotic leakage, anastomotic stenosis had been observed to the extent that only the endoscopic fiber could pass through. Thereafter, the W-ED tube was removed, enteral feeding was terminated, and the patient started on a liquid diet. Endoscopic anastomotic dilatation was performed on POD 66 (Fig. 4a and b), and after several anastomotic dilatations, the patient was able to consume solid food. The patient subsequently developed a urinary tract infection, which was controlled using antibacterial medication, and was discharged home on POD 88.

Regarding nutritional status, the patient had a preoperative serum albumin level of 4.1 g/dL. During the course of the treatment, his lowest serum albumin level was 1.7 g/dL, which gradually recovered with enteral nutritional management and increased to 2.9 g/dL prior to discharge. The patient had a preoperative weight and body mass index of 73 kg and 25.6, respectively, and a body composition showing 46.2 kg of muscle mass, 24.2 kg of body fat, and 33.2% body fat percentage. However, upon discharge from the hospital, his weight decreased to 65.0 kg and BMI to 22.8, with 45.6 kg of muscle mass, 16.8 kg of body fat, and 25.8% body fat percentage, although his muscle mass was relatively well maintained through enteral nutritional management and rehabilitation.

Pathological findings of the resected specimen showed no tumor remnants and no lymph node metastasis. Follow-up endoscopy after discharge showed that the diameter of the anastomosis was maintained (Fig. 4c and d).

## Discussion

The present case involving gastric remnant necrosis after proximal gastrectomy had been successfully managed through conservative treatment with a W-ED tube. The stomach has been considered resistant to ischemia given its numerous inflowing vessels and rich microvascular network in the submucosal layer [1, 2]. Considering that gastrectomy preserves the right gastric artery and right gastroepiploic artery, blood flow to the gastric remnant is maintained. Although gastric remnant necrosis has been reported after distal gastrectomy [3-7], to the best of our knowledge, no cases of gastric remnant necrosis have been reported after proximal gastrectomy. Smoking, diabetes mellitus, hypertension, and hyperlipidemia have been identified as risk factors for gastric necrosis [13], particularly during Billroth-I reconstruction where excessive extension and torsion are expected [6]. In fact, reports of cases of gastric remnant necrosis after distal gastrectomy were more common in males and after

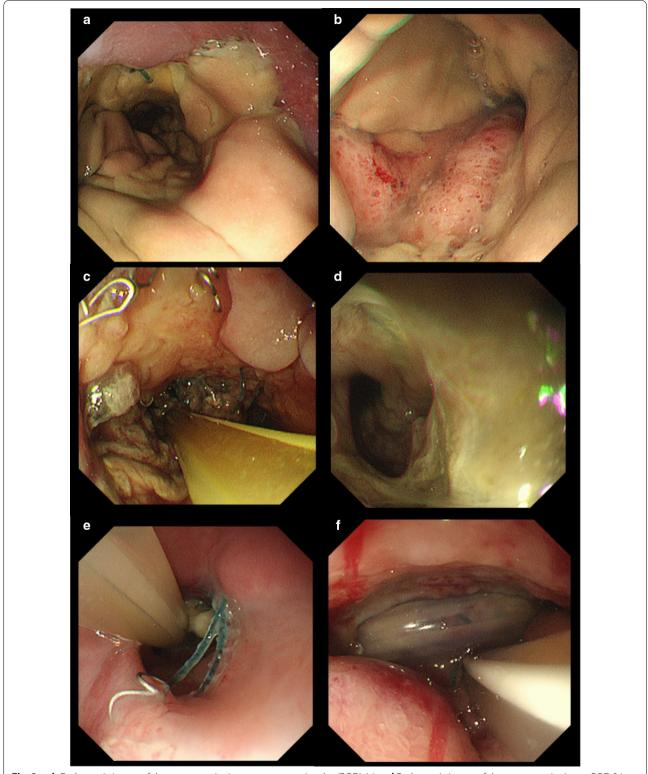

Fig. 2 a, b Endoscopic image of the anastomotic site on post-operative day (POD) 14. c, d Endoscopic image of the anastomotic site on POD 24. e, f Endoscopic image of the anastomotic site on POD 46

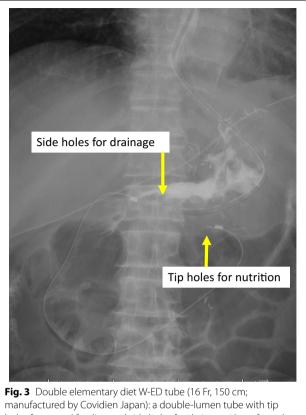

manufactured by Covidien Japan): a double-lumen tube with tip holes for enteral feeding and side holes for drainage 40 cm from the tip

Billroth-I reconstruction [7]. Considering that our patient was male and had been treated for hypertension, dyslipidemia, and atherosclerosis and had a history of treatment for arteriosclerosis-related diseases, our patient can be considered a high-risk case.

In recent years, ICG fluorescence has been used to assess blood flow in the gastrointestinal tract. It has reportedly been used for evaluation of residual gastric blood flow in pancreatic resection after gastrectomy [14-16]. It has also been reported that ICG fluorescence was used to assess blood flow at the colonic anastomosis to reduce the suture failure rate [17, 18]. In esophagectomy, ICG fluorescence has been used to assess gastric conduit blood flow [19-22]. In the present case, there was no visual evidence of poor blood flow in the rest of the stomach but there was a possibility of poor blood flow near the tip of the remnant stomach due to poor blood flow network in the gastric wall. If ICG fluorescence would have been used to assess the area of poor blood flow in the stomach, the area of poor blood flow in the stomach might have been assessed. In cases of gastrectomy in patients with high-risk cardiovascular disease complications, residual gastric blood flow should be assessed by ICG fluorescence and additional resection or total gastrectomy should be considered, depending on the area of poor blood flow.

Gastric remnant necrosis can be diagnosed through CT and endoscopy, although reports have suggested that endoscopy is the more helpful for the early diagnosis of ischemic changes in the gastric wall [7]. The time to diagnosis of gastric remnant necrosis was reported to be about 1 week postoperatively [7]. In the current case, our patient developed a fever on the third postoperative day due to gastric ischemia, which could not be detected during CT. Therefore, when CT cannot clearly identify the cause of inflammation, endoscopy should be considered to determine the possibility of gastric ischemia. Frequent endoscopies in the present case had been useful in observing the extent and course of ischemic changes in the gastric wall.

Gastric remnant necrosis in the current case had been managed through conservative treatment using a W-ED tube. Previous reports have often employed surgical treatment for gastric remnant necrosis [6, 7], which carries poor prognosis and a mortality rate of up to 70% [6, 7]. About half of the patients diagnosed with gastric remnant necrosis after distal gastrectomy underwent total gastrectomy, wherein the survival rate was reported to be around 70%; however, for patients who underwent jejunostomy and conservative treatment, the survival rate was reported to be as poor as 30% [7]. As the current patient had stable vital signs, localized ischemia, well-controlled local drainage, we opted for conservative treatment. Although studies have suggested the usefulness of enteral nutritional management for anastomotic leakage following upper gastrointestinal surgery [23–25], conventional feeding tubes have been unable to decompress the gastrointestinal tract. As such, reports have also shown the insertion of multiple nasal tubes for enteral feeding and anastomotic leakage drainage after upper gastrointestinal surgery [26, 27]. The W-ED tube is a double-lumen tube that has tip holes for enteral nutrition and side holes for drainage 40 cm from the tip. The advantage of this tube is that it can be used for simultaneous gastrointestinal tract decompression therapy and enteral feeding, thereby possibly accelerating healing of the anastomotic leakage. Accordingly, some reports have been available regarding the conservative treatment of anastomotic leakage and gastrointestinal tract perforation using the W-ED tube [8-11].

The usefulness of the W-ED tube for postoperative nutritional management after abdominal surgery has been reported [12]. This particular study compared the postoperative features of patients who received enteral nutritional management using the W-ED tube after pylorus-preserving pancreatoduodenectomy with those

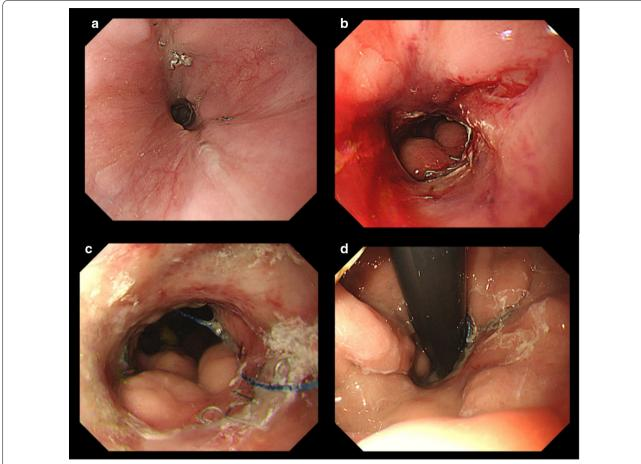

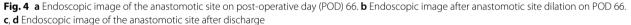

who were previously managed using total parental nutrition (TPN). Accordingly, they found that the W-ED tube group had a lower incidence of postoperative pancreatic fistulae and significantly higher total protein and albumin levels on discharge compared to the TPN group. In the current case, enteral nutritional management was able to maintain nutritional status and prevent muscle mass loss, which may have had a positive impact on the healing of gastric remnant necrosis.

## Conclusion

Herein, we present our experience with a case of gastric remnant necrosis after proximal gastrectomy that was successfully managed through conservative treatment using a W-ED tube, which allows for both enteral feeding and gastrointestinal tract decompression. In cases of high operative risk, the management should be mindful of gastric remnant necrosis as a post-gastrectomy complication.

#### Abbreviations

LPG: Laparoscopic proximal gastrectomy; W-ED tube: Double elementary diet tube; ESD: Endoscopic submucosal dissection; CT: Computed tomography; POD: Postoperative day; ICG: Indocyanine green.

## Acknowledgements

Not applicable.

### Author contributions

SF performed the surgery; AG drafted the manuscript; SF, TT, HT, KO, KK, KH, HI, JH, and MY conceived the study, participated in its design and coordination, and helped draft the manuscript. All authors read and approved the final manuscript.

## Funding

None.

#### Availability of data and materials Not applicable.

## Ethics approval and consent to participate

Not applicable.

#### **Consent for publication**

Written informed consent was obtained from the patient for publication of this case report and accompanying images.

#### **Competing interests**

The authors declare that they have no competing interests.

Received: 16 September 2020 Accepted: 22 October 2020 Published online: 23 November 2020

## References

- Brown JR, Derr JW. Arterial blood supply of human stomach. AMA Arch Surg. 1952;64:616–21.
- 2. Jacobson ED. The circulation of the stomach. Gastroenterology. 1965;48:85–109.
- Imamura H, Enjoji A, Nakashima H, Masataka H, Hiroki M, Junzo Y. Gastric remnant necrosis following splenic infarction after distal gastrectomy in a gastric cancer patient. Int J Surg Case Rep. 2013;4:583–6.
- Abdulaziz A, Kim HS, Kim BS. Laparoscopic management of gastric remnant ischemia after laparoscopic distal gastrectomy with Billroth-I anastomosis—a case report. Int J Surg Case Rep. 2020;66:265–9.
- Shibata J, Yoshihara M, Kato T. Gastric remnant necrosis secondary to cholesterol crystal embolization after distal gastrectomy in a gastric cancer patient: a case report. BMC Surg. 2020;19(20):54.
- Isabella V, Marotta E, Bianchi F. Ischemic necrosis of proximal gastric remnant following subttal gastrectomy with splenectomy. J Surg Oncol. 1984;25:124–32.
- Park HH, Lee HS, Kim JS, Kang SH, Moon HS, Sung JK, et al. Ischemic necrosis of the gastric remnant without splenic infarction following subtotal gastrectomy. Clin Endosc. 2018;51:289–93.
- Wada T, Takeuchi H, Yoshikawa T, Oyama T, Nakamura R, Takahashi T, et al. Successful management of anastomotic leakage and lung fistula after esophagectomy. Ann Thorac Surg. 2014;97:1071–3.
- Hayashi N, Okumura H, Uchikado Y, Omoto I, Kita Y, Sasaki K, et al. Successful management of esophageal perforation using a removable self-expanding covered metallic stent after endoscopic submucosal dissection for a patient with a history of gastrectomy. Esophagus. 2016;13:395–9.
- Matsumoto R, Sasaki K, Omoto I, Noda M, Uchikado Y, Arigami T, et al. Successful conservative treatment of spontaneous intrathoracic esophageal perforation using a temporary covered esophageal stent with a check valve: a case report. Surg Case Rep. 2019;5:152.
- Tamamori Y, Sakurai K, Kubo N, Yonemitsu K, Fukui Y, Nishimura J, et al. Percutaneous transesophageal gastro-tubing for the management of anastomotic leakage after upper GI surgery: a report of two clinical cases. Surg Case Rep. 2020;24(6):214.
- Sano T, Chiba N, Gunji T, Ozawa Y, Hikita K, Okihara M, et al. Efficacy of enteral nutrition by double elementary diet tube after pylorus-preserving pancreatoduodenectomy. Am Surg. 2019;85:359–64.
- Casey KM, Quigley TM, Kozarek RA, Raker EJ. Lethal nature of ischemic gastropathy. Am J Surg. 1993;165:646–9.
- Takahashi H, Nara S, Ohigashi H, Sakamoto Y, Gotoh K, Esaki M, et al. Is preservation of the remnant stomach safe during distal pancreatectomy in patients who have undergone distal gastrectomy? World J Surg. 2013;37:430–6.

- Maruoka S, Ojima T, Nakamori M, Nakamura M, Hayata K, Katsuda M, et al. Usefulness of indocyanine green fluorescence imaging: a case of laparoscopic distal gastrectomy after distal pancreatectomy with splenectomy. Asian J Endosc Surg. 2018;11:252–5.
- Hirashita T, Iwashita Y, Nakanuma H, Tada K, Saga K, Masuda T, et al. Pylorus-preserving pancreatoduodenectomy preserving the right gastroepiploic vessels following proximal gastrectomy: report of two cases. Surg Case Rep. 2019;12(5):41.
- 17. Wada T, Kawada K, Takahashi R, Yoshitomi M, Hida K, Hasegawa S, et al. ICG fluorescence imaging for quantitative evaluation of colonic perfusion in laparoscopic colorectal surgery. Surg Endosc. 2017;31:4184–93.
- Arezzo A, Bonino MA, Ris F, Boni L, Cassinotti E, Foo DCC, et al. Intraoperative use of fluorescence with indocyanine green reduces anastomotic leak rates in rectal cancer surgery: an individual participant data analysis. Surg Endosc. 2020;34:4281–90.
- Shimada Y, Okumura T, Nagata T, Sawada S, Matsui K, Hori R, et al. Usefulness of blood supply visualization by indocyanine green fluorescence for reconstruction during esophagectomy. Esophagus. 2011;8:259–66.
- Rino Y, Yukawa N, Sato T, Yamamoto N, Tamagawa H, Hasegawa S, et al. Visualization of blood supply route to the reconstructed stomach by indocyanine green fluorescence imaging during esophagectomy. BMC Med Imaging. 2014;22(14):18.
- Ohi M, Toiyama Y, Mohri Y, Saigusa S, Ichikawa T, Shimura T, et al. Prevalence of anastomotic leak and the impact of indocyanine green fluorescein imaging for evaluating blood flow in the gastric conduit following esophageal cancer surgery. Esophagus. 2017;14:351–9.
- Slooter MD, Eshuis WJ, Cuesta MA, Gisbertz SS, van Berge Henegouwen MI. Fluorescent imaging using indocyanine green during esophagectomy to prevent surgical morbidity: a systematic review and meta-analysis. J Thorac Dis. 2019;11:S755–65.
- Akashi Y, Hiki N, Nunobe S. Safe management of anastomotic leakage after gastric cancer surgery with enteral nutrition via a nasointestinal tube. Langenbecks Arch Surg. 2012;397:737–44.
- Wang Q, Liu ZS, Qian Q, Sun Q, Pan DY, He YM. Treatment of upper gastrointestinal fistula and leakage with personal stage nutrition support. World J Gastroenterol. 2008;14:5073–7.
- Portanova M. Successful enteral nutrition in the treatment of esophagojejunal fistula after total gastrectomy in gastric cancer patients. World J Surg Oncol. 2010;8:71.
- Yin G, Xu Q, Chen S, Bai X, Jiang F, Zhang Q, et al. Fluoroscopically guided three-tube insertion for the treatment of postoperative gastroesophageal anastomotic leakage. Korean J Radiol. 2012;13:182–8.
- Bi Y, Zhu X, Yu Z, Wu G, Han X, Ren J. Interventional radiology protocol for treatment of esophagogastric anastomotic leakage. Radiol Med. 2019;124:1253–61.

### **Publisher's Note**

Springer Nature remains neutral with regard to jurisdictional claims in published maps and institutional affiliations.

## Submit your manuscript to a SpringerOpen<sup>®</sup> journal and benefit from:

- Convenient online submission
- Rigorous peer review
- Open access: articles freely available online
- High visibility within the field
- Retaining the copyright to your article

#### Submit your next manuscript at > springeropen.com