Symptomatic aortitis at giant cell arteritis diagnosis: a prognostic factor of aortic event

Olivier Espitia^{1*†}, Gauthier Blonz^{1†}, Geoffrey Urbanski², Cédric Landron³, Jérôme Connault¹, Christian Lavigne², Pascal Roblot³, Francois Maillot⁴, Alexandra Audemard-Verger⁴, Mathieu Artifoni¹, Cécile Durant¹, Béatrice Guyomarch⁵, Mohamed Hamidou¹, Julie Magnant⁴, Christian Agard¹ and French Study Group for Large Vessel Vasculitis (GEFA)

Abstract

Background: Giant cell arteritis (GCA) is frequently associated with aortic involvement that is likely to cause lifethreatening structural complications (aneurysm, dissection). Few studies have investigated the occurrence of these complications, and no predictive factor has been identified so far. The aim of this study was to investigate factors associated with the risk of aortic complications in a cohort of GCA aortitis.

Methods: Data of all patients managed with aortitis (CT or 18 FDG PET) at the diagnosis of GCA in five hospitals from May 1998 and April 2019 were retrospectively collected. Clinical features were compared according to the presence of aortitis symptoms. The predictive factors of occurrence or aggravation of aortic structural abnormalities were investigated.

Results: One hundred and seventy-one patients with GCA aortitis were included; 55 patients (32%) had symptoms of aortitis (dorsal/lumbar/abdominal pain, aortic insufficiency) at diagnosis. The median followup was 38 months. Aortic complications occurred after a median time of 32 months. There were 19 new aortic aneurysms or complications of aneurysm and 5 dissections. Survival without aortic complication was significantly different between the symptomatic and non-symptomatic groups (Log rank, p = 0.0003). In multivariate analysis the presence of aortitis symptoms at diagnosis (HR 6.64 [1.95, 22.6] p = 0.002) and GCA relapse (HR 3.62 [1.2, 10.9] p = 0.02) were factors associated with the occurrence of aortic complications.

Conclusion: In this study, the presence of aortitis symptoms at the diagnosis of GCA aortitis and GCA relapse were independent predictive factors of occurrence of aortic complications during follow-up.

Keywords: Giant cell arteritis, Aortitis, Aneurysm, Aortic dissection, Prognosis

RMC

Full list of author information is available at the end of the article





^{*} Correspondence: olivier.espitia@chu-nantes.fr

 $^{^\}dagger$ Olivier Espitia and Gauthier Blonz contributed equally to this work. ¹Department of Internal Medicine, CHU Nantes, 1 place Alexis Ricordeau, 44093 Nantes, France

RESEARCH ARTICLE

[©] The Author(s), 2021 Open Access This article is licensed under a Creative Commons Attribution 4.0 International License. which permits use, sharing, adaptation, distribution and reproduction in any medium or format, as long as you give appropriate credit to the original author(s) and the source, provide a link to the Creative Commons licence, and indicate if changes were made. The images or other third party material in this article are included in the article's Creative Commons licence, unless indicated otherwise in a credit line to the material. If material is not included in the article's Creative Commons licence and your intended use is not permitted by statutory regulation or exceeds the permitted use, you will need to obtain permission directly from the copyright holder. To view a copy of this licence, visit http://creativecommons.org/licenses/by/4.0/. The Creative Commons Public Domain Dedication waiver (http://creativecommons.org/publicdomain/zero/1.0/) applies to the data made available in this article, unless otherwise stated in a credit line to the data.

Introduction

Giant cell arteritis (GCA) is the most frequent systemic vasculitis, in which aortitis is present at diagnosis in 40 to 65% of cases [1, 2]. The screening for aortitis is now consensually included in international guidelines for all patients diagnosed with GCA [3, 4]. Aortic involvement is not systematically evaluated, although it is a potentially life threatening condition due to aortic complications such as aortic aneurysms and dissection [5–9]. Aortic complications may be present at the time of diagnosis but may also occur many years after the diagnosis of GCA aortitis [9].

There are few data on the prognostic value of aortic involvement in GCA. Overall mortality does not appear to be increased [10, 11]. In contrast, in a cohort study of 204 GCA patients with large vessel involvement, survival was impaired in patients with aortic aneurysm or dissection [12]. Moreover, large vessel impairment was reported to be associated to higher GCA relapse rates [10, 11, 13, 14].

To date, there are no clear data on the link between clinical presentation of aortitis, at the time of diagnosis of GCA, and the prognosis of the disease. The aim of this study was to evaluate clinical presentation and outcome of GCA-related aortitis.

Methods

Patients

This study included patients diagnosed with GCA between May 1998 and April 2019 from 5 hospitals in western France. Data were collected from medical records. Each patient had to meet at least three American College of Rheumatology criteria for the diagnosis of GCA [15]; or be over 50-year-old age with a biological inflammatory syndrome and with the presence of an aortic inflammatory disease on imaging examination (CT, MRI, PET) [3]; and have an aortic involvement at diagnosis defined by the following: a circumferential aortic parietal thickening > 2.2 mm on CT/MRI, and/or a grade 2 or 3 parietal aortic hypermetabolism on PET [3, 16].

Symptomatic aortitis was defined by the presence 1 month before or at GCA diagnosis of one or more of the following signs: recent, less 2 months, occurrence of chest, dorsal, lumbar, or abdominal pain; or unknown aortic insufficiency with recent dyspnea highlighted at aortitis diagnosis. This signs were unexplained by any other cause than aortitis (musculoskeletal degenerative disease, atherosclerotic or other aortic disease).

Ethics

This study have received ethics board approval by GNEDS (Groupe Nantais d'Ethique et de Soins) the local ethics committee of the University Hospital of Nantes (20200219). Each patient included in this study received written information, and no patient objected to this study.

Definition of study end-points

Aortic complication was defined by the occurrence, at least 1 month after initial imaging of the aorta, of a new aortic structural abnormality (aneurysm: thoracic aortic diameter > 4 cm or abdominal aorta diameter > 3 cm; or aortic dissection), or the need for aortic surgery in response to a threatening structural abnormality (aortic dissection, progression of the aneurysm reaching a critical size, or aortic insufficiency).

Peripheral vascular event was defined by the occurrence, at least 1 month after initial imaging, of one of the following complication: limb ischemia, mesenteric or renal ischemia, myocardial ischemia, or ischemic stroke.

GCA relapse was defined by the concomitant reappearance of GCA-related clinical manifestations and a biological inflammatory syndrome (CRP ≥ 15 mg/l), or the reappearance of a biological inflammatory syndrome with inflammatory arterial parietal changes on CT, MRI or PET [17–20].

Patients with non-symptomatic aortitis (noS-Ao) at diagnosis were compared to patients with symptomatic aortitis at diagnosis (S-Ao).

Only radiographically monitored patients were included in the multivariate study and survival analysis.

Statistical analysis

Qualitative values were expressed in terms of numbers and percentages. The mean comparisons were made using *t* test. Frequency comparisons were made by a chisquared test or the Fisher test according to the statistical headcount. Prognostic factors associated with aortic complication were evaluated with Cox models. Hazard ratios (HR) with their 95%CI has been estimated as association measures. Variables with p < 0.05 in univariate model and all the variables already known to be confounding factors were candidate variables for multivariate model. Survival curves were estimated with their 95% confidence interval (95%CI) using Kaplan-Maier estimators, and Log rank tests were performed to compare aortic complication free survival between groups.

Results

Characteristics of the 171 patients with GCA aortitis

This study included 171 cases of GCA with aortitis at diagnosis, whose characteristics are described in Table 1. Aortic CT was performed at baseline in 142 patients (83%), both CT and PET in 67 (39%), PET in 92 (54%), and aortic MRI in 12 (7%). Ascending thoracic aorta was involved in 123 cases (72%), aortic arch in 107 (63%), descending thoracic aorta in 110 (64%), and abdominal aorta in 95 (56%). Thoracic aortic aneurysm at GCA

Table 1 Population characteristics and comparison between symptomatic and non-symptomatic aortitis patients

	Total <i>n</i> = 171	noS-Ao <i>n</i> = 116	S-Ao n = 55	Р
Characteristics at GCA diagnosis				
Gender (Female) n (%)	127 (74%)	91 (78%)	36 (65%)	0.1
Mean age at GCA diagnosis (years) \pm SD	70 ± 9.0	70.6 ± 8.8	68.6 ± 9.5	0.19
Headache n (%)	86 (51%)	66 (57%)	20 (39%)	0.05
Temporal pulse abnormality n (%)	33 (21%)	27 (25%)	6 (13%)	0.14
Positive TAB n (%)	102 (60%)	73 (63%)	29 (53%)	0.27
CRP at diagnosis (mg/l) \pm SD	104 ± 71.4	108 ± 74.6	68.6 ± 9.5	0.19
Mandibular impairment n (%)	31 (19%)	28 (25%)	3 (6%)	< 0.01
Fever n (%)	73 (43%)	57 (49%)	16 (3%)	0.17
Ophthalmological impairment n (%)	23 (14%)	19 (17%)	4 (7%)	0.16
Asthenia n (%)	139 (82%)	100 (87%)	39 (71%)	0.02
Weight loss n (%)	89 (53%)	65 (57%)	24 (44%)	0.19
PMR n (%)	37 (22%)	27 (24%)	10 (19%)	0.58
Aortic aneurysm n (%)	32 (19%)	13 (11%)	19 (35%)	< 0.00
Aortic dissection n (%)	8 (5%)	2 (2%)	6 (11%)	0.01
Aortic thickening in mm ± SD	4 ± 1.5	3.6 ± 1.0	4.6 ± 1.8	0.001
Cardiovascular risk factors				
Arterial hypertension n (%)	75 (44%)	44 (38%)	31 (56%)	0.04
Active or withdrawn smoking < 3 years n (%)	38 (22%)	20 (17%)	18 (33%)	0.04
Hypercholesterolemia n (%)	36 (21%)	22 (19%)	14 (25%)	0.46
Obesity (BMI > 30Kg/m ²) n (%)	20 (12%)	11 (10%)	9 (17%)	0.3
Diabetes n (%)	15 (9%)	10 (9%)	5 (9%)	> 0.99
Treatment				
Initial prednisone dose (mg/kg/d) ± SD	0.8 ± 0.2	0.9 ± 0.2	0.8 ± 0.3	0.55
Perfusion of methylprednisolone at diagnosis, n (%)	28 (17%)	24 (21%)	4 (7%)	0.046
Immunosuppressive treatment introduced at diagnosis, n (%)	7 (4%)	6 (5.5%)	1 (2%)	0.43
Antiplatelet introduced at diagnosis, n (%)	107 (65%)	75 (66%)	32 (63%)	0.78
Statin treatment introduced at diagnosis, n (%)	36 (22%)	28 (25%)	8 (16%)	0.26
Follow-up				
Mean prednisone at 12 months (mg/d) \pm SD	7.23 ± 5.6	7.83 ± 6.5	6.12 ± 3.3	0.08
Immunosuppressive treatment introduced during follow-up, n (%)	31 (18.1%)	24 (20.7%)	7 (12.7%)	0.23
Aortic imaging during follow up ≥2 evaluations n (%)	56/98 (57%)	27/54 (50%)	29/44 (66%)	0,11
Median time between aortitis diagnosis and last aortic evaluation (months) [min-max]	24 [1–180]	23.5 [1–180]	25 [4–109]	0.77
Median follow-up (months) [min-max]	38 [0–237]	30 [0–237]	55 [7–139]	0.41

no-SAo non-symptomatic aortitis, S-Ao symptomatic aortitis, TAB temporal artery biopsy, CRP C-reactive protein, PMR polymyalgia rheumatica, BMI body mass index

diagnosis and abdominal aortic aneurysm was present respectively in 13 patients (23.6%) in S-Ao, 9 (7.8%) in noS-Ao (p = 0.009), 6 (10.9%) in S-Ao, and 4 (3.4%) in noS-Ao (p = 0.08).

Aortitis was symptomatic in 55 cases (32%), including 51% chest pain, 31% abdominal pain, 16% back pain, and 35% had previously unknown aortic insufficiency with recent dyspnea.

Ten patients (5.8%) had undergone aortic surgery for an inaugural complication: 5 Stanford-A aortic dissections (1 patient died), and 5 ascending thoracic aorta aneurysms (all underwent surgery because of the size of the aneurysms, of which 3 were also responsible for severe aortic insufficiency).

Immunosuppressive treatment was introduced in 18.1% (n = 31) of cases (12.7% in S-Ao and 20.7% in

noS-Ao (p = 0.20)): methotrexate in 23 cases, tocilizumab in 3 cases, azathioprine in 3 cases, and cyclophosphamide in 2 cases.

At least one control imaging (CT angiography, PET, or MR angiography) was performed for 98 patients: 44 (80%) of S-Ao patients and 54 (52%) of noS-Ao patients. For patients who had a control imaging during follow-up, mean duration between initial and last imaging was 35.6 months (\pm 34.7), mean follow-up time was 34.4 months (\pm 30.8) for S-Ao patients and 36.5 months (\pm 37.9) for noS-Ao patients (p = 0.77).

Twenty-three aortic complications occurred during follow-up (23.5% of patients with control imaging): 15 in S-Ao patients (34.1% with control imaging) and 8 in noS-Ao patients (14.8% with control imaging) (p < 0.01); these complications do not include aortic aneurysms, dissections or surgeries that occurred at diagnosis or in the month following the diagnosis of GCA. There were 15 new aortic aneurysms, 4 critical increase size of a pre-existing aneurysm requiring surgery, and 4 aortic dissections: 3 (5.5%) in S-Ao and 1 (0.9%) in noS-Ao (p = 0.06).

Aortic complications occurred after a median delay of 27 months [2 to 101 months]. One patient died following

the rupture of an abdominal aortic aneurysm that was not present at diagnosis. These aortic complications required surgery for 9 patients, while 3 other had contraindications for surgery because of their health condition, and 1 declined surgery. Of the 15 aortic aneurysms that occurred during the follow-up, 11 were located on the ascending thoracic aorta, and 4 on the abdominal aorta.

Vascular evolution and relapse in GCA aortitis patients

Multivariate cox model (Table 2) showed that the presence of aortitis symptoms at diagnosis (HR 6.64 [1.95, 22.6] p = 0.002) and GCA relapse (HR 3.62 [1.2, 10.9] p = 0.02) were independent factors of aortic complication.

Survival without aortic complication was significantly different between the symptomatic and non-symptomatic groups (Log rank, p = 0.0003) (Fig. 1).

Nineteen (35%) S-Ao and 53 (46%) noS-Ao patients had a GCA relapse (p = 0.18); 8 (15%) S-Ao and 21 (18%) noS-Ao patients developed subsequent peripheral vascular event (p = 0.72). Eighteen patients died during follow-up (2 S-Ao and 16 noS-Ao, p = 0.07). Causes of death recorded were 1 dissection of the thoracic aorta, 1 rupture of an abdominal aortic aneurysm, 5

Table 2 Univariate and multivariate Cox proportional hazards regression analyses of variables related to the occurrence of aortic complications on radiographically monitored patients (IS Immunosuppressive treatment)

Multivariate analysis Variable Univariate analysis Hazard ratio CI 95% Hazard ratio CI 95% р р 1.02 0.96; 1.08 0.98 0.91; 1.04 0.42 Age 0.61 CRP 0.99 0.99; 1.00 0.54 Positive TAB 0.79 0.31; 2.02 0.62 Male gender 2.27 0.90; 5.77 0.08 1.39 0.41; 4.66 0.60 Headache 041 0.15; 1.13 0.09 Mandibular symptoms 0.04 0.00; 132.24 0.44 History of PMR prior to GCA diagnosis 2.00 0.58; 7.29 0.30 Symptomatic aortitis 2.17; 26.23 0.002 754 0.001 6.64 1.95; 22.58 Tobacco 2.26 0.86; 5.95 0.10 Hypertension 1.36 0.54; 3.44 0.51 2.50 0.92; 6.77 0.7 Hypercholesterolemia 173 0.65; 4.58 027 Obesity 0.72 0.21; 2.41 0.59 Diabetes 1.25 0.34; 4.63 0.74 Aortic aneurysm at GCA diagnosis 312 120.812 0.02 2.43 0.76: 7.77 0.14 0.49 Aortic dissection 0.06; 3.75 0.49 Aortic thickening > 3 mm 0.48; 4.05 1.39 0.54 Perfusion of methylprednisolone at diagnosis 0.43 0.00: 119.63 0.44 Prednisone 1 mg/kg/d at diagnosis 0.37 0.14; 0.99 0.05 IS at GCA diagnosis 0.05 0.00; 580 e10⁹ 0.84 Antiplatelet at diagnosis 1.44 0.51; 4.04 0.49 GCA relapse 1.31 0.48; 3.56 0.60 3.62 1.21; 10.89 0.02

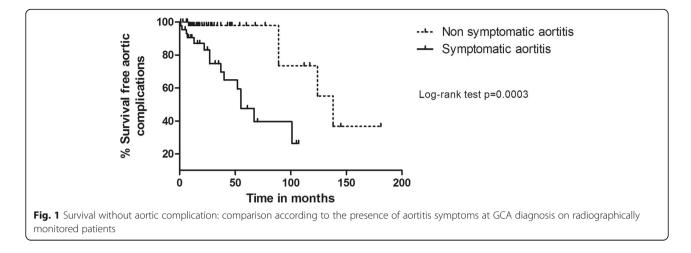

cardiovascular causes, 3 infections, 1 cancer, and 1 severe hemorrhage.

Discussion

This present study is the first aimed to assess the prognostic impact of symptomatic aortitis in a large cohort of GCA patients with well-documented aortitis at diagnosis.

Patients with symptomatic aortitis had significantly more cardiovascular risk factors (smoking, hypertension) than asymptomatic patients, suggesting a potential additional effect leading to severe aortic involvement. In accordance to the literature, the aorta was mostly affected in its thoracic segment, especially the ascending thoracic aorta [1, 2]. Aortic aneurysms may be present at the time of diagnosis of GCA, concerning between 4 and 23% of patients [1, 2]. In our present study, exclusively including patients with well-documented aortitis, this frequency was quite high (19%). At diagnosis or during follow-up, de Boysson et al. reported the discovery of aortic aneurysms in 11% of patients with aortitis, but also in 7% of GCA patients without aortitis [11]. In this study, an aortic aneurysm or dissection was inaugural in 23.4% of patients, with a need for surgery at diagnosis in 5.8% of all patients. These data support the interest of performing aorta imaging at diagnosis of GCA [4].

In our experience, patients with non-symptomatic aortitis received more frequently Methylprednisolone pulses. This is in part due to a higher frequency of ocular involvement in these patients. The use of immunosuppressive treatment during follow-up remained infrequent (18.1% of all cases) and mainly used for severe or resistant forms.

In case of aortitis, control imaging should be used to assess evolution and detect structural complications. The lack of systematic monitoring probably leads to an underestimation of the actual number of aortic complications. In the presence of aortitis, imaging at 1 and 2 years from the diagnosis may be considered to assess wall inflammation and screen for aortic aneurysms; later imaging can be discussed in case of multiple relapses or corticosteroid dependence.

During GCA, possible predictive factors of aortic complication (aneurysm, dissection) have already been suggested: coronary artery disease and hypercholesterolemia [7, 12], arterial hypertension and PMR at diagnosis [21], and presence of aneurysms of the subclavian arteries [22], but prospective studies are lacking to assess this important issue. In a study including 549 patients, aortic inflammation has been described as the best predictor of aortic dilation [11]. In our own previous study, aortitis at the diagnosis of GCA was associated to higher corticosteroid dependence and higher cardiovascular mortality [8].

In this study, 23.5% of patients (14.8% of noS-Ao patients and 34.1% of S-Ao patients) developed an aortic complication after a median delay of 27 months, which is quite similar to the 2.5 years found in the historical study by Evans et al. [5]. Moreover, we found that symptomatic aortitis at diagnosis was associated to a significantly higher risk of developing aortic complications, with hazard ratio at 6.64. The presence of aortitis symptoms could therefore reflect a disease with locally more severe inflammation that is the basis for structural damage. The interpretation of the prognosis of symptomatic aortitis must be careful because it also can be argued that advanced aortic disease at GCA diagnosis has unfavorable prognosis due to a significant diagnostic delay or a prior aortic disease.

This study presents an original concept with the search for clinical signs of aortitis at GCA diagnosis. If these results are confirmed, imaging could help identify patients with more aggressive aortitis.

Our study has several limitations: with the potential data capture errors and missing data that are inherently an issue with all retrospective data collection and short median follow-up. Although the initial dose of corticosteroid therapy was the same in both groups, tapering schedules were not standardized, and the use of immunosuppressive therapy was not standardized. Moreover, for most patients, control modalities and blood pressure objectives were not clearly indicated. Only 18.1% of the cohort were treated with additional immunosuppression despite recent EULAR recommendations [23] since this is a cohort with patients included over a long period with some patients exclusively managed with steroids. The follow-up time limited the ability to capture aortic complication that can occur 5–10 years after diagnosis.

In addition, clinical signs associated with symptomatic aortitis are non-specific: pain or dyspnea is very frequent in elderly population; however in this study, symptomatic aortitis was retained after exclusion of musculoskeletal degenerative disease and atherosclerotic or other aortic disease that could explain these symptoms.

Several aortic CT scans performed were not synchronized to the heart rate (limiting the analysis of the ascending thoracic aorta) and some had no late arterial phase to evaluate aortic parietal contrast; follow-up imaging was not systematic and was performed at widely varying times.

If these data are confirmed in prospective studies, a more intensive initial treatment for symptomatic aortitis at diagnosis—with initial corticosteroid therapy combined with immunosuppressive therapy—could be evaluated.

The management of cardiovascular risk factors is also fundamental, including blood pressure monitoring with self-measures, a strict goal for LDL cholesterol level, smoking cessation, and regular physical activity.

Conclusion

Aortitis in GCA may lead to severe complications like aneurysm or dissection. Patients who have symptomatic aortitis, mainly chest and abdominal pain, at the time of diagnosis of GCA, could represent a distinct sub-group of aortitis with more aortic aneurysm or dissection during follow-up than patients with non-symptomatic aortitis. Prospective studies are needed to confirm our results. In order to take better care of these patients, recommendations on the frequency and modalities of aortic imaging remain to be defined.

Abbreviations

CT: Computed tomography; GCA: Giant cell arteritis; noS-Ao: Nonsymptomatic aortitis; PET: Positron emission tomography; S-Ao: Symptomatic aortitis

Authors' contributions

GB: acquisition of data; analysis and interpretation of data; drafting of the manuscript. GU, CL, JC, CL, PR, FM, AA, MA, CD, MH, JM: acquisition of data and critical review; BG: methodology; CA analysis and interpretation of data

OE: study concept and design; acquisition of data; analysis and interpretation of data; drafting of the manuscript; supervision. All authors read and approved the final manuscript.

Funding

No specific funding was received from any funding bodies in the public, commercial, or not-for-profit sectors to carry out the work described in this manuscript.

Availability of data and materials

Data are available to request. No expiration date of data requests is currently set once they are made available. Access is provided after a proposal has been approved by an independent review committee identified for this purpose and after receipt of a signed data sharing agreement. Data and documents, including the study protocol, statistical analysis plan, and clinical study report, will be provided in a secure data sharing environment for up to 2 years per proposal. For details on submitting a request, see the instructions provided at www.clinicalstudydatarequest.com.

Ethics approval and consent to participate

This study have received ethics board approval by GNEDS (Groupe Nantais d'Ethique et de Soin) the local ethics committee of the University Hospital of Nantes (20200219).

Consent for publication

Each patient included in this study received written information and no patient objected to this study.

Competing interests

The authors have declared no conflicts of interest.

Author details

¹Department of Internal Medicine, CHU Nantes, 1 place Alexis Ricordeau, 44093 Nantes, France. ²Department of Internal Medicine, CHU Angers, Angers, France. ³Department of Internal Medicine, CHU Poitiers, Poitiers, France. ⁴Department of Internal Medicine, CHRU Tours, Tours, France. ⁵Research Department, Methodology and Biostatistics Platform, CHU Nantes, Nantes, France.

Received: 3 October 2020 Accepted: 13 December 2020 Published online: 07 January 2021

References

- Agard C, Barrier J-H, Dupas B, Ponge T, Mahr A, Fradet G, et al. Aortic involvement in recent-onset giant cell (temporal) arteritis: a case-control prospective study using helical aortic computed tomodensitometric scan. Arthritis Rheum. 2008;59:670–6.
- Prieto-González S, Arguis P, García-Martínez A, Espígol-Frigolé G, Tavera-Bahillo I, Butjosa M, et al. Large vessel involvement in biopsy-proven giant cell arteritis: prospective study in 40 newly diagnosed patients using CT angiography. Ann Rheum Dis. 2012; [cited 2012 Jan 21]; Available from: http://ard.bmj.com/content/early/2012/01/20/annrheumdis-2011-200865. abstract.
- Dejaco C, Ramiro S, Duftner C, Besson FL, Bley TA, Blockmans D, et al. EULAR recommendations for the use of imaging in large vessel vasculitis in clinical practice. Ann Rheum Dis. 2018;77:636–43 BMJ Publishing Group Ltd.
- Bienvenu B, Ly KH, Lambert M, Agard C, André M, Benhamou Y, et al. Management of giant cell arteritis: recommendations of the French Study Group for Large Vessel Vasculitis (GEFA). Rev Méd Interne. 2016;37:154–65.
- Evans JM, Bowles CA, Bjornsson J, Mullany CJ, Hunder GG. Thoracic aortic aneurysm and rupture in giant cell arteritis. A descriptive study of 41 cases. Arthritis Rheum. 1994;37:1539–47.
- Agard C, Ponge T, Fradet G, Baron O, Sagan C, Masseau A, et al. Giant cell arteritis presenting with aortic dissection: two cases and review of the literature. Scand J Rheumatol. 2006;35:233–6.
- Nuenninghoff DM, Hunder GG, Christianson TJH, McClelland RL, Matteson EL. Incidence and predictors of large-artery complication (aortic aneurysm, aortic dissection, and/or large-artery stenosis) in patients with giant cell arteritis: a population-based study over 50 years. Arthritis Rheum. 2003;48: 3522–31.

- de Boysson H, Liozon E, Espitia O, Daumas A, Vautier M, Lambert M, et al. Different patterns and specific outcomes of large-vessel involvements in giant cell arteritis. J Autoimmun. 2019;103:102283.
- Espitia O, Samson M, Le Gallou T, Connault J, Landron C, Lavigne C, et al. Comparison of idiopathic (isolated) aortitis and giant cell arteritis-related aortitis. A French retrospective multicenter study of 117 patients. Autoimmun Rev. 2016;15:571–6.
- Espitia O, Néel A, Leux C, Connault J, Espitia-Thibault A, Ponge T, et al. Giant cell arteritis with or without aortitis at diagnosis. A retrospective study of 22 patients with longterm followup. J Rheumatol. 2012;39:2157–62.
- de Boysson H, Daumas A, Vautier M, Parienti J-J, Liozon E, Lambert M, et al. Large-vessel involvement and aortic dilation in giant-cell arteritis. A multicenter study of 549 patients. Autoimmun Rev. 2018;17:391–8.
- Kermani TA, Warrington KJ, Crowson CS, Ytterberg SR, Hunder GG, Gabriel SE, et al. Large-vessel involvement in giant cell arteritis: a population-based cohort study of the incidence-trends and prognosis. Ann Rheum Dis. 2013; 72:1989–94.
- Muratore F, Kermani TA, Crowson CS, Green AB, Salvarani C, Matteson EL, et al. Large-vessel giant cell arteritis: a cohort study. Rheumatol Oxf Engl. 2015;54:463–70.
- Dumont A, Parienti J-J, Delmas C, Boutemy J, Maigné G, Martin Silva N, et al. Factors associated with relapse and dependence on glucocorticoids in giant cell arteritis. J Rheumatol. 2020;47:108–16.
- Arend WP, Michel BA, Bloch DA, Hunder GG, Calabrese LH, Edworthy SM, et al. The American College of Rheumatology 1990 criteria for the classification of Takayasu arteritis. Arthritis Rheum. 1990;33:1129–34.
- Enfrein A, Espitia O, Bonnard G, Agard C. [Aortitis in giant cell arteritis: diagnosis, prognosis and treatment]. Presse Med Paris Fr 1983. 2019;48:956– 67.
- Kermani TA, Warrington KJ, Cuthbertson D, Carette S, Hoffman GS, Khalidi NA, et al. Disease relapses among patients with giant cell arteritis: a prospective, longitudinal cohort study. J Rheumatol. 2015;42:1213–7.
- Martinez-Lado L, Calviño-Díaz C, Piñeiro A, Dierssen T, Vazquez-Rodriguez TR, Miranda-Filloy JA, et al. Relapses and recurrences in giant cell arteritis: a population-based study of patients with biopsy-proven disease from northwestern Spain. Medicine (Baltimore). 2011;90:186–93.
- Restuccia G, Boiardi L, Cavazza A, Catanoso M, Macchioni P, Muratore F, et al. Flares in biopsy-proven giant cell arteritis in Northern Italy: characteristics and predictors in a long-term follow-up study. Medicine (Baltimore). 2016;95:e3524.
- Alba MA, García-Martínez A, Prieto-González S, Tavera-Bahillo I, Corbera-Bellalta M, Planas-Rigol E, et al. Relapses in patients with giant cell arteritis: prevalence, characteristics, and associated clinical findings in a longitudinally followed cohort of 106 patients. Medicine (Baltimore). 2014; 93:194–201.
- Gonzalez-Gay MA, Garcia-Porrua C, Piñeiro A, Pego-Reigosa R, Llorca J, Hunder GG. Aortic aneurysm and dissection in patients with biopsy-proven giant cell arteritis from northwestern Spain: a population-based study. Medicine (Baltimore). 2004;83:335–41.
- Muratore F, Kermani TA, Crowson CS, Koster MJ, Matteson EL, Salvarani C, et al. Large-vessel dilatation in giant cell arteritis: a different subset of disease? Arthritis Care Res. 2018;70:1406–11.
- Hellmich B, Agueda A, Monti S, Buttgereit F, de Boysson H, Brouwer E, et al. 2018 update of the EULAR recommendations for the management of large vessel vasculitis. Ann Rheum Dis. 2020;79:19–30.

Publisher's Note

Springer Nature remains neutral with regard to jurisdictional claims in published maps and institutional affiliations.

Ready to submit your research? Choose BMC and benefit from:

- fast, convenient online submission
- thorough peer review by experienced researchers in your field
- rapid publication on acceptance
- support for research data, including large and complex data types
- gold Open Access which fosters wider collaboration and increased citations
- maximum visibility for your research: over 100M website views per year

At BMC, research is always in progress.

Learn more biomedcentral.com/submissions

