

CORRECTION

Open Access



Correction to: Adenosine stress CMR T1-mapping detects early microvascular dysfunction in patients with type 2 diabetes mellitus without obstructive coronary artery disease

Eylem Levelt^{1,2}, Stefan K. Piechnik¹, Alexander Liu¹, Rohan S. Wijesurendra¹, Masliza Mahmod¹, Rina Ariga¹, Jane M. Francis¹, Andreas Greiser³, Kieran Clarke⁴, Stefan Neubauer¹, Vanessa M. Ferreira^{1†} and Theodoros D. Karamitsos^{1,5*†}

Correction to: *J Cardiovasc Magn Reson* (2017) 19: 81. DOI: 10.1186/s12968-017-0397-8

In the original publication of this article [1] Fig. 1 was incorrect due to the use of a colour bar with wrong range in error. This is now corrected (Fig. 2 in the erratum).

Author details

¹University of Oxford Centre for Clinical Magnetic Resonance Research, Division of Cardiovascular Medicine, Radcliffe Department of Medicine, University of Oxford, Oxford, UK. ²Department of Cardiovascular Sciences, University of Leicester, Leicester, UK. ³Siemens Healthcare GmbH, Erlangen, Germany. ⁴Department of Physiology, Anatomy and Genetics, University of Oxford, Oxford, UK. ⁵1st Department of Cardiology, Aristotle University of Thessaloniki, AHEPA Hospital St. Kyriakidi 1, 54636 Thessaloniki, Greece.

Received: 8 November 2017 Accepted: 8 November 2017
Published online: 07 December 2017

Reference

1. Levelt E, Piechnik SK, Liu A, et al. Adenosine stress CMR T1-mapping detects early microvascular dysfunction in patients with type 2 diabetes mellitus without obstructive coronary artery disease. *J Cardiovasc Magn Reson*. 2017;19:81. <https://doi.org/10.1186/s12968-017-0397-8>

* Correspondence: tkaramitsos@auth.gr

†Equal contributors

¹University of Oxford Centre for Clinical Magnetic Resonance Research, Division of Cardiovascular Medicine, Radcliffe Department of Medicine, University of Oxford, Oxford, UK

⁵1st Department of Cardiology, Aristotle University of Thessaloniki, AHEPA Hospital St. Kyriakidi 1, 54636 Thessaloniki, Greece



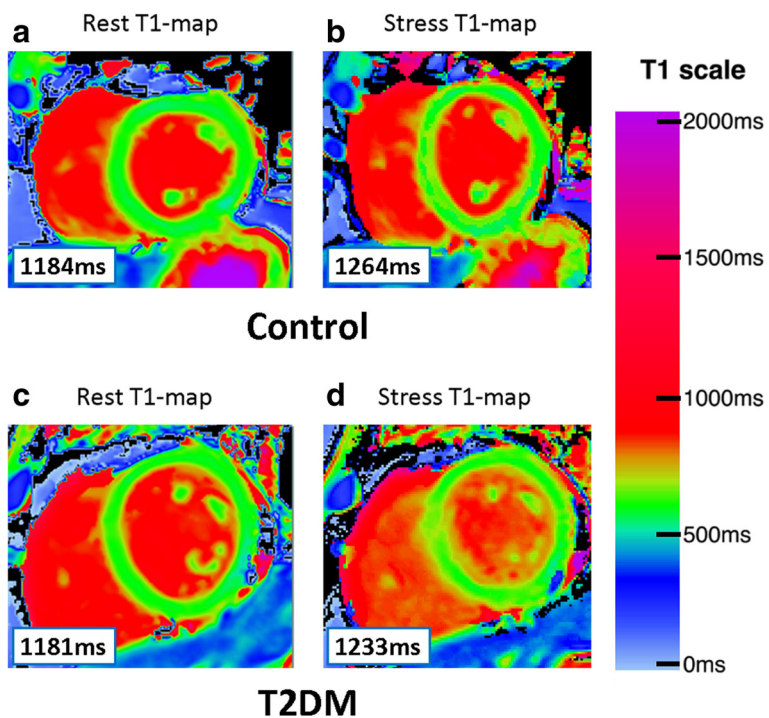

Fig. 1 Original version of Fig. 1 as published on 25 October 2017

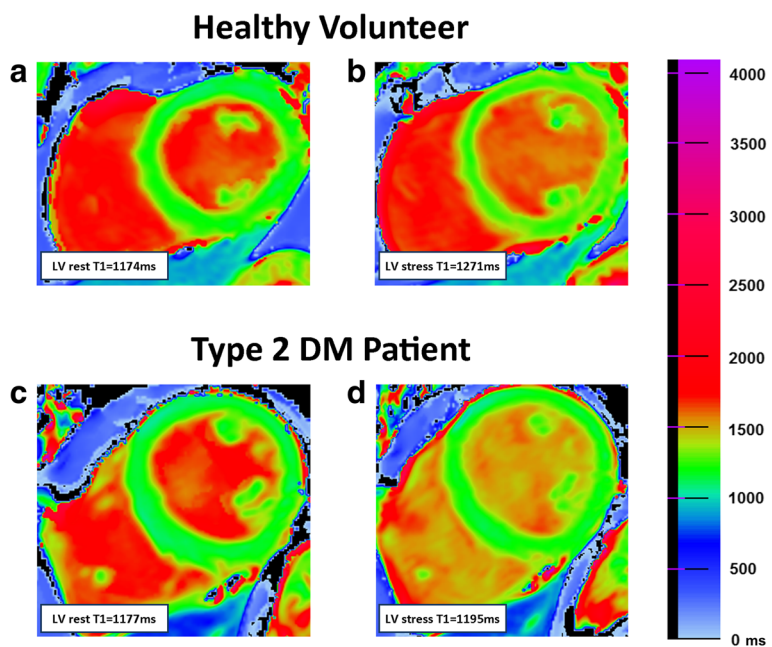

Fig. 2 Corrected version of Fig. 1